Respiratory System

Practical Pictures



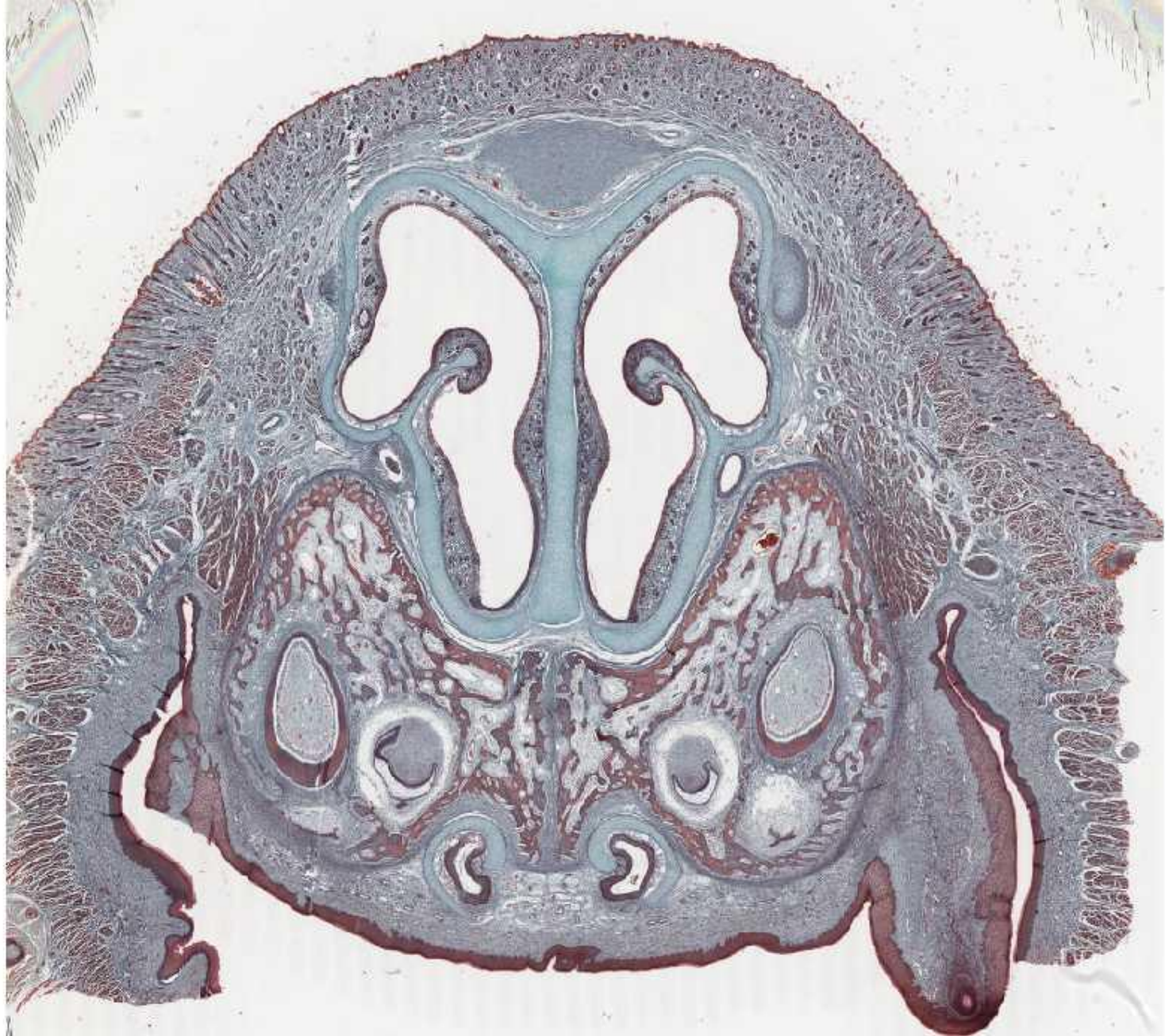

NASAL CAVITY AND SEPTUM



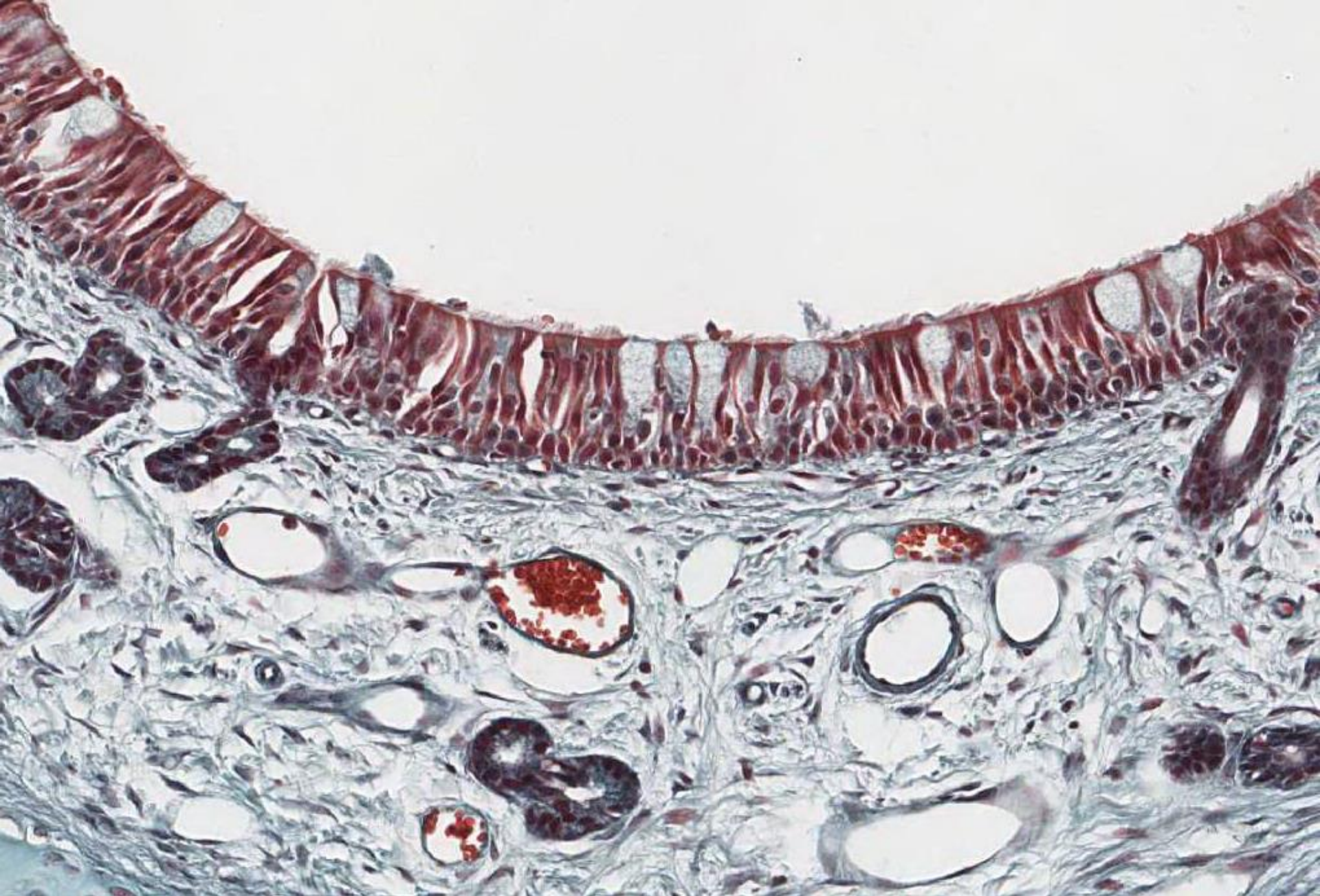

NASAL MUCOSA – respiratory epithelium and lamina propria



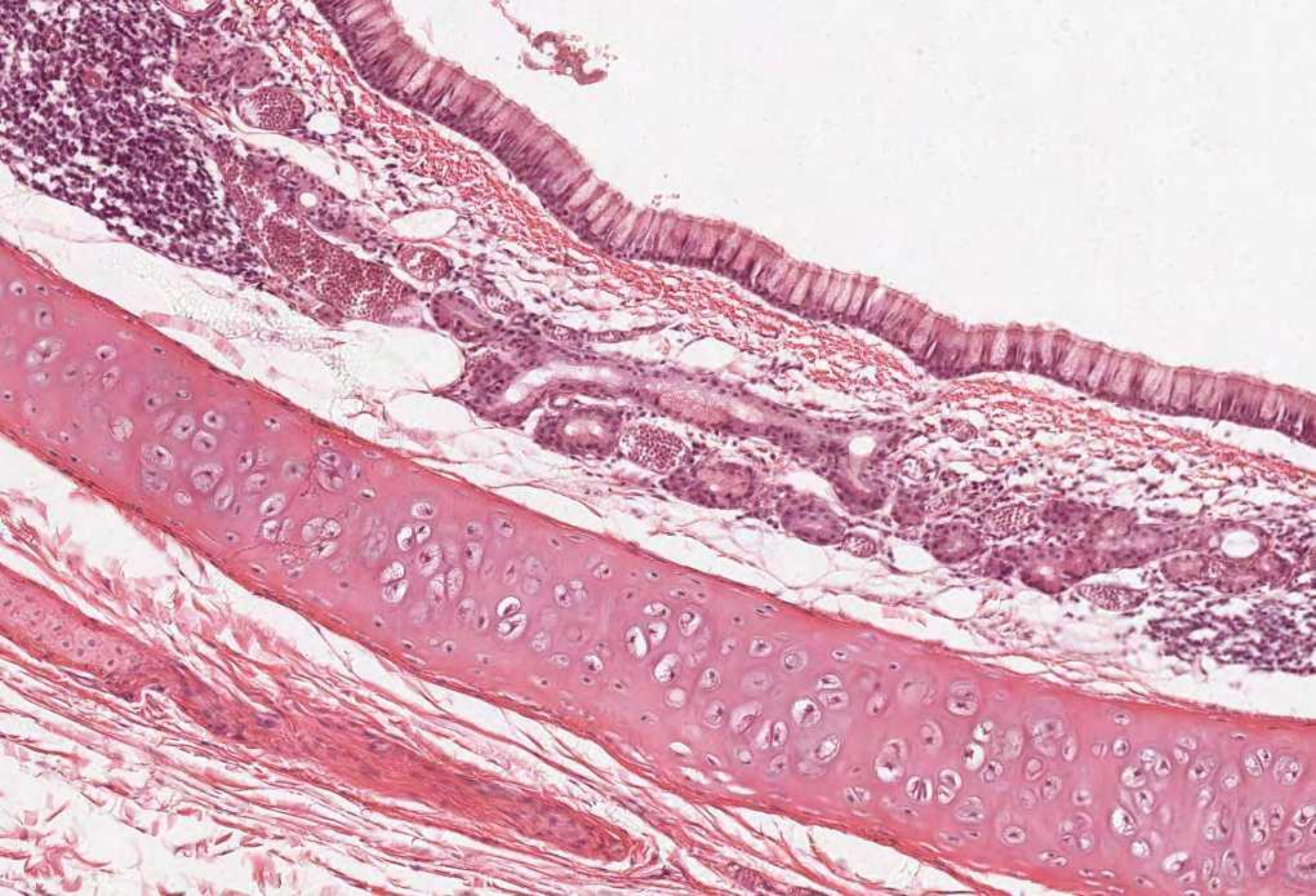

TRACHEA



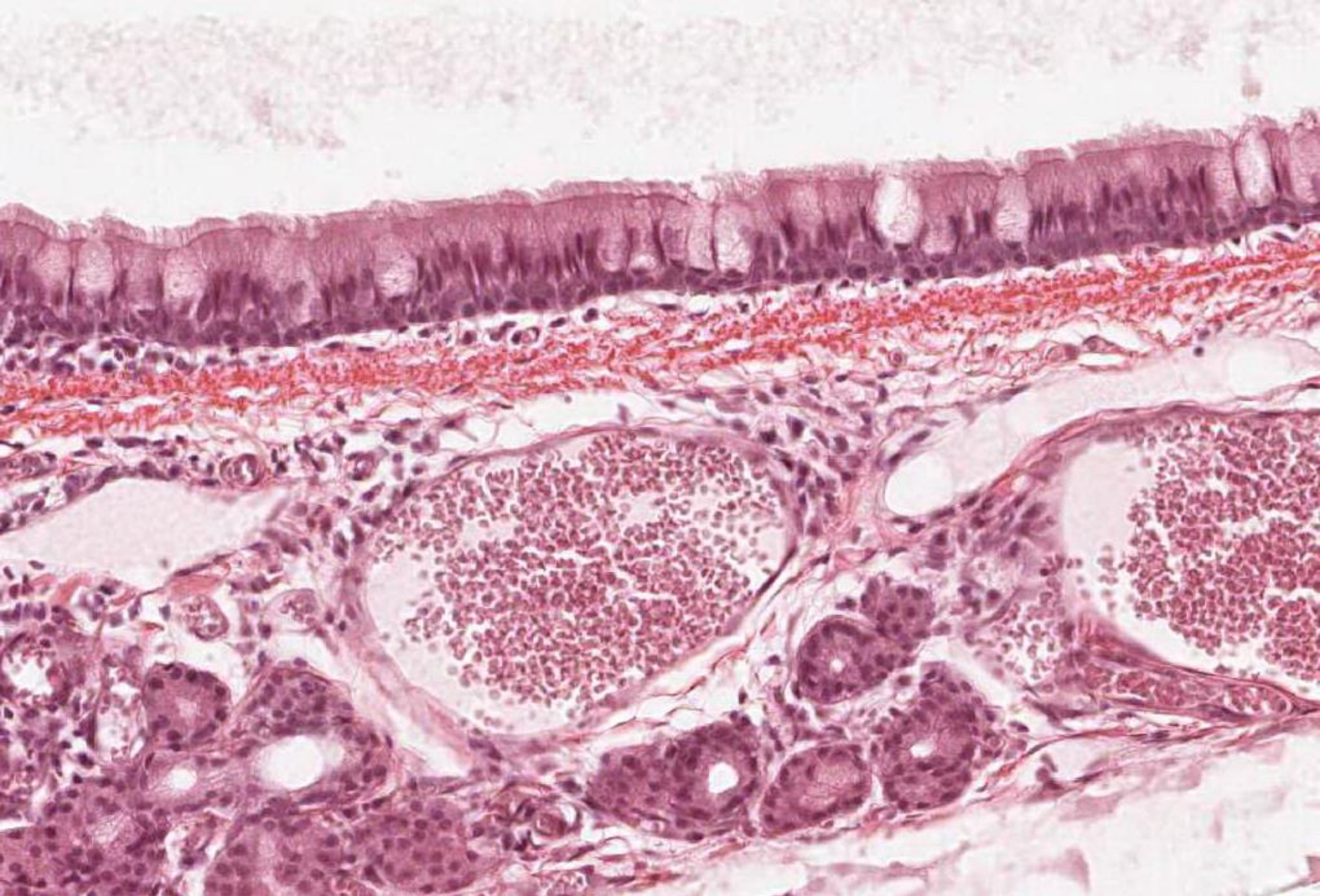

TRACHEA – mucosa (respiratory epithelium) and submucosa



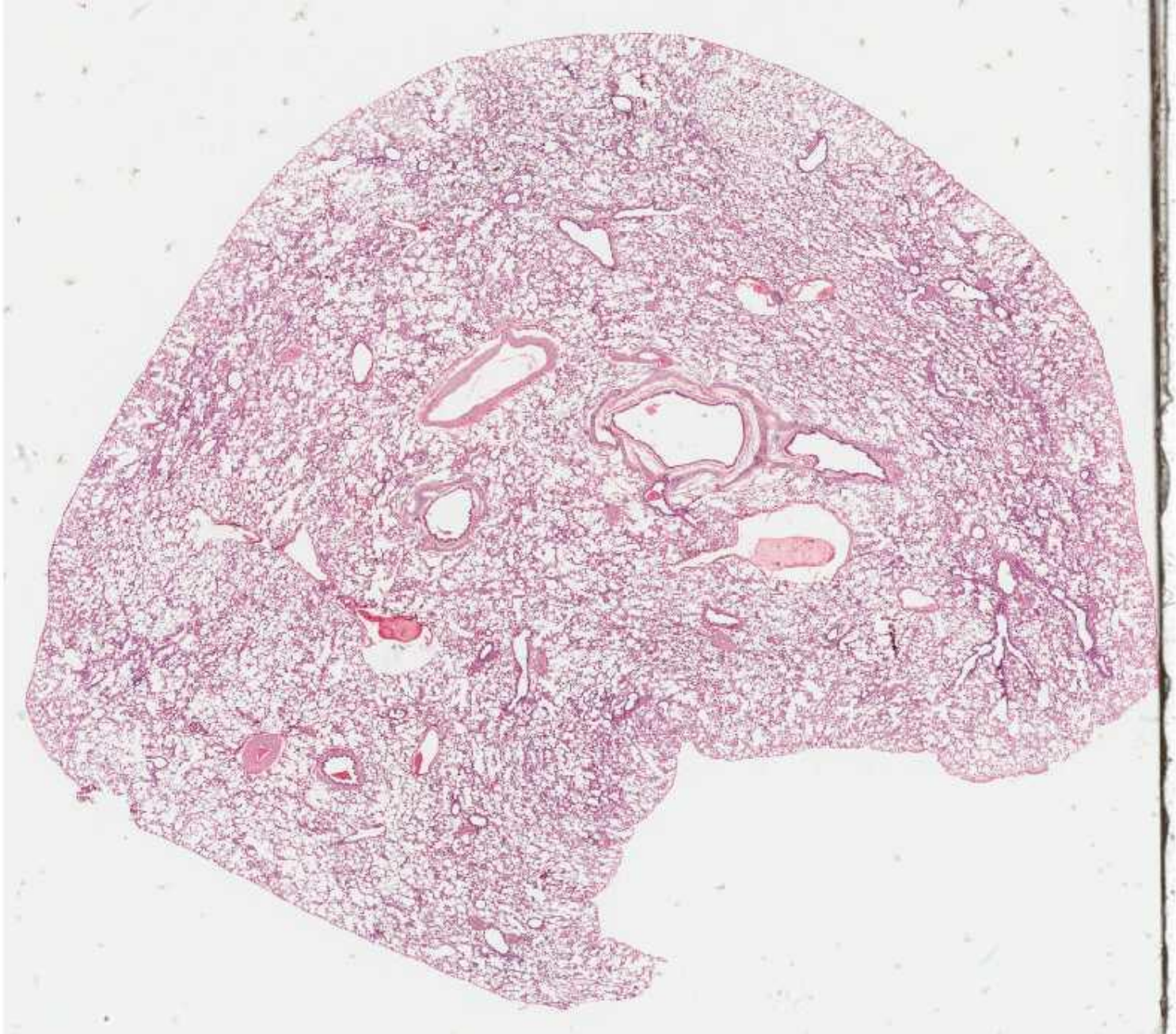

LUNG



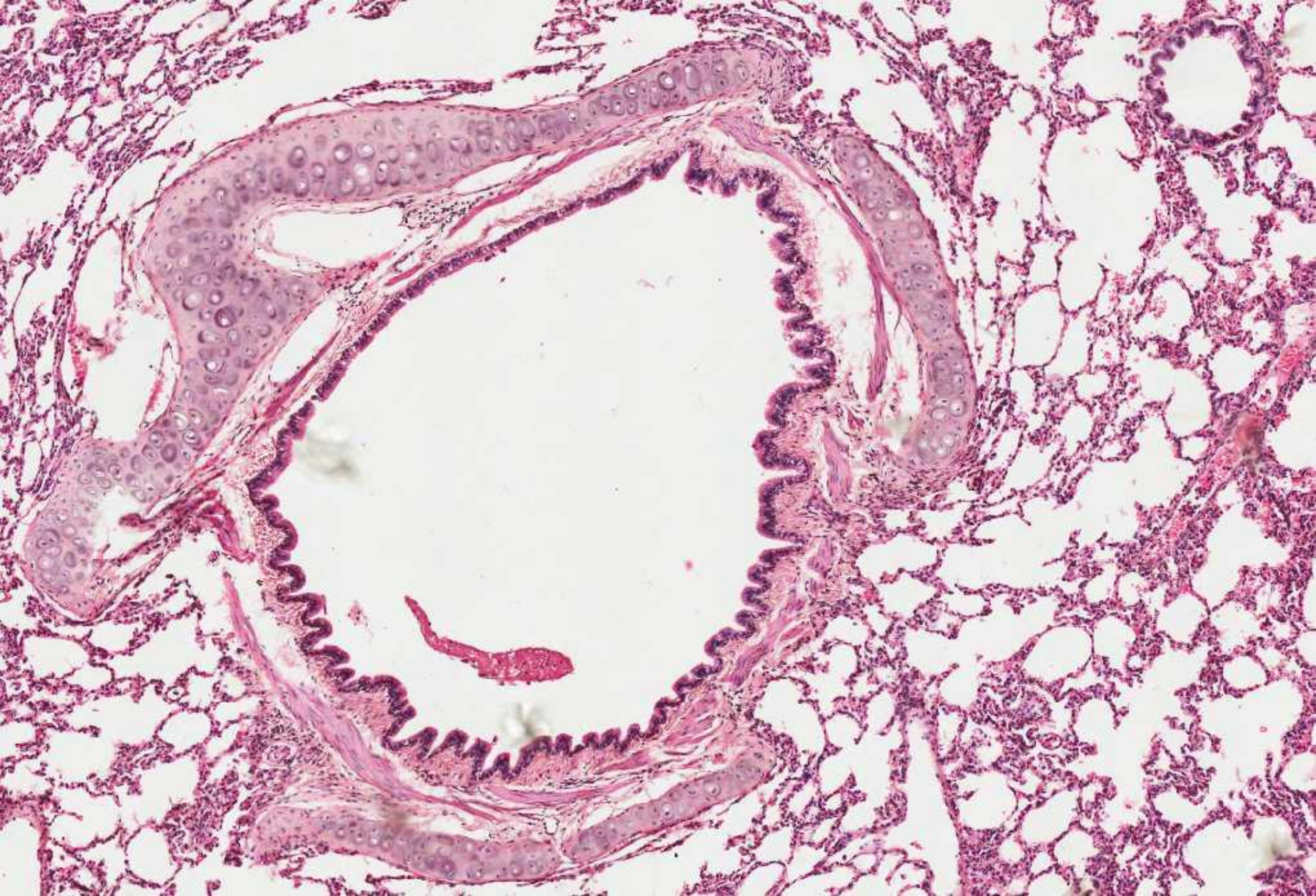

LUNG – intrapulmonary bronchus and bronchiole



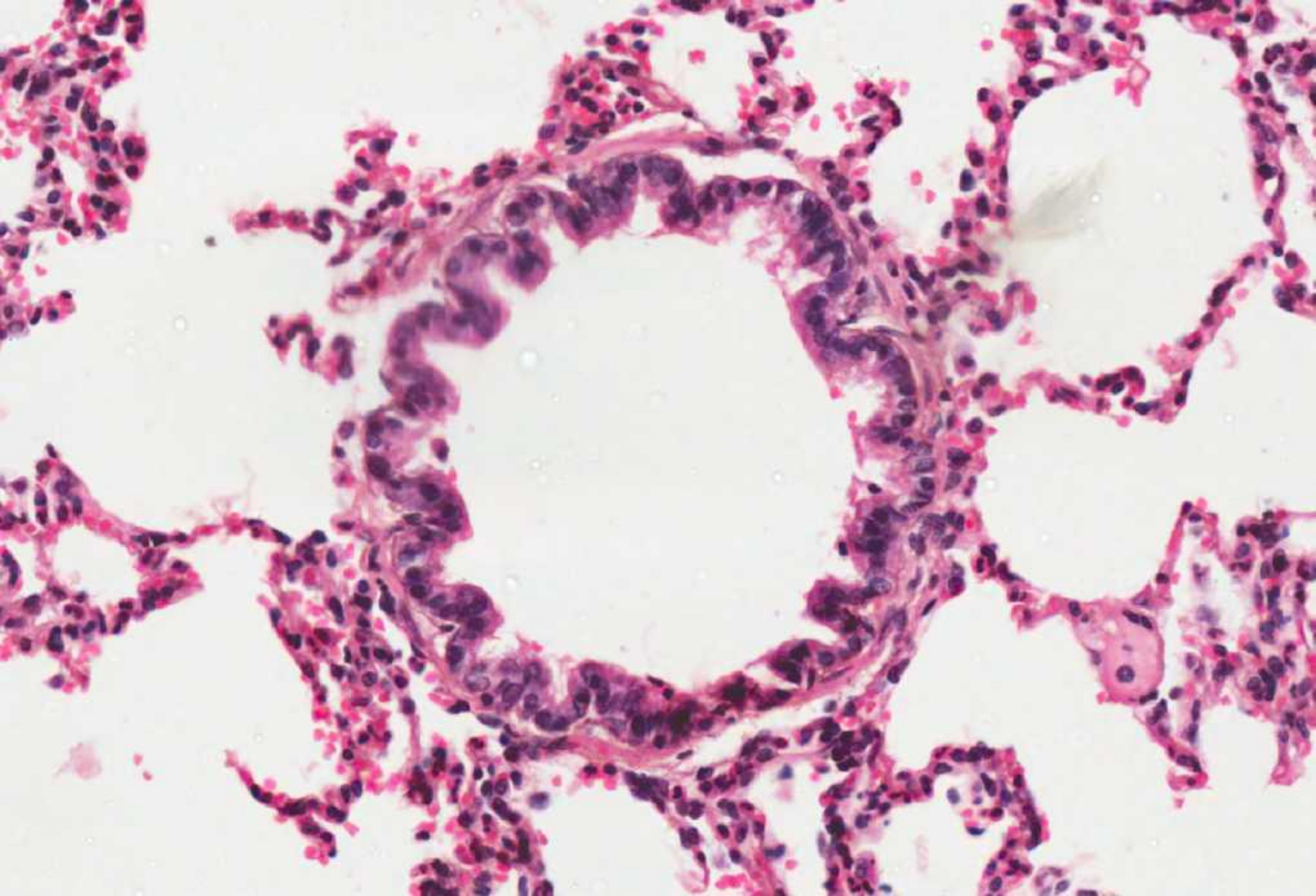

LUNG – Bronchiole (TS)



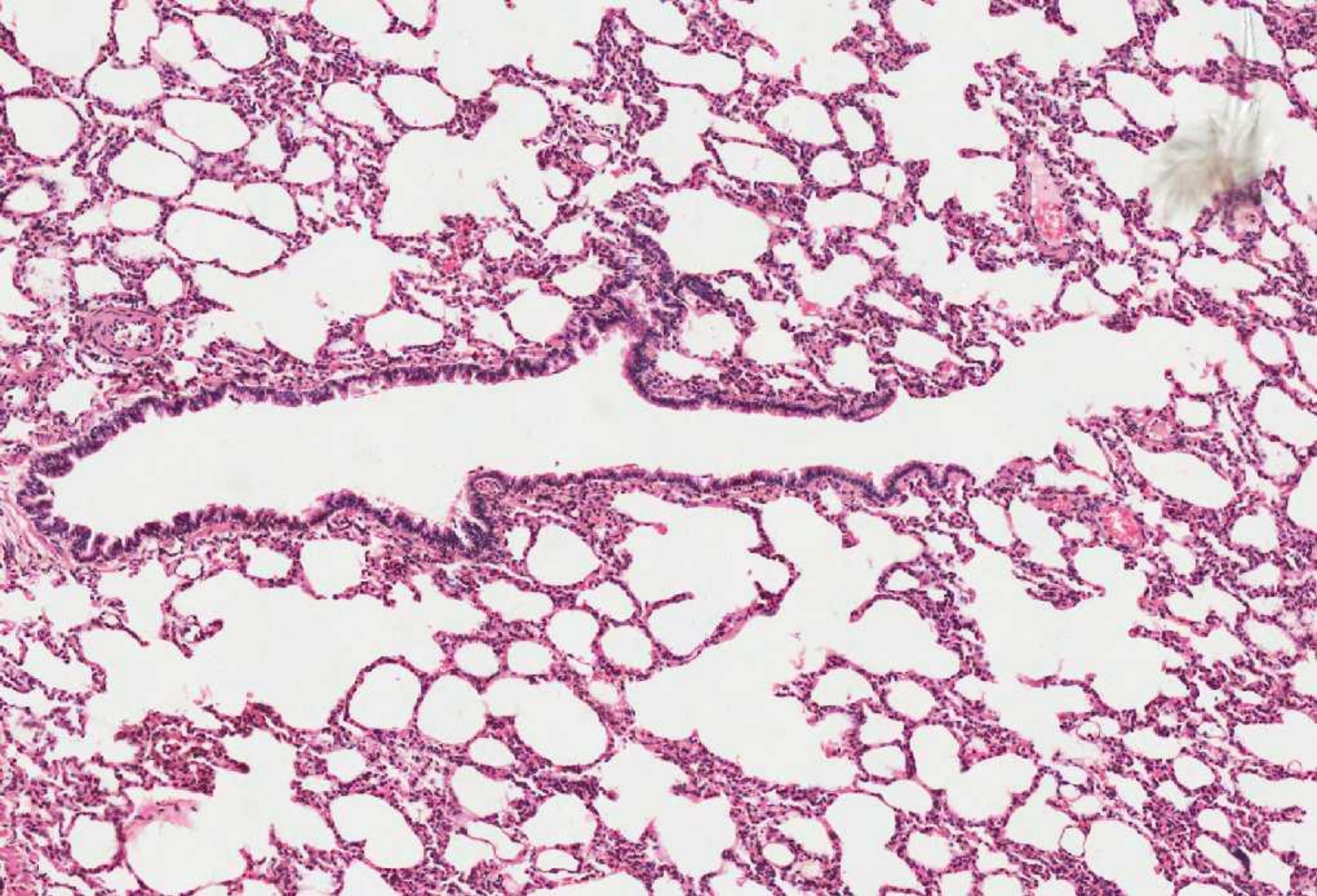

LUNG – Bronchiole (LS)