# Wall of the Heart

Practical Pictures



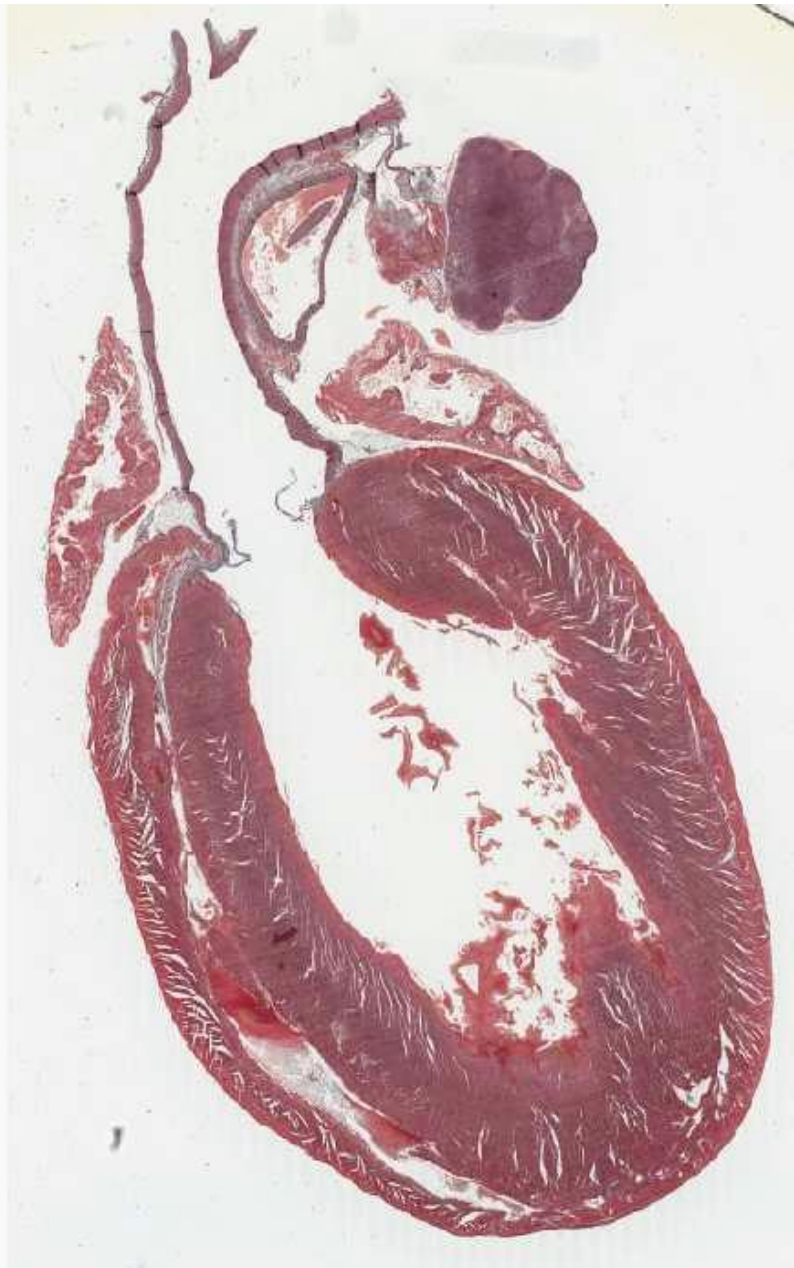

Wall of the Heart



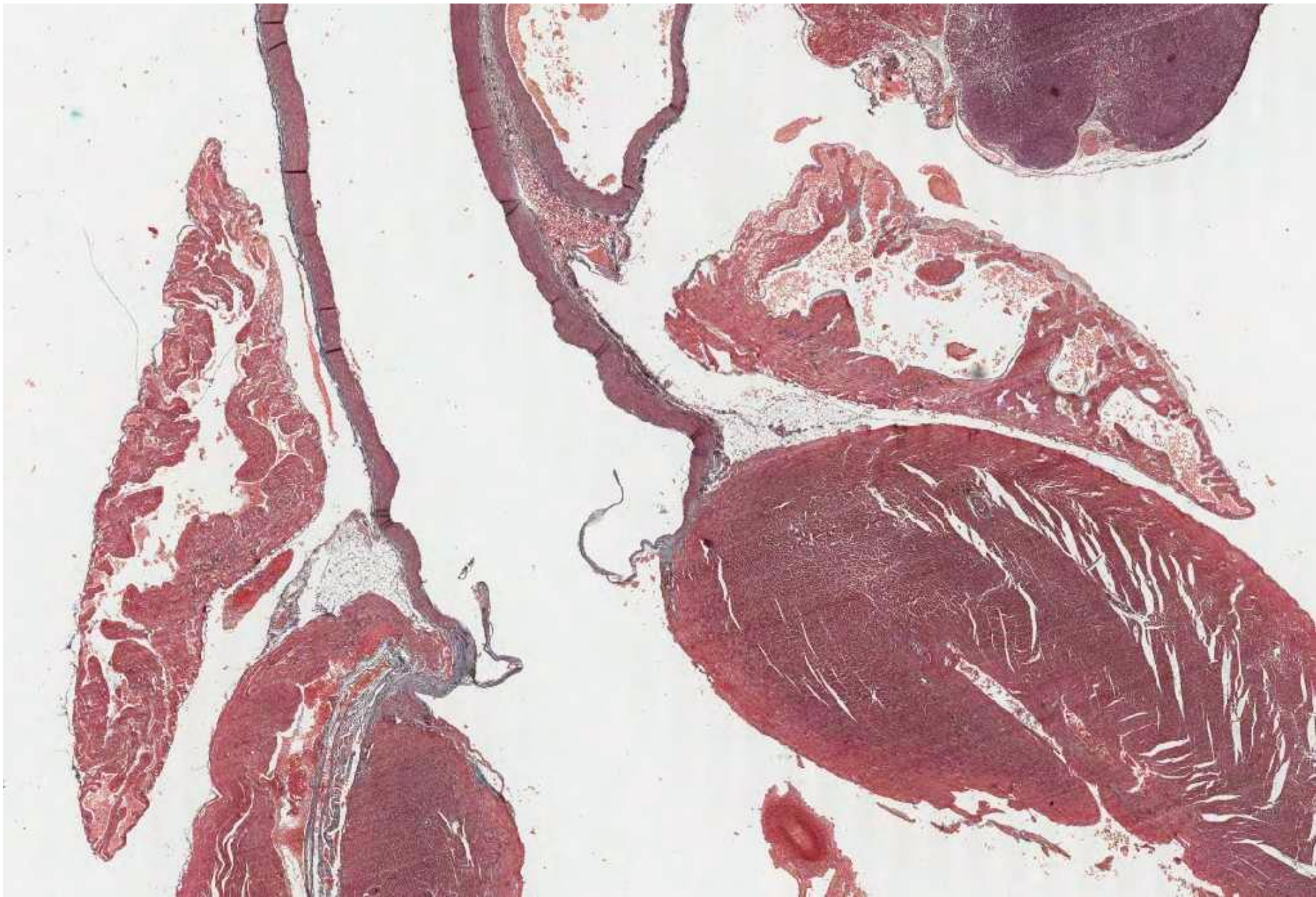

Wall of the Heart



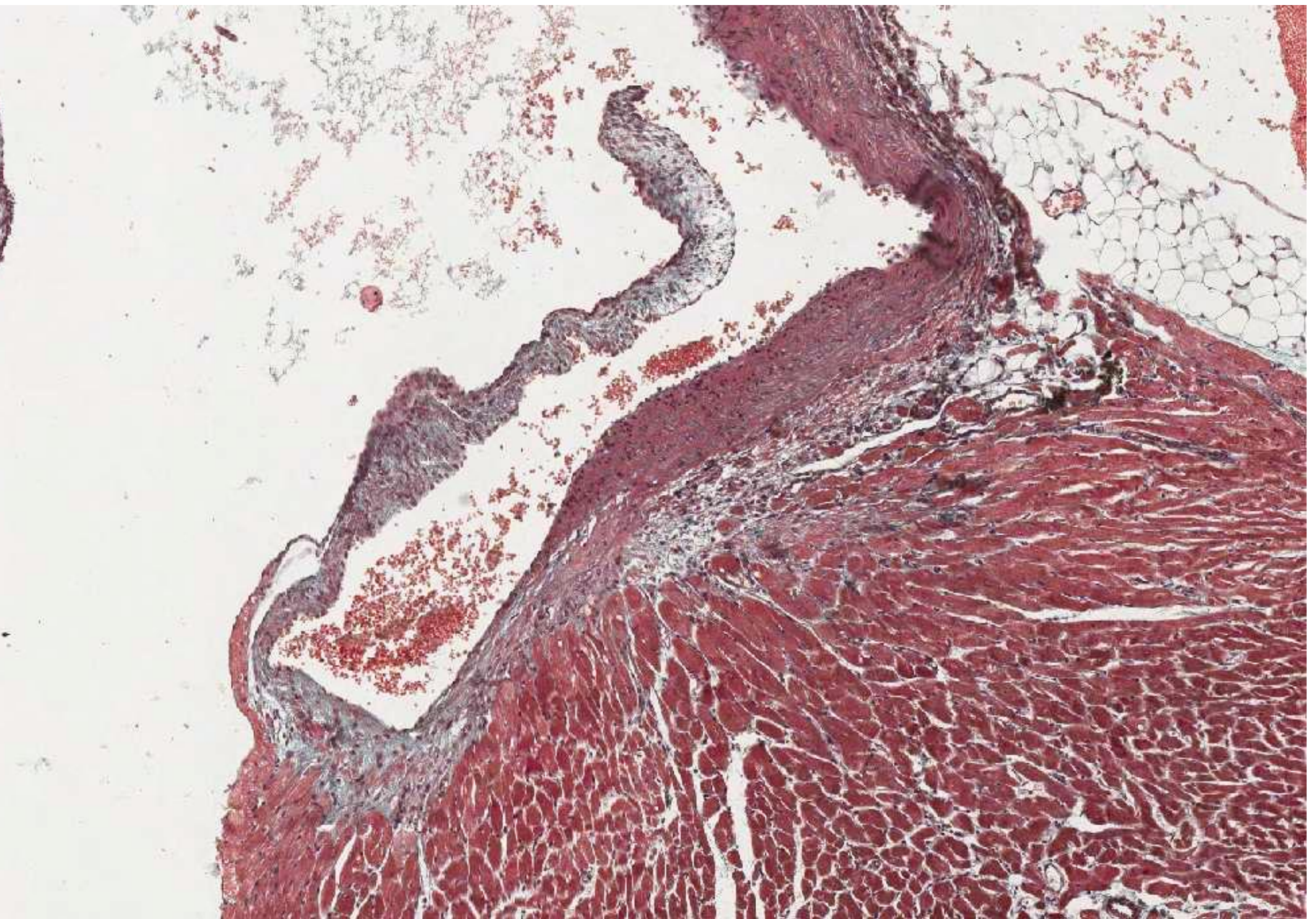

Cardiac Valve



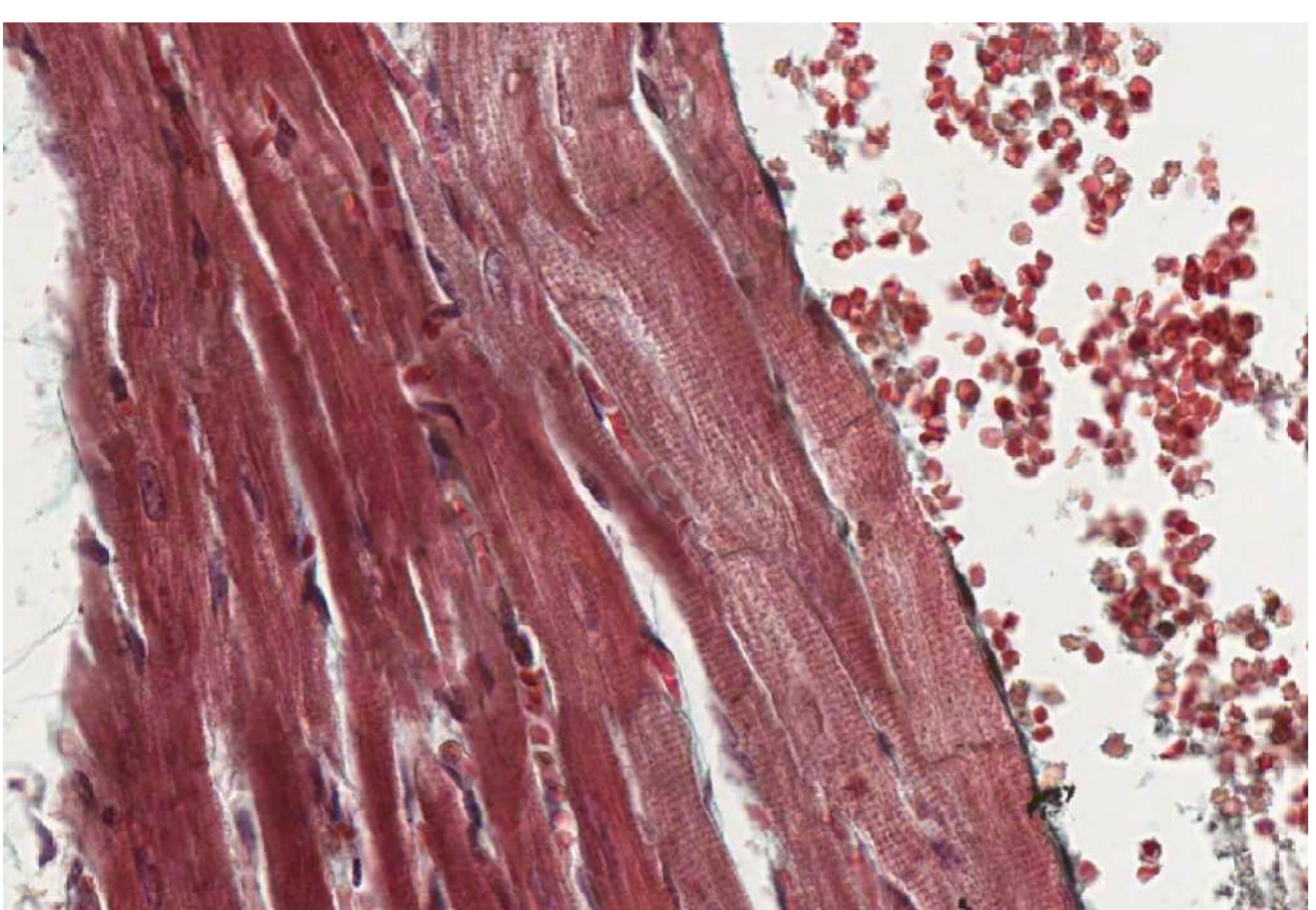

Endocardium and Myocardium



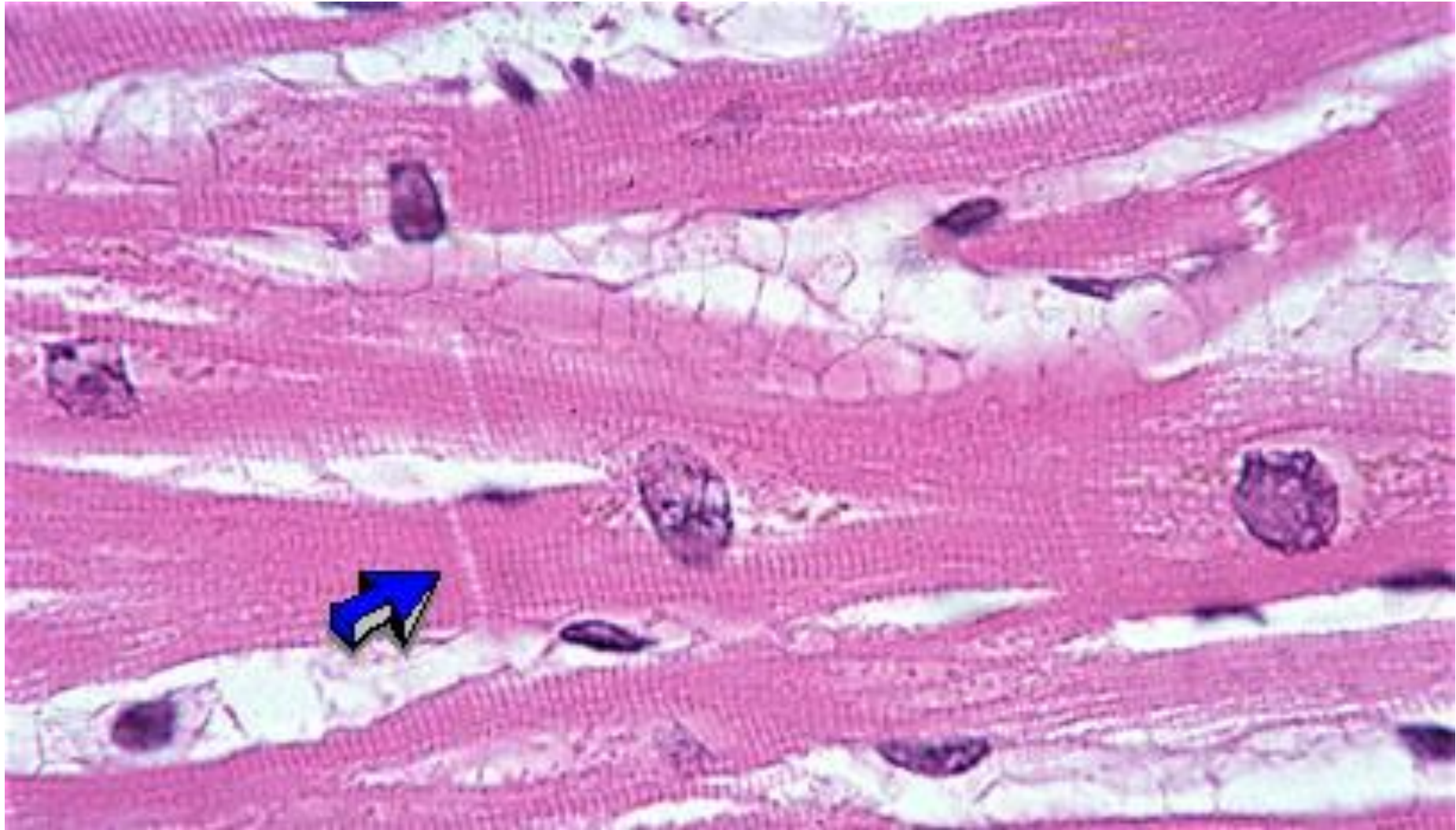

Myocardium



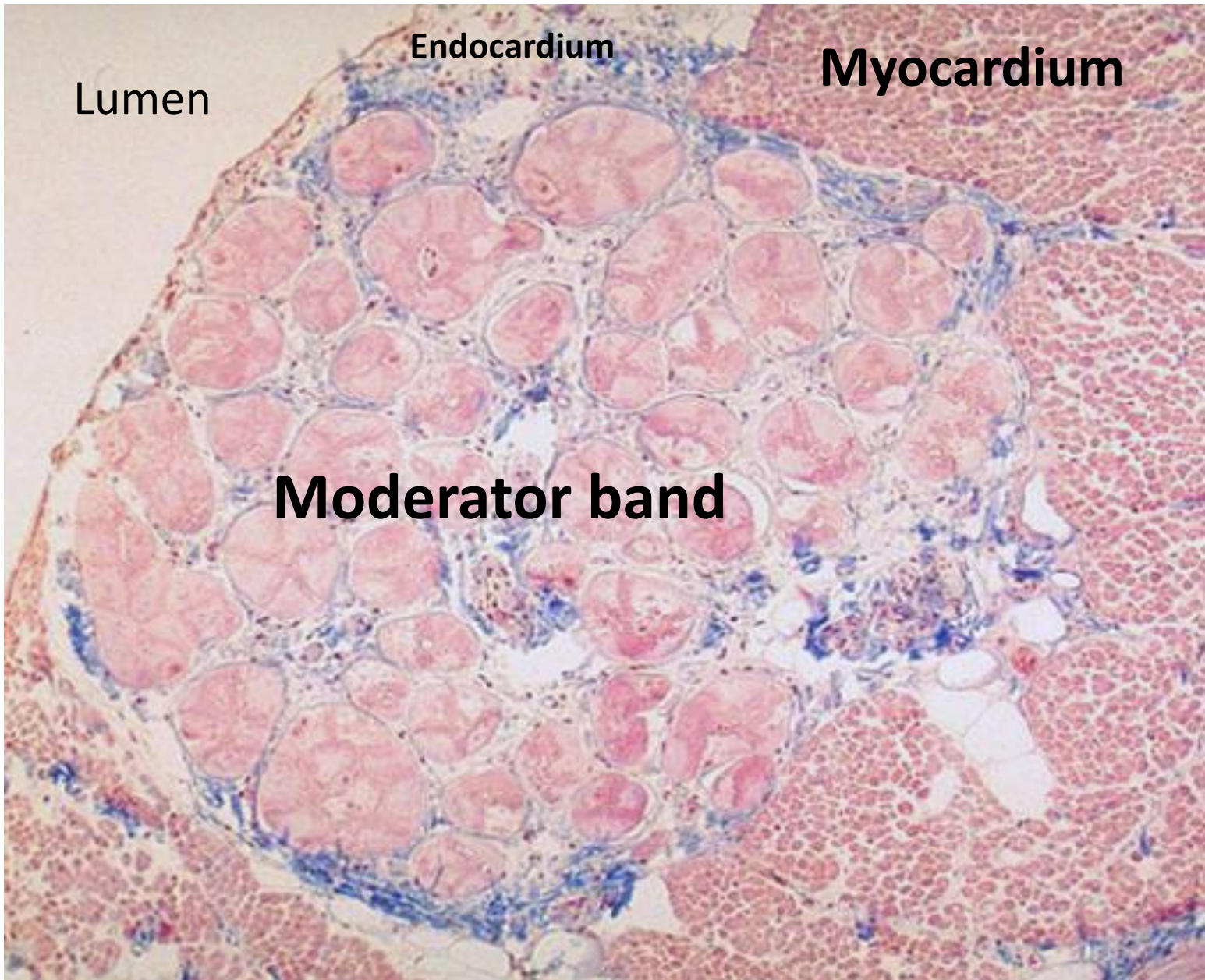

Lumen

Endocardium

Myocardium

Moderator band

Moderator Band