Connective Tissue

Practical Pictures



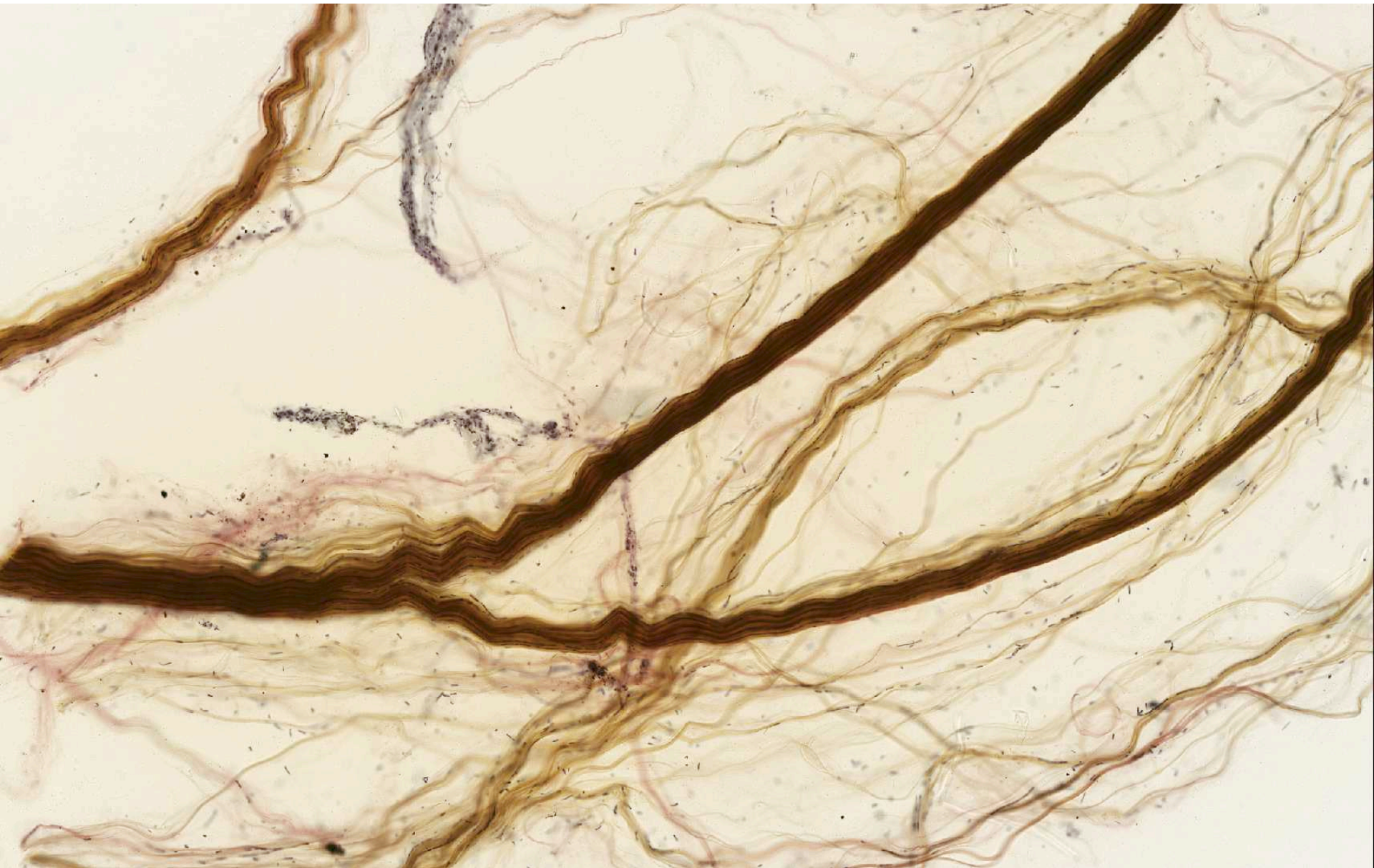

Dense collagenous connective tissue (e.g. in tendon)



Dense collagenous connective tissue (e.g. in tendon)



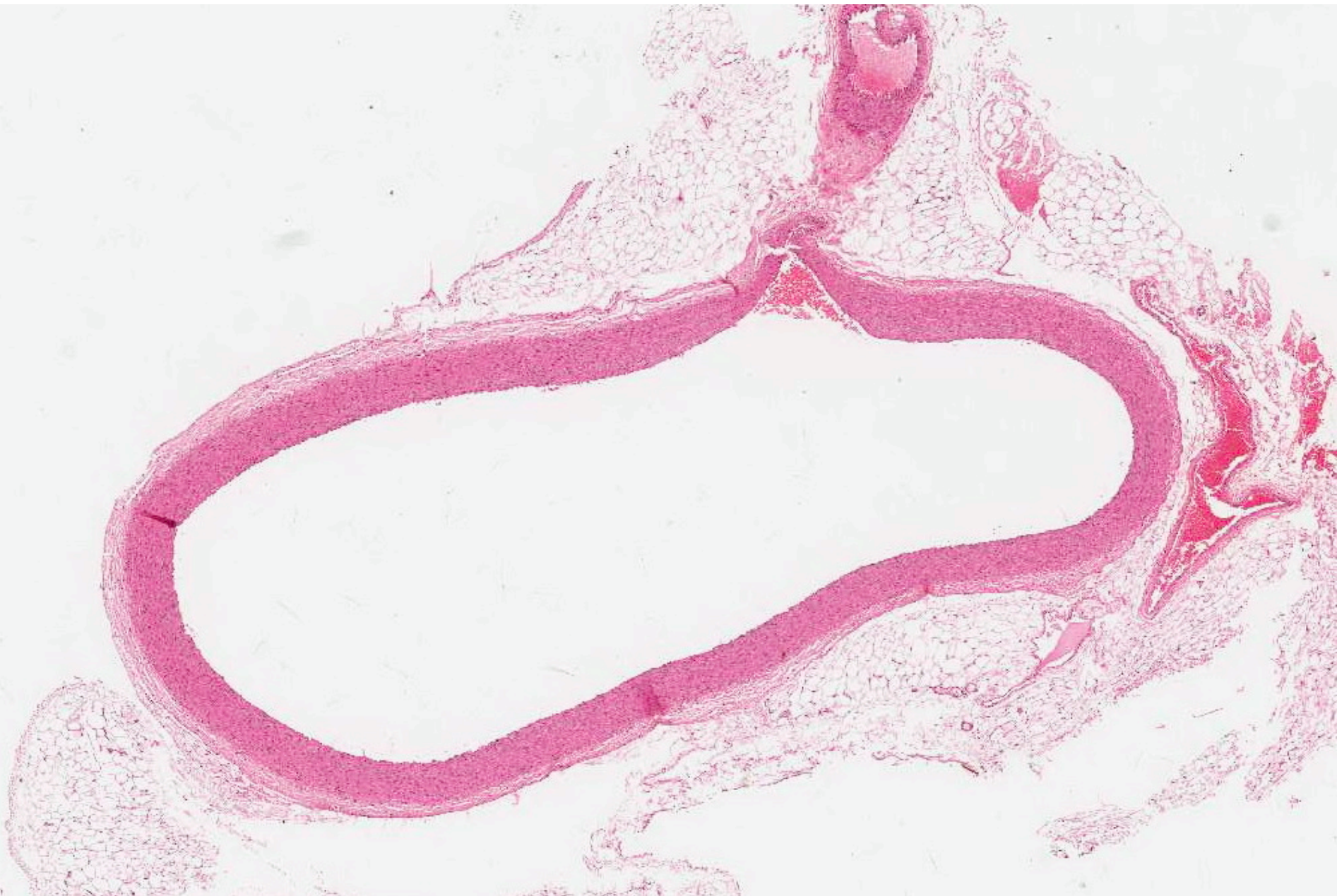

Elastic connective tissue (e.g. in wall of aorta)



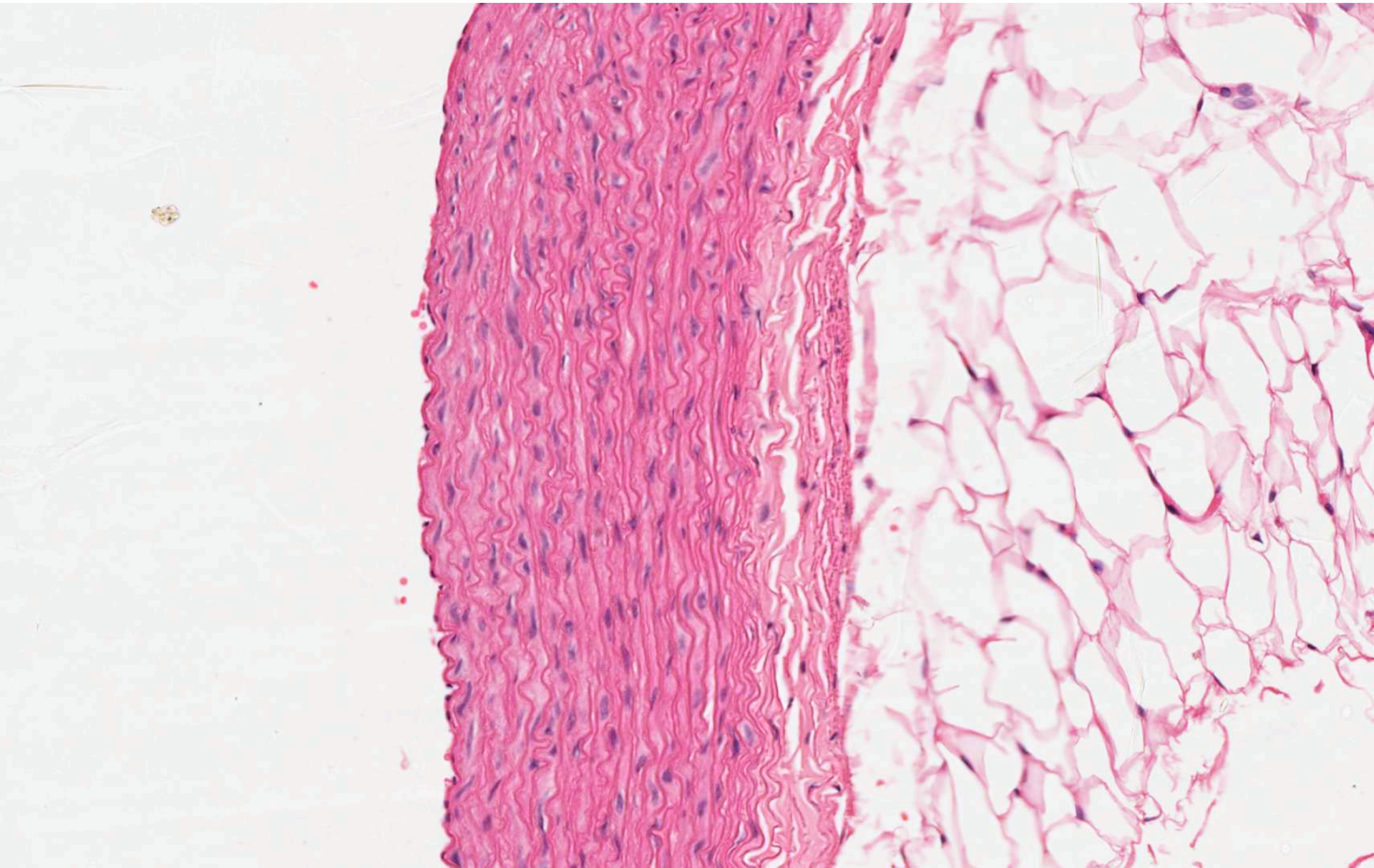

Elastic connective tissue (e.g. in wall of aorta)



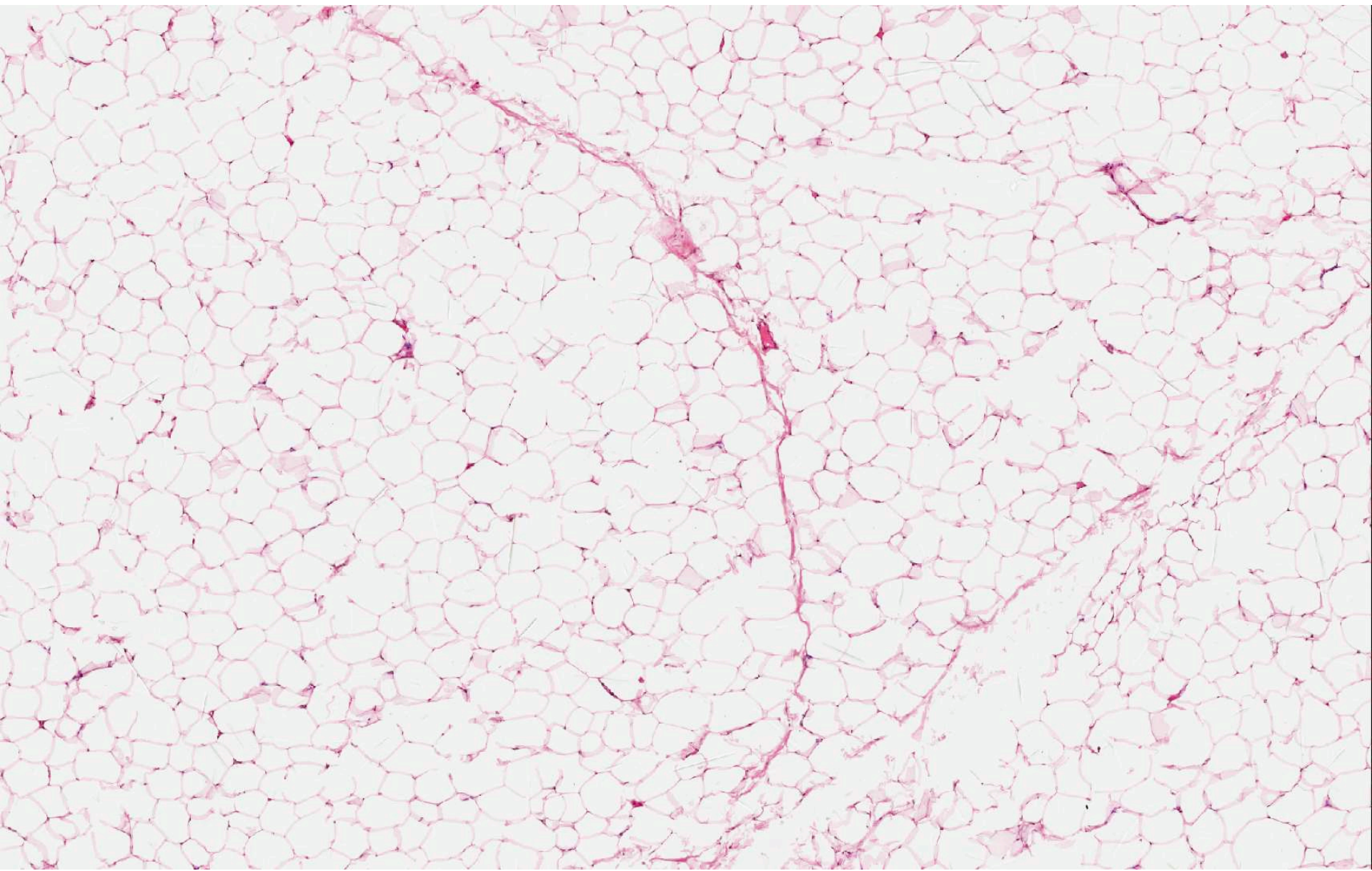

Adipose connective tissue



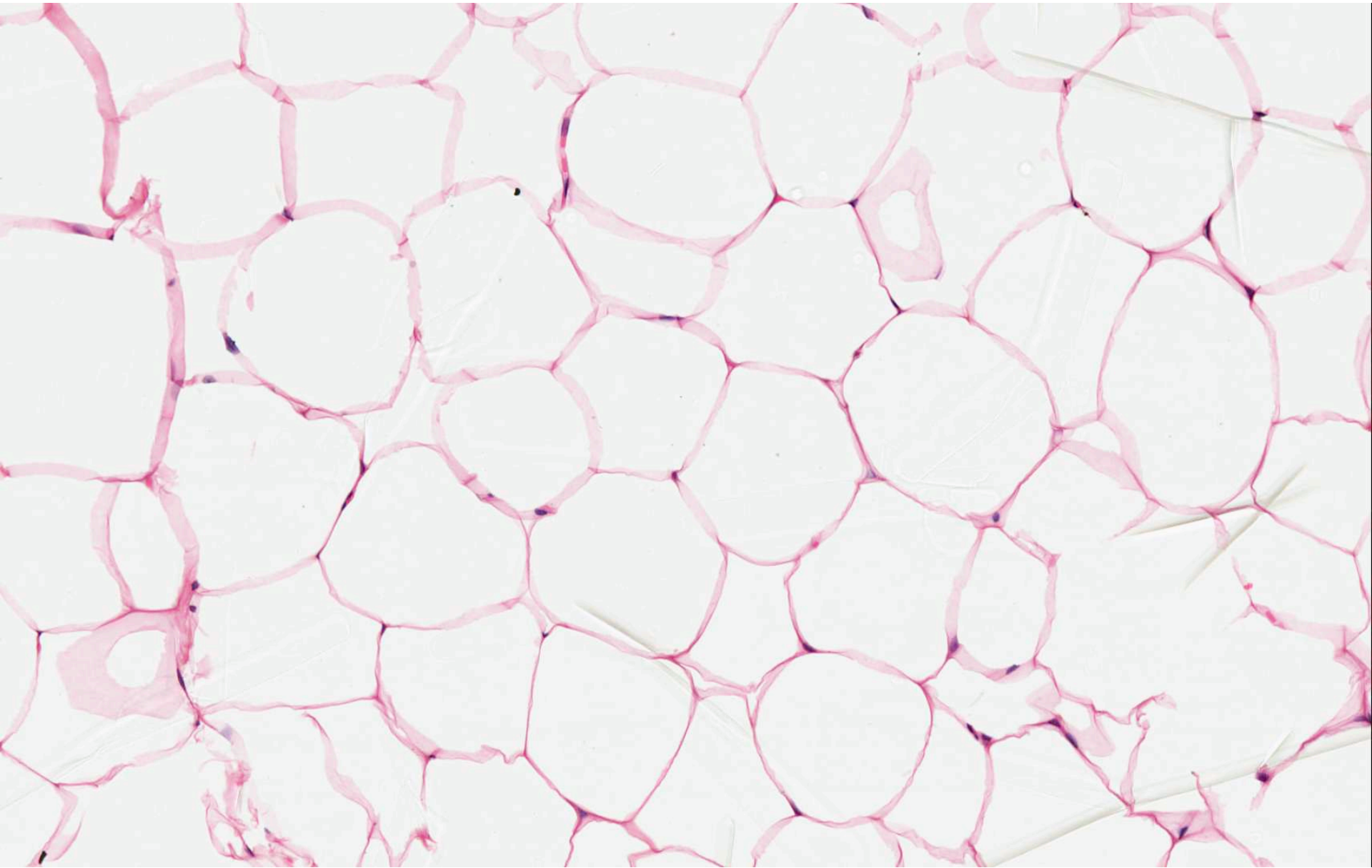

Adipose connective tissue



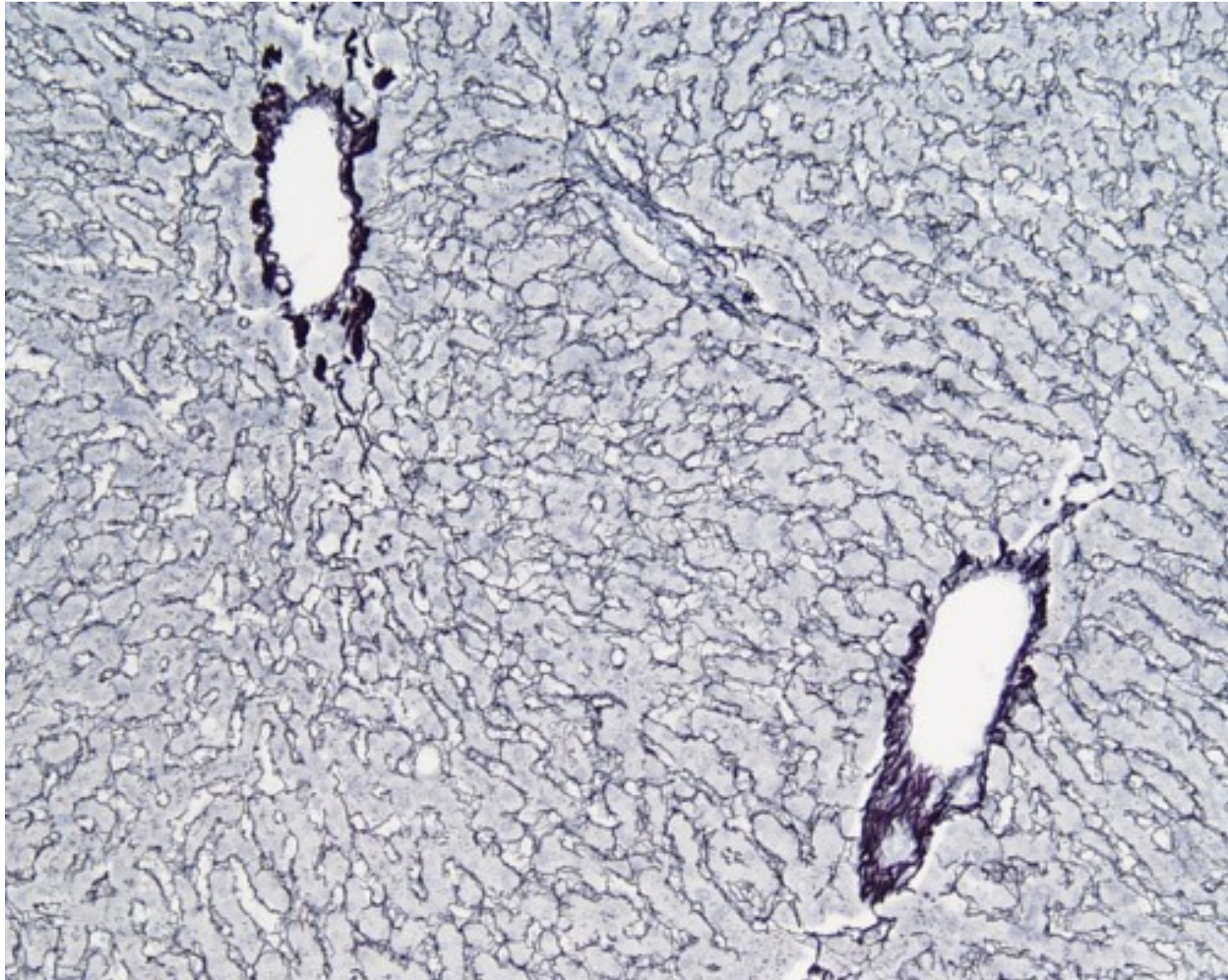

Reticular connective tissue (e.g in liver)



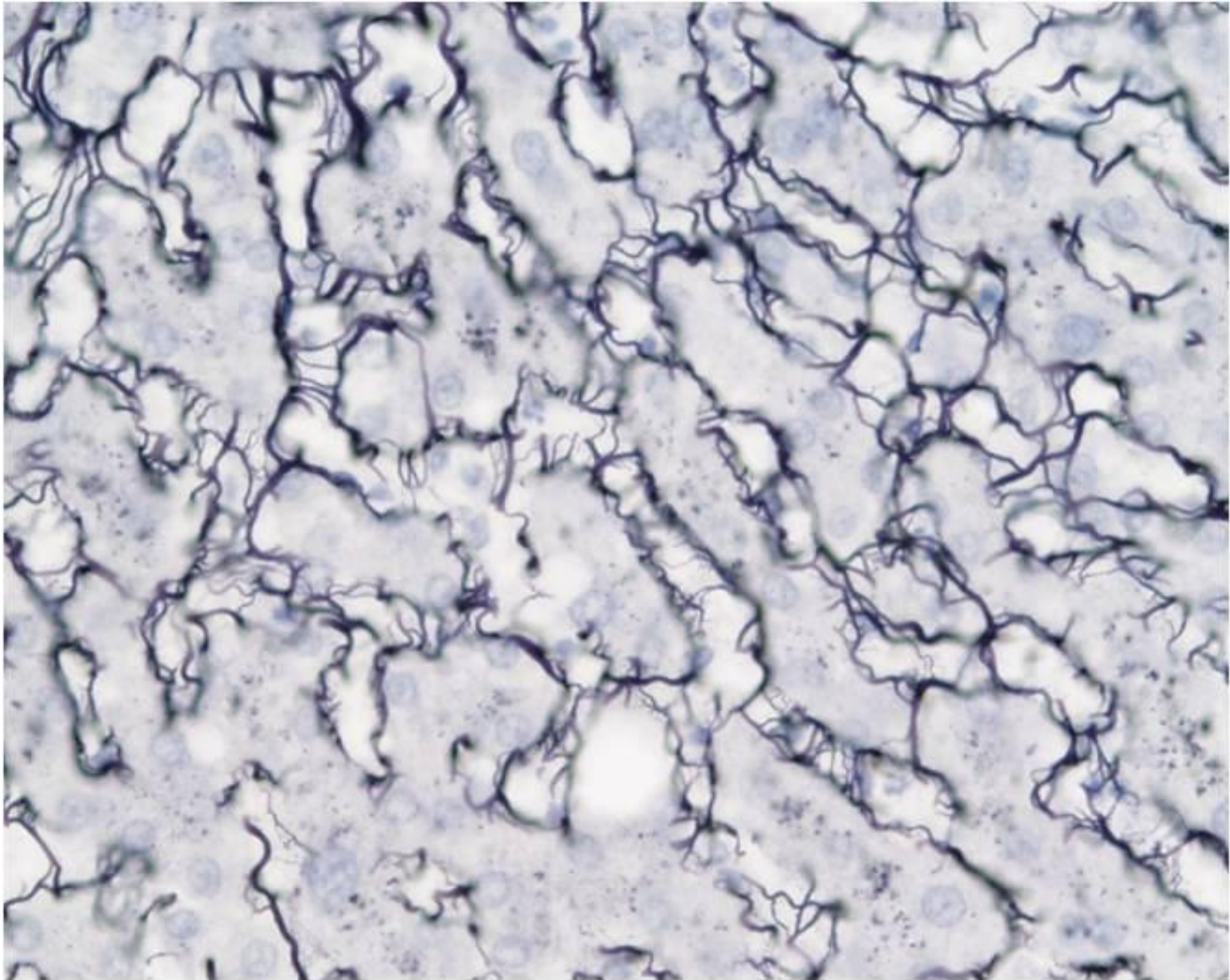

Reticular connective tissue (e.g in liver)



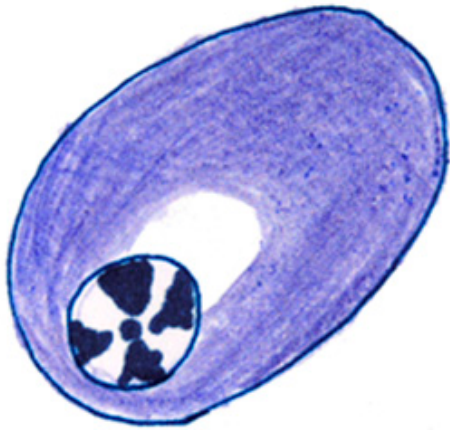

Plasma cell



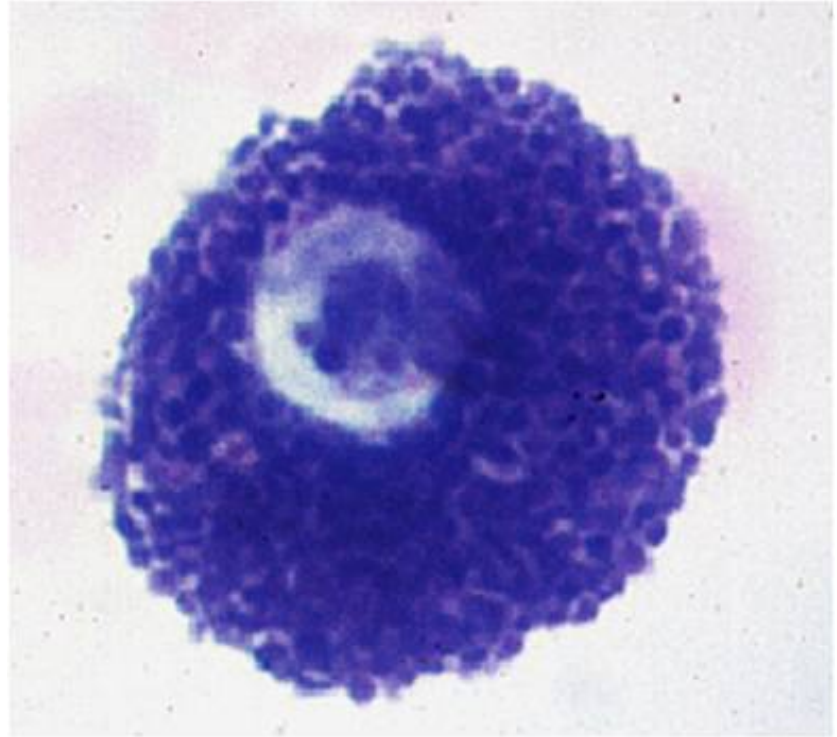

Mast cell