# Muscular Tissue

Practical Pictures



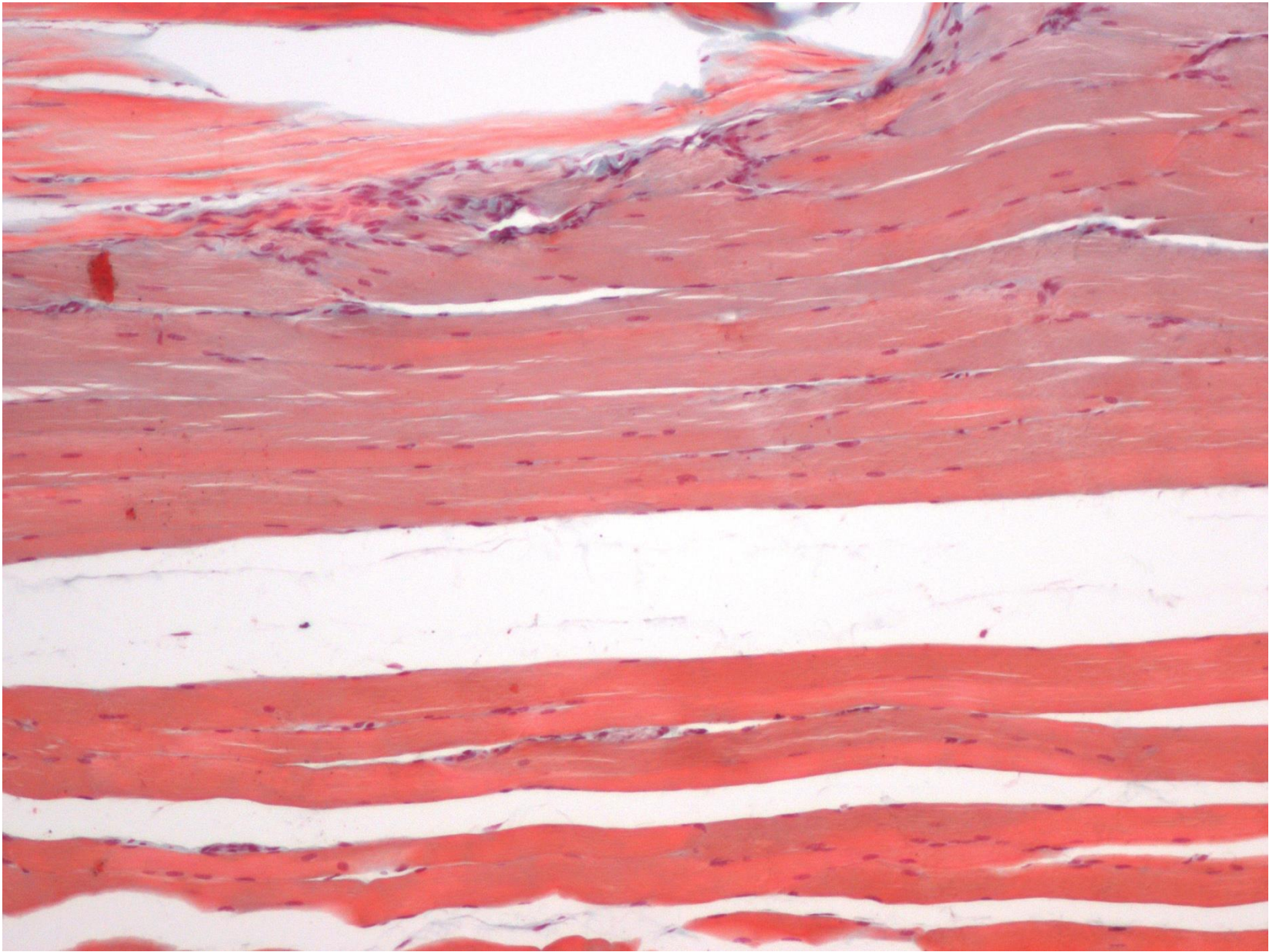

**Skeletal Muscle (LS)**



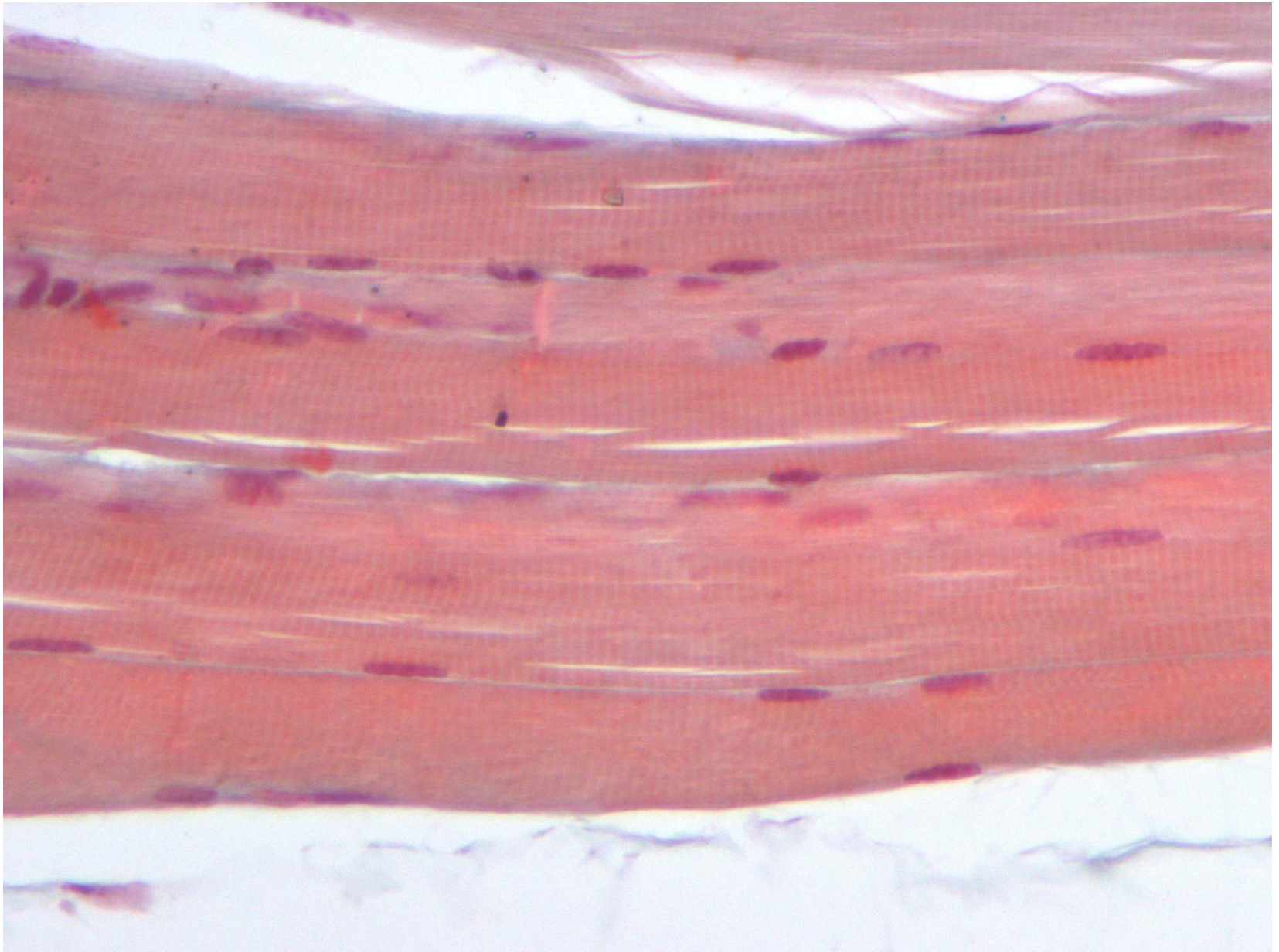

**Skeletal Muscle (LS)**



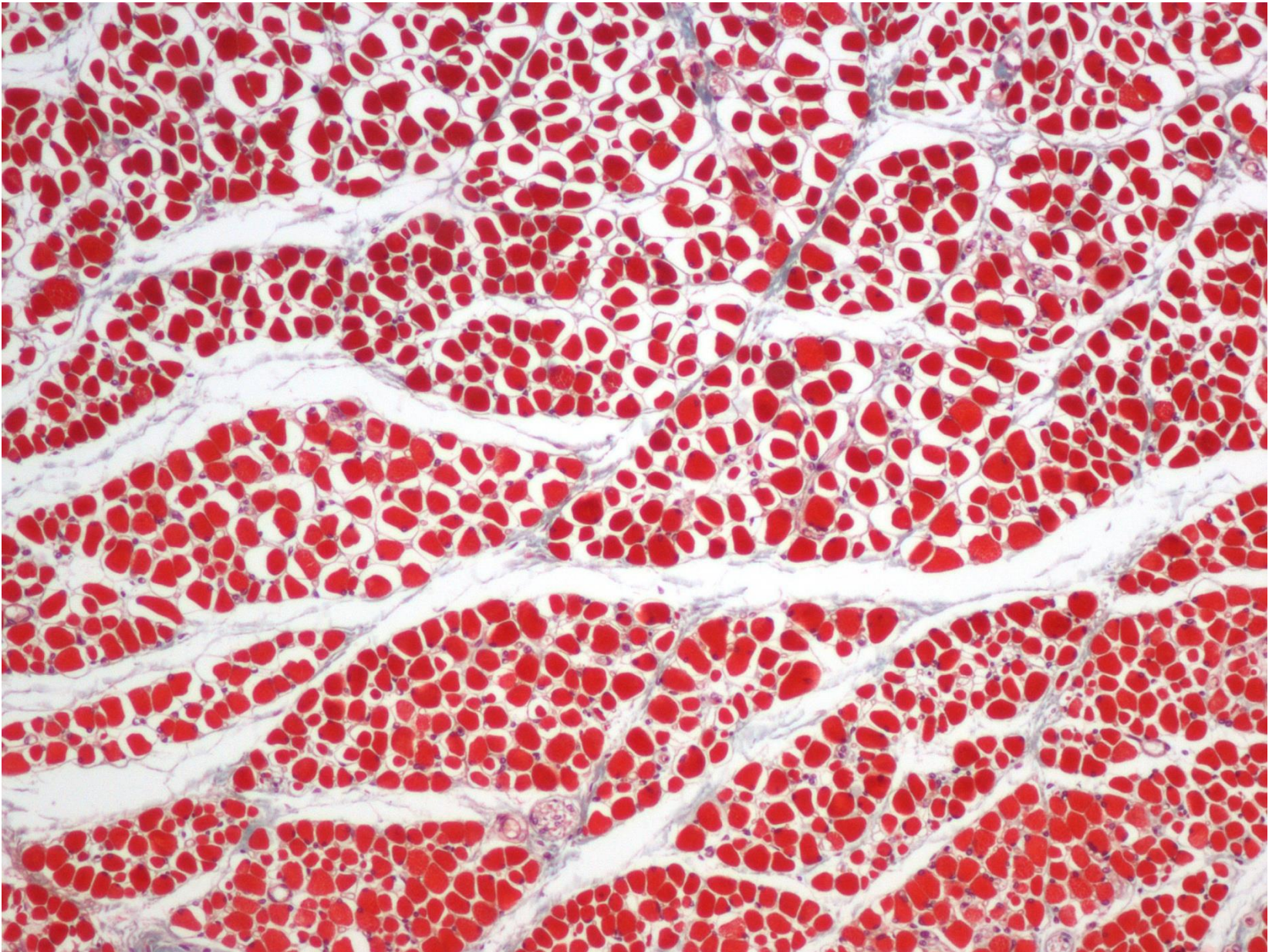

**Skeletal Muscle (TS)**



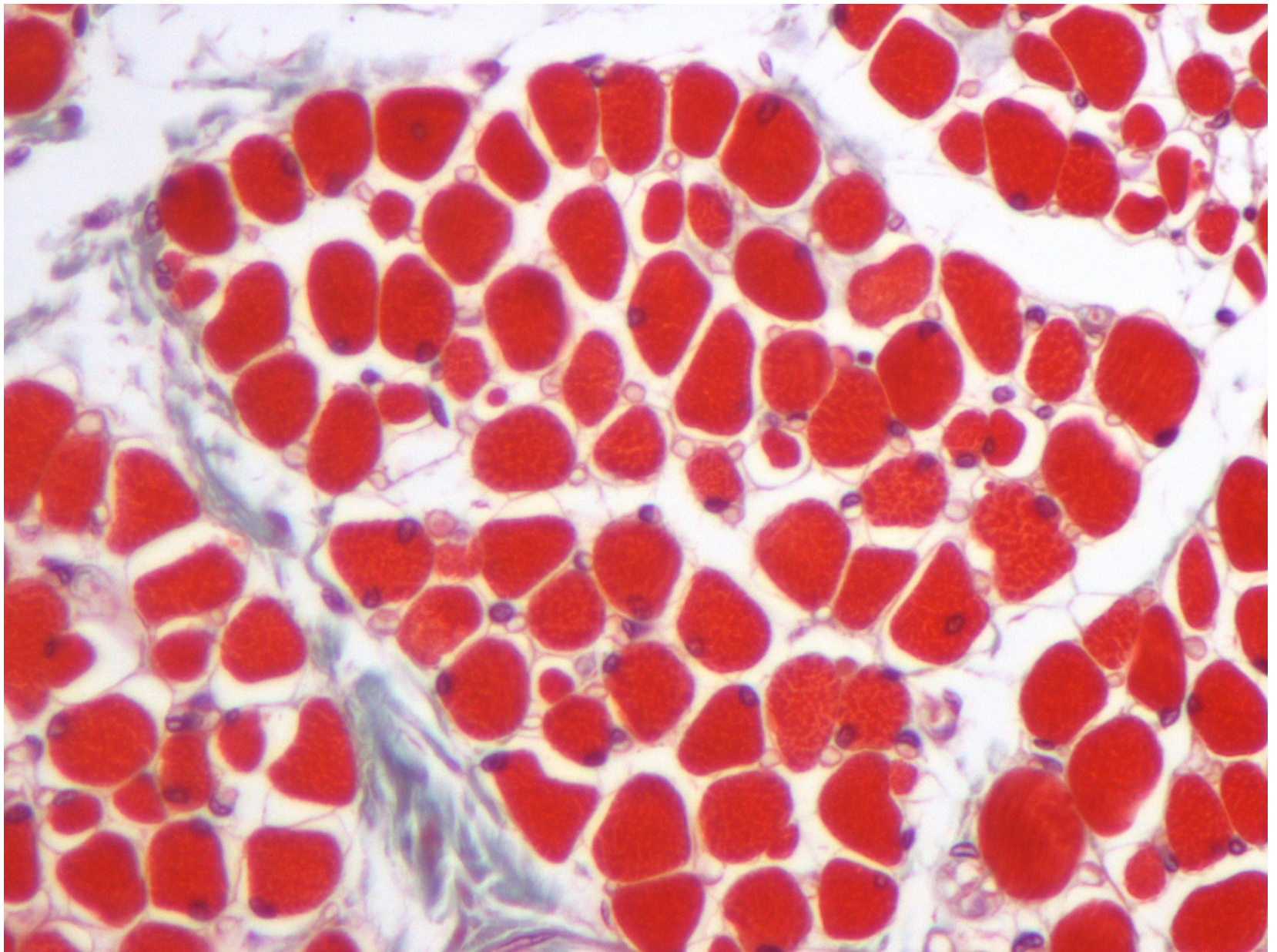

**Skeletal Muscle (TS)**



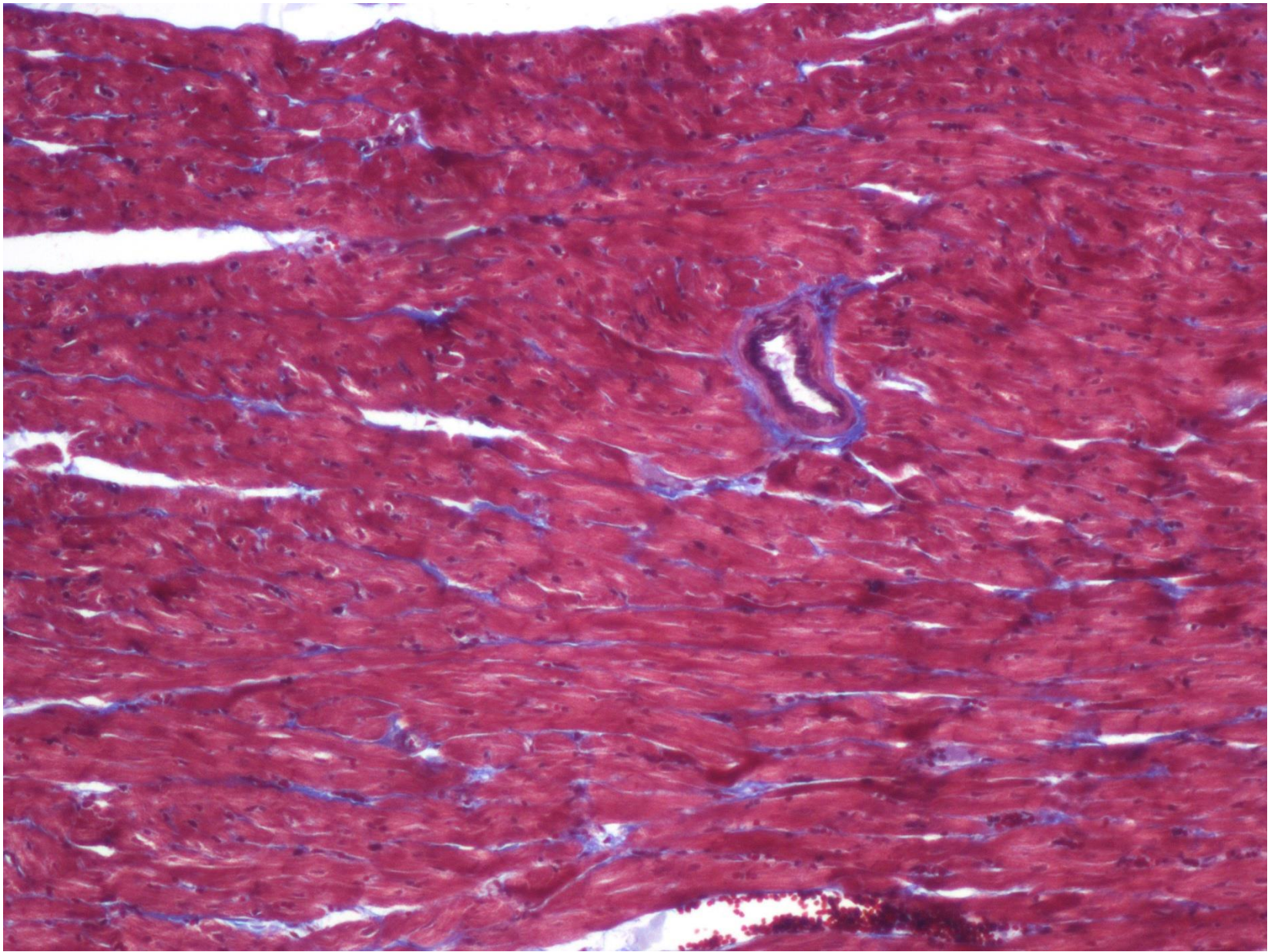

**Cardiac Muscle**

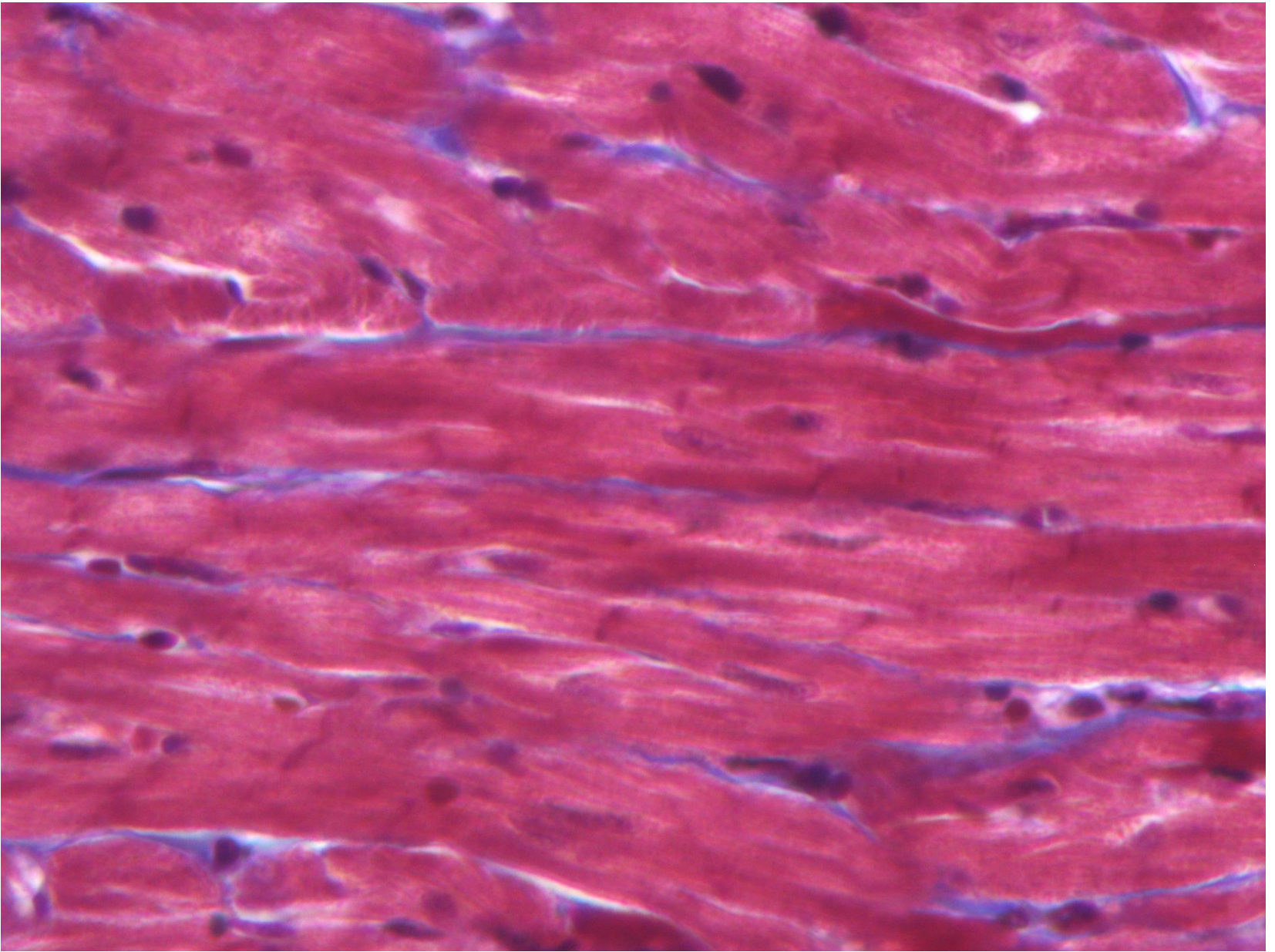

**Cardiac Muscle**



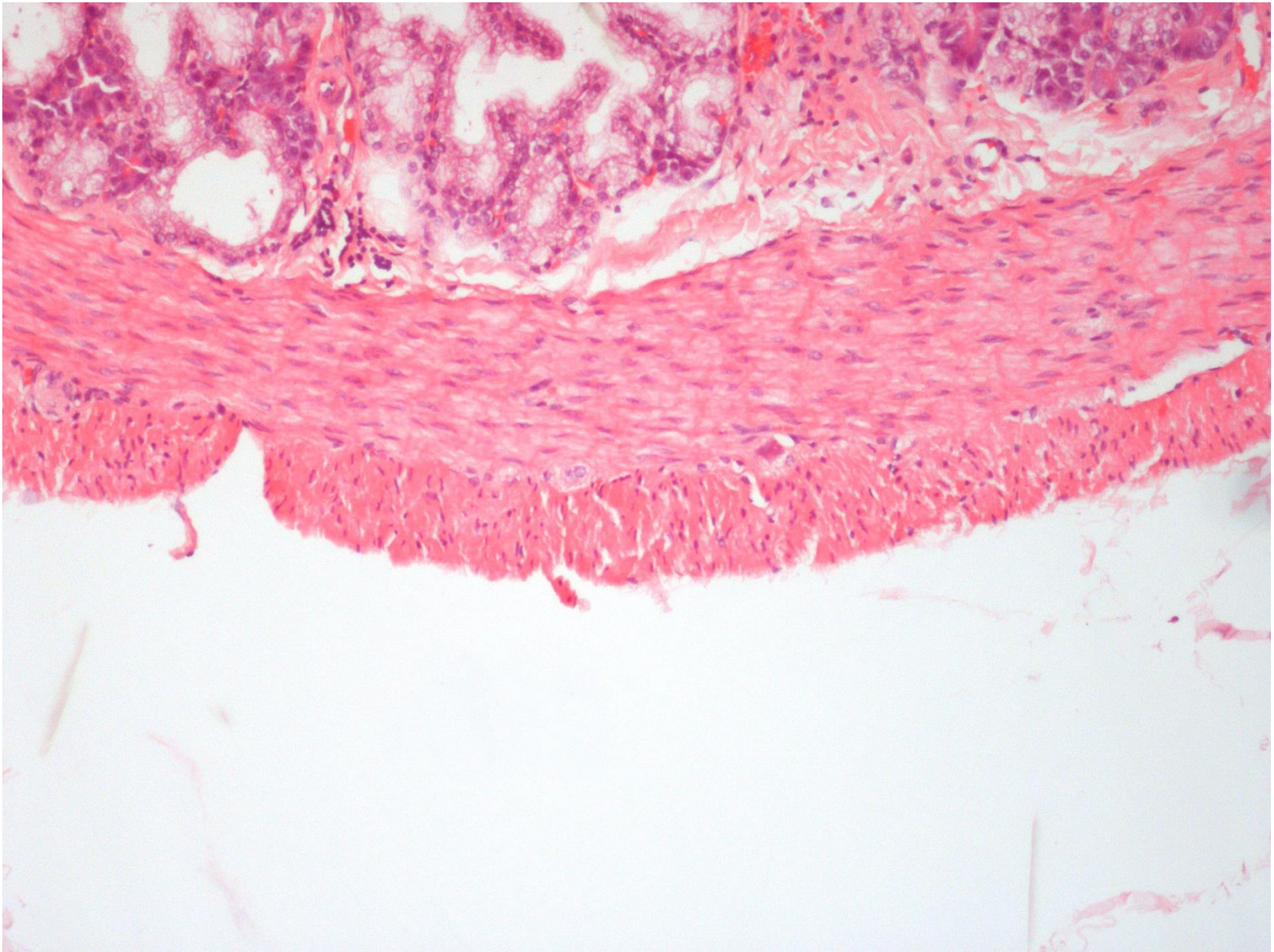

**Smooth Muscle (LS & TS)**





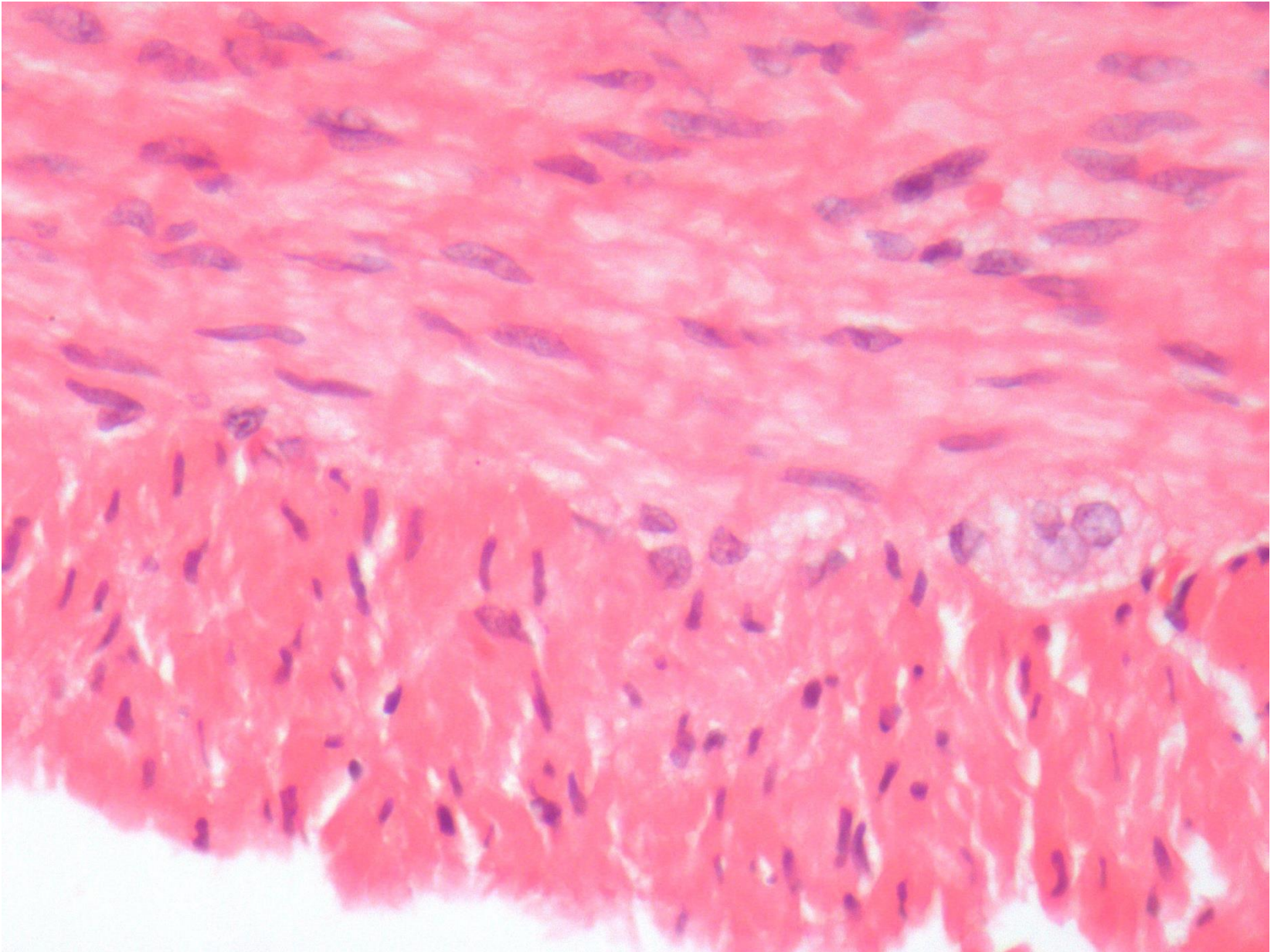

**Smooth Muscle (LS & TS)**