

RADIOLOGY ANATOMY OF UPPER LIMB

Practical (2)

Radiology

SHOULDER

X-RAY

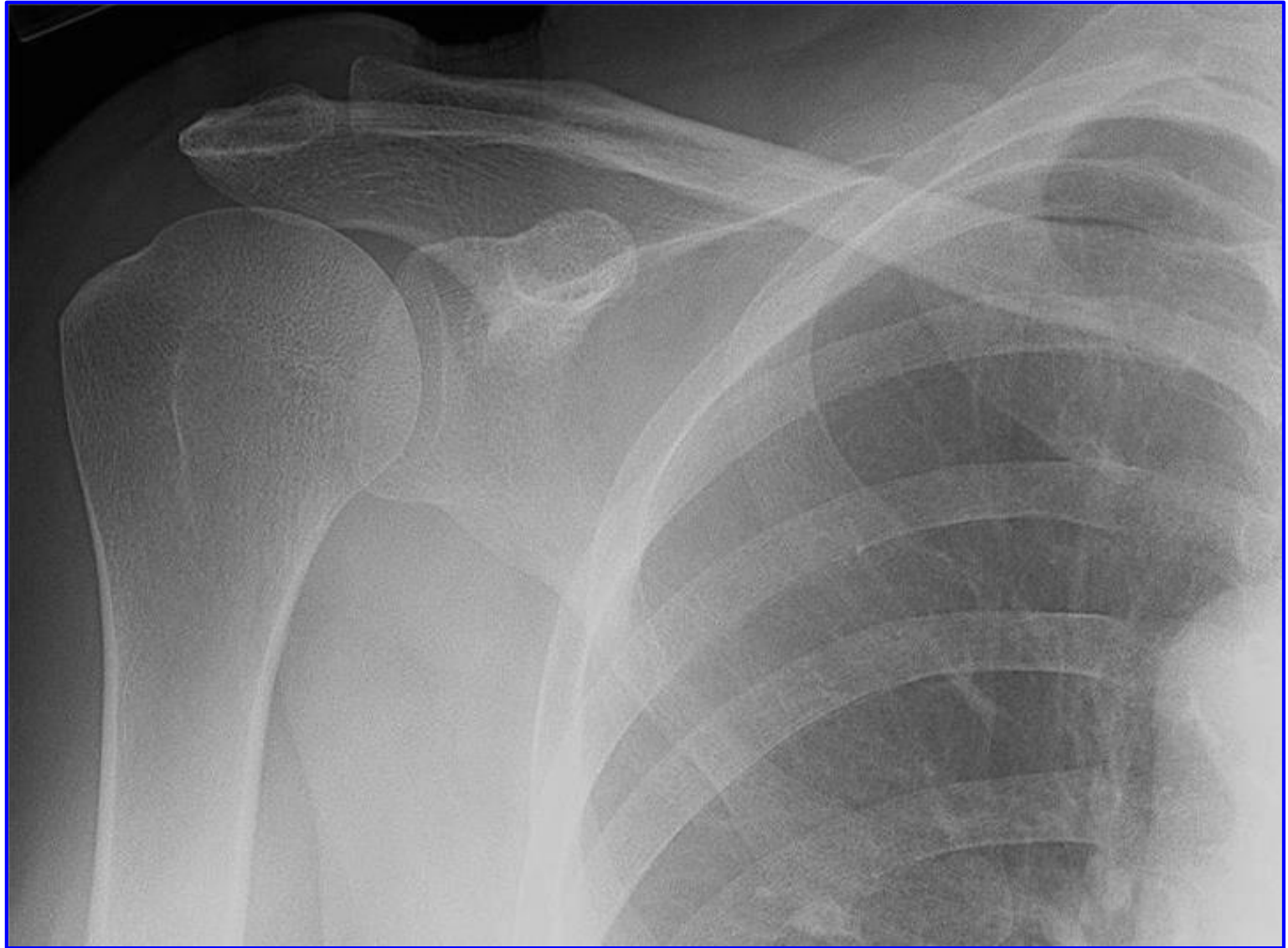

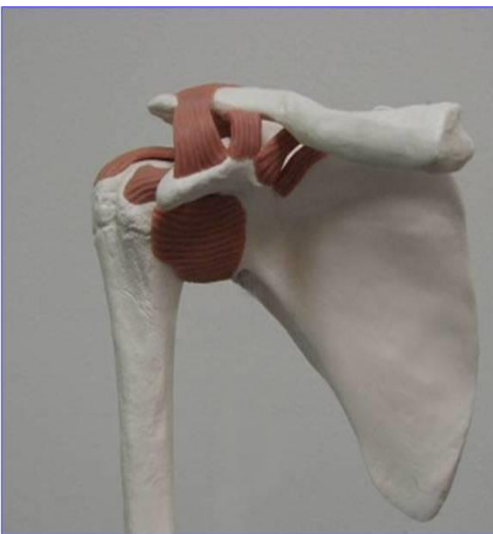

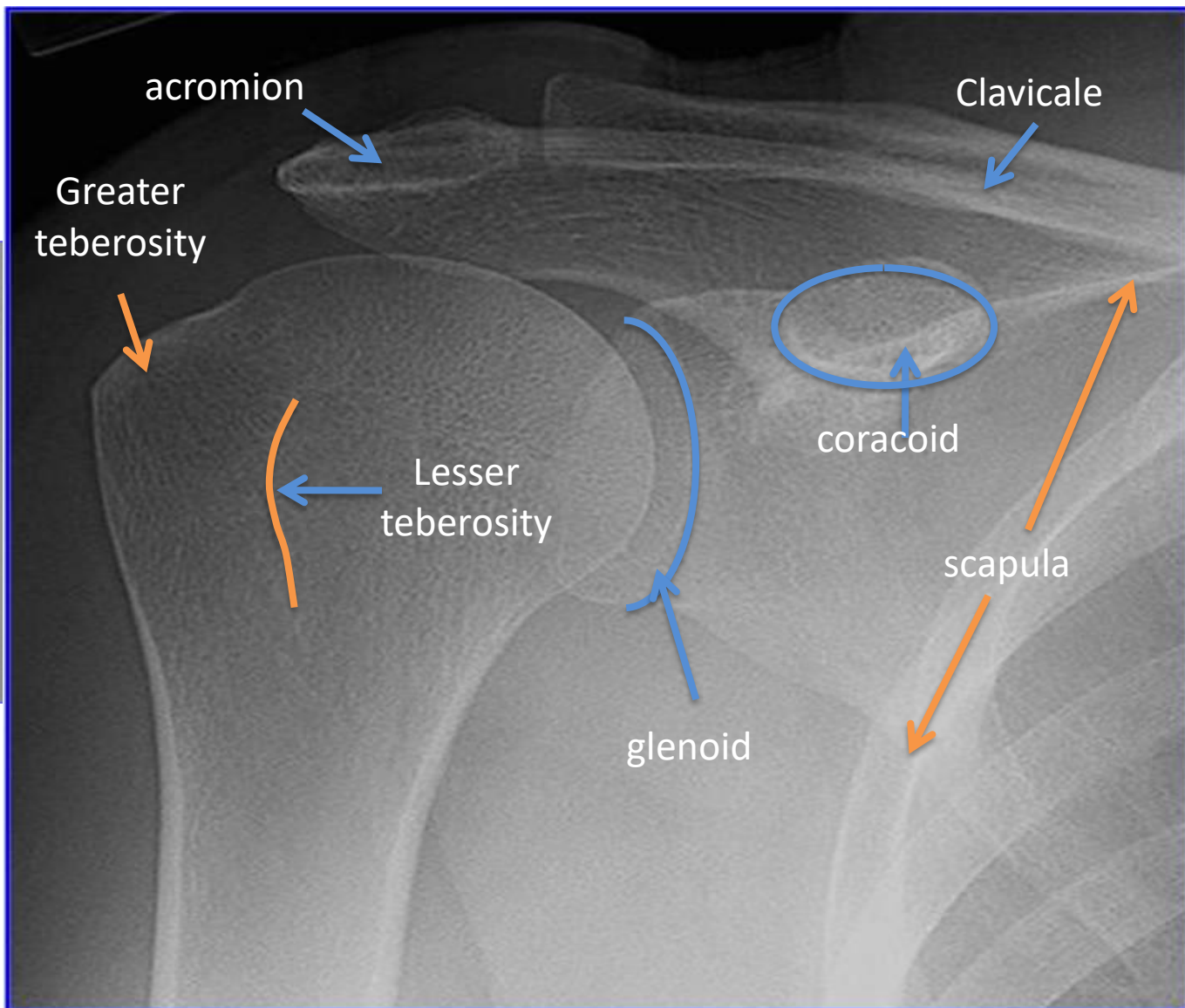

Y view



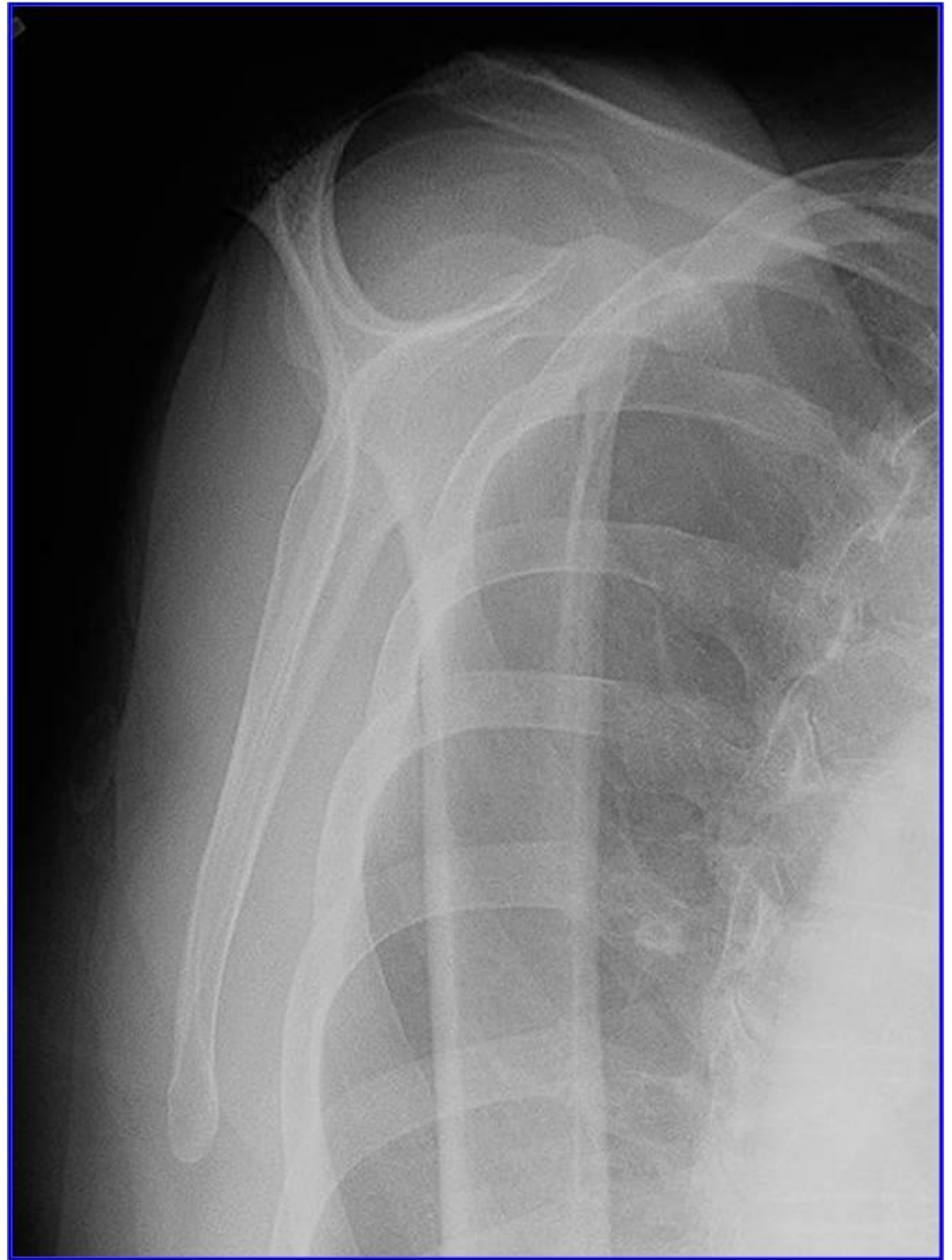

Y view



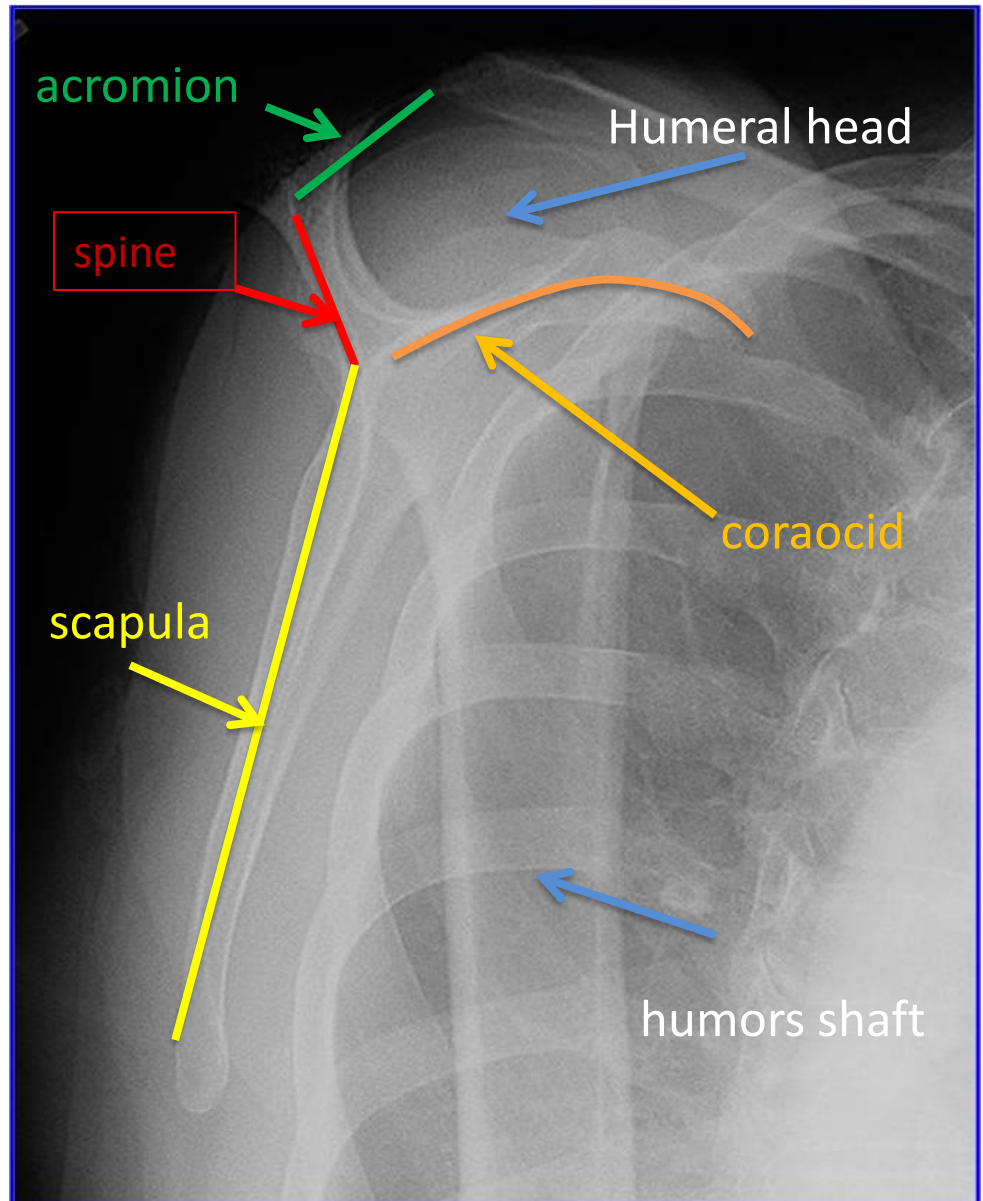

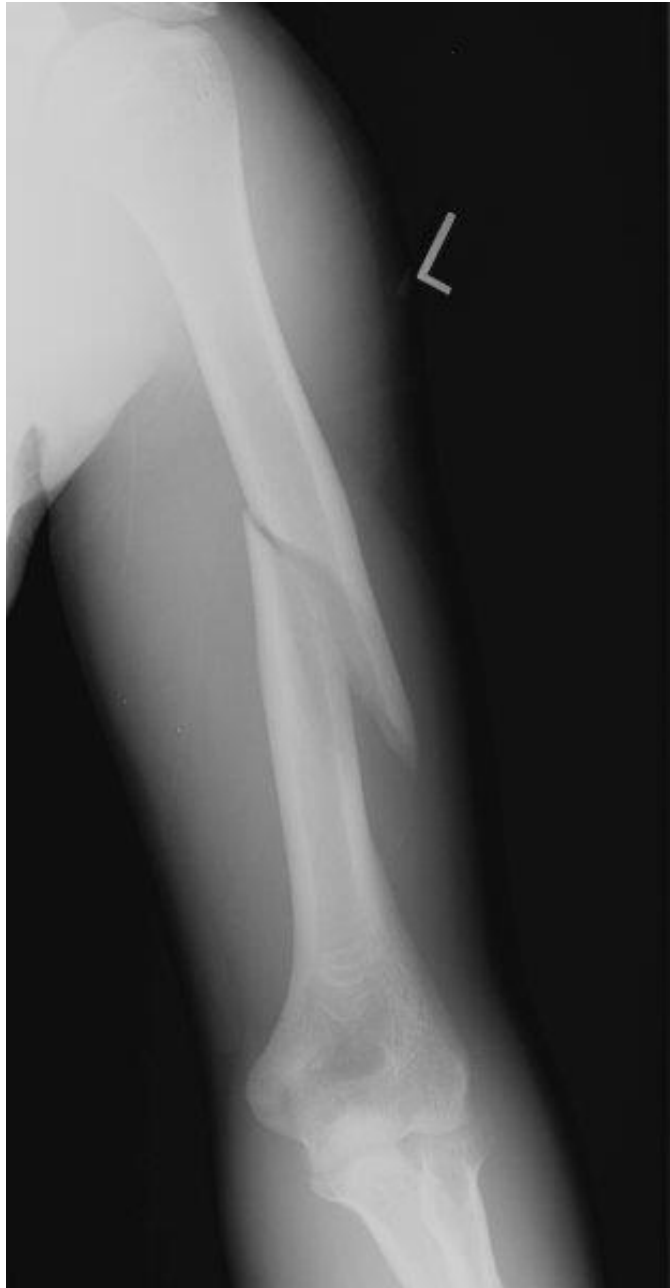

Humerus
fracture

MRI



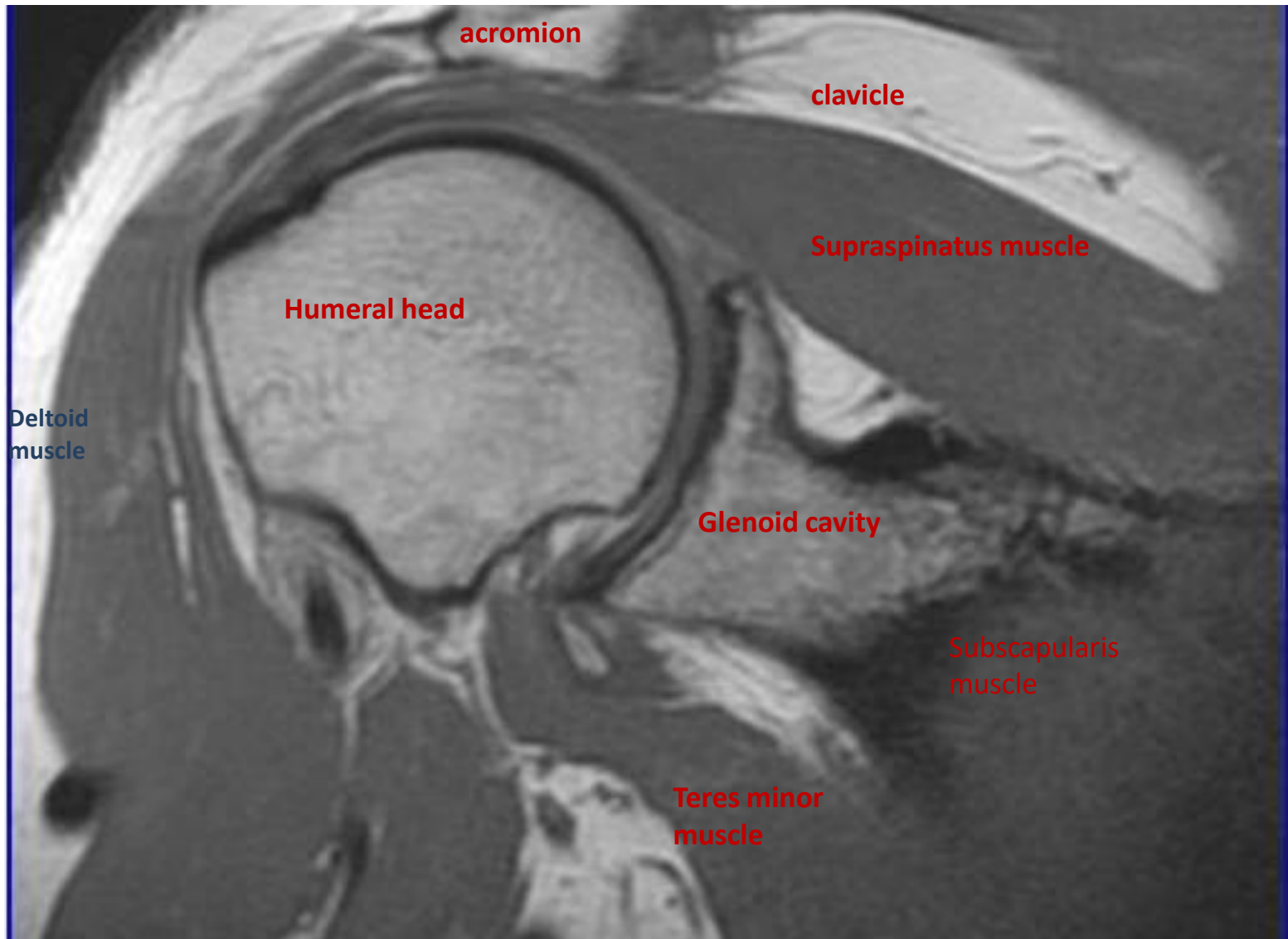

ARM MRI

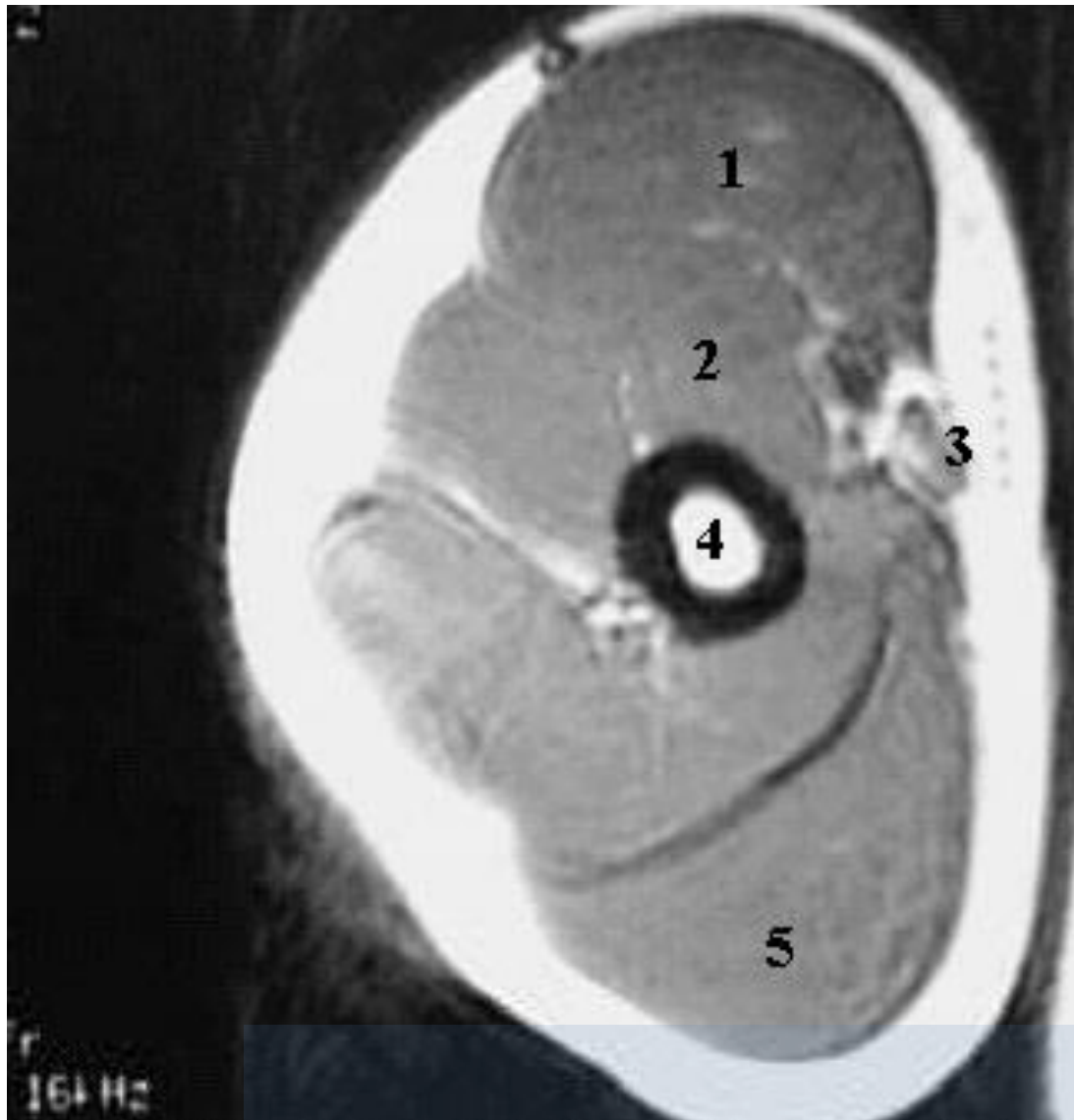

- 1-Biceps Muscle.
- 2-Brachialis Muscle.
- 3-Brachial Artery.
- 4-Humerus.
- 5-Triceps Muscle

ELBOW

X RAY









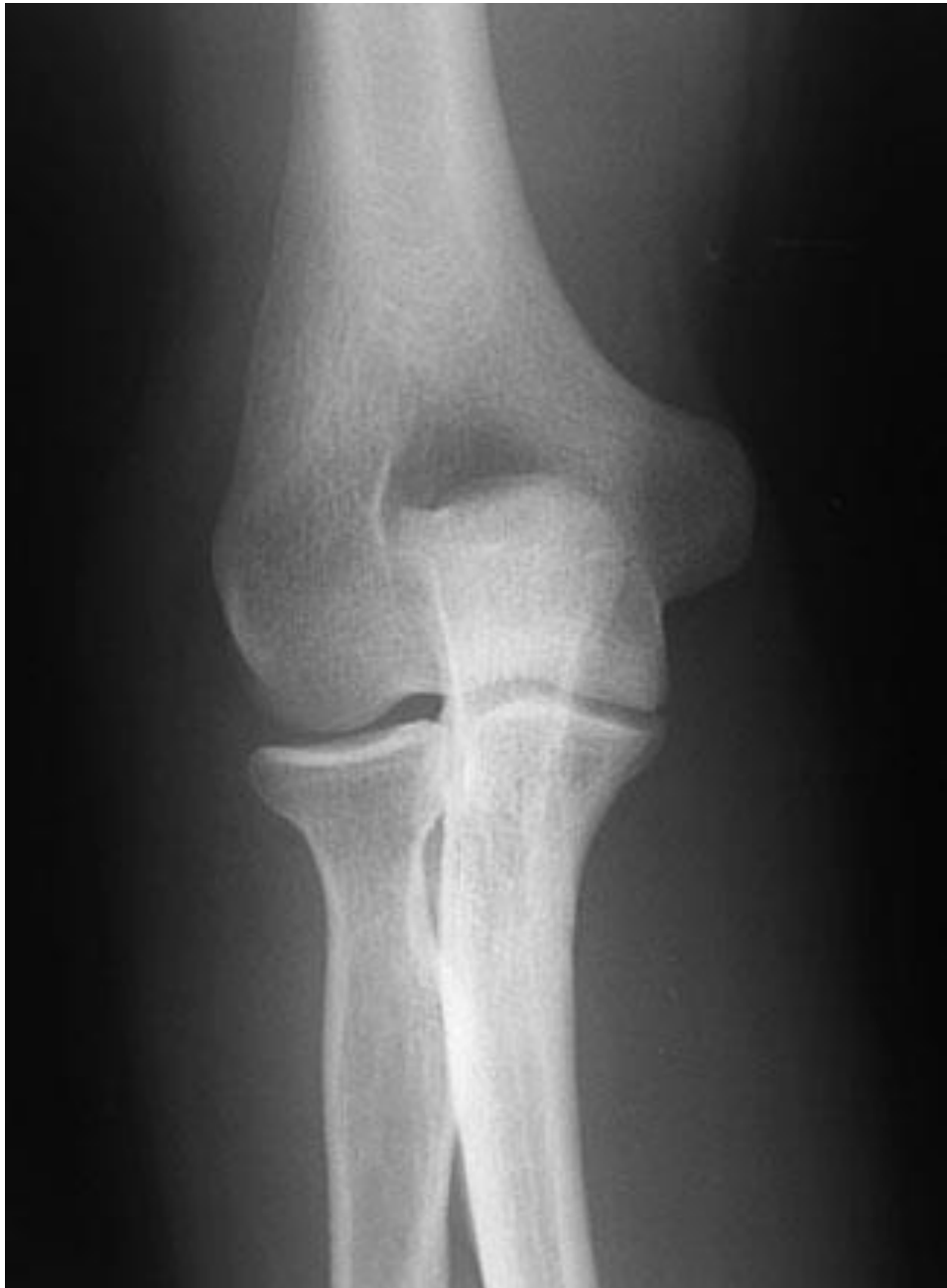

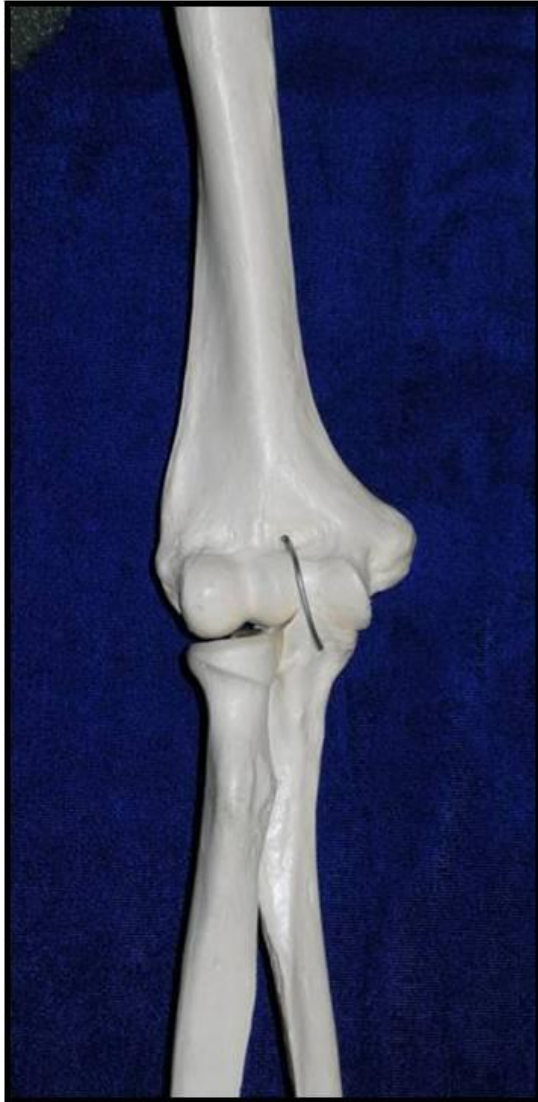

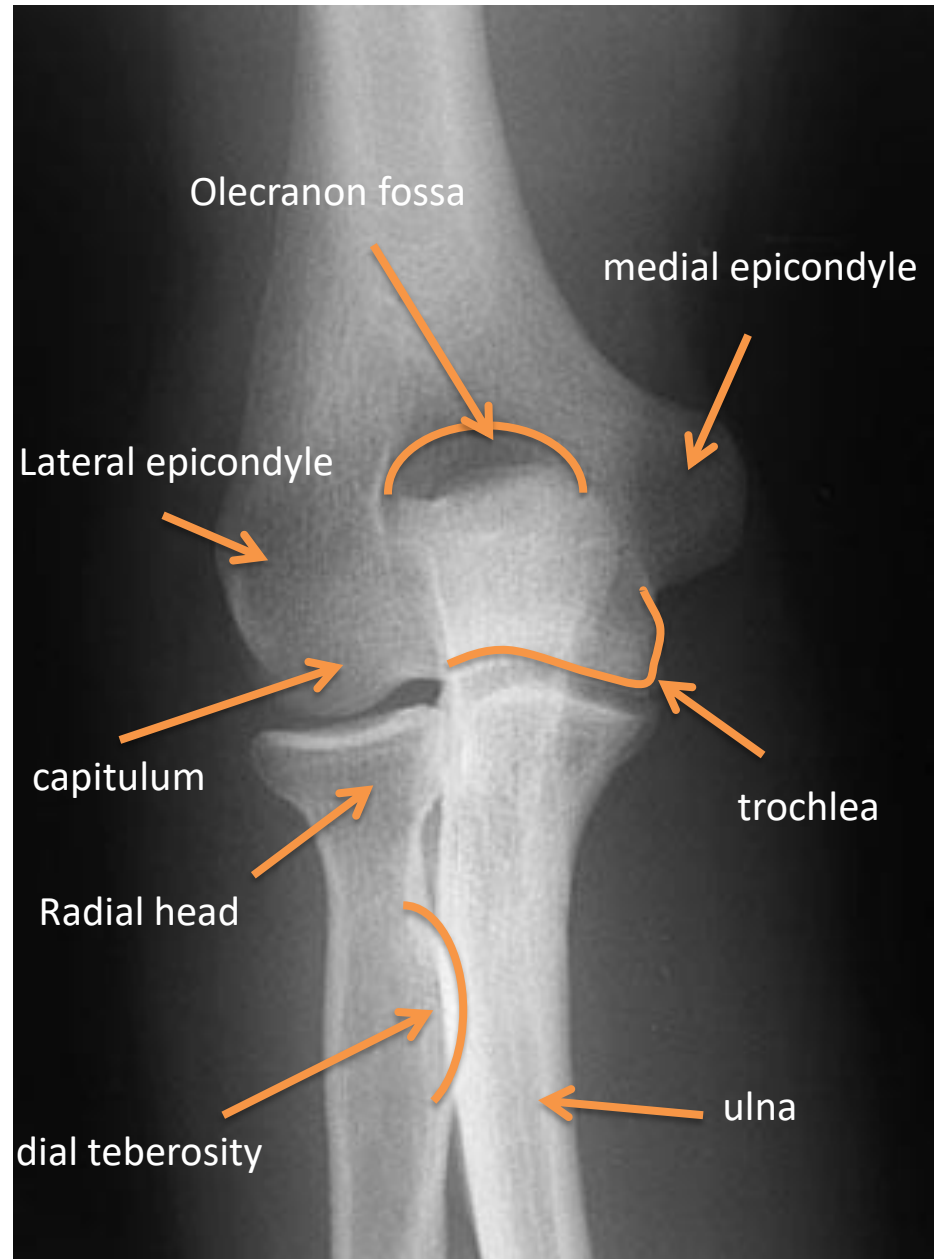

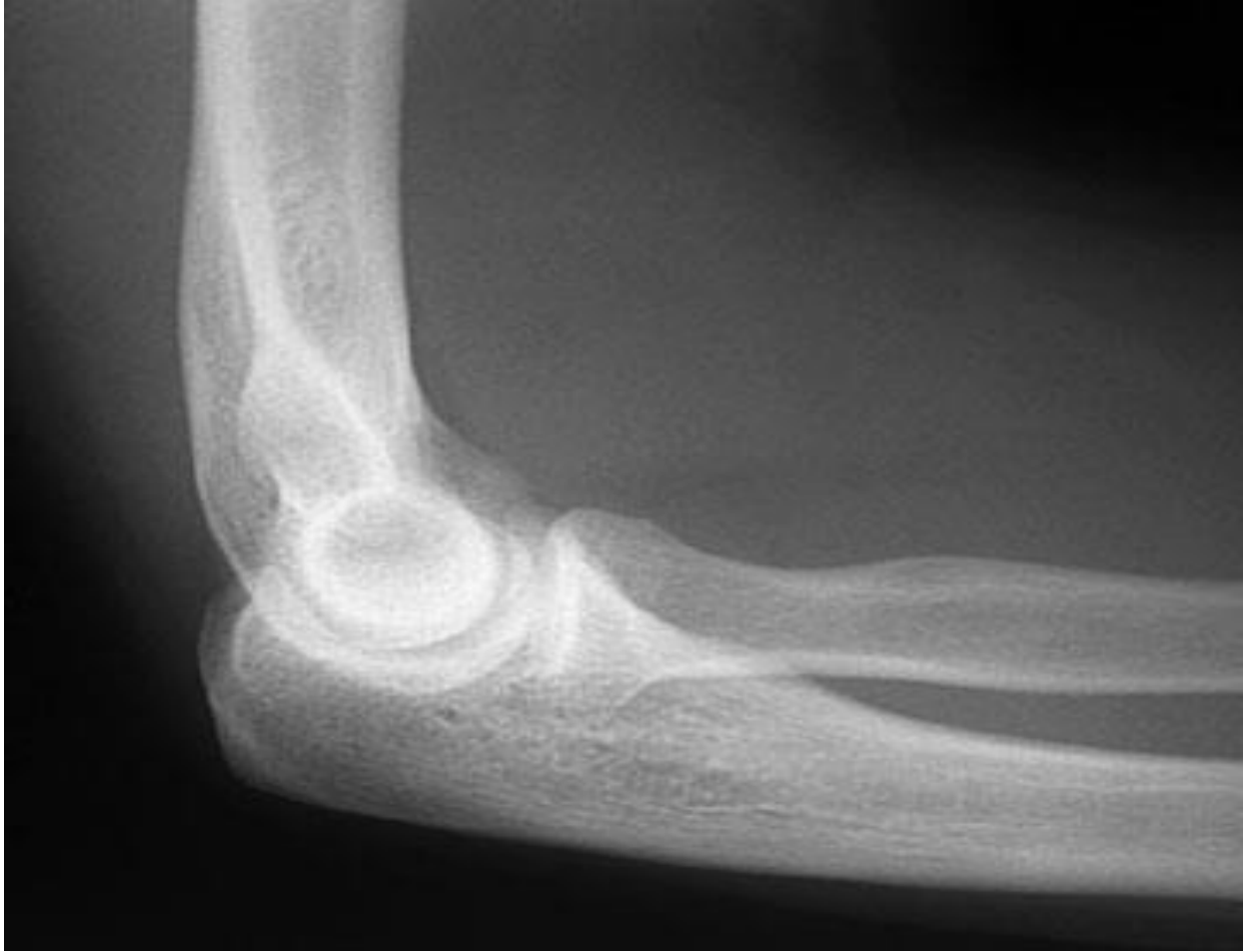

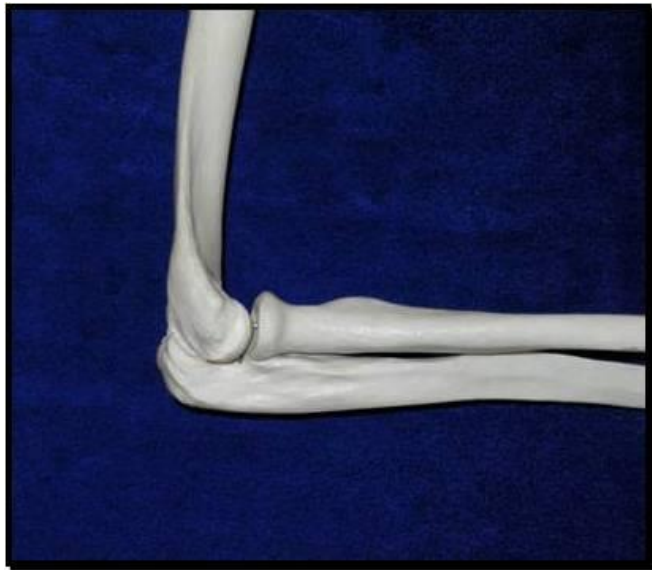

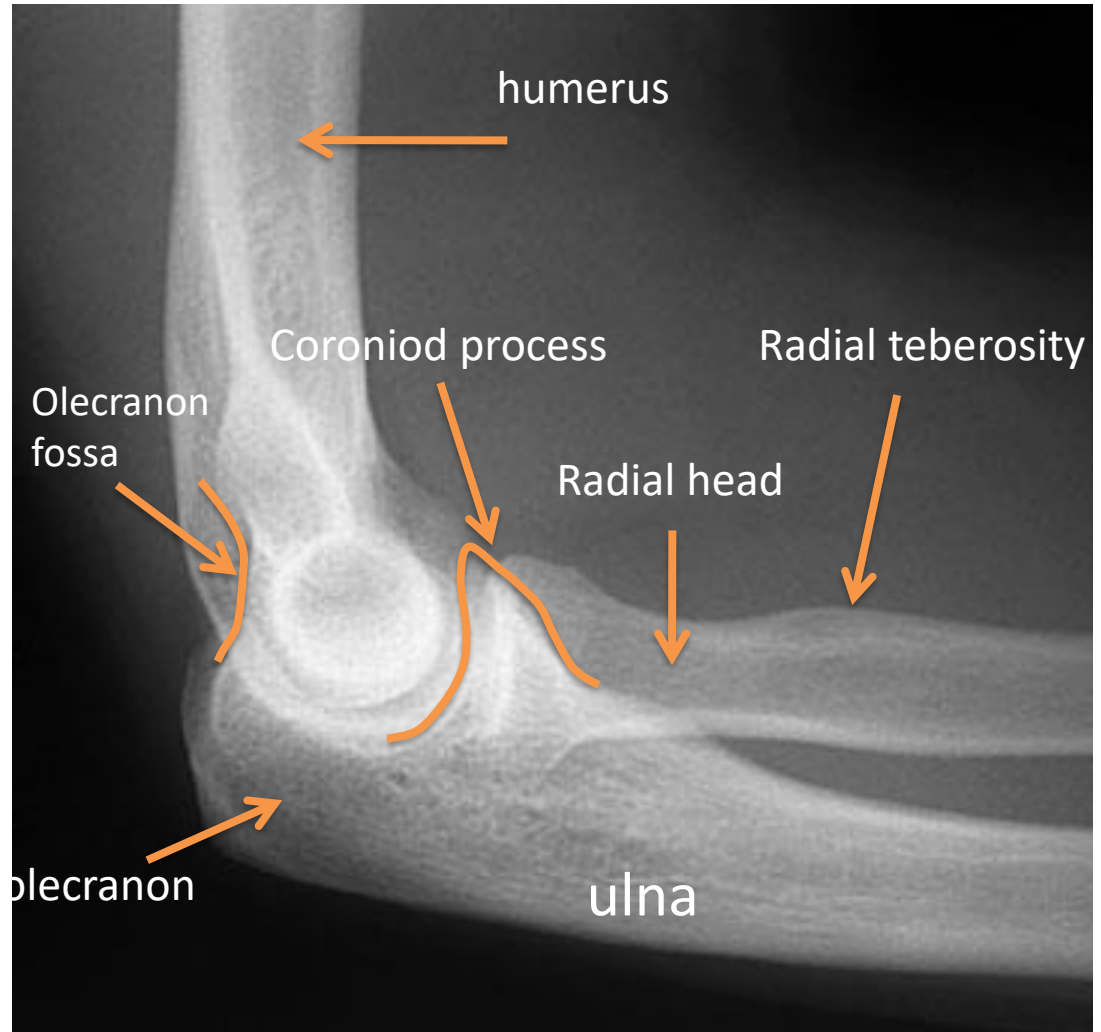

CHILD



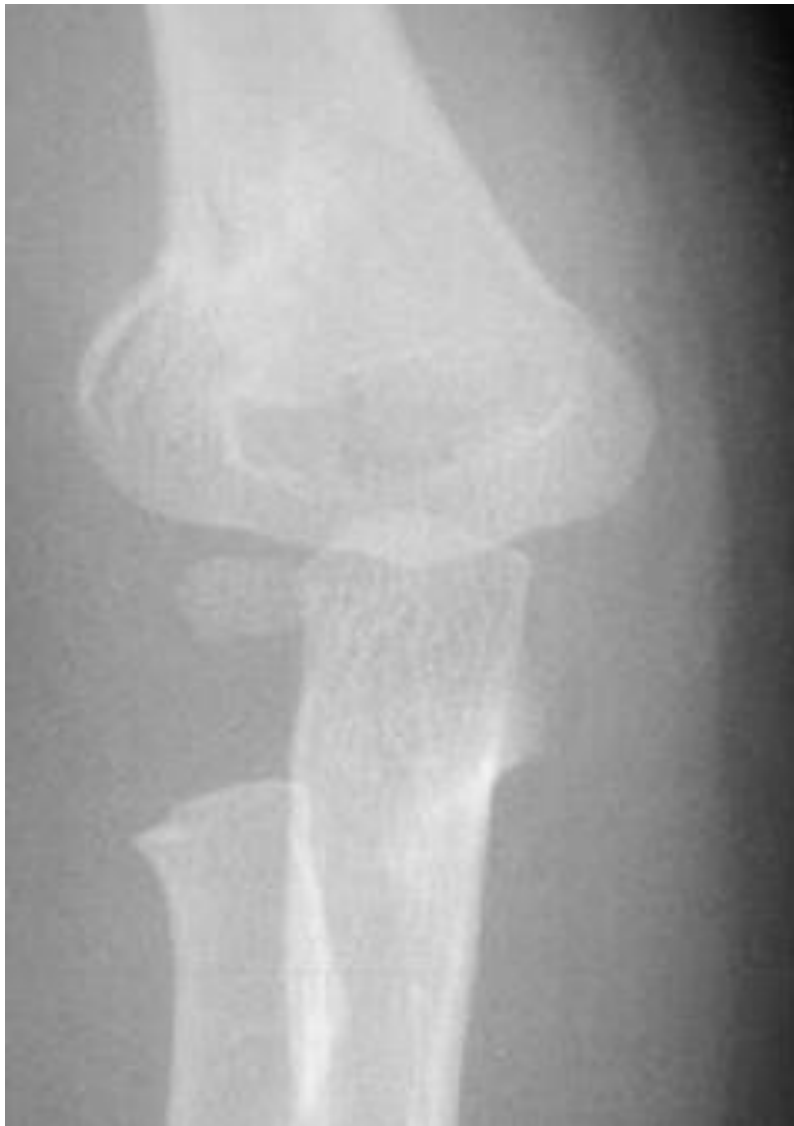

ADULT



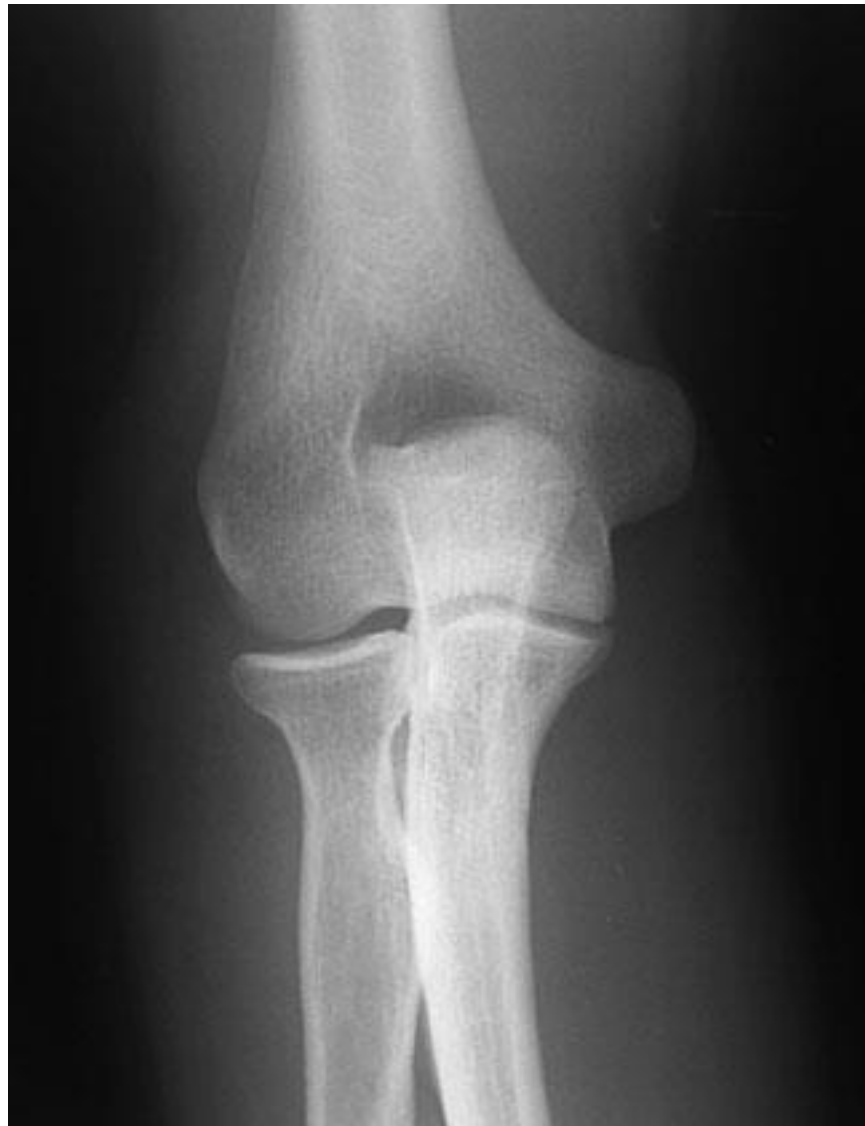

HAND

X RAY





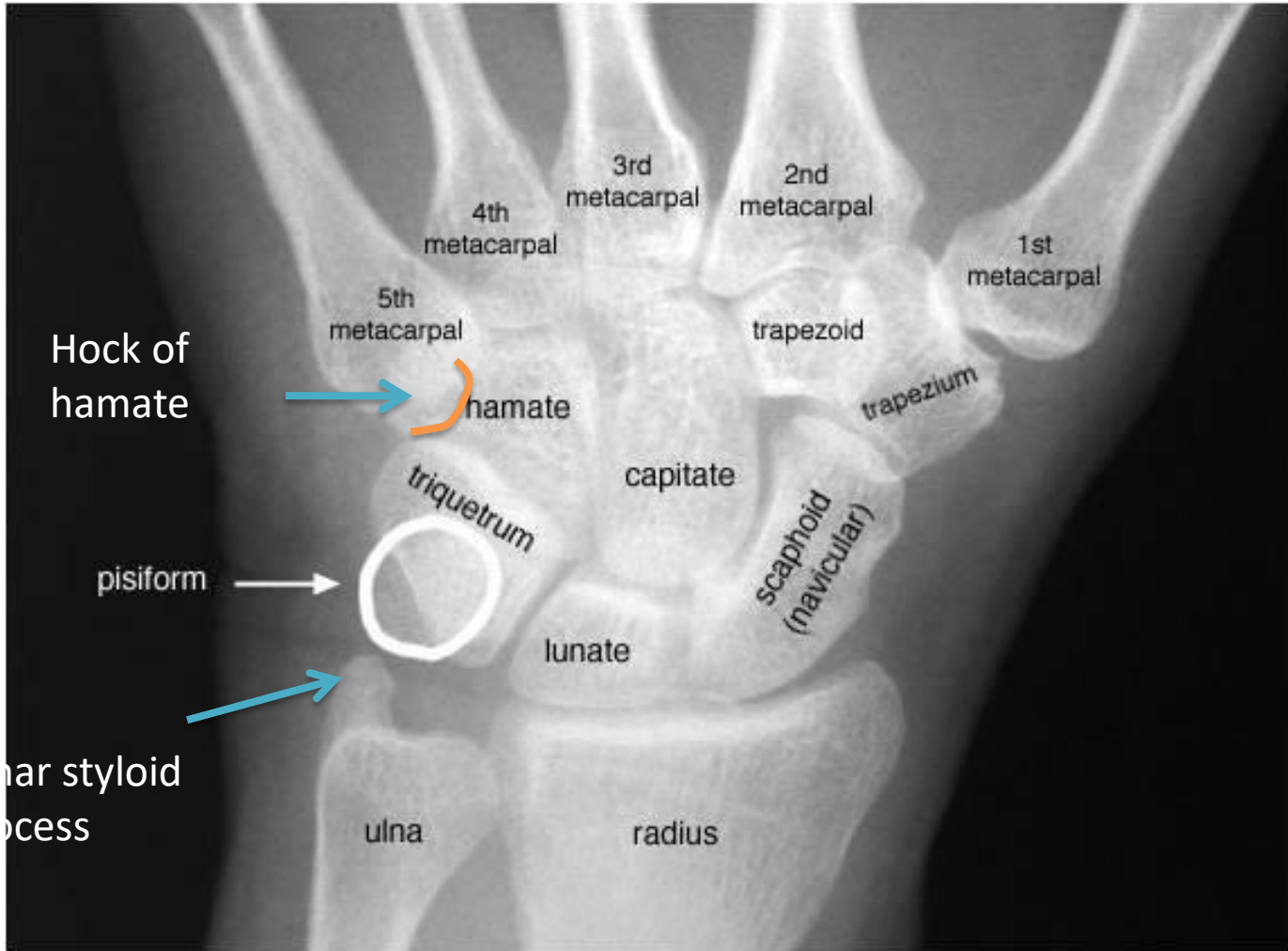

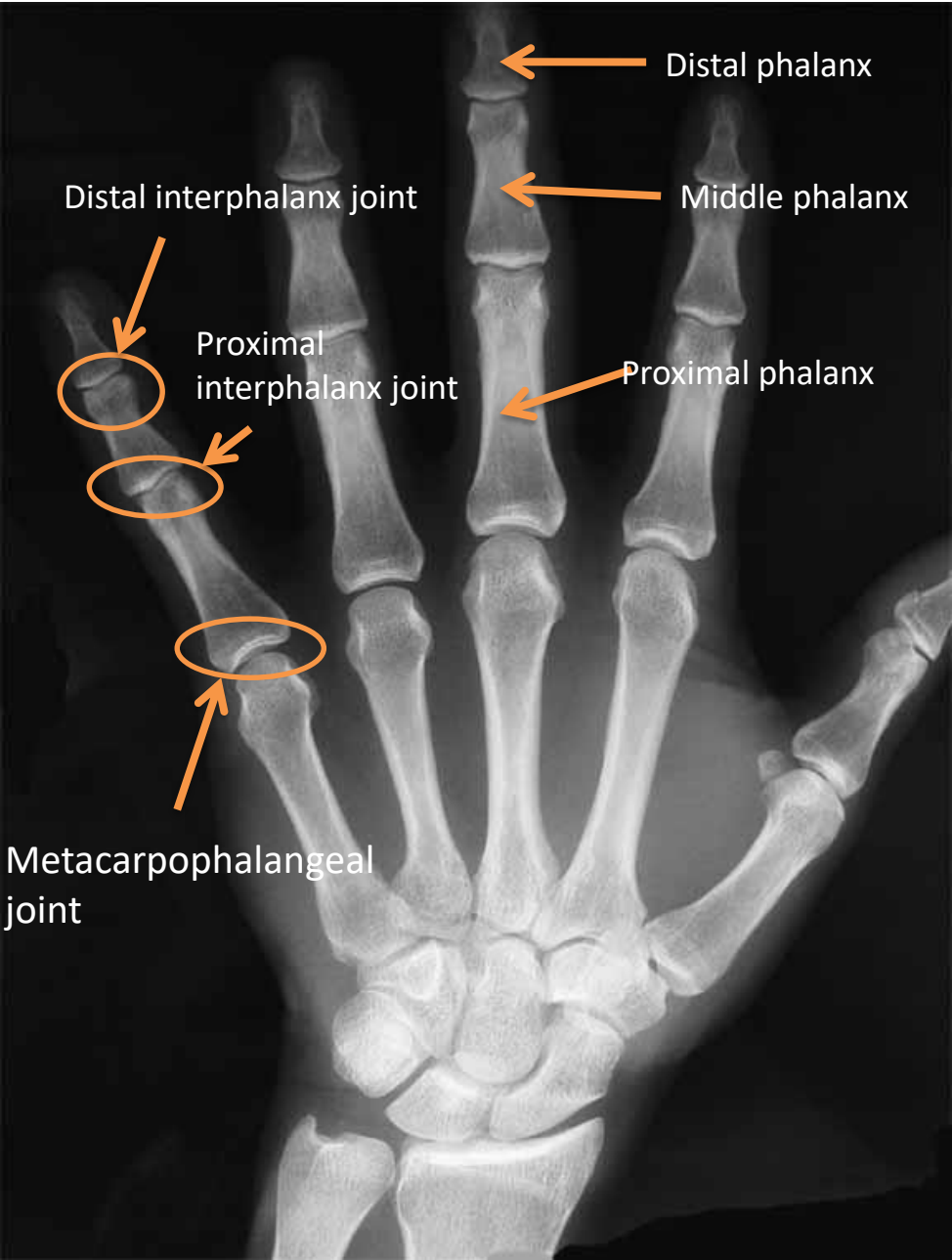

CHILD



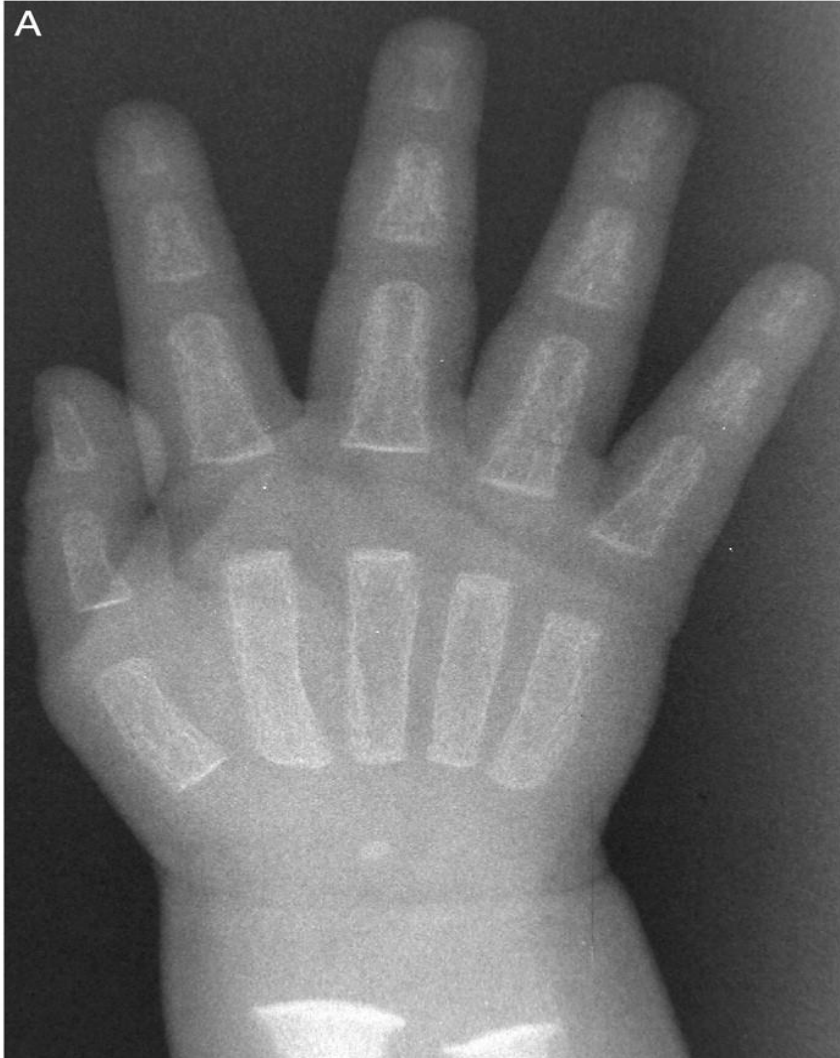

ADULT

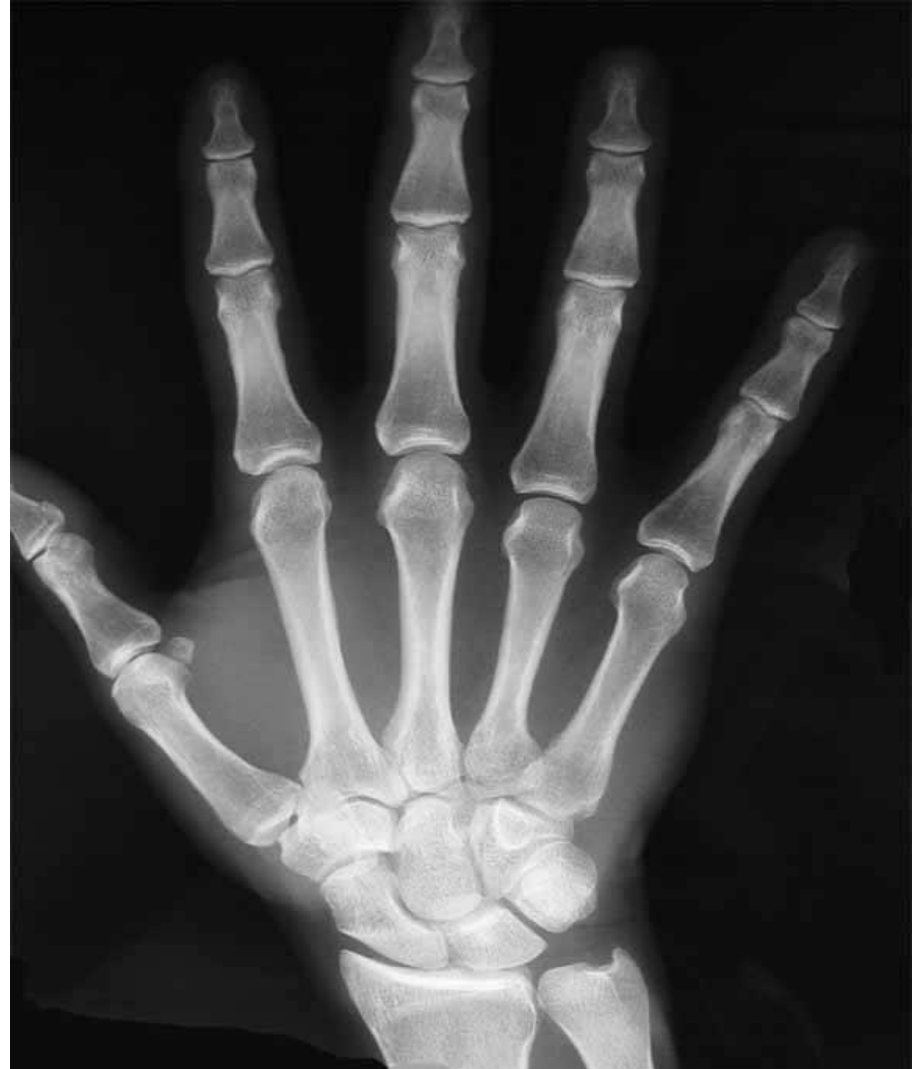

MRI

ECRL ECRB EPL ED EDM EU

EPB

APL





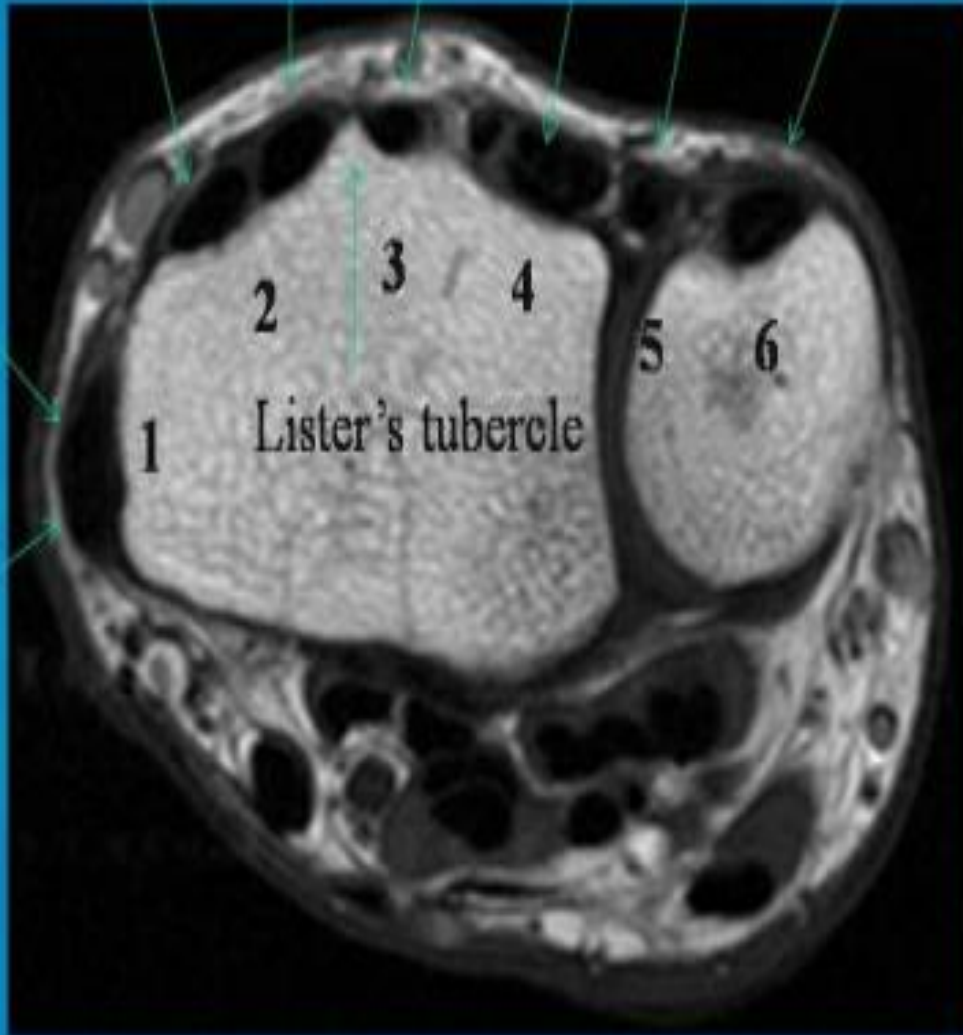

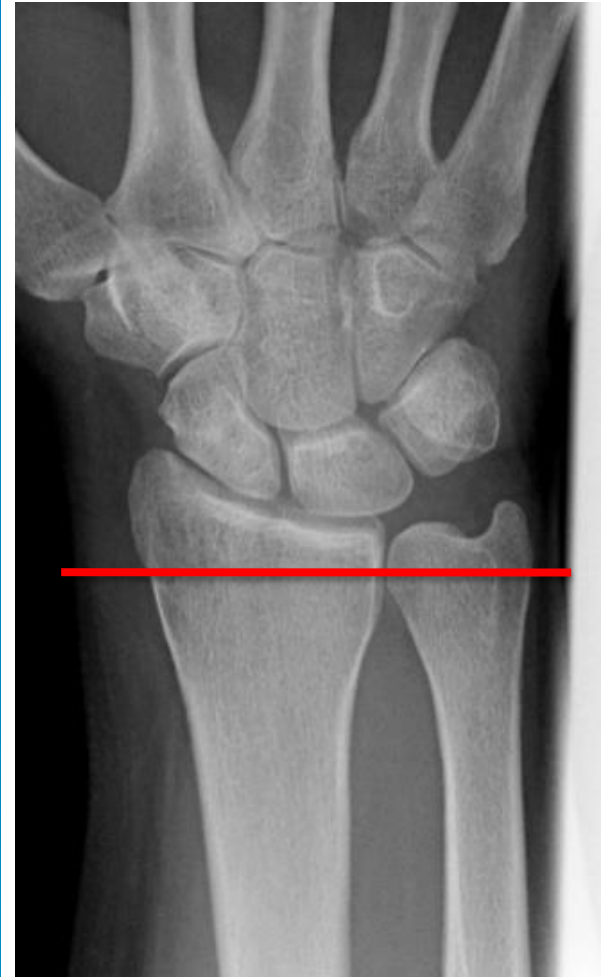

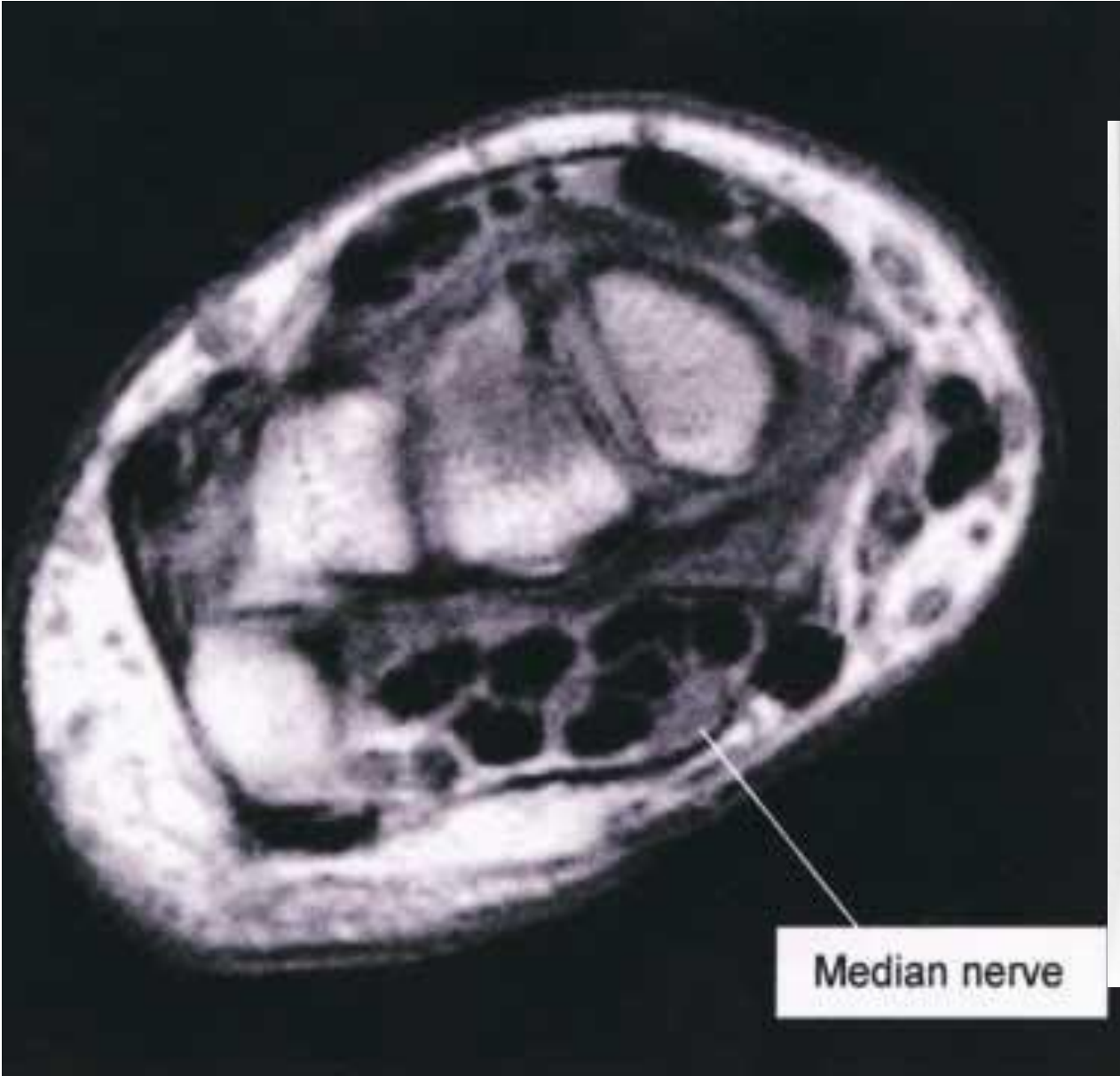

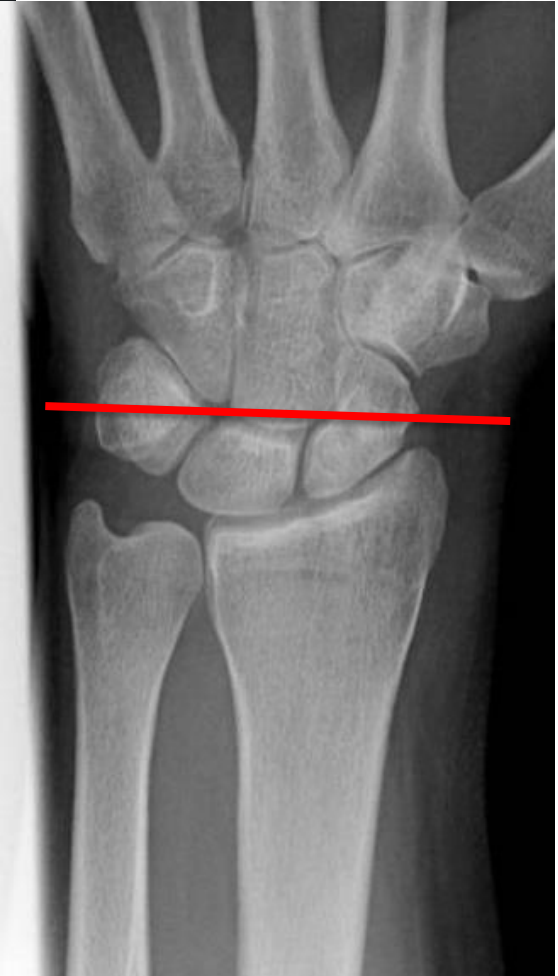

UPPER LIMB VESSELS



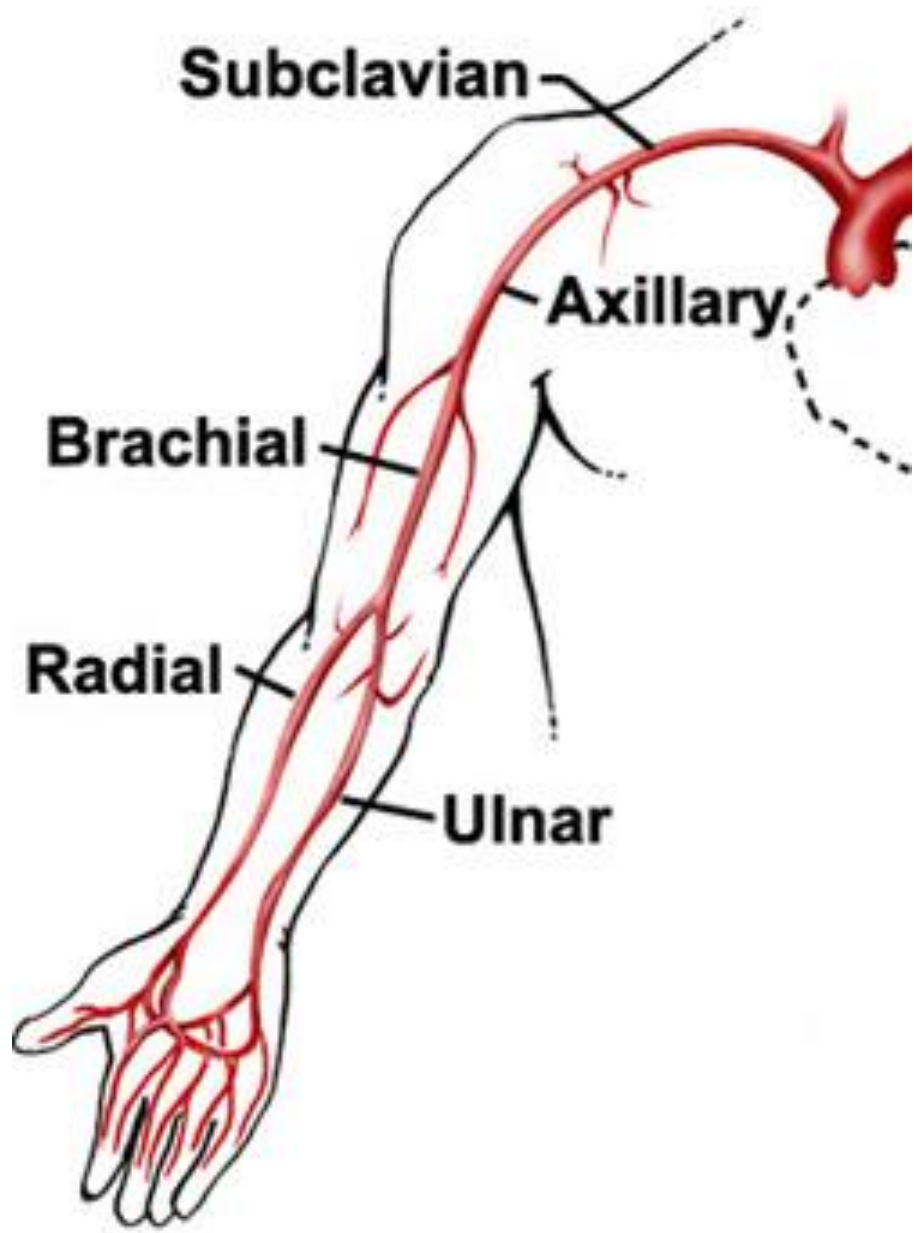

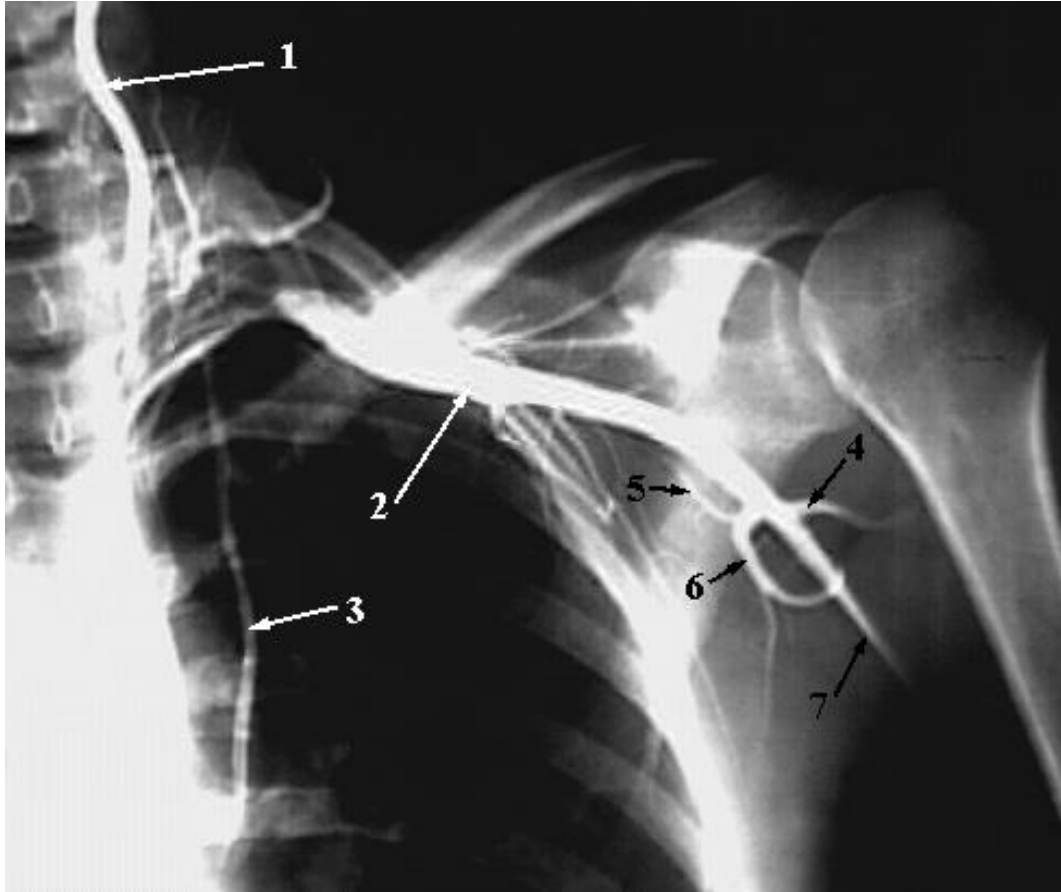

- 1-Vertebral Artery.
- 2-Axillary Artery.
- 3-Internal Thoracic Artery.
- 4-Posterior Humeral Circumflex Artery.
- 5-Circumflex Scapular Artery.
- 6-Subscapular Artery
- 7-brachial artery

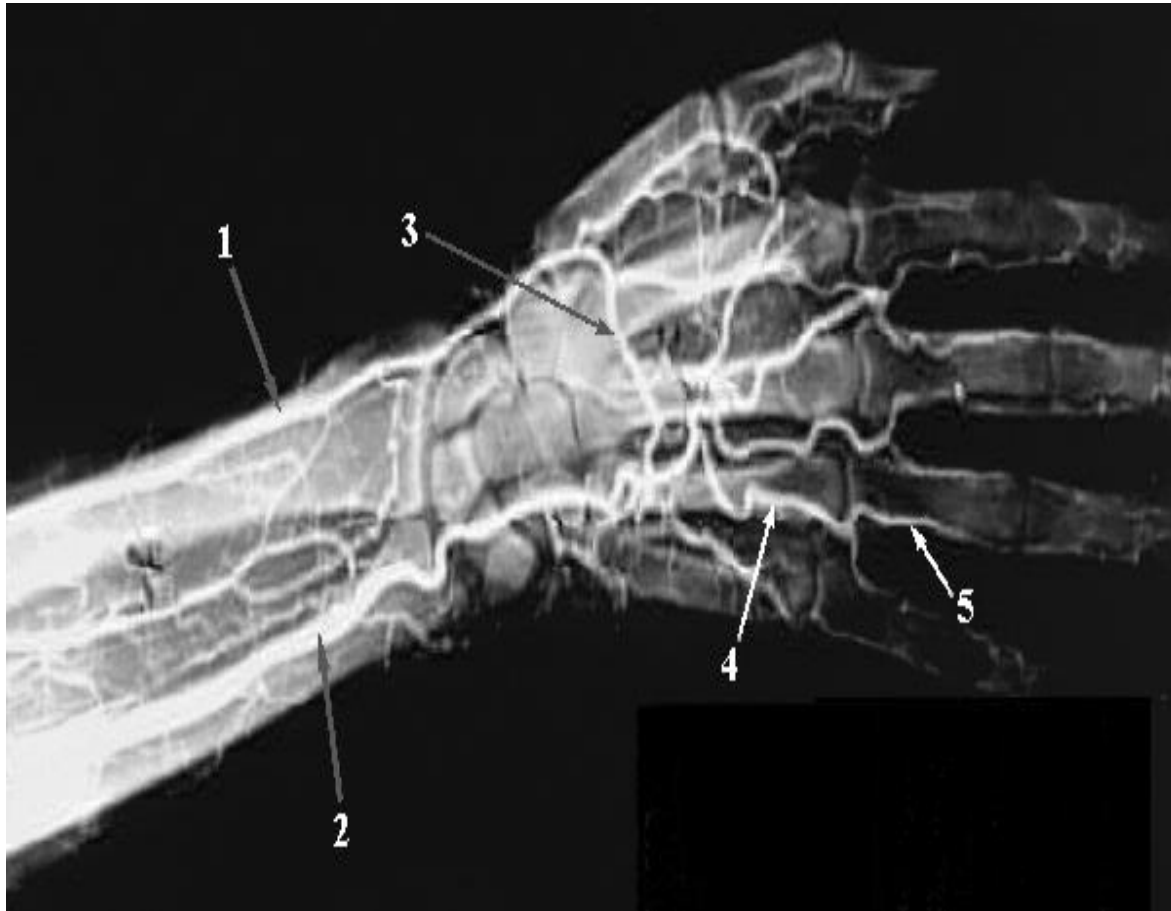

- 1-Radial Artery.
- 2-Ulnar Artery.
- 3-Deep Palmar Arch.
- 4-Common Palmar Digital Artery.
- 5-Proper Palmar Digital Artery

RT. UPPER EXTREMITY ANGIOGRAM



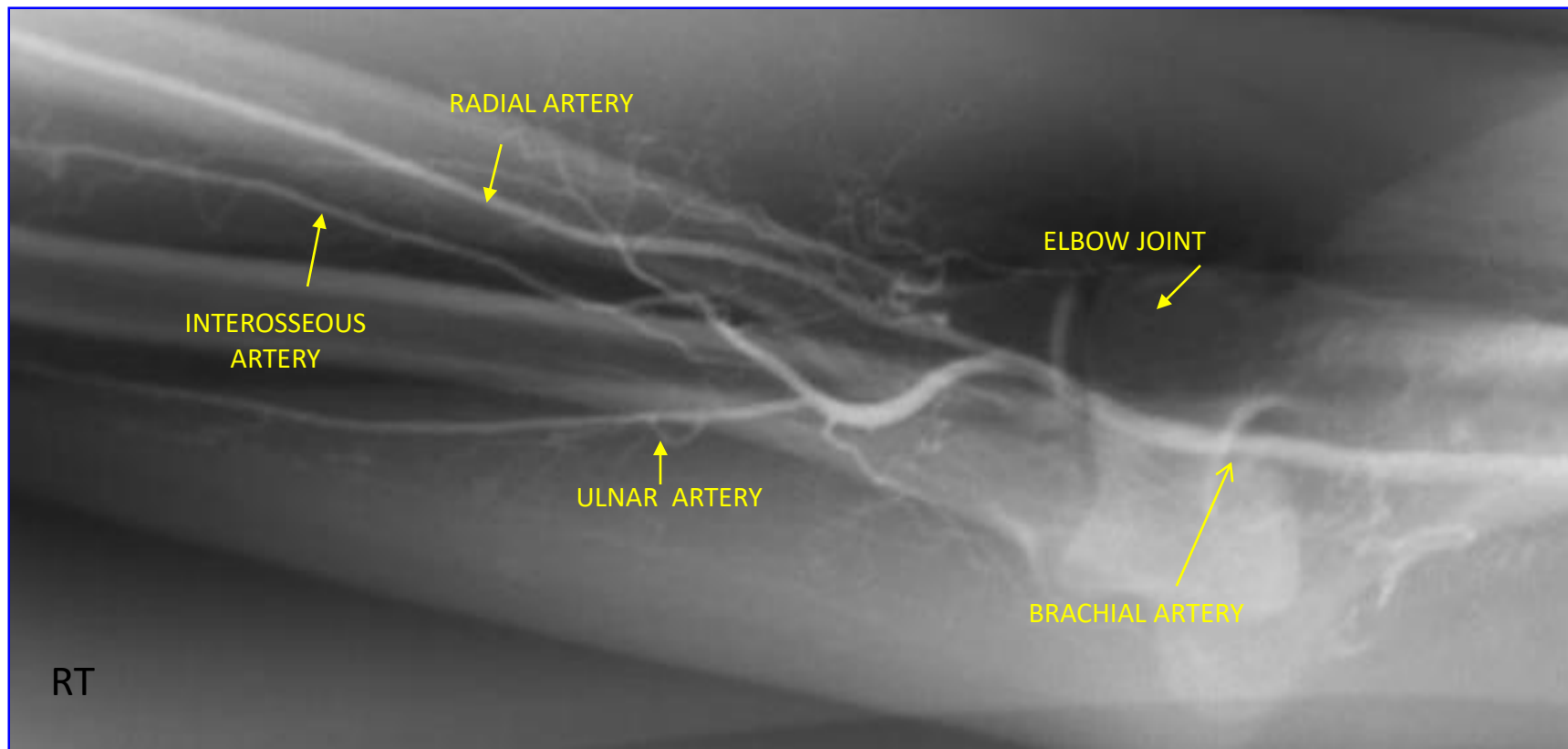

RT. UPPER EXTREMITY ANGIOGRAM



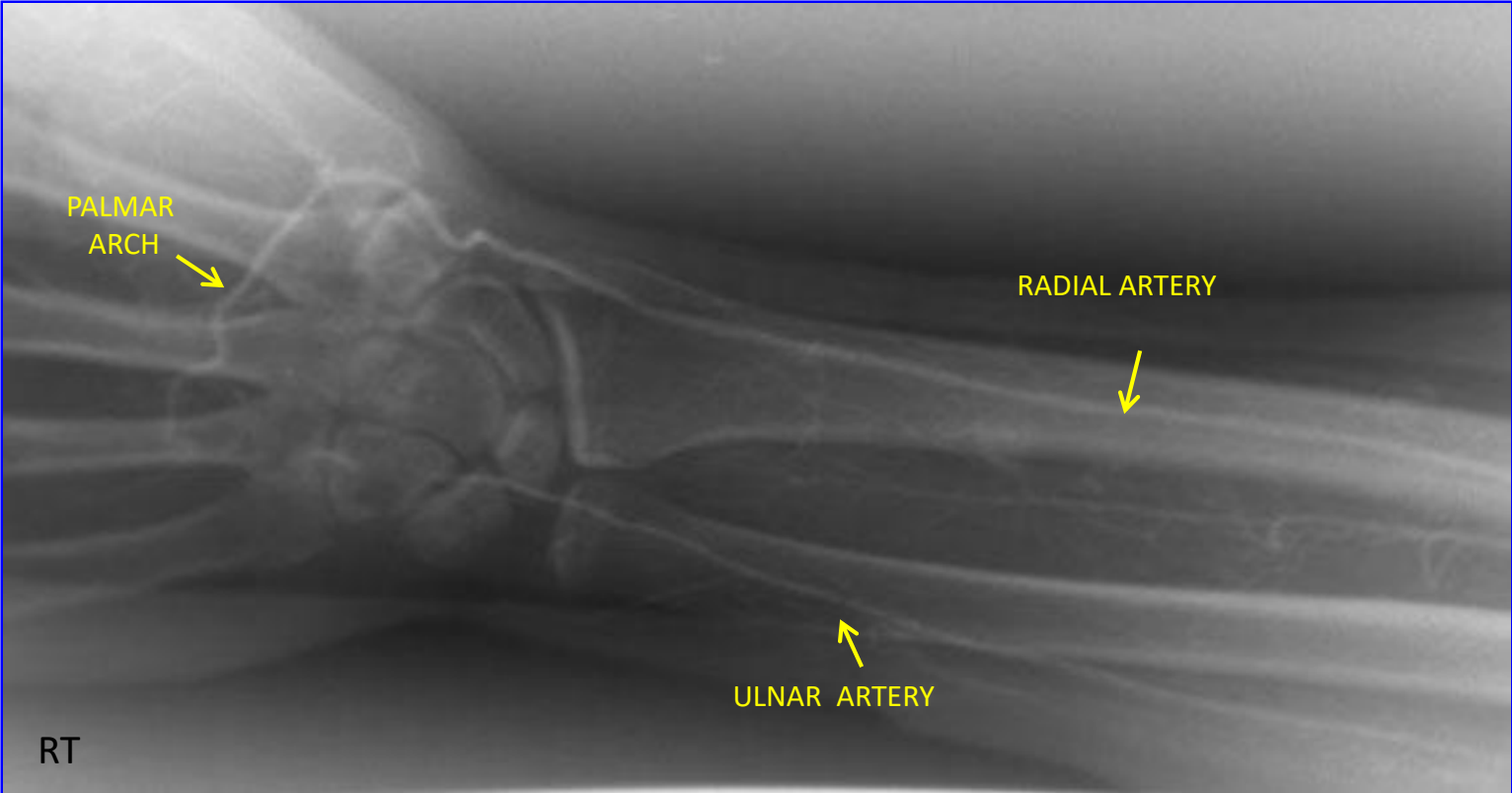

THE END