Wall of the Heart

Practical Pictures



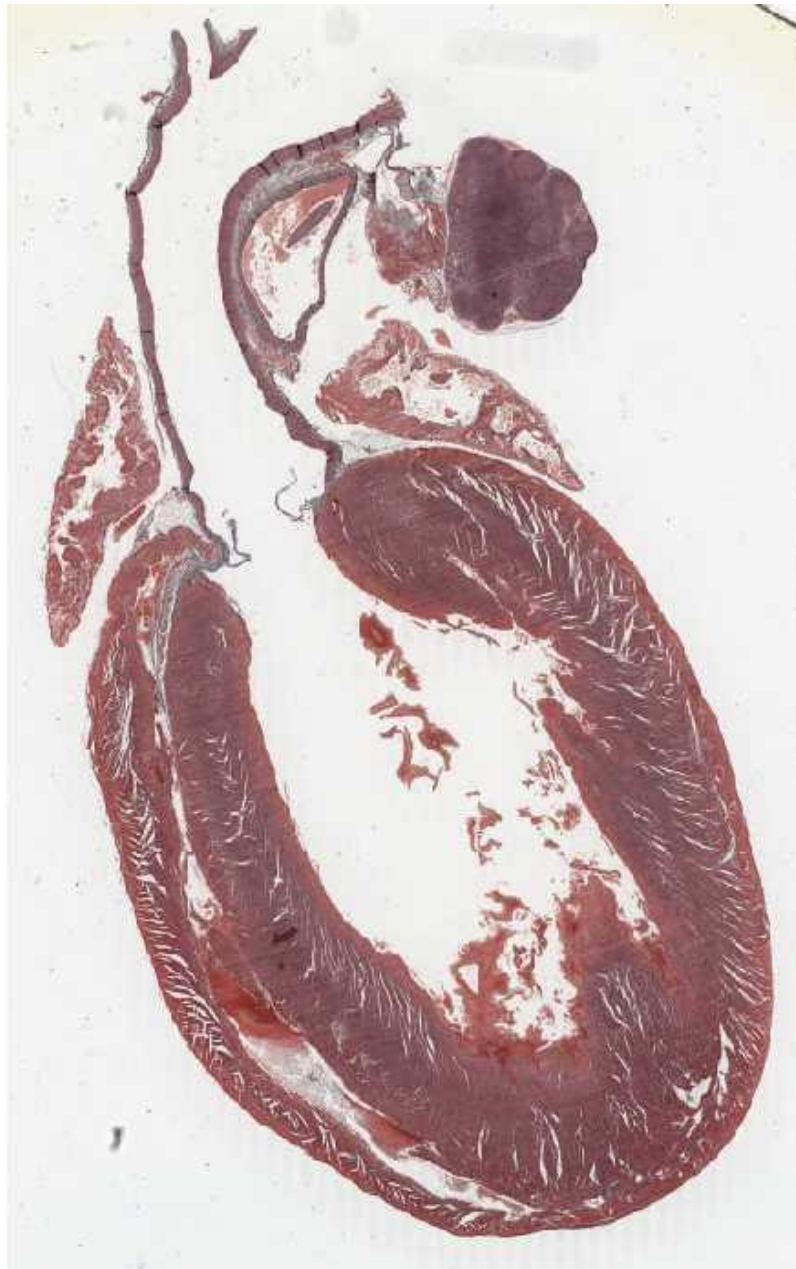

Wall of the Heart



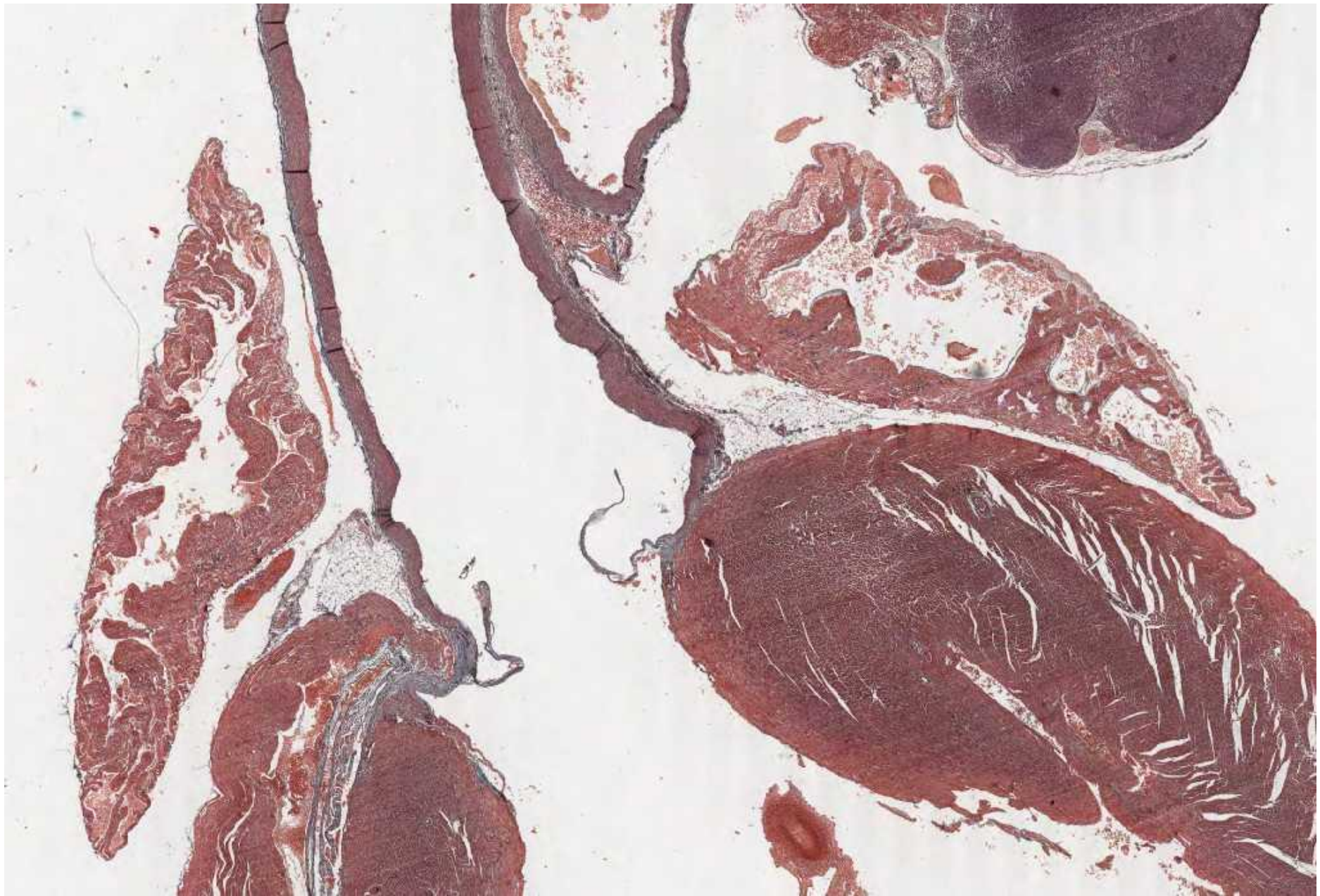

Wall of the Heart



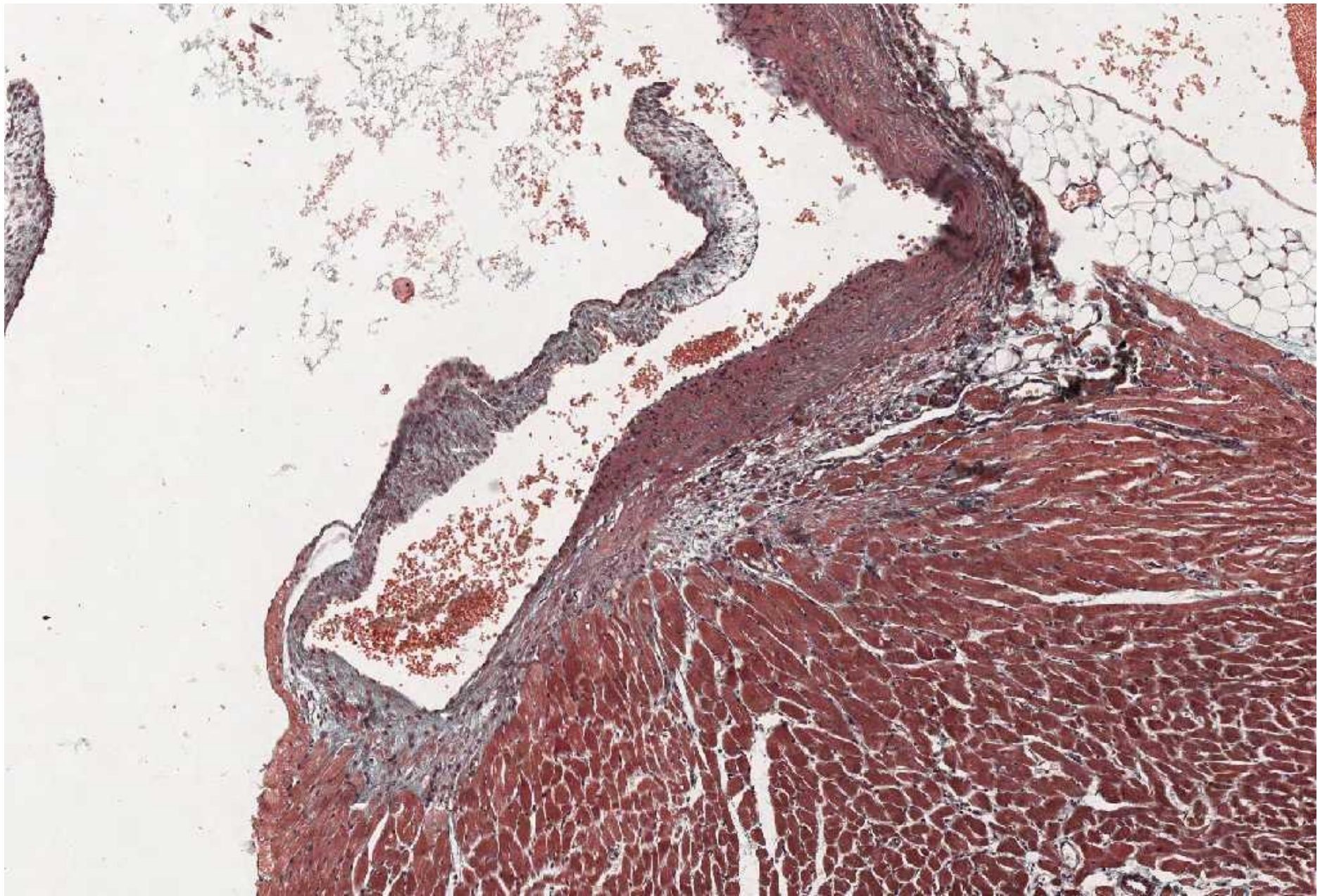

Cardiac Valve



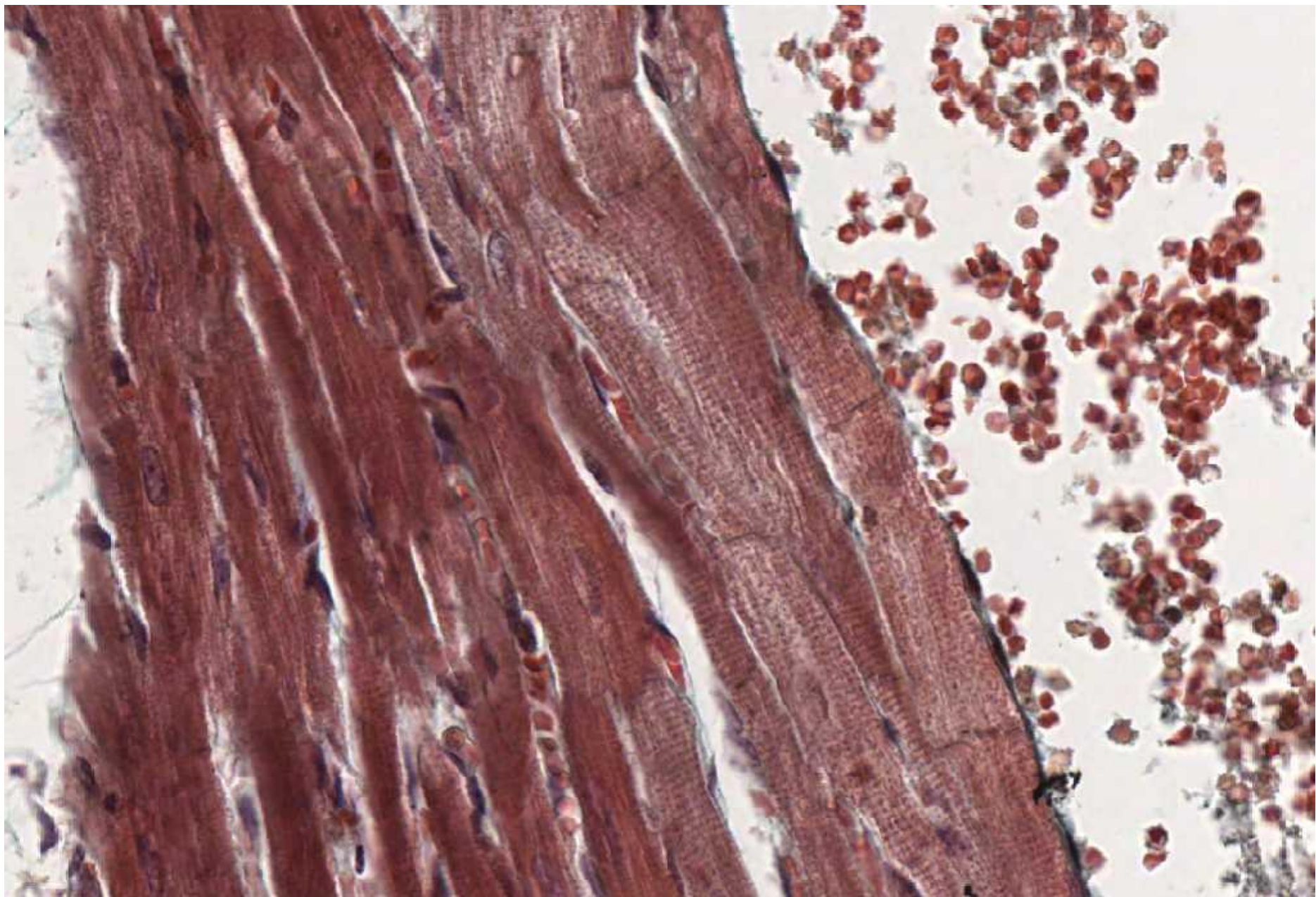

Endocardium and Myocardium



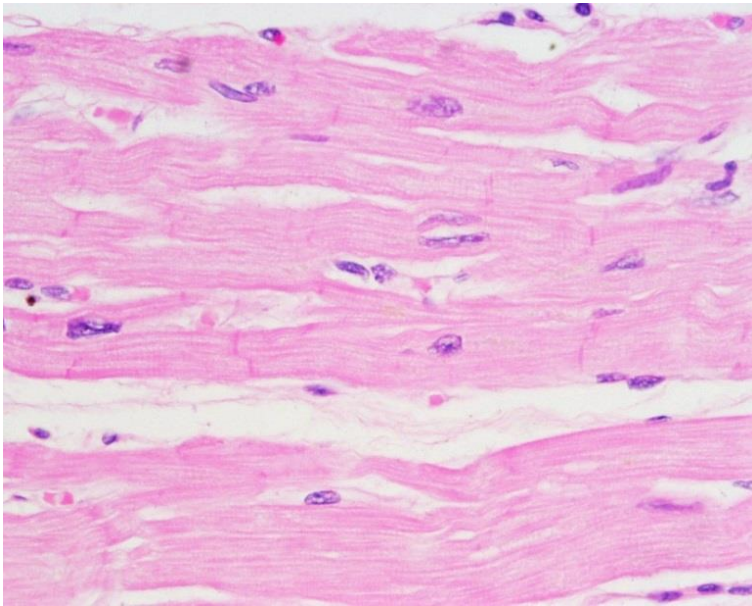

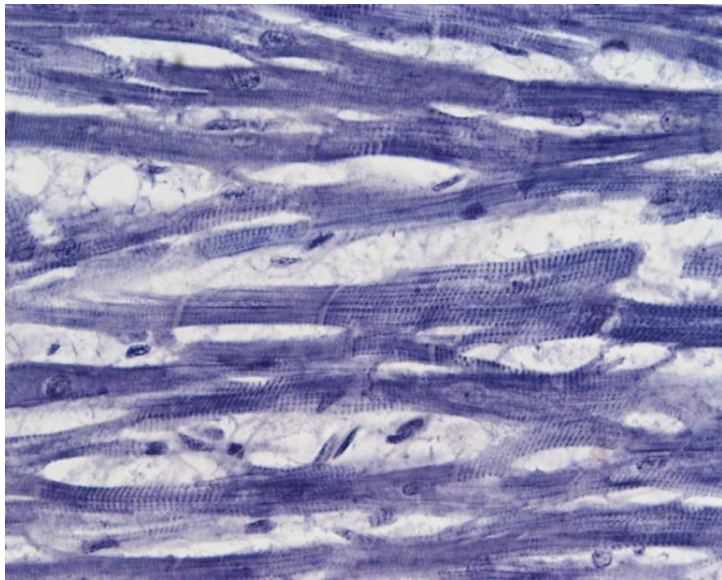

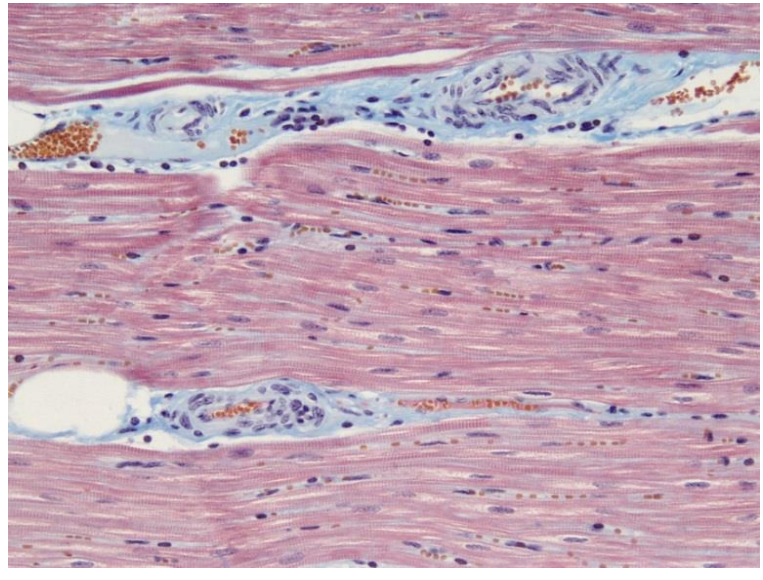

Myocardium



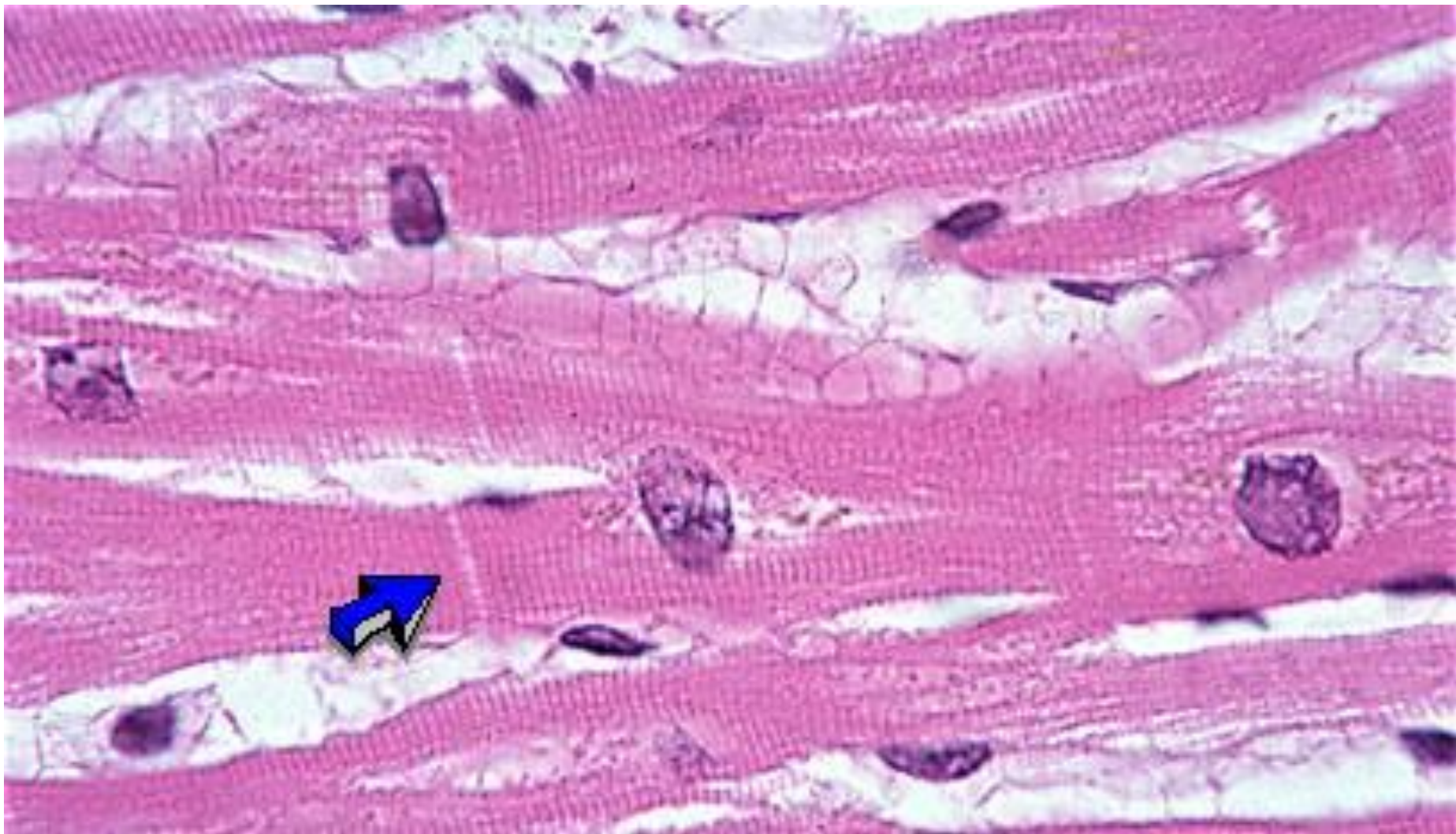

Myocardium



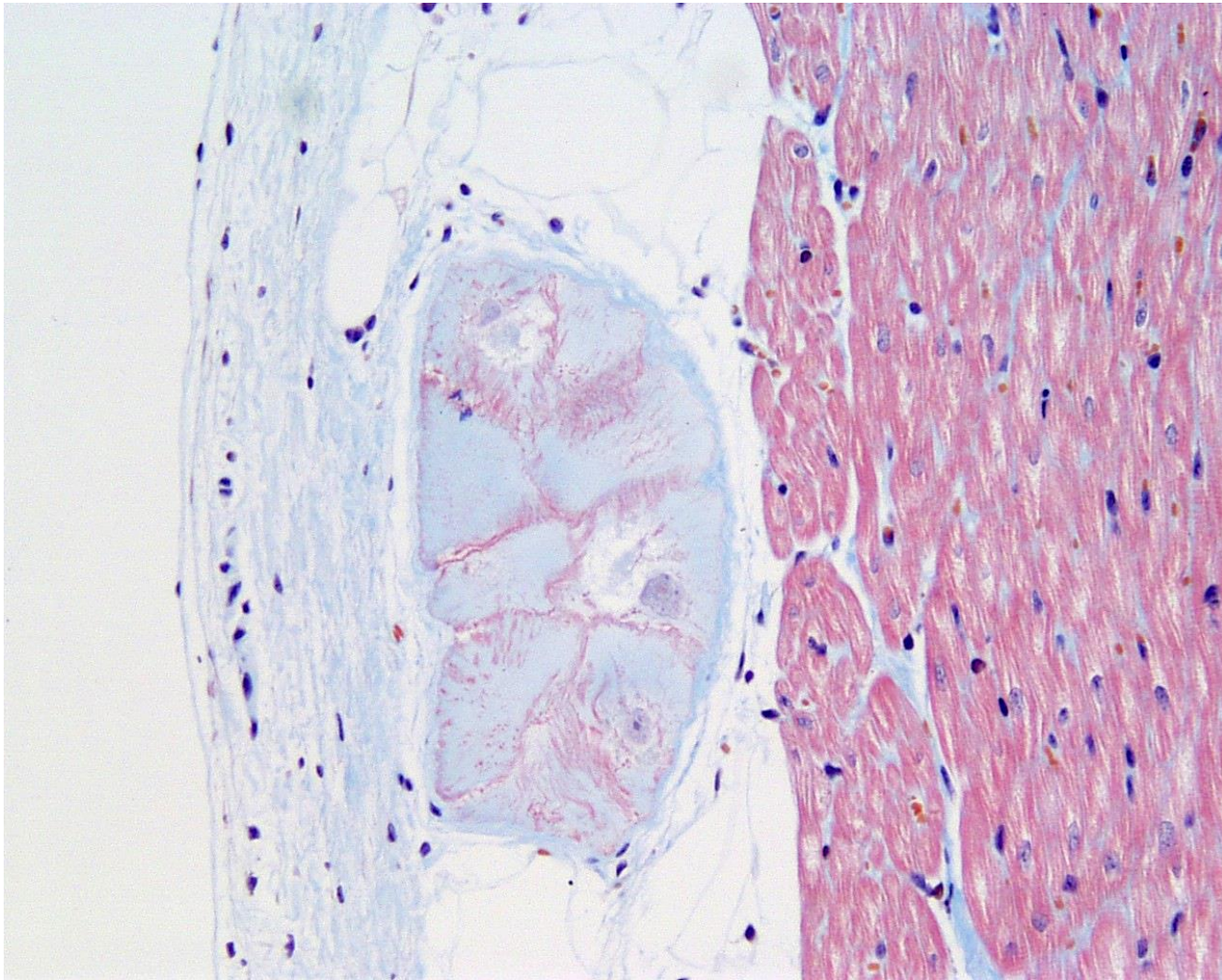

Moderator Band



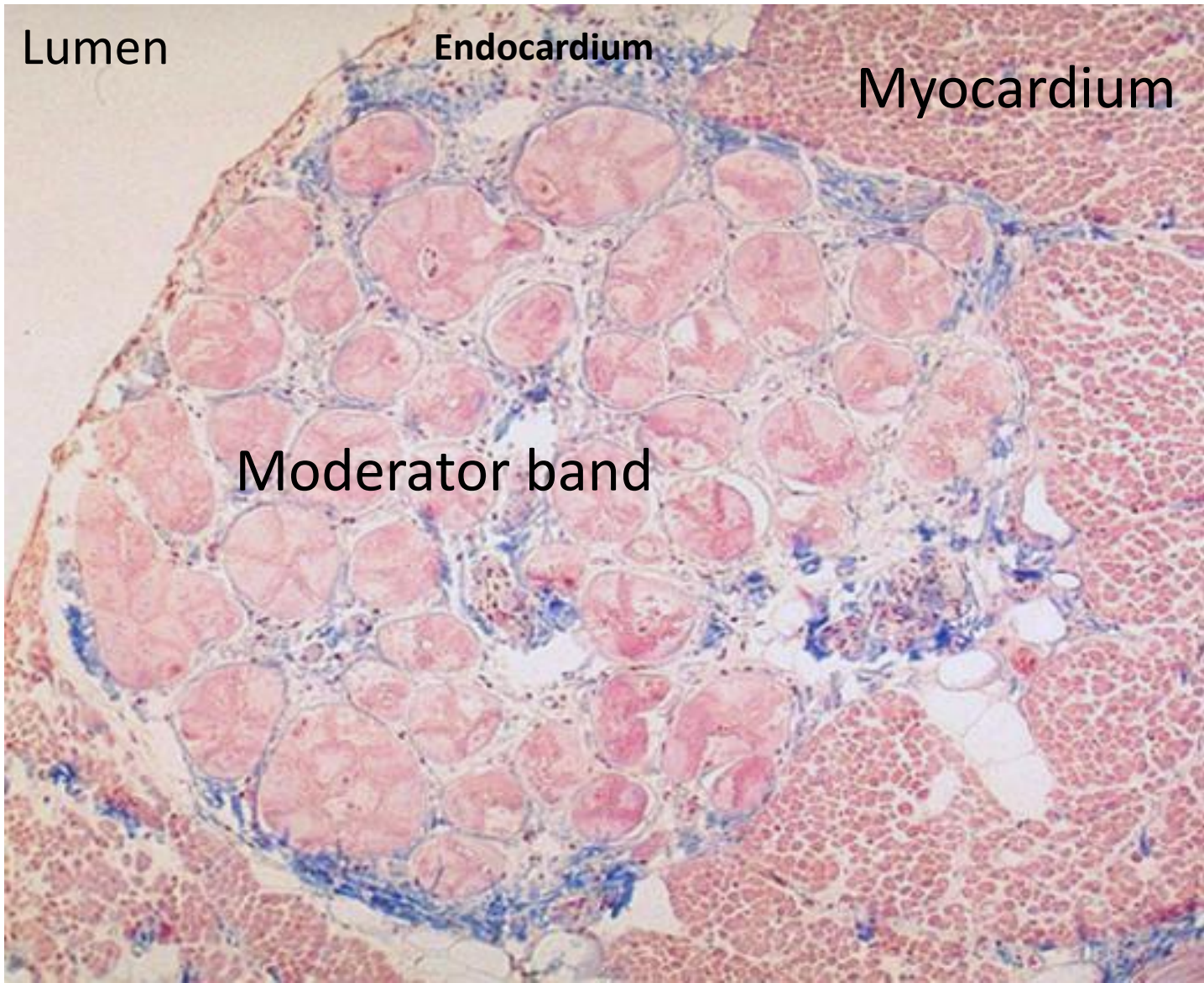

Moderator Band