Introduction to Anatomy and Skeletal System



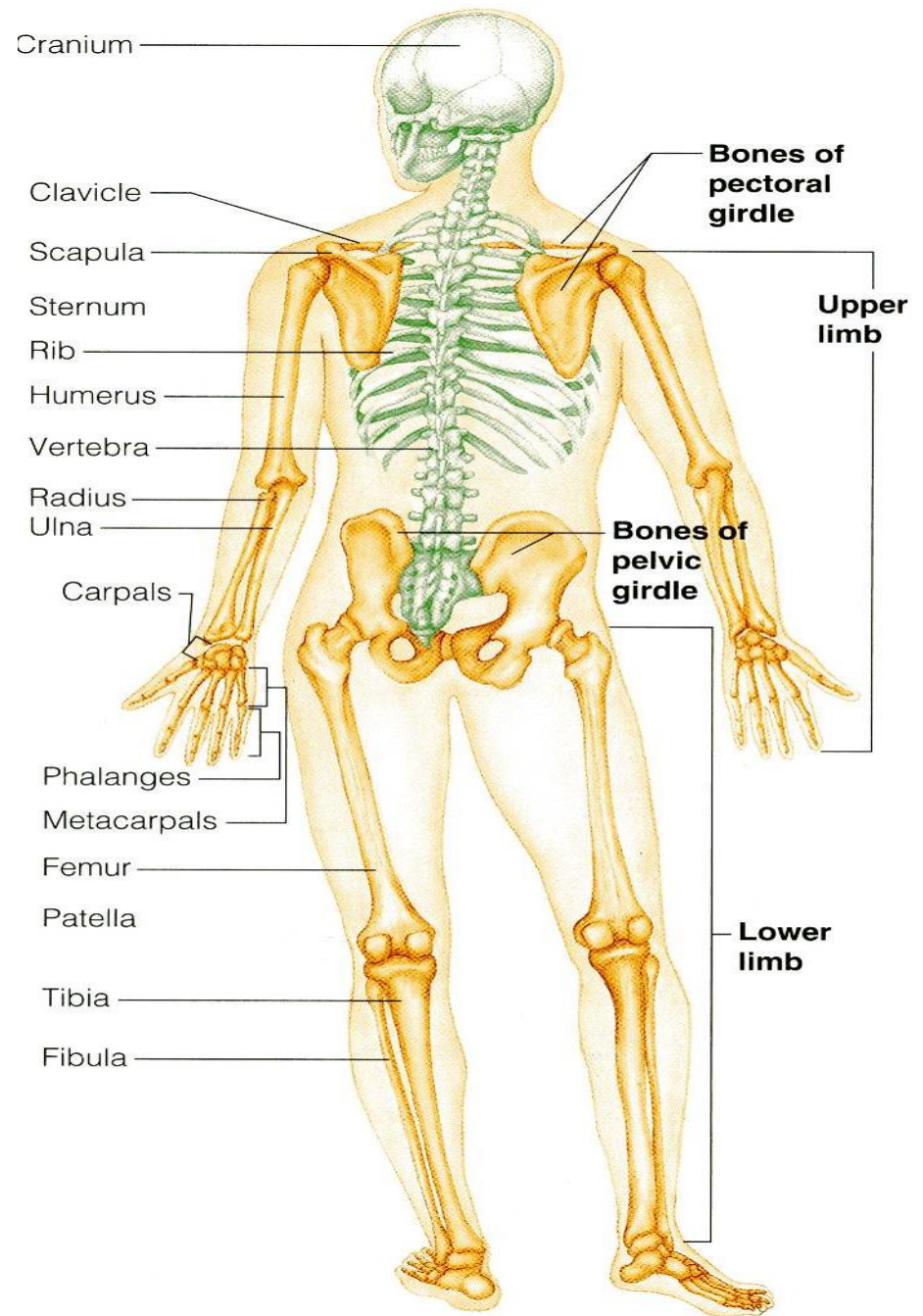

OBJECTIVES

By the end of the lecture, you should be able to:

- Define the word “Anatomy”.
- Enumerate the different anatomical fields.
- Describe the anatomical position.
- Describe different anatomical terms of position & movements as well different anatomical planes.
- Classify bones according to shape, structure & development.
- Enumerate different bones of both axial & appendicular skeleton.

WHAT IS ANATOMY?

The word **anatomy** is of **Greek** origin meaning cutting up (ana= up; tome= cutting).

- **Gross (macroscopic) anatomy: Study of human body with naked eye.**
- **Microscopic anatomy; (Histology): Study of fine structure (cells & tissues) of the human body with the help of microscope.**
- **Developmental anatomy; (Embryology).**
- **Radiological anatomy.**
- **Applied anatomy.**
- **Surface anatomy.**
- **Surgical anatomy.**

ANATOMICAL POSITION

- It is the standard position in which the body assume to describe its parts.

Body is erect



Arms hanging by the side



Palm facing forward



Feet are parallel



ANATOMICAL TERMINOLOGY

TERMS OF POSITION

Superior (cranial): near to head.

Inferior (caudal): away from head.

Anterior (ventral): near to front.

Posterior (dorsal): near to back.

Medial: near to median plane.

Lateral: away from median plane

Proximal: near to trunk.

Distal: away from trunk.

Superficial: near to skin (surface).

Deep: away from skin.



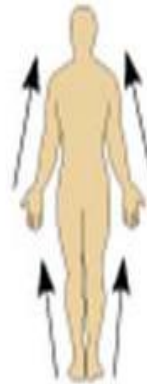

The elbow is proximal to the wrist



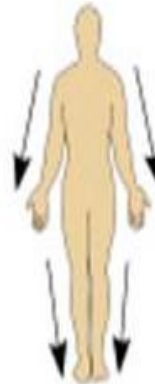

The knee is distal to the thigh



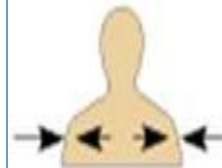

The skin is superficial to the skeletal muscles

The lungs are deep to the skin

ANATOMICAL TERMINOLOGY

TERMS OF MOVEMENT

- **Flexion:** approximation of 2 parts (decreasing the angle between 2 parts).
- ✗ **Extension:** straightening (increasing the angle between 2 parts).
- **Abduction:** away from median plane.
- ✗ **Adduction:** toward median plane.
- **Lateral rotation:** rotation away from median plane.
- ✗ **Medial rotation:** rotation toward median plane.
- **Circumduction:** combined movements of flexion, extension, abduction & adduction.

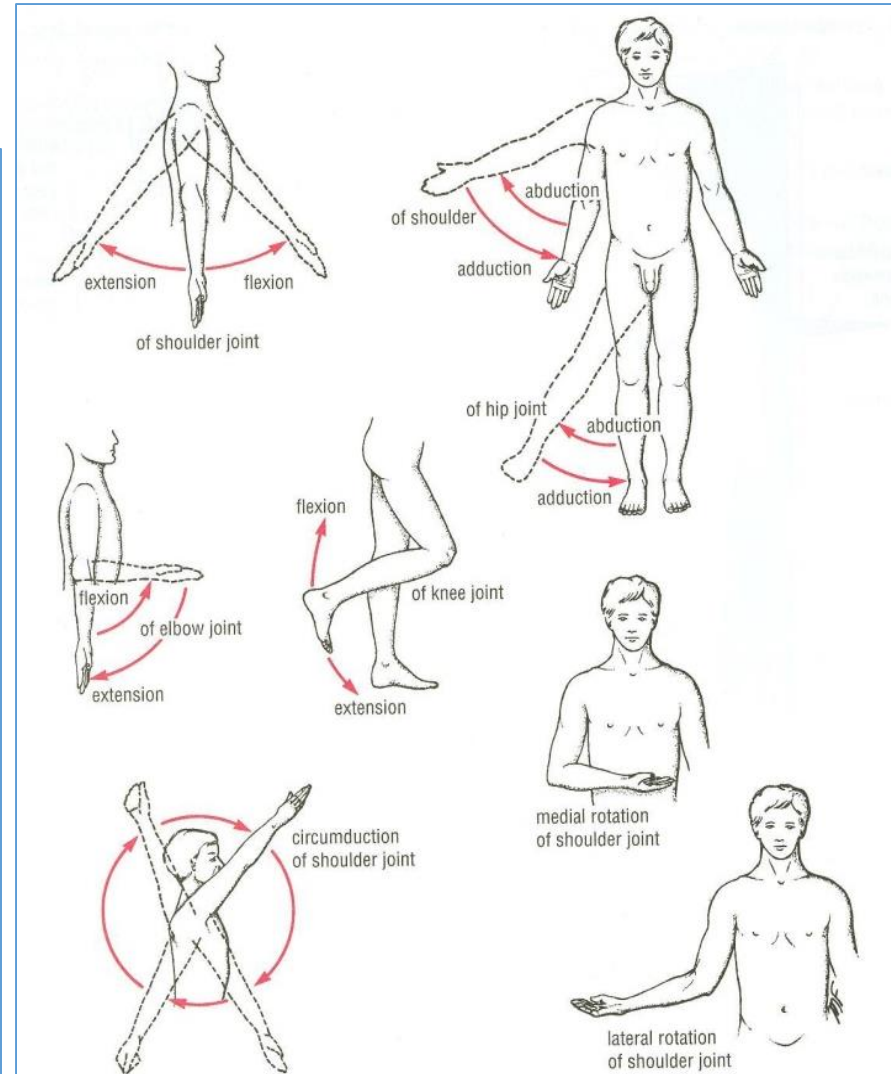

ANATOMICAL PLANES & SECTIONS

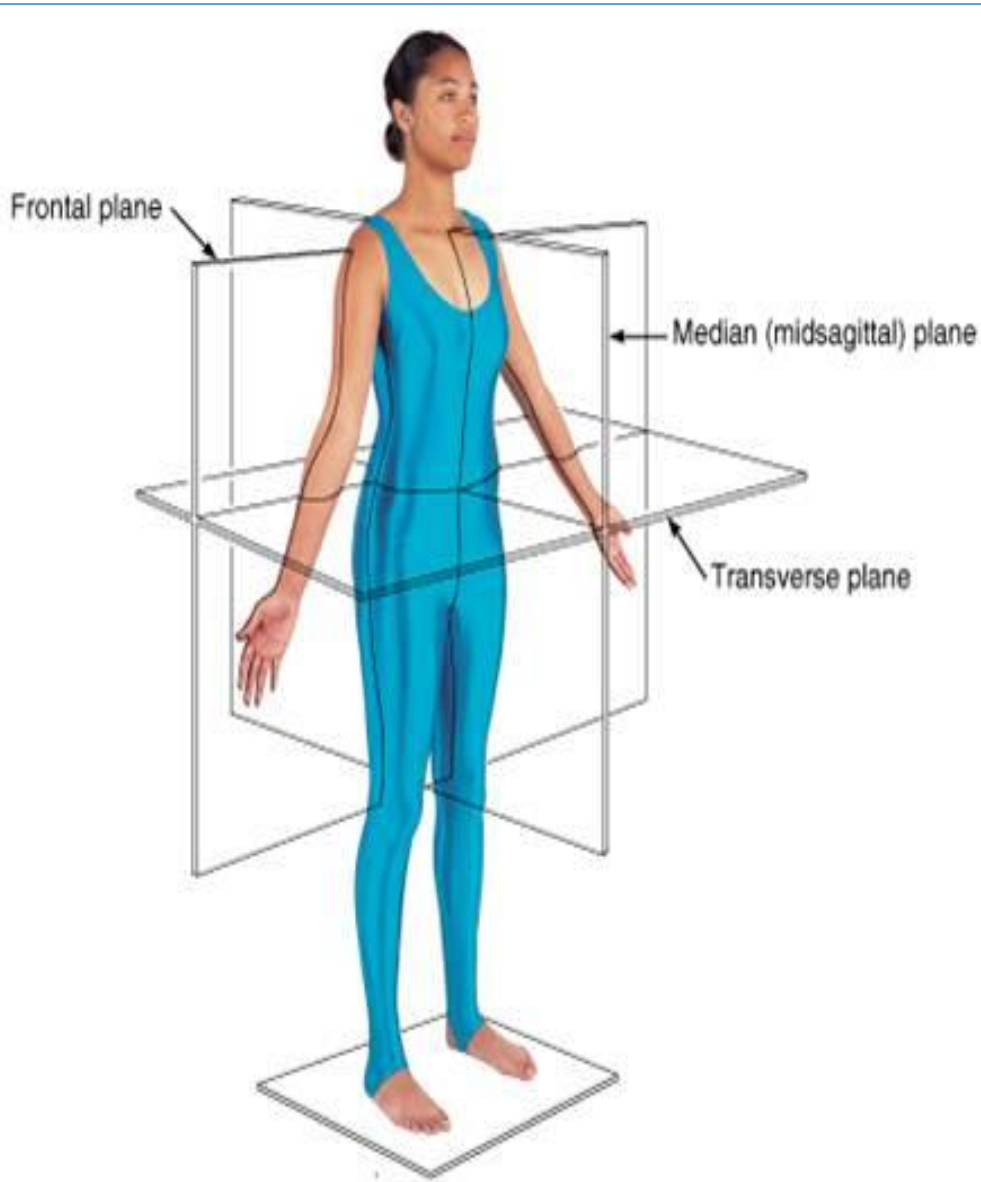

- ❑ **Sagittal (median):**
divides the body into 2 equal halves (right & left).
- ❑ **Parasagittal (paramedian):**
divides the body into 2 unequal parts (right & left).
- ❑ **Frontal (coronal):**
divides the body into anterior & posterior parts.
- ❑ **Transverse (cross):**
divides the body into superior & inferior parts.

PLANES, TERMS OF POSITION & TERMS OF MOVEMENT



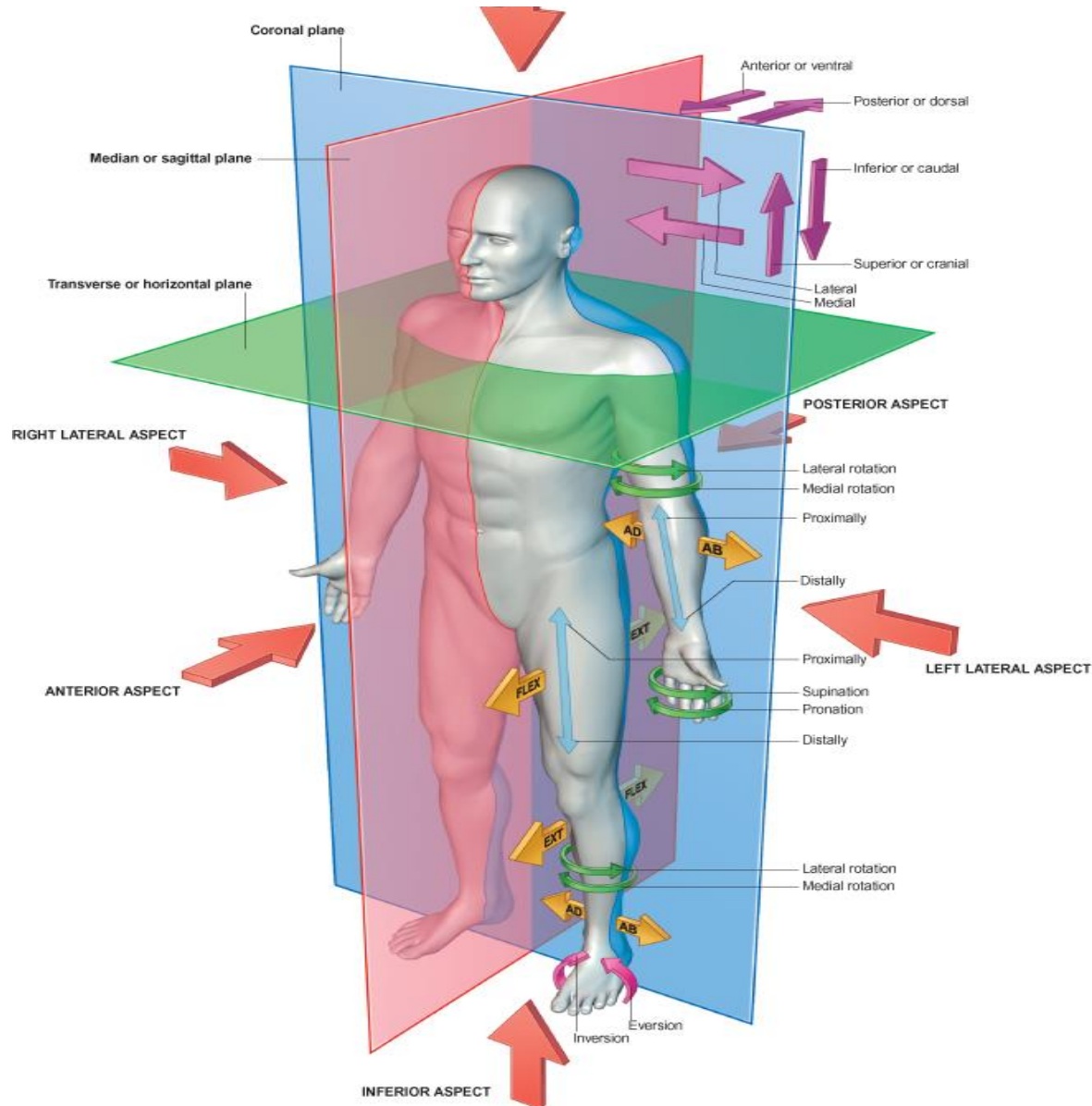

BODY CAVITIES



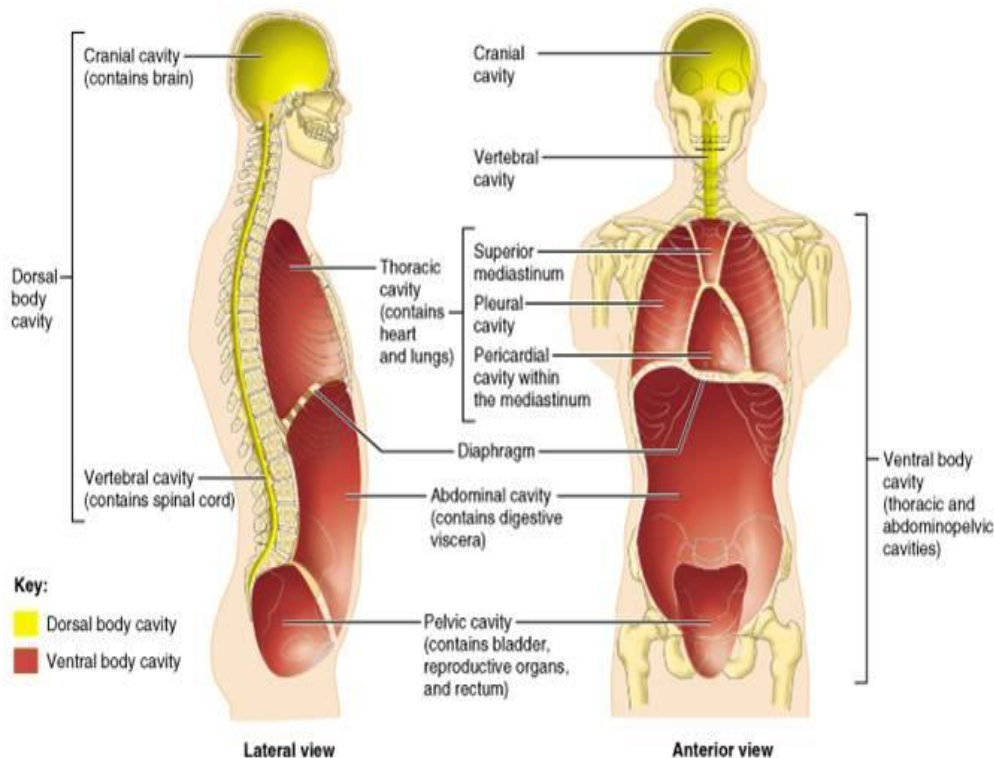

□ **Ventral body cavity:**

divided by diaphragm into:

1. **Thoracic cavity:** superior to diaphragm, contains heart & lungs.
2. **Abdominal cavity:** inferior to diaphragm, contains stomach, intestine, liver, urinary bladder, etc...

□ **Dorsal body cavity:**

divided into 2 parts
continuous with each other:

1. **Cranial cavity:** space inside skull, contains brain
2. **Spinal cavity:** space inside vertebral column, contains spinal cord

SKELETAL SYSTEM



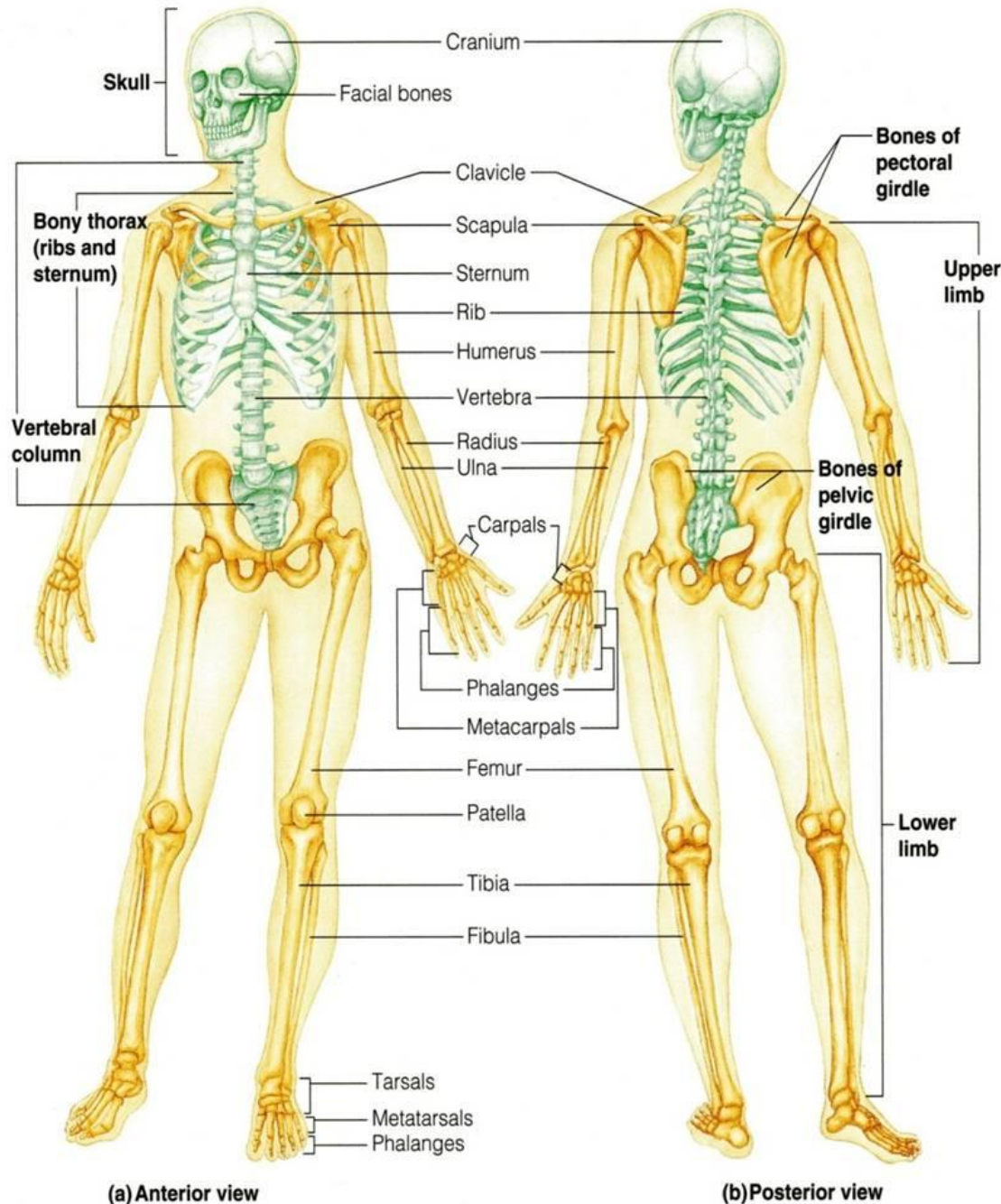

Includes:

Bones

Joints: articulations between bones

FUNCTIONS OF BONE

1. **Support:** of the body.
2. **Storage:** of fat and minerals e.g. calcium and phosphorus.
3. **Protection:** of soft body organs.
4. **Attachment:** of muscles.
5. **Movement:** of the body as a whole, or of the body parts.
6. **Blood cell formation.**

CLASSIFICATION OF BONE



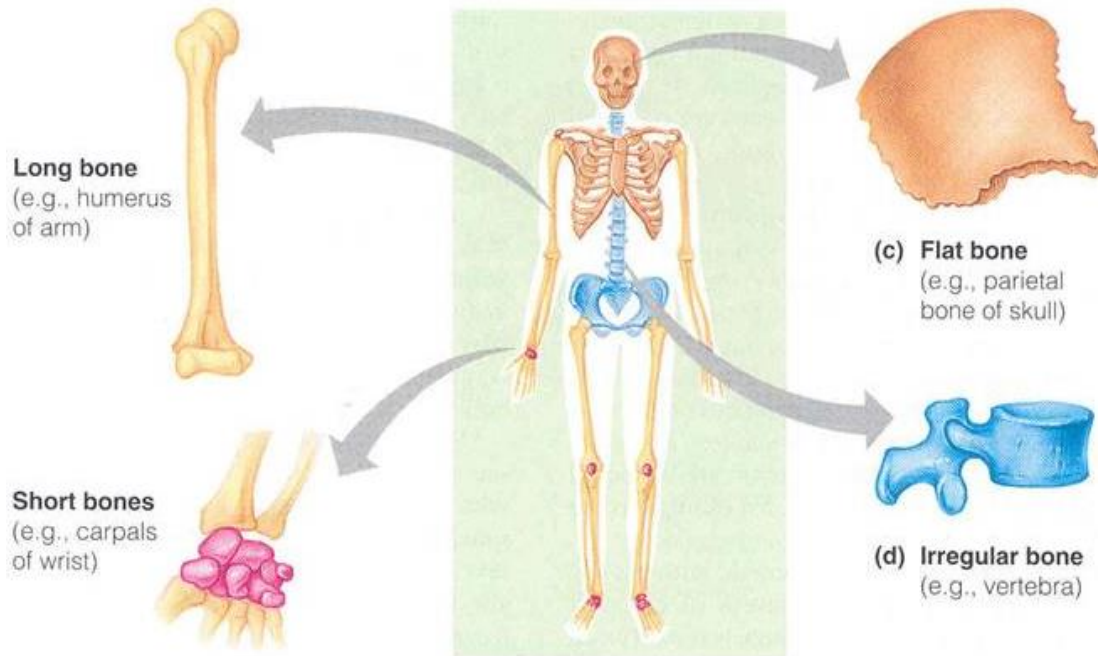

Bones are classified on the bases of their:

- **Shape:**

- Long,
- Short,
- Flat,
- Irregular.

- **Structure:**

- Compact,
- Spongy.

- **Development:**

- Membrane,
- Cartilage.

THE SKELETON

THE AXIAL SKELETON THE APPENDICULAR SKELETON



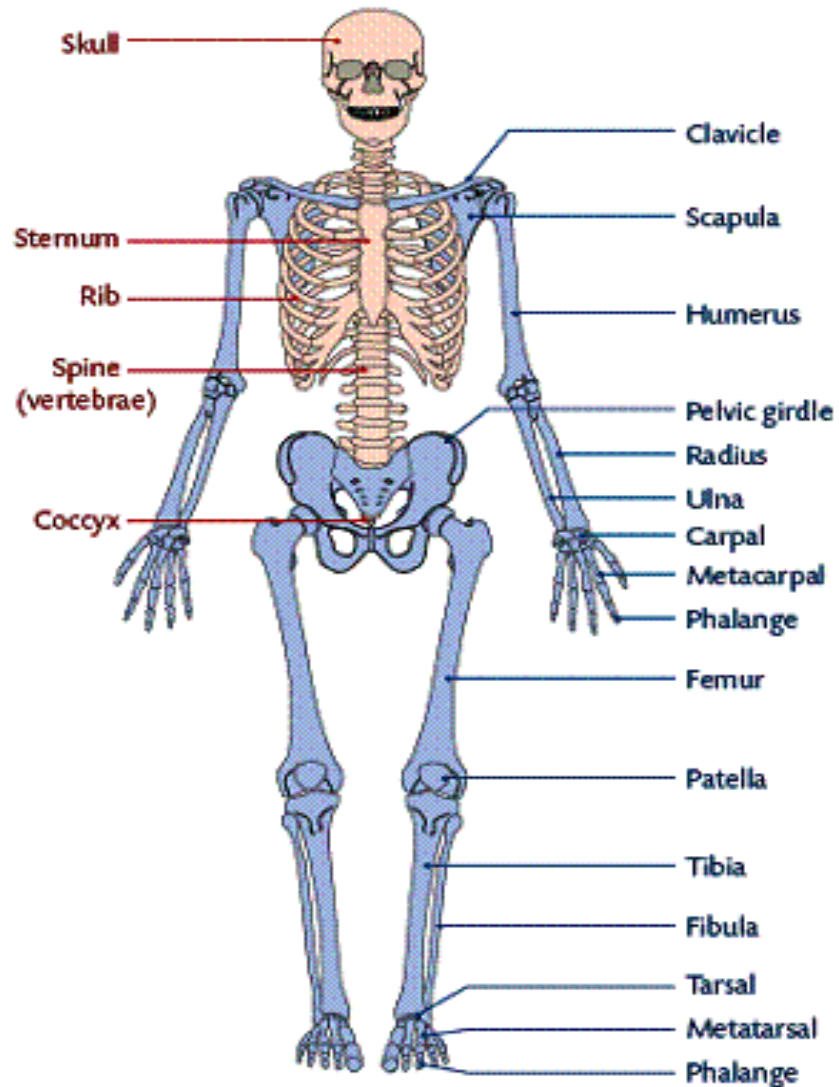

- ❑ Formed of **206** bones.
- ❑ Divided into:
 - 1. Axial skeleton:**
Bones forming the trunk (longitudinal axis) of body.
 - 2. Appendicular skeleton:**
Bones forming the girdles & limbs.

BONES OF AXIAL SKELETON



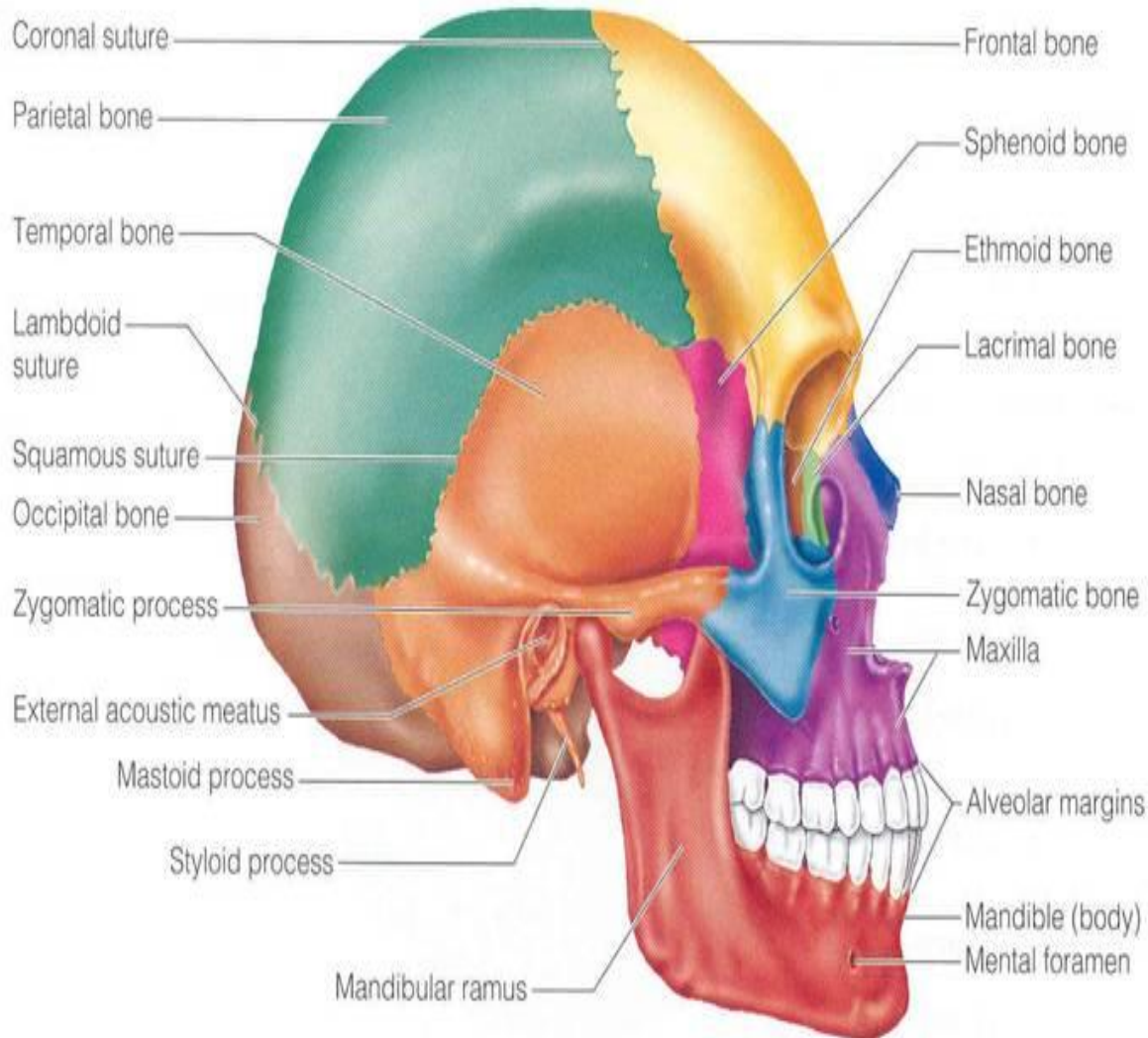

SKULL

❑ **Consists of:**

❑ **Cranium:**

bones enclosing brain:
Frontal,
Occipital,
Parietal,
Temporal.

❑ **Facial bones:**

bones of face:
Maxilla,
Nasal,
Zygomatic,
Mandible.

BONES OF AXIAL SKELETON



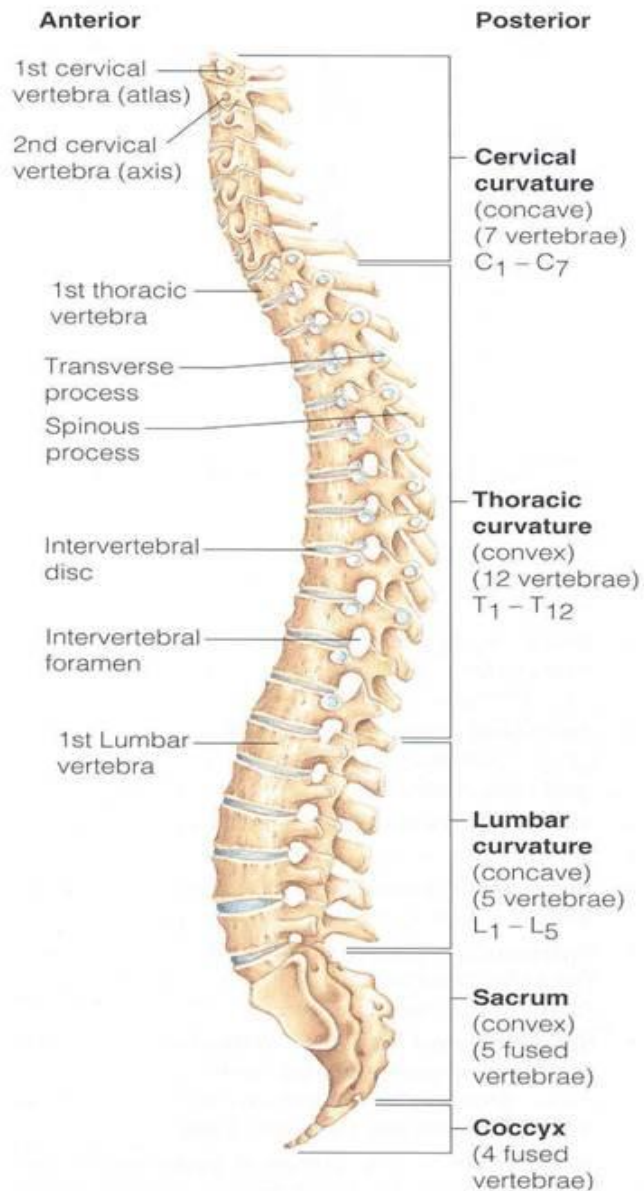

VERTEBRAL COLUMN

- ❑ **Number:** 33 vertebrae.
- ❑ **Functions:** protects spinal cord and supports the body.
- ❑ **Formed of:**
 - ❑ 7 cervical vertebrae.
 - ❑ 12 thoracic vertebrae.
 - ❑ 5 lumbar vertebrae.
 - ❑ 5 sacral vertebrae fused to form sacrum.
 - ❑ 4 coccygeal vertebrae fused to form coccyx.

BONES OF AXIAL SKELETON



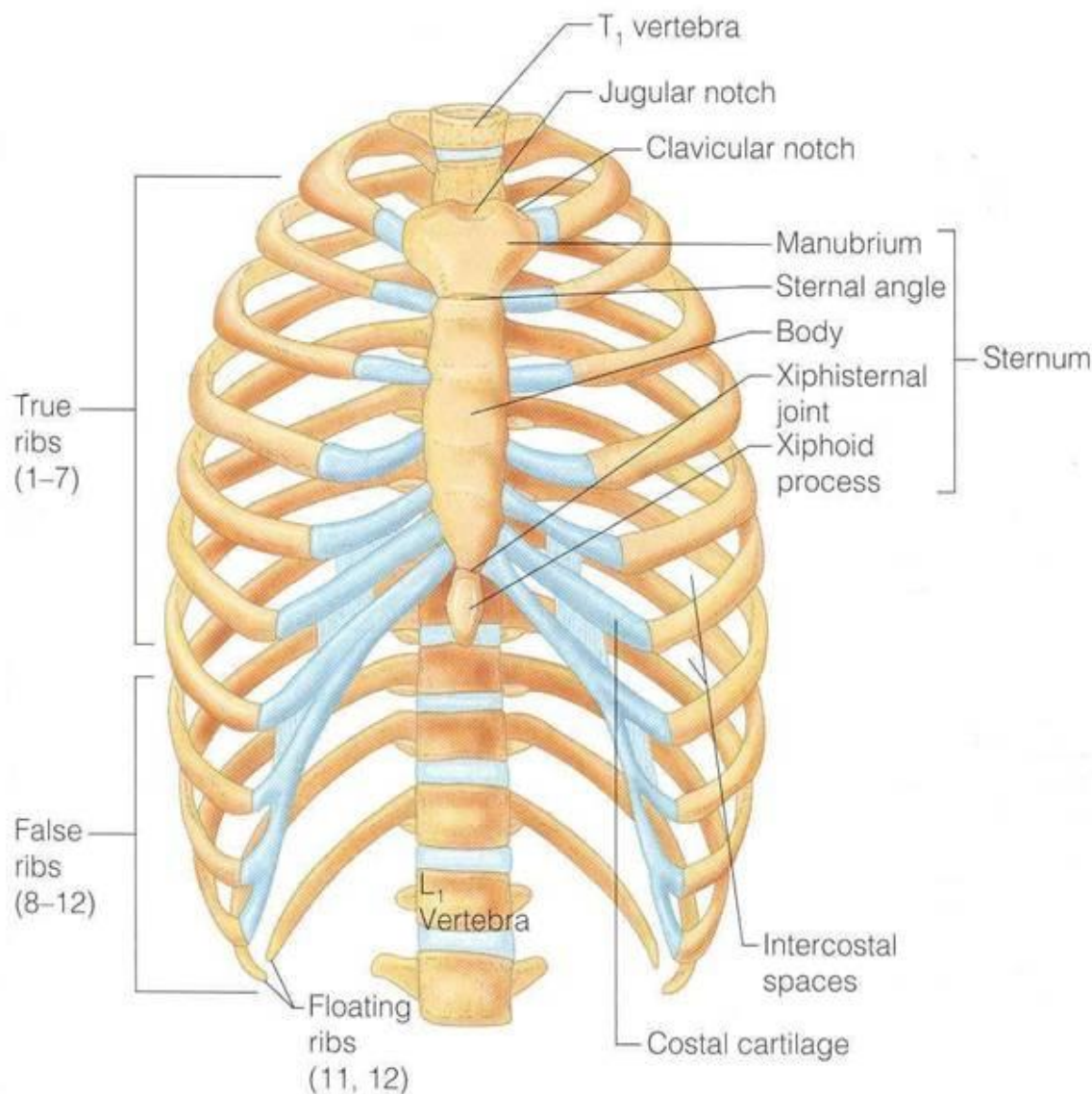

STERNUM

- ❑ Has 3 parts:
- ❑ Manubrium,
- ❑ Body &
- ❑ Xiphoid process.

RIBS

- ❑ 12 pairs:
- ❑ All ribs articulate with vertebrae.
- ❑ Only upper 7 pairs articulate with sternum, (true ribs).
- ❑ 8th, 9th & 10th ribs are false ribs.
- ❑ 11th & 12th ribs are floating ribs.

BONES OF APPENDICULAR SKELETON

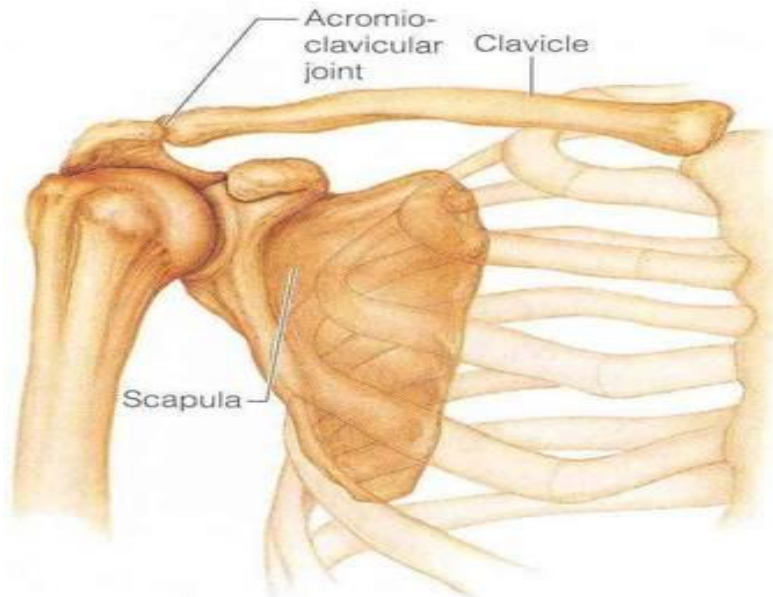

PECTORAL GIRDLE

- ❑ Connects upper limb with axial skeleton.
- ❑ Formed of:
 - ❑ Clavicle &
 - ❑ Scapula.
- ❑ (2 bones on each side)

PELVIC GIRDLE

- ❑ Connects lower limb with axial skeleton.
- ❑ Formed of:
 - ❑ Hip bone,
 - ❑ (one only on each side).



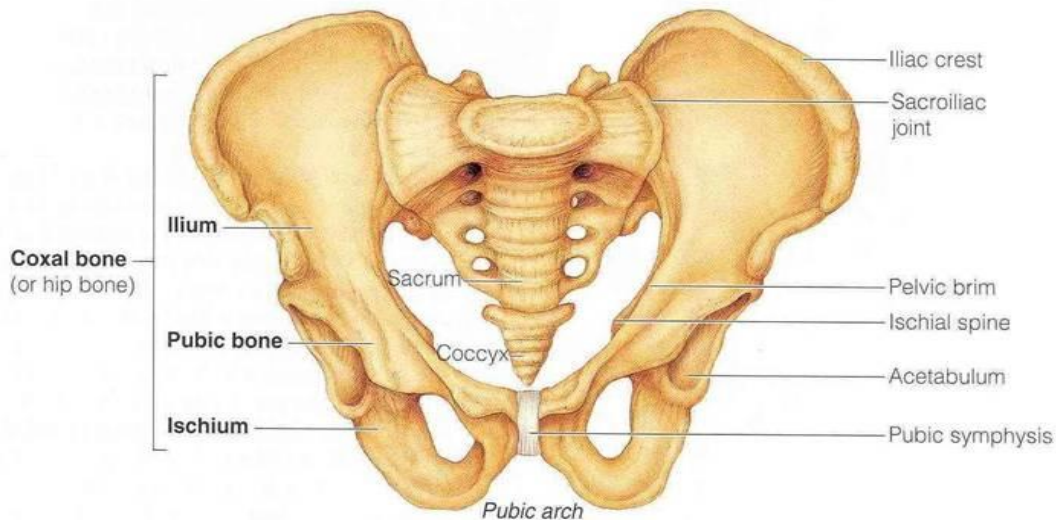

BONES OF APPENDICULAR SKELETON



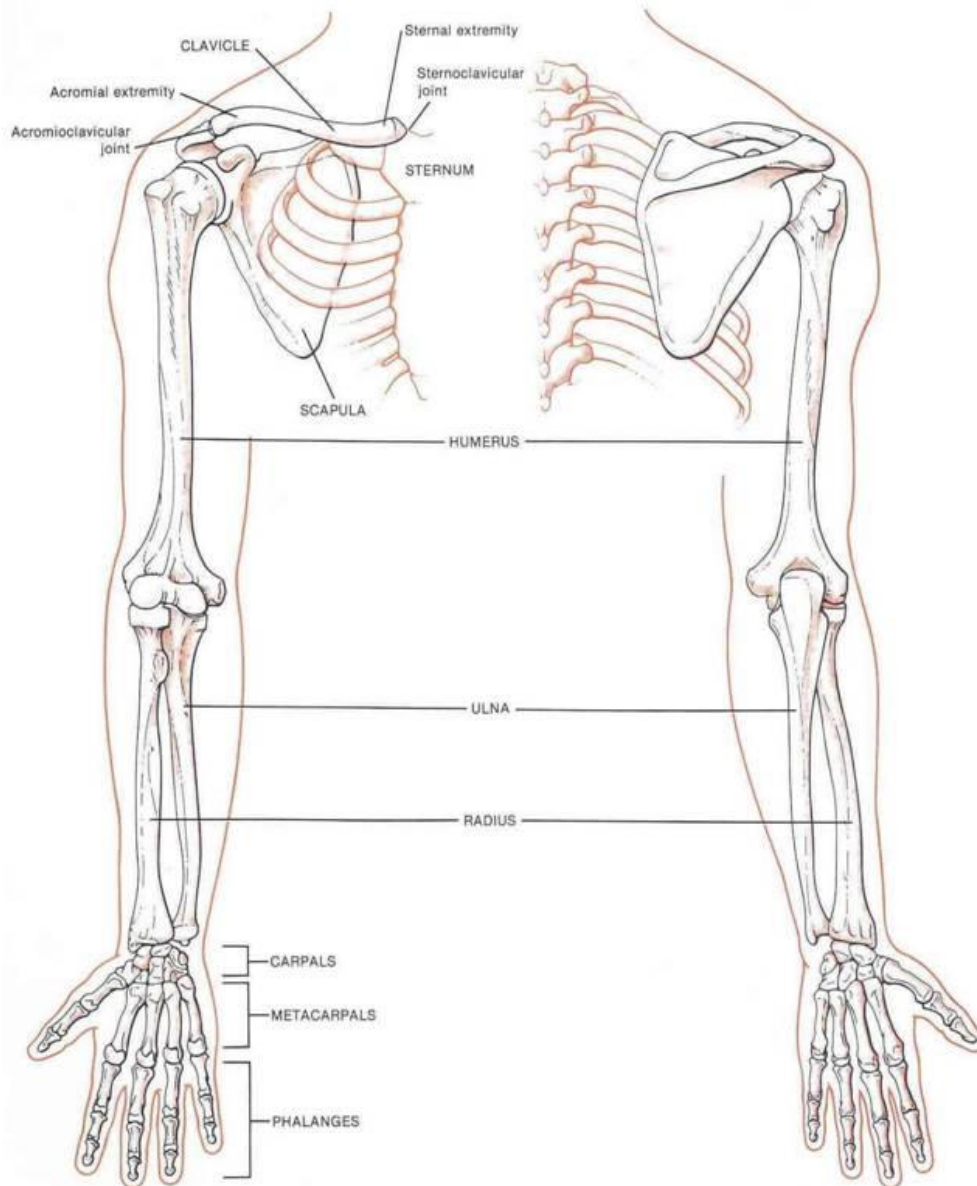

UPPER LIMB

□ Bone of arm:

□ Humerus.

□ Bones of forearm:

□ Radius (lateral) &

□ ulna (medial).

□ Bones of the hand:

□ 8 carpal bones.

□ 5 metacarpal bones.

□ 14 phalanges:

□ 2 for thumb &

□ 3 for each of medial 4 fingers.

BONES OF APPENDICULAR SKELETON



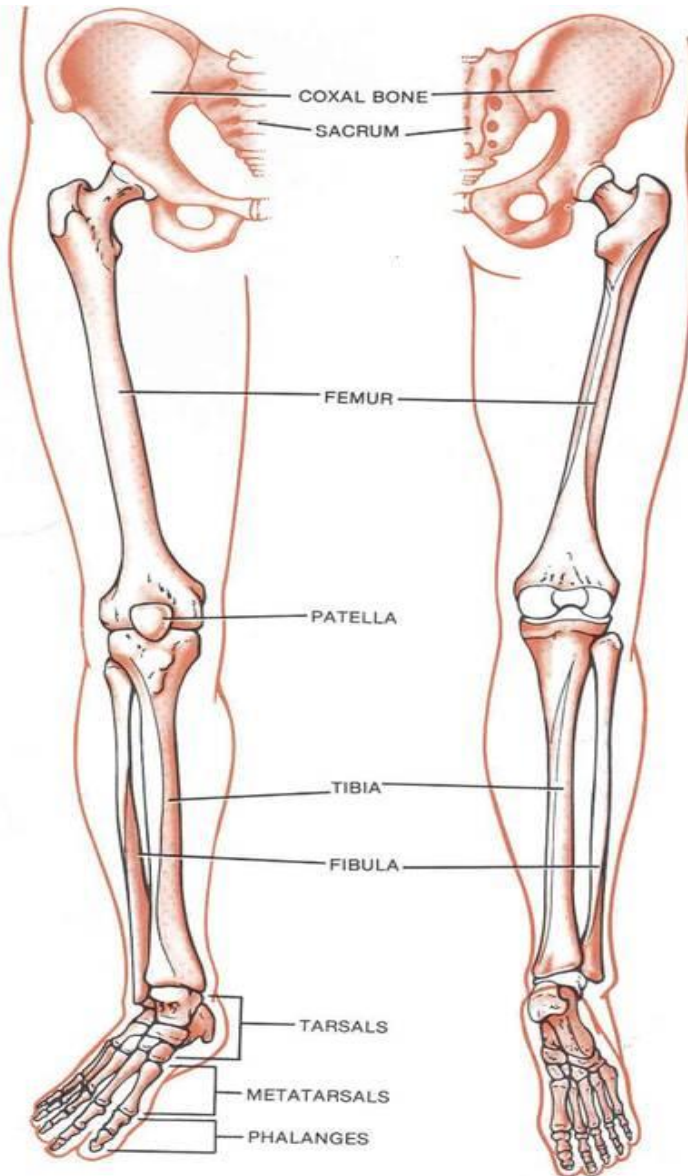

LOWER LIMB

□ Bone of thigh:

□ Femur.

□ Bones of leg:

□ Fibula (lateral) &

□ Tibia (medial).

□ Patella.

□ Bones of foot:

□ 7 tarsal bones.

□ 5 metatarsal bones.

□ 14 phalanges:

□ 2 for big toe & 3 for each of lateral 4 toes.

LONG BONES



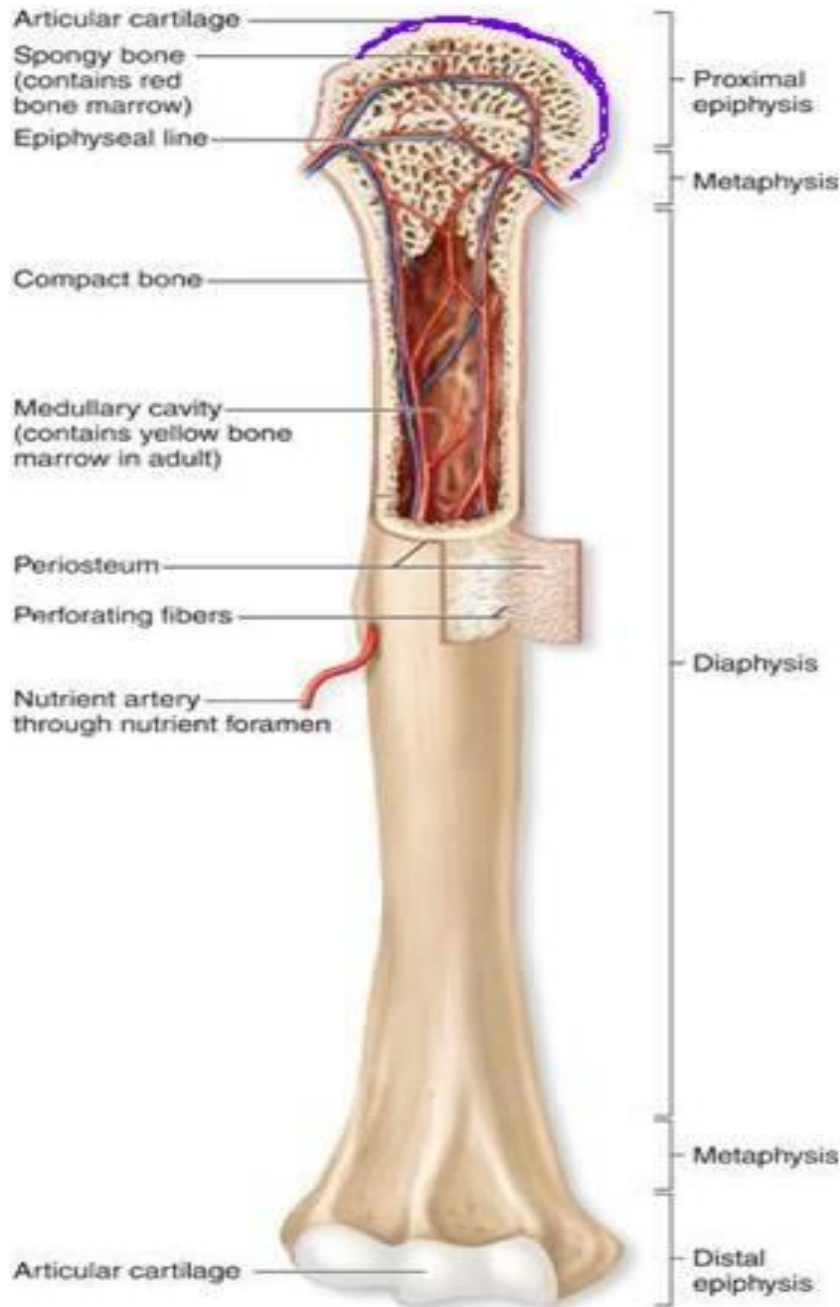

Formed of:

- ❑ **A shaft (diaphysis):** composed of compact bone.
- ❑ **Two ends (epiphysis):** composed of spongy bone.
- ❑ **Metaphysis:** This is the region of contact between epiphysis & diaphysis.
- ❑ **The metaphysis** contains *epiphyseal plate of cartilage* responsible for *linear bone growth*.

TEST YOURSELF!

QUESTION 1

- Which one of the following bones is a bone of the axial skeleton?
 1. Femur.
 2. Humerus.
 3. Scapula.
 4. Sternum.

QUESTION 2

- Which one of the following bones is an example of an irregular bone?
 1. Femur.
 2. Vertebra.
 3. Scapula.
 4. Sternum.

QUESTION 3

- Which one of the following planes divides the body into superior & inferior parts?
 1. Frontal (coronal) plane.
 2. Sagittal (median) plane.
 3. Parasagittal (Paramedian) plane
 4. Transverse plane.

**THANK YOU
AND GOOD
LUCK**