Muscular Tissue

Practical Pictures



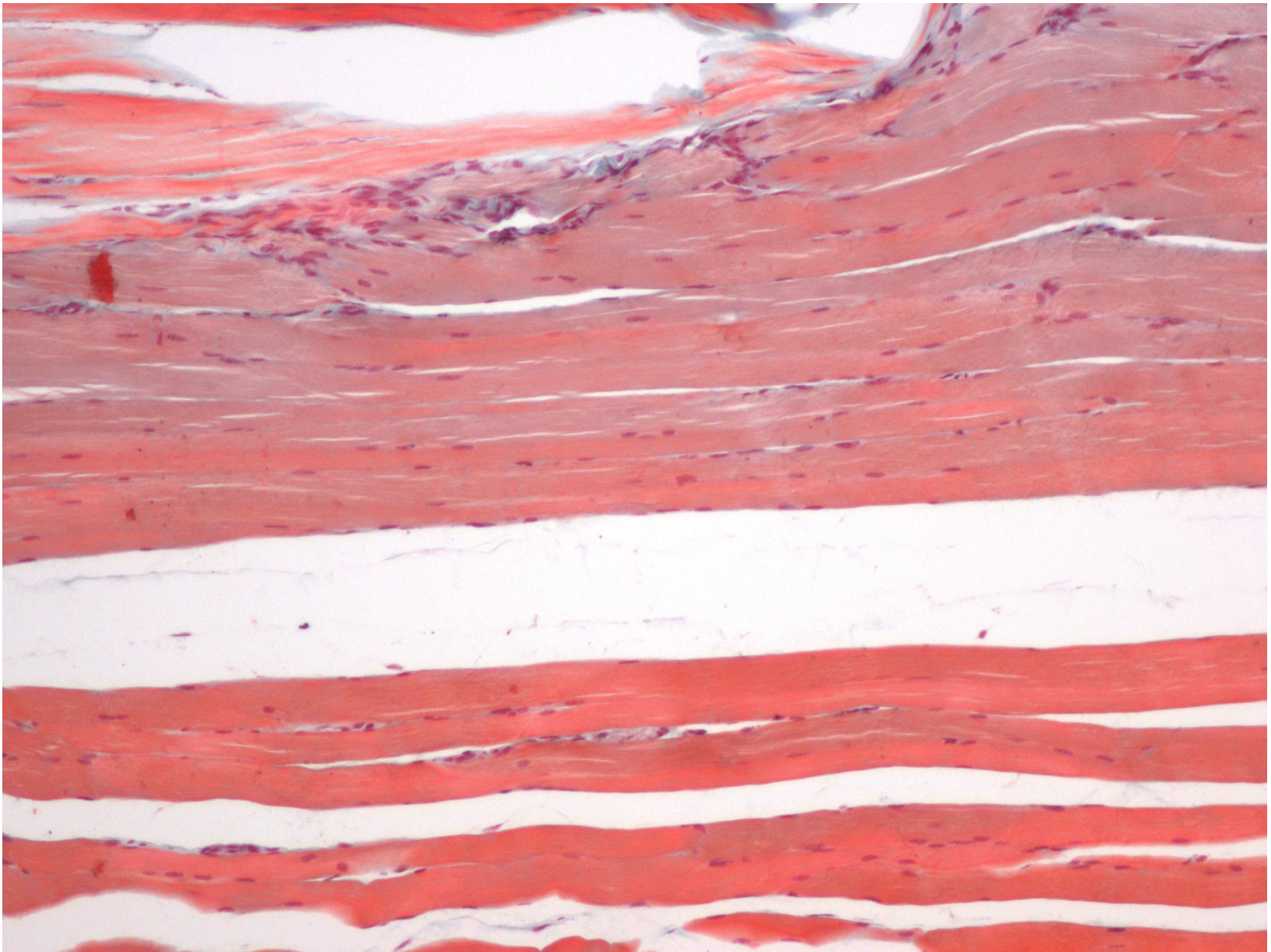

Skeletal Muscle (LS)



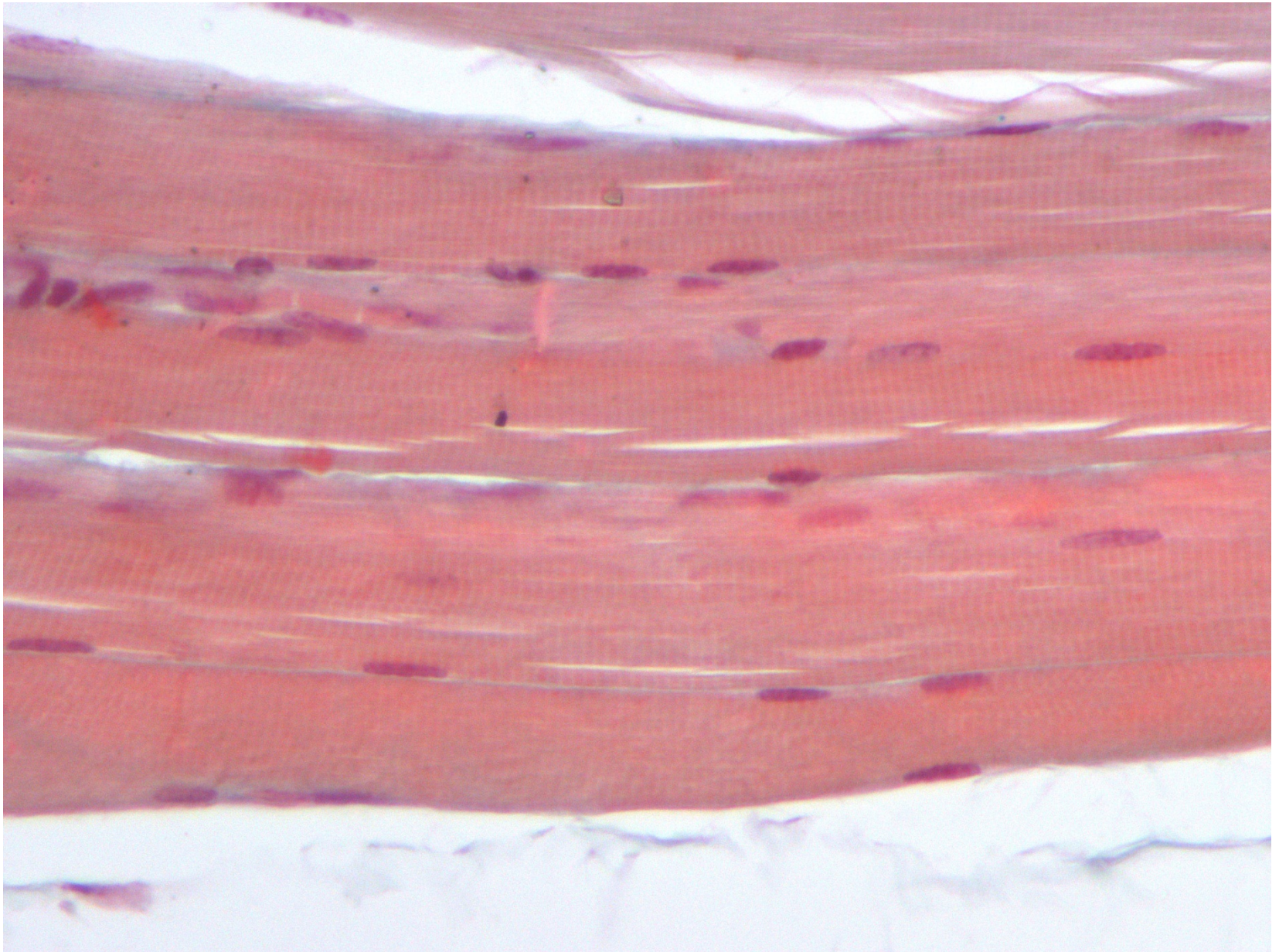

Skeletal Muscle (LS)



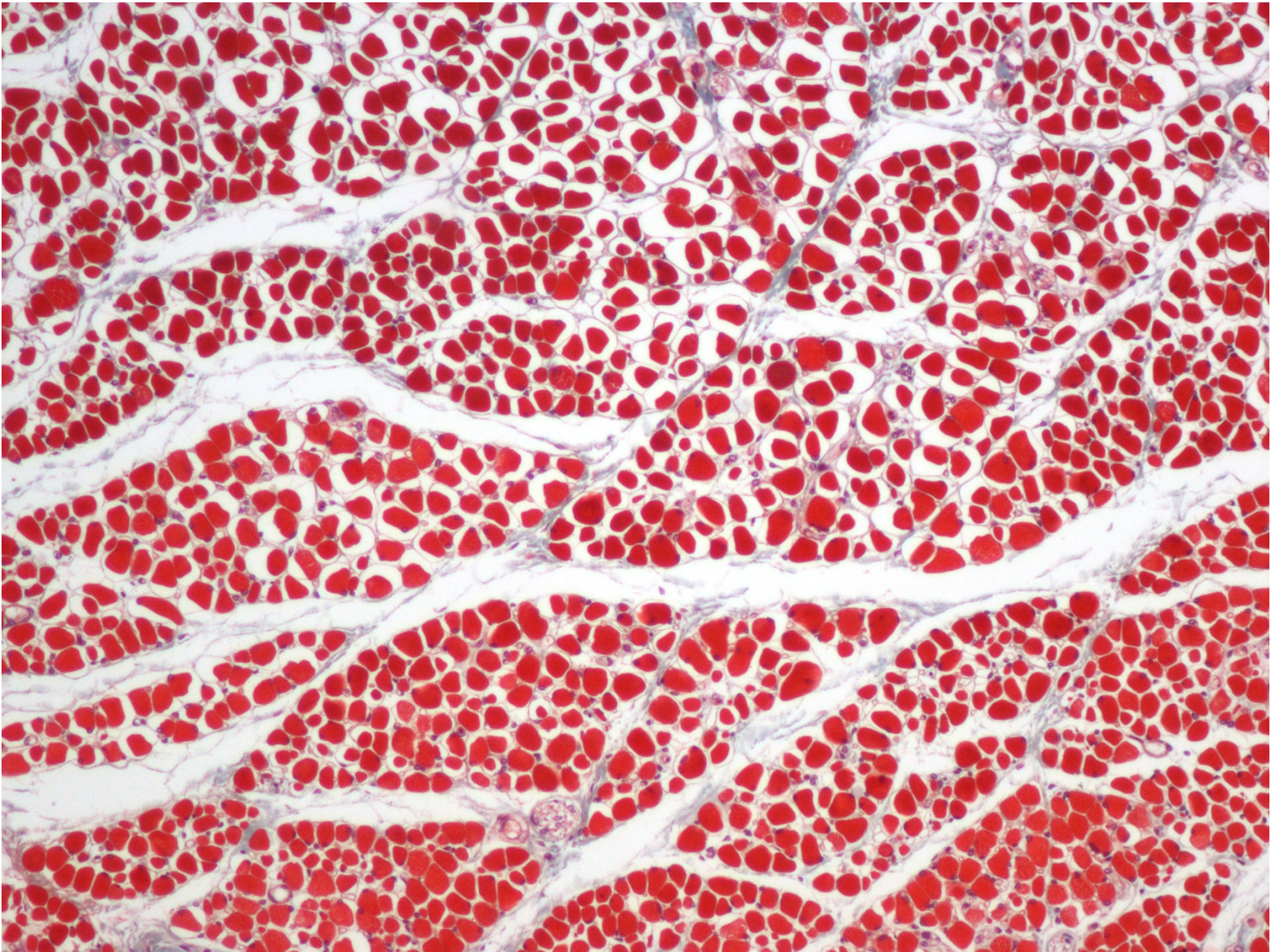

Skeletal Muscle (TS)



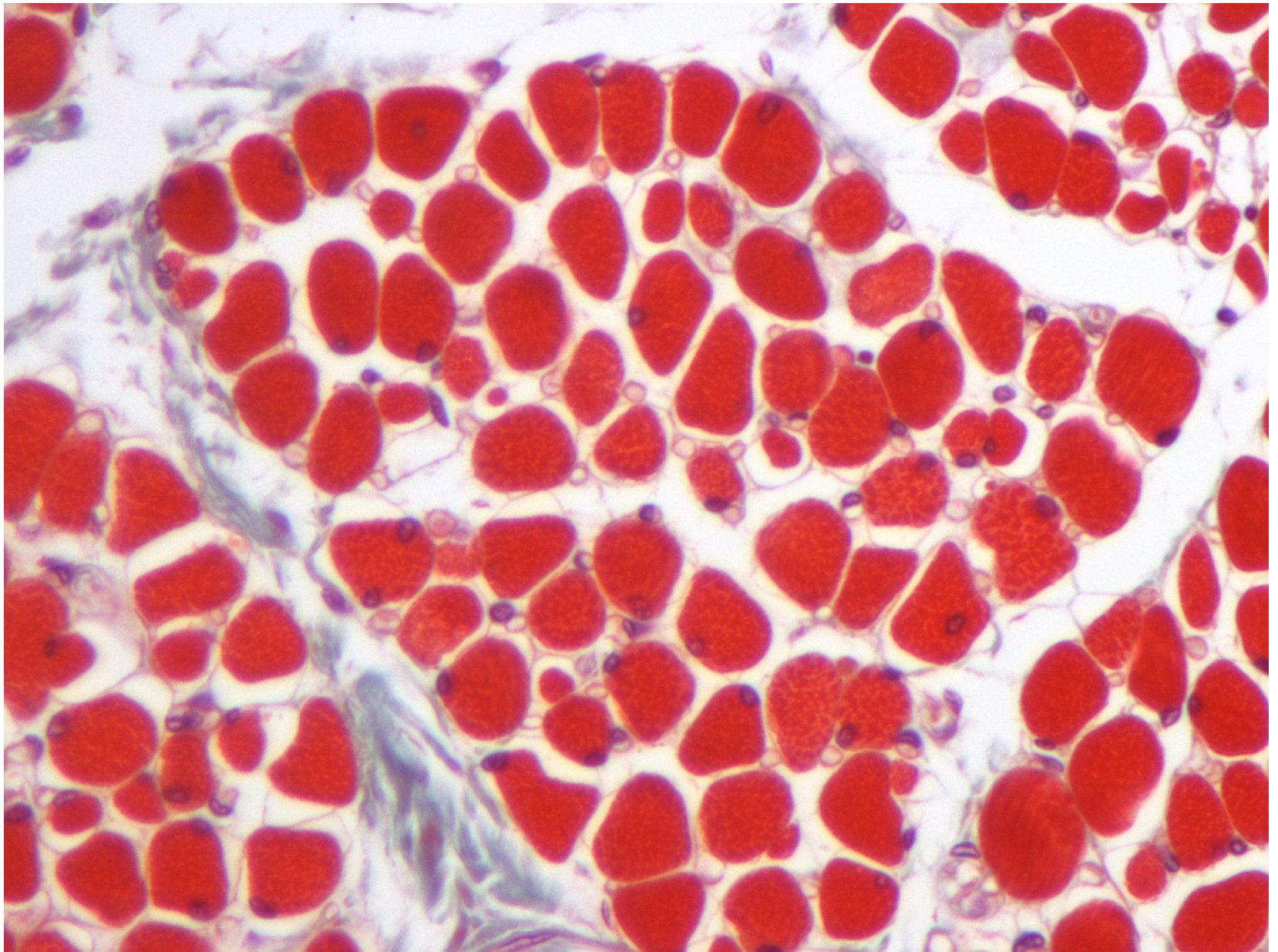

Skeletal Muscle (TS)



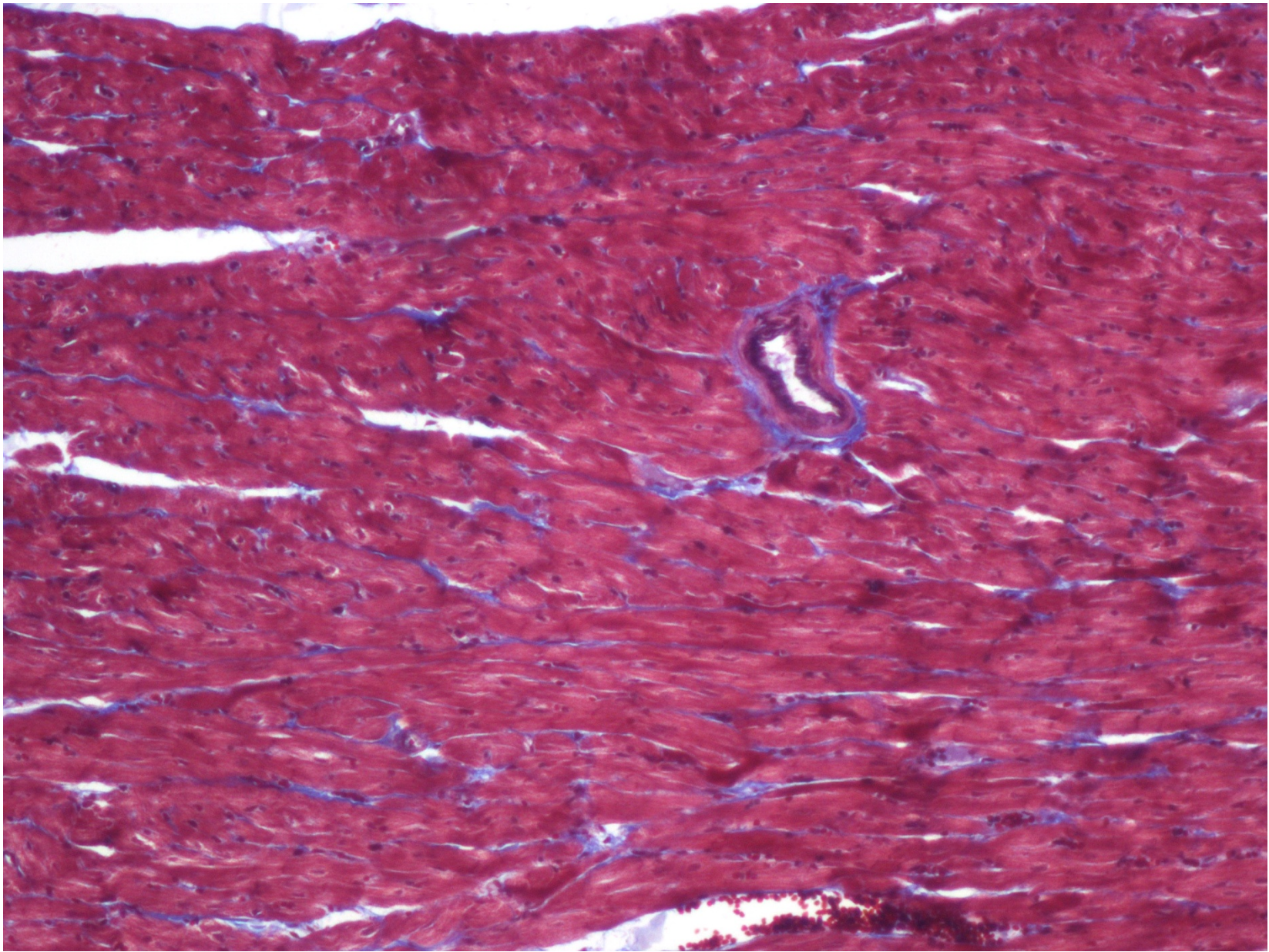

Cardiac Muscle



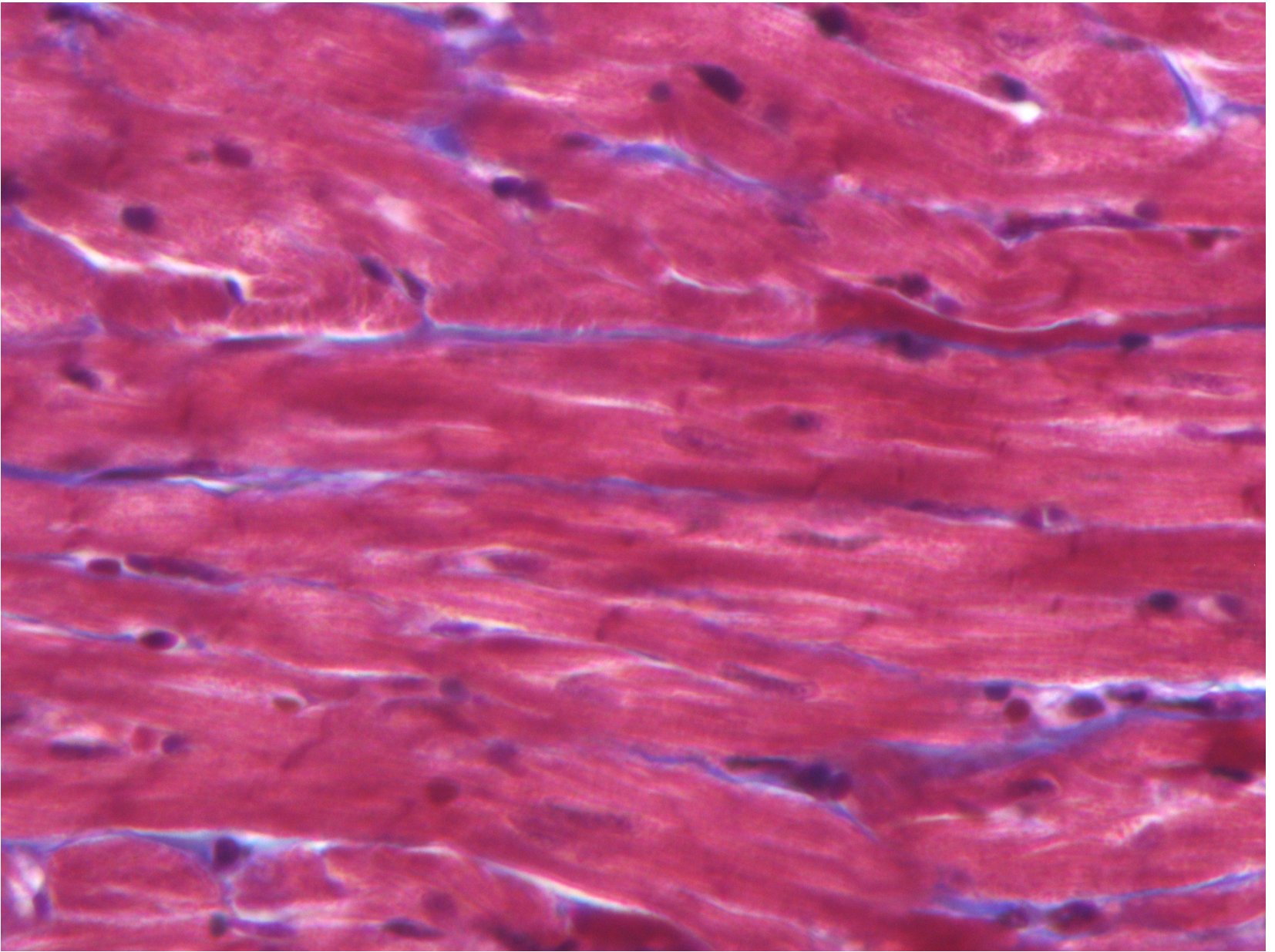

Cardiac Muscle



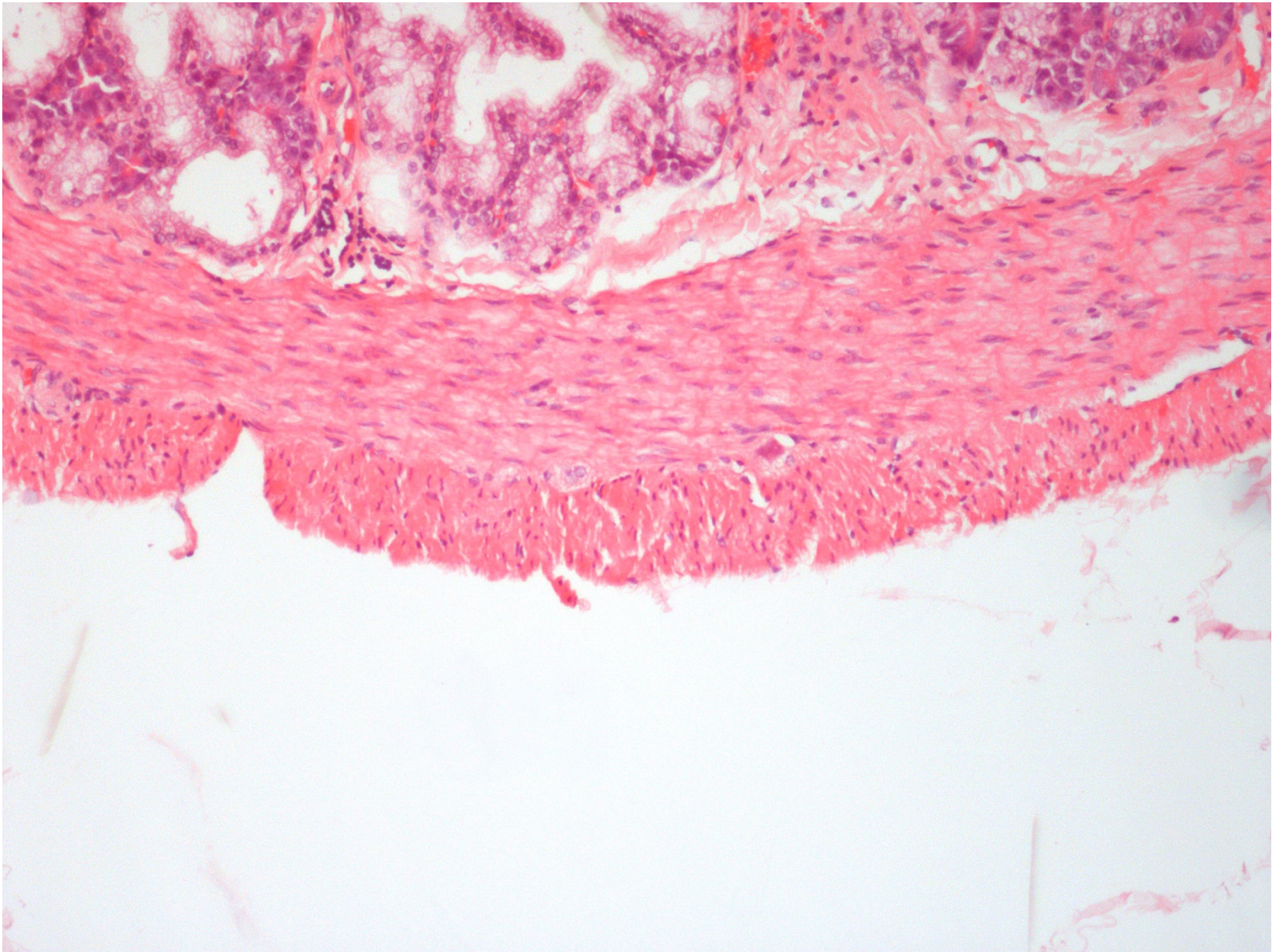

Smooth Muscle (LS & TS)



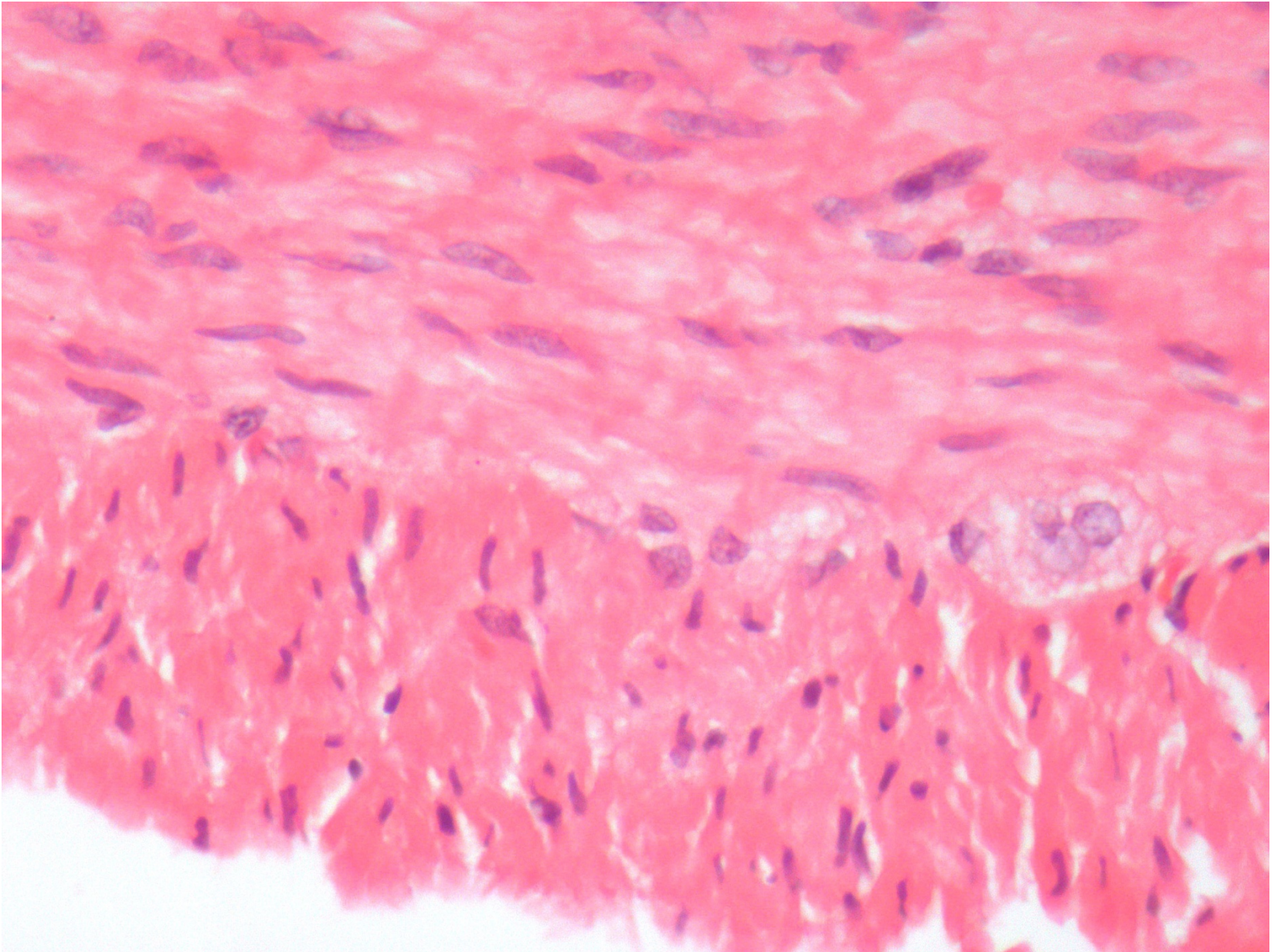

Smooth Muscle (LS & TS)