


RADIOLOGICAL ANATOMY OF THE VERTEBRAE

Practical (1)
Radiology

Which of following radiological modalities can be used in imaging the vertebra?

- A. X ray
- B. CT scan
- C. Nuclear scan
- D. MRI
- E. US

ALL can be used

Coronal Plane

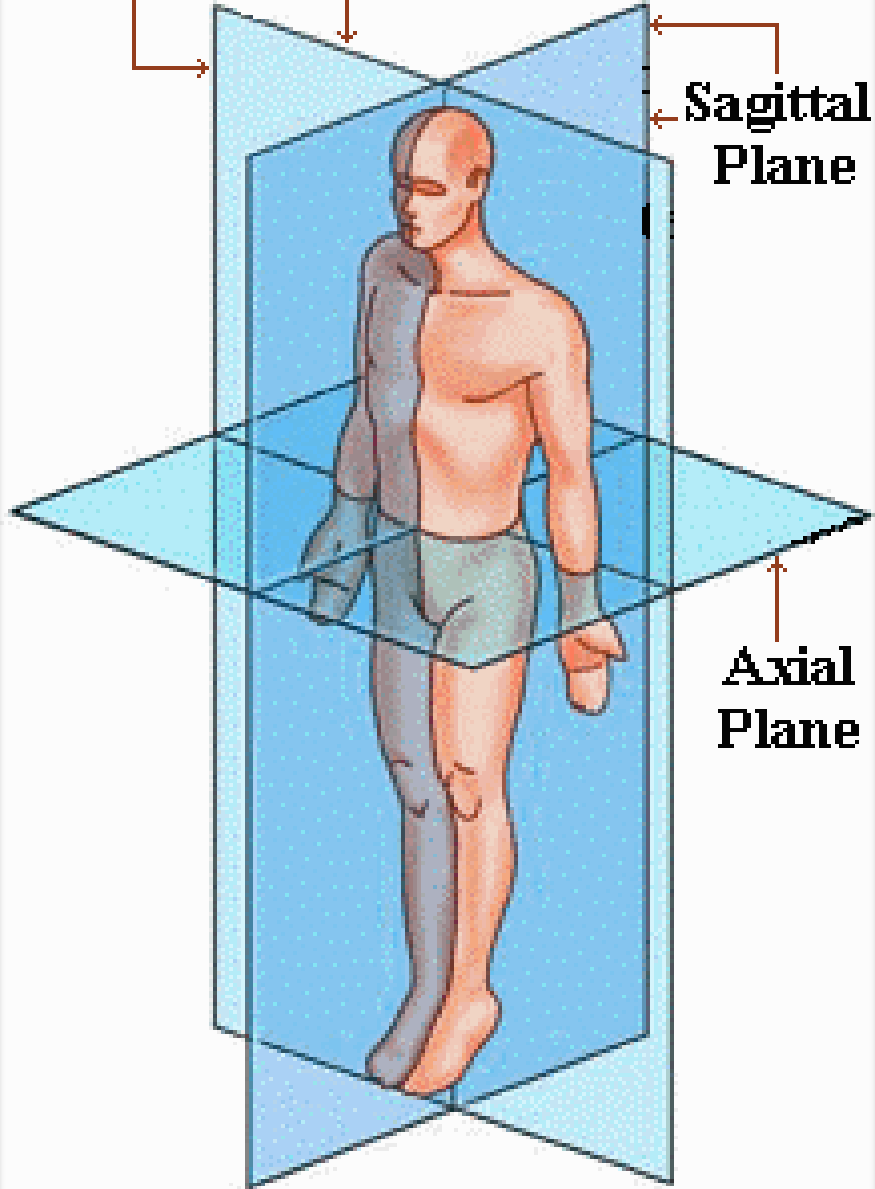

Sagittal Plane

Axial Plane

X-ray

Cervical spine

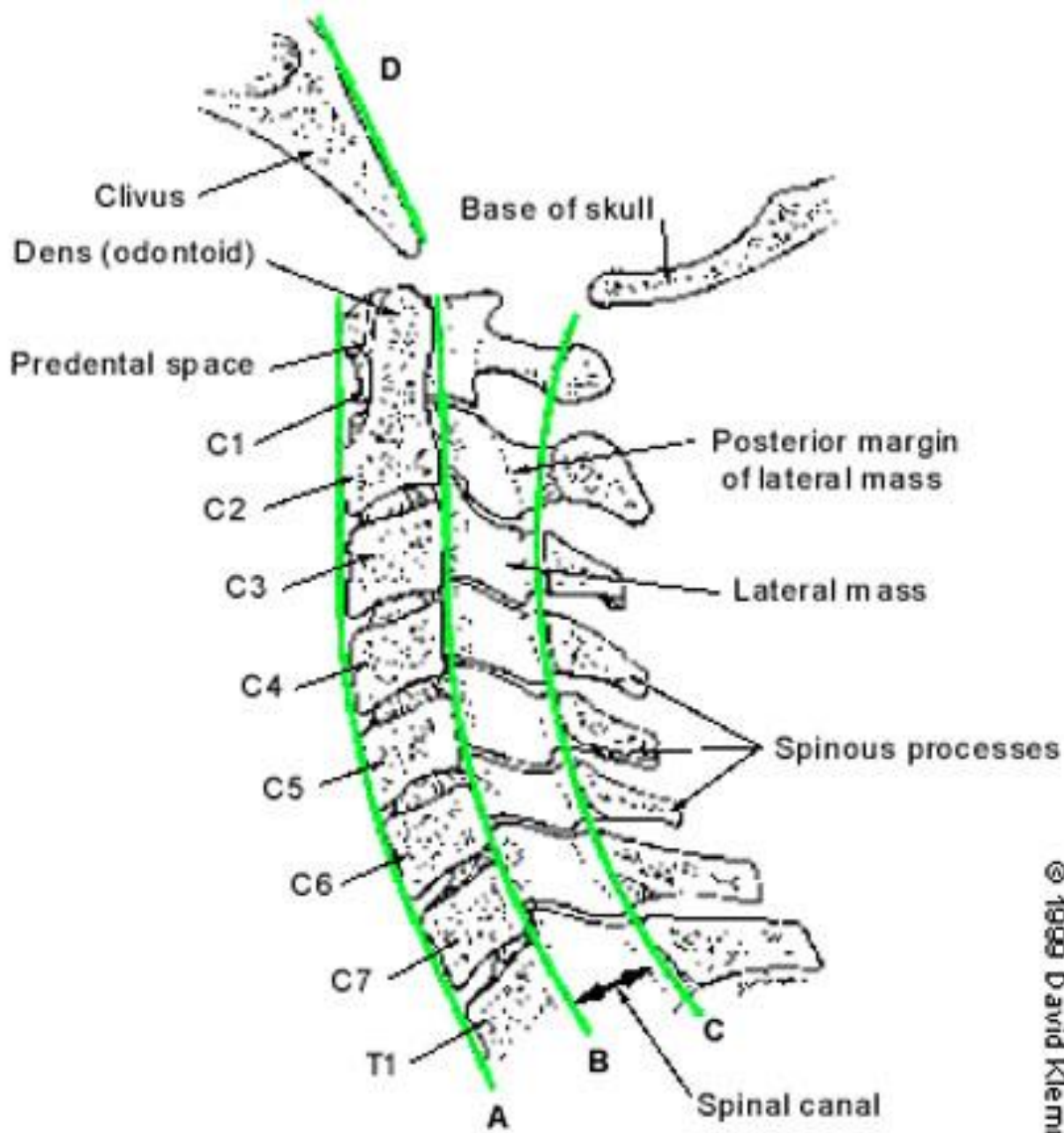

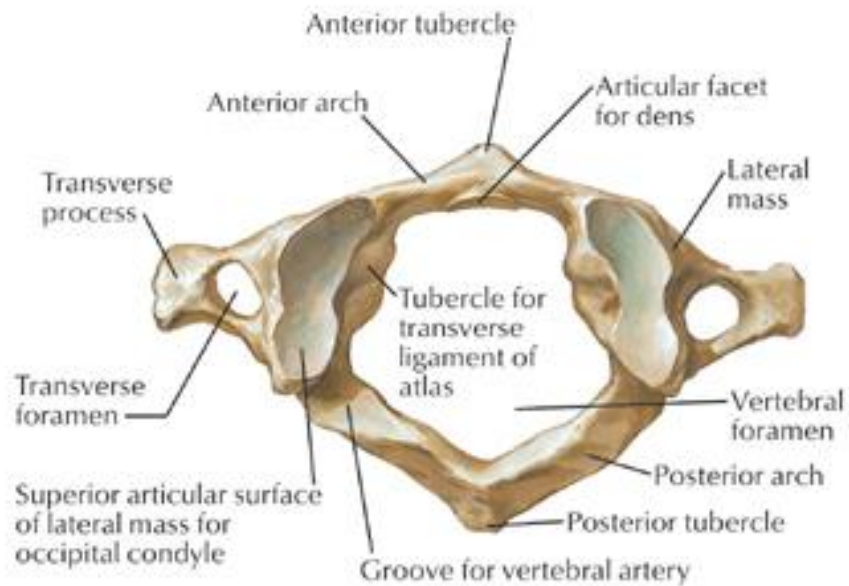

Atlas (C1): superior view



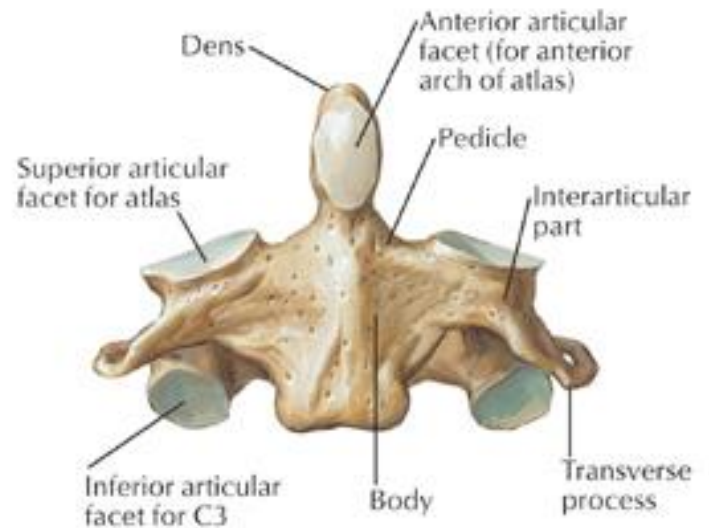

Axis (C2): anterior view

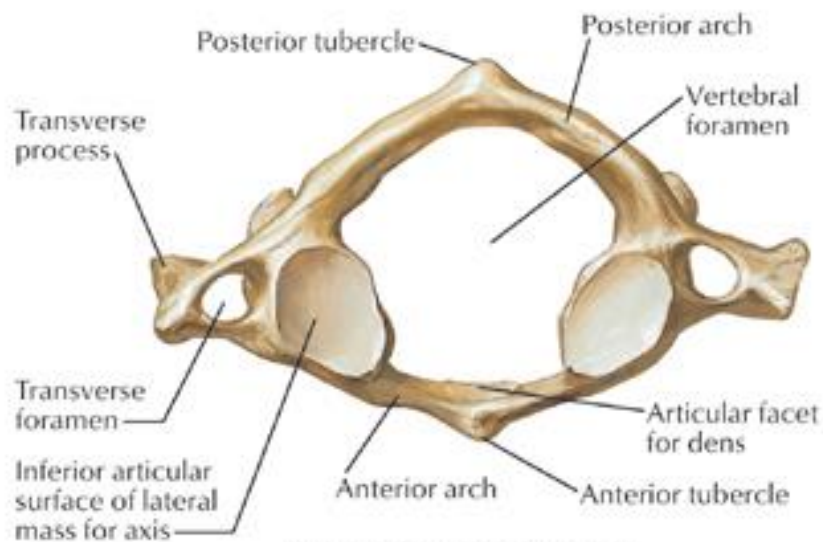

Atlas (C1): inferior view



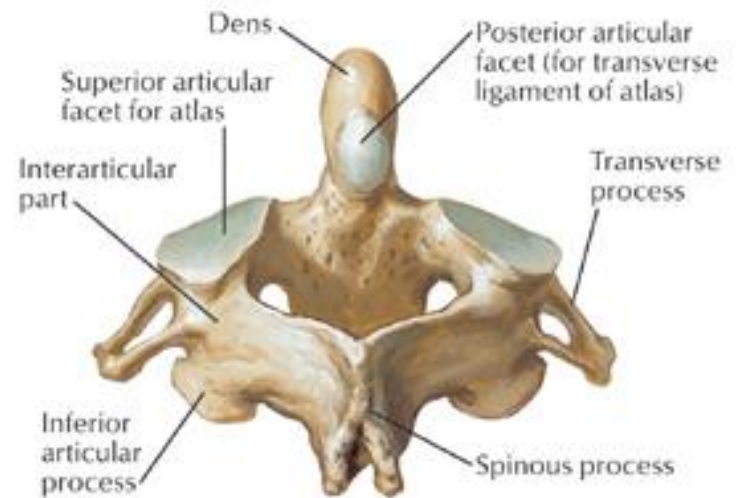

Axis (C2): posterosuperior view



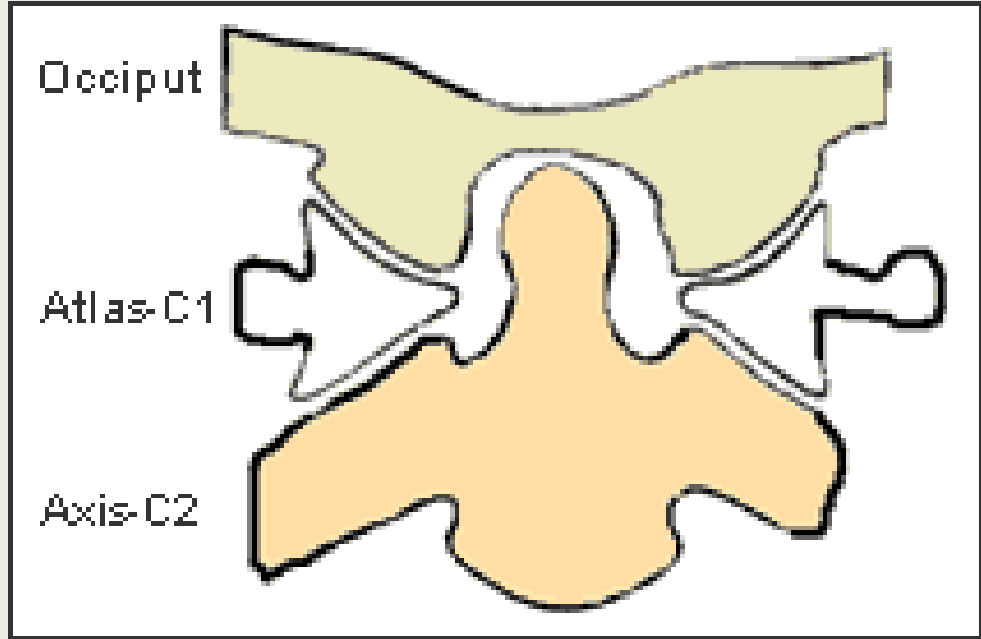

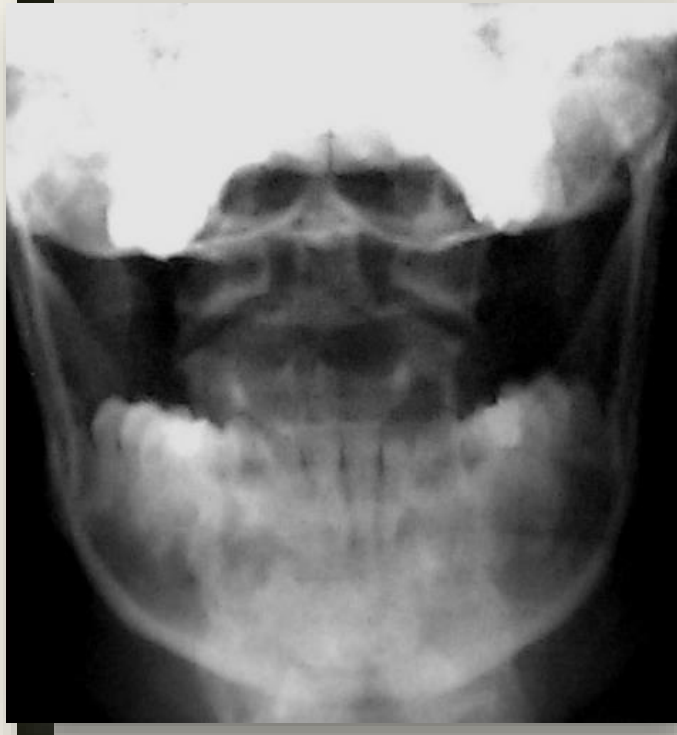

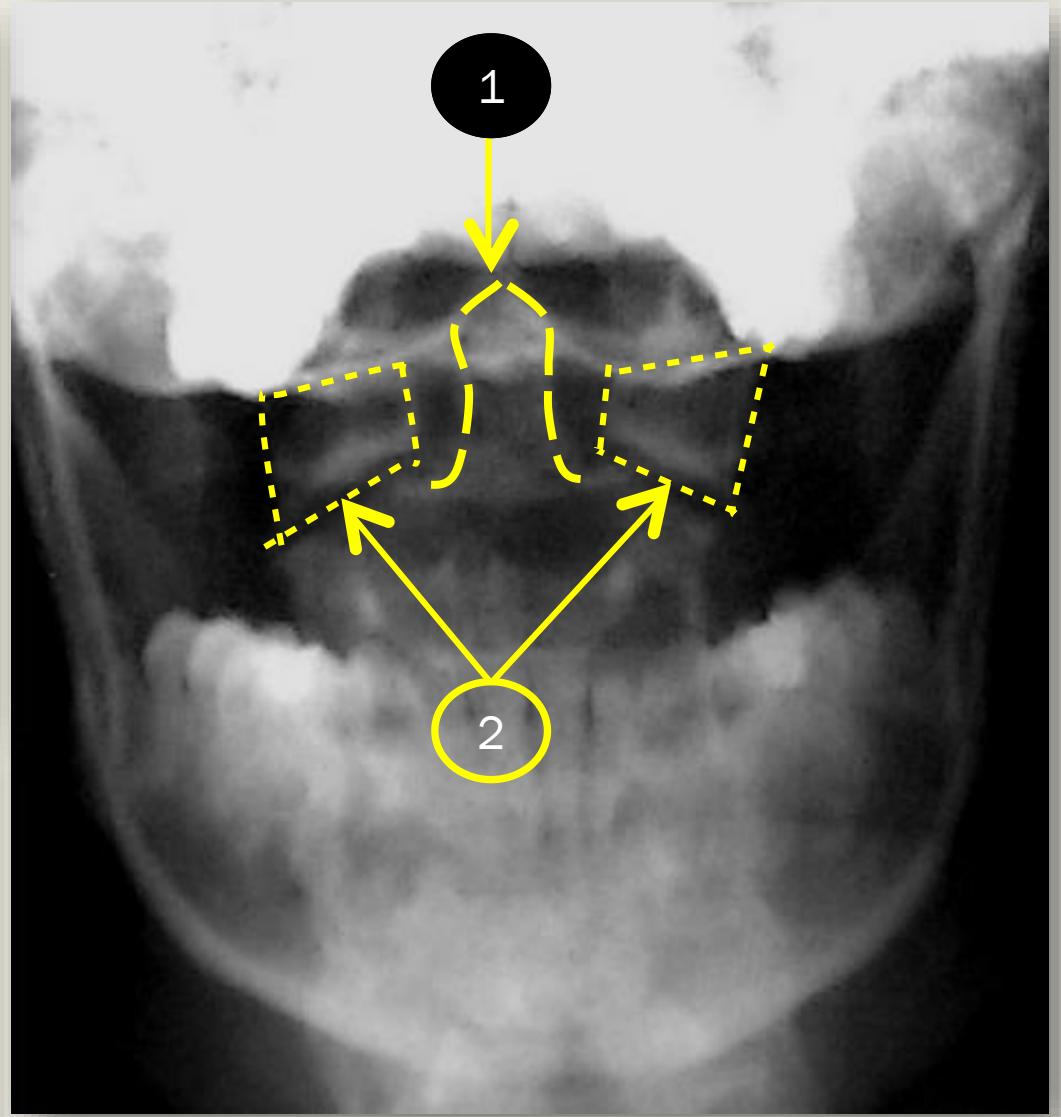

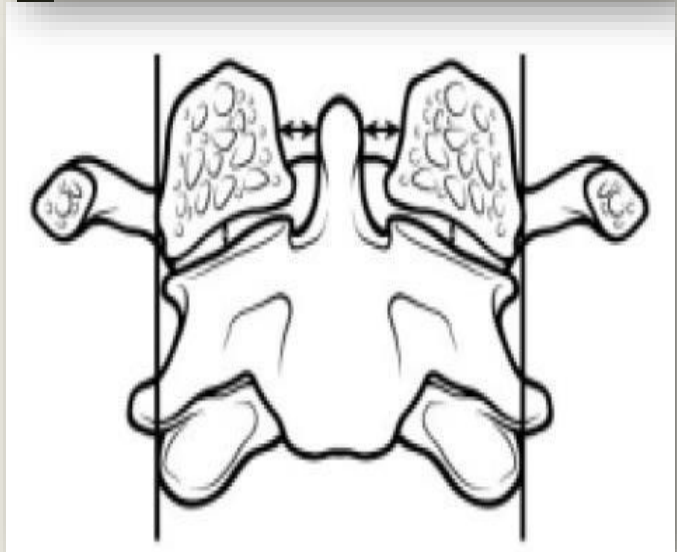

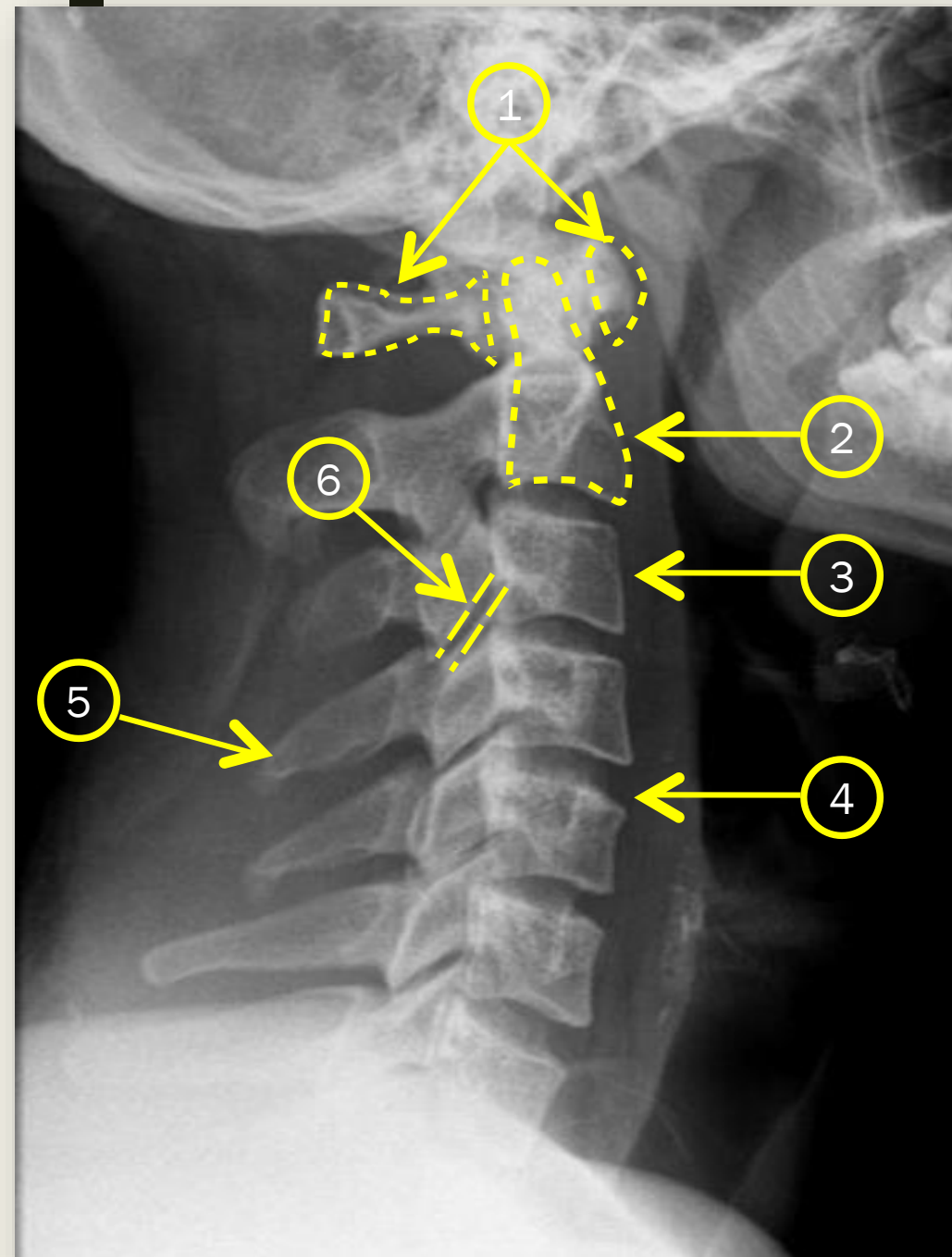

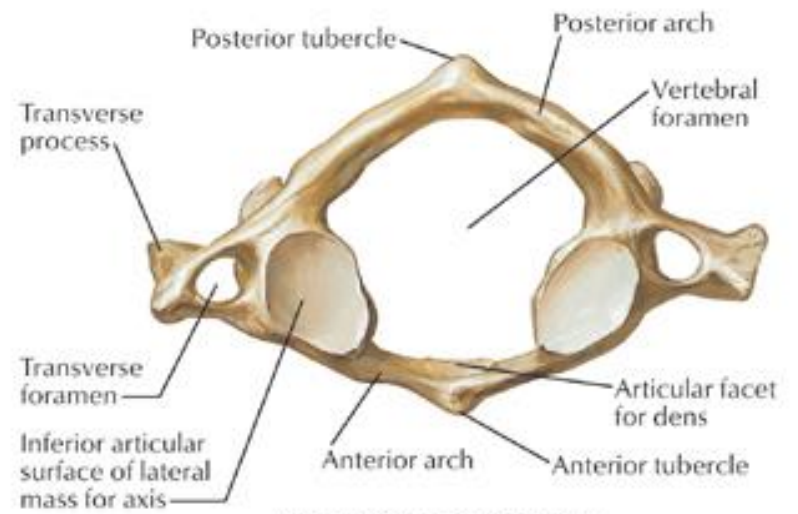

Atlas (C1): inferior view



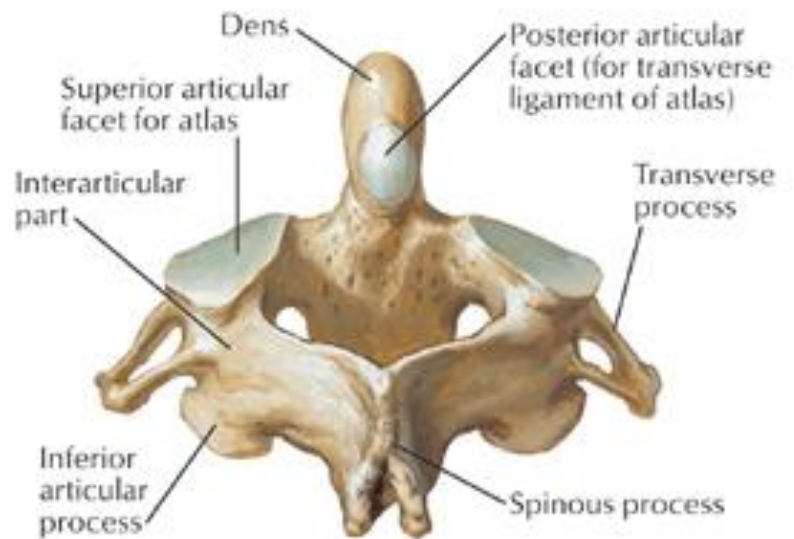

Axis (C2): posterosuperior view



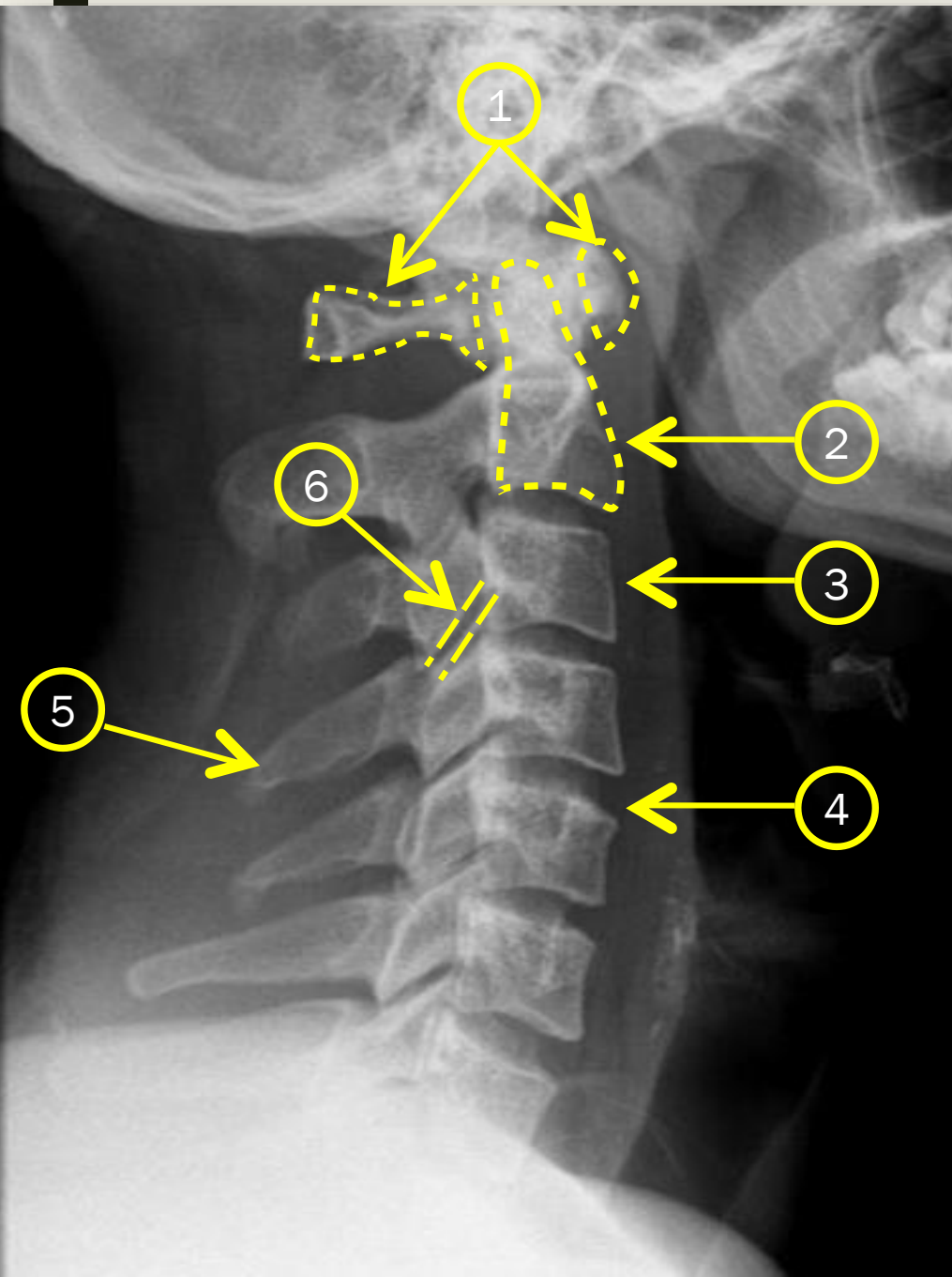

1. C1

2. C2

3. C3

4. Intervertebral disc

5. Spinous process of
C4

6. Facet joint





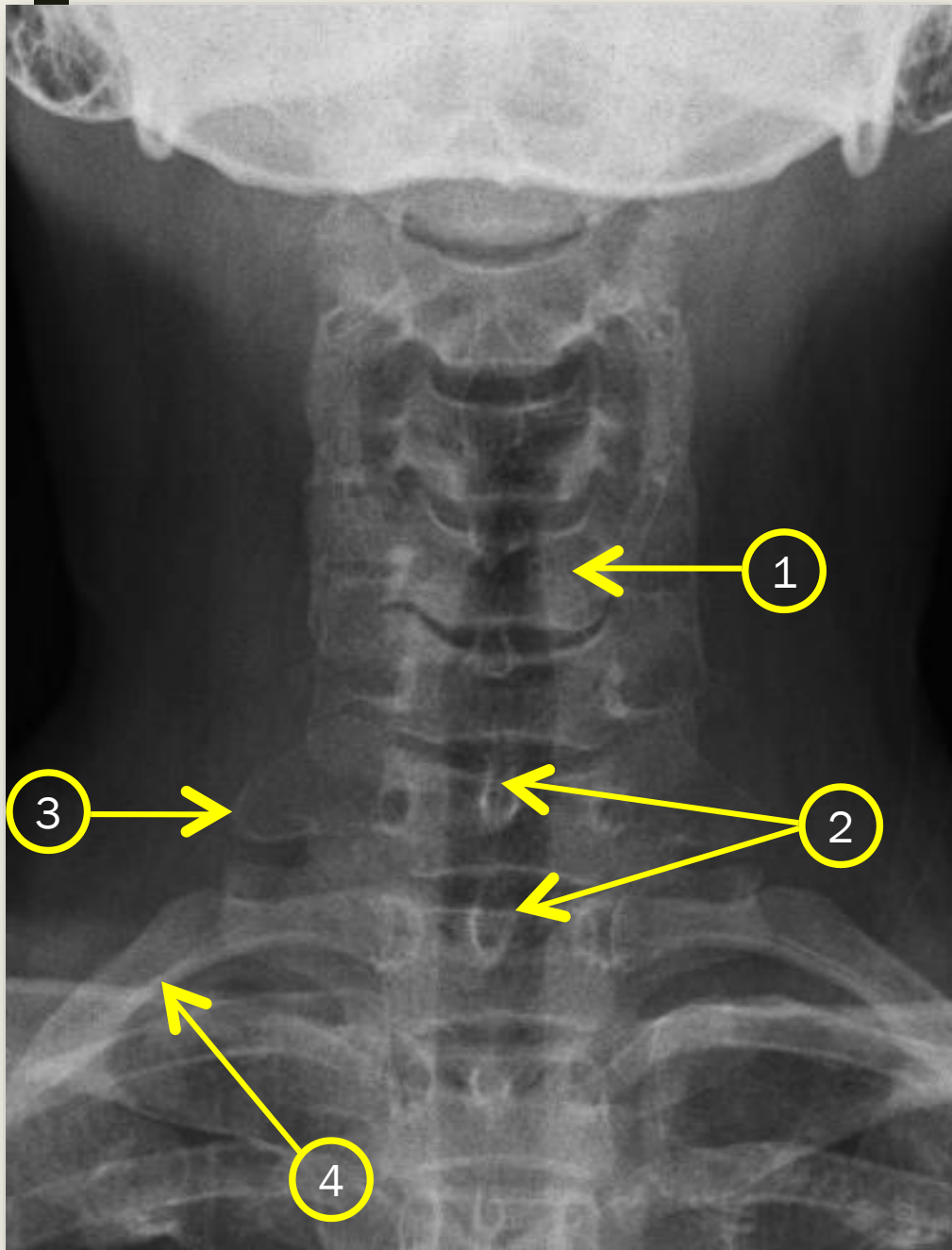

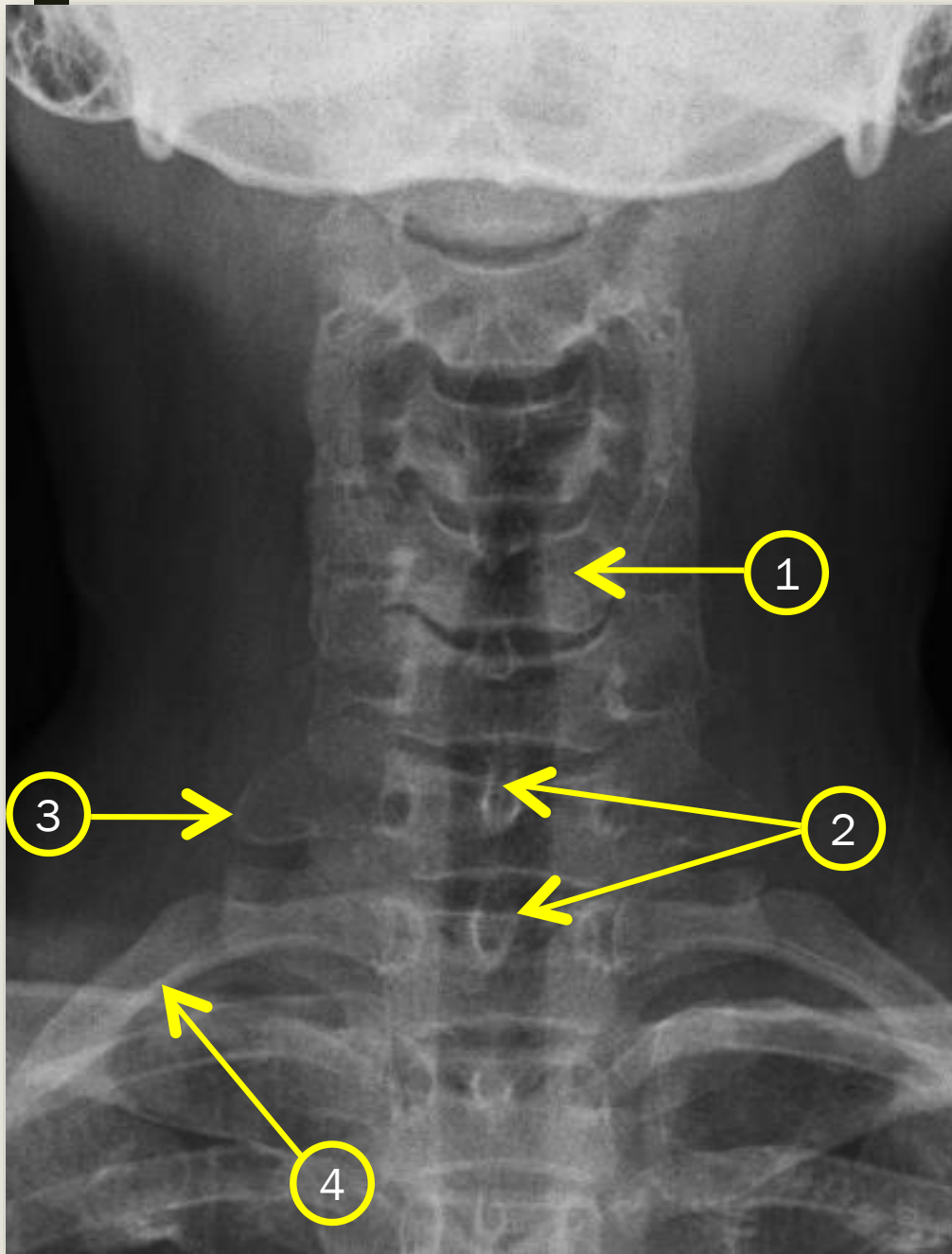

1. Vertebral body C5
2. Spinous process
3. Transverse process
4. First rib

AP
Open Mouth View

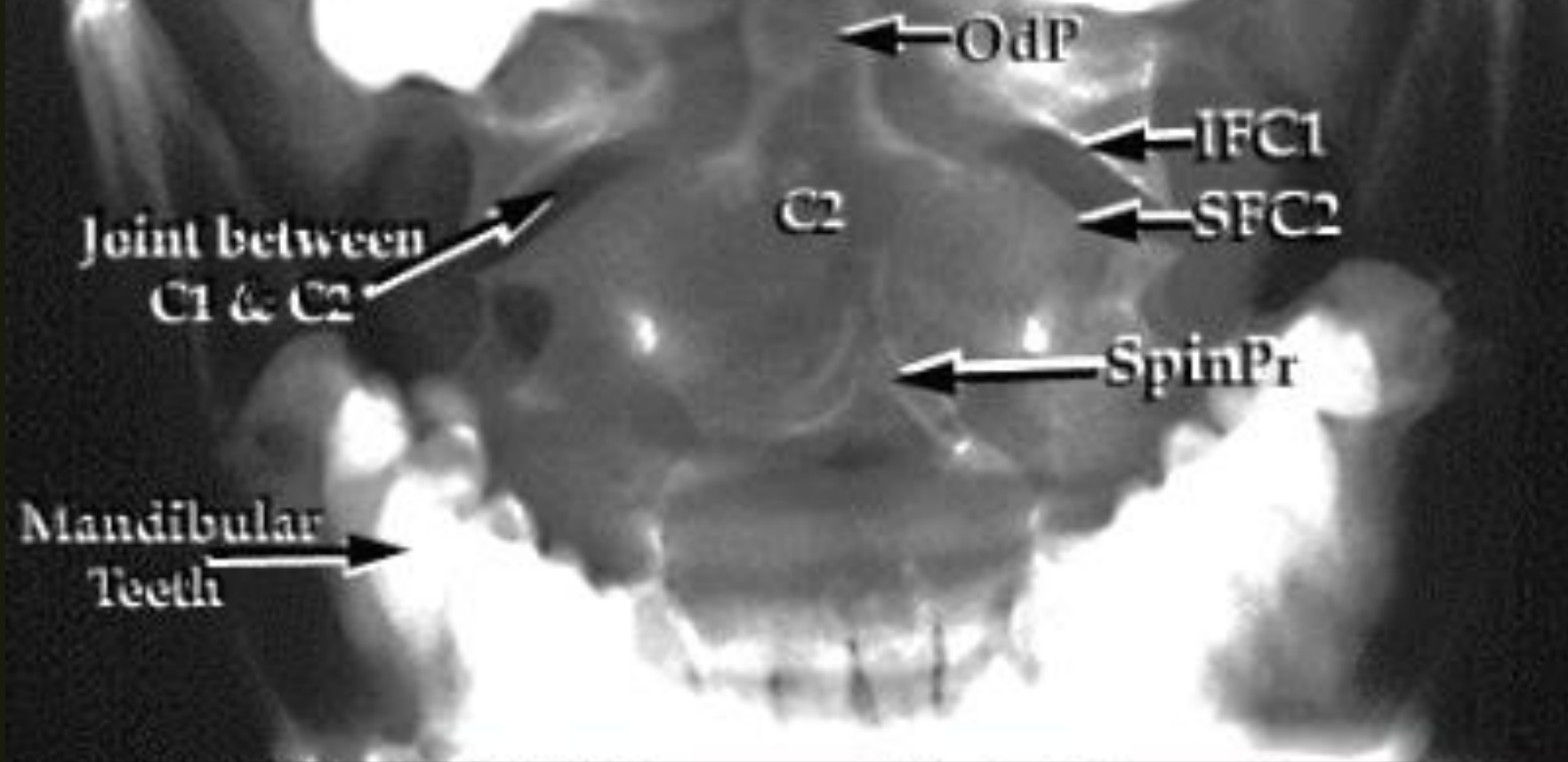

OdP=Odontoid Process (dens)
IFC1=Inferior Facet of C1
SFC2=Superior Facet of C2

SpinPr=Spinous Process of C2
C2=Cervical Vertebra 2 (Axis)

Thoracic spine





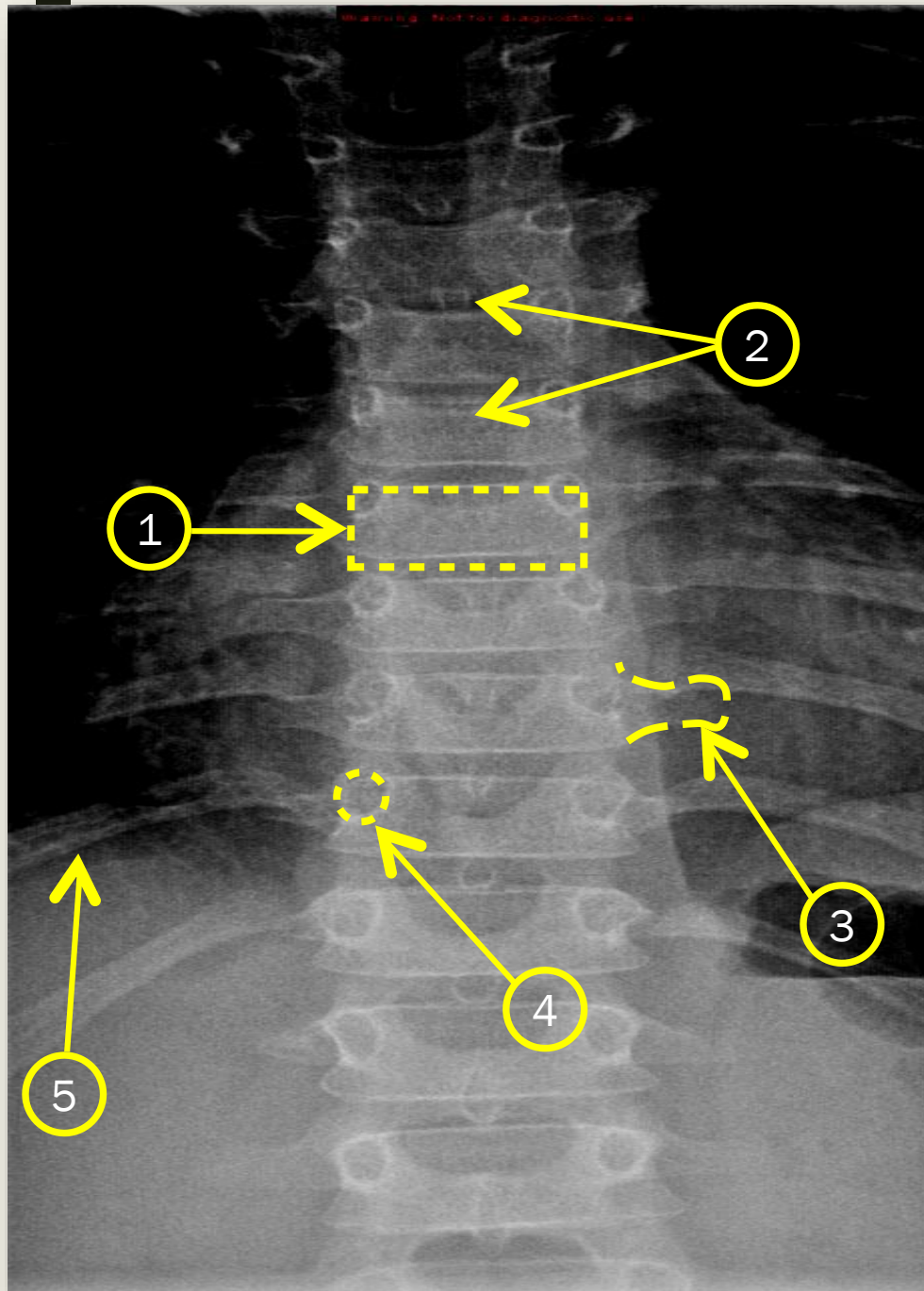

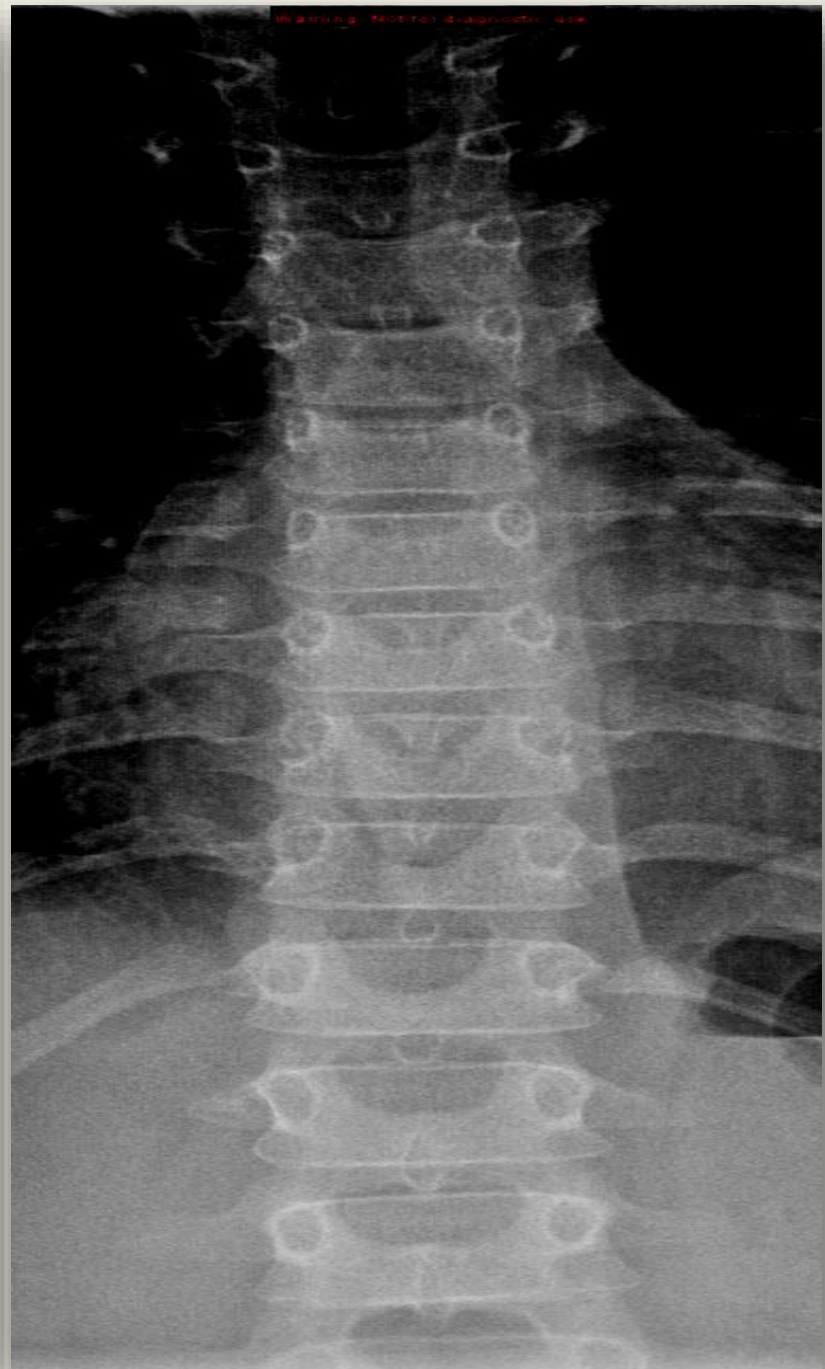

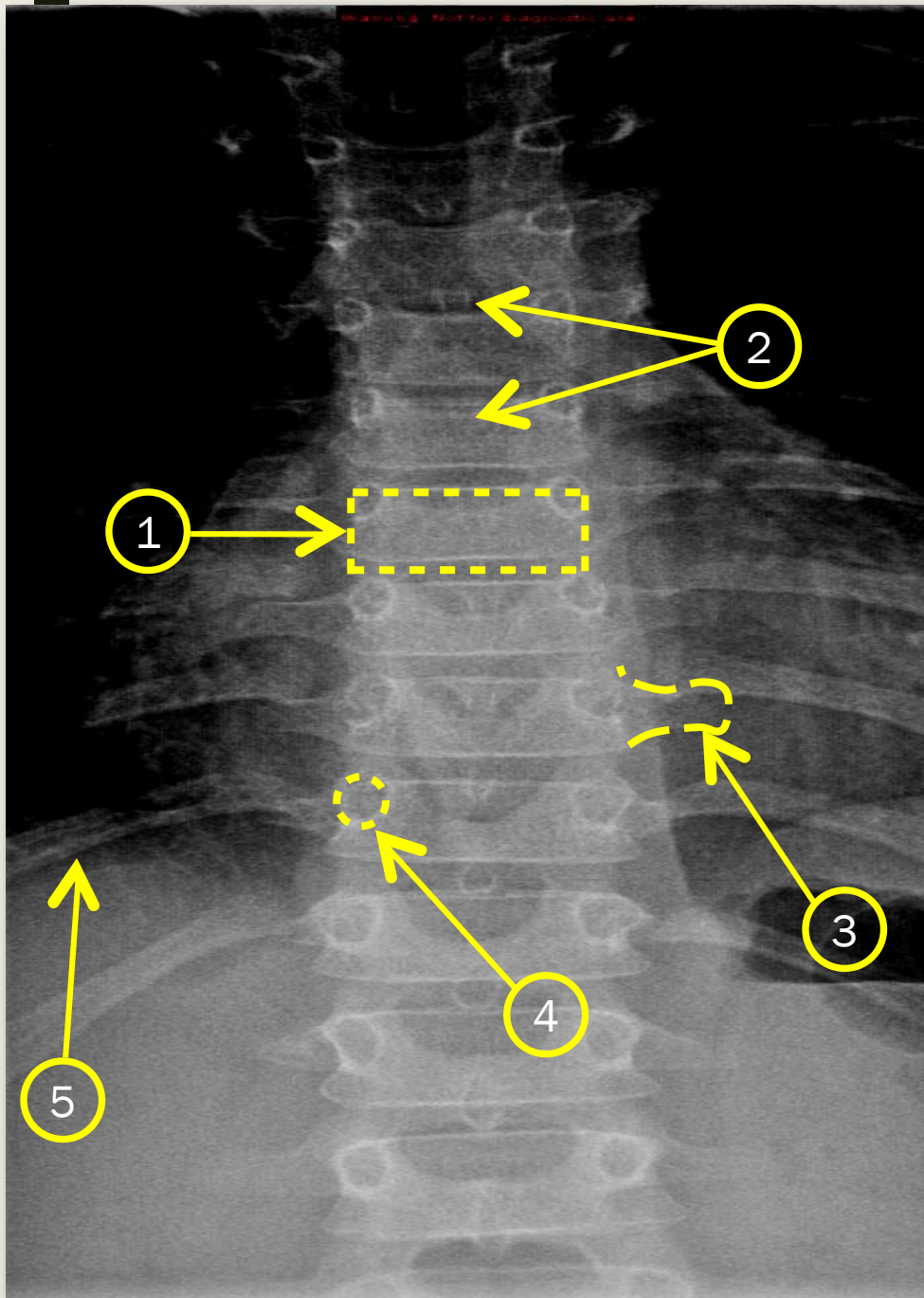

1. Vertebral body
2. Spinous process
3. Transverse process
4. Pedicle
5. Rib



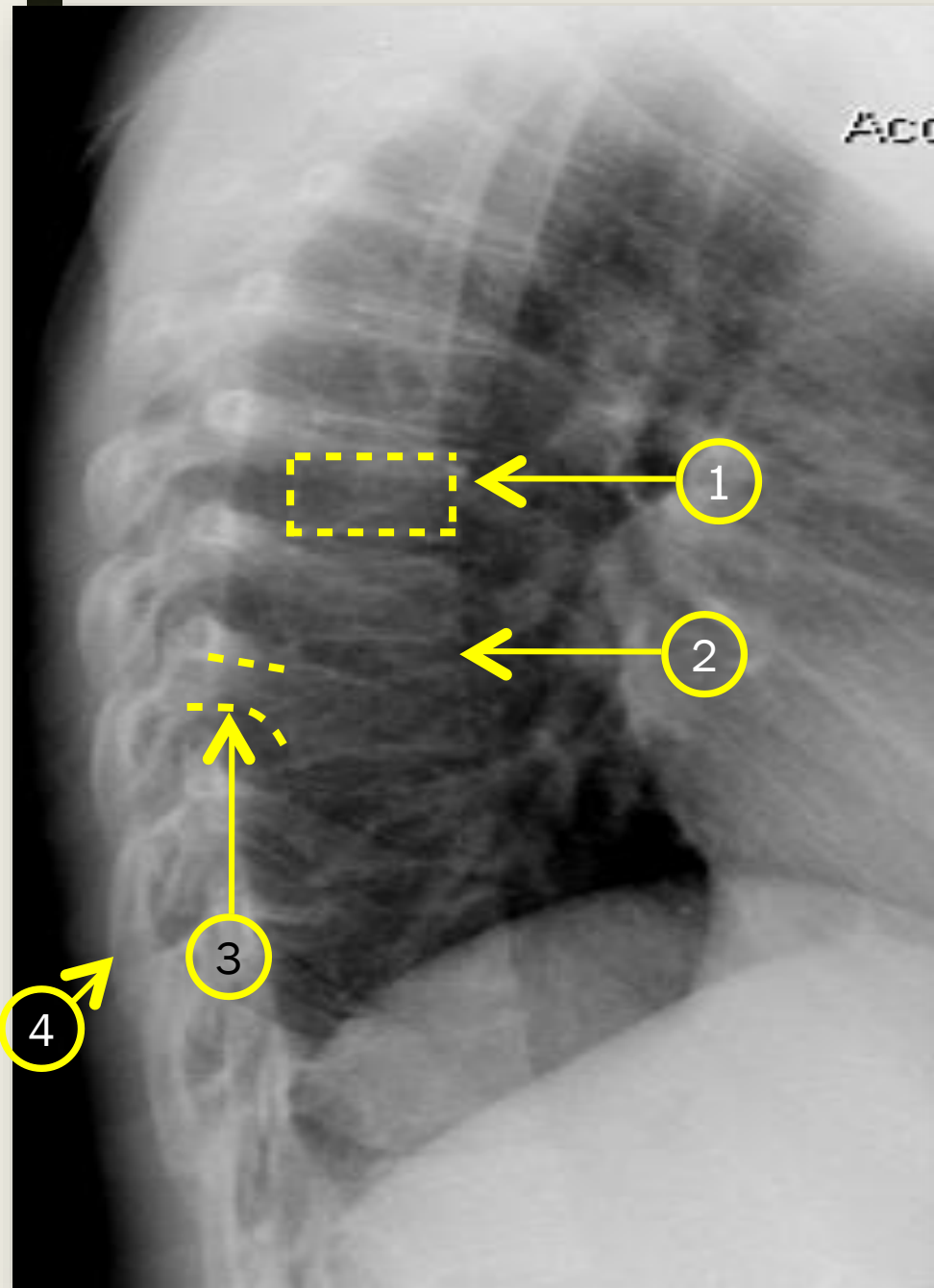

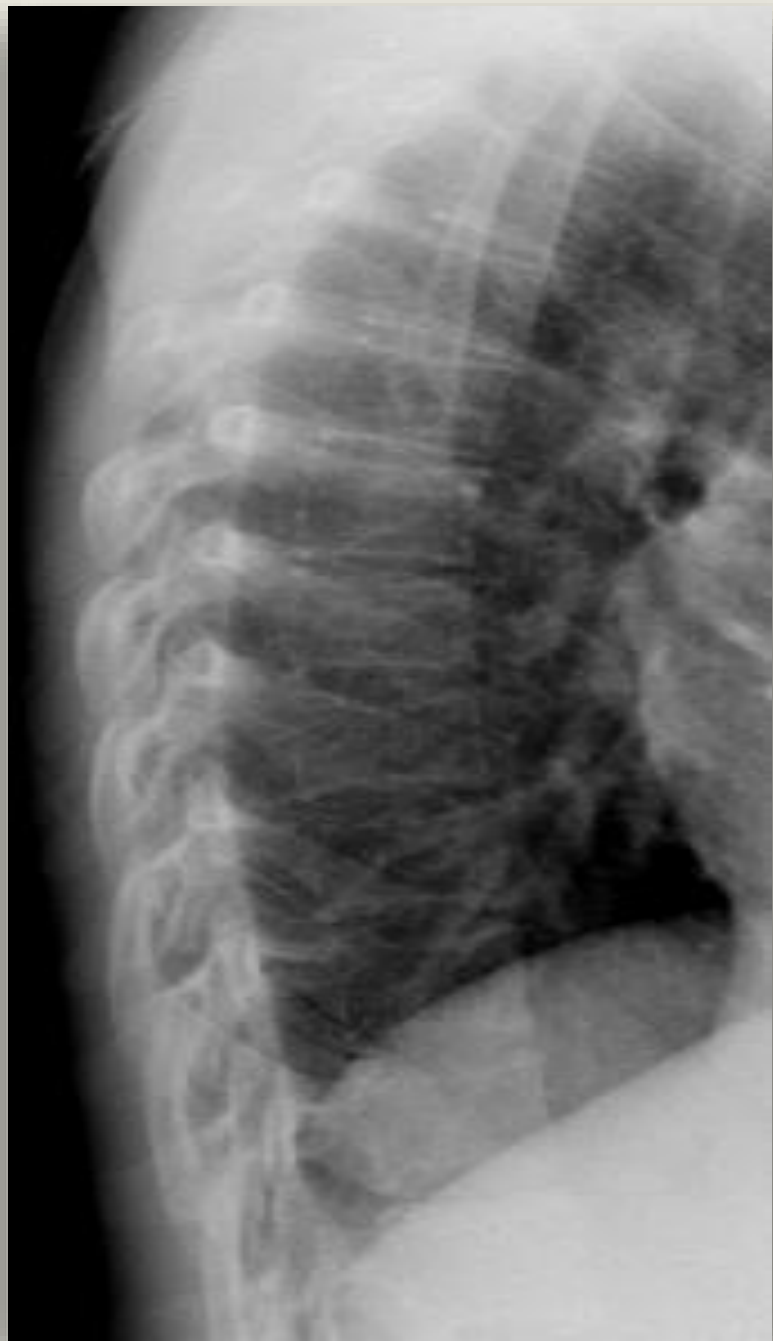

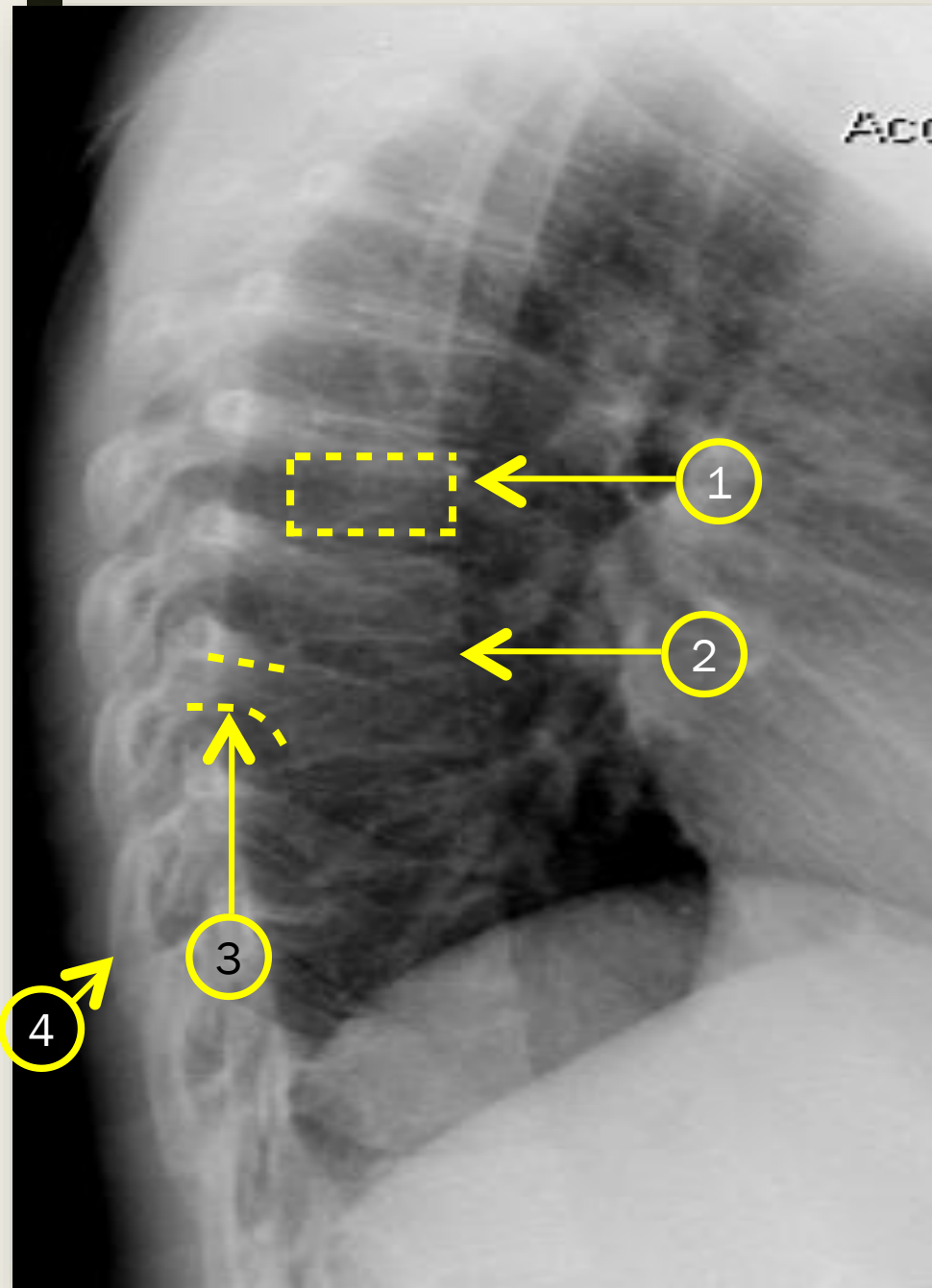

1. Vertebral body
2. Intrvertebral disc
3. Pedicle
4. Rib

Lumbar spine



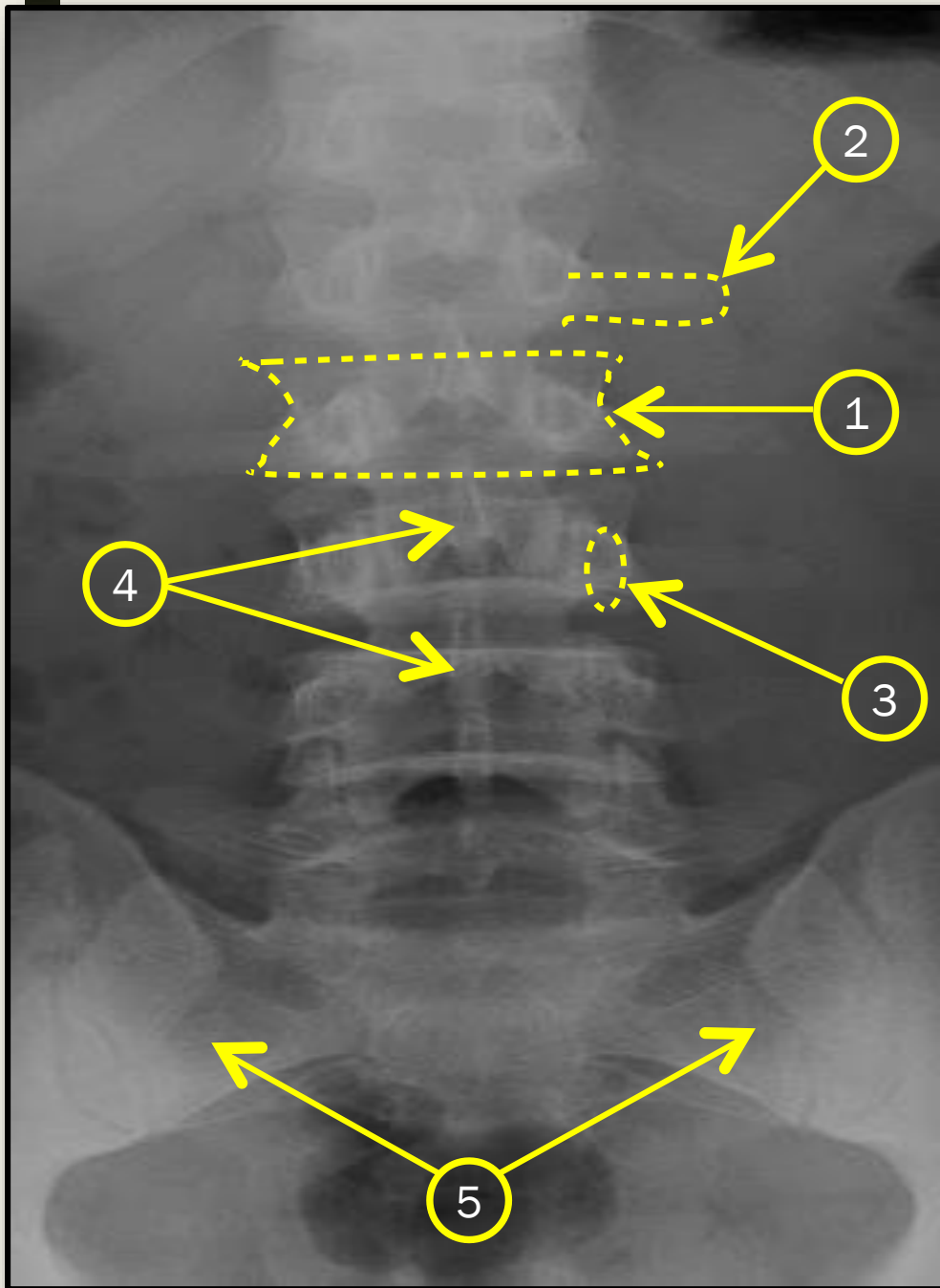

1. Vertebral body
2. Transverse process
3. Pedicle
4. Spinous process
5. Sacrum





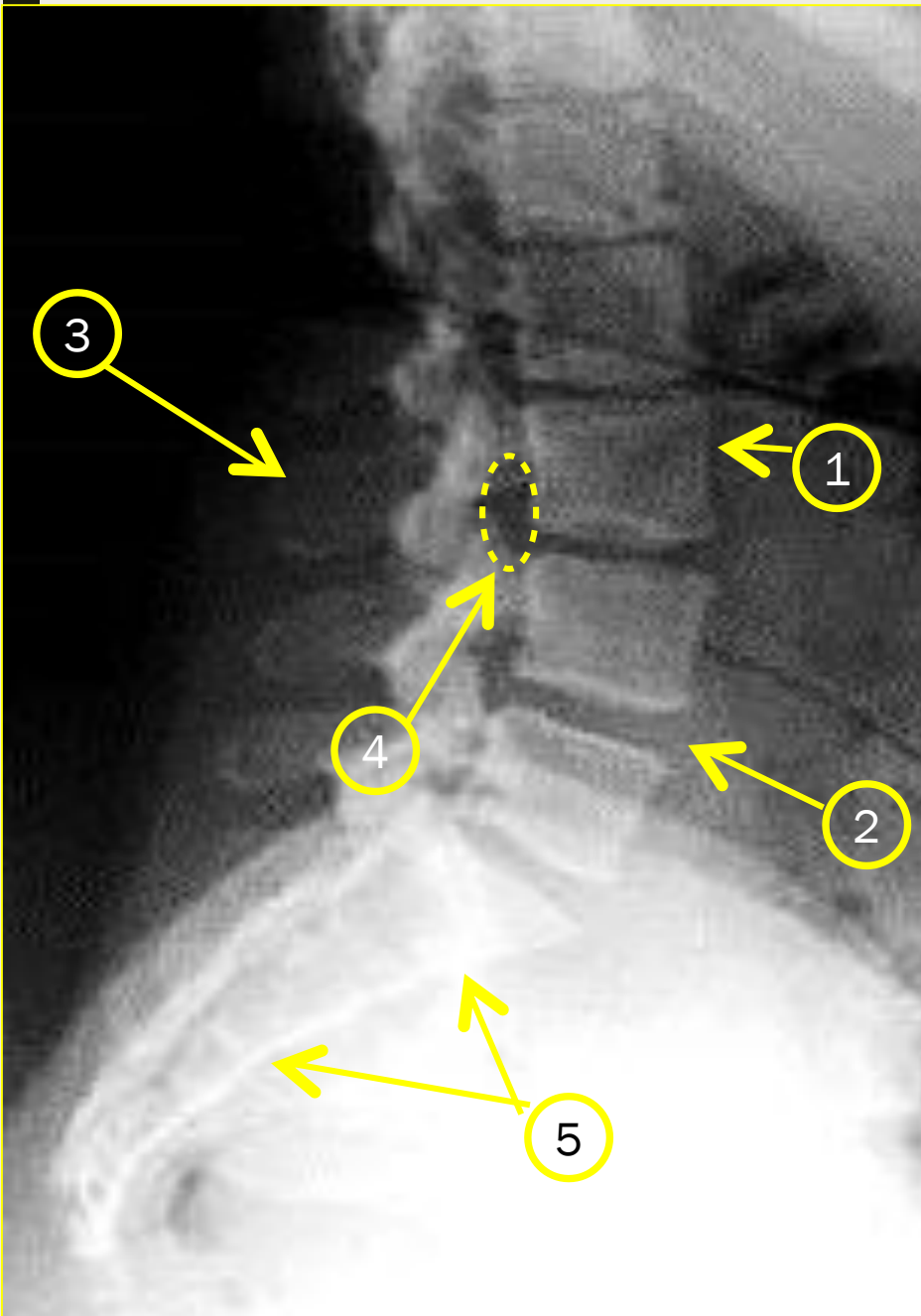

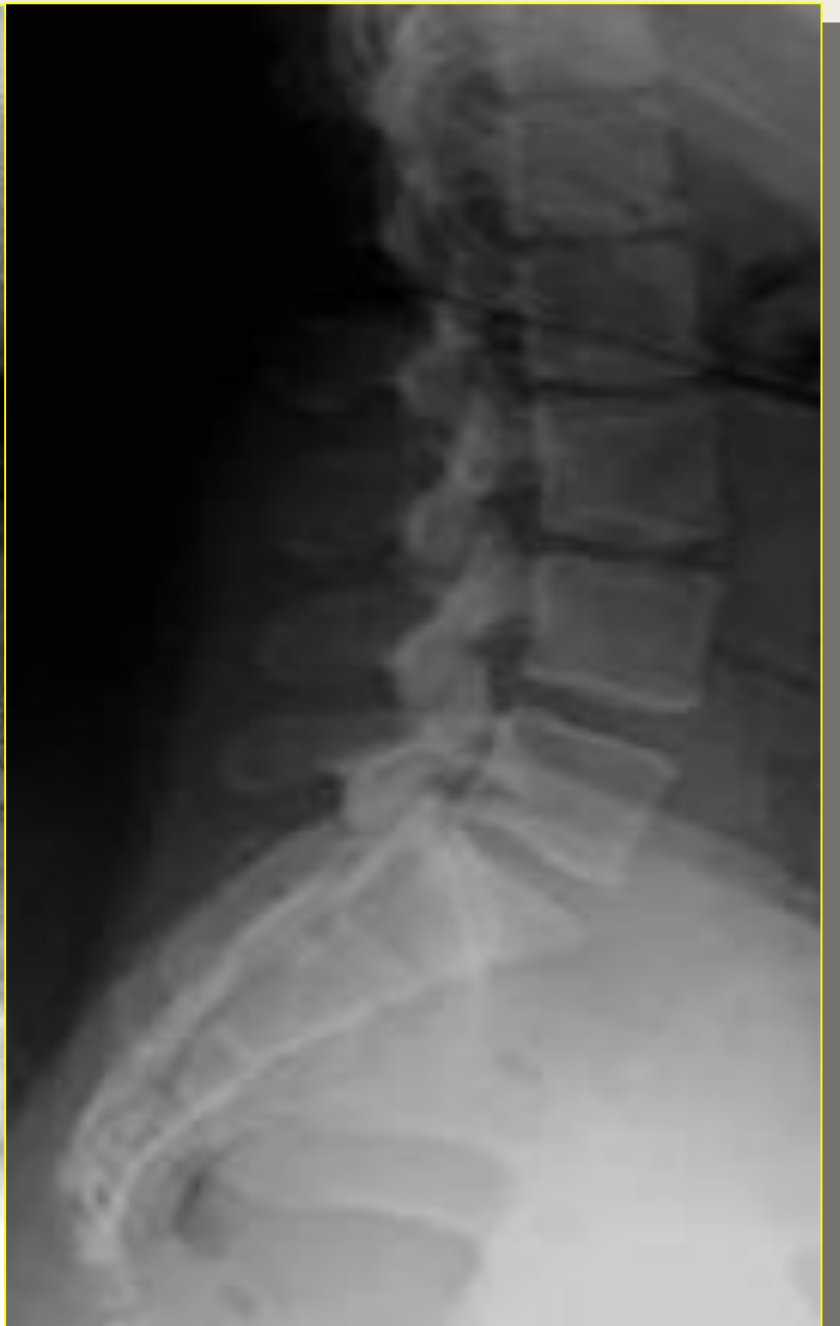

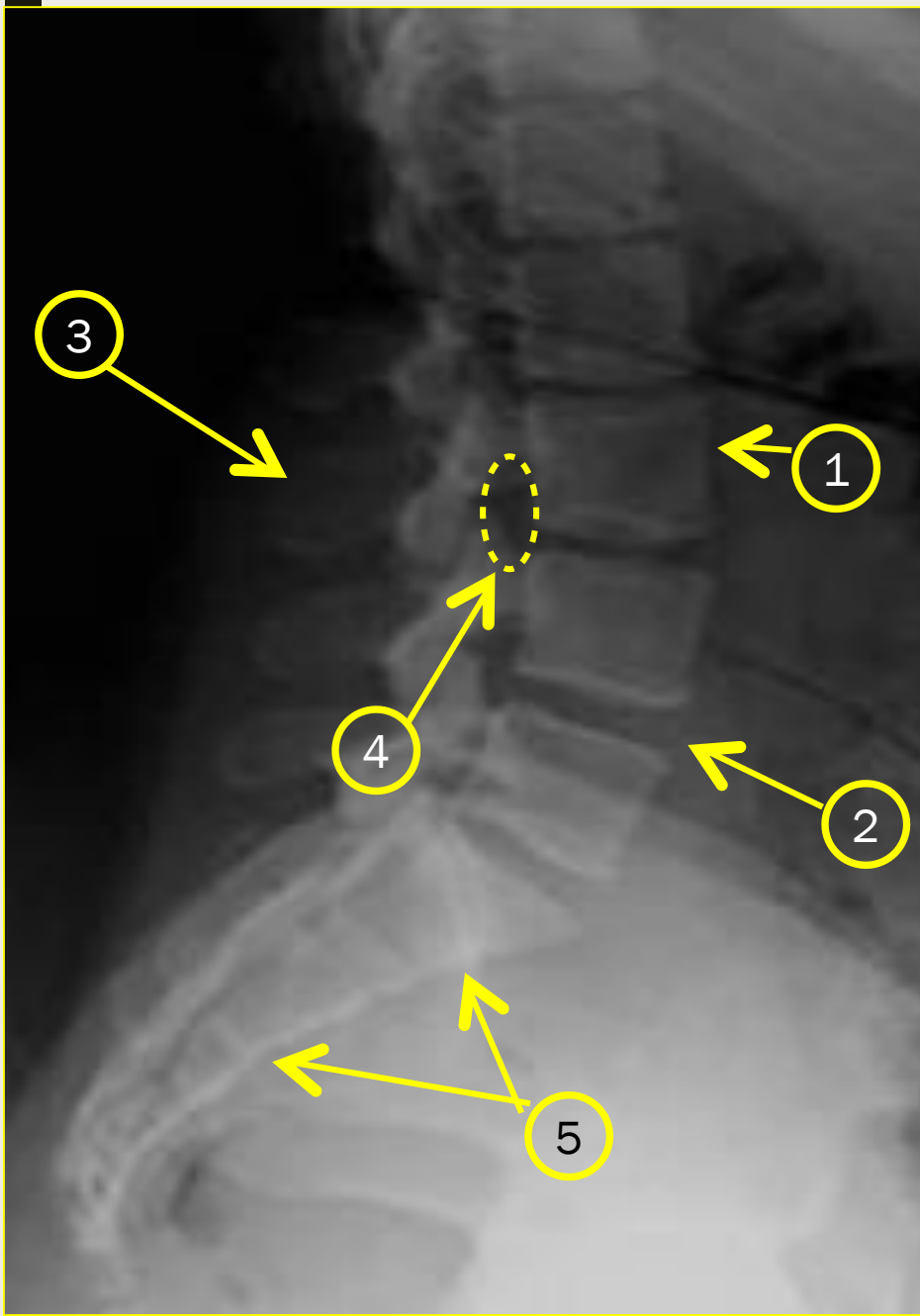

1. Vertebral body L3
2. Intrvertebral disc
3. Spinous process
4. Neural foramen
5. Sacrum

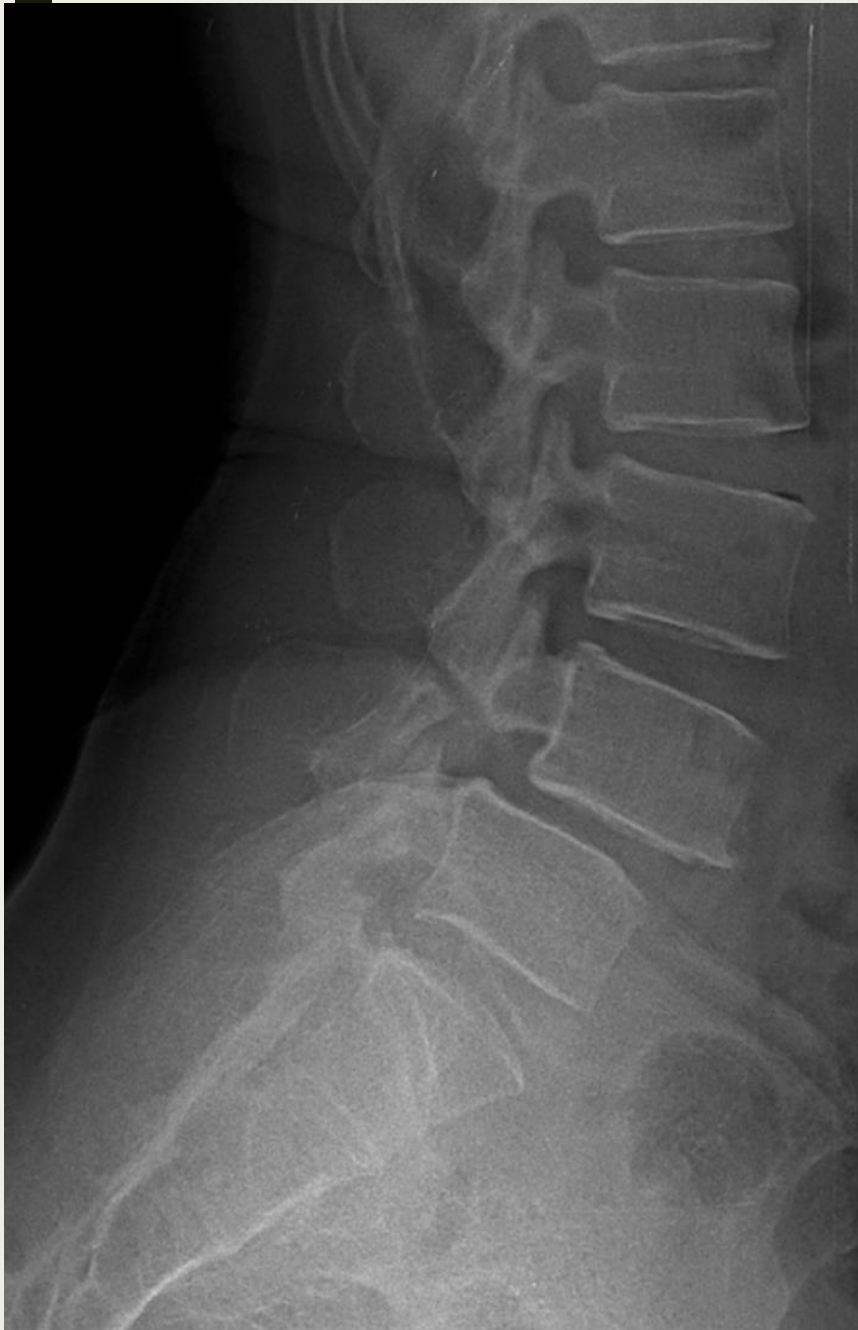

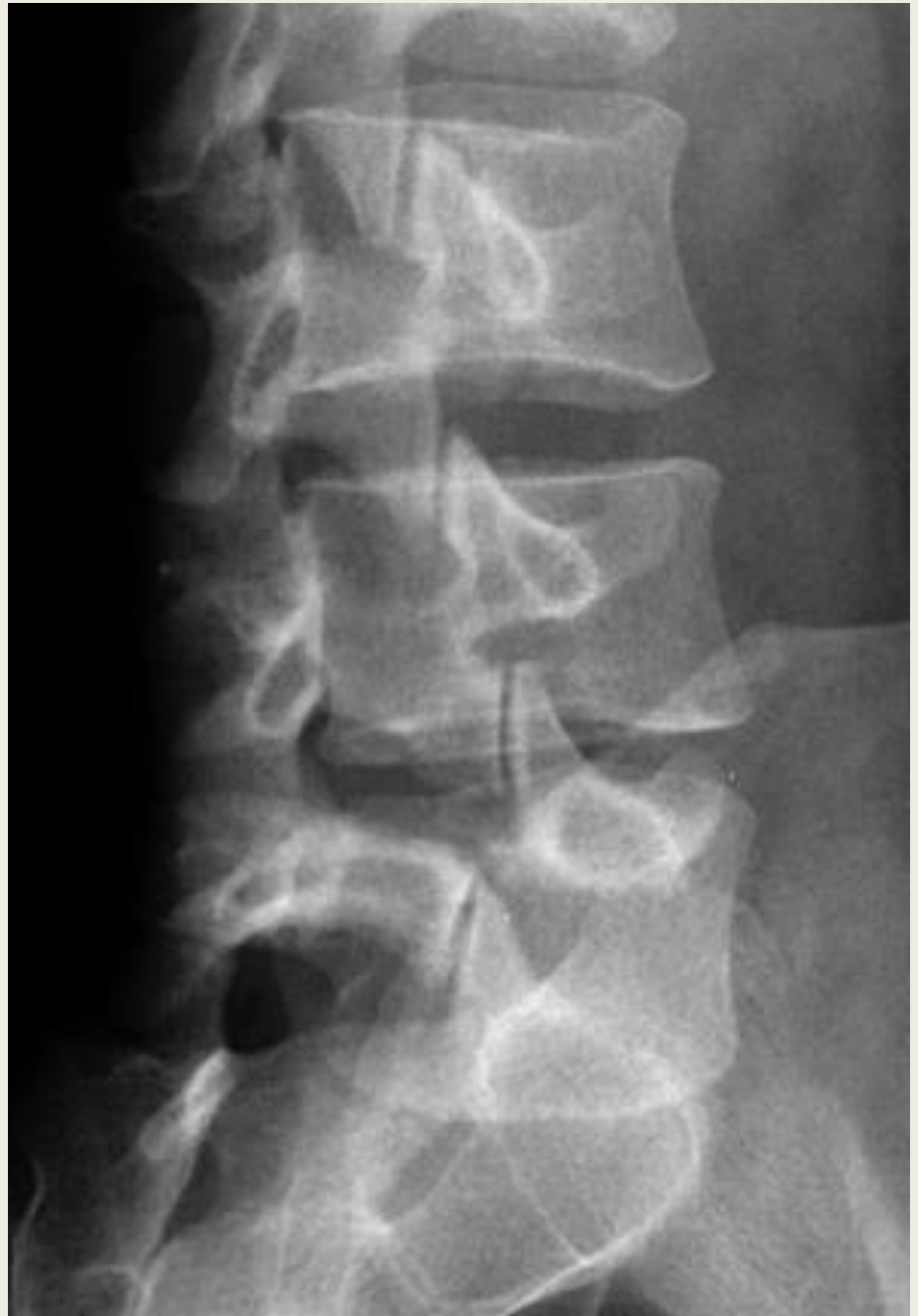

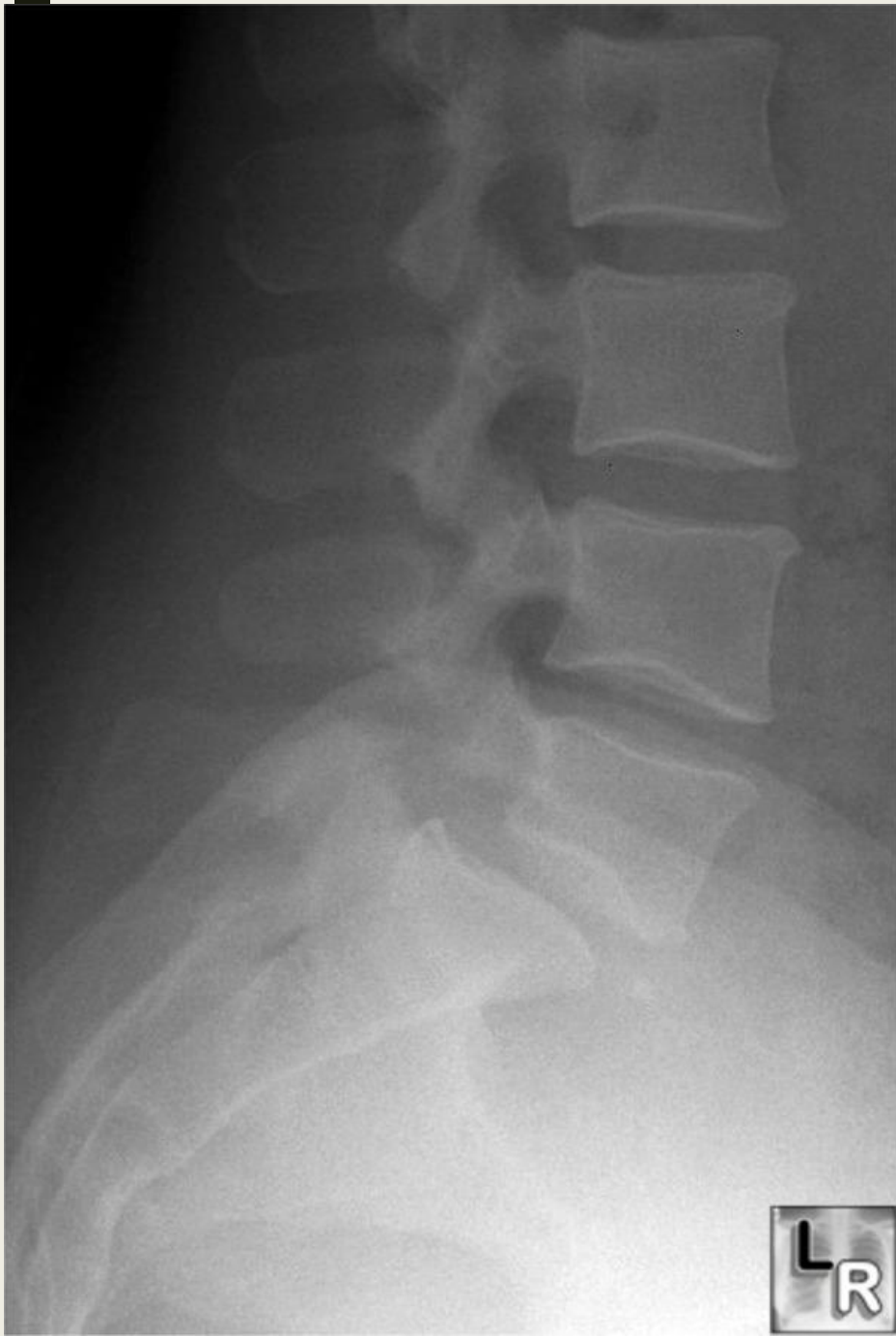

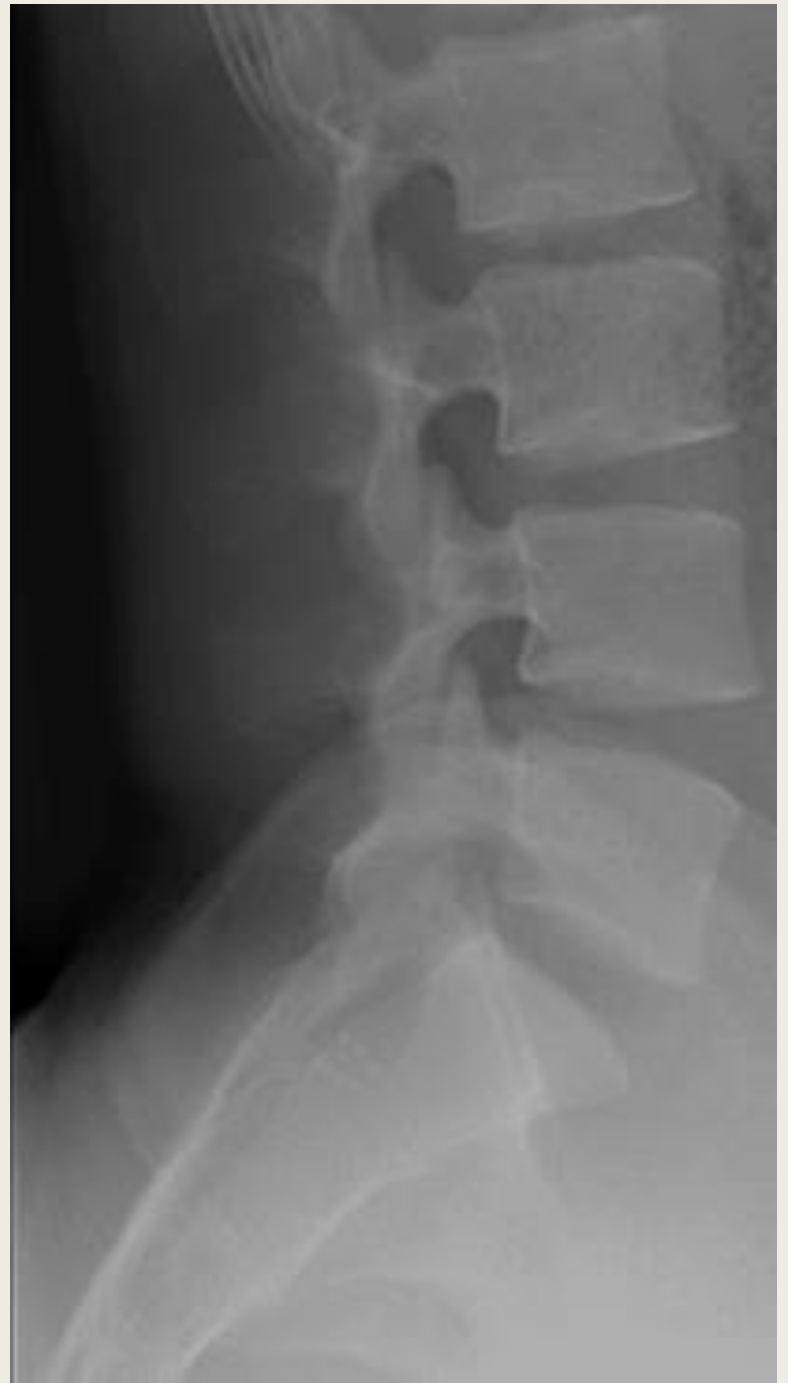

CT scan

Cervical spine

Cervical spine



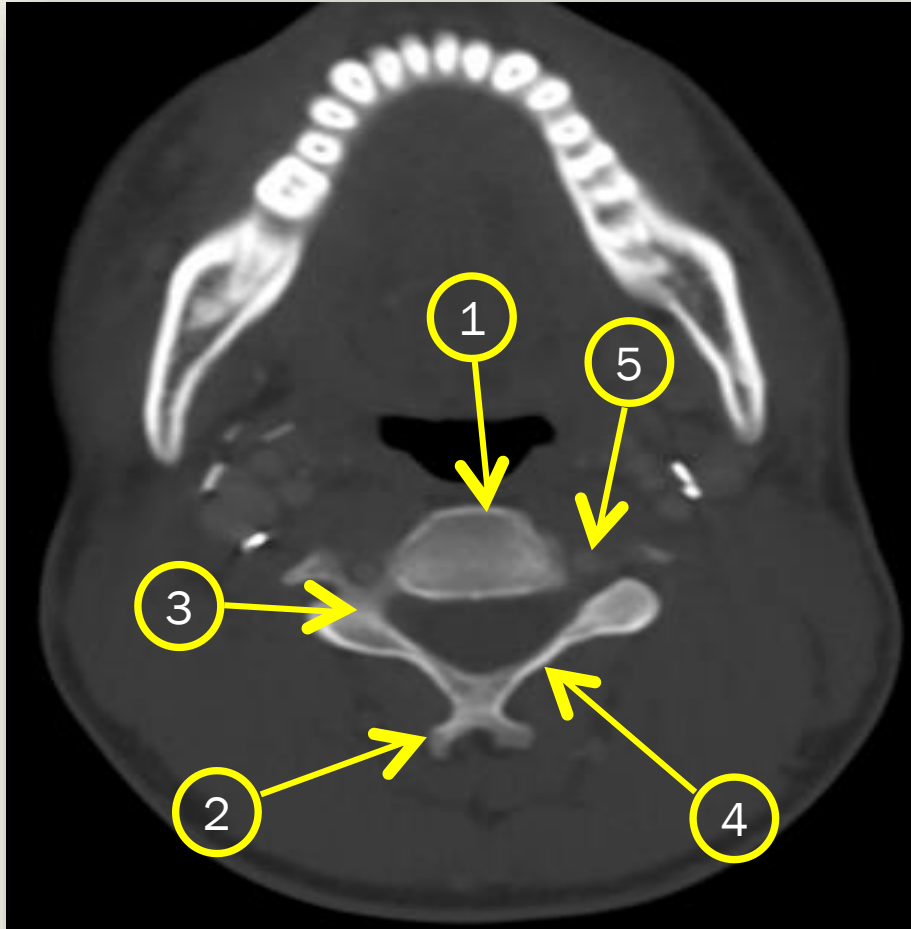

1. Vertebral body
2. Spinous process
3. Pedicle
4. Lamina
5. Transverse foramen

Thoracic spine



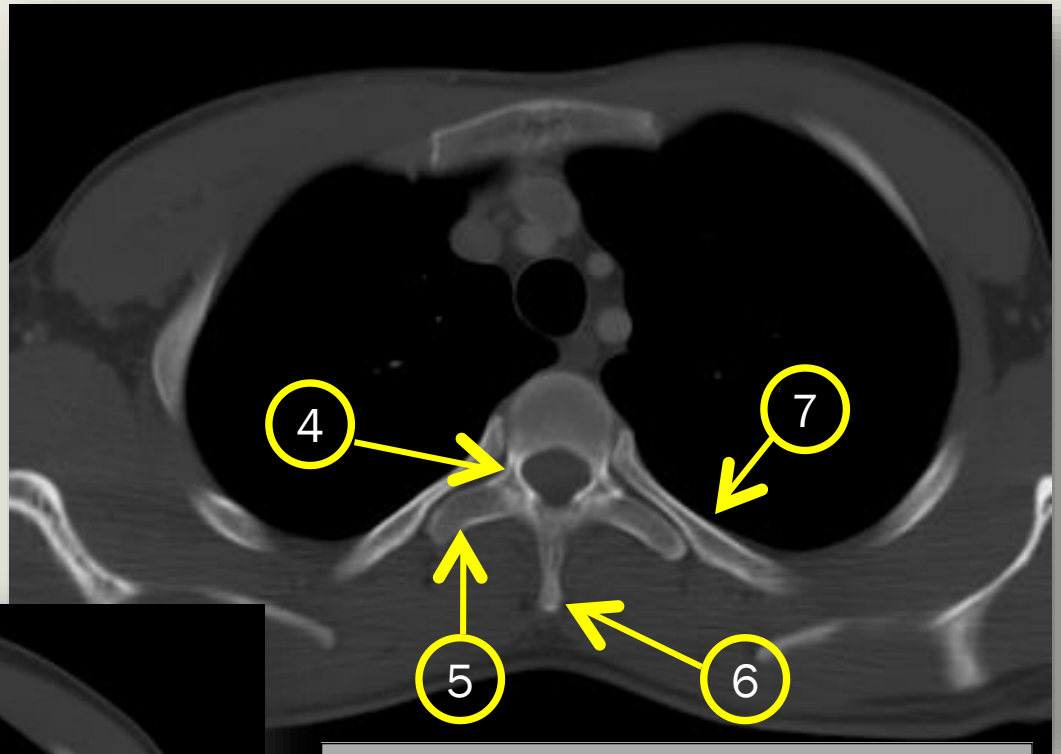

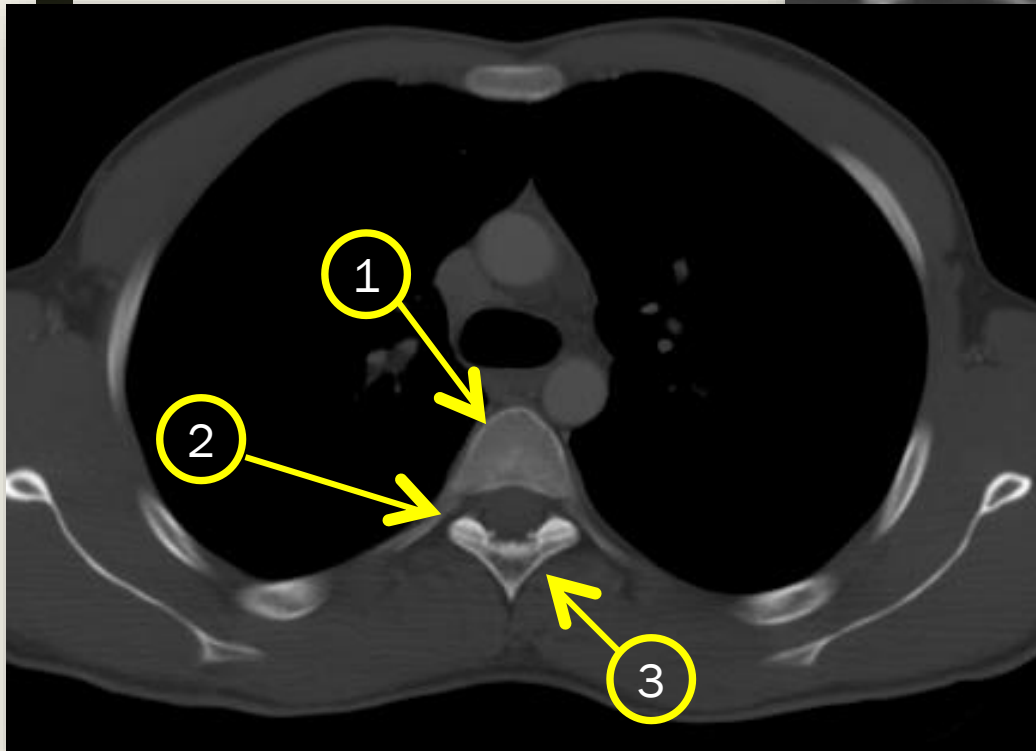

1. Vertebral body
2. Neural foramen
3. Lamina
4. Pedicle
5. Transverse process
6. Spinous process
7. Rib

Lumbar spine



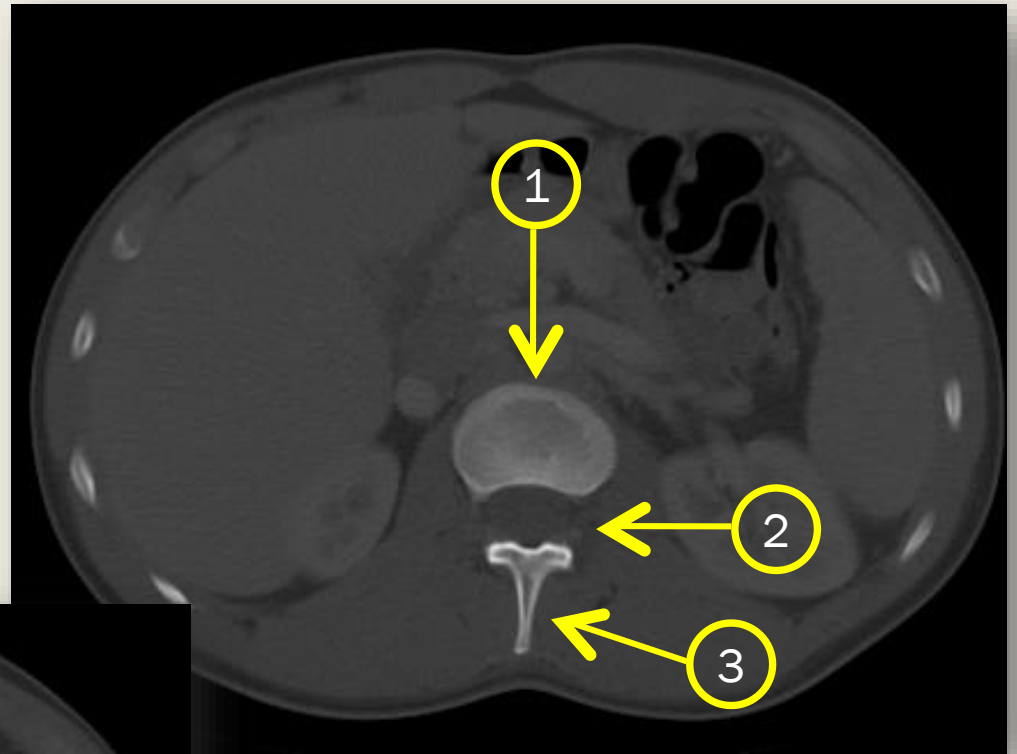

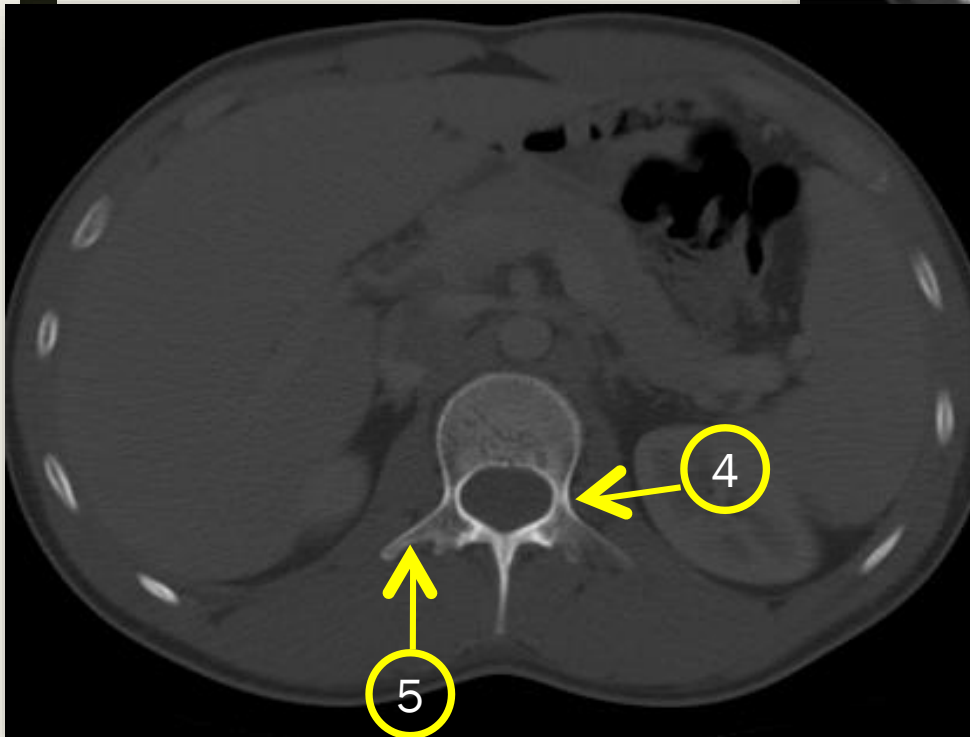

1. Vertebral body
2. Neural foramen
3. Spinous process
4. Pedicle
5. Transverse process

Dorsal spine



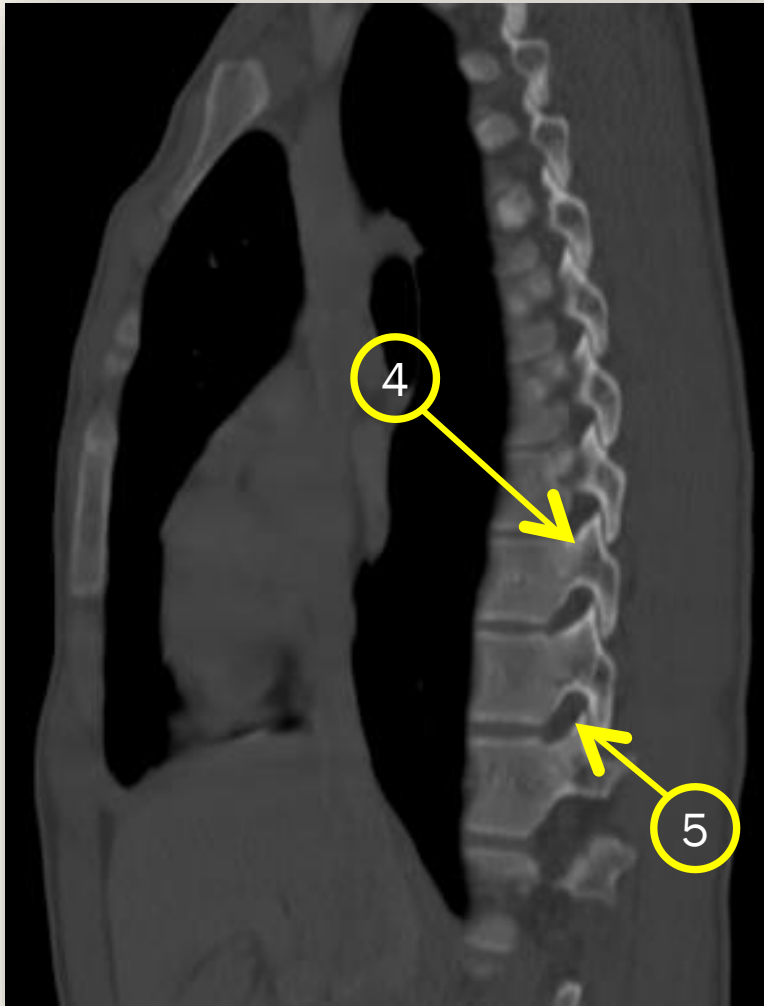

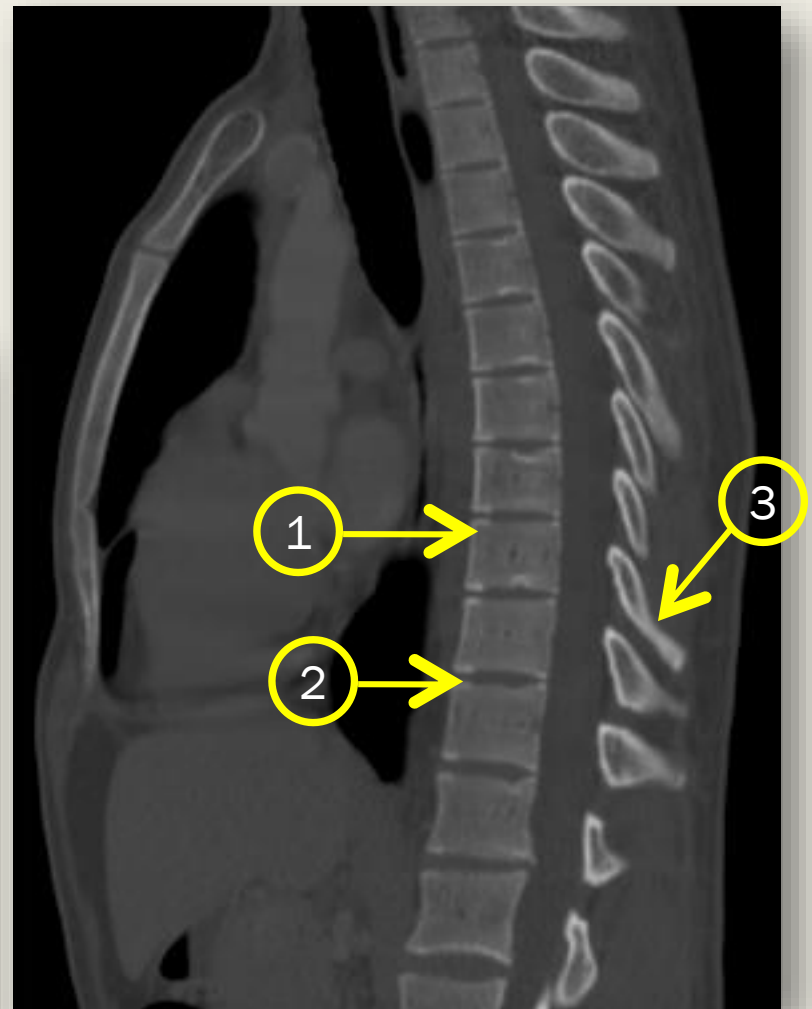

1. Vertebral body
2. Intervertebral disc
3. Spinous process
4. Pedicle
5. Neural foramen

Lumbosacral spine



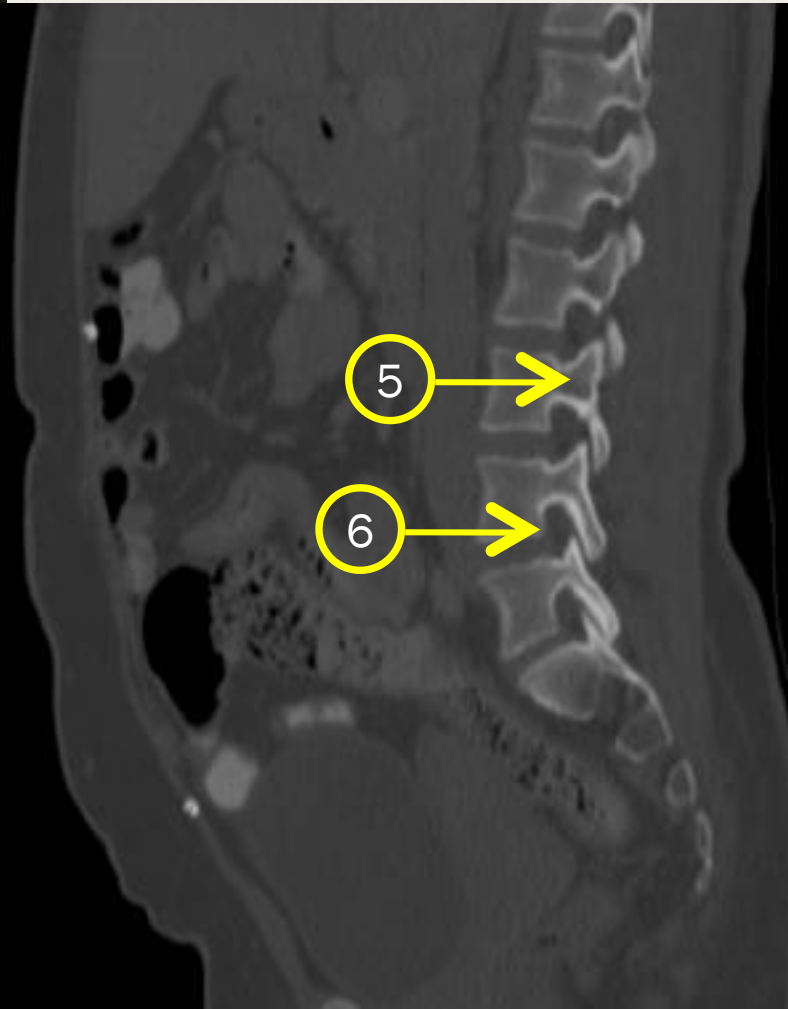

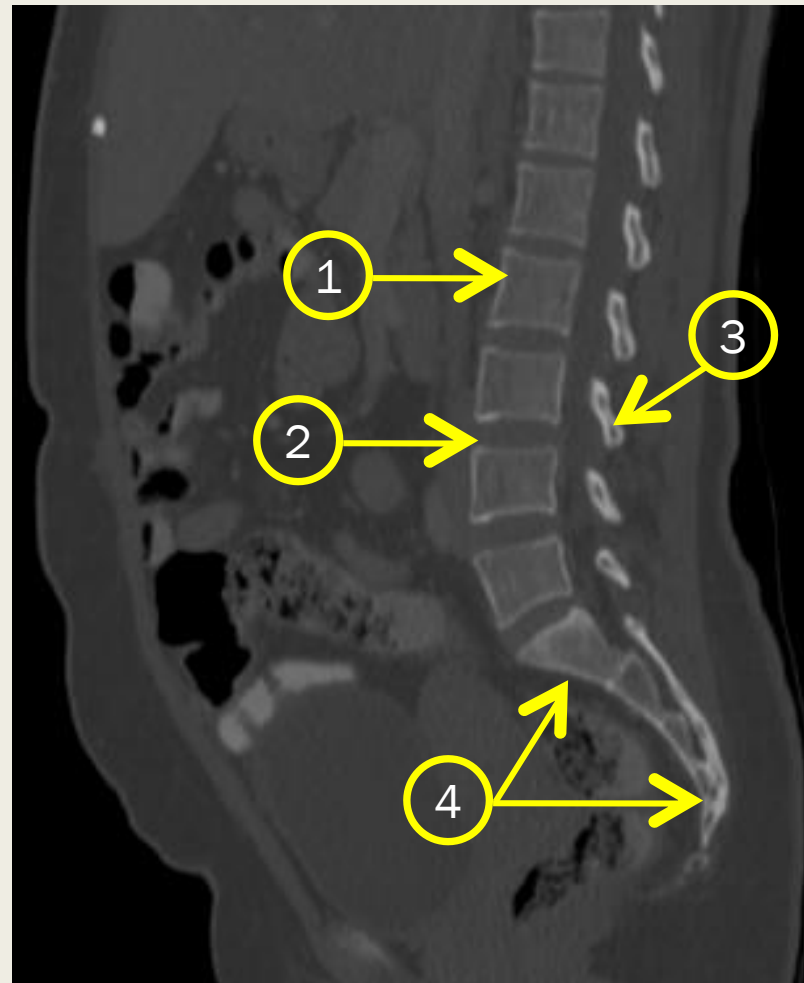

1. Vertebral body
2. Intervertebral disc
3. Spinous process
4. Sacrum
5. Pedicle
6. Neural foramen

MRI

Lumbar spine



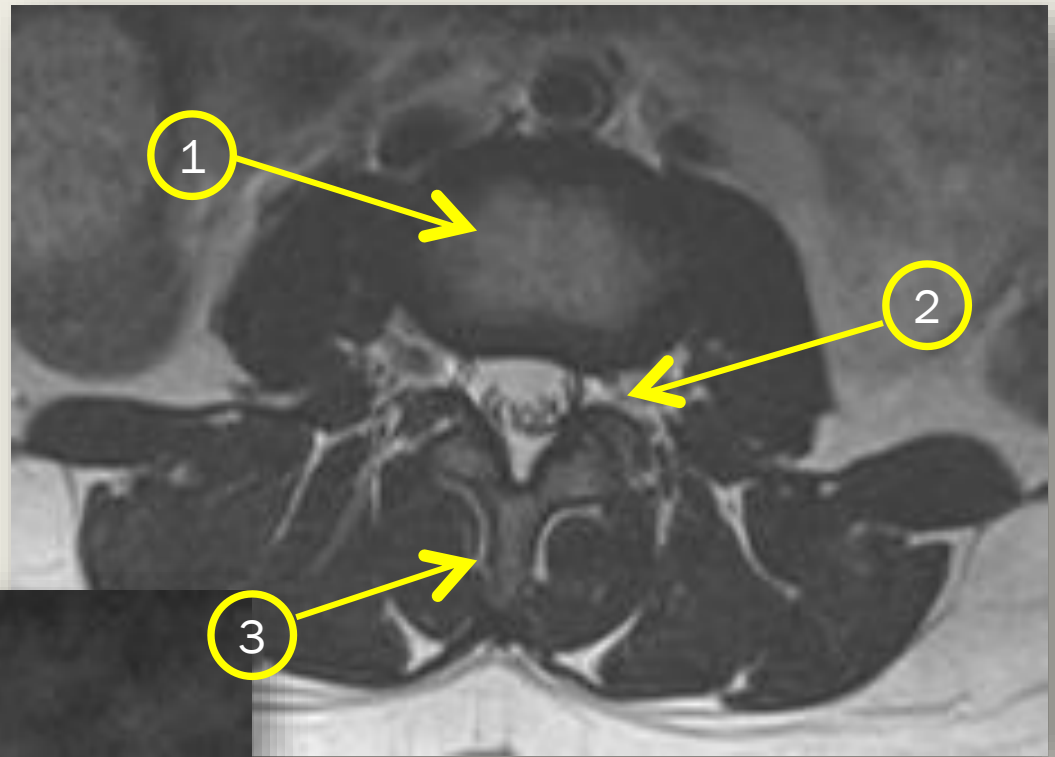

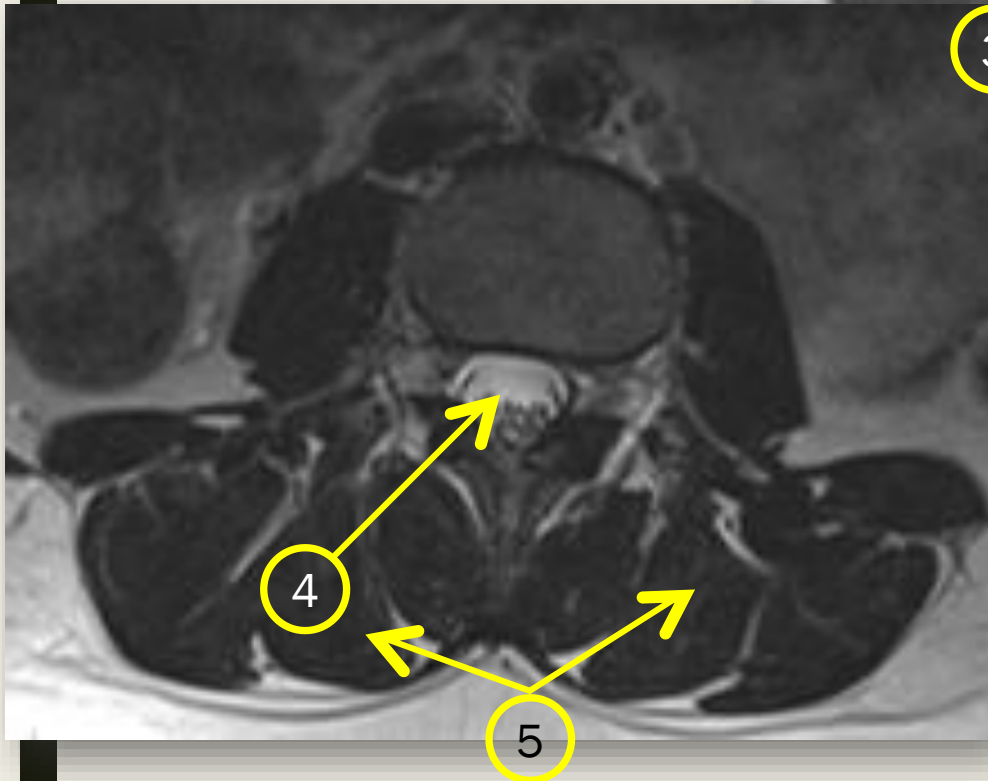

1. Vertebral body
2. Neural foramen
3. Spinous process
4. Thecal sac
5. Para-spinal muscles

Cervical spine

1. C2
2. Disc
3. Spinal cord
4. Spinous process



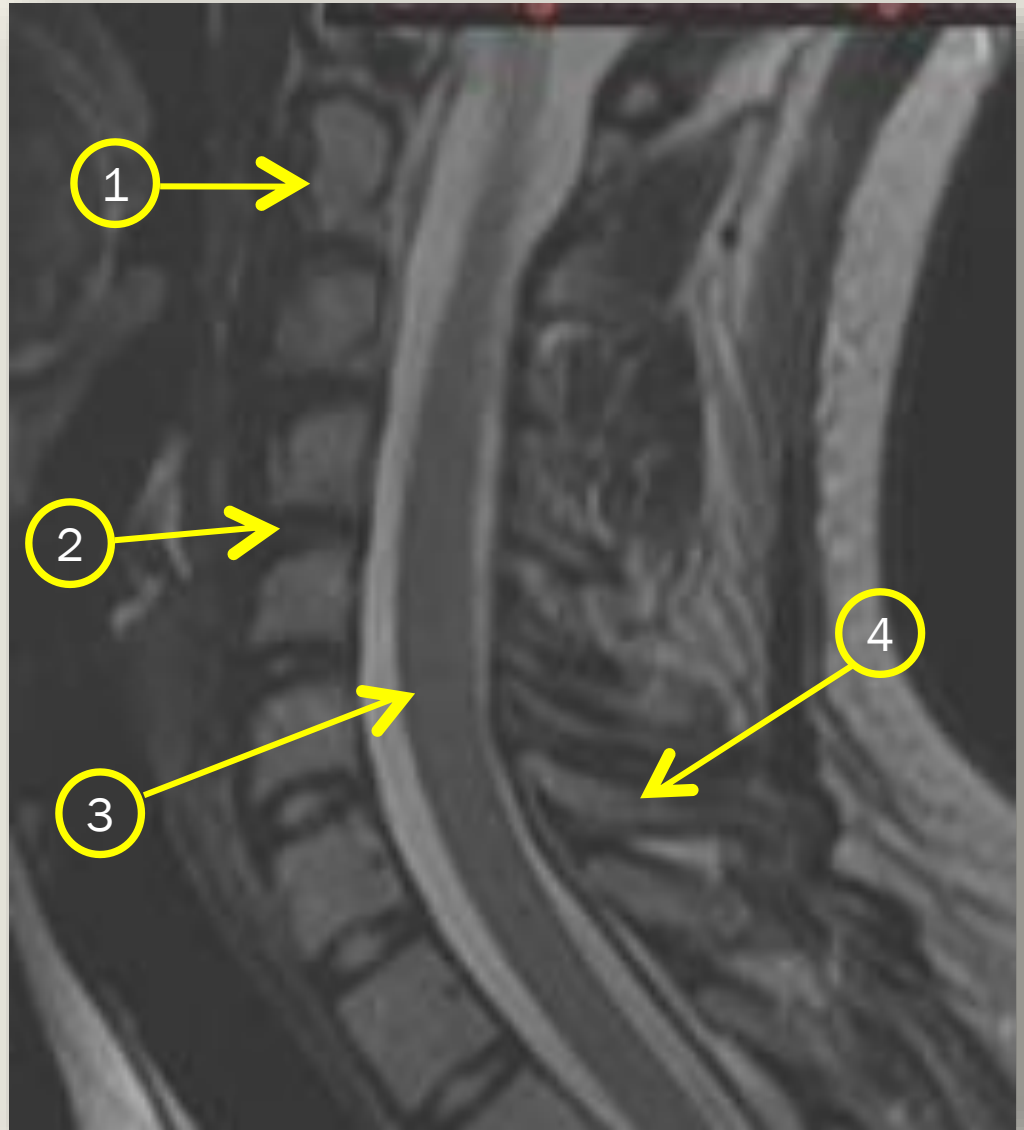

Lumbosacral spine



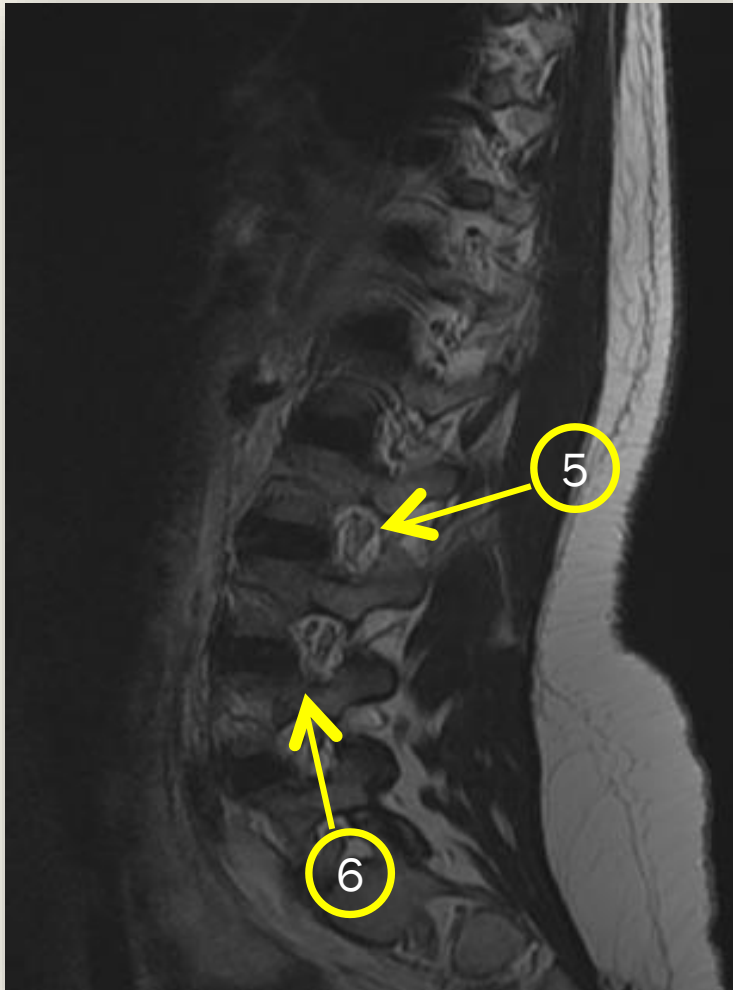

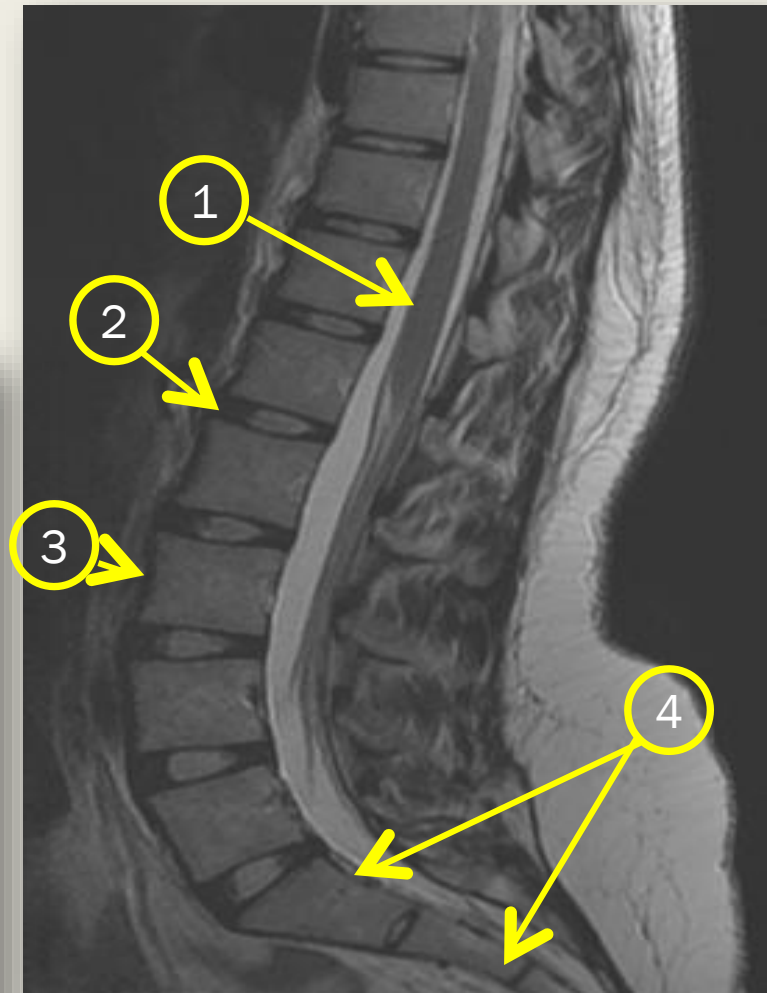

1. Spinal cord
2. Disc
3. Vertebral body
4. Sacrum
5. Neural foramen
6. Pedicle

Lumbar spine

1. Vertebral body
2. disc

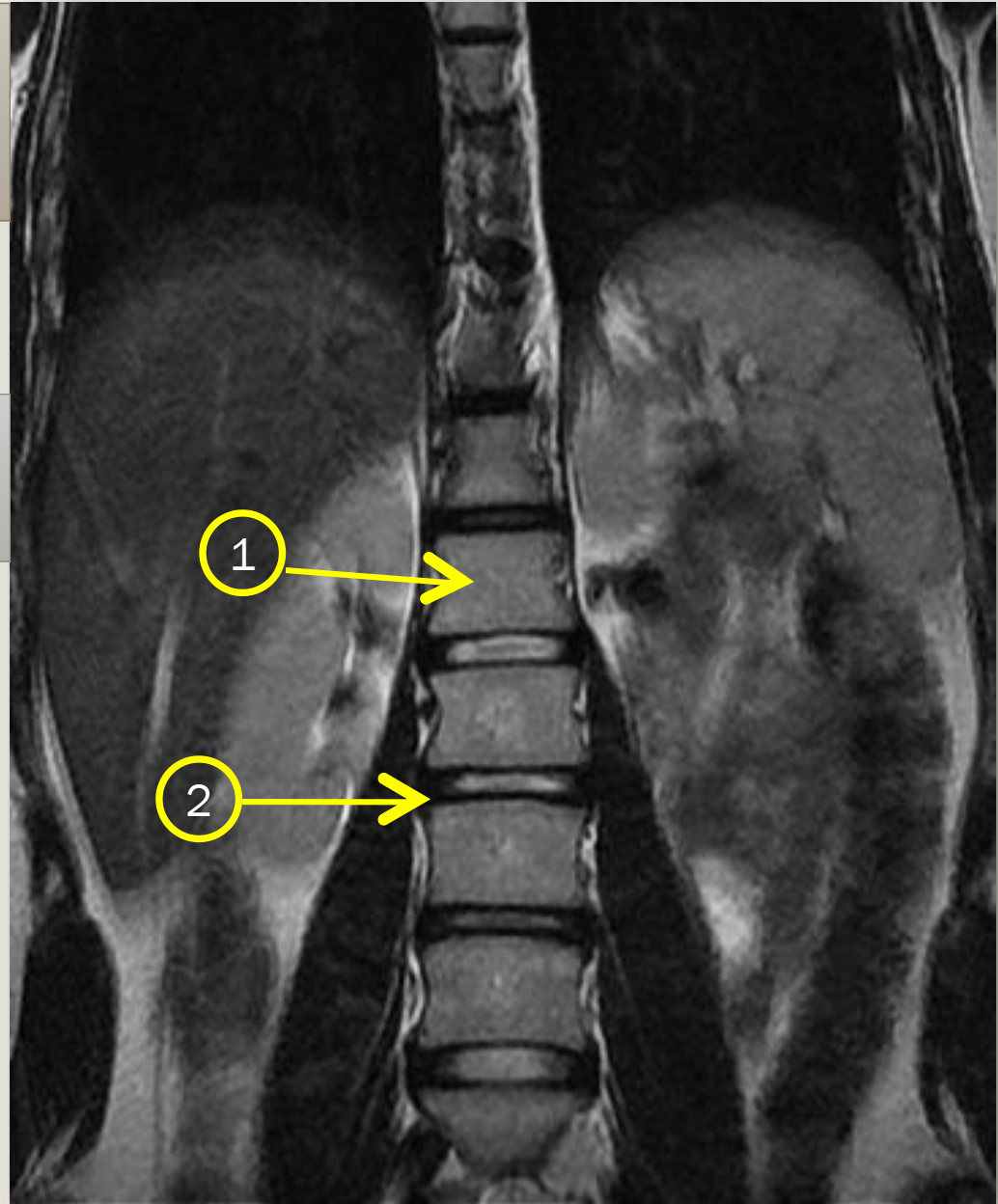

Nuclear scan



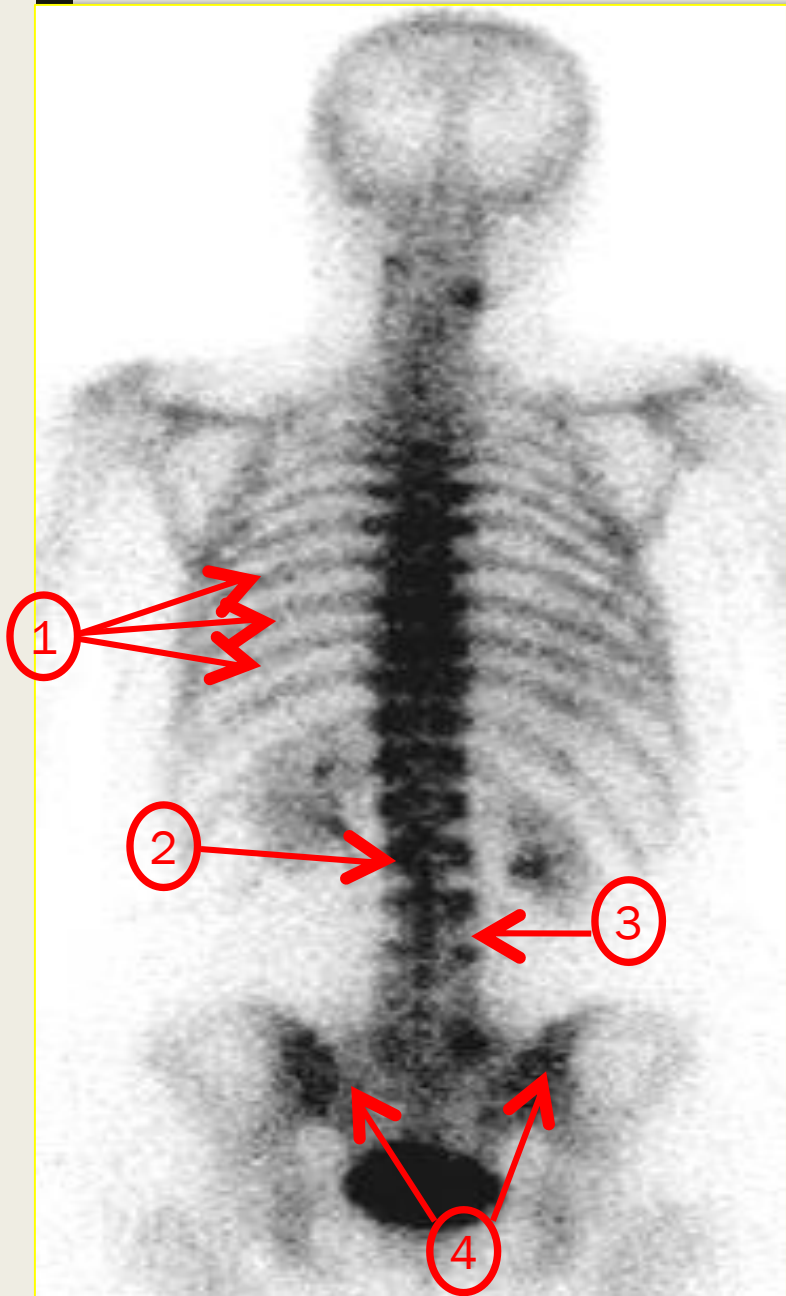

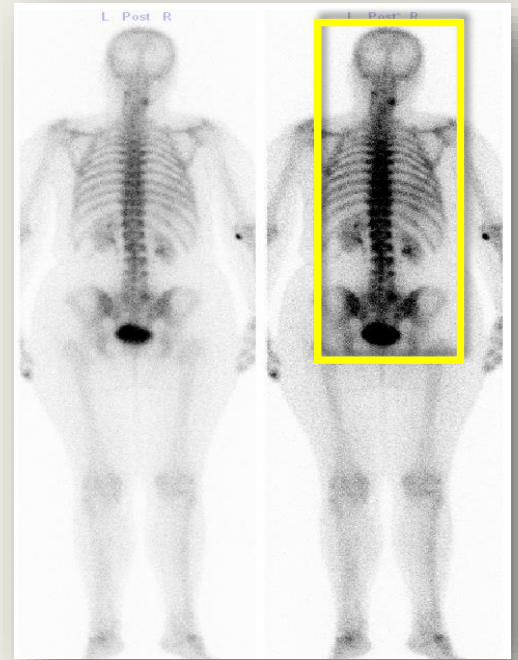

1. Ribs
2. Vertebral body
3. Disc
4. sacrum

ULTRASOUND



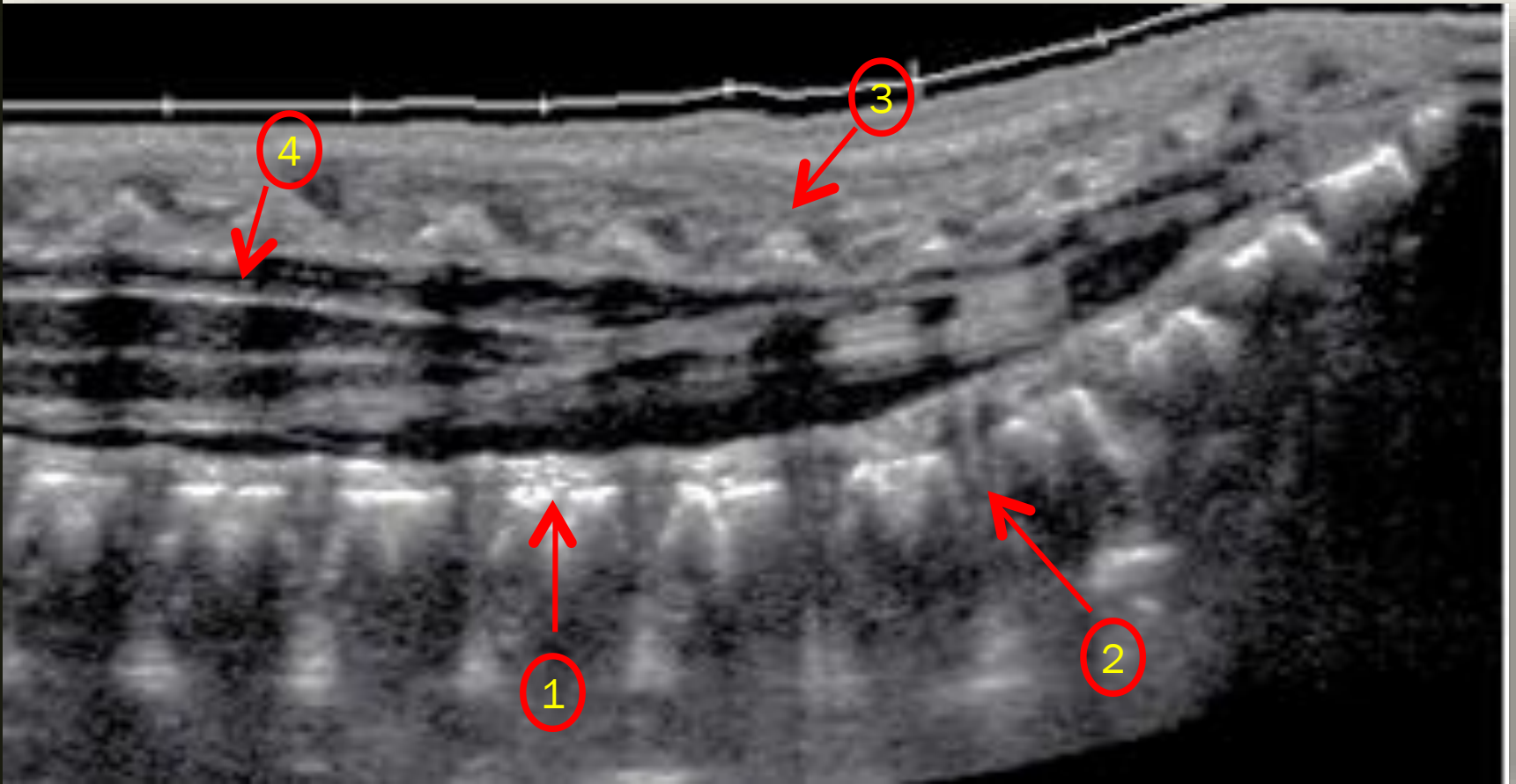

1. Vertebral body
2. Disc
3. Spinous process
4. Spinal cord

THE END