

Renal Pathology

Acute kidney injury



March 2019

Reference: Robbins & Cotran Pathology and Rubin's Pathology

Acute kidney injury

Objectives:

Upon completion of this lecture the students will be able to:

- Describe the guidelines of the renal biopsy.
- Recognize the types of acute kidney injury.
- Recognize the clinical manifestations of acute kidney injury.
- Describe the pathological findings in acute kidney injury.

Key Outlines:

- Brief review of the normal anatomy and histology of the kidney and urinary tract.
- Terminology.
- Etiology.
- Pathophysiology.
- Clinical manifestations with diagnostic approach.
- Pathological evaluation: The four elements possibly implicated: Gross and histological findings.
- Conclusion.

GROSS ANATOMY AND HISTOLOGY



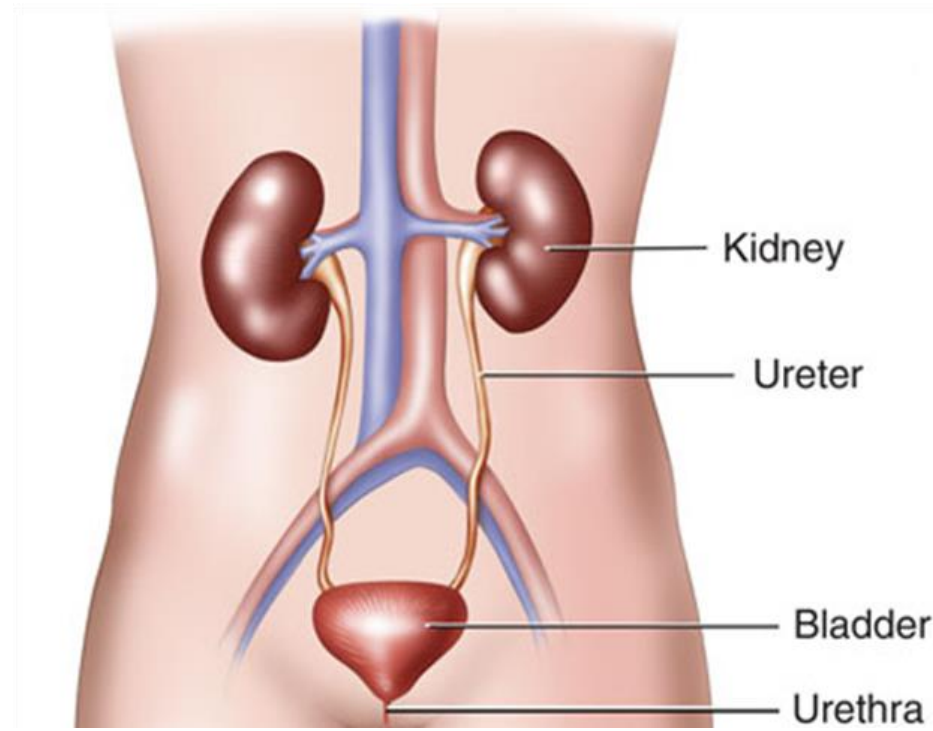

http://www.kidneyalert.ca/uploads/1/0/5/4/10544203/7872649_orig.png

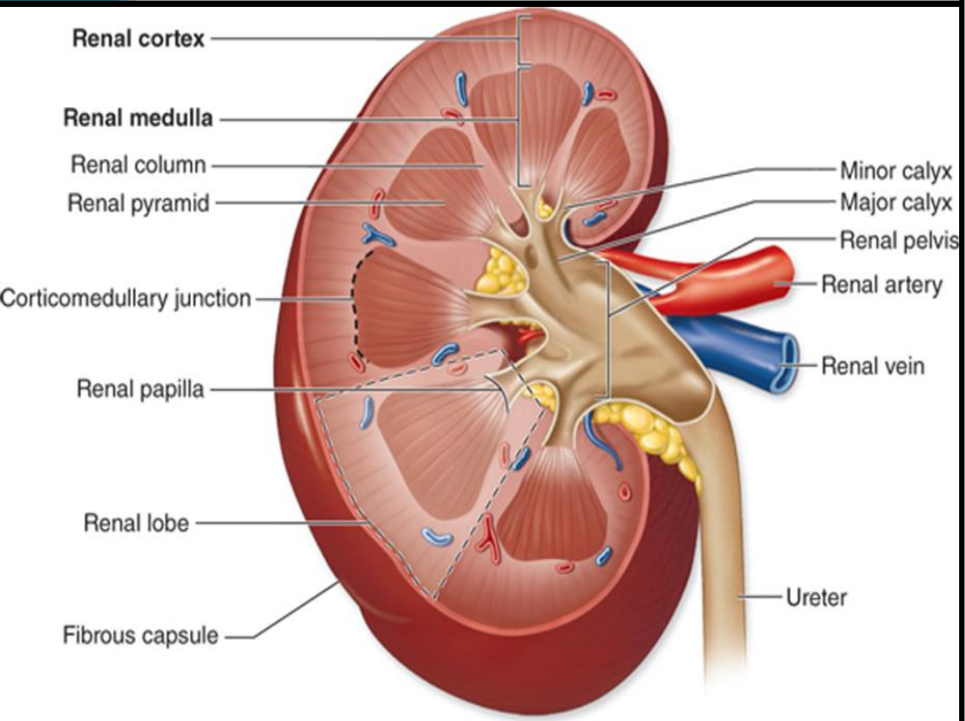

Source: Anthony L. Mescher: Junqueira's Basic Histology, 14th Edition.
 www.accessmedicine.com
 Copyright © McGraw-Hill Education. All rights reserved.

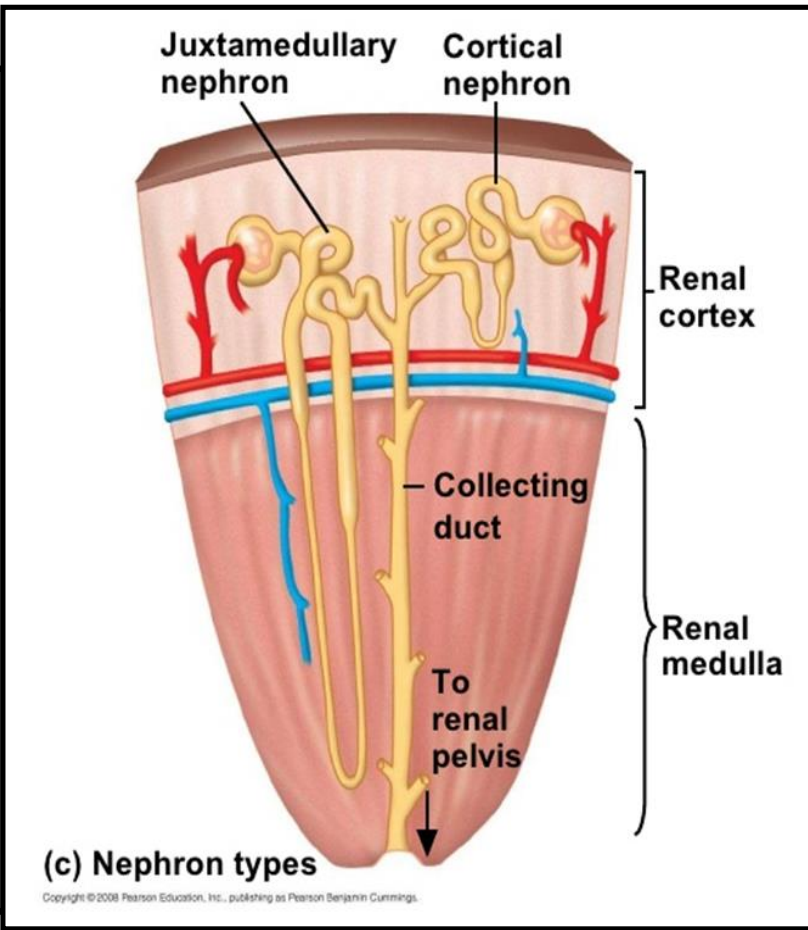

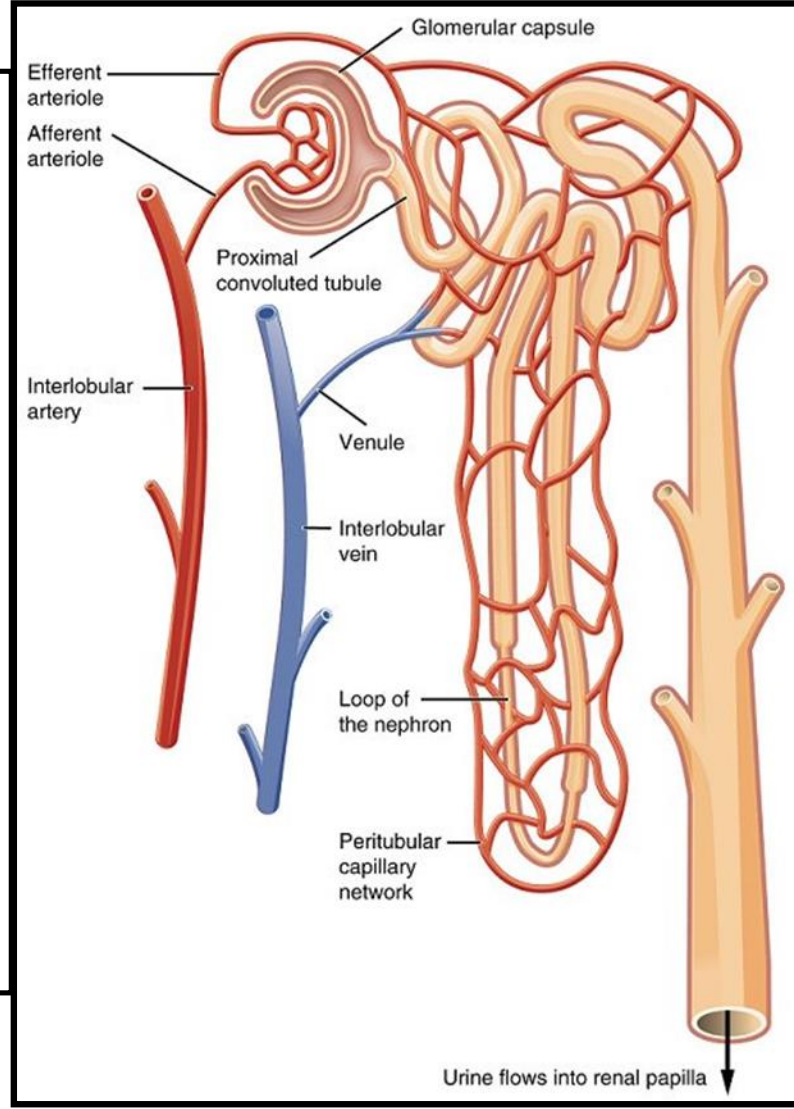

By OpenStax College - Anatomy & Physiology, Connexions Web site.
<http://cnx.org/content/col11496/1.6/>, Jun 19, 2013., CC BY 3.0,
<https://commons.wikimedia.org/w/index.php?curid=30148538>



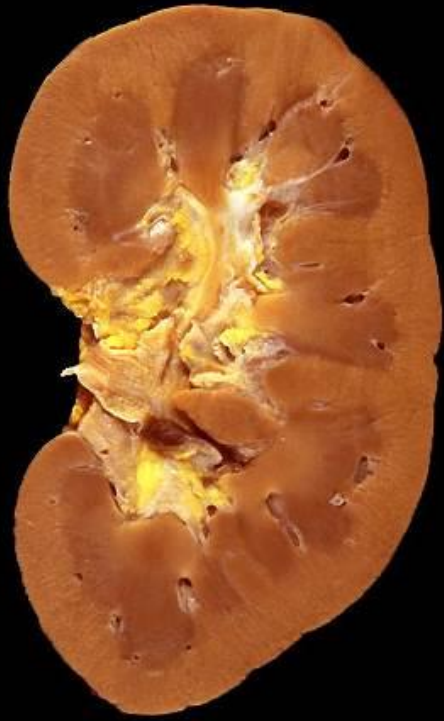

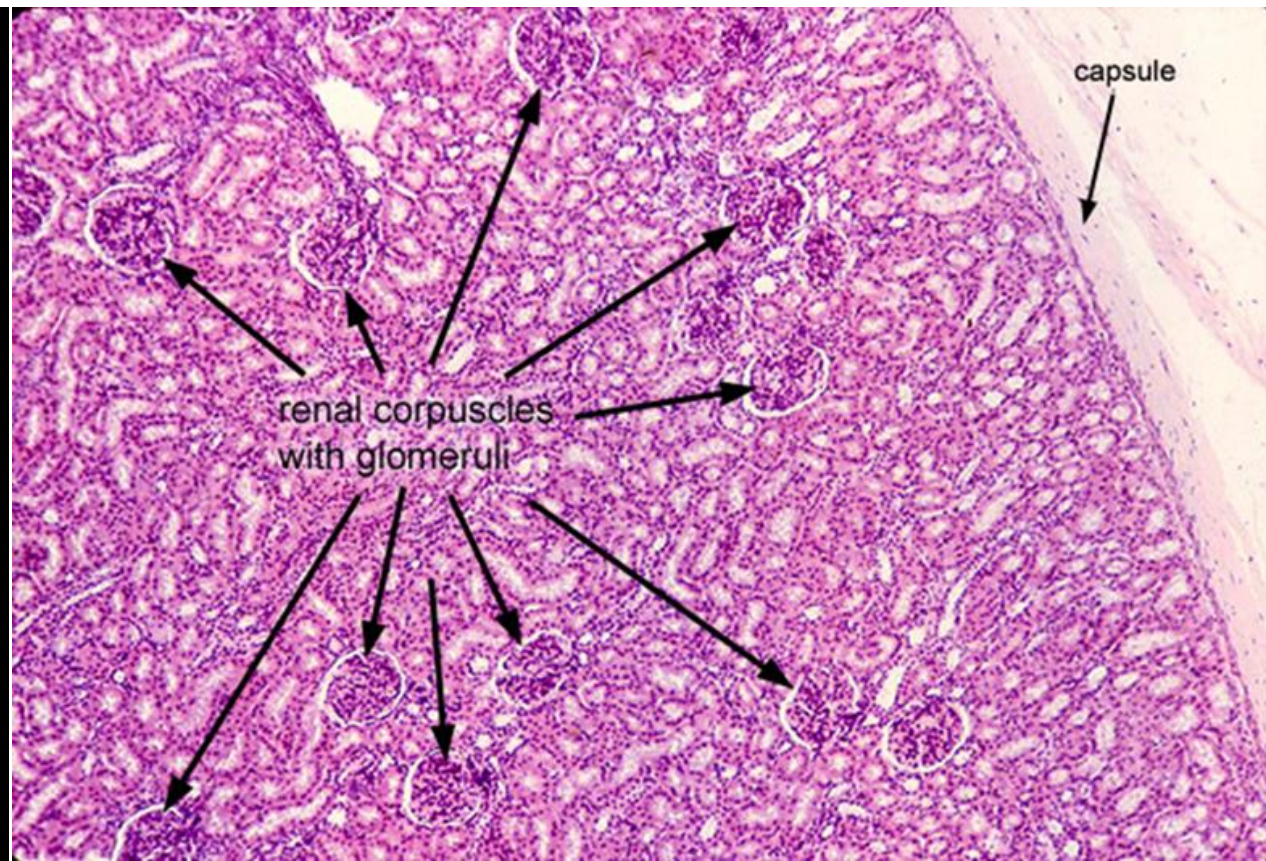

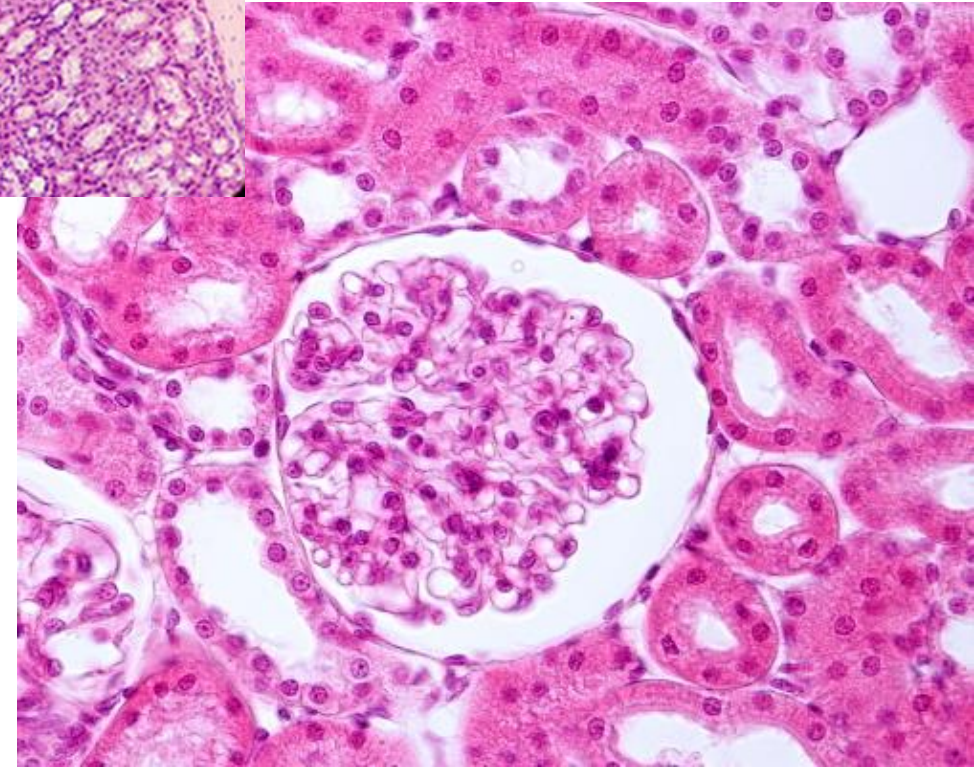

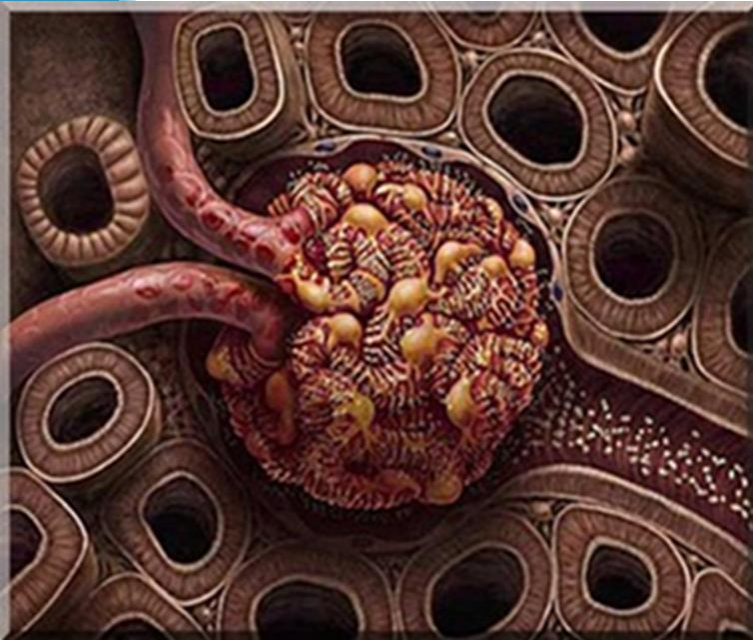

Short, wide afferent arteriole = Low-resistance input pathway



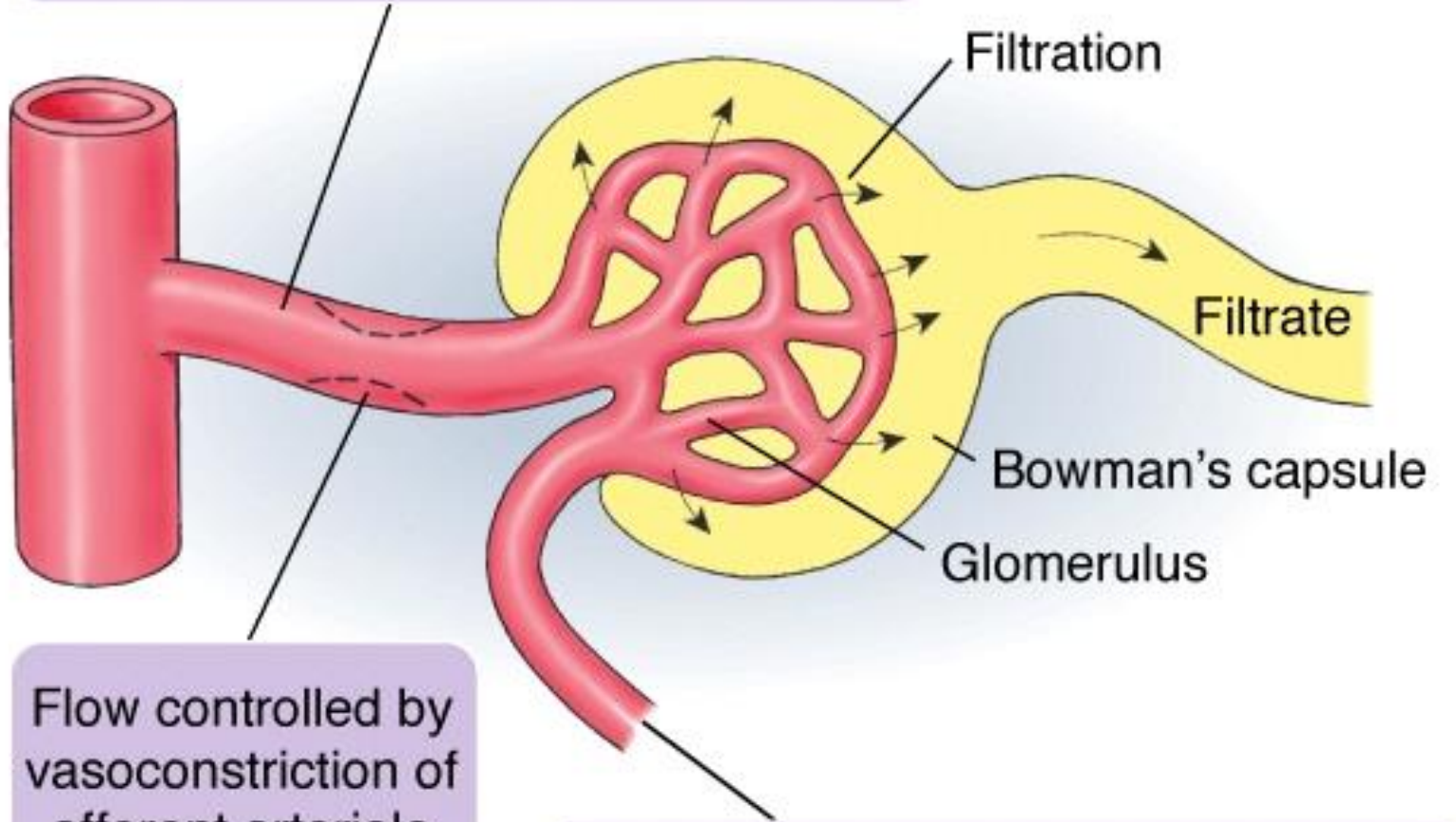

Flow controlled by vasoconstriction of afferent arteriole

Efferent arteriole plus vasa recta = High-resistance outflow pathway

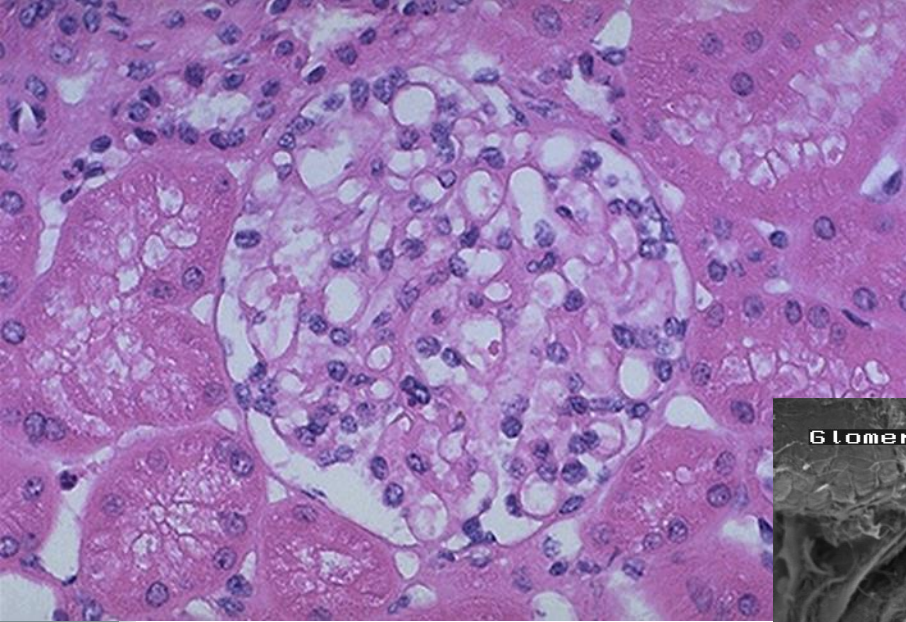

Glomerulus on Scanning EM

<https://library.med.utah.edu/WebPath/RENAHTML/RENA>



[https://en.wikipedia.org/wiki/Glomerulus_\(kidney\)#/media/File:Glomerulum_of_mouse_kidney_in_Scanning_Electr_on_Microscope,_magnification_1,000x.GIF](https://en.wikipedia.org/wiki/Glomerulus_(kidney)#/media/File:Glomerulum_of_mouse_kidney_in_Scanning_Electr_on_Microscope,_magnification_1,000x.GIF)



Glomerulus n Transmission EM



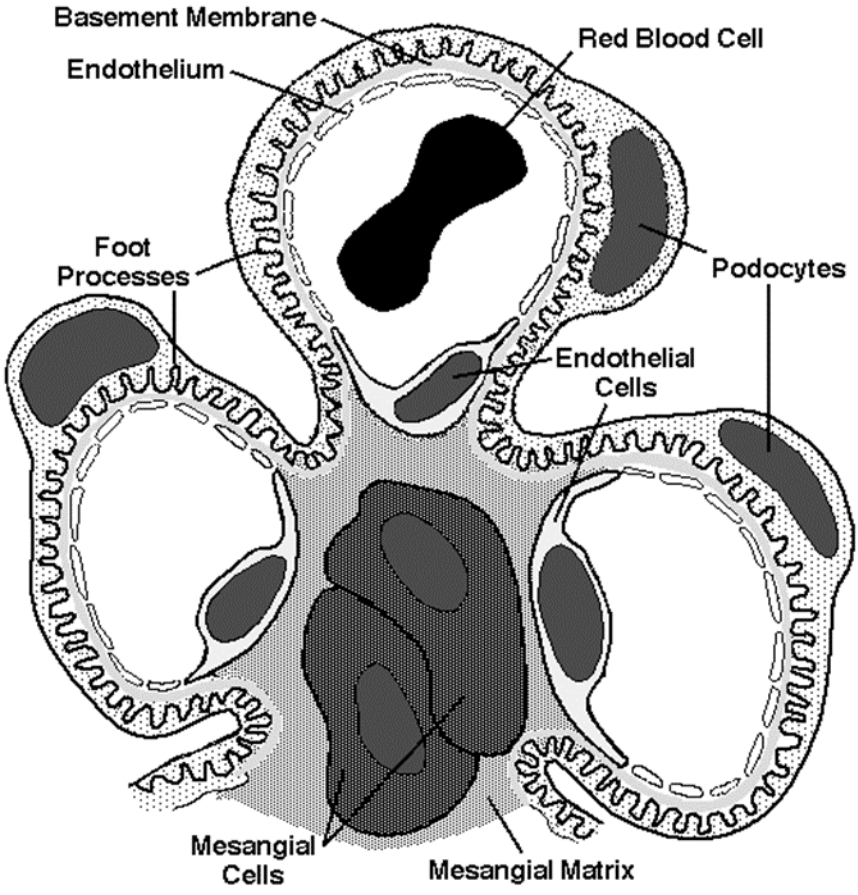

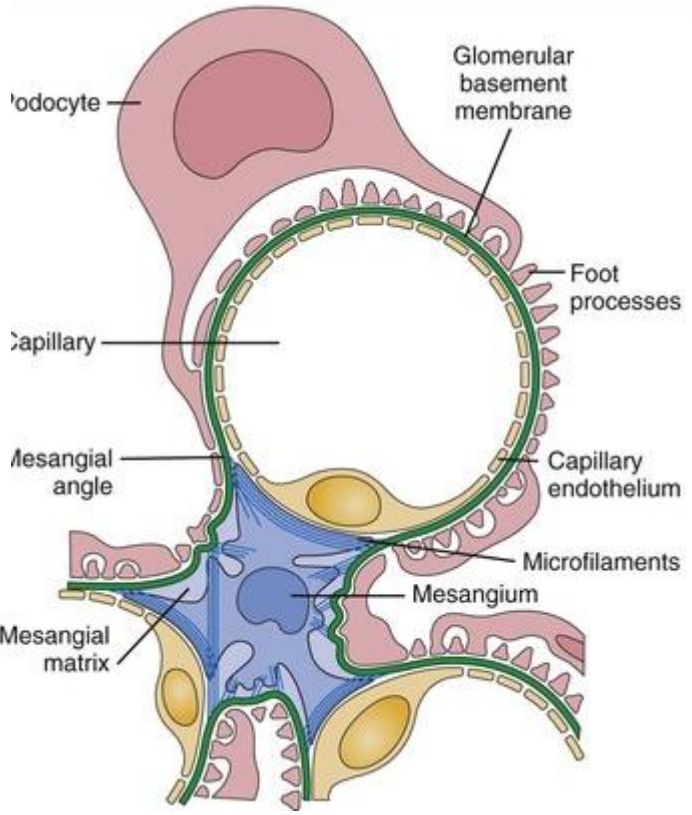

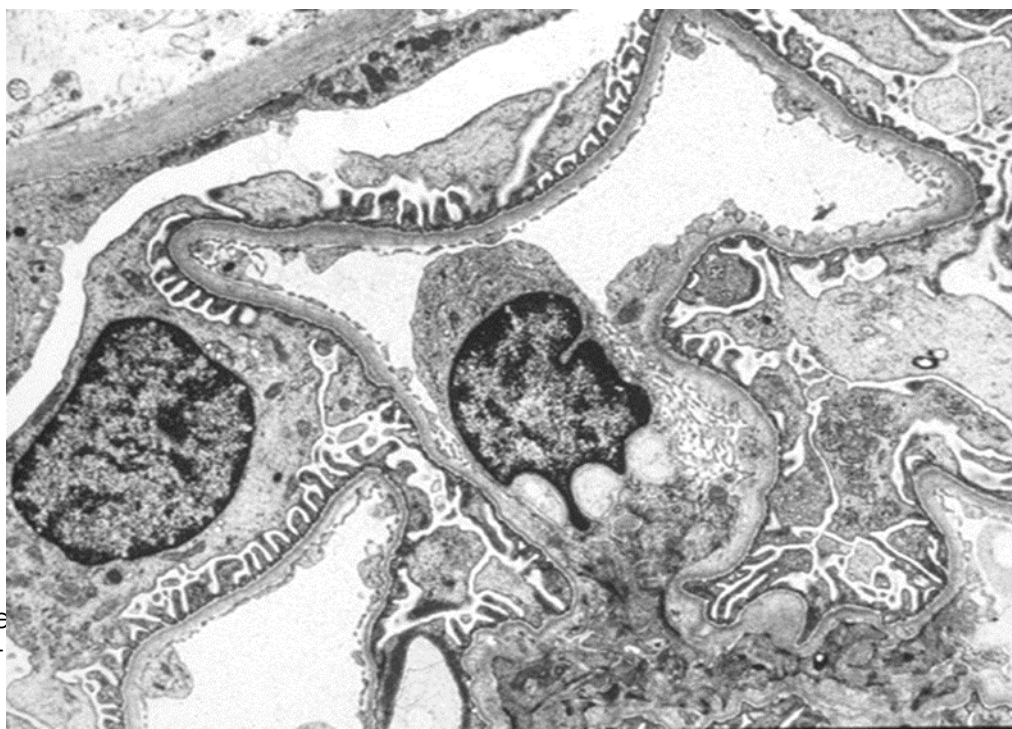

<https://www.niddk.nih.gov/research-funding/at-niddk/labs-branches/kidney-diseases-branch/kidney-disease-section/glomerular-disease-primer/normal-kidney>

Normal Kidney Function

- **Excretory function:**
 - to detoxify blood, removal of toxins, nitrogenous wastes (urea and creatinine), drugs etc.
- **Homeostatic function:**
 - maintain and regulate water balance and osmolality
 - maintain and regulate electrolyte balance (Na^+ , K^+ , Ca^{2+} , Cl^- , Mg^{2+} ions etc.)
 - maintain and regulate acid-base balance (pH, H^+ and HCO_3^- ions).
- **Endocrine function:**
 - secretes renin from the JGA cells → to regulate BP and electrolyte balance
 - secretes erythropoietin from the endothelial cells lining the cortical peritubular capillaries → to stimulate the bone marrow to produce rbc's
 - Kidney converts inactive Vit D3 to active 1,25- dihydroxycholecalciferol by alpha one hydroxylase enzyme under the influence of PTH → increases calcium absorption

What a Kidney Does

WATER. Ensures that there's not too much or too little water in the body.

BLOOD PRESSURE. Makes sure that pressure isn't too high or too low.

WASTES. Gets rid of urea, uric acid, toxins, and other wastes via urine.

BONES. Activates vitamin D, which helps the body absorb calcium.



ACID-BASE BALANCE. Makes sure that the body isn't too acidic or too alkaline.

HEART. Maintains a balance of electrolytes (like potassium, sodium, and calcium), which is critical for heart rhythm.

BLOOD. Releases erythropoietin, which tells bone marrow to make red blood cells.



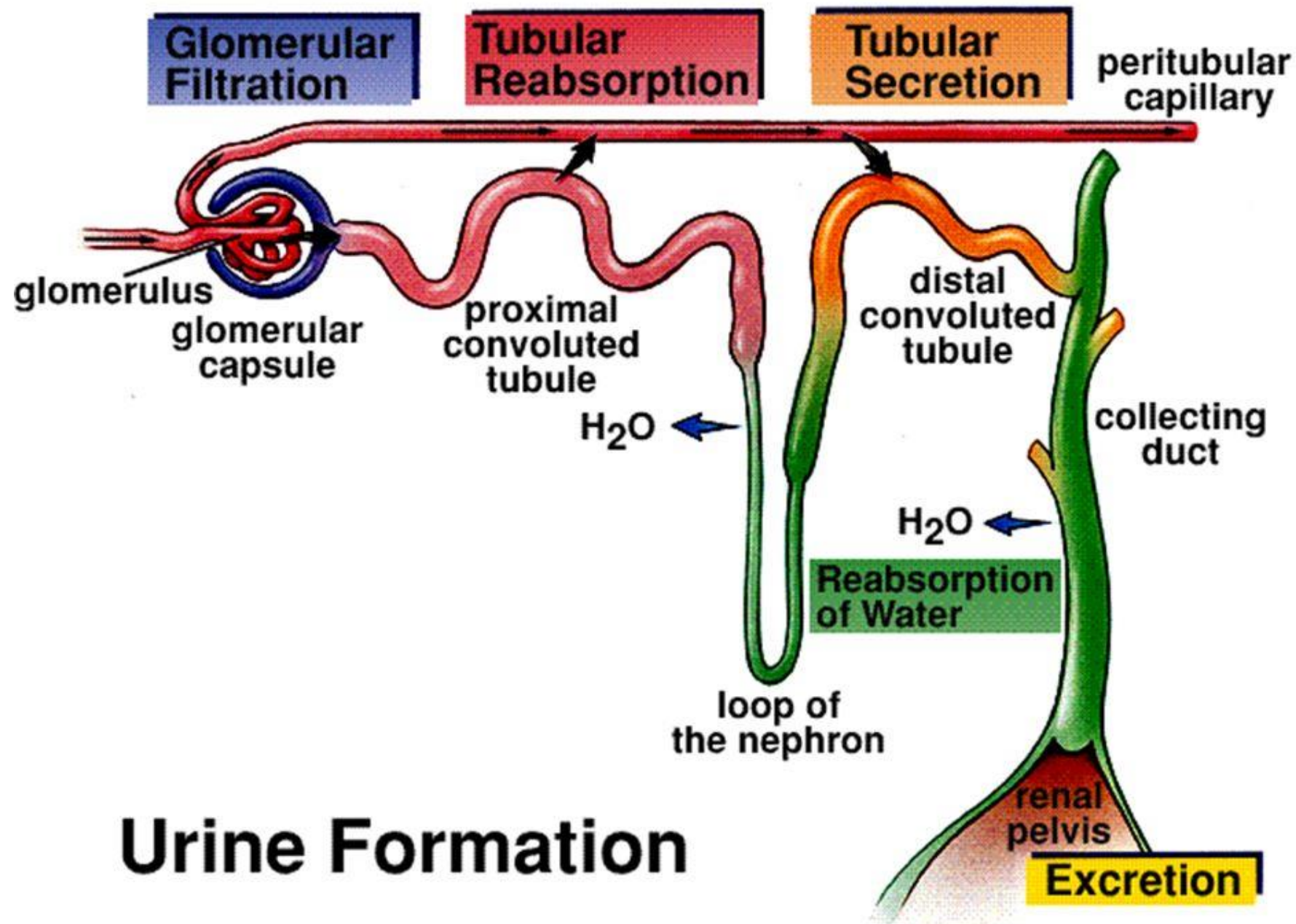

Urine Formation

Terminology

- **Uremia:** is a clinical syndrome associated with fluid, electrolyte, and hormone imbalances and metabolic abnormalities, which develops with deterioration of renal function. It is due to the accumulation of organic waste products that are normally cleared by the kidneys. The word uremia means urine in the blood. Uremia can be seen in both chronic kidney disease and acute kidney injury.
- **Azotemia:** is abnormally high levels of nitrogen-containing compounds (such as urea, creatinine etc) in the blood. It can lead to uremia if not controlled. It is an elevation of blood urea nitrogen (BUN) and serum creatinine levels.
- **Oliguria:** urine output less than 400 ml/24 hours
- **Anuria:** urine output less than 200 ml/24 hours

RENAL PATHOLOGY

KIDNEY BIOPSY

Kidney biopsy



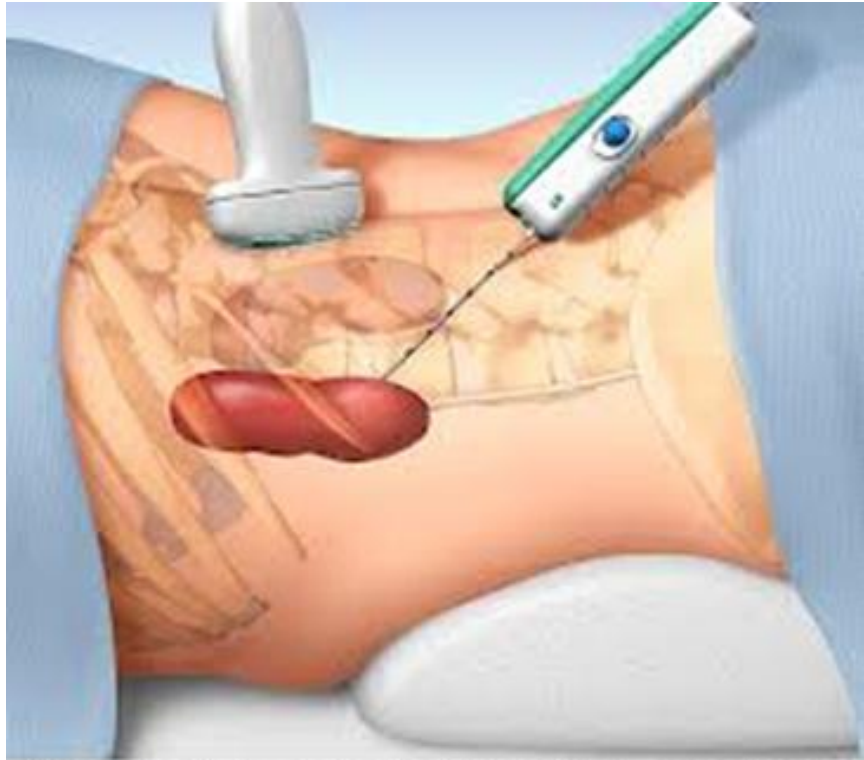

© MAXFO FOUNDATION FOR MEDICAL EDUCATION AND RESEARCH. ALL RIGHTS RESERVED.



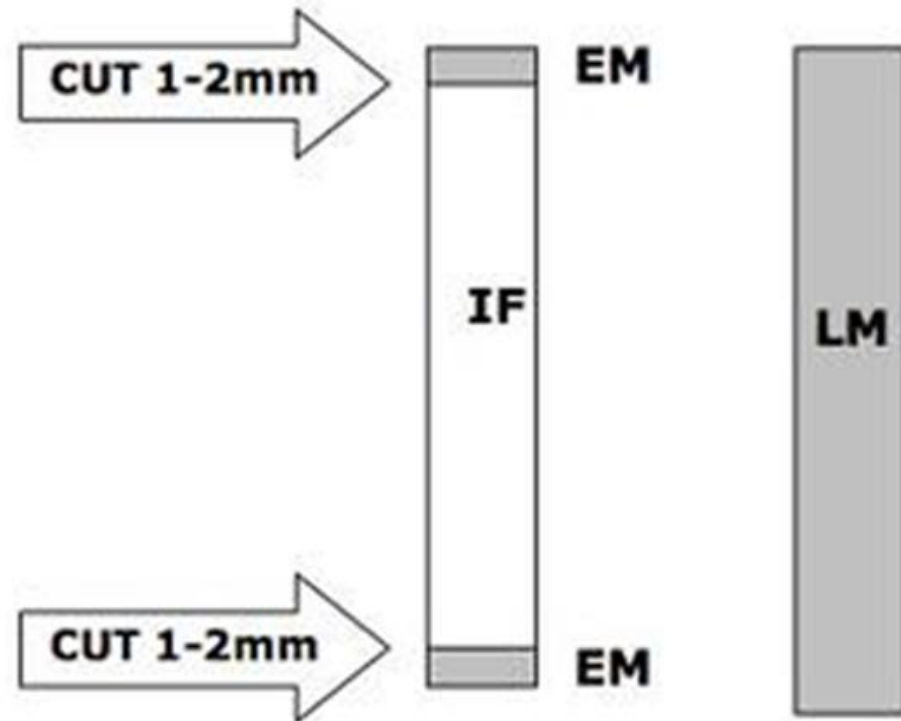

Kidney biopsy



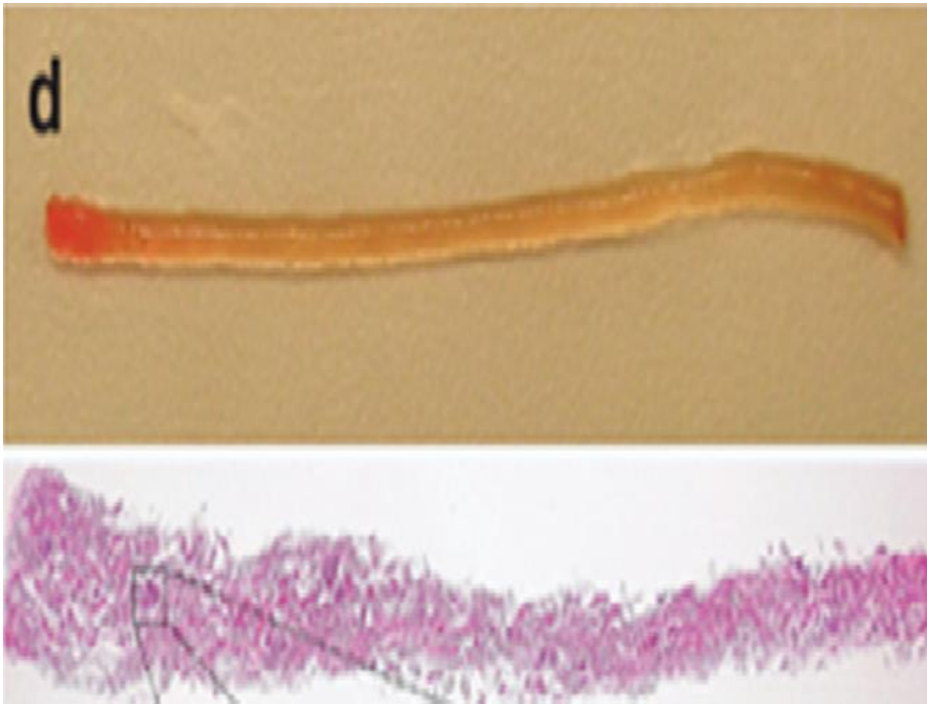

Kidney biopsy

- **Light microscopy (LM)** to study the histology in renal cortex & medulla.
- **Immunofluorescence (IF)** study is to detect
 - the presence of immunoglobulins (IgA, IgG, IgM) and complements (C3 and C1q) in the glomerular mesangium or in the wall of the glomerular capillary loops.
- **Electron microscopy (EM)** study is to detect the presence or absence of
 - effacement of the epithelial cell (podocytes) foot processes.
 - electron dense immune complex deposits
 - If deposits are present then to identify the location of the deposits in the glomeruli (mesangial/paramesangial, subepithelial, subendothelial).

Light microscopy



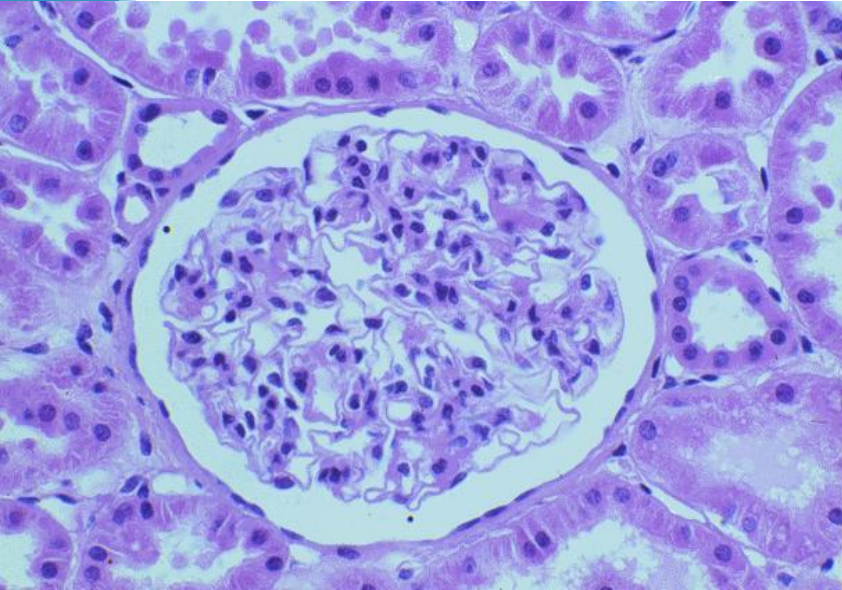

Immunofluorescence



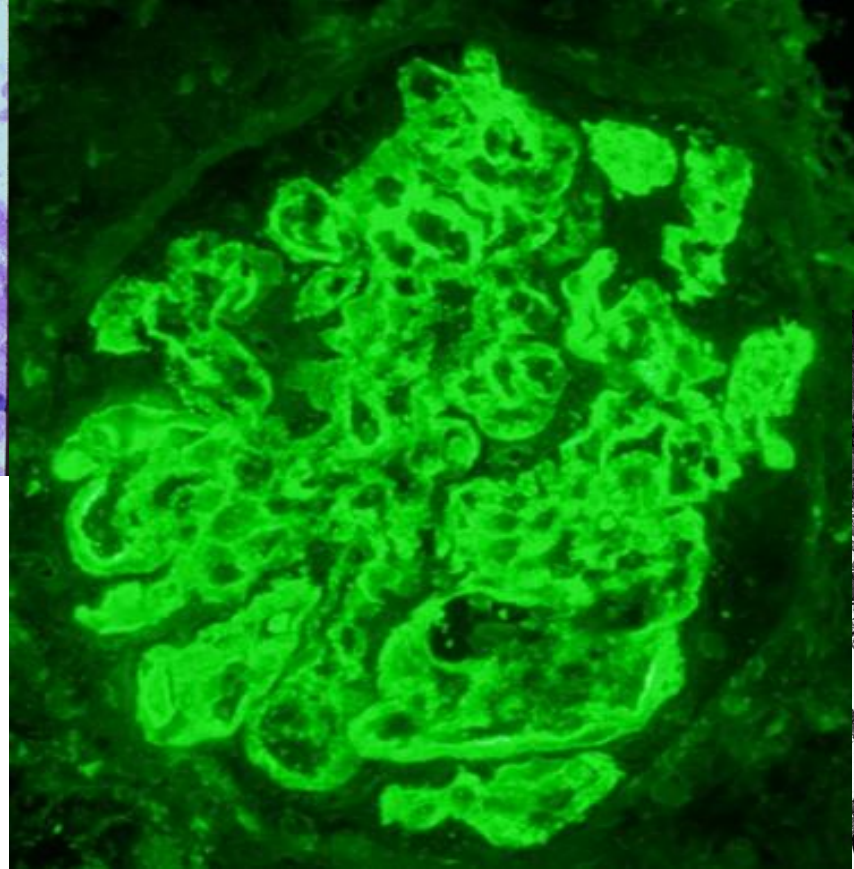

Electron microscopy



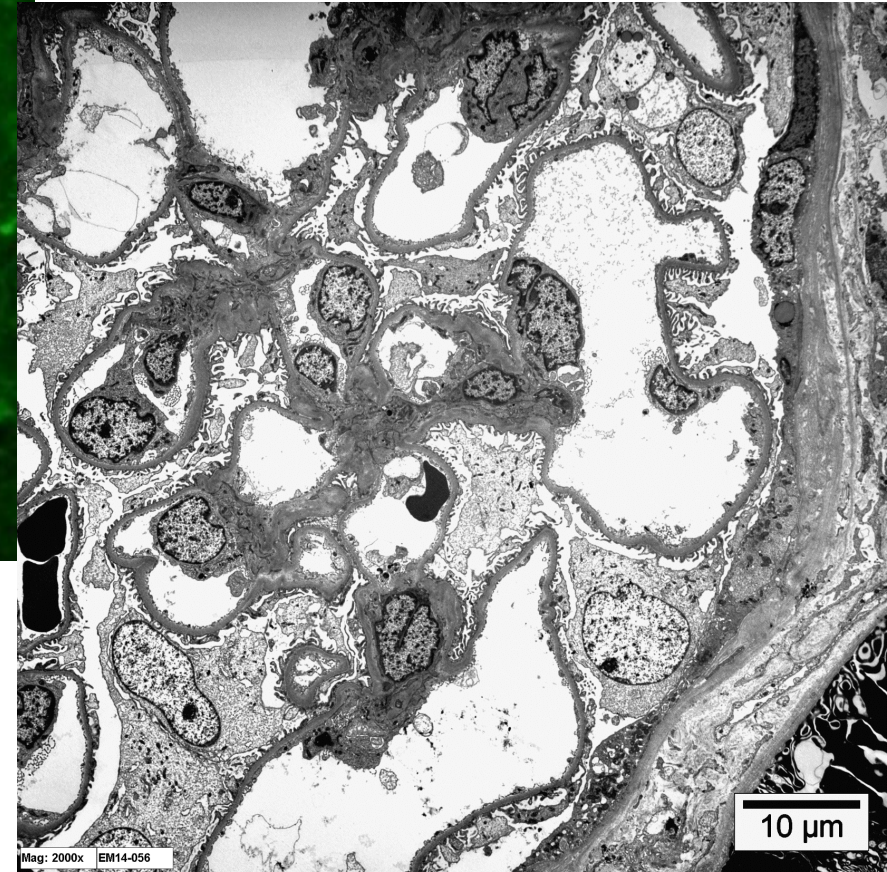

Renal failure

- **Renal failure or kidney failure (renal insufficiency):** is when the kidneys fail to adequately filter toxins and waste products from the blood. It can be acute (acute kidney injury) or chronic (chronic kidney disease).
- Renal failure is described as a decrease in glomerular filtration rate. Biochemically, renal failure is typically detected by an elevated serum creatinine level.

Note: Creatinine clearance or filtration is dependent on the glomerular filtration rate (GFR).

Renal failure can be:

- **Acute or chronic**

Acute is sudden onset, rapid reduction in urine output and usually reversible.

Chronic is gradually progressive with nephron loss and usually not reversible.

- **Pre-renal, renal or post-renal**

- **Oliguric, non-oliguric or anuric**

Oliguric: urine output less than 400cc/24hr.

Non-oliguric: urine output greater than 400cc/24hr.

Anuric: urine output less than 100cc/24hr.

Note: sometimes more than 70% of renal function can be lost before it is clinically noticeable

ACUTE KIDNEY INJURY

Acute kidney injury (AKI)

(previously called acute renal failure /ARF)

AKI is a syndrome defined by a sudden loss of renal function over several hours to days resulting in the accumulation of nitrogenous compounds such as urea and creatinine. It is characterized by

- Sudden decrease in GFR (hours to days)
- Accumulation of nitrogenous waste products.
- **Rapid rise in serum creatinine**
- **Oliguria: the urine output is markedly decreased** (usually it is less than 400 ml/day)
- Fluid imbalance; electrolyte imbalance; acid-base disturbance; and mineral disorders.

Note: in AKI → there is reduction in renal blood flow/ renal perfusion → decrease in glomerular filtration rate (this is the common pathologic pathway for AKI regardless of the cause). The decreased GFR → activation of renin-angiotensin-aldosterone system. These physiologic changes result in increased sodium reabsorption, increased water retention, increased urinary creatinine concentration, increased urine specific gravity and increased urine osmolality. Acids are retained and HCO_3 is excreted.

Acute kidney injury (AKI)

Definition

Based on Kidney Disease Improving Global Outcomes (KDIGO) AKI can be diagnosed if any one of the following is present:

AKI is *defined* as any of the following:

- 1 Increase in sCr ≥ 0.3 mg/dL (≥ 26.5 $\mu\text{mol/L}$) within 48 hours; or
- 2 Increase in sCr ≥ 1.5 times baseline, which is known or presumed to have occurred within the prior 7 days; or
- 3 Urine volume < 0.5 mL/kg/h for 6 hours.

Causes of AKI (etiologic classification)

AKI can be divided into pre-renal, renal or post-renal etiology.

- **Pre-renal (55-60%)**: the renal tubular and glomerular functions are normal. Here the GFR is decreased due to reduced renal perfusion.
- **Renal/ intrarenal/ intrinsic (35-40%)**: is due to diseases of the kidney itself (which is associated with release of renal afferent vasoconstrictors)
- **Post-renal (5-10%)**:



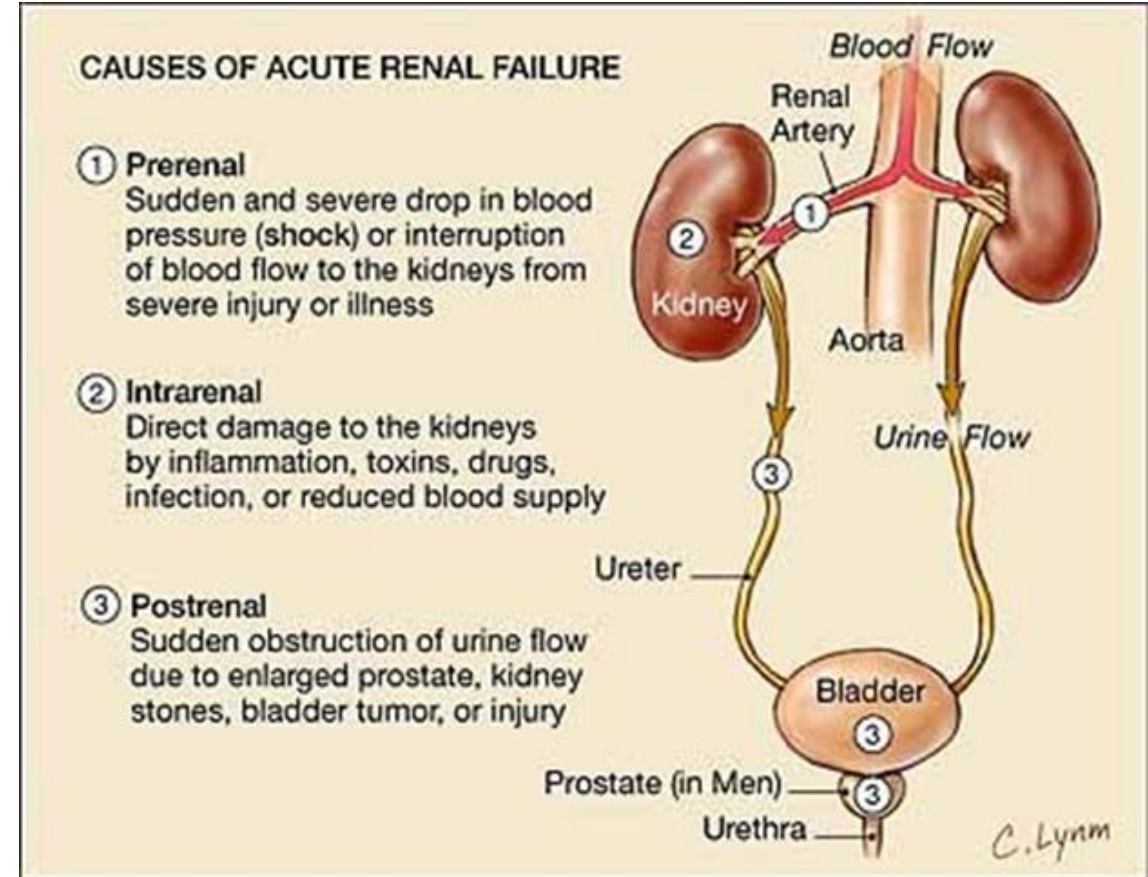

Pre-renal causes of ARF (pre-renal azotemia)

- Pre-renal pathology is the most common cause of ARF
- It results from **decreased renal perfusion/ hypoperfusion** (i.e. decreased effective blood flow to the kidney).
- Normally there are compensatory mechanism but in severe hypoperfusion → GFR is markedly decreased → AKI.
- The treatment of the cause restores the renal function.

Pre-renal causes of ARF are:

- Anything that leads to renal hypoperfusion:
 - Hypovolemia: e.g. hemorrhage, volume depletion (dehydration or GIT fluid loss in vomiting, diarrhea), hypoalbuminemia, diuretics, third space losses (burns, peritonitis, muscle trauma) etc.
 - Impaired cardiac function (cardiac failure, myocardial infarction, massive pulmonary embolism)
 - Sepsis, septic shock (AKI can occur in patients with sepsis. Combination of AKI & sepsis has a high mortality rate.
 - Cirrhosis (cirrhotic patients can develop a type of kidney injury that is secondary to renal vasoconstriction known as hepatorenal syndrome)
 - Anaphylaxis
 - Other causes: surgery, NSAIDS and other nephrotoxic drugs etc.

Renal causes of AKI

(intrinsic causes)

- Diseases of the kidney → can lead to AKI.
- The renal causes of ARF are divided into glomerular, tubular, vascular and interstitial causes. The disease may involve one or more of the above mentioned renal compartments.
- Common causes include acute tubular injury/necrosis, acute interstitial nephritis and severe forms of active glomerulonephritis.
- **Note:** the contrast medium/dye used in various radiological tests can occasionally induce AKI.

RENAL causes of AKI

Glomerular causes

Severe forms of active glomerulonephritis (GN) has glomerular injury → reduction in total filtration area → reduction in GFR. Examples include:

- Post infectious GN
- Rapid progressive crescentic GN
- Active autoimmune GN
- Etc.

Tubular causes

Acute Tubular Injury/ Necrosis

It can be ischemic cause or nephrotoxic cause

Ischemic:
prolonged ischemia to nephrons leads to tubular injury and necrosis

Toxic: toxicity to nephrons leads to tubular injury & necrosis

I) Endogenous toxins

Pigments and casts:

- Myoglobinuria (in Rhabdomyolysis)
- Hemoglobinuria
- Myeloma casts
- Etc.

II) Exogenous toxins

Nephrotoxic drugs:

- Aminoglycosides (antibiotic).
- Amphotericin B
- Calcineurin inhibitors (e.g., tacrolimus)
- Etc.

Radiograph contrast medium/dyes induced toxicity

Vascular causes

Various forms of vasculitis and emboli lead to reduced renal blood flow due to vascular obstruction or destruction, thus lowering the GFR
e.g.

- Vasculitis
- Thromboembolic disease (renal artery/ renal vein thrombosis)
- Thrombotic microangiopathies (HUS/ TTP)
- Malignant hypertension

Interstitial causes

Acute Tubulo-interstitial Nephritis (TIN)

e.g.

- Drug induced TIN
- Autoimmune TIN
- Infections TIN

Rarely malignant infiltration in interstitium can cause AKI

Post renal causes of AKI/ ARF

Any obstruction to the outflow of urine:

- In young → congenital or structural abnormality
- Older male → prostatic enlargement (benign prostatic hyperplasia)
- Obstruction by stones in the urinary tract (e.g. bilateral renal calculi)
- Any tumor in the ureters, bladder, prostate, urethra causing obstruction of the urinary tract.
- External compression (from the outside) of the urinary tract by retroperitoneal fibrosis or tumors (e.g. carcinoma of cervix).

Summary of causes of AKI

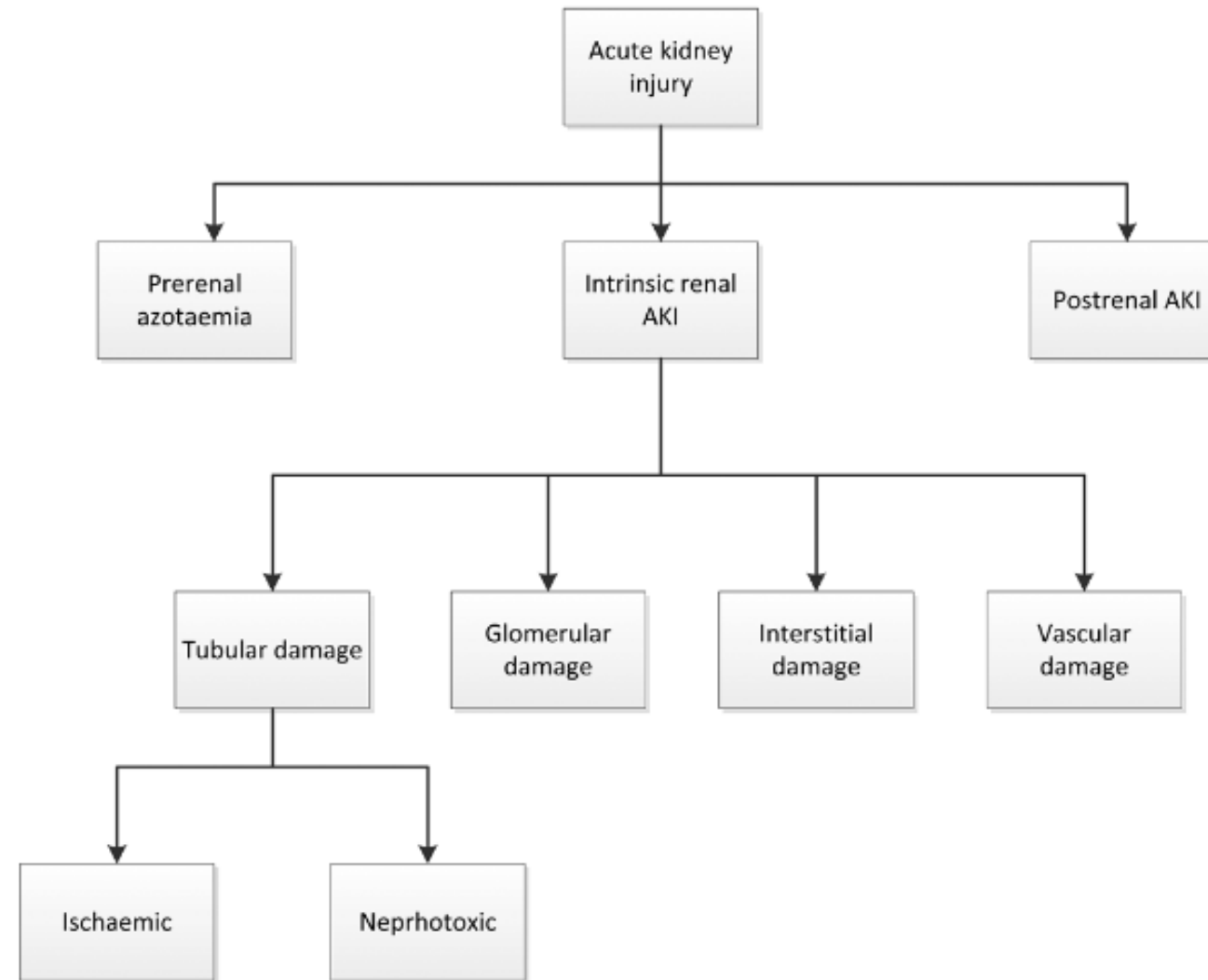

Figure 1. Aetiologies of acute kidney injury

Summary of causes of AKI



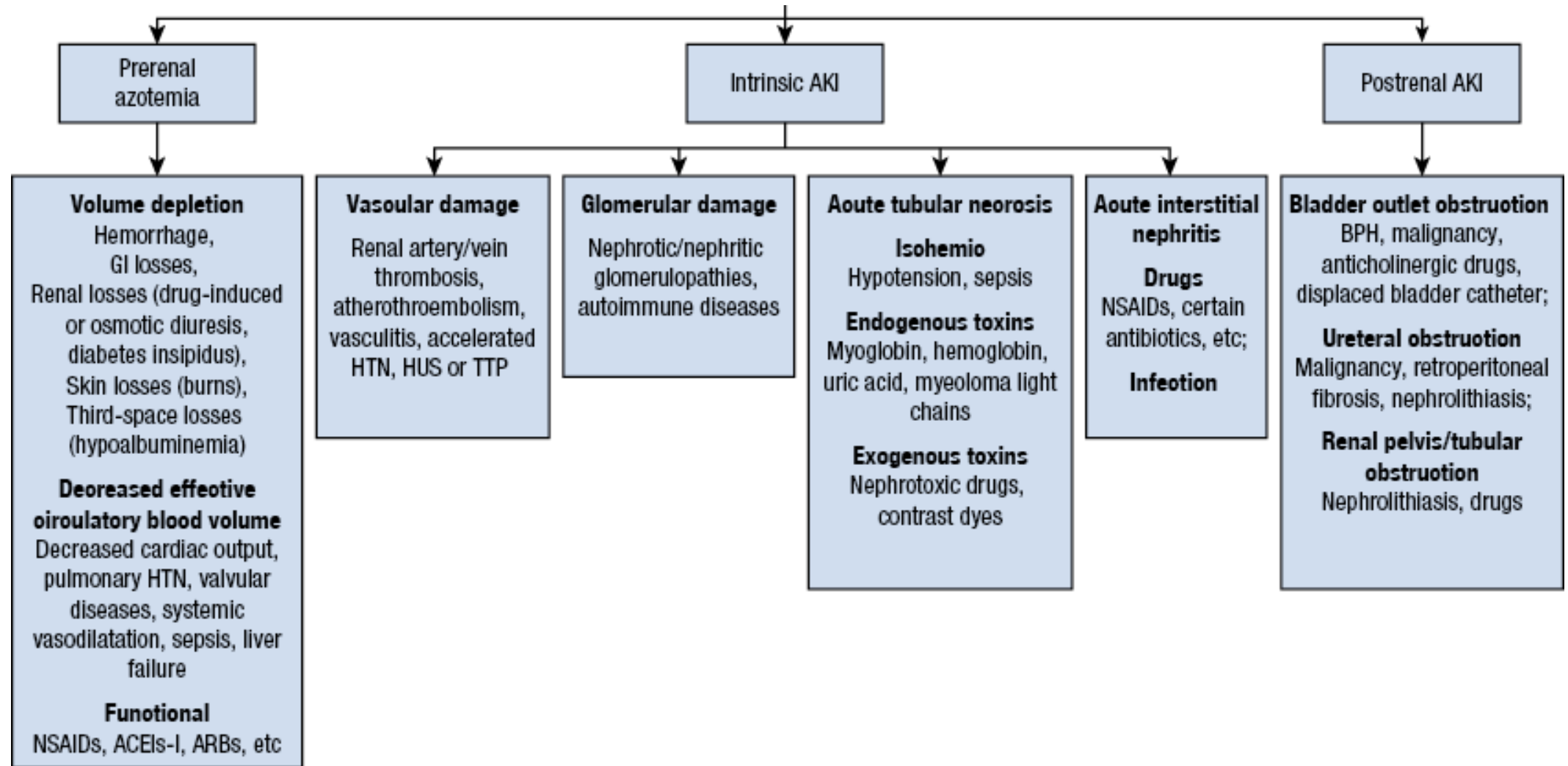

Source: Wells BG, DiPiro JT, Schwinghammer TL, DiPiro CV:
Pharmacotherapy Handbook, Eighth Edition

Copyright © The McGraw-Hill Companies, Inc. All rights reserved.

Possible kidney histopathology in ARF/ AKI

The kidney biopsy of a patient with AKI can show any of the previously mentioned causes. The common causes are:

- Tubular cause: acute tubular injury or acute tubular necrosis
- Interstitial cause: acute tubulointerstitial nephritis (later lectures)
- Glomerular cause:
 - Post infectious glomerulonephritis (later lectures)
 - Rapid progressive crescentic glomerulonephritis (later lectures)

Acute tubular injury/ necrosis

(tubular cause of AKI)

Acute tubular injury and Acute tubular necrosis

In acute tubular injury/ necrosis there is damage to the epithelial cells of the renal tubule and it leads to rapid decline of renal function (i.e. AKI) and presence of granular casts and tubular cells in urine. The damage can be induced by:

- 1. Ischemia leading to ischemic injury:** Significant ischemia to the kidney → reduction in GFR → acute tubular injury/ necrosis. Any condition that causes prolonged and persistent hypovolemia or circulatory shock can lead to ischemic injury e.g. extensive trauma and burns, hemorrhage, pancreatitis, incompatible blood transfusions, dehydration, septic shock, etc. The straight segment of the proximal tubule is most vulnerable to ischemia.
- 2. Substances toxic to the kidney leading to nephrotoxic injury:** here the AKI is caused by direct injury of the tubules by toxins. Causes include:
 - Antibiotics: Aminoglycosides, Tetracyclines, Amphotericin, Cephalosporins etc.
 - Heavy metals: Mercury, Lead, Arsenic, Gold salts, Barium etc.
 - Miscellaneous: Cisplatin, Doxorubicin, Carbon tetrachloride, Radiographic contrast agents, etc.

Acute tubular injury/ necrosis

Gross morphology

- bilaterally enlarged & swollen kidneys (due to edema)
- Cut surface shows a pale cortex and a dark & congested medulla



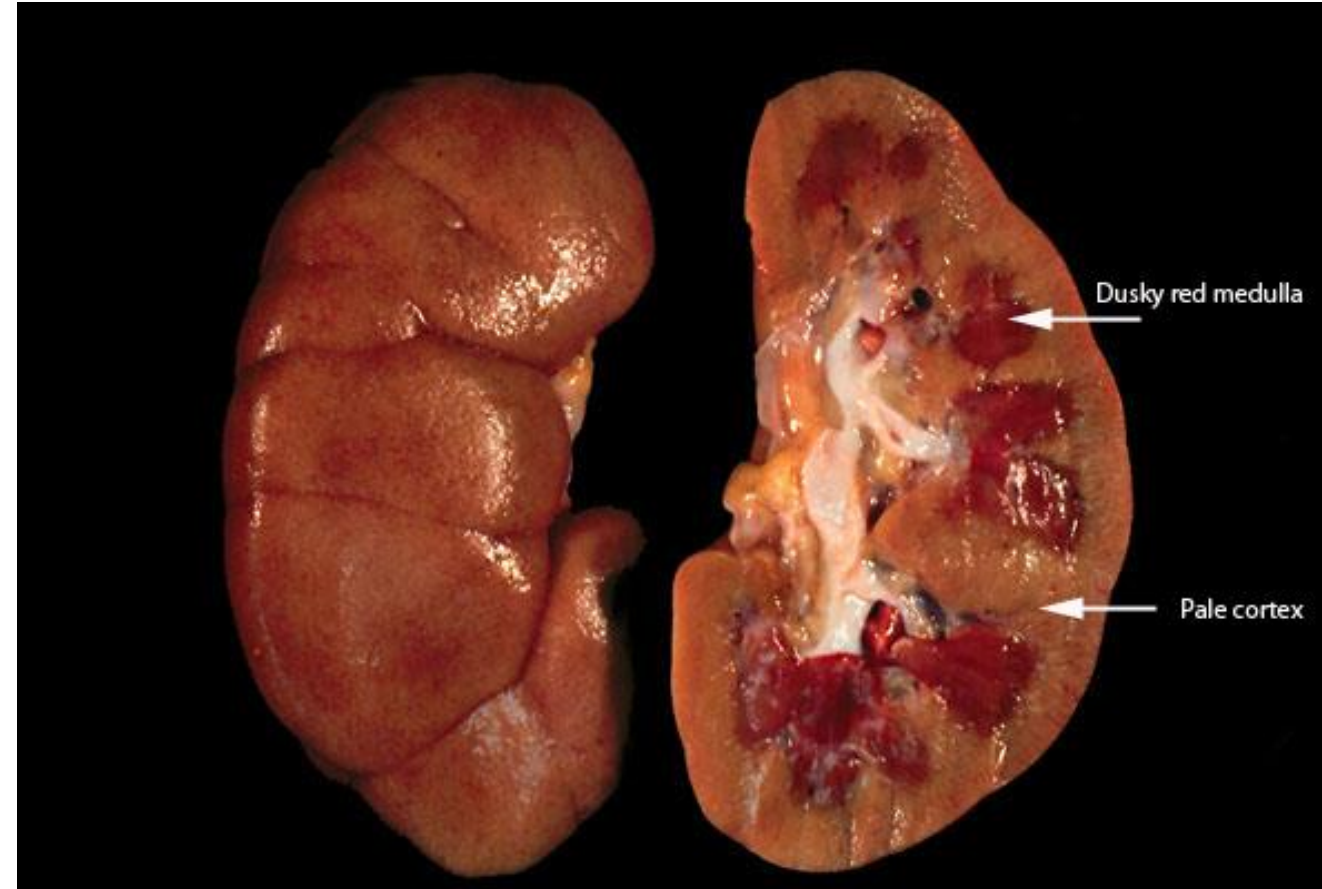

Acute tubular injury/necrosis

Histology:

- Ranges from tubular epithelial cell swelling (mild injury) to tubular epithelial cell necrosis (severe injury).
- The proximal tubules are dilated with thinning of tubular wall.
- The tubular epithelial cells are flattened and show loss of brush border
- Hyaline, granular and pigmented casts are present in the lumen of the distal tubules.
- The interstitium has mild edema.
- Later as healing begins there is subsequent regeneration of the tubular epithelial cells



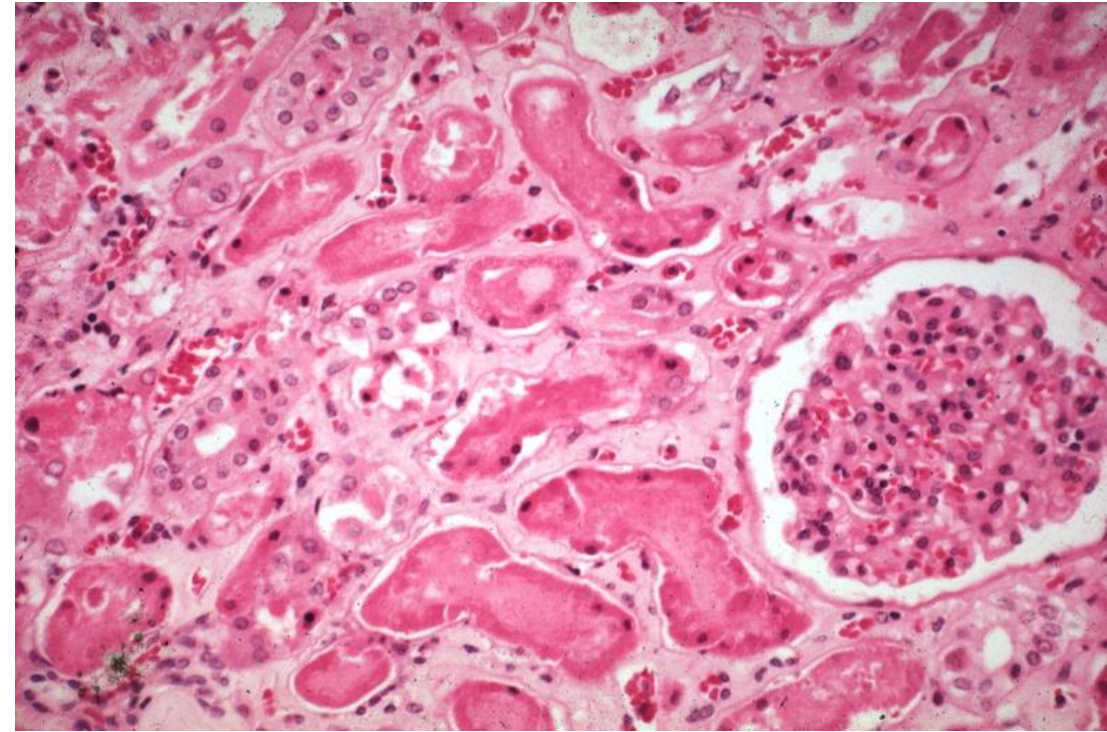

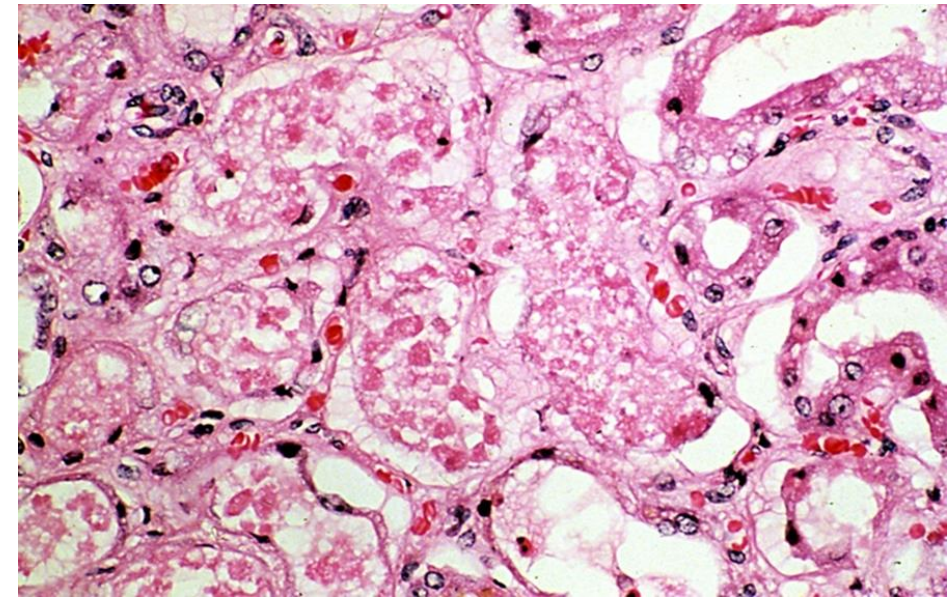

Normal tubule



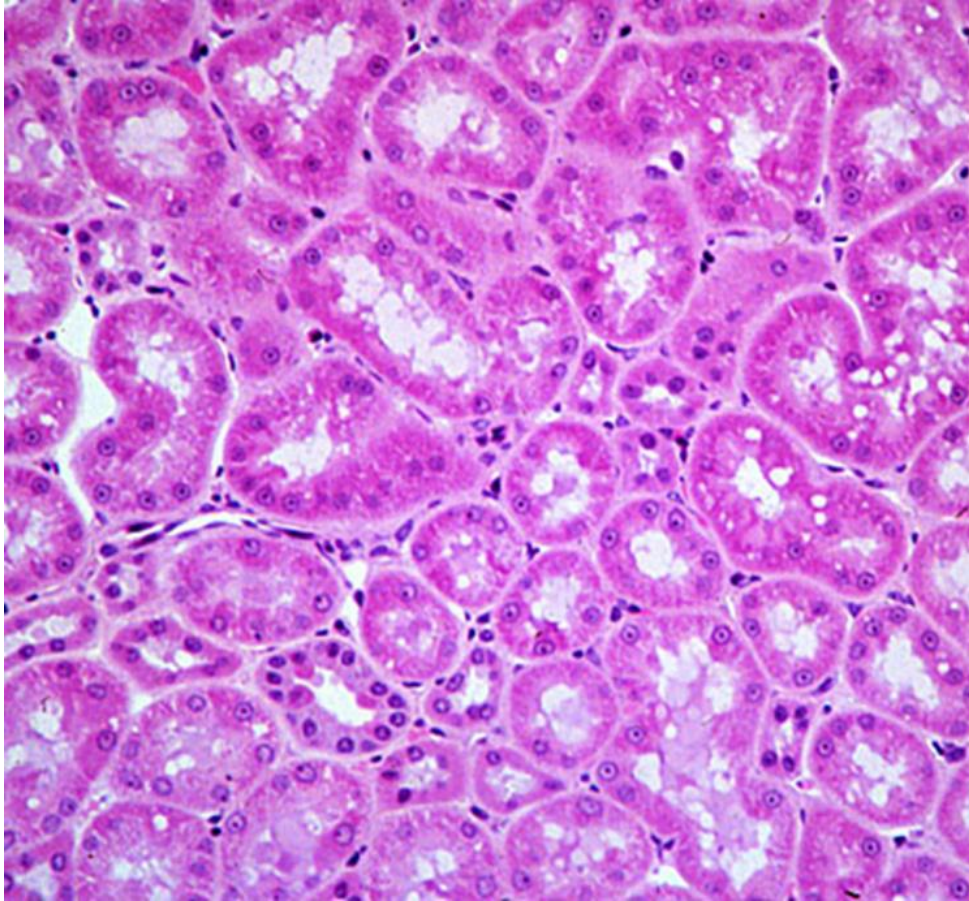

ATN

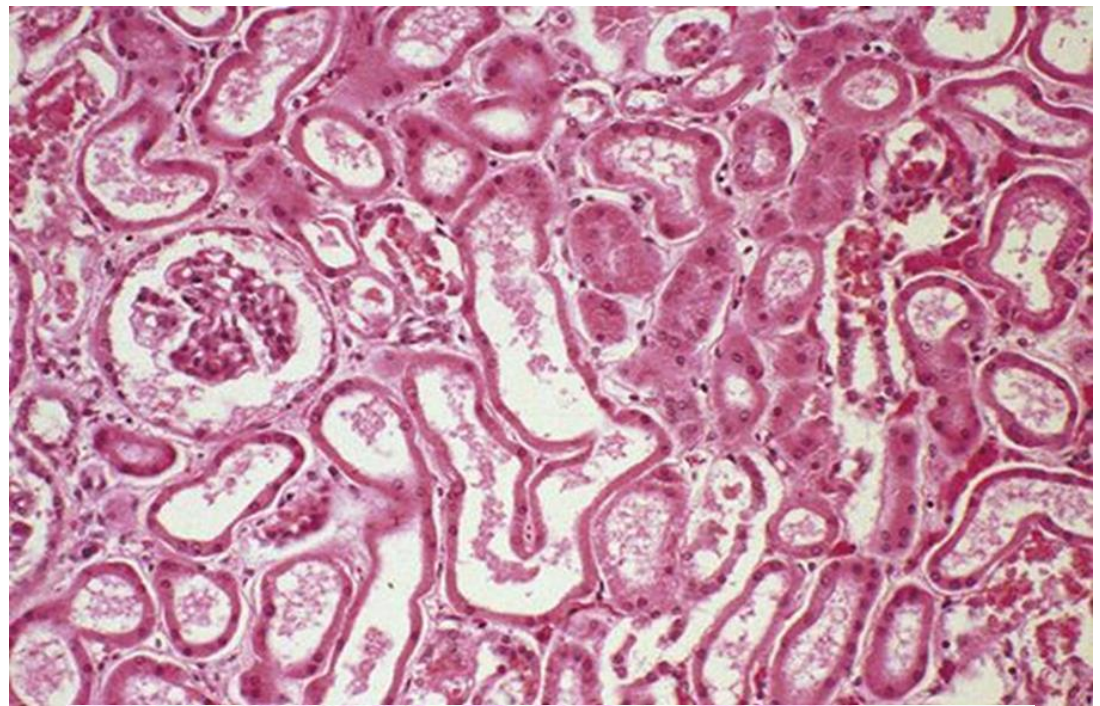

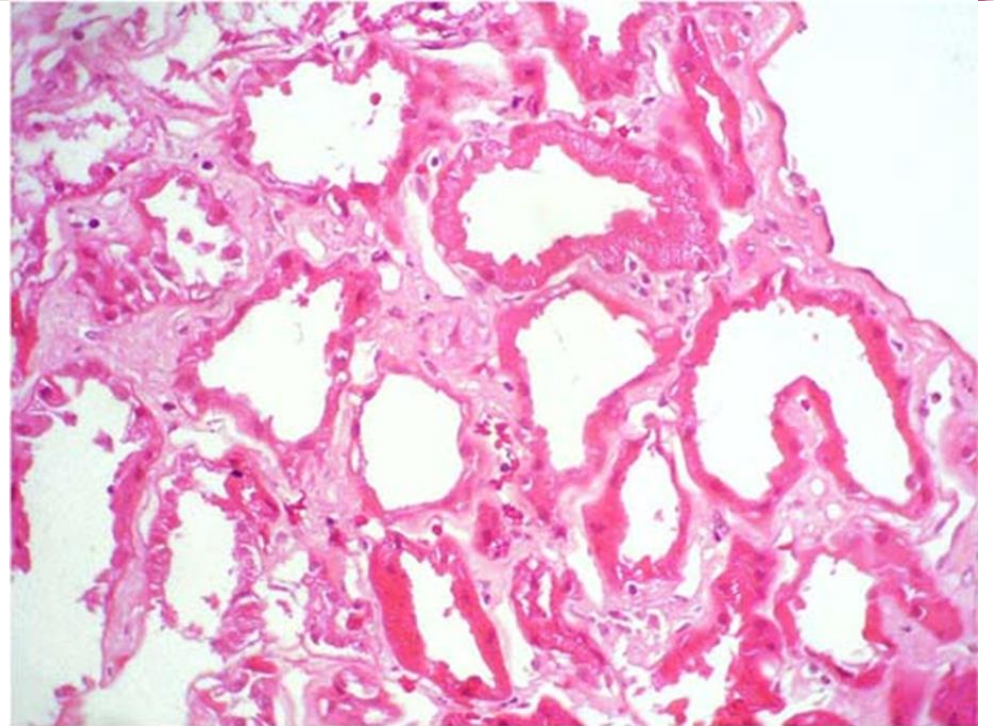

Clinical features of AKI:

- Oliguria: Decreased urine output (occasionally urine output remains normal). Typically the urinary output is < 400 ml/day.
- Defective elimination of metabolic waste, water, electrolytes, and acids from the body. Waste material is accumulated in the body which causes azotemia (→ vomiting), acid-base imbalance (→ acidosis) and electrolyte imbalance like hypernatremia and hyperkalemia (→ abnormal heart rhythms, risk of heart failure, weakness and muscle paralysis).
- Salt and water retention → generalized edema starting with swelling in your legs, ankles or feet.
- Pulmonary edema (shortness of breath due to extra fluid on the lungs) during this phase.
- Other features include:
 - Hypotension
 - Tachycardia
 - Nephritic syndrome
 - Nausea, vomiting, flank pain
 - Fatigue
 - Uremic encephalopathy, confusion, seizures or coma in severe cases
 - Sometimes acute kidney failure causes no signs or symptoms and is detected through lab tests done for another reason.

Treatment

- Treat the underlying etiology.
- Dialysis
- Correction of fluid imbalance.
- Correction of acidosis and electrolyte imbalance e.g. hyperkalemia:



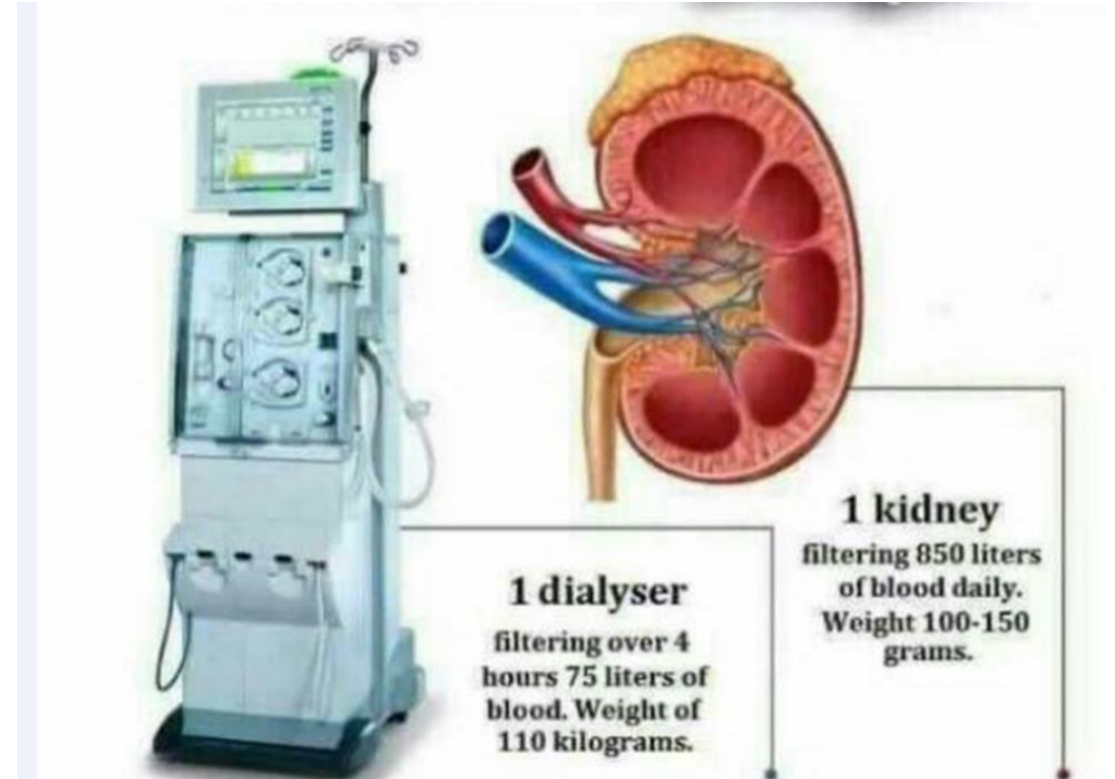

Thank you