### **MUSCULAR TISSUE**

#### **Objectives:**

By the end of this lecture you should be able to:

Identify and describe the histological structure of the three types of muscle cells and list the differences between them.

### **MUSCULAR TISSUE**

- Made of elongated muscle cells (fibers).
- 3 types of muscles (muscle fibers):
  - 1- Skeletal: striated, voluntary.
  - 2- Cardiac: striated, involuntary.
  - 3- Smooth: nonstriated, involuntary.

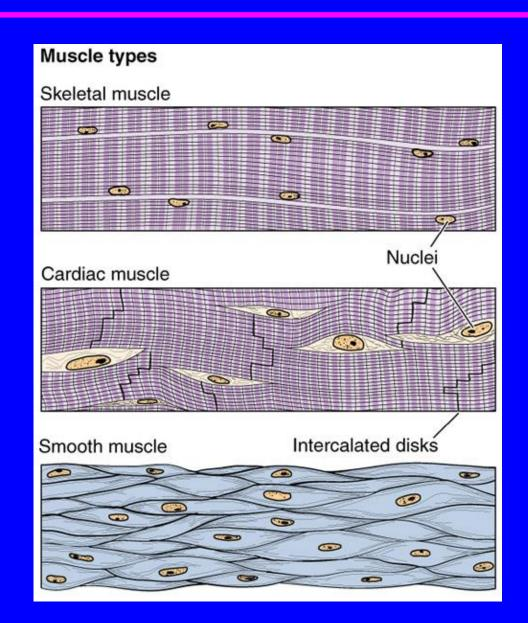

### SKELETAL MUSCLE

- The whole muscle is covered by a C.T. covering, the epimysium.
- Consists of parallel skeletal muscle fibers, arranged in bundles, separated by C.T. septa, the perimysium.
- The individual fibers are separated by C.T., endomysium.

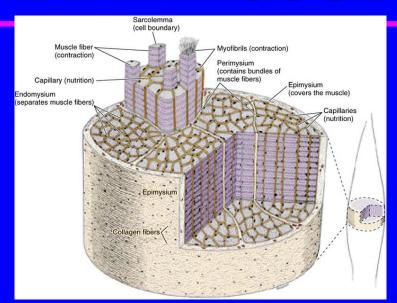

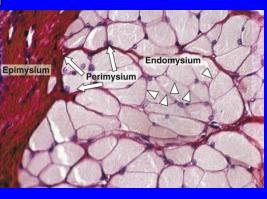

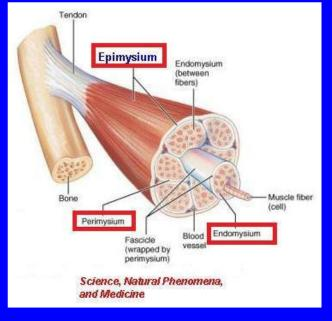

#### **L.M. Picture:**

- Cylindrical in shape.
- Non-branched.
- Covered by a clear cell membrane, the sarcolemma.
- Multinucleated: nuclei are multiple and are peripherally located (close to the sarcolemma).
- Cytoplasm (sarcoplasm) is acidophilic and shows clear transverse striations.

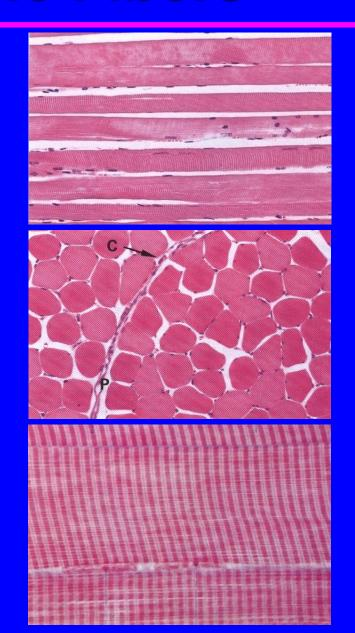

#### E.M. Picture:

#### Sarcoplasm contains:

- Parallel myofibrils.
- Numerous <u>mitochondria</u>, arranged in rows between the myofibrils.
- Well developed smooth endoplasmic reticulum (sarcoplasmic reticulum-SR).
- Myoglobin pigment.
- Glycogen.

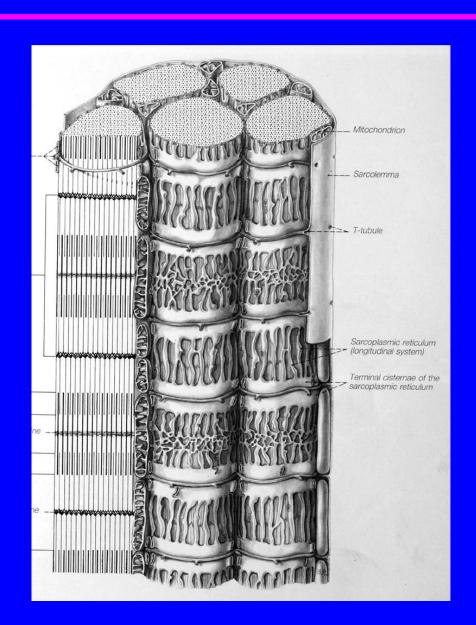

# E.M. Picture of Myofibrils:

- Contractile threads
   (organelles), arranged
   longitudinally in the
   sarcoplasm.
- Each myofibril shows alternating dark (<u>A</u>) and light bands (<u>I</u>).
- The A band shows a pale area in the middle (<u>H band</u>) which is divided by a dark line (<u>M line</u>).
- The (I) band shows a dark line in the middle (<u>Z line</u>).

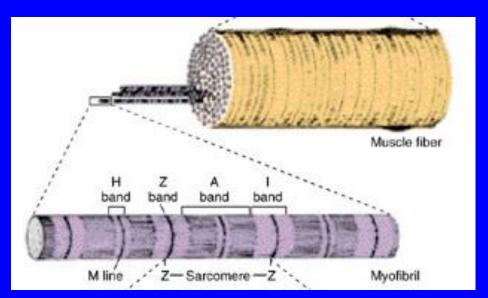



#### E.M. Picture of Myofibrils:

- The <u>sarcomere</u> is the segment between 2 successive Z lines. <u>It is the contractile unit of a myofibril</u>.
- The myofibrils are formed of myofilaments (thick myosin and thin actin).
- The (A) band is formed of <u>myosin</u> myofilaments mainly and the terminal ends of actin myofilaments.
- The (I) band is formed of actin myofilaments.



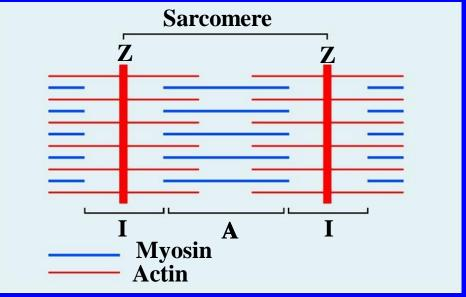

### CARDIAC MUSCLE

- Found in the myocardium.
- Striated and involuntary.
- L.M. Picture of Cardiac Muscle Fibers:
  - Cylindrical in shape.
  - Intermediate in diameter between skeletal and smooth muscle fibers.
  - Branch and anastomose.
  - Covered by a thin sarcolemma.
  - Mononucleated. Nuclei are oval and central.
  - Sarcoplasm is acidophilic and shows <u>non-clear striations</u> (fewer myofibrils).
  - Divided into short segments (cells)
     by the <u>intercalated discs</u>.

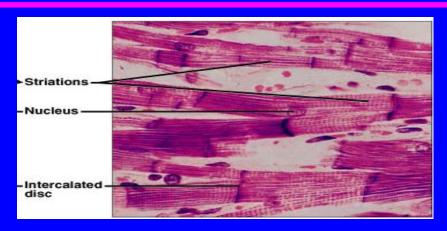

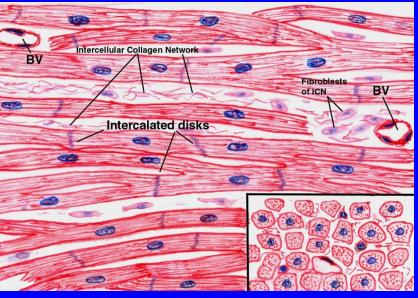

### **Cardiac Muscle Fibers**

#### E.M. Picture:

- Few myofibrils.
- Numerous mitochondria.
- Less abundant SR.
- Glycogen & myoglobin.
- Intercalated discs: are formed of the two cell membranes of 2 successive cardiac muscle cells, connected together by junctional complexes (desmosomes and gap junctions).



### **SMOOTH MUSCLE**

- Present in walls of blood vessels and viscera (digestive, urinary, genital .... etc).
- Non-striated and involuntary.
- L.M. Picture of Smooth Muscle Fibers:
  - Fusiform in shape (spindle-shaped).
  - Small diameter.
  - Non-branched.
  - Thin sarcolemma.
  - Mononucleated. Nuclei are oval & central in position.
  - Sarcoplasm is non-striated and acidophilic.

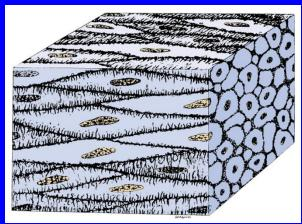

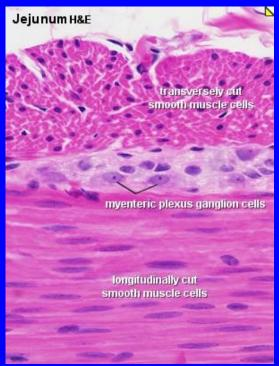

### **Smooth Muscle Fibers**

#### E.M. Picture:

- Sarcoplasm contains mitochondria and sarcoplasmic reticulum.
- Myosin & actin
  filaments are
  irregularly arranged
  (that's why no
  striations could be
  observed).
- Cells are connected together by gap junctions for cell communication.

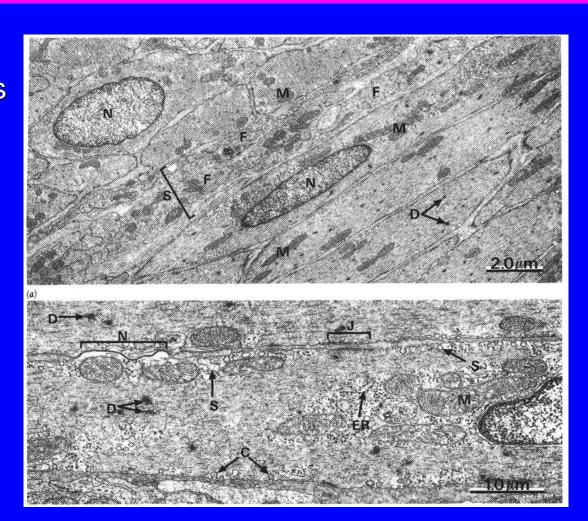

#### REGENERATION OF MUSCLE

#### (1) Skeletal muscle cells:

- Can not divide.
- Limited regeneration by satellite cells (stem cells on the muscle cell's surface).

#### (2) Cardiac muscle cells:

- No regenerative capacity.

#### (3) Smooth muscle cells:

- Can divide.
- Regenerate from pericytes.
- → <u>active</u> regenerative response.

# Comparison between different types of muscle fibers

	SKELETAL	CARDIAC	SMOOTH
Site	Muscle attached to skeleton	Myocardium of the heart	Viscera, e.g. stomach
Shape	Cylindrical	Cylindrical	Fusiform
Diameter	Largest	Medium-sized	Smallest
Branching	Non-branched	Branched	Non-branched
Striations	Clear	Not clear	Absent
Intercalated discs	Absent	Present	Absent
Nuclei	Numerous and peripheral	One central nucleus	One central nucleus
Action	Voluntary	Involuntary	Involuntary
Regeneration	Limited	No	Active

## THANK YOU