Respiratory System

Practical Pictures



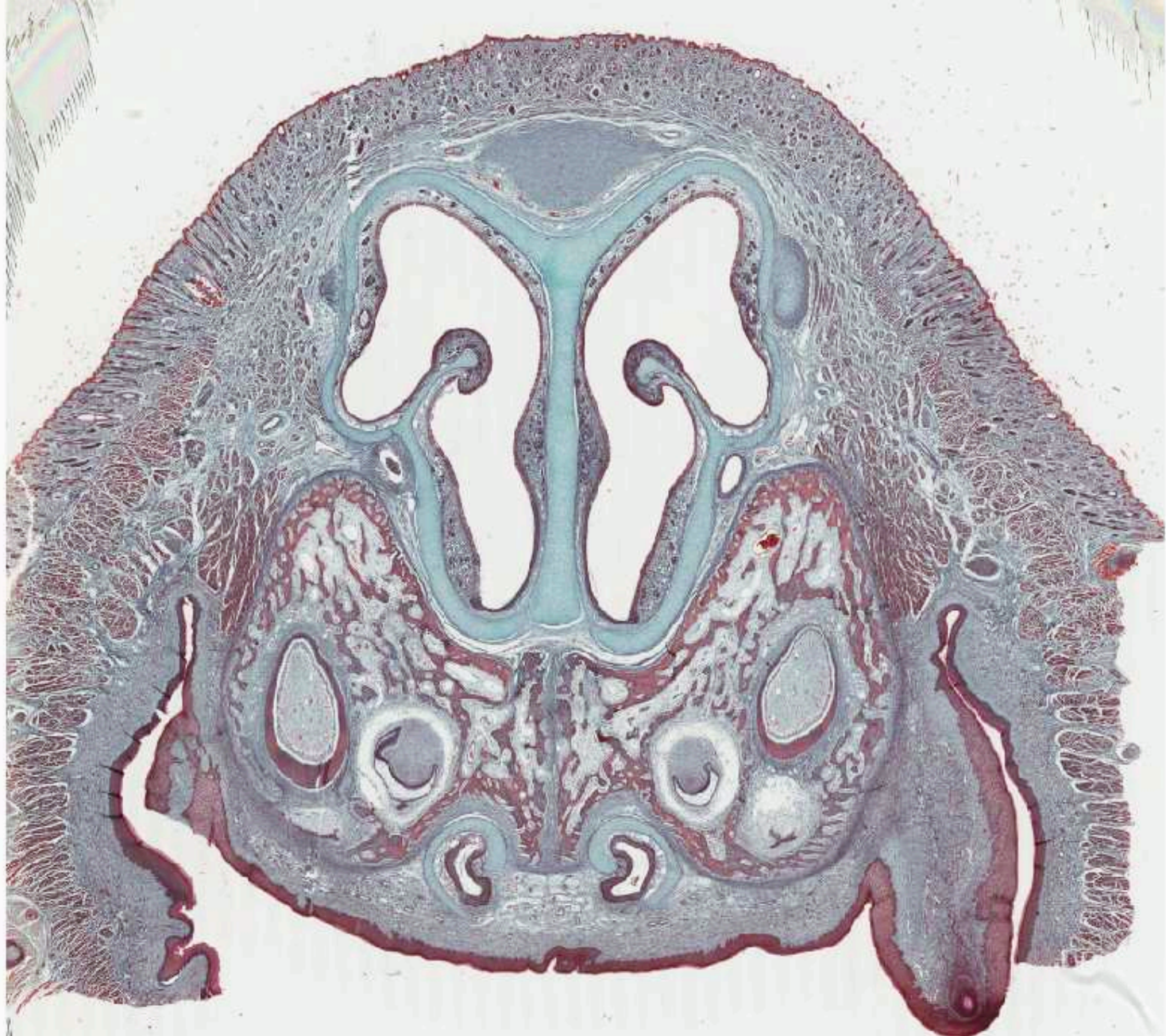

NASAL CAVITY AND SEPTUM



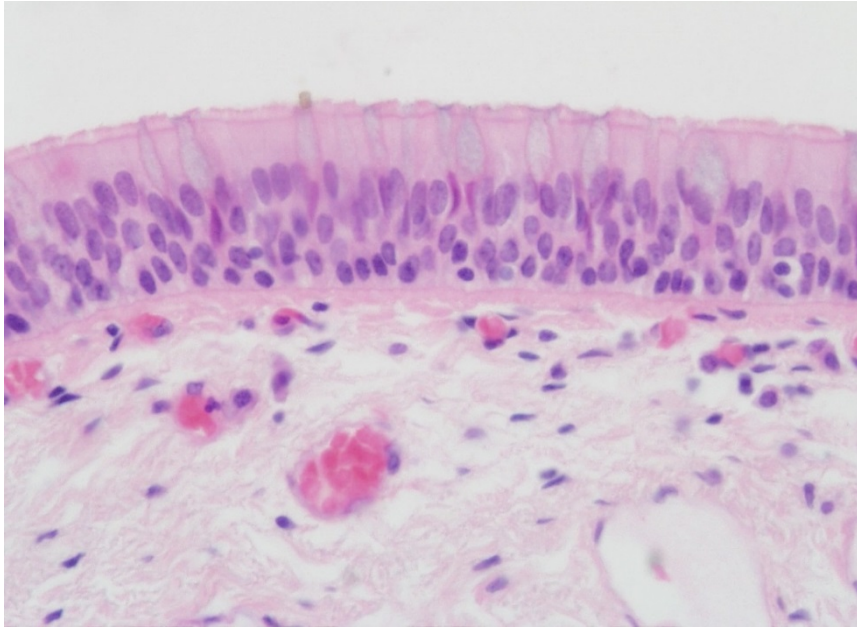

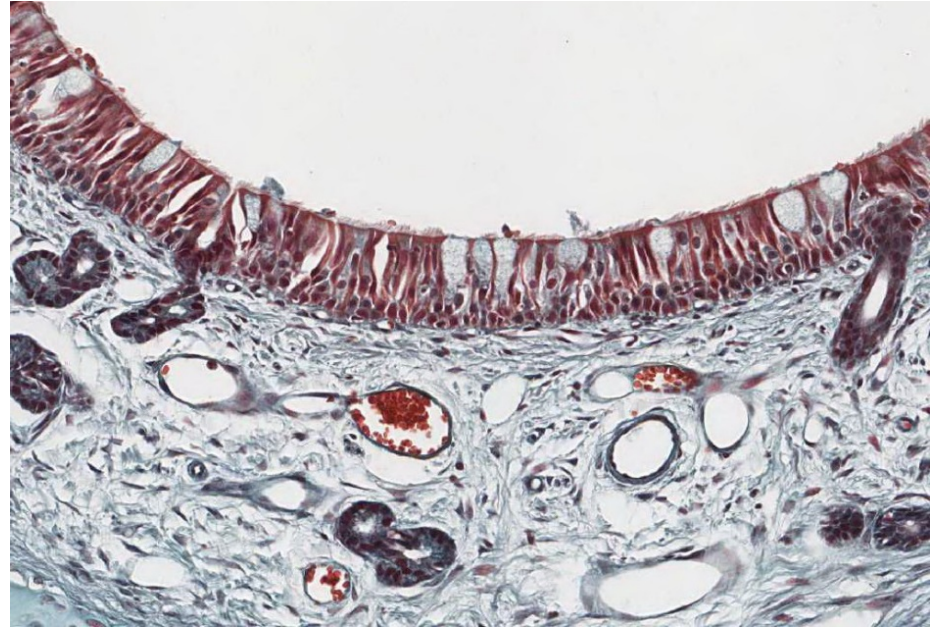

respiratory epithelium and lamina propria



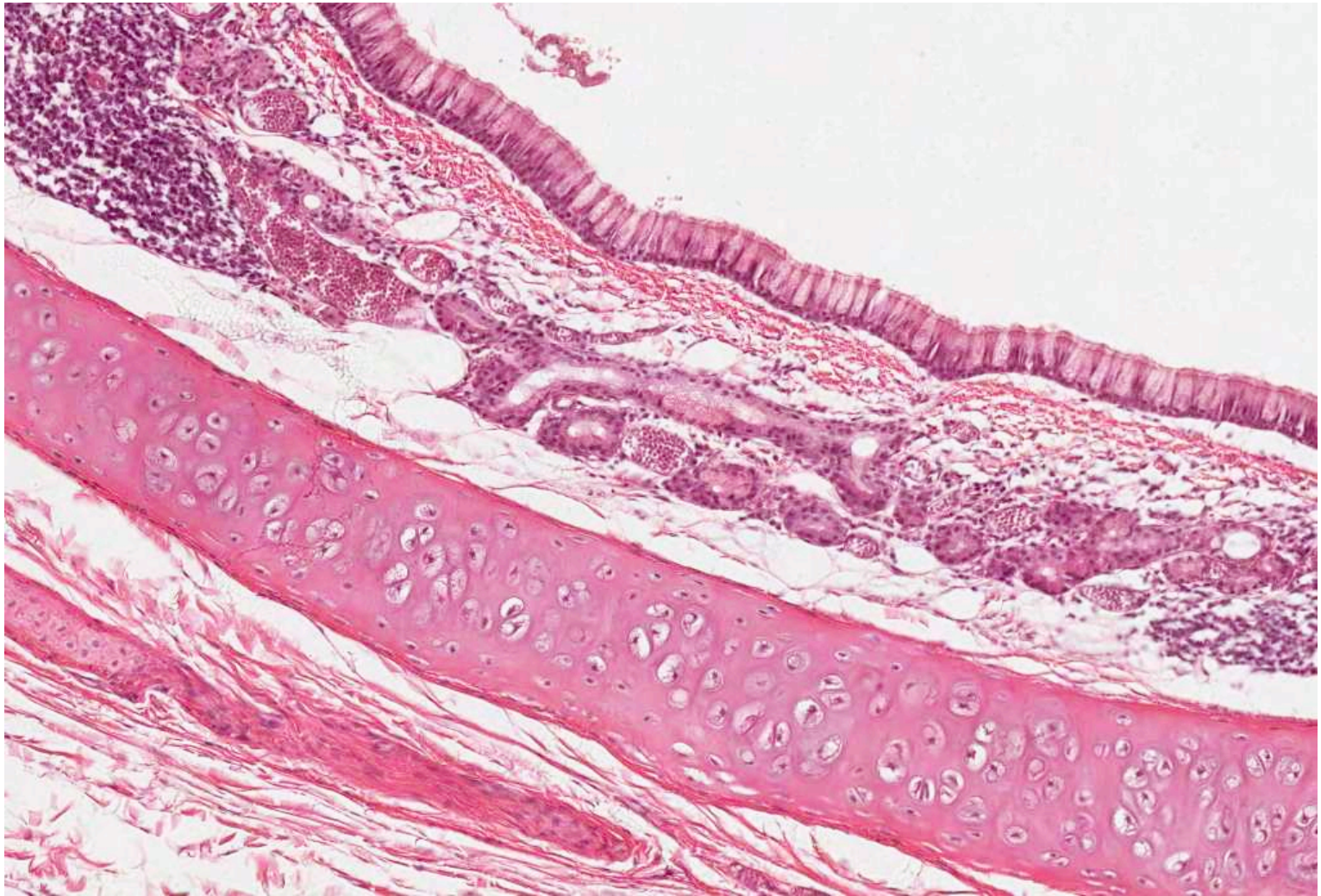

Trachea



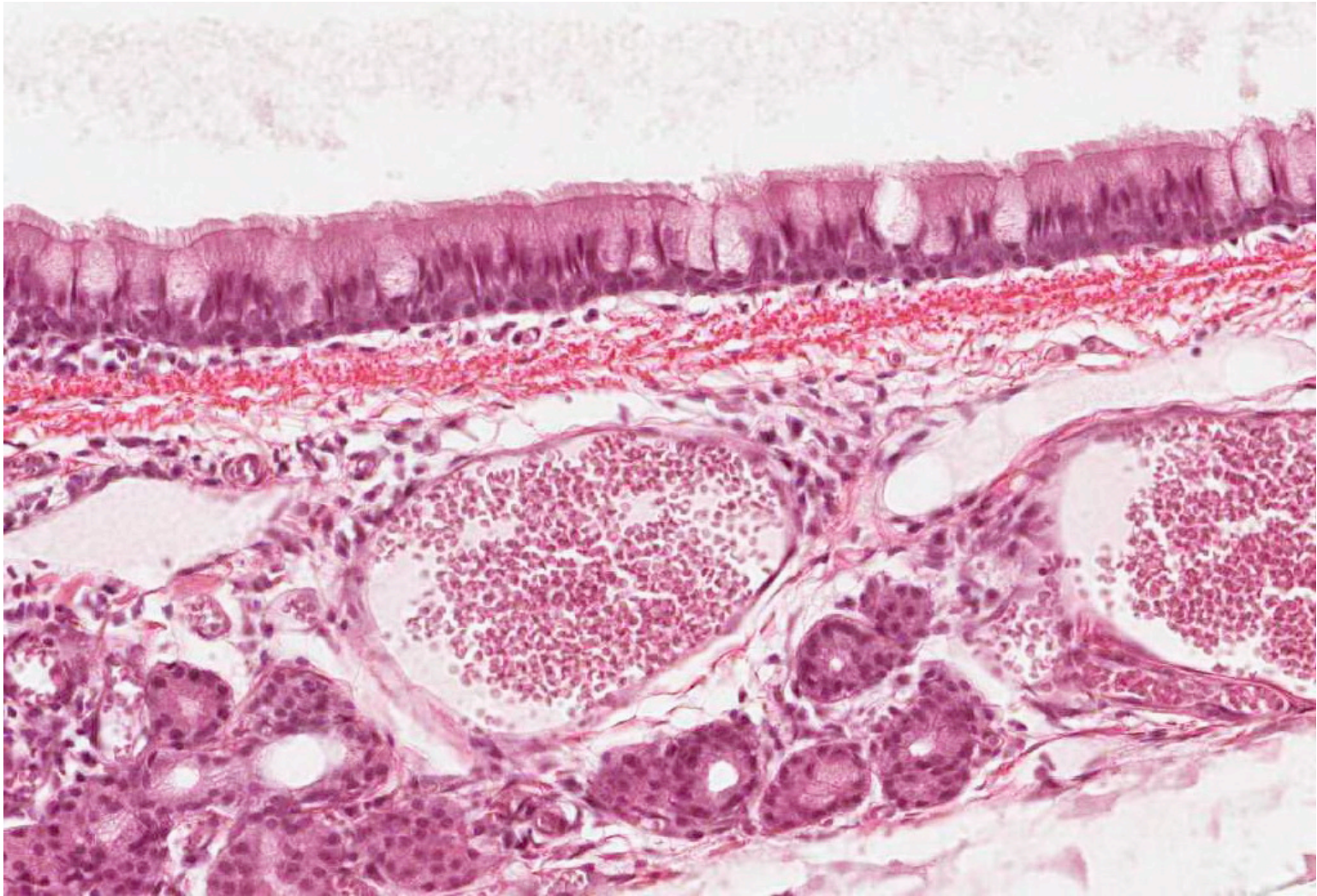

Trachea



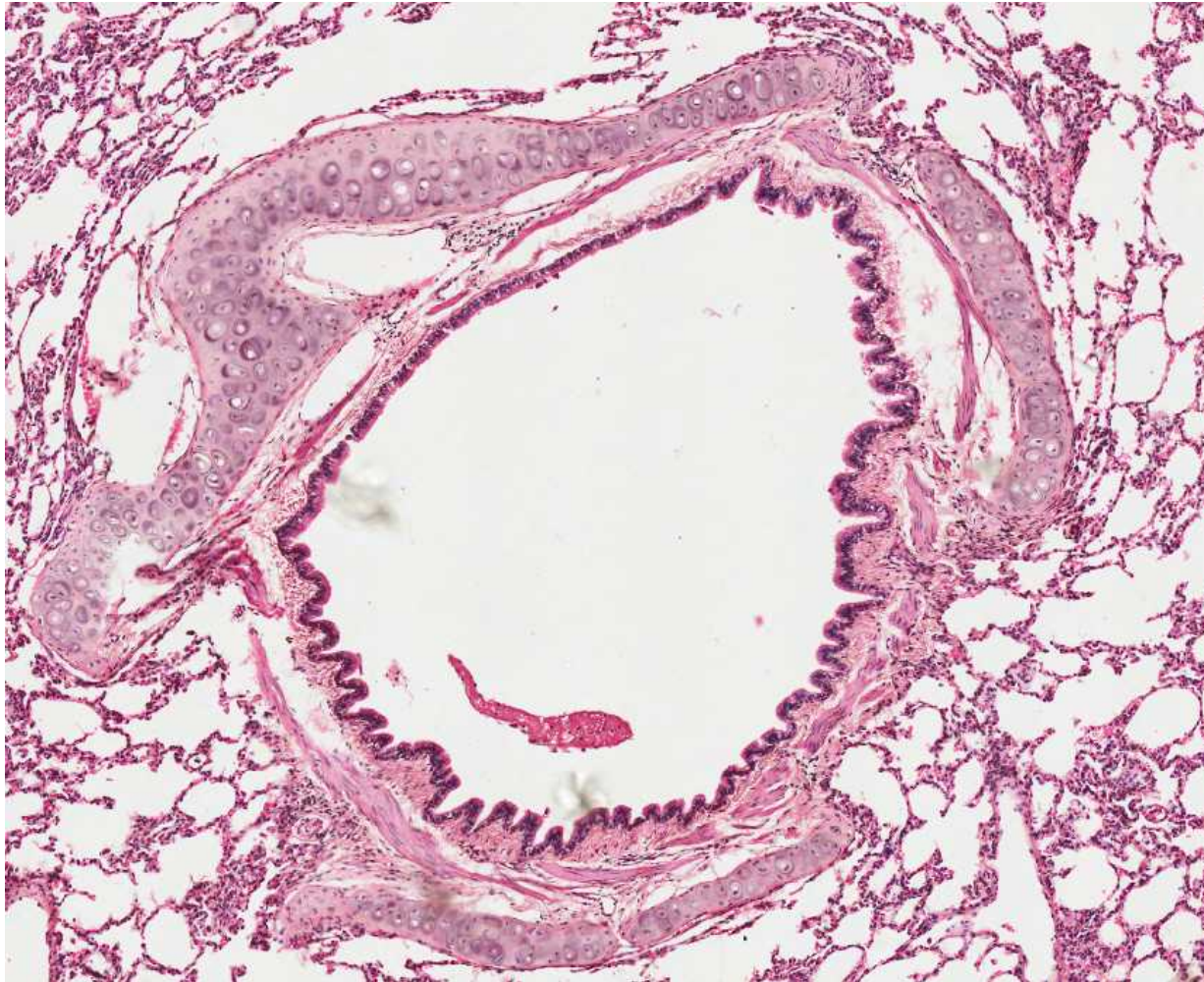

intrapulmonary bronchus



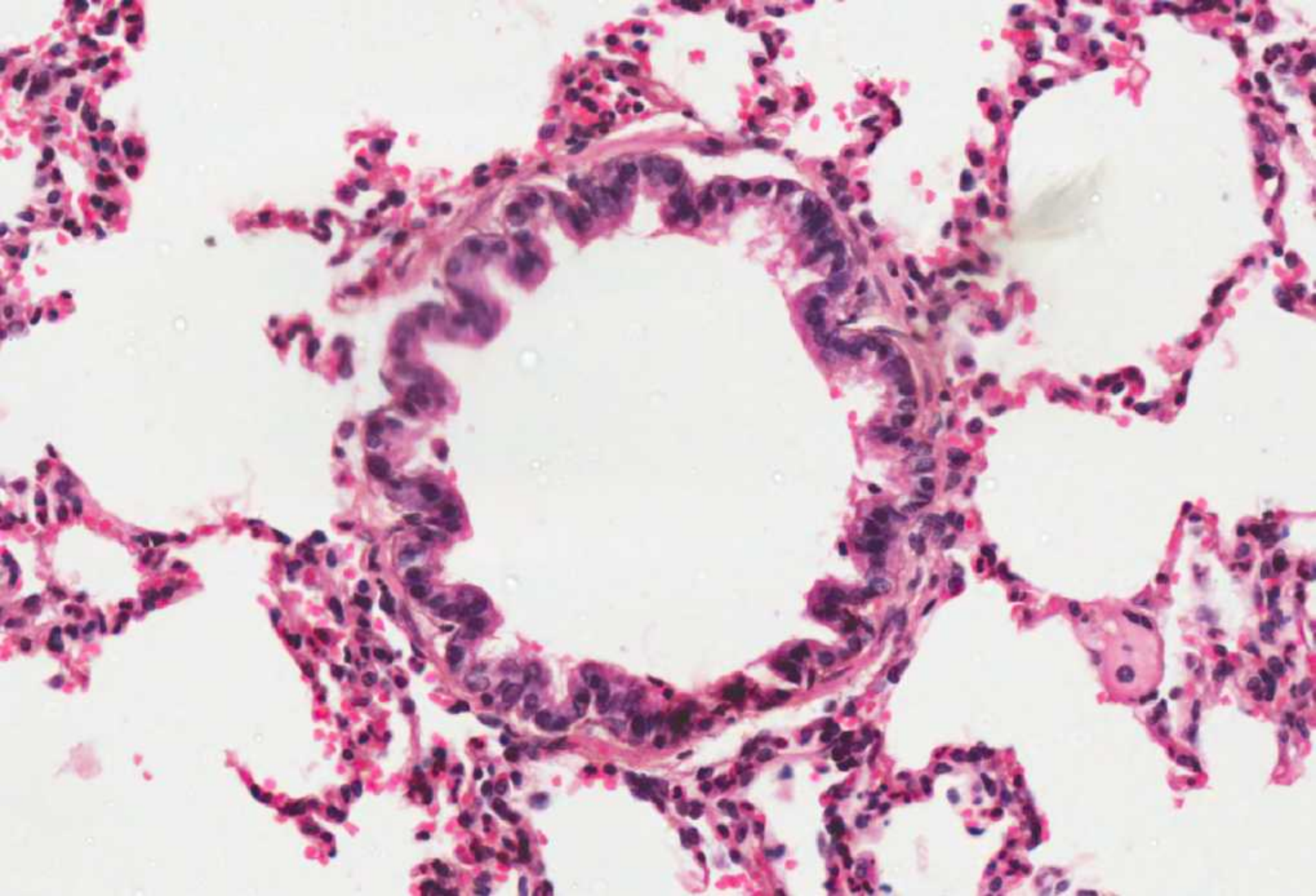

LUNG – Bronchiole



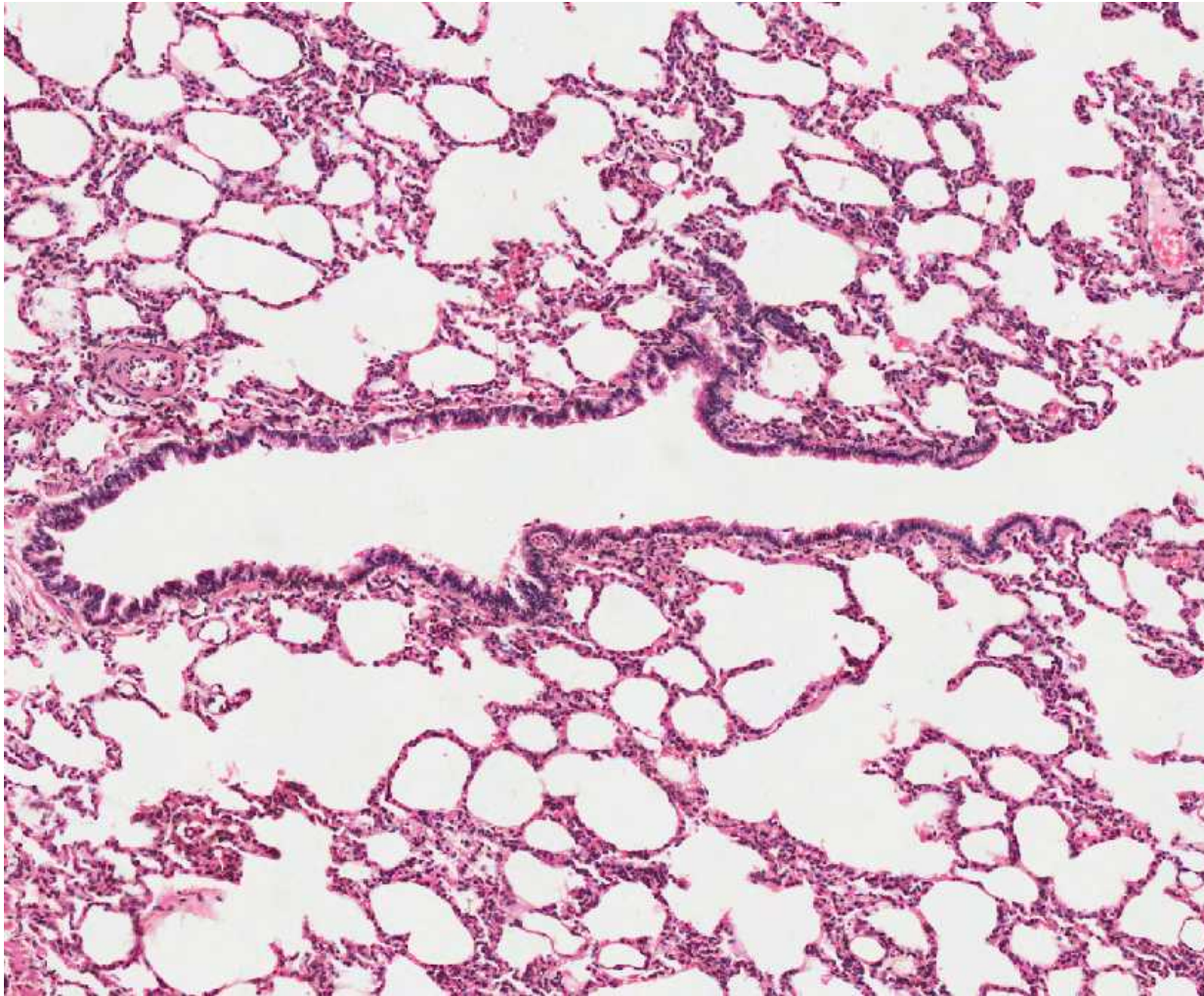

LUNG – Bronchiole (LS)