بسم الله الرحمن الرحيم

WALL OF THE HEART AND CARDIAC VALVES

WALL OF THE HEART AND CARDIAC VALVES

By the end of the lecture, the student should be able to describe the microscopic structure of:

1. Wall of the heart:

- Endocardium.

- Myocardium.

- Epicardium.

2. Cardiac valves.

WALL OF THE HEART

Brachiocephalic trunk

(A) Endocardium: 1- Endothelium 2- Subendothelial C.T. **3- Dense C.T. layer** 4- Subendocardial layer Myocardium **(B)** (C) Epicardium: **1-** Mesothelium

2- C.T. layer

Sup. Vena cava R anicle R Atrium (irside) Pulmorary tunk Interventricular septum Tri cuspi d valve Papillary muscle R. Ventricular myocarchum

Coronal Section of Heart

L. common carotid art. L. subclavian art. Aartic arch Ligamentum arteriosum Thoracic aorta Asc. aarta L. auricle Pulmonic valve

e tendinese Papill ary muscle Interventricular septum L. Ventricular myccardium Papillary muscle

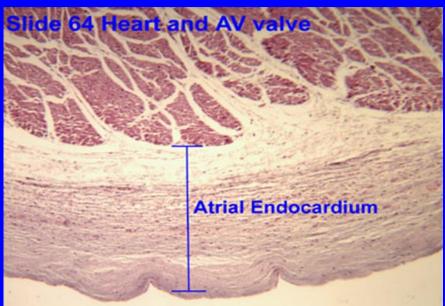

ENDOCARDIUM

1- Endothelium: simple squamous epithelium. 2- Subendothelial C.T. layer **3- Dense C.T. layer** 4- Subendocardial layer: Loose C.T. layer that contains Purkinje fibers, small blood vessels & nerves. It attaches to the endomysium of the cardiac muscle.

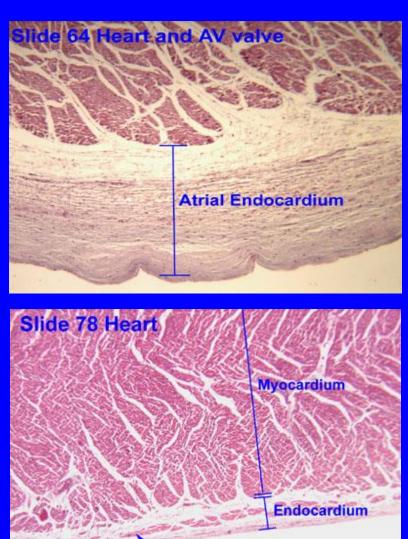

Purkinje fibers in subendocardial layer

Purkinje Fibers (Moderator Band)

Purkinje fibers in comparison to cardiac muscle cells are:

- Larger in diameter.
- Paler in staining (more glycogen).
- Peripheral nuclei.
- Fewer myofibrils (mainly peripheral).
- No intercalated discs.

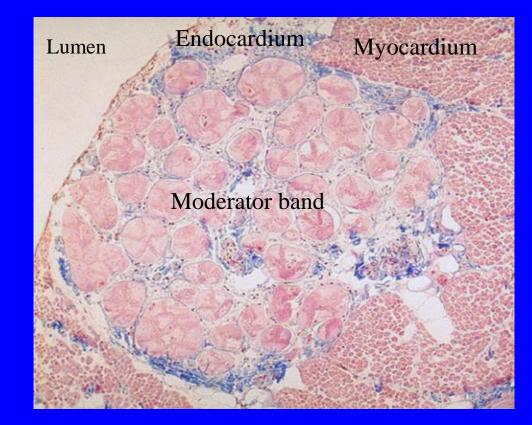

HEART VALVES (CARDIAC VALVES) Each leaflet (cusp) of heart valve is formed of: (1) A core of C.T. (2) This core is covered by: Endothelium.

The leaflets of the heart valves are normally AVASCULAR.

Blood capillaries can be found only in the base or root of the leaflet.

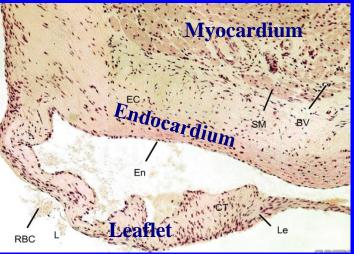

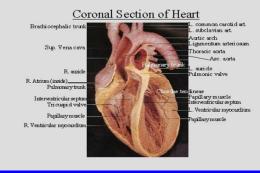

LEAFLET (CUSP) OF ATRIOVENTRICULAR (AV) VALVE

- Each leaflet (cusp) of AV valve is formed of:
 - 1. A core of C.T.: 3 layers:
 - a. Atrialis: elastic & collagen fibers.
 - b. Spongiosa: proteoglycans (matrix), interstitial cells (e.g. fibroblasts) & few collagen fibers.
 - c. Fibrosa: mainly dense collagen fibers.
 - 2. This core is covered by: Endothelium.

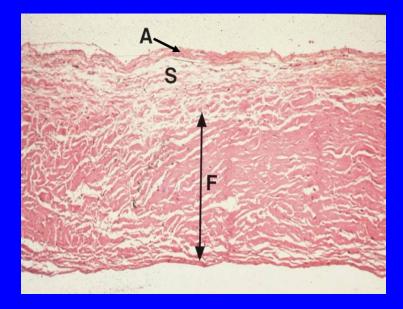

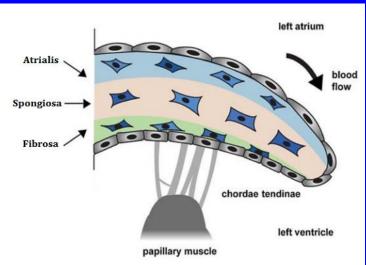

LEAFLET (CUSP) OF AORTIC VALVE

Each leaflet (cusp) of aortic valve is formed of:

- 1. A core of C.T.: 3 layers:
 - a. Ventricularis: elastic & collagen fibers.
 - b. Spongiosa: proteoglycans (matrix), interstitial cells (e.g. fibroblasts) & few collagen fibers.
 - c. Fibrosa: mainly dense collagen fibers.
- 2. This core is covered by: Endothelium.

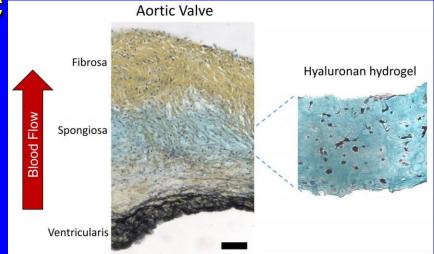

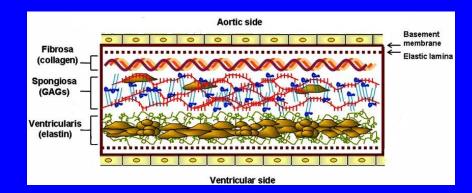

MYOCARDIUM

It is the middle layer It is the most thick layer It contains cardiac muscle cells with endomysium (loose C.T.)

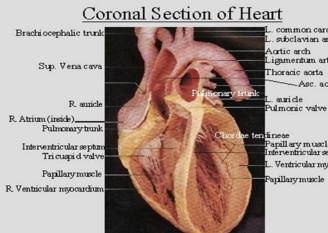

common carotid art. subclavian art. .igamentum arteriosum Thoracic aorta Asc. aorta

apillary muscle Interventricular septum . Ventricular myocardium Papillary muscle

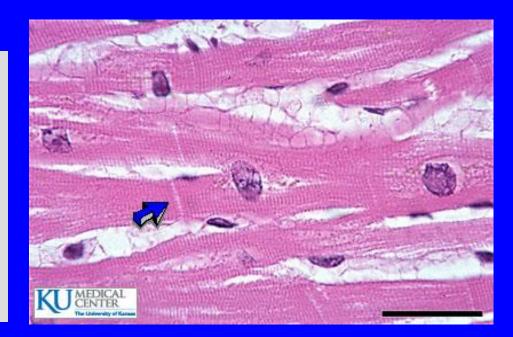

CARDIAC MUSCLE

- Found in the myocardium.
- Striated and involuntary.
- L.M. Picture of Cardiac Muscle Fibers:
 - Cylindrical in shape.
 - <u>Intermediate</u> in diameter between skeletal and smooth muscle fibers.
 - Branch and anastomose.
 - Covered by a thin sarcolemma.
 - <u>Mononucleated cardiac muscle</u> <u>cells</u>. Nuclei are oval and central.
 - Sarcoplasm is acidophilic and shows <u>non-clear striations</u> (fewer myofibrils).
 - Divided into short segments (cells) by the <u>intercalated discs</u>.

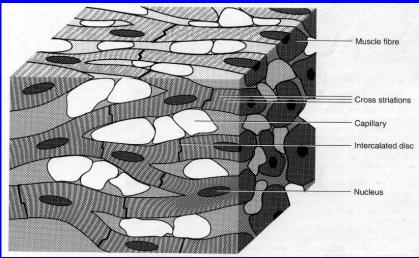

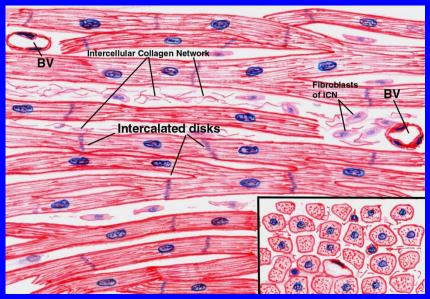

Cardiac Muscle Fibers

E.M. Picture:

- Few myofibrils.
- Numerous mitochondria.
- Less abundant SR.
- T-tubules come in contact with only one cisterna of SR forming "<u>Diads</u>" (not triads).
- Glycogen & myoglobin.
- Intercalated discs: are formed of the two cell membranes of 2 successive cardiac muscle cells, connected together by junctional complexes (desmosomes and gap junctions).

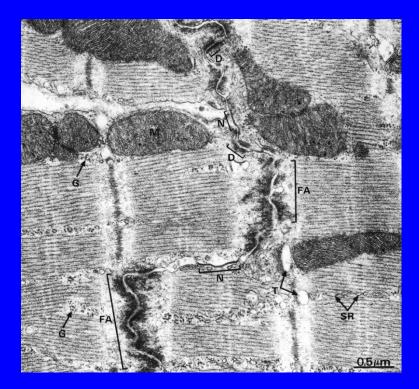

EPICARDIUM

(Visceral layer of pericardium)

 Mesothelium: simple squamous epithelium.
 Subepicardial C.T. layer: Loose C.T. contains the coronary vessels, nerves, ganglia & fat cells.

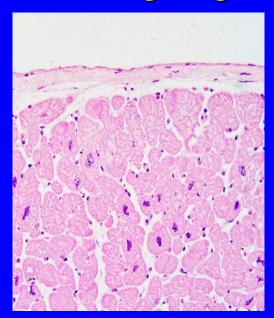

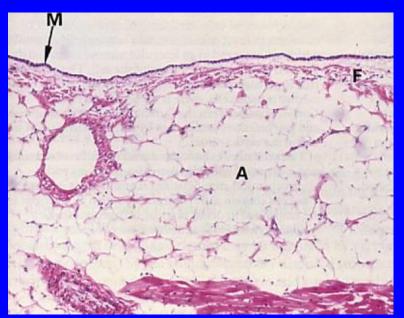

BEST WISHES