Bacteria Causing Respiratory Tract Infections



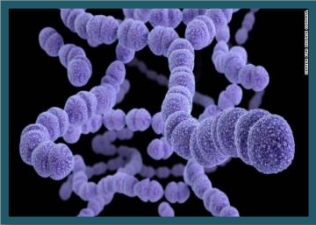

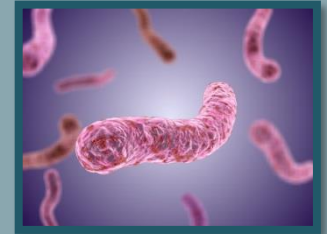

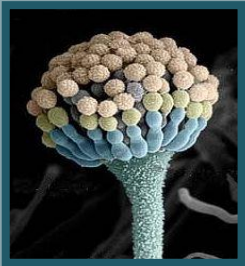

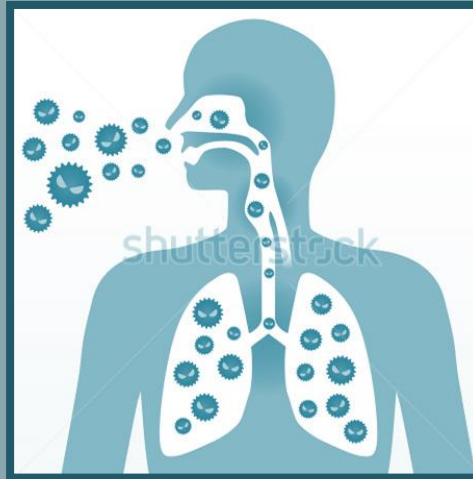

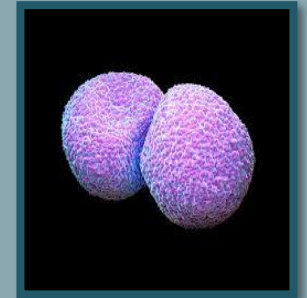

RESPIRATORY BLOCK

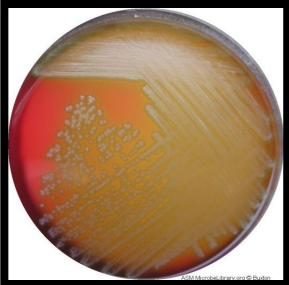

**Dr. Fawzia Alotaibi & Dr.
Khalifa Binkhamis**





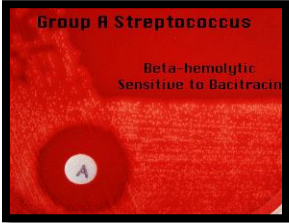

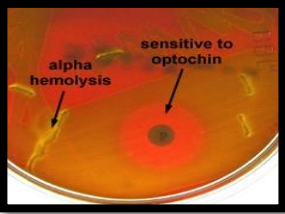
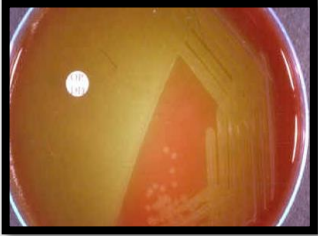
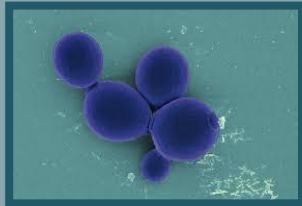

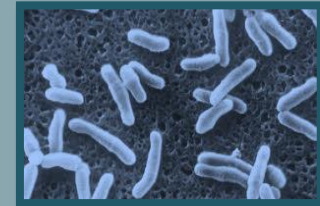

Objectives

- Recognize signs and symptoms of different bacterial respiratory tract infections
- Be able to come up with a short differential to relevant cases and identify the most likely causative organism
- Discuss the diagnosis and treatment of different bacterial respiratory tract infections
- Explain the laboratory work up of important respiratory pathogens and be able to interpret microbiological laboratory results

Types of Haemolysis on Blood Agar

HAEMOLYSIS TYPE	DESCRIPTION	IMAGE
Alpha haemolysis	colonies surrounded by partial haemolysis with greenish color	 A petri dish containing a bacterial culture on blood agar. The medium is a deep red color. Numerous small, white, circular colonies are visible, each surrounded by a thin, translucent, greenish-yellow zone of partial haemolysis. The background of the medium is a uniform, pale yellowish-green color.
Beta haemolysis	colonies are surrounded by a clear zone	 A petri dish containing a bacterial culture on blood agar. The medium is a deep red color. Numerous small, white, circular colonies are visible, each surrounded by a large, clear, colorless zone of complete haemolysis. The background of the medium is a uniform, pale yellowish-green color.

Different Tests Used in the Lab.

Test	Use	Positive	negative
CATALASE TEST	To differentiate between Staphylococcus & Streptococcus	 <p>Staphylococcus</p>	 <p>Streptococcus</p>
BACITRACIN SUSCEPTIBILITY	To differentiate between <i>Streptococcus pyogenes</i> (group A) & other beta haemolytic streptococci		
OPTOCHINSUSCEPTIBILITY	To differentiate between <i>Streptococcus pneumoniae</i> & other alpha haemolytic streptococci		

Case1



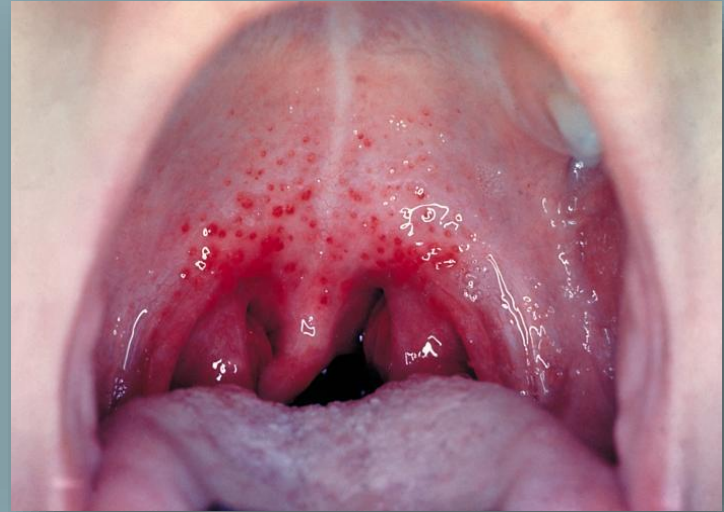

A **5 year boy** was brought to KKUH, outpatient department complaining of fever and sore throat. His vaccination history was up to date. On examination his **temp. was 38.5°C**, the tonsillar area and pharynx were obviously inflamed with some **foci of pus**.

1. What is the differential diagnosis?

2. What investigations should be done?

LAB. TESTS

- Specimen => throat swab
 1. (Rapid Antigen Detection Test) RADT
 2. CULTURE ON BLOOD AGAR
 - ❖ Direct gram stain from throat swabs is not useful
- Culture work up
 1. CATALASE TEST
 2. GRAM STAIN
 3. BACITRACIN SUSCEPTIBILITY TEST

➤ Clinical and Epidemiologic Features

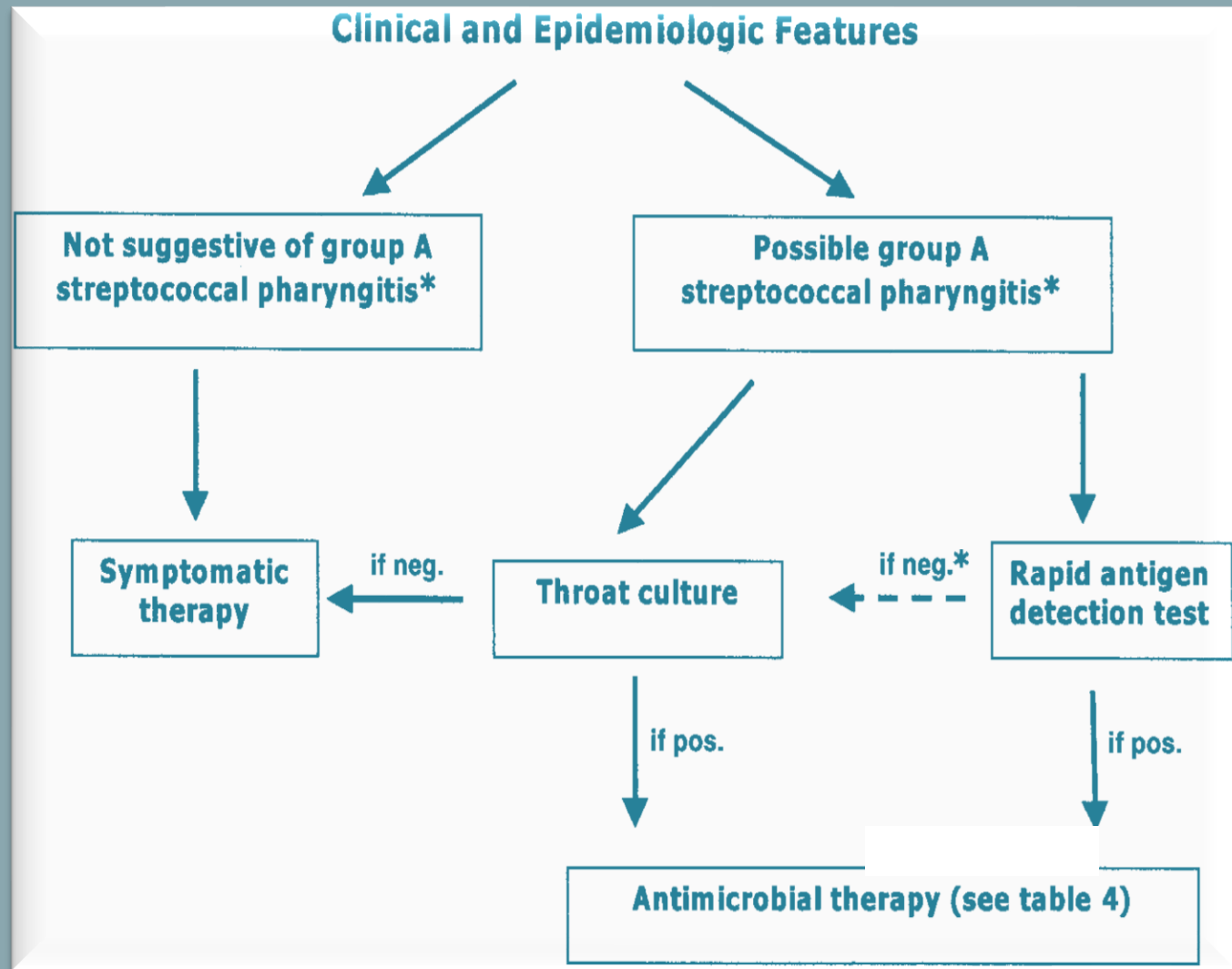

▶▶ RADT



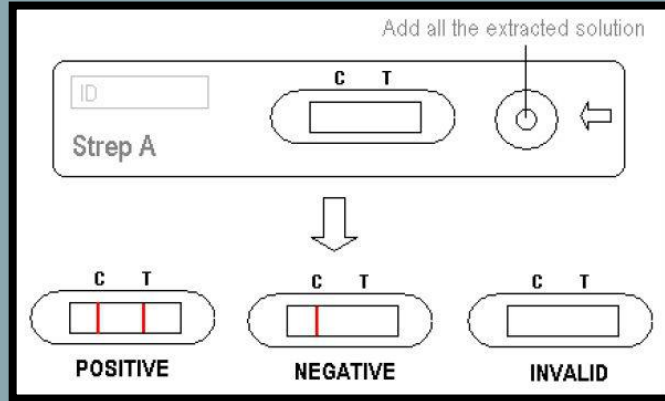

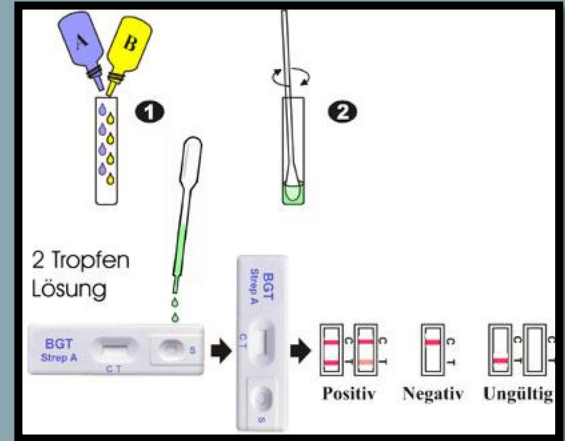

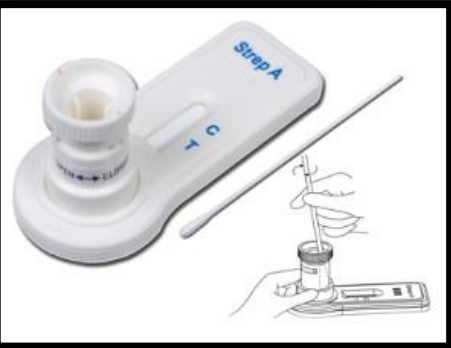

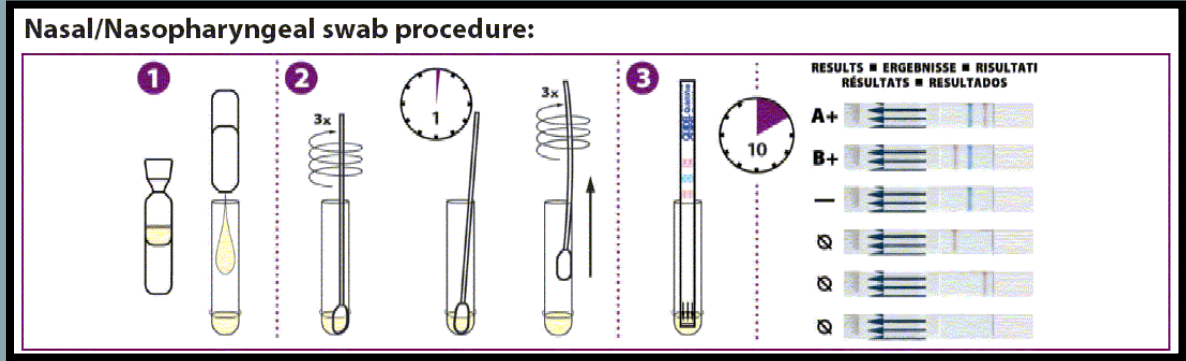

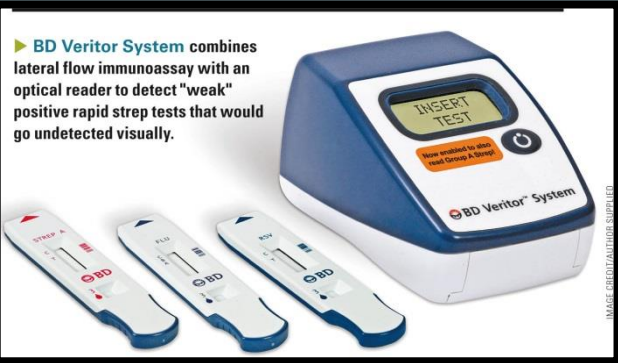

▶ MICROSCOPIC APPEARANCE

Gram stain From culture showed :
Gram positive cocci in Chains



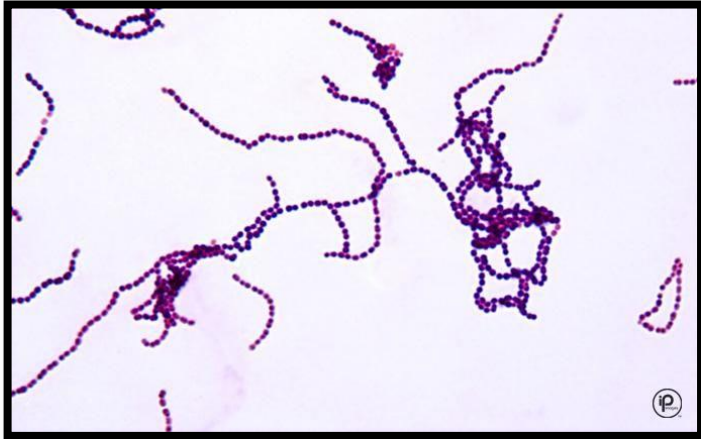

▶ Culture

Throat swab culture showed:
Beta haemolysis on blood agar
(colonies are surrounded by a clear zone).



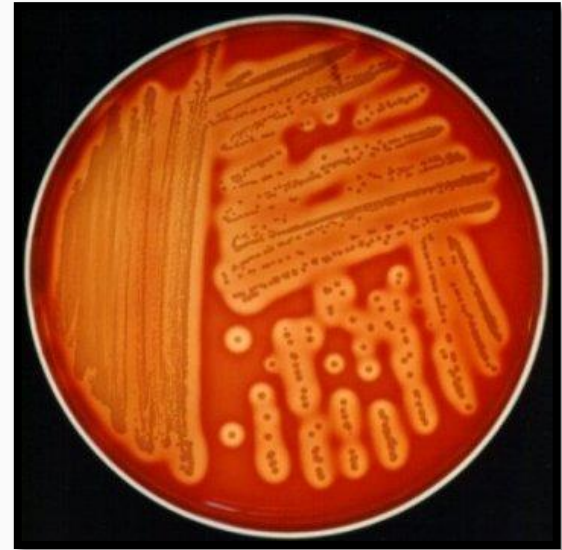

▶▶ CATALASE TEST



Catalase -ve test

▶ Bacitracin Susceptibility

Bacitracin susceptible colonies







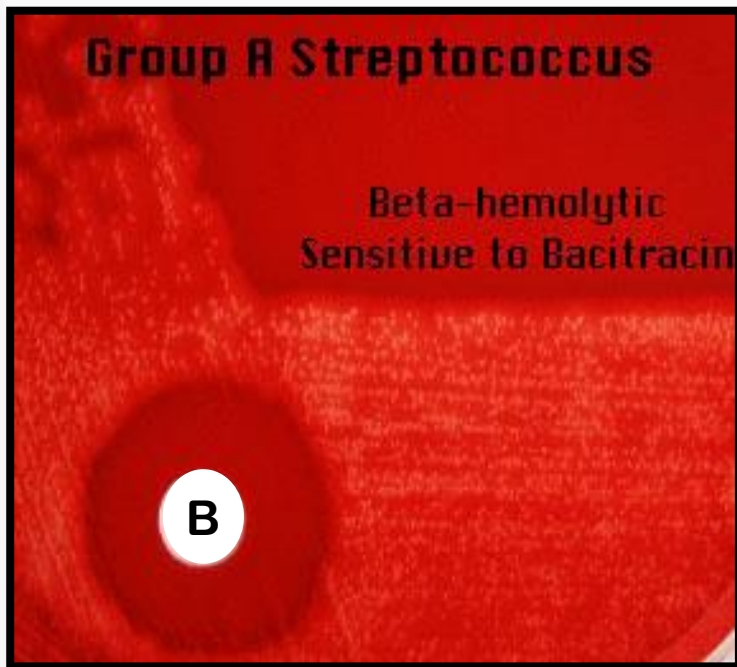

Principle:

- Bacitracin test is used for presumptive identification of group A
- To distinguish between *S. pyogenes* (susceptible to B) & non group A such as *S. agalactiae* (Resistant to B)
- Bacitracin inhibits the growth of *S. pyogenes* giving zone of inhibition around the disk

Procedure:

- Inoculate BAP with heavy suspension of tested organism
- Bacitracin disk (0.04 U) is applied to inoculated BAP
- After incubation, any zone of inhibition around the disk is considered as susceptible

Lab. Test Results (Summary)

TEST	RESULT	IMAGE
CULTURE ON BLOOD AGAR	Beta haemolysis (colonies surrounded with clear zone of haemolysis)	 A petri dish containing a bacterial culture on blood agar. The colonies are arranged in streaks and are surrounded by a clear, transparent zone of complete hemolysis.
CATALASE TEST	No bubbles → catalase negative	 A close-up of a catalase test. A small amount of liquid is being added to a test tube, and no bubbles are visible, indicating a negative result.
GRAM STAIN FROM CULTURE	Gram positive cocci in chains	 A microscopic view of a Gram stain. The bacteria are purple-stained, indicating they are Gram positive. They are arranged in several chains of cocci.
BACITRACIN SUSCEPTIBILITY TEST	Bacitracin Susceptible colonies	 A photograph of a bacitracin susceptibility test. The image shows a red agar surface with a circular zone of inhibition around a small disc. Text on the image reads: "Group A Streptococcus", "Beta-hemolytic", and "Sensitive to Bacitracin".

Streptococcus pyogenes

- 1. What is the likely identity of the organism?**
- 2. What is the best antibiotic therapy for this child?**
- 3. If not treated what complication may this child have after 6 weeks period?**

Case2



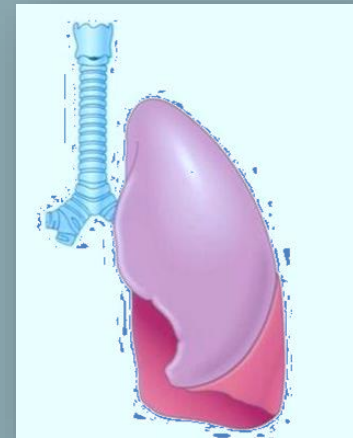

A 3-year-old girl is brought to the emergency room by her mother because she has a **fever** and complains that her ear hurts. She has no significant medical history. Her temperature is 38.8°C and is found to have **injected tympanic membranes**.

1. What is the differential diagnosis?

2. What investigations could be done?

LAB. TESTS

- Specimen => middle ear fluid
 1. Gram stain
 2. Culture of the specimen on blood, chocolate and MacConkey agar
- Culture work up
 1. Biochemical tests
 2. Antibiotic susceptibility test

▶ MICROSCOPIC APPEARANCE

Gram stain From ear discharge showed :

Gram negative coccobacilli

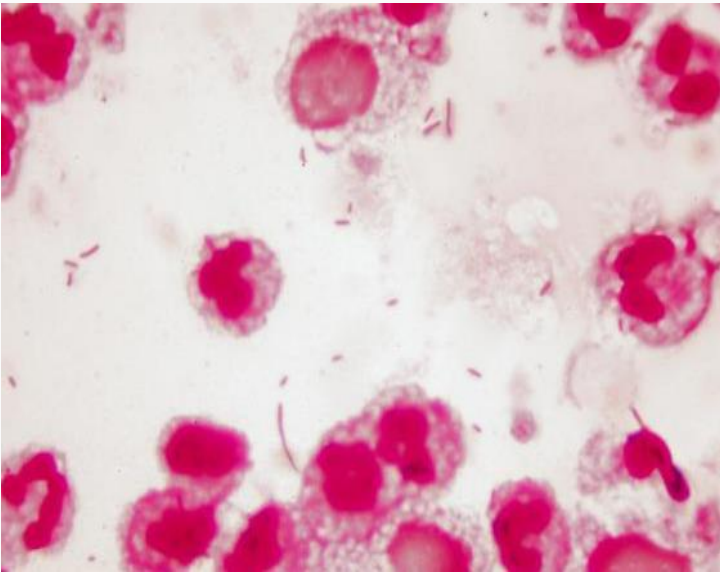

Culture on chocolate agar

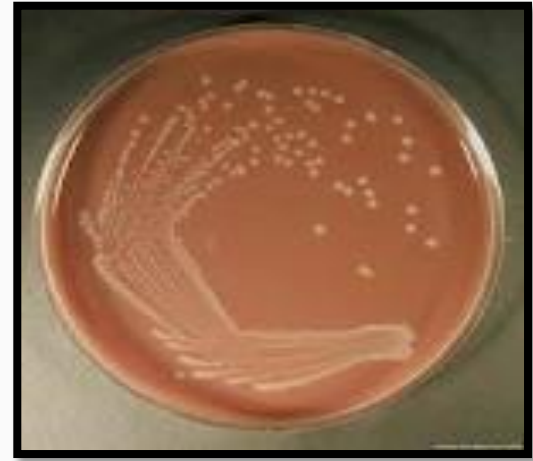

Nutrient agar with X and V factors:

Haemophilus influenzae grow around the disc containing X and V factors



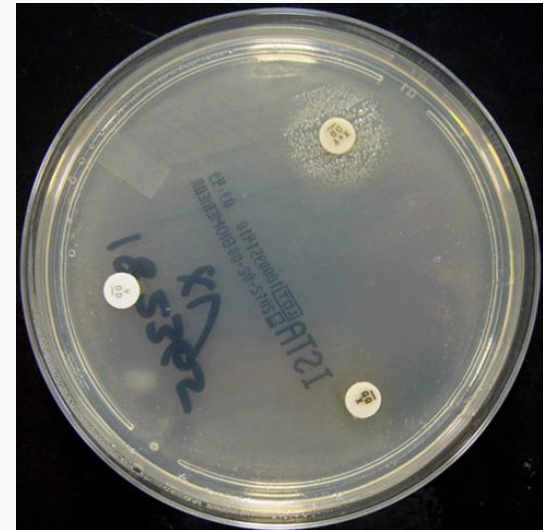

Case 3



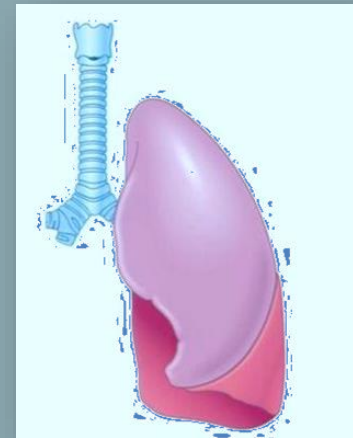

A 28 year old female presented to the accident and emergency of KKUH with sudden onset of fever, right sided chest pain and a productive cough of purulent sputum. On examination her temperature was 39 °C. There were rhonchi and dullness on the right side of the chest. X-ray showed massive consolidation on the right side of the chest.

1. What is the differential diagnosis?

2. What investigations should be done?

LAB. TESTS

- Blood work: CBC
- Sputum specimen :
 1. Gram stain
 2. Culture on blood, chocolate and MacConkey agar
- Culture work up
 1. Catalase test
 2. Optochin susceptibility test
 3. Antibiotic susceptibility test

▶▶ X - Ray

The chest X- ray showed massive consolidation on the right side of the chest.



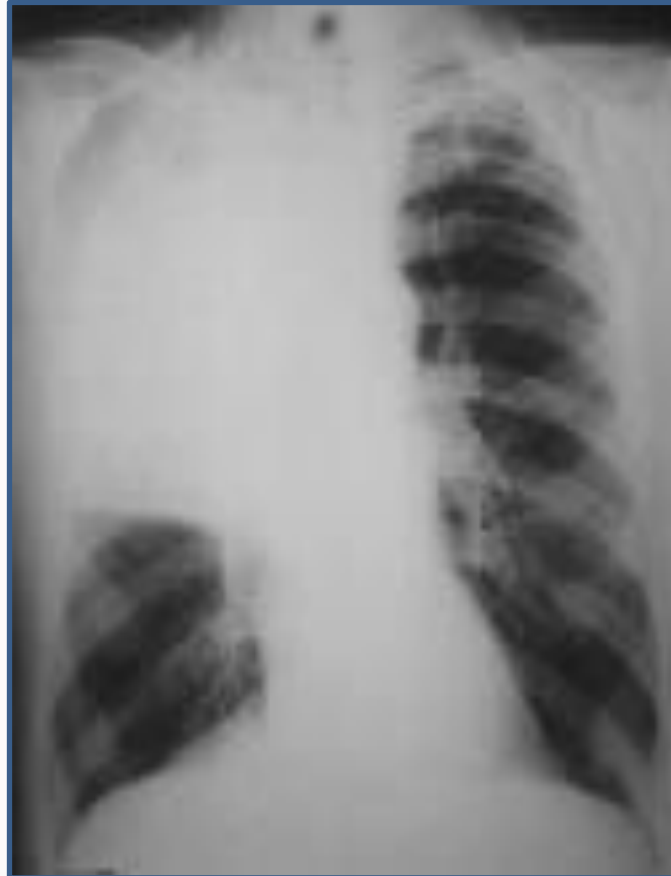

**What should have been the empirical therapy
for this case and why?**

▶ MICROSCOPIC APPEARANCE

Gram stain From sputum showed :
Gram positive diplococci (arranged in pairs)

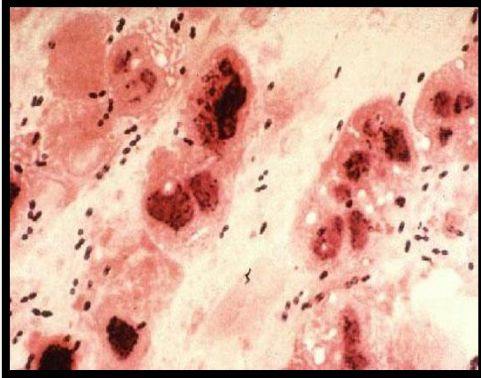

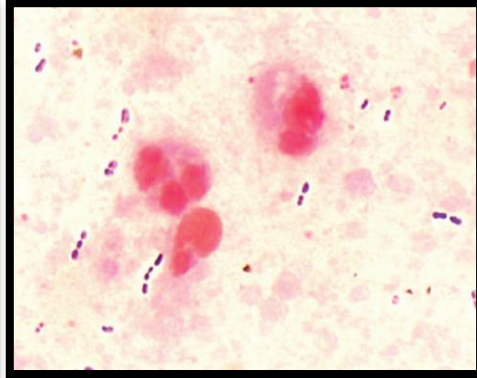

Negative Stains showing capsule:



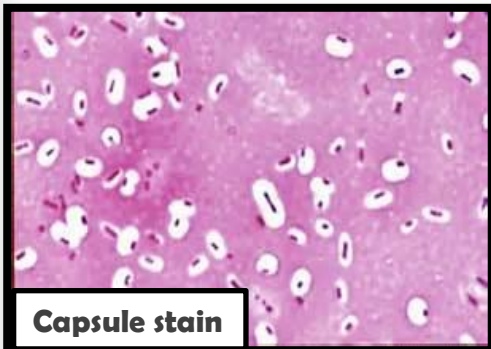

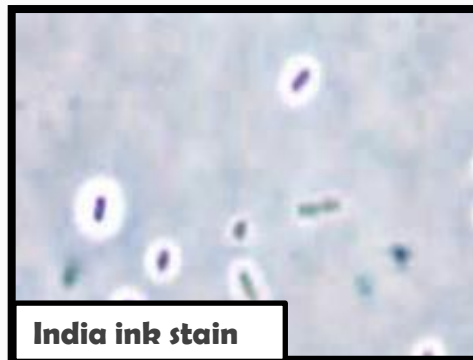

▶ Culture

Sputum culture showed:
Alpha haemolysis on blood agar
(colonies surrounded by partial haemolysis with greenish color).



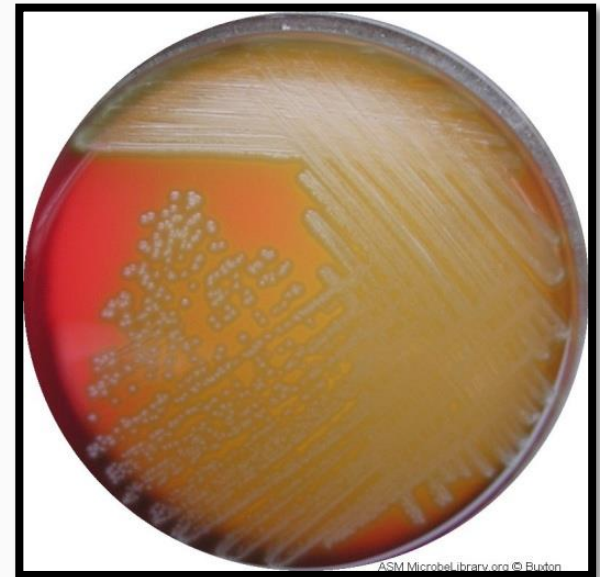

▶▶ CATALASE TEST



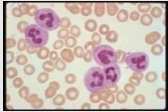


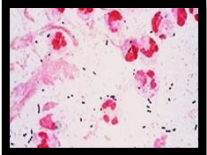
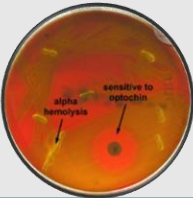

Catalase -ve test

▶▶ Optochin Susceptibility

Optochin susceptible colonies



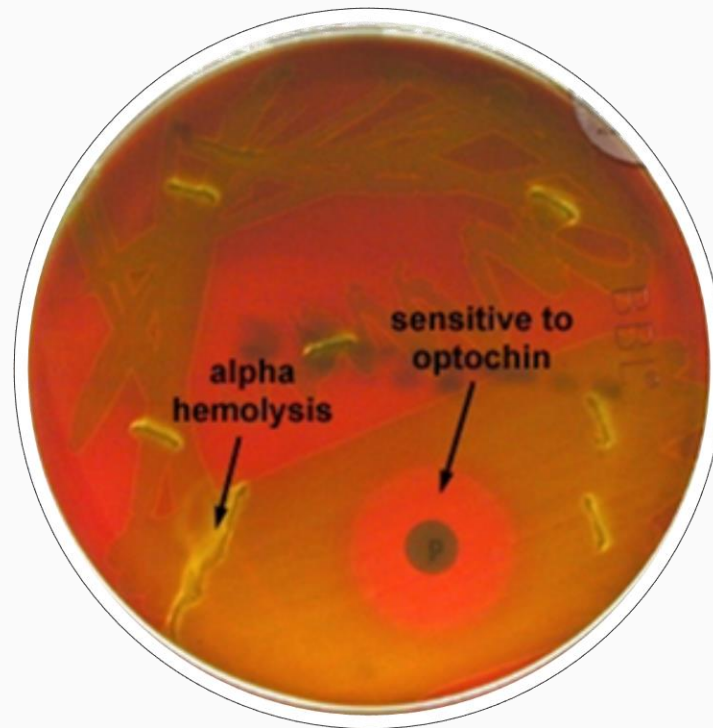

Lab. Tests Results (Summary)

TEST	Result	
CBC	45,000/ ml 90% of the cells were neutrophils	
CULTURE ON BLOOD AGAR	Alpha haemolysis (colonies surrounded by partial haemolysis with greenish color)	
CATALASE TEST	No bubbles → catalase negative	
GRAM STAIN	gram positive diplococci in pairs	
Optochin SUSCEPTIBILITY TEST	Optochin Susceptible colonies	

Streptococcus pneumoniae (Pneumococcus)

Case 4



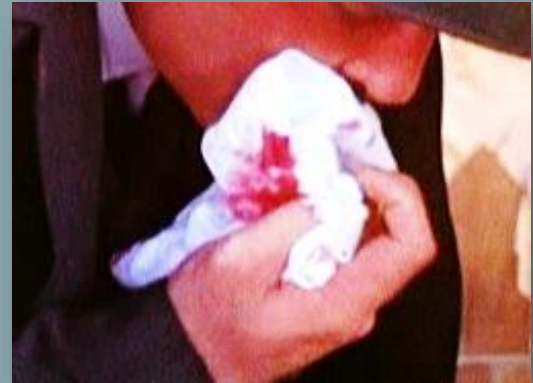

Abdulkarim is a 65 year old Saudi man who was admitted to KKUH with a 2-3 month history of **loss of appetite, weight loss, and on and off fever with attacks of cough**. On examination Abdulkarim looked weak with a temperature of 38.6 °C. CVS and Respiratory system examination was unremarkable.

Two days before admission **he coughed blood (haemoptysis)**. Abdulkarim is diabetic (for the last 5 years). His father died of tuberculosis at the age of 45 yrs.

1. What is the differential diagnosis?

2. What investigation should be done?

▶▶ X - Ray

The chest X-ray showed multiple opacities and cavities



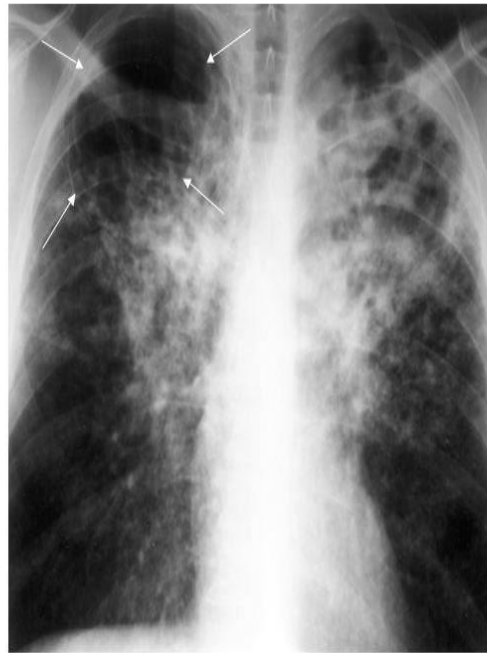

Figure 8. Chest x-ray with bilateral upper lobe opacities (white areas) with multiple cavities including a very large cavity in the right upper lobe (arrows).

Mycobacterium tuberculosis

- The chest X- ray showed multiple opacities and cavities.
- The ESR was increased (85 m /hour).

What further tests should be done?

LAB. TESTS

- Specimen => sputum
 1. Ziehl-Neelsen (ZN) stain
 2. Culture on L.J medium (selective for mycobacteria)

▶ MICROSCOPIC APPEARANCE

Ziel – Neelsen Stained Smear
From Sputum Showing:
Acid – Fast Bacilli AFB

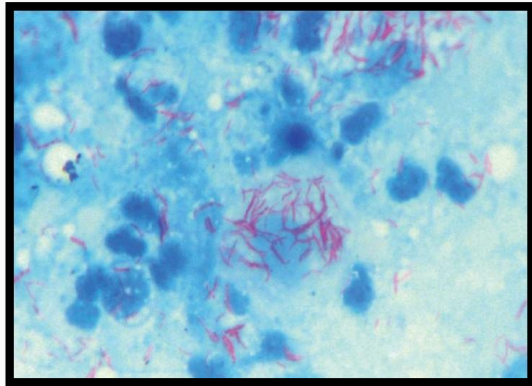

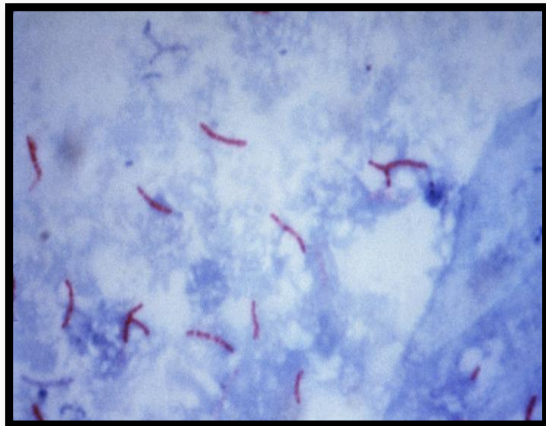

▶ Culture

Sputum culture on Lowenstein–Jensen medium (selective for Mycobacteria) showed:
showing growth of Rough, Tough and Buff colonies



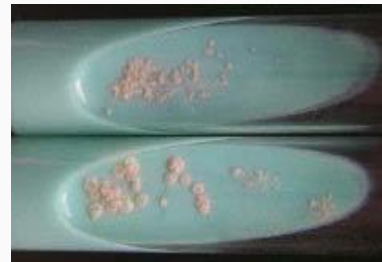

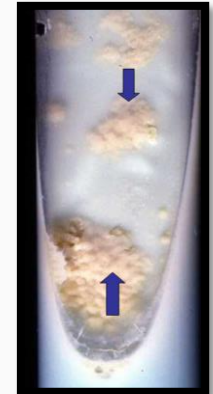

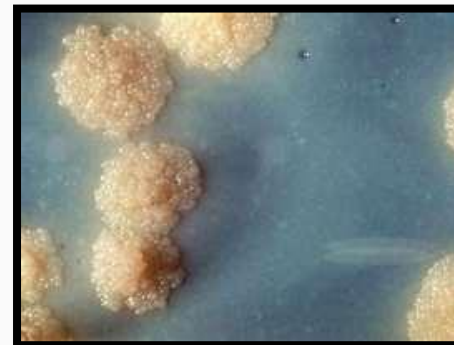

1. What is the probable diagnosis?
2. How can the diagnosis be confirmed?



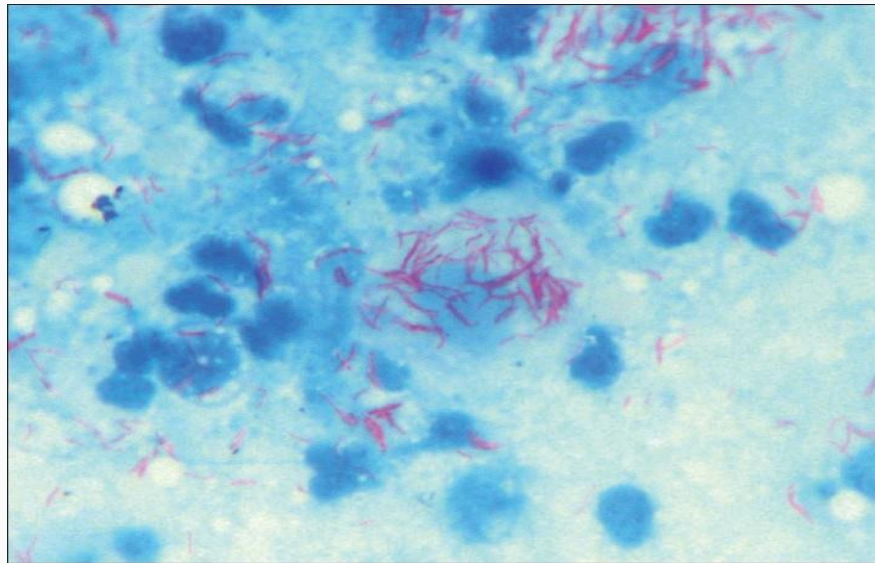

Mycobacterium tuberculosis

Case 5



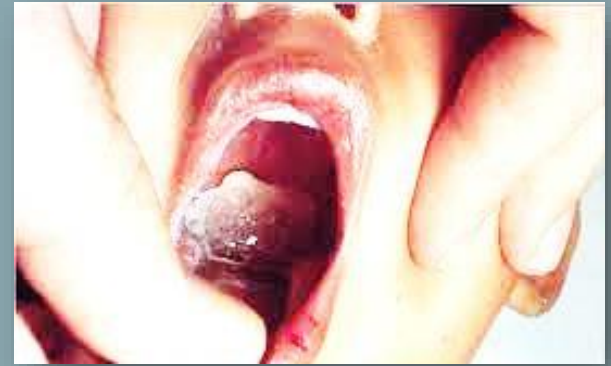

A 5 year-old boy was brought to the emergency department complaining of **sore throat** , **fever (38.5°C)**, and was found to have **pharyngeal pseudomembranes**

1. What is the differential diagnosis?

2. What investigation should be done?

LAB. TESTS

- Specimin => throat swab
 1. Culture on blood tellurite
 - ❖ Direct gram stain from throat swabs is not useful
- Culture work up:
 1. Gram stain From culture.
 2. ELEK test
 - To confirm toxin production

▶ MICROSCOPIC APPEARANCE

Gram stain From culture showed :

Gram positive bacilli (Chinese letter appearance)



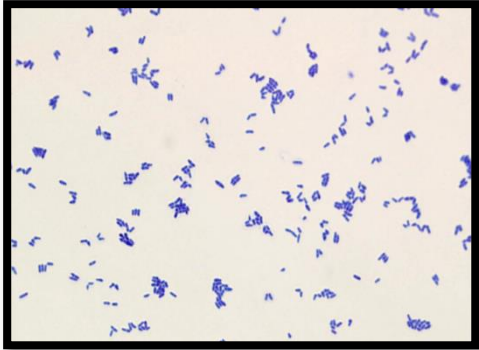

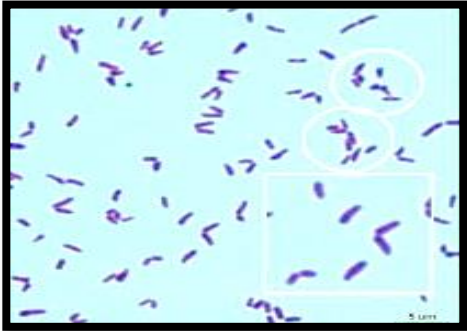

▶ Culture

Throat swab culture on blood tellurite showed: Black color colonies



Corynebacterium diphtheriae

▶▶ ELEK TEST



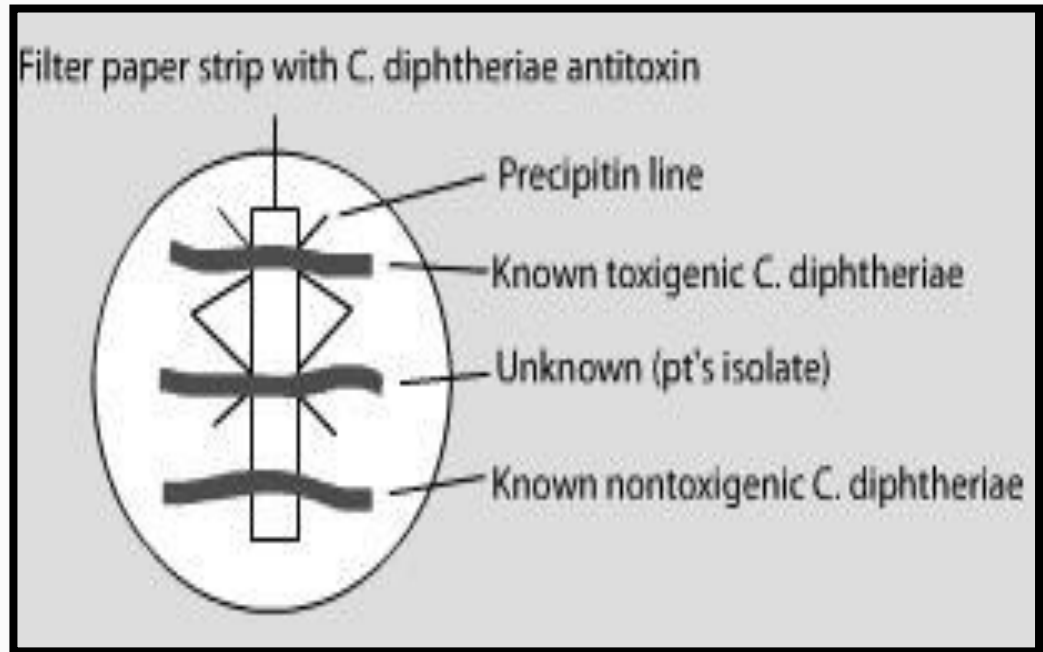

Toxin from culture of *C. diphtheriae* diffuses and reacts with the diphtheria antitoxin diffused from the strip and produces precipitation lines → positive test (Diphtheria exotoxin production)

- 1. What is the likely identity of the organism?**
- 2. What is the best antibiotic therapy for this child?**
- 3. what complication may this child develop?**