



King Saud University
College of Medicine
Department of Medical Education and the Department of Pathology

Integrated Biochemistry & Pathology Practical Class

Malabsorption, acute and chronic
pancreatitis

YEAR TWO, GASTROINTESTINAL & HAEMATOLOGY
BLOCK

STUDENT'S TASKS

Copyright Statement

This material is protected by copyright laws. For any other purposes other than teaching and research in the King Saud University, no part may be reproduced or copied in any form or by any means without prior permission of the King Saud University.

© King Saud University, Kingdom of Saudi Arabia (2011).

This Practical Class is Designed and Prepared By:

Professor Samy A. Azer (Medical Education)
Dr Rana Hasanato (Biochemistry)
Dr Reem Sallam (Biochemistry)
Dr Amer Shafie (Pathology)



King Saud University
College of Medicine
Department of Medical Education
Gastrointestinal & Haematology Block
Integrated Biochemistry and Pathology Practical - Year 2

Objectives of the Practical Class

1. Understand the uses of serum amylase in the assessment of patients with acute pancreatitis.
2. Hands-on training on measurement of serum amylase by using a biochemical kit and spectrophotometer.
3. Discuss and work on cases covering concepts related to the practical class and application of knowledge learnt.

PART 1



King Saud University
College of Medicine
Department of Medical Education and the Department of Pathology

Case 1

A 65-year-old retired school teacher is referred to King Khalid Hospital by his general practitioner because of repeated abdominal pain and evidence of gallstones shown by ultrasound. On arrival to the hospital, he has upper abdominal pain, vomited once, and tenderness in the epigastrium. His vital signs are shown in the table below:

Vital signs	Patient's results	Normal Range
Blood pressure	120/80 mmHg	100/60-135/80 mmHg
Pulse rate	95/min regular	60-100/min
Respiratory rate	18/min	12-16/min
Temperature	37.4 °C	36.6-37.2 °C

The emergency registrar arranges for some blood tests. Results are shown in the table below

Blood test	Patient's results	Normal Range
Haemoglobin	135	115-160 g/L
White blood cells	12.5×10^9	$4.0-11.0 \times 10^9/L$
Platelet count	330×10^9	$150-400 \times 10^9/L$
Serum amylase	1100	25-125 U/L
Serum lipase	430	10-150 U/L

Liver function Tests (including serum bilirubin, Aspartate aminotransferase (AST), Alanine aminotransferase (ALT), Alkaline phosphatase (ALP), serum albumin, and prothrombin time): all within normal range.

Question 1:

Which body organ do you think is the source of his pain?

.....
.....
.....

Question 2:

Interpret the clinical presentation and the laboratory test results.

.....
.....
.....
.....

Question 3

What is your possible diagnosis? Justify your views.

.....
.....
.....
.....

Question 4

- (a) Which **one/or more** of the following images represents the pathological changes you would expect?
- (b) Describe the pathological changes in the image you have selected.
- (c) Justify your views for selecting this particular image.

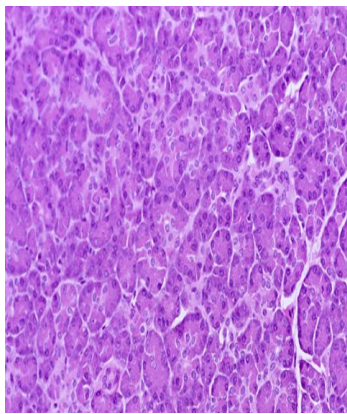

Image A



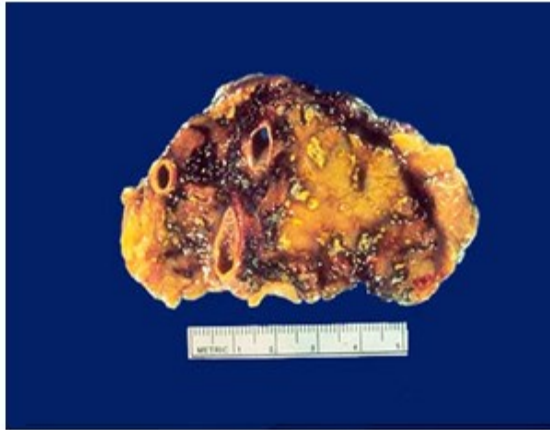

Image B

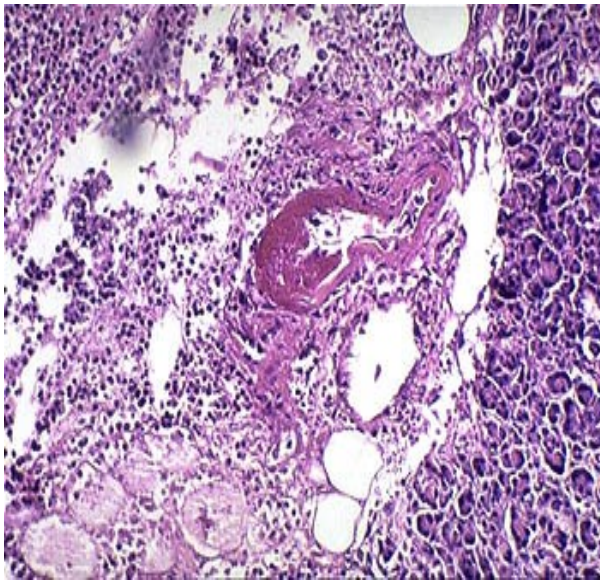

Image C

The image(s) I select is (are) (select one/or more): A, B or C

.....

Description of the pathological changes:

.....
.....
.....

Justification for your selection:

.....
.....
.....
.....

Case 2:

James Michael is a 55-year-old engineer who works with a Saudi construction in Riyadh. He travels a lot from the UK to Riyadh to supervise the developments of the joint projects, and at times spent 30-40 days abroad. During his last visit to Riyadh, he has upper abdominal pain and was admitted to King Khalid Hospital. He gives a history of recurrent upper abdominal pain for over 2 years. The pain this time is felt also into his back. He has loose bowel motions for some time and he gives a history of loss of 3 kg in body weight. He has no family history of diabetes or hypertension.

On examination, his vital signs are within normal range. His Body Mass Index is 25 Kg/m². The doctor arranges for some investigations and the results are shown in the table below:

Stool tests:

Test	Patient's results	Normal Range
Faecal fat (collected over 72 hours)	25 g/24 hours	≤ 7 g/24 hours
Stool analysis	No Red blood cells, no pus cells, no mucous, no ova, no parasites.	Nil

Biochemistry tests:

Blood test	Patient's results	Normal Range
Serum amylase	125	25-125 U/L
Fasting blood glucose	6.8	3.9-5.5 mmol/L

Liver function Tests (including serum bilirubin, AST, ALT, Alkaline phosphatase, serum albumin, and prothrombin time): all within normal range.

Complete blood count: Normal

Question 1:

Which body organ do you think is the source of his pain?

.....
.....
.....

Question 2:

Interpret the clinical presentation and the laboratory test results. What is the significance of high faecal fats together with a raised blood glucose level?

.....
.....
.....
.....

Question 3

What is your possible diagnosis? Justify your views.

.....
.....
.....
.....

Question 4

- (a) Which **one/or more** of the following images represents the pathological changes you would expect?
- (b) Describe the pathological changes in the image you have selected.
- (c) Justify your views for selecting this particular image.

Image A

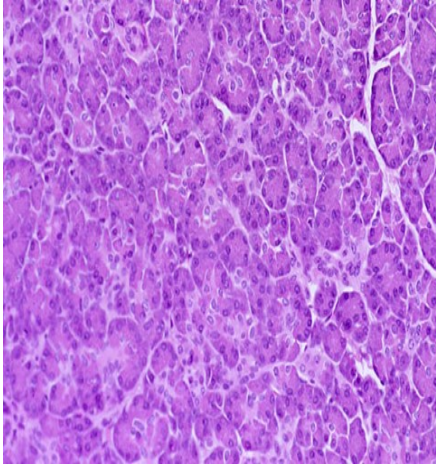

Image B



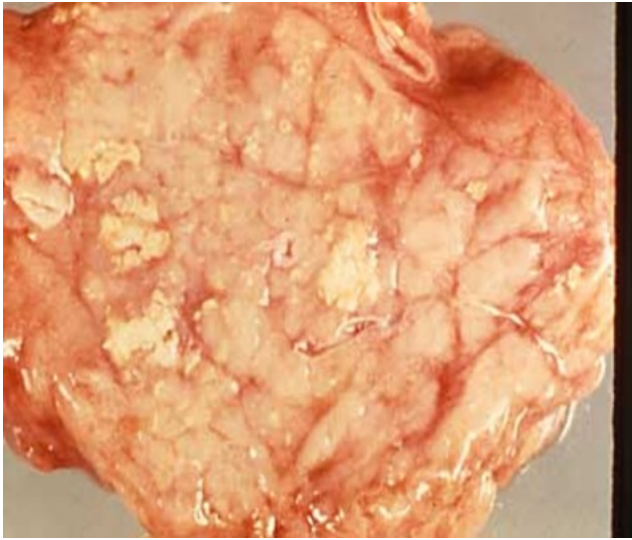

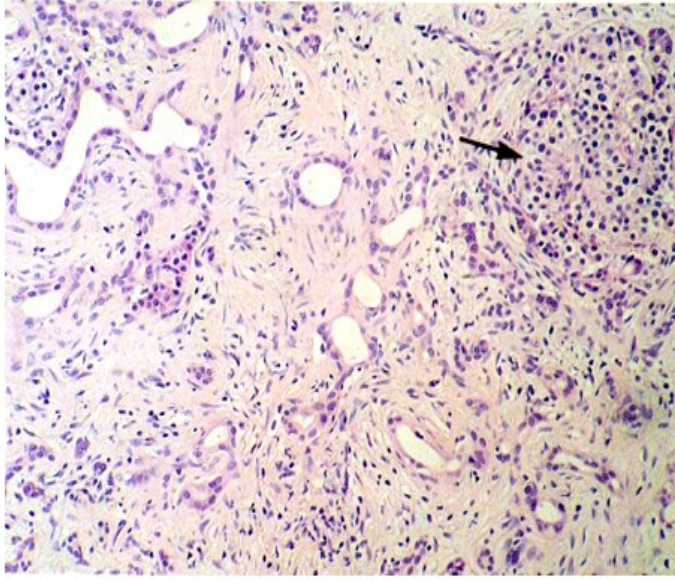

Image C

The image(s) I select is (are) (select one/or more): A, B or C

.....

Description of the pathological changes:

.....

.....

.....

Justification for your selection:

.....

.....

.....

.....

PART 2

- 1. What is amylase, and what are its sources in the human body?**
- 2. What is the physiological action of amylase?**
- 3. Would you expect a high level of amylase in blood under normal conditions?**
- 4. What are the uses of amylase measurement in clinical practice?**

5. Changes in serum amylase activity during course of an injury (time course)

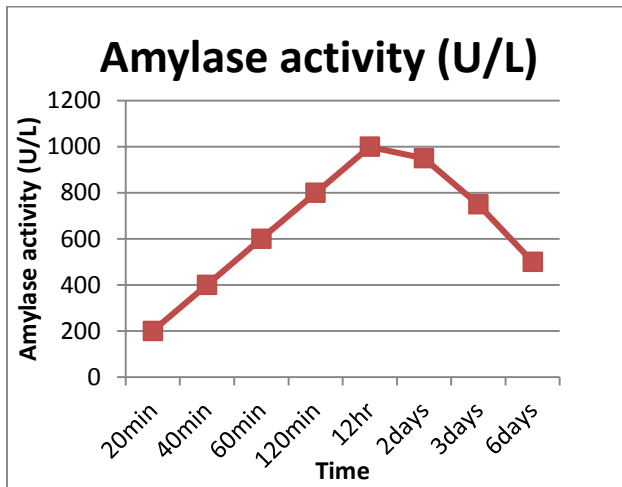

a. What are the possible factors responsible for these changes in the curve? What other markers can be used in a case of acute pancreatitis?

b. With knowledge about amylase activity overtime, what is the clinical application?

Hands-on training

Measurement of serum amylase



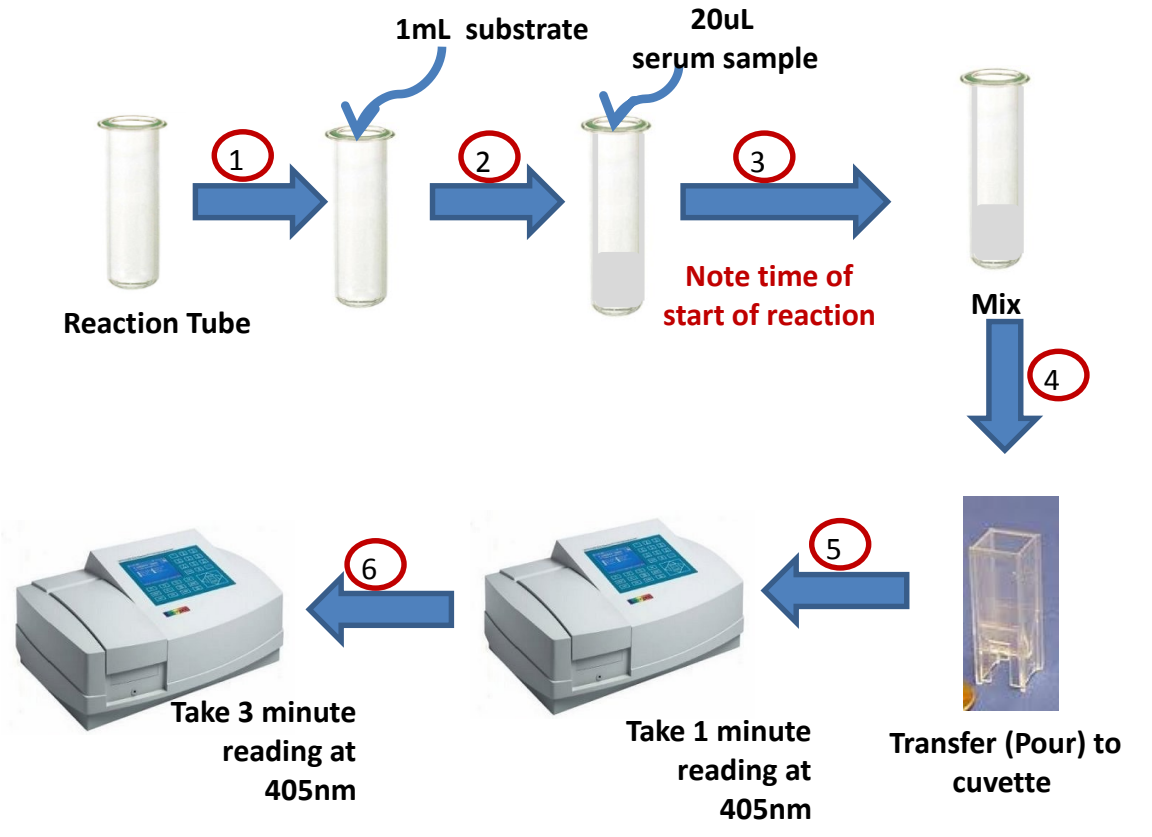

Calculation & Interpretation

$$\Delta A = \frac{A_2 - A_1}{3}$$

3

$$\text{Serum Amylase (U/L)} = 5544 \times \Delta A$$

Results: U/L

Normal reference : Serum: up to 125 U/L (at room temperature)

Normal range 25-125 U/L