Practical Esophagus and Stomach



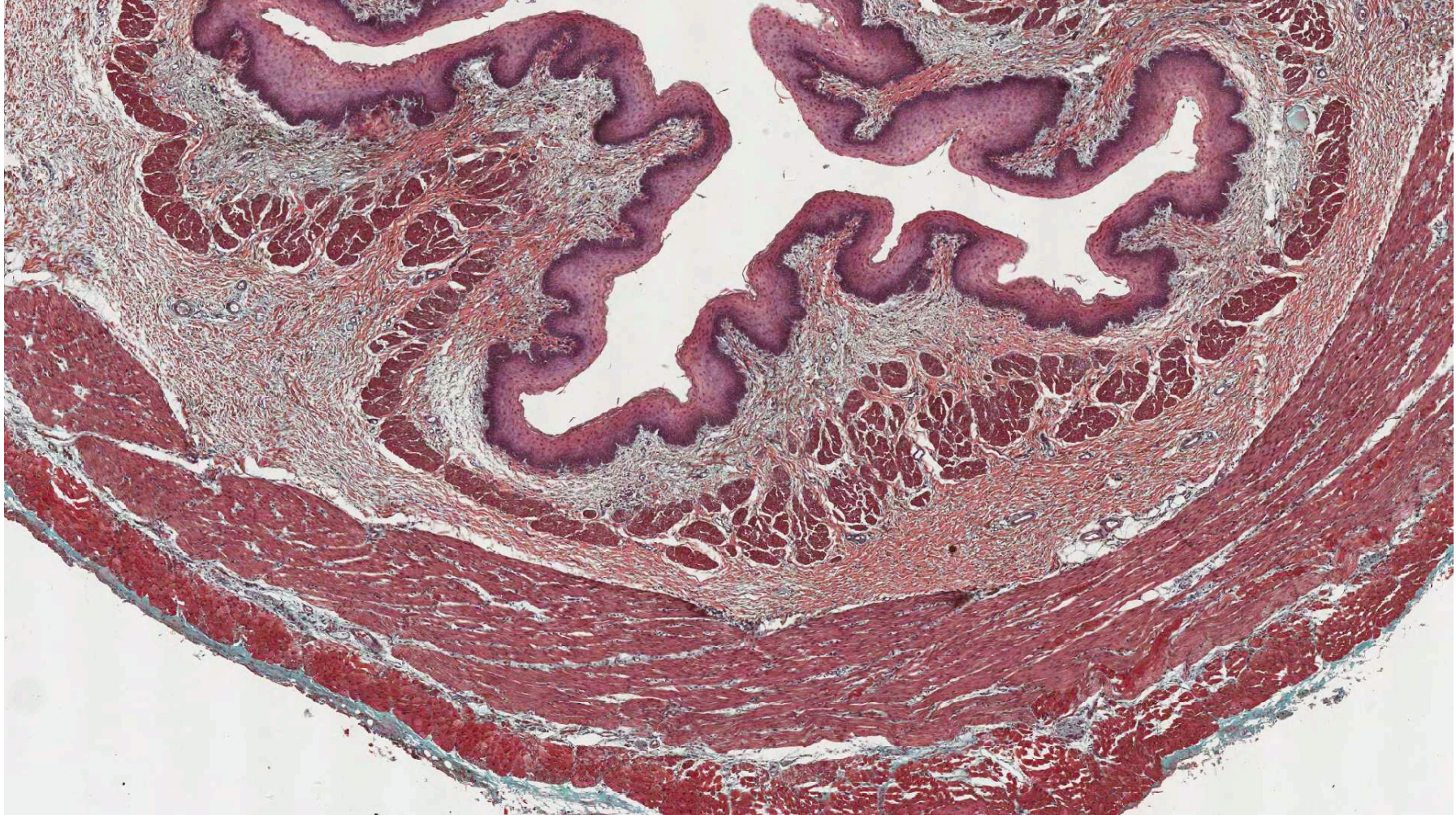

Esophagus



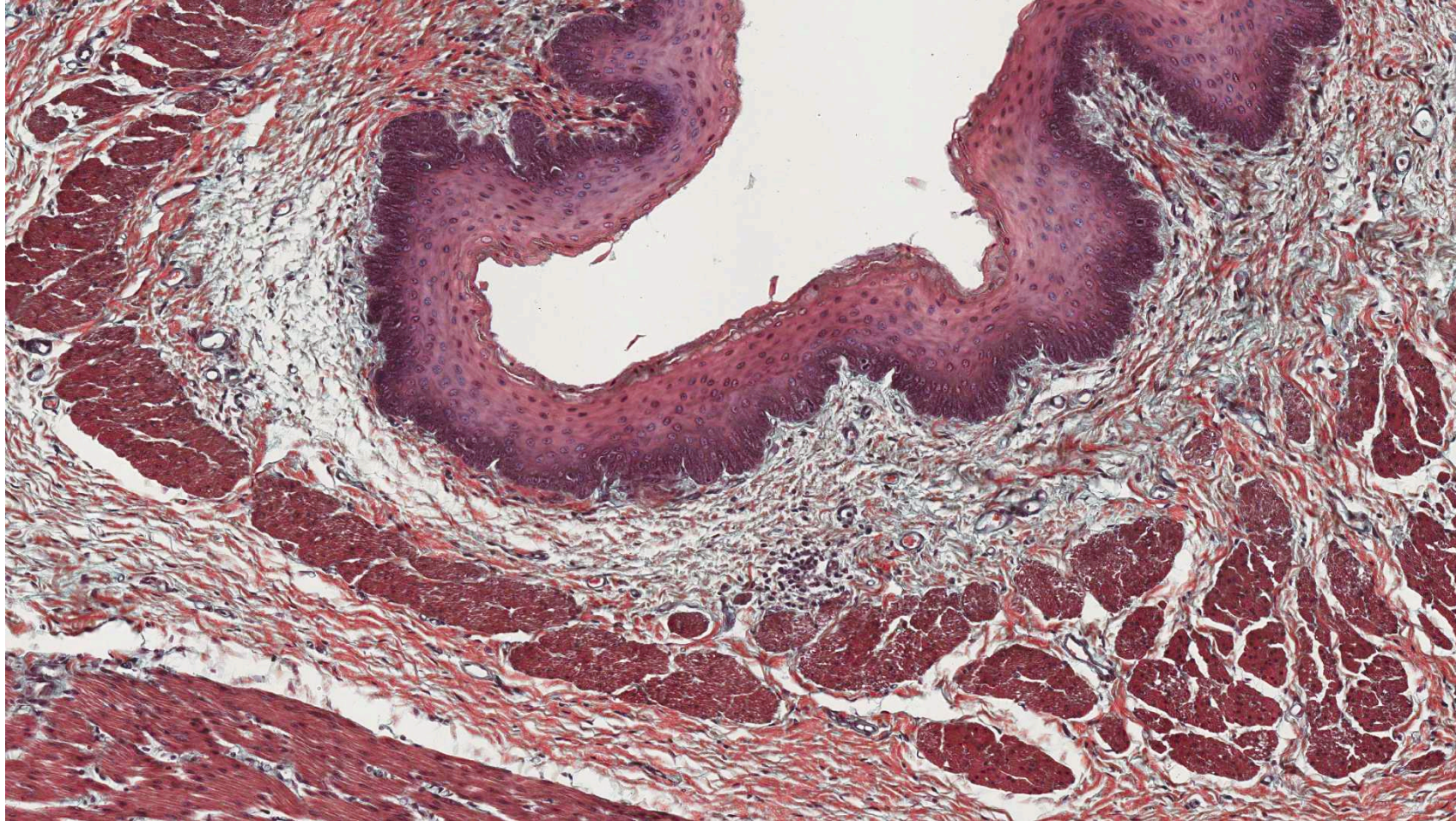

Esophagus



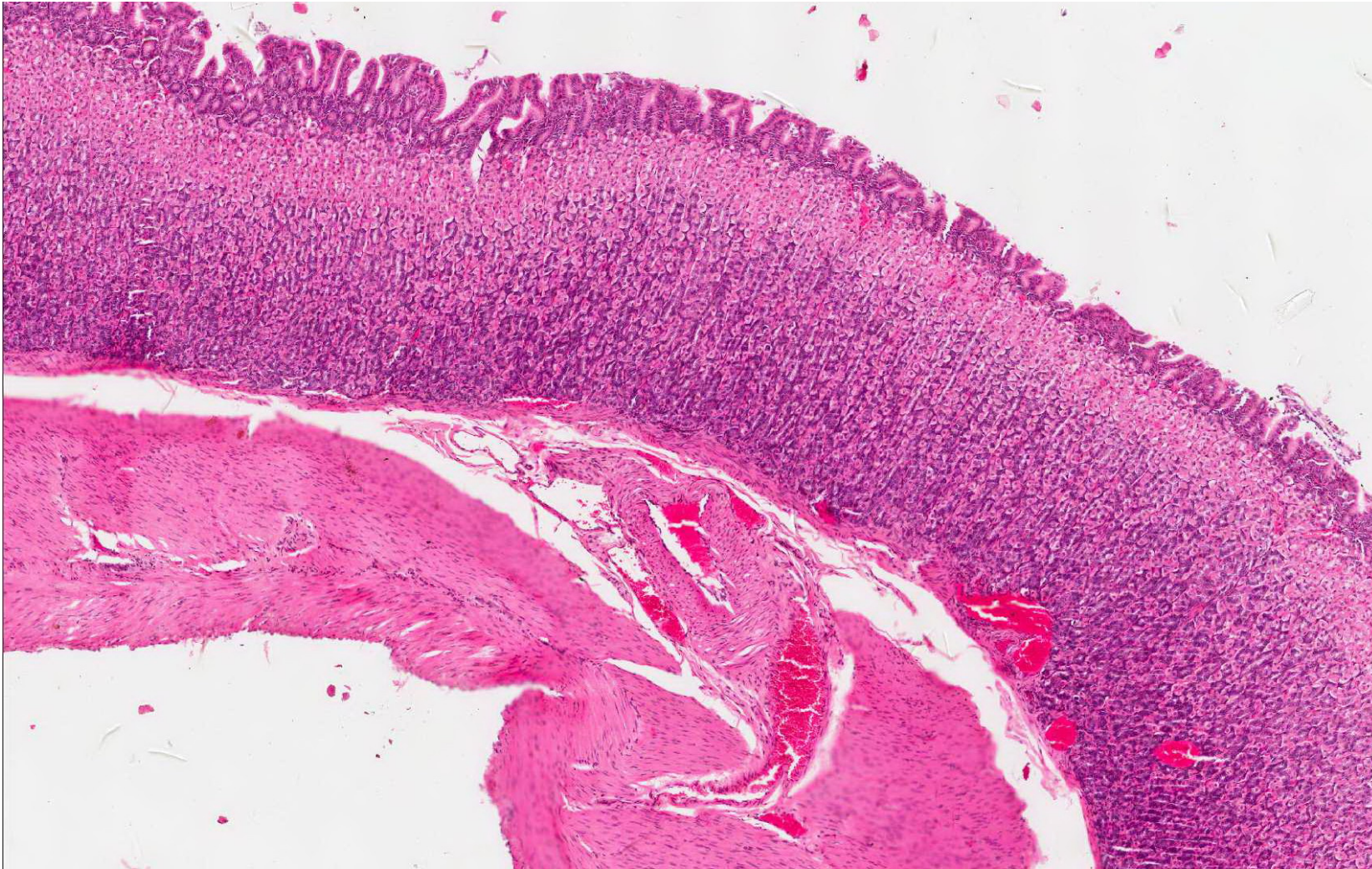

Fundus of the stomach



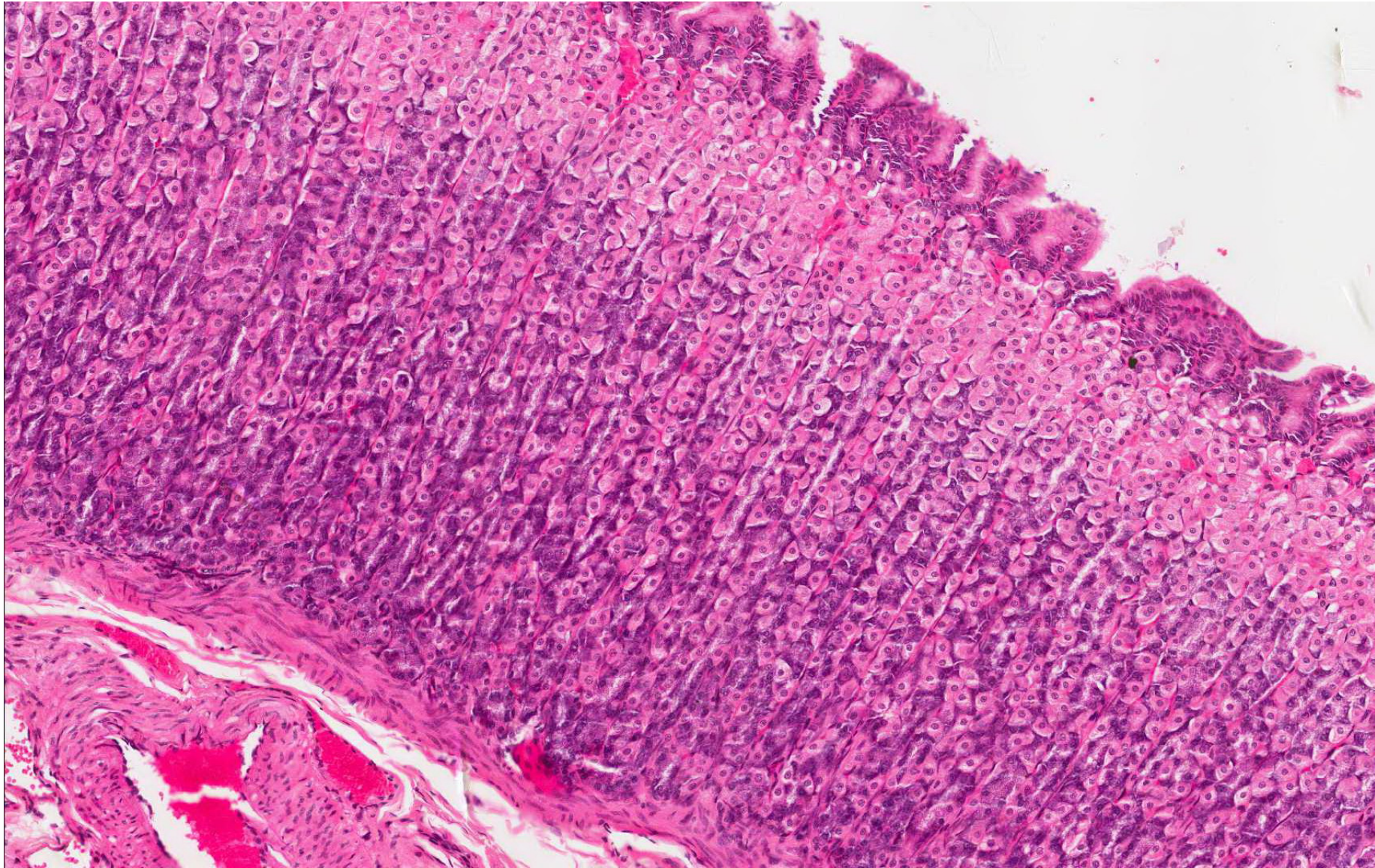

Fundus of the stomach



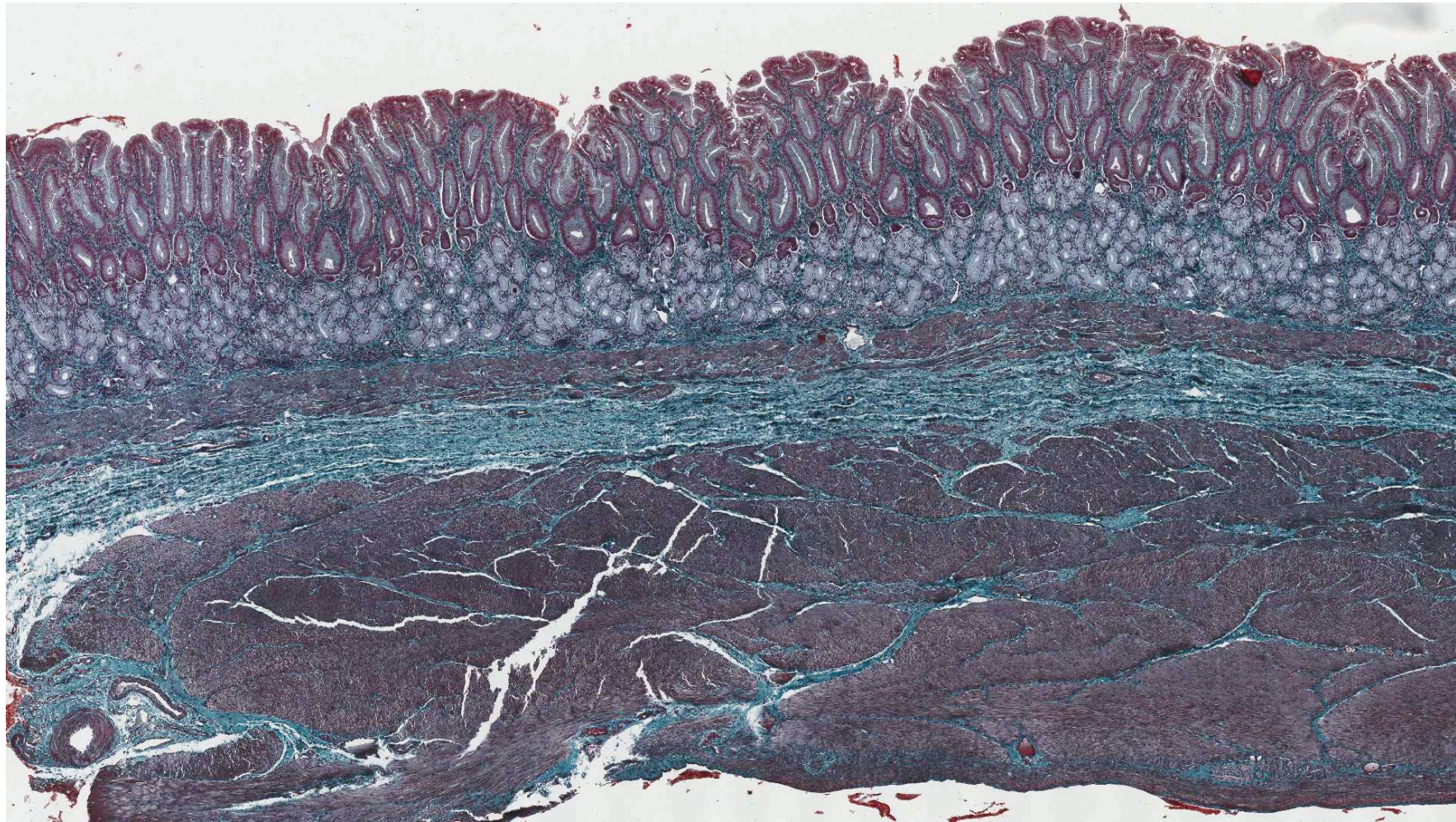

Pylorus of the stomach



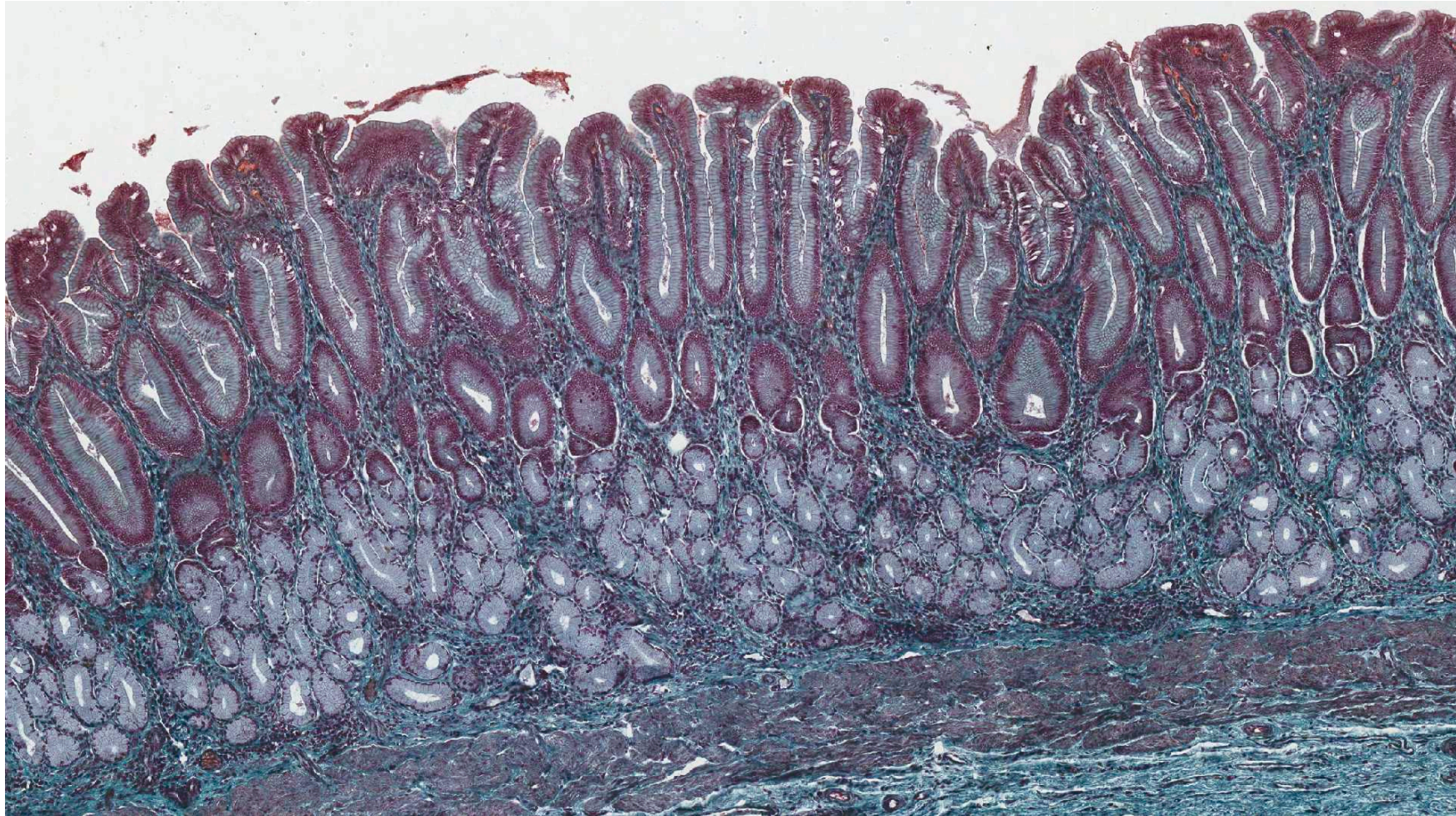

Pylorus of the stomach