Small and Large Intestines

Practical Pictures



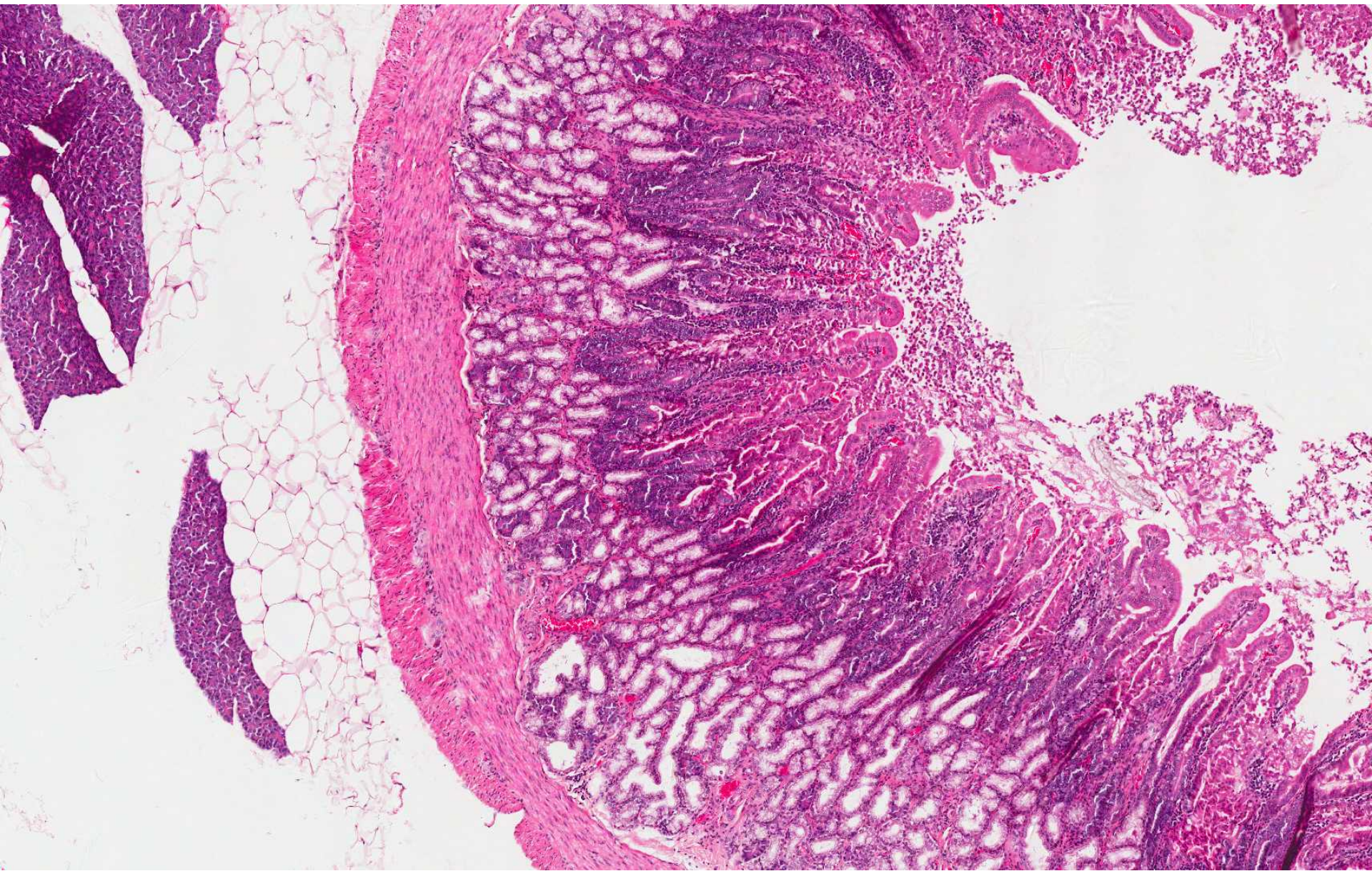

Duodenum



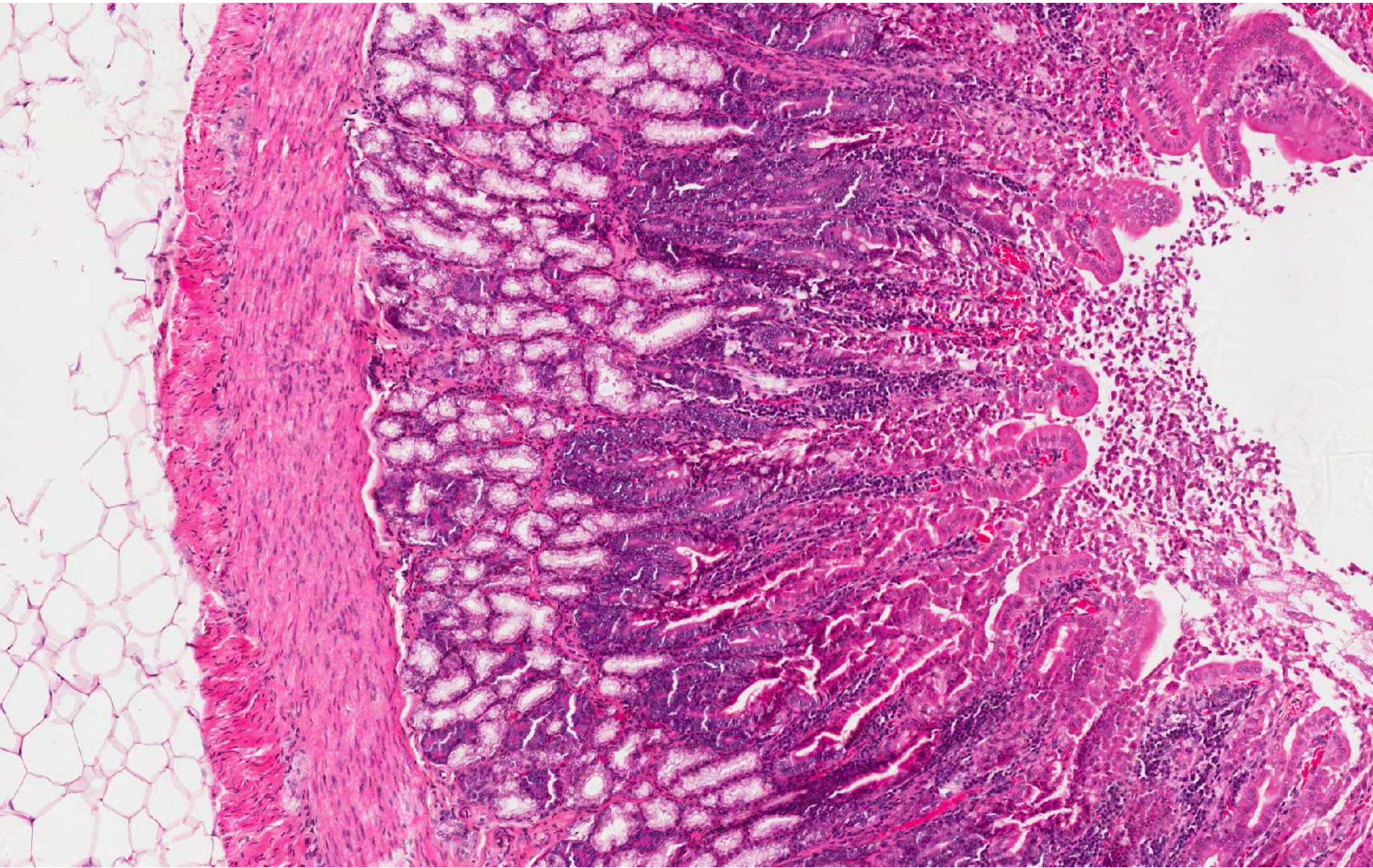

Duodenum



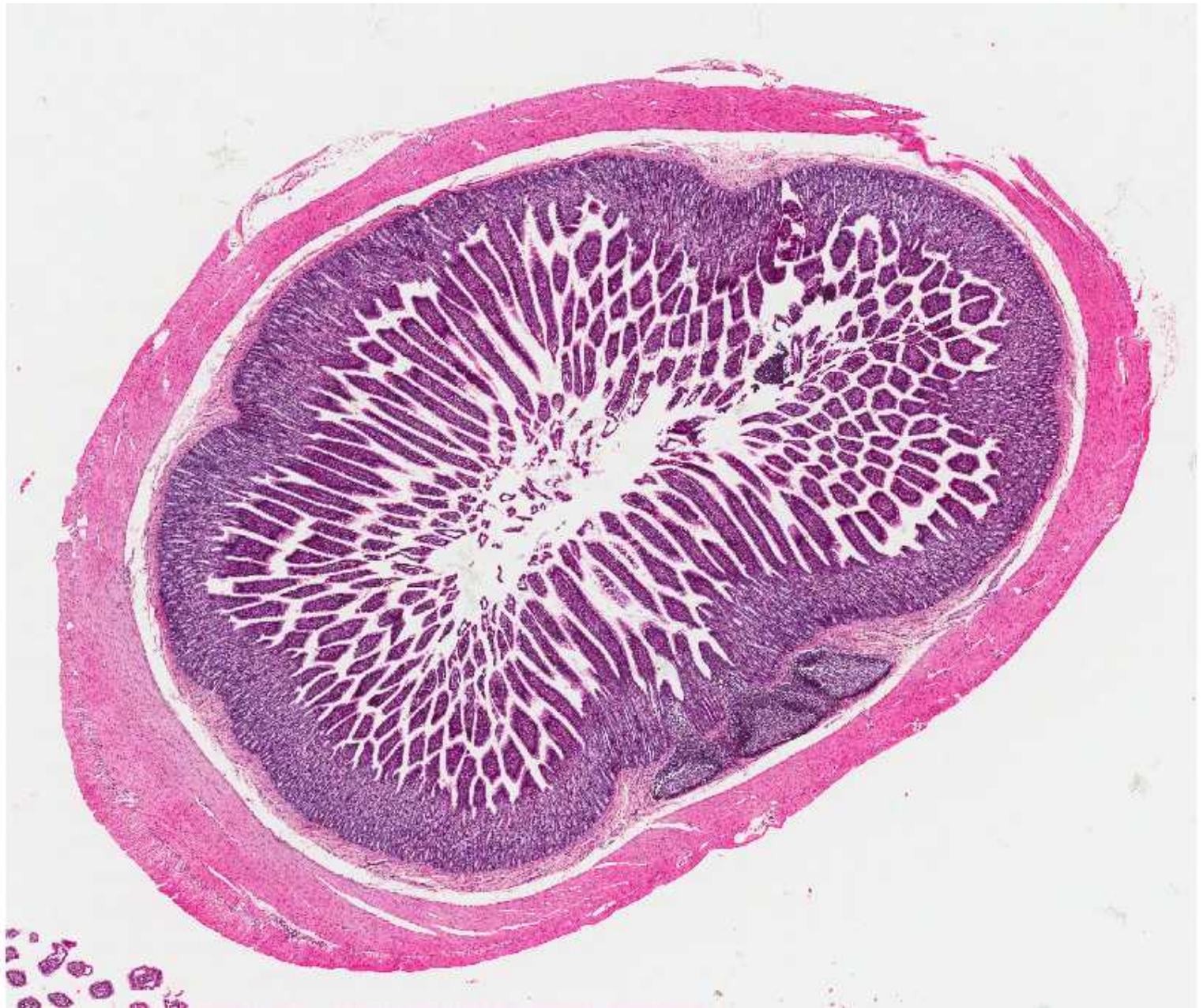

Ileum



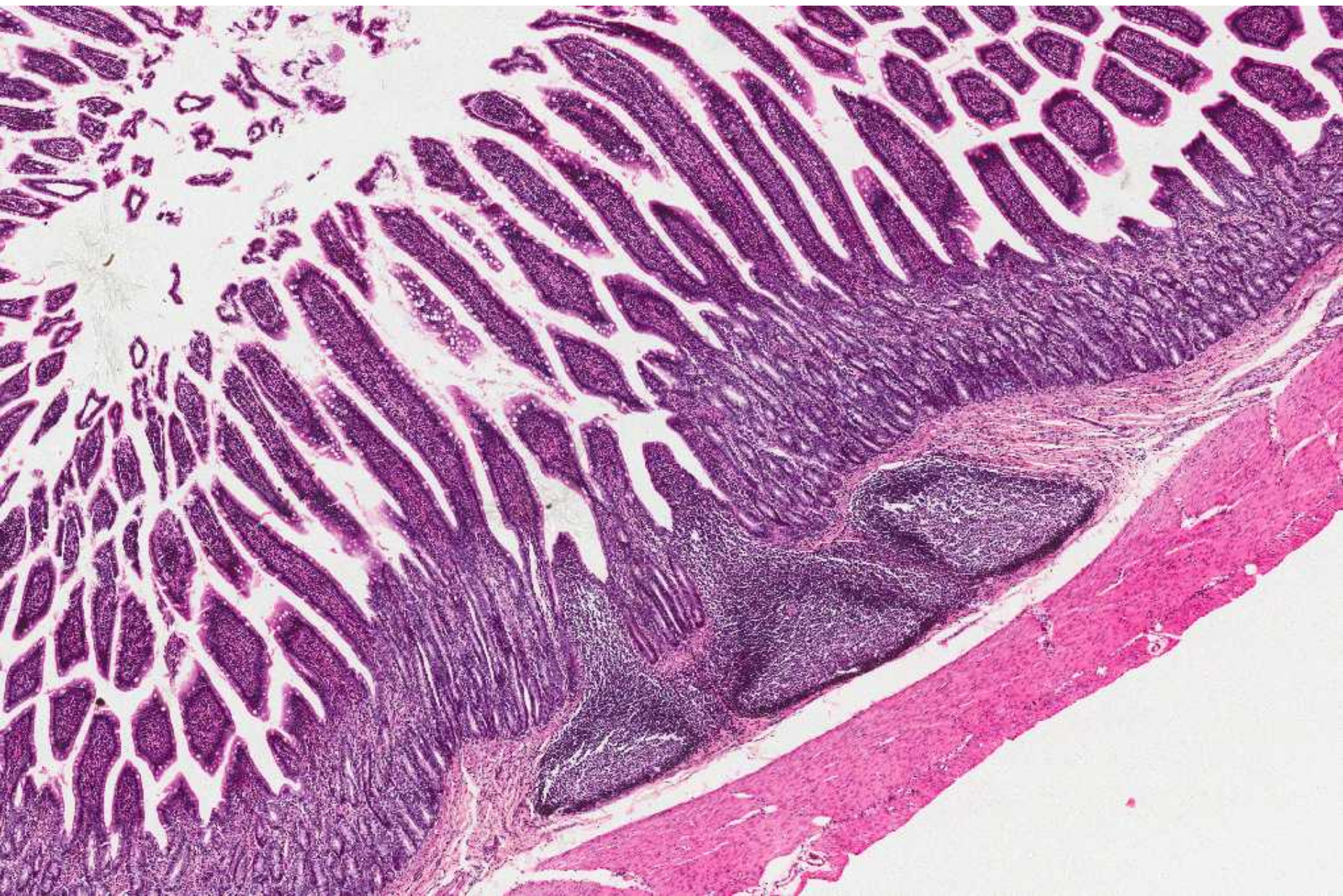

Ileum



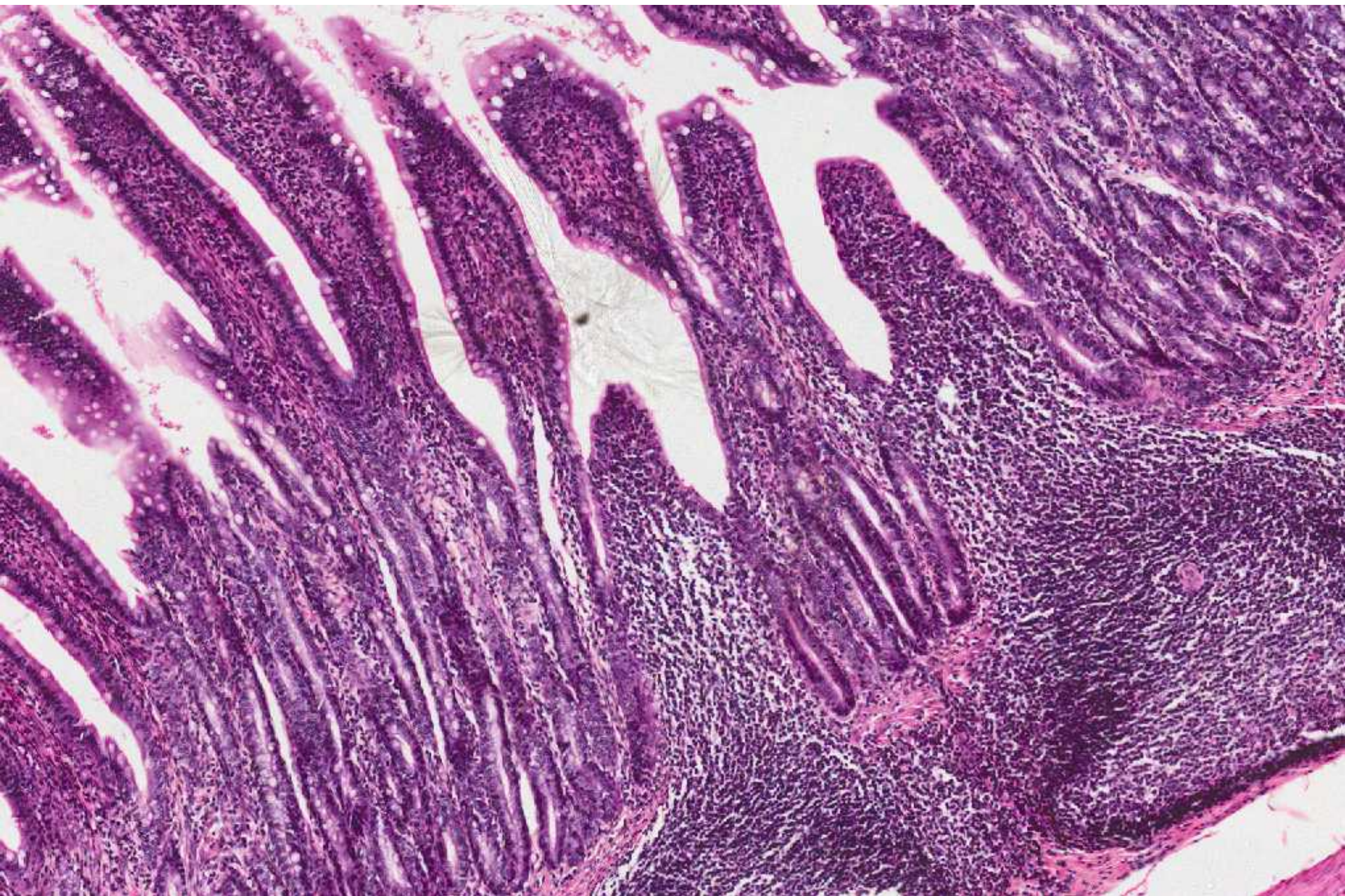

Ileum



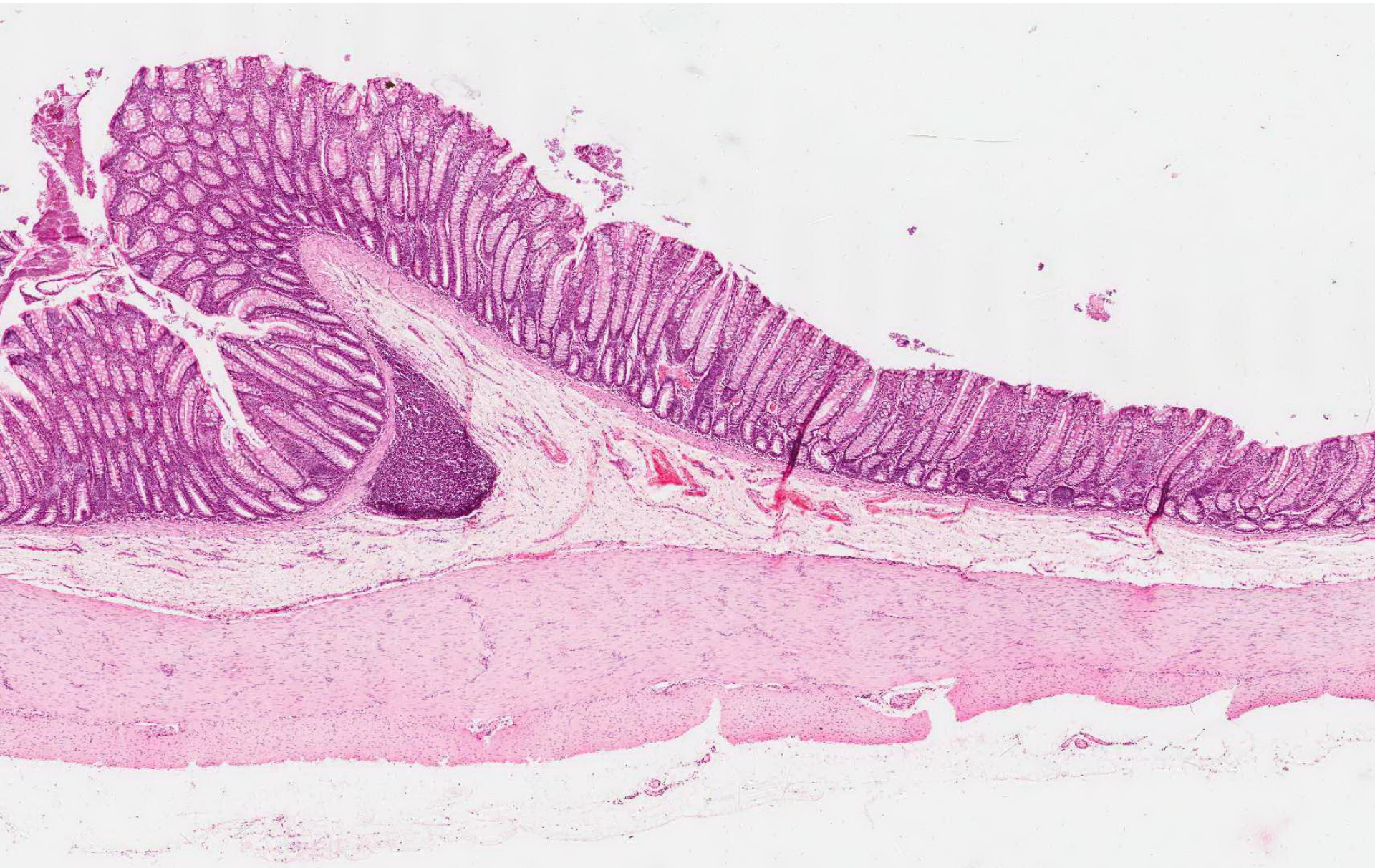

Colon



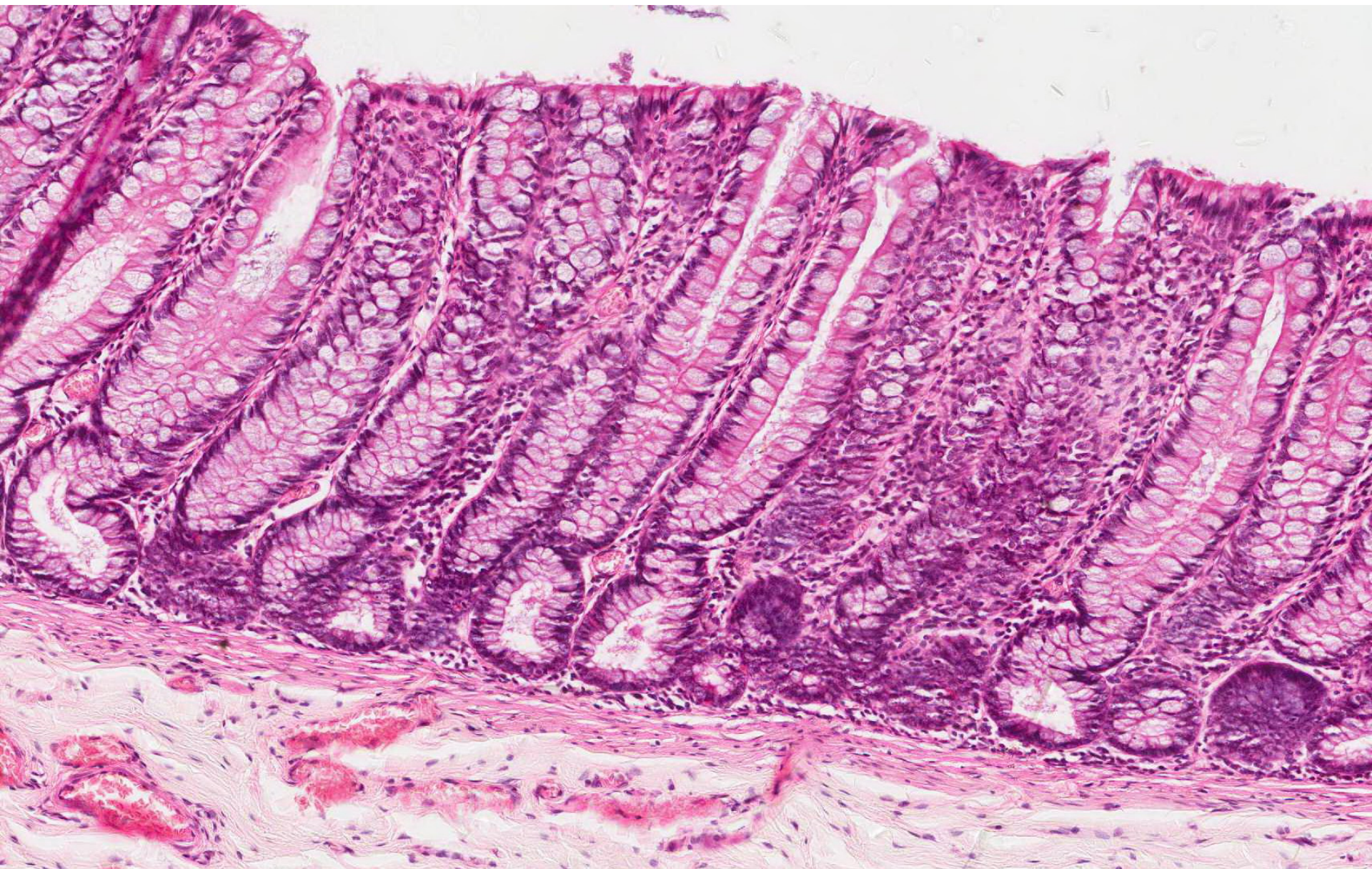

Colon



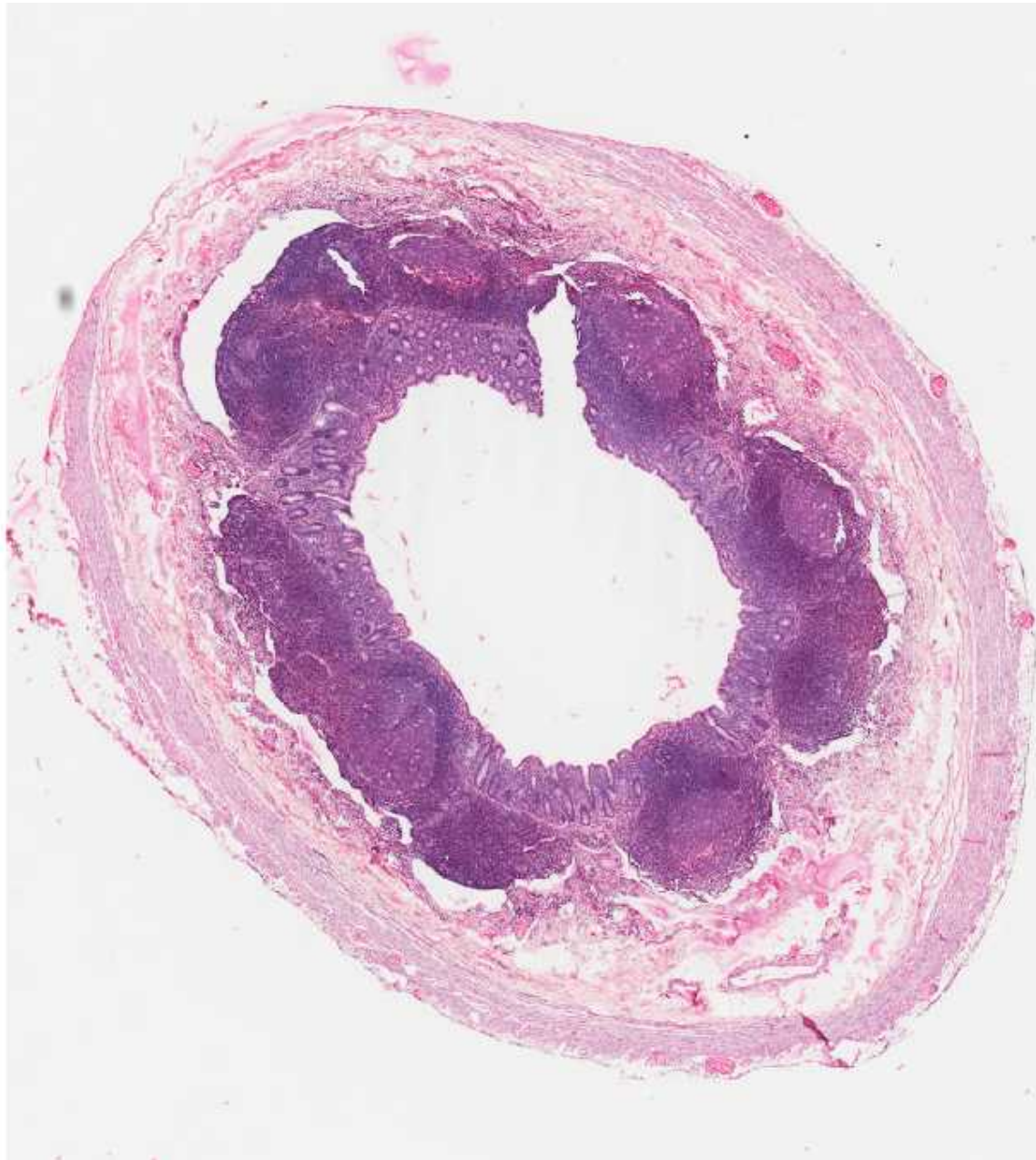

Appendix



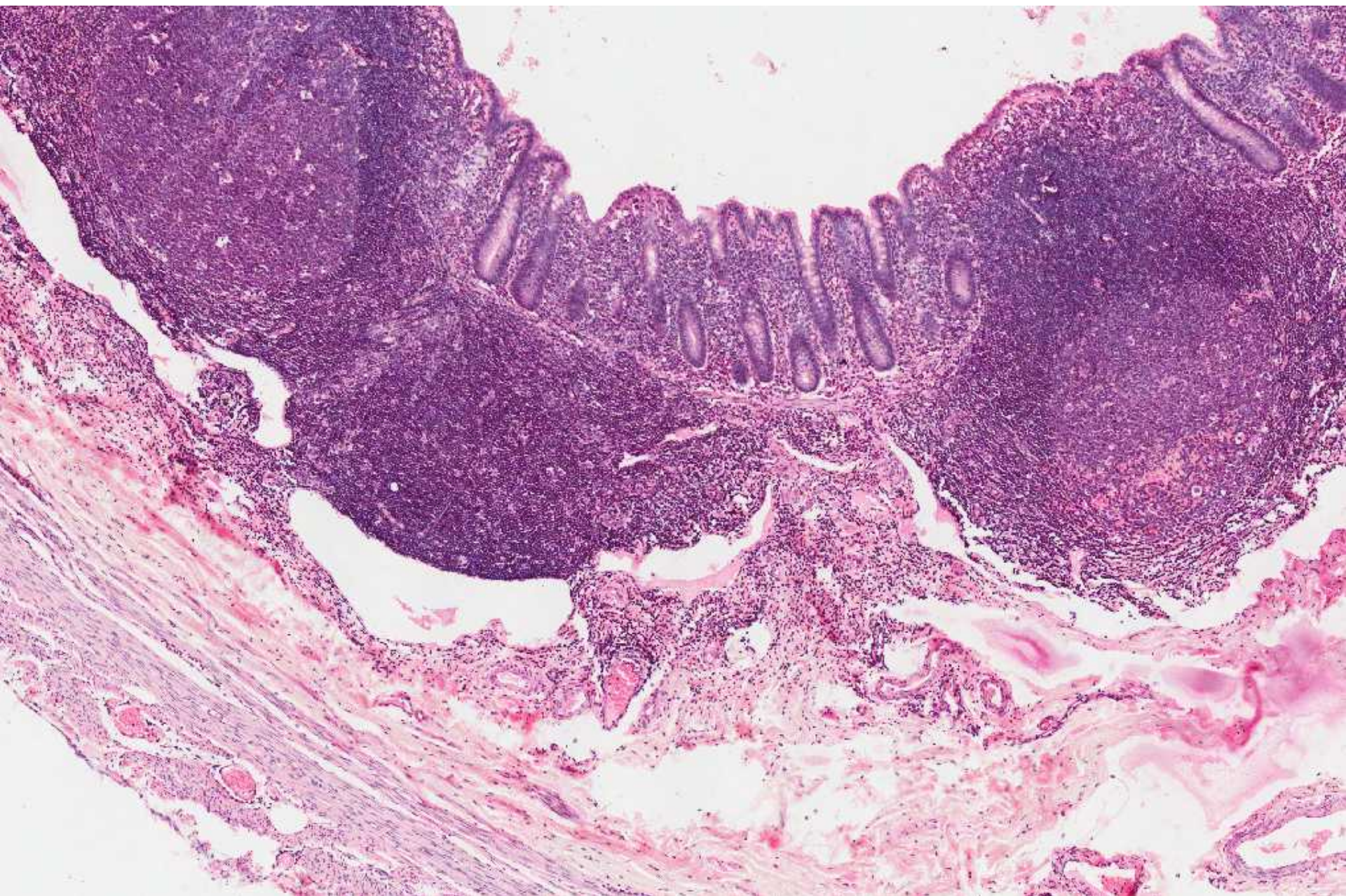

Appendix



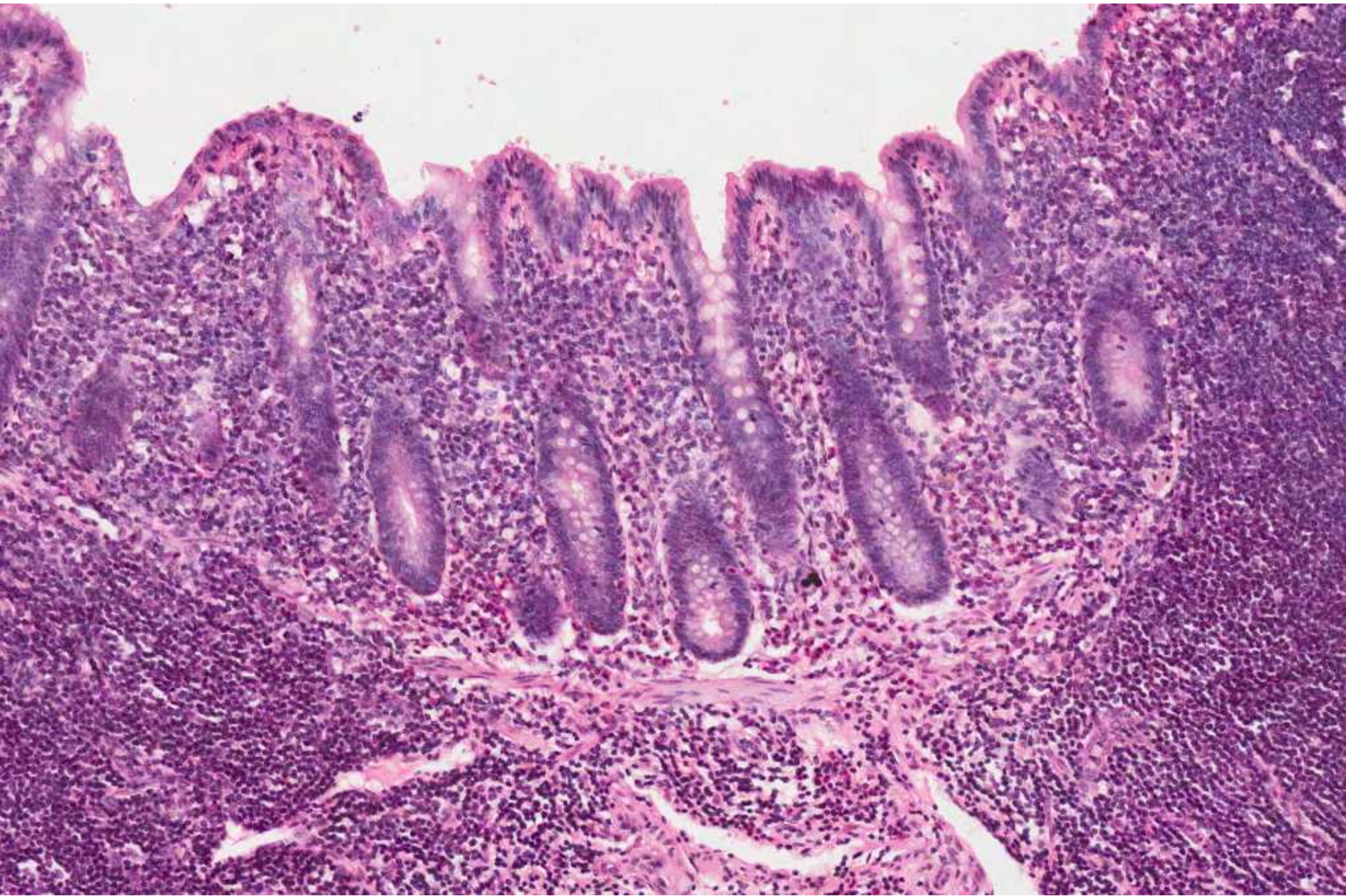

Appendix