

Male Reproductive System

Practical Pictures



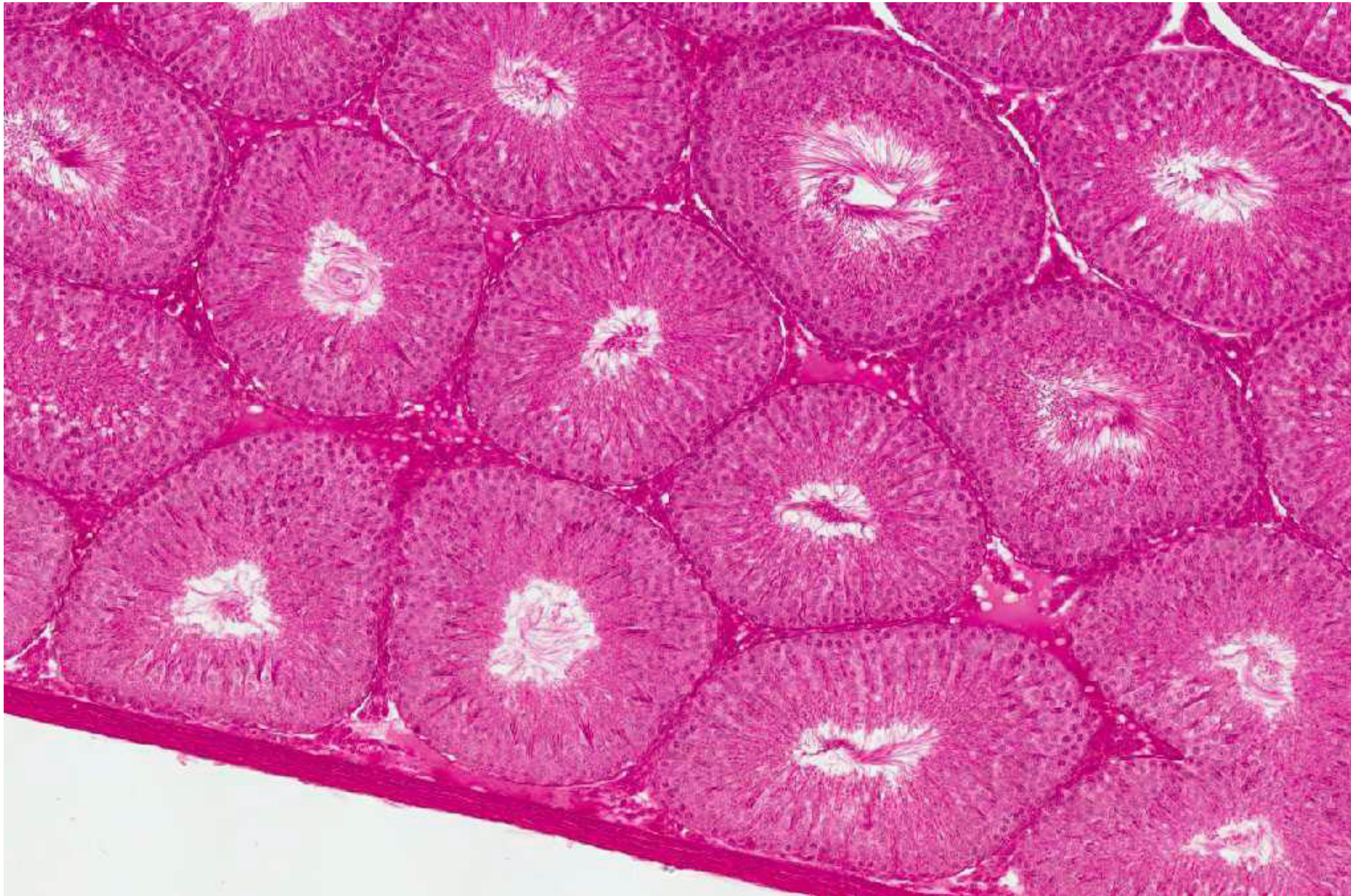

Testis



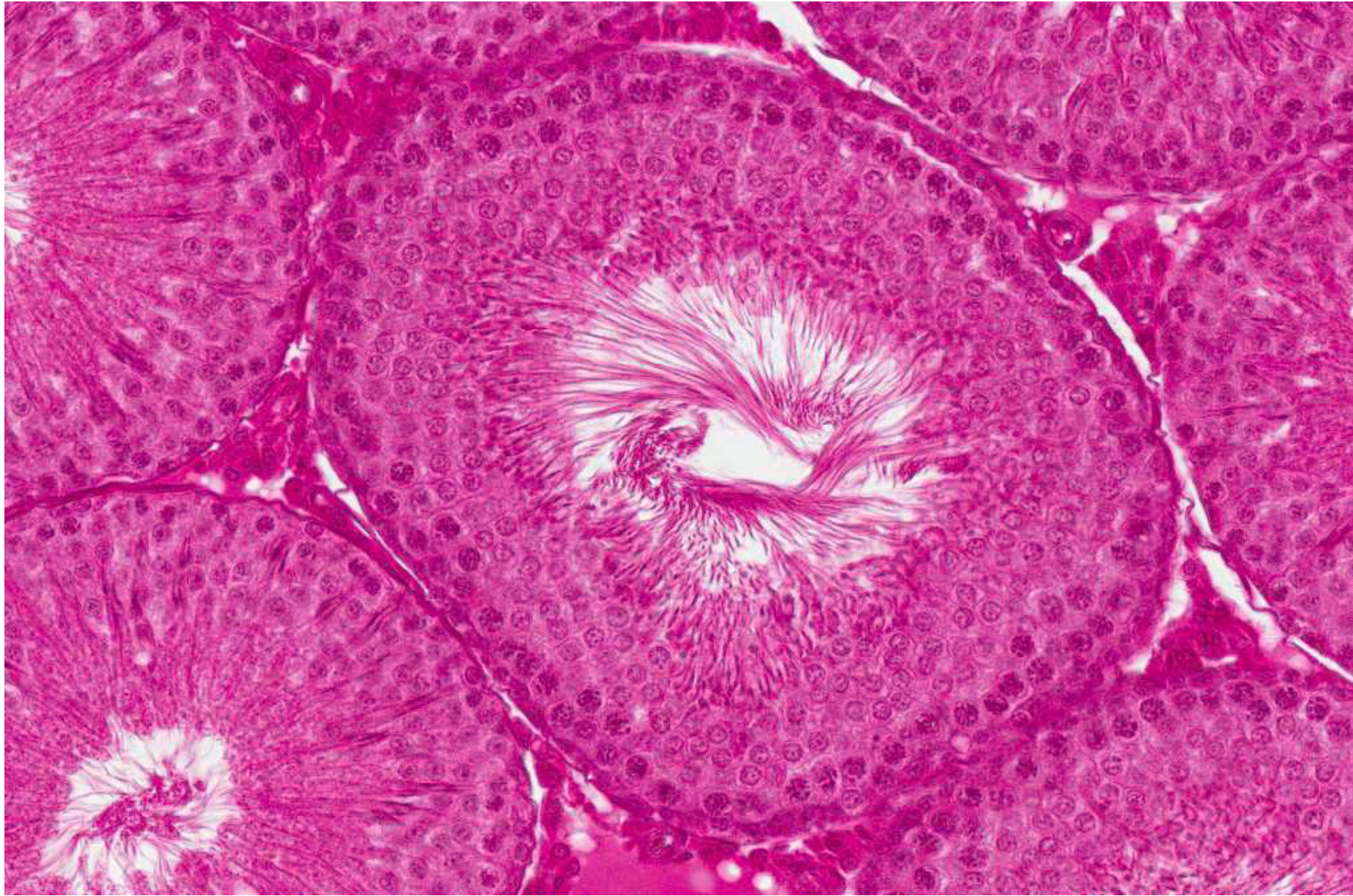

Testis



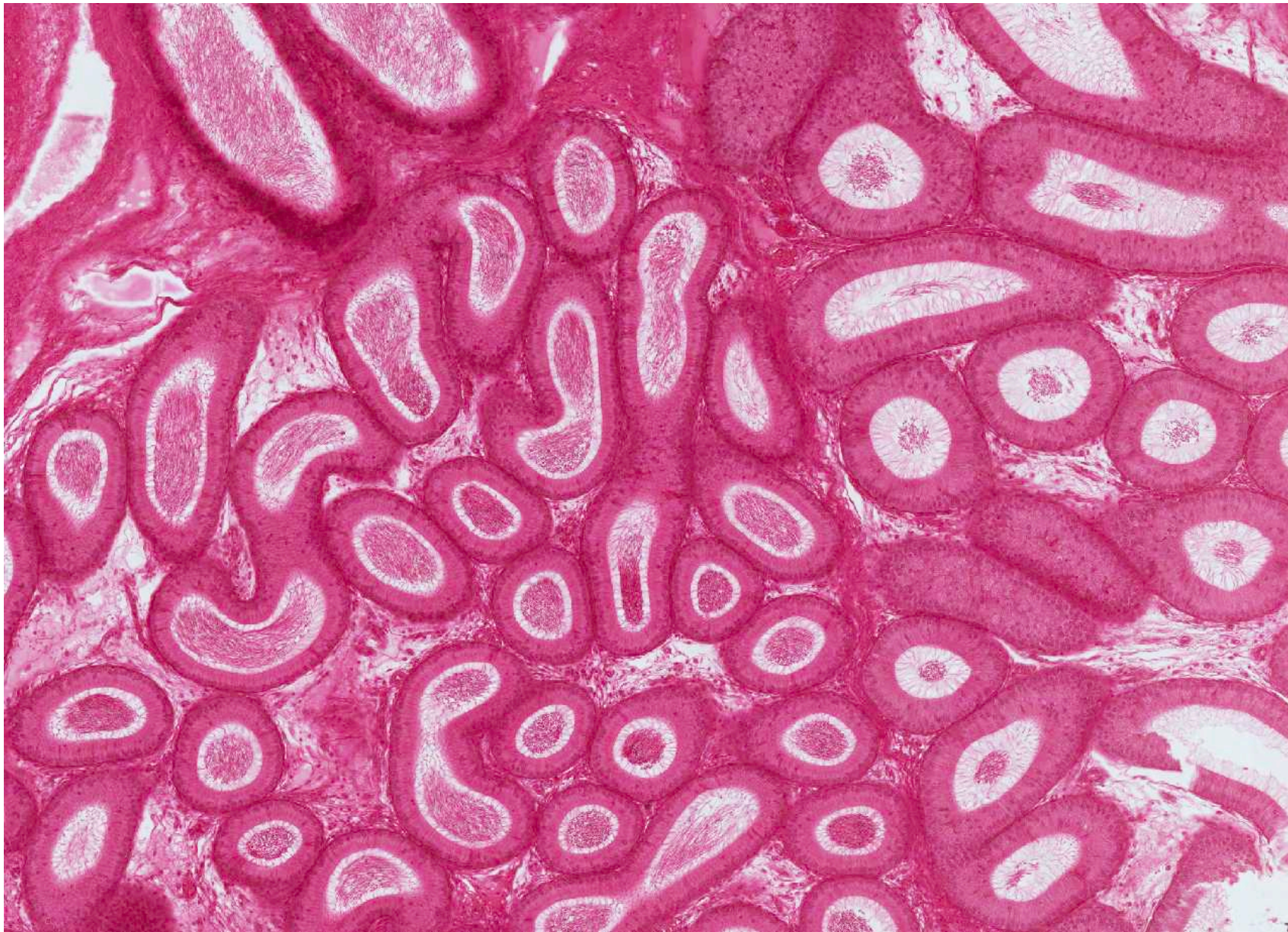

Epididymis



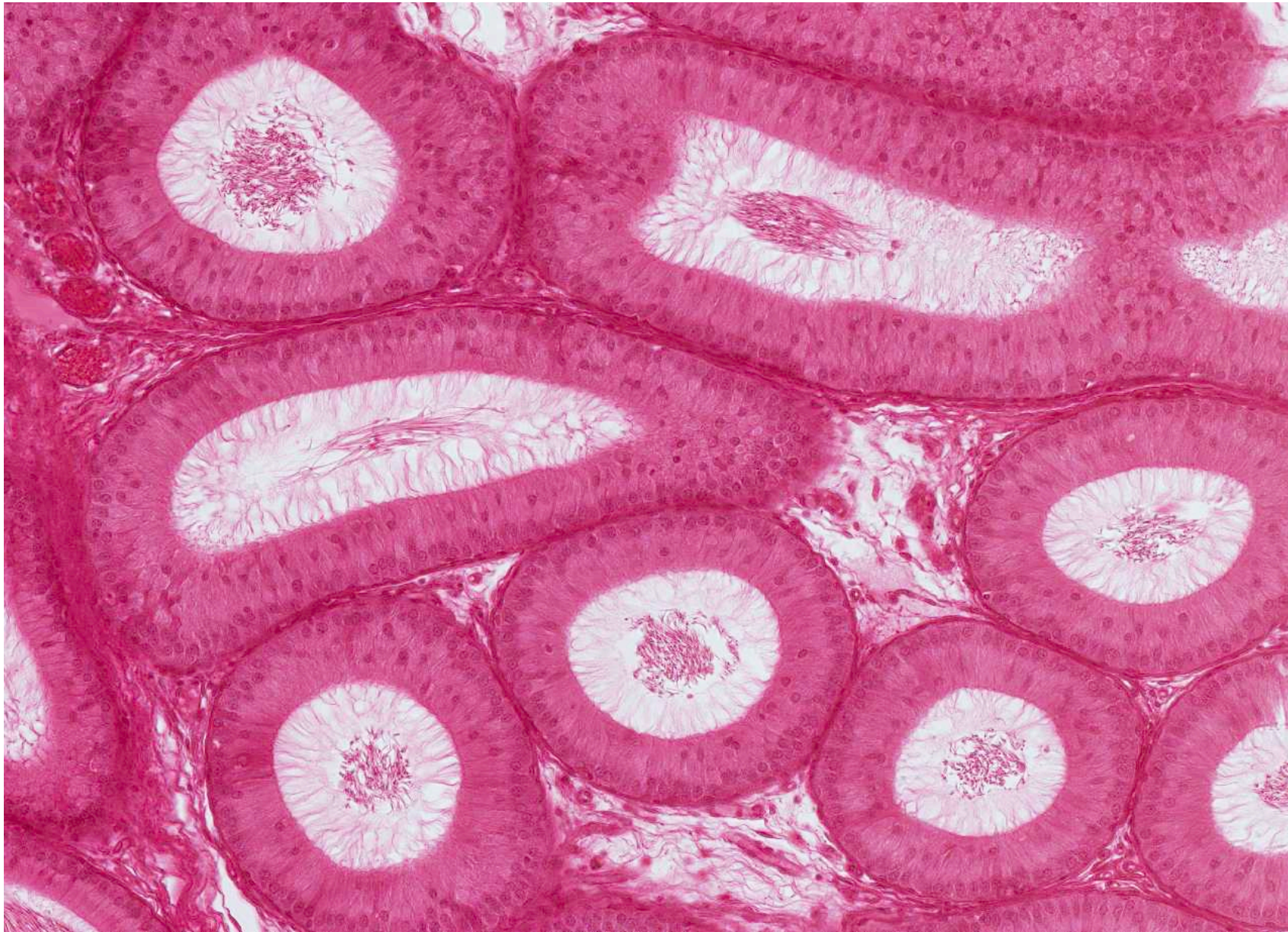

Epididymis



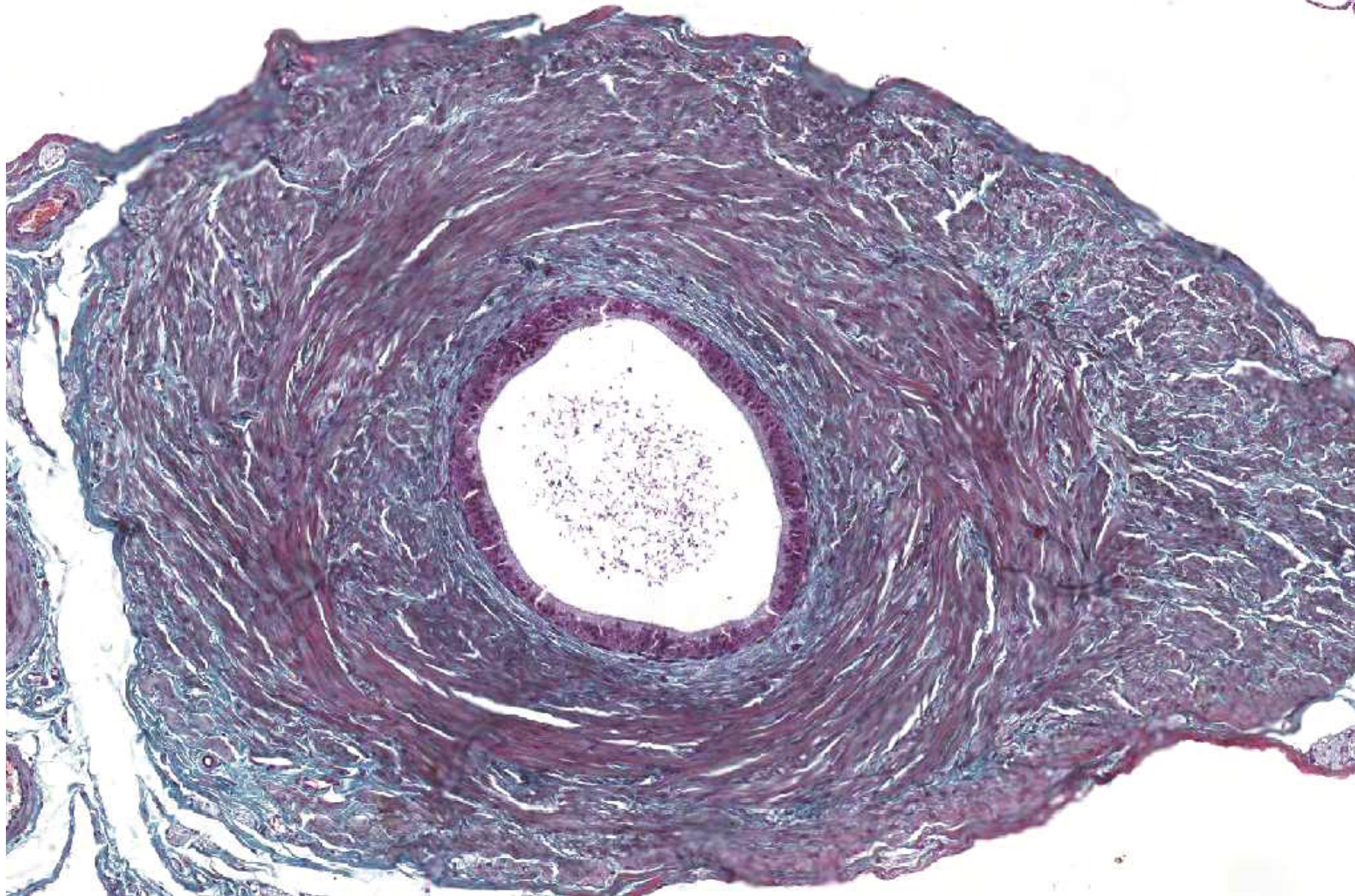

Vas deferens



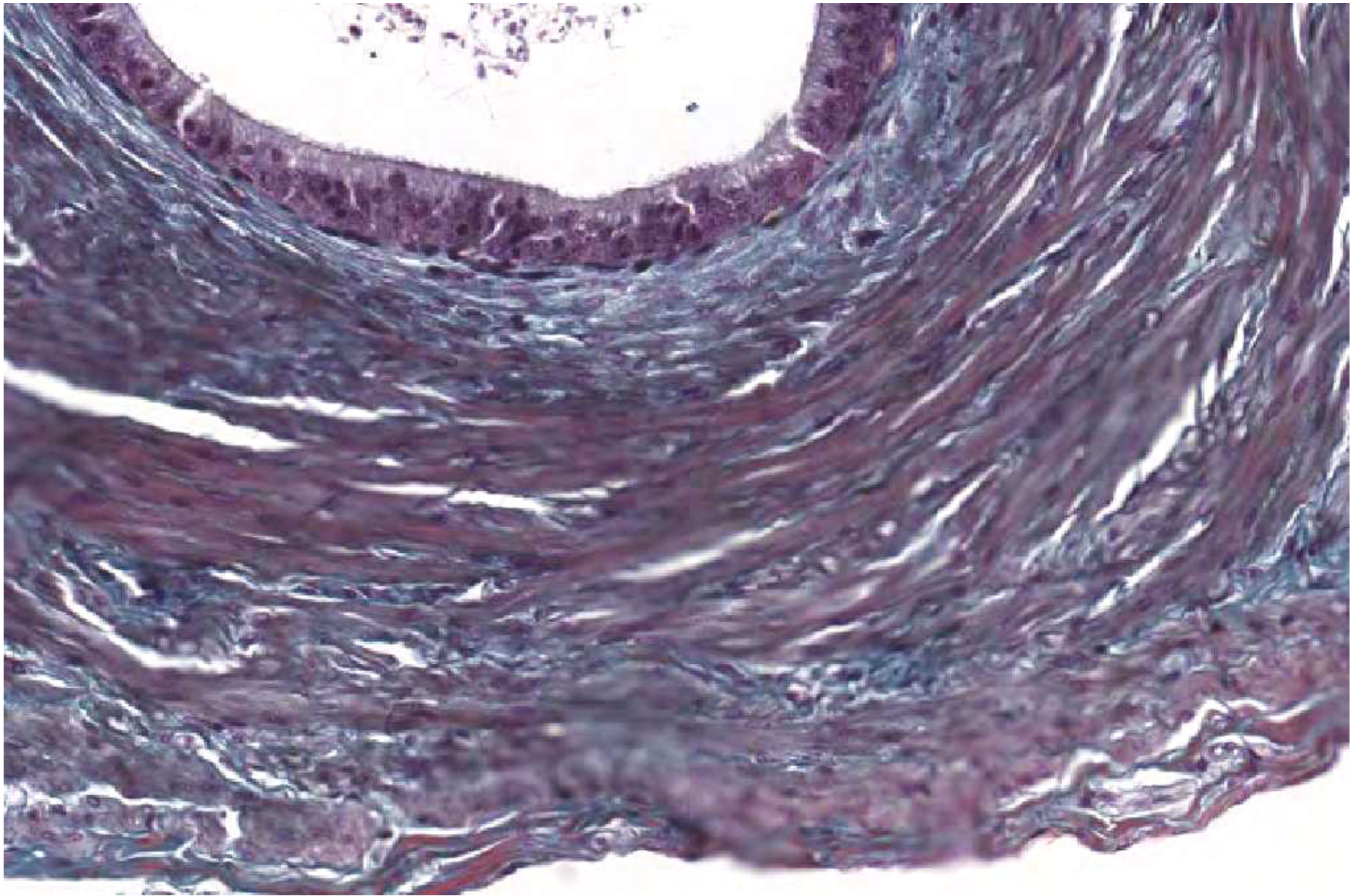

Vas deferens



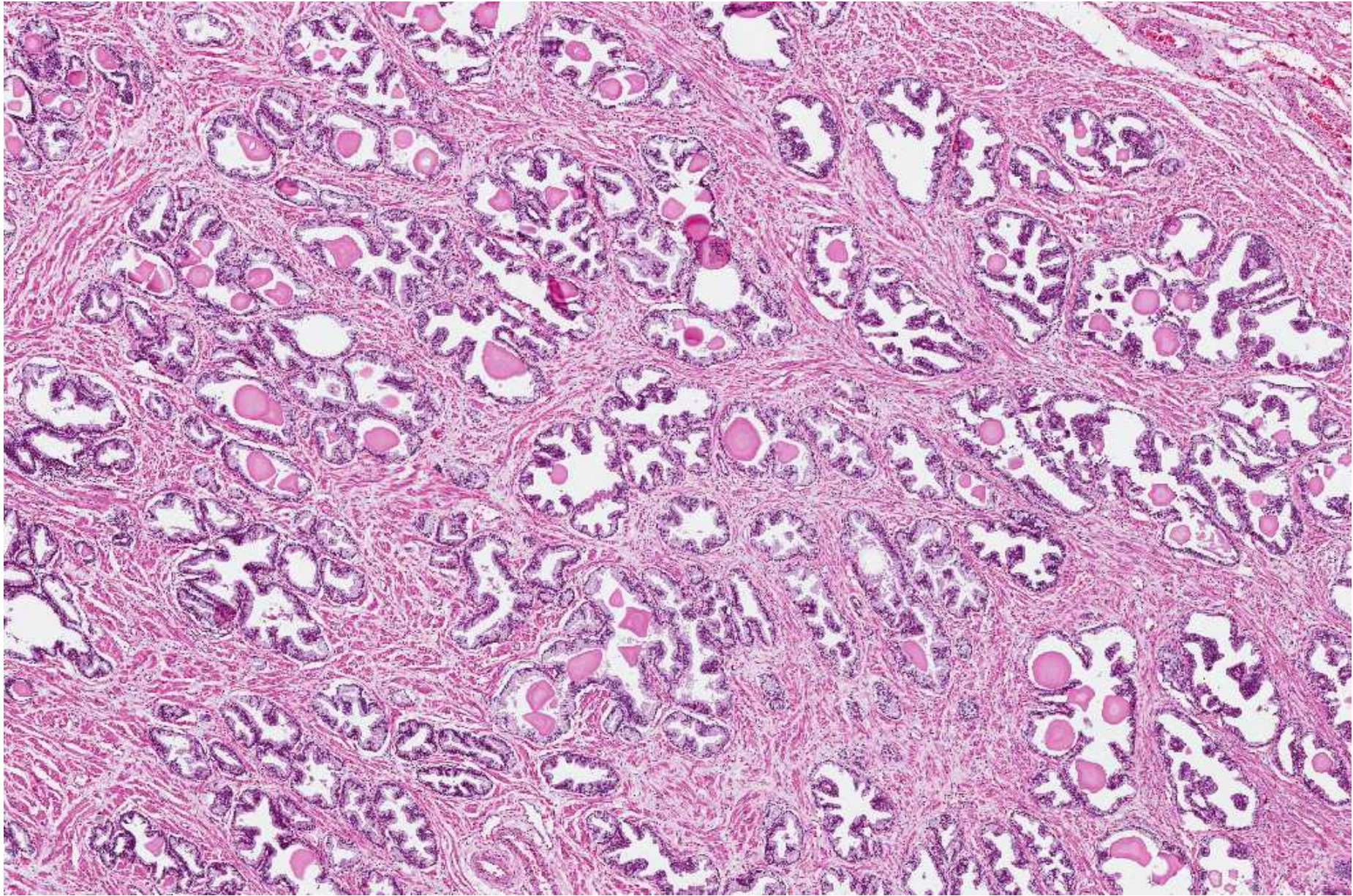

Prostate



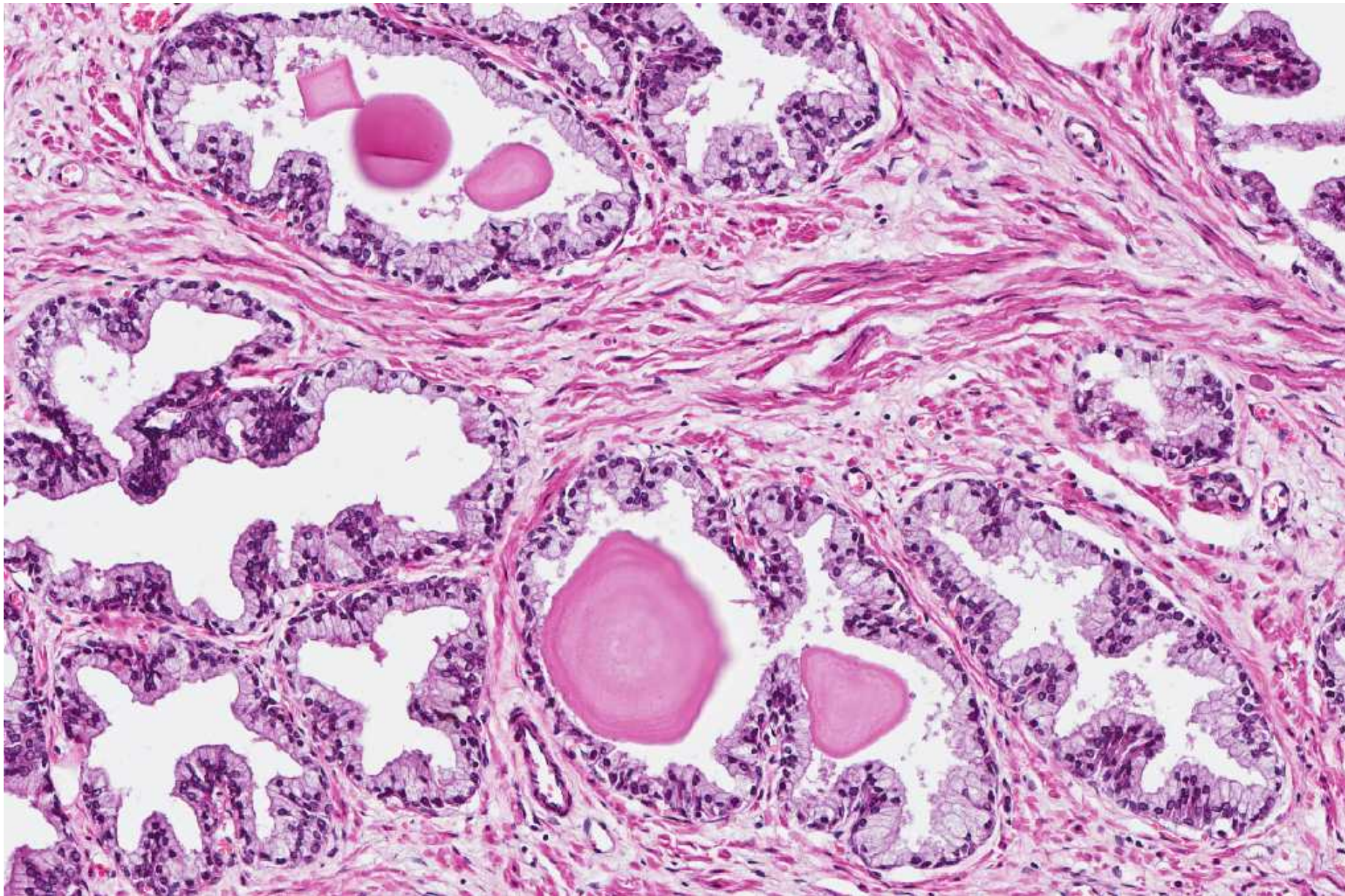

Prostate