# Endocrine System

Practical Pictures



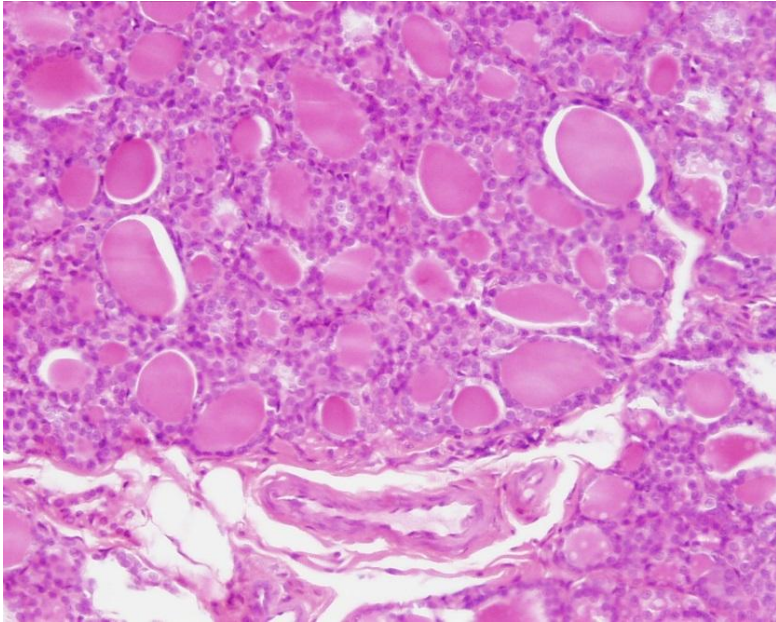

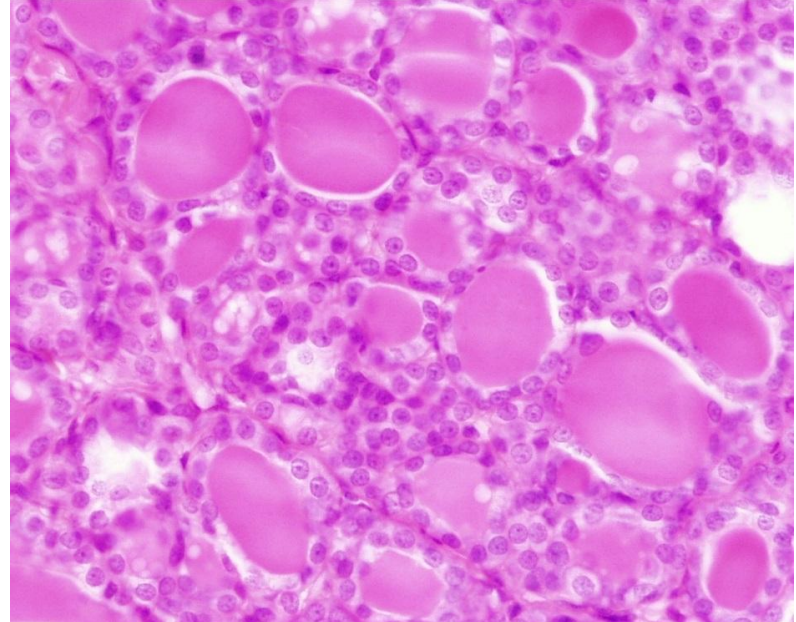

Thyroid Gland



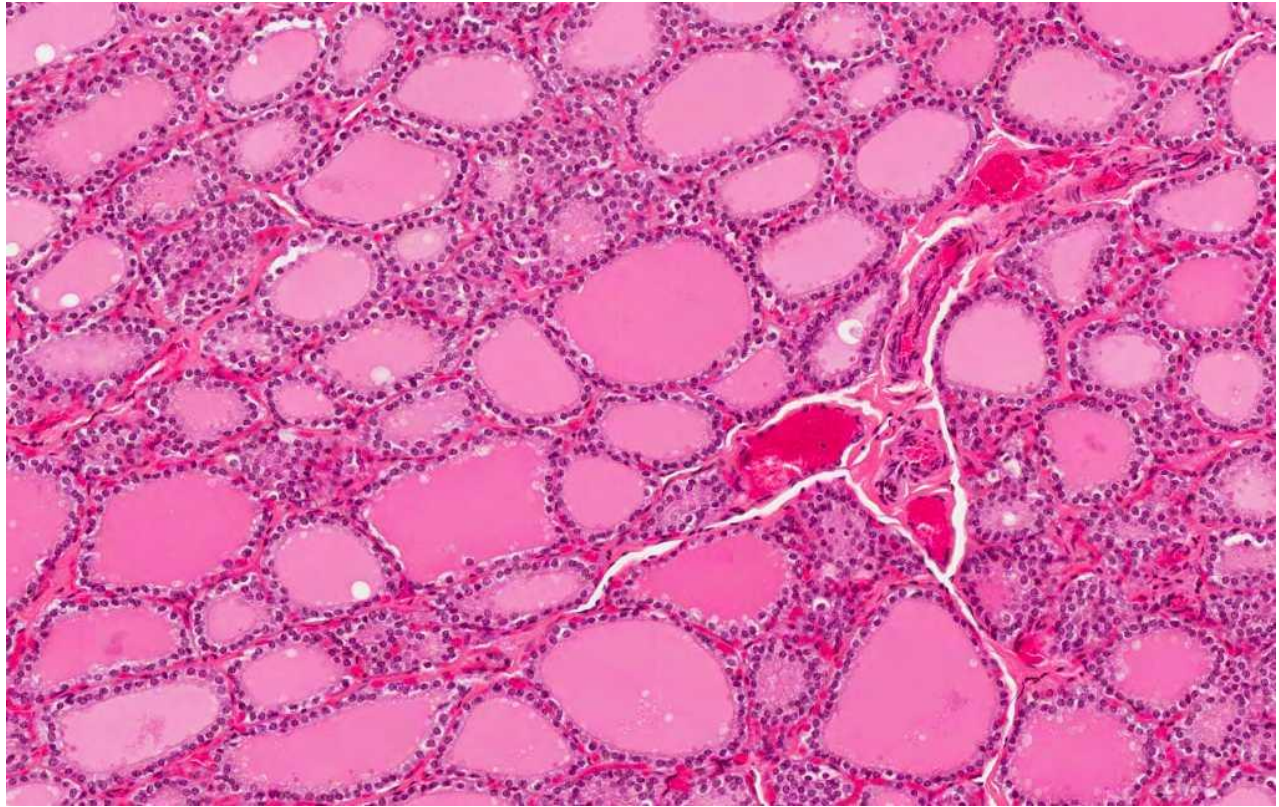

Thyroid Gland



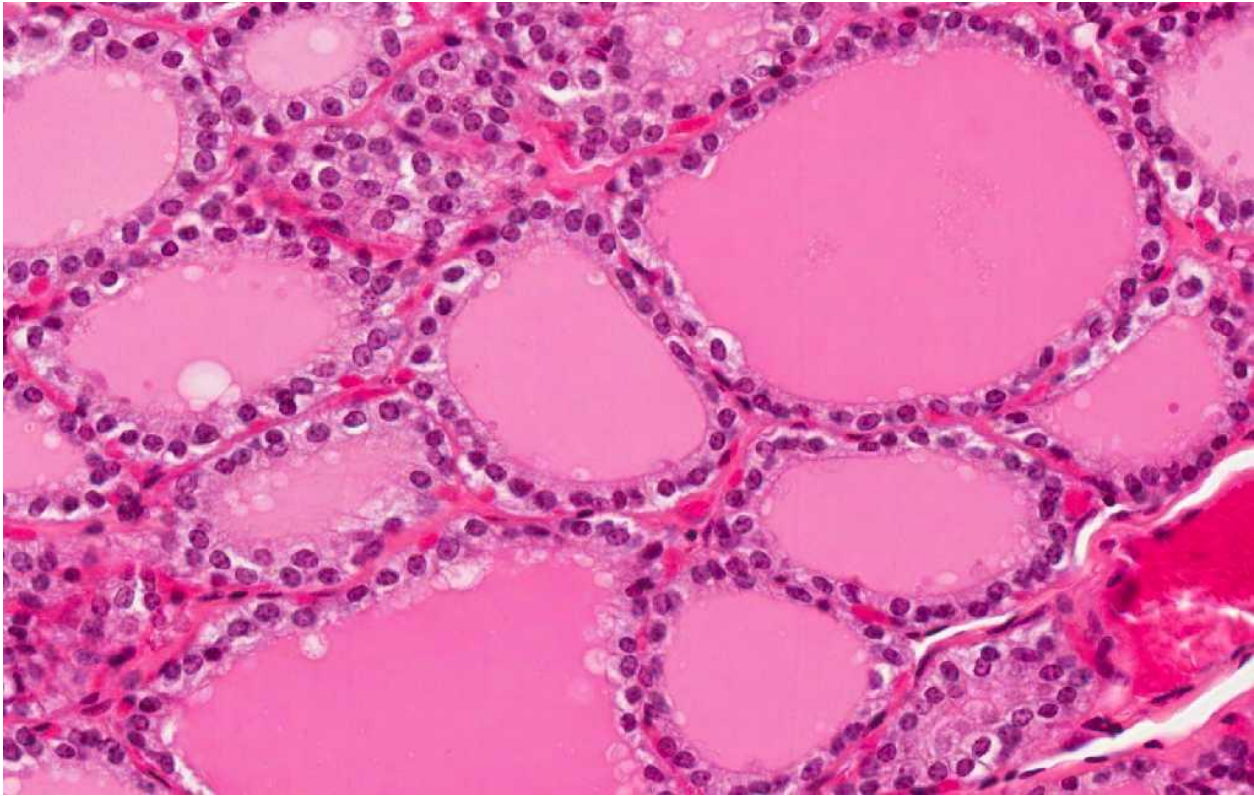

Thyroid Gland



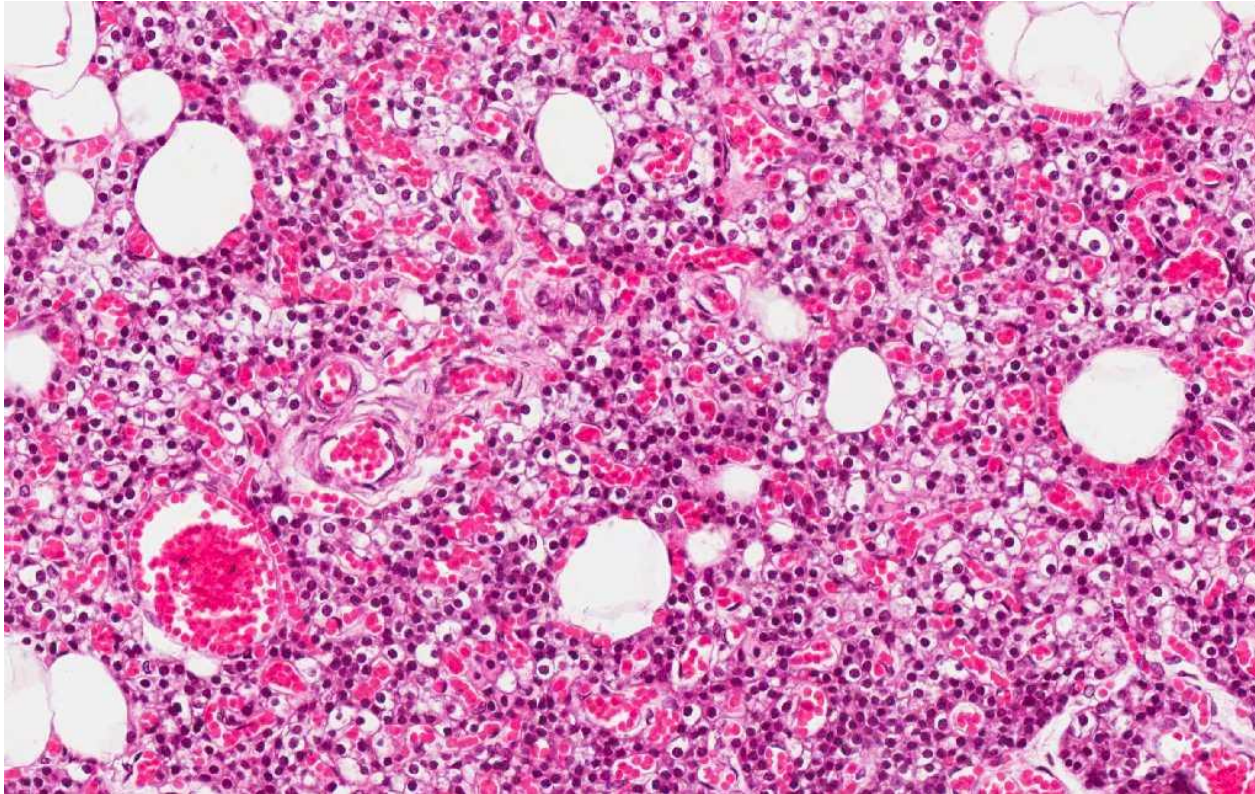

Parathyroid Gland



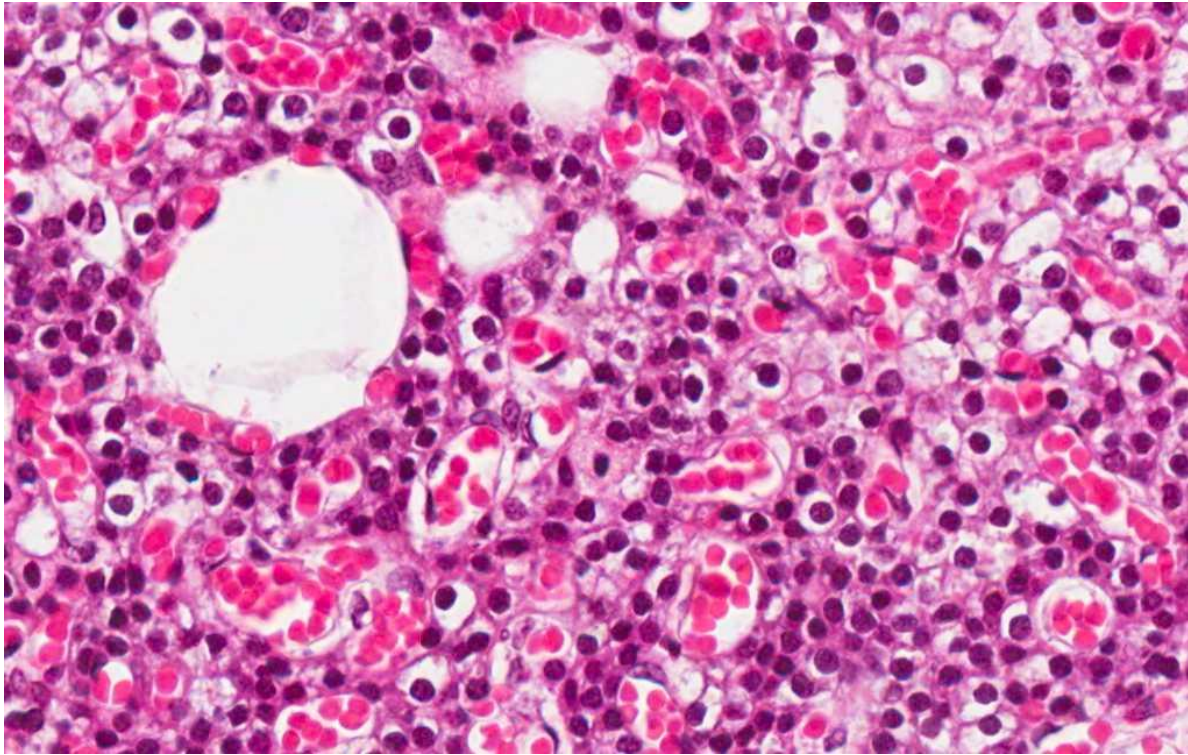

Parathyroid Gland

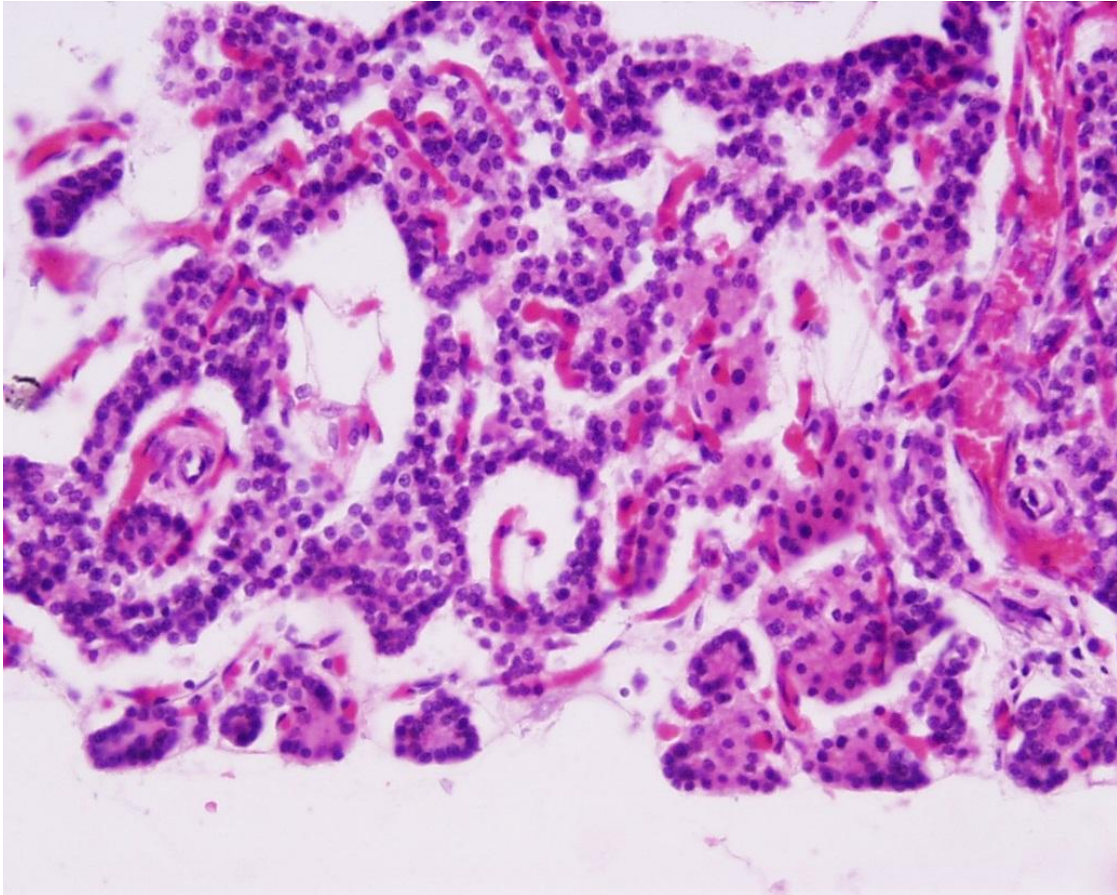

Parathyroid Gland



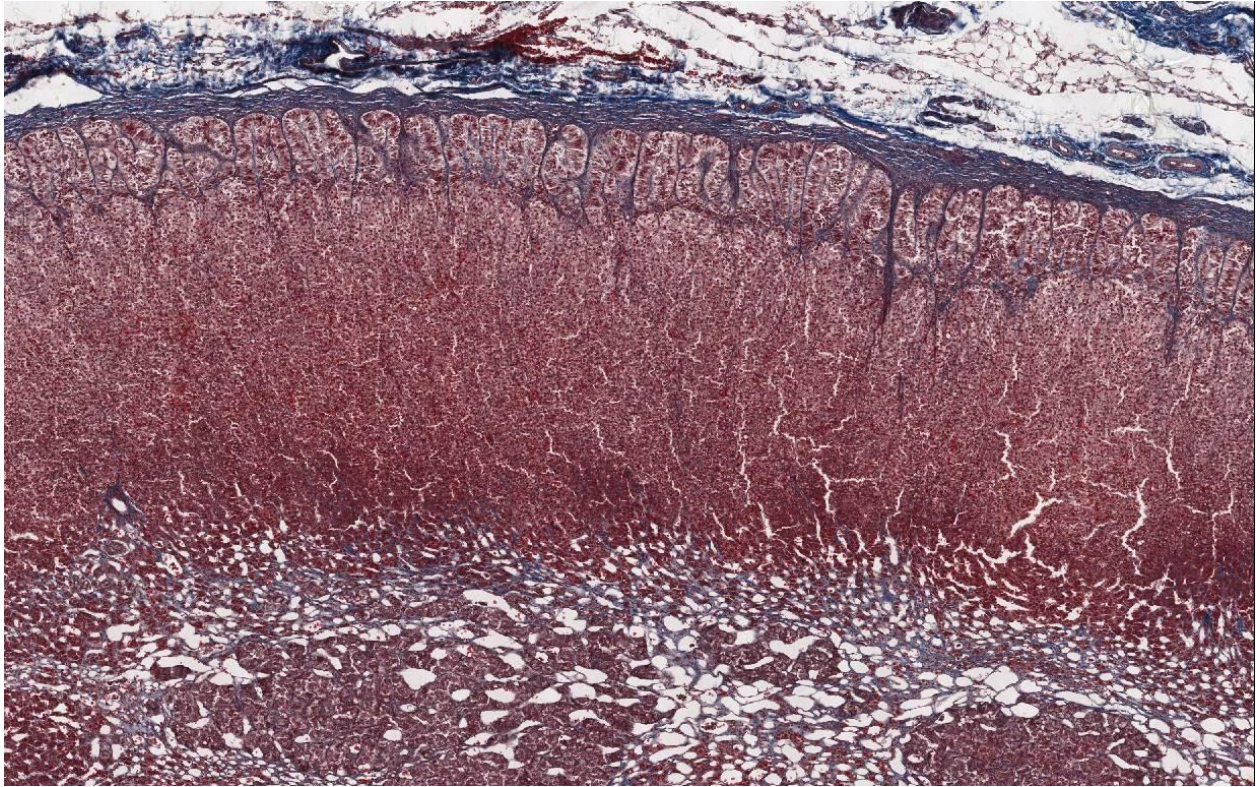

Adrenal Gland



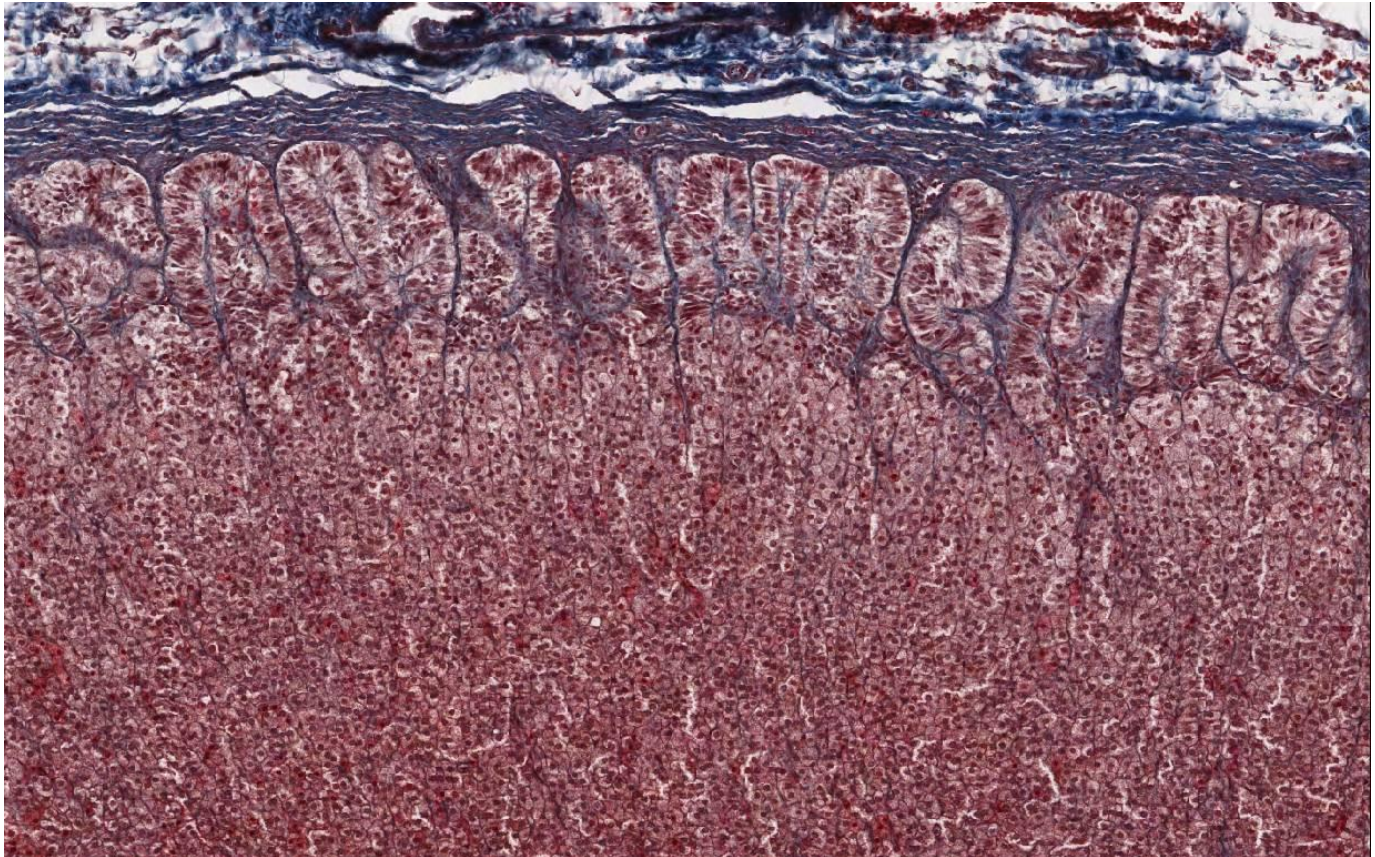

Adrenal Gland

# Adrenal Gland-Cortex



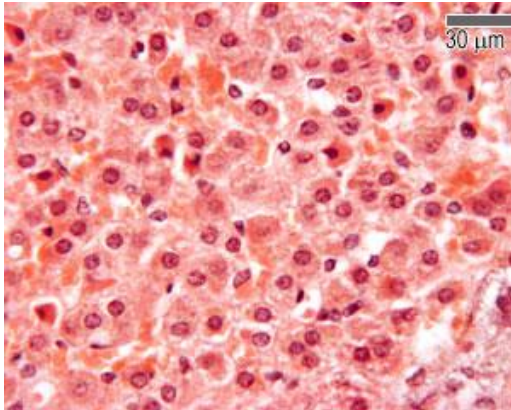

Zona reticularis



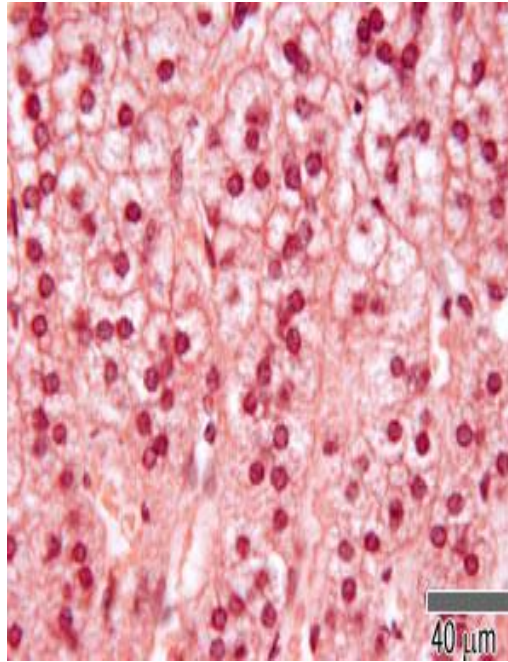

Zona fasciculata



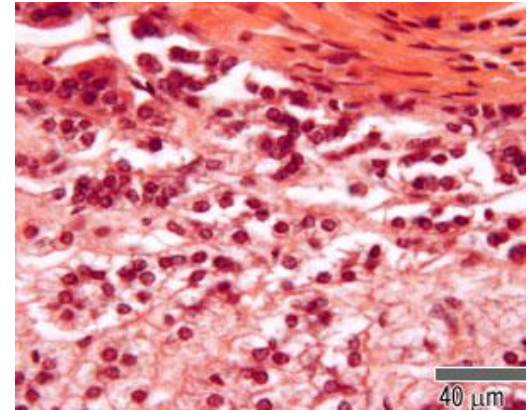

Zona glomerulosa



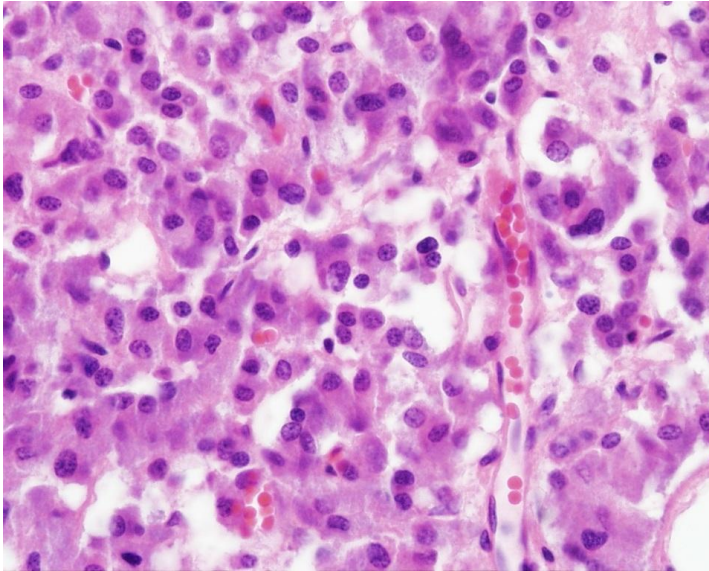

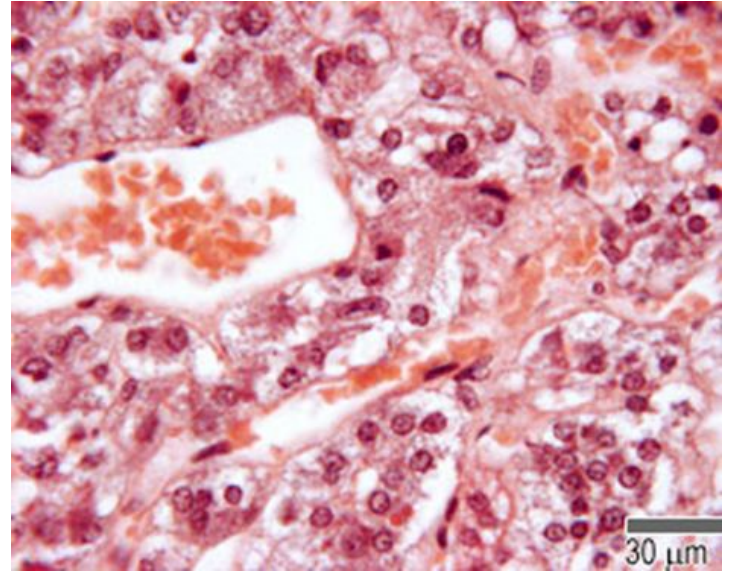

Adrenal Gland-medulla