

TESTICULAR PATHOLOGY

Sufia Husain.

Pathology Department

KSU, Riyadh

March 2018

Reference: Robbins & Cotran Pathology and Rubin's Pathology

Lecture outline

At the end of this lecture, the student should be able to:

- A. Have a working knowledge of the normal histology of the testis and epididymis.
- B. Know the predisposing factors and pathology of epididymitis.

Epididymitis and orchitis

- ▣ Non specific Epididymitis and orchitis
 - ▣ Granulomatous/Autoimmune Orchitis
 - ▣ Gonorrhoea
 - ▣ Tuberculosis
- C. Be familiar with the basic classification and pathology of testicular tumors.

Testicular tumors

- ▣ seminoma
- ▣ yolk sac tumor
- ▣ embryonal carcinoma
- ▣ Teratoma
- ▣ choriocarcinoma.

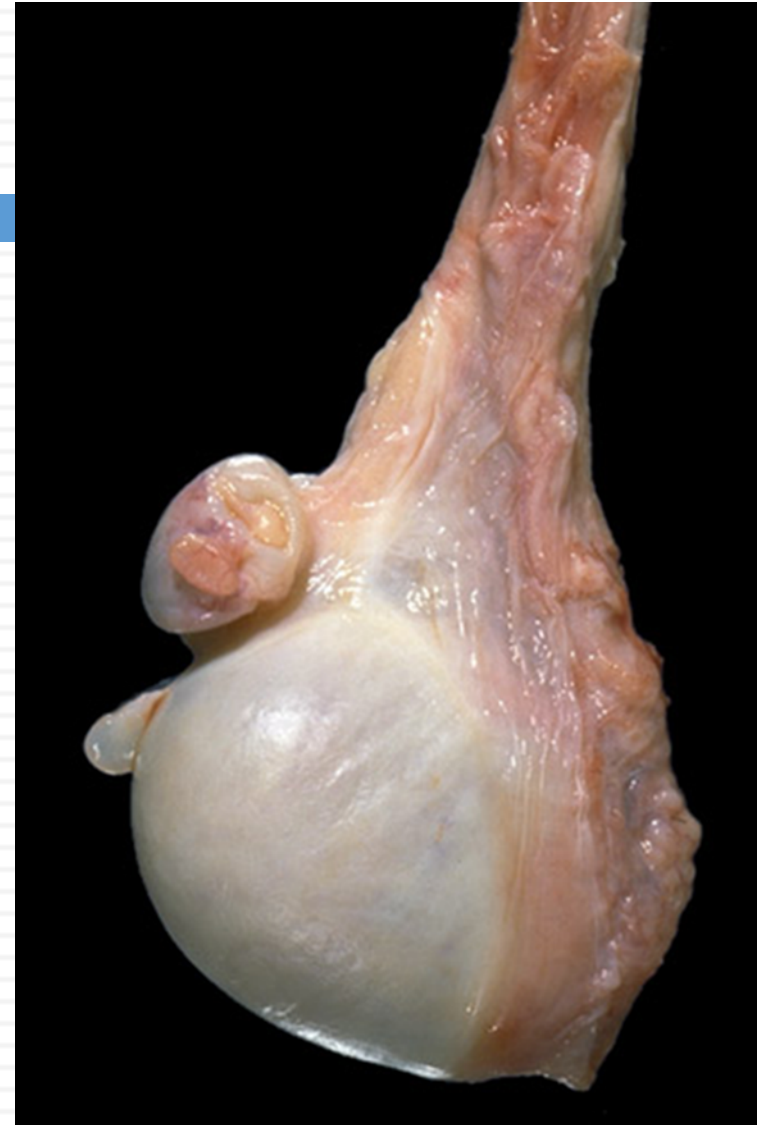

Normal

Testis, epididymis, and vas (ductus) deferens



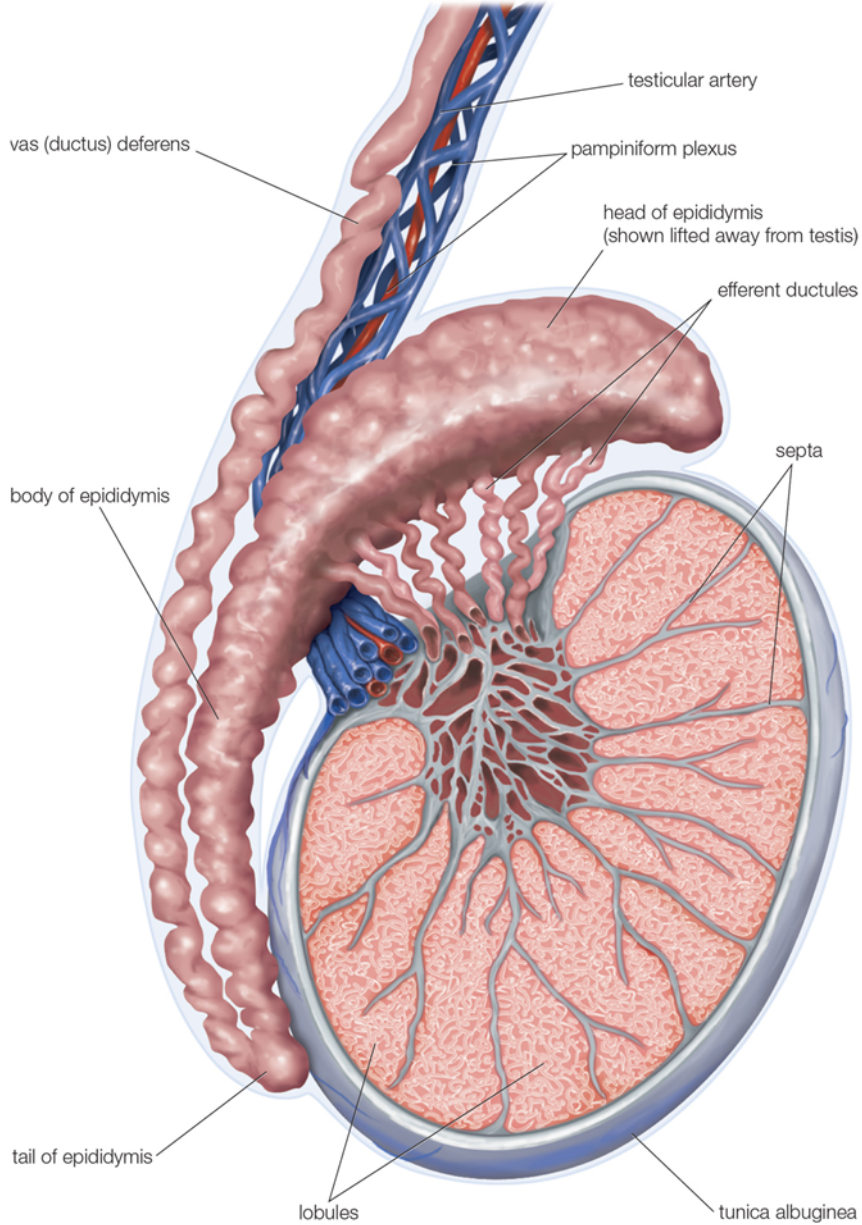

Testis H&E



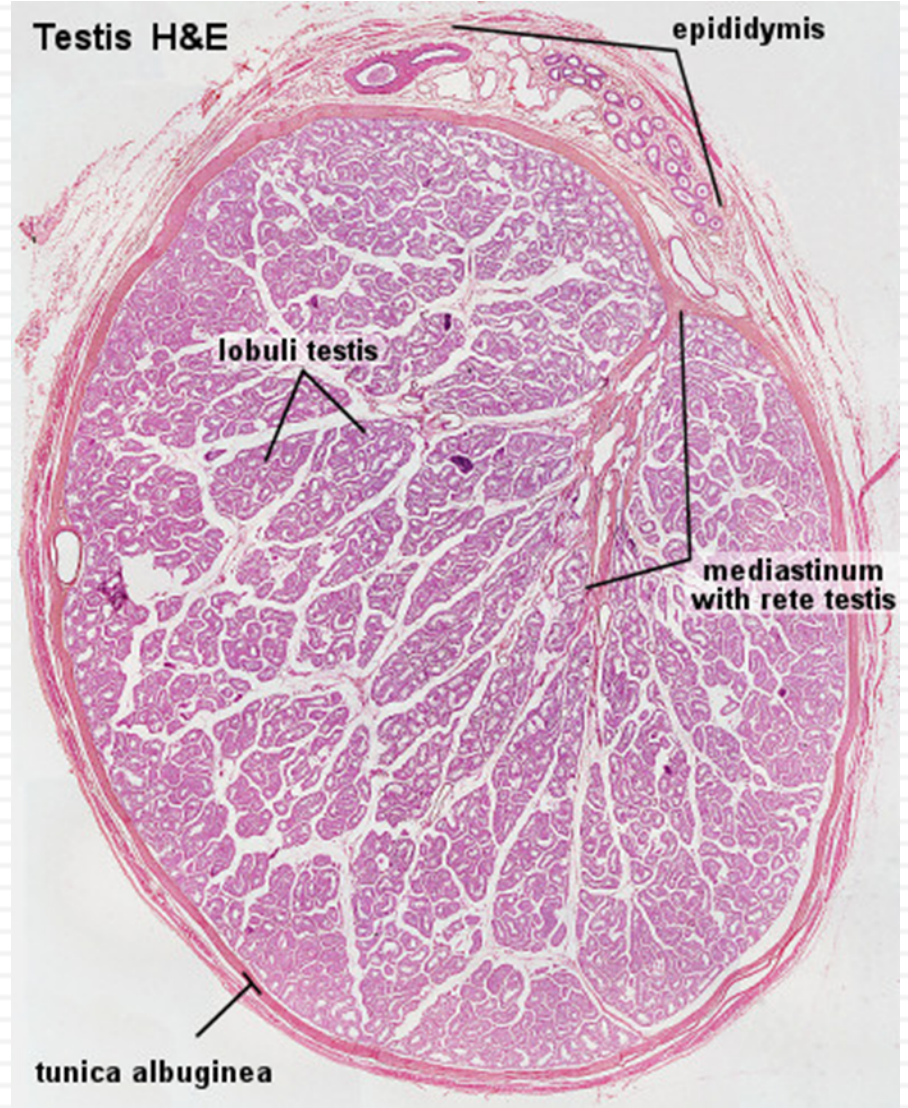

<http://www.lab.anhb.uwa.edu.au/mb140/corepages/malerepro/malerepro.htm>



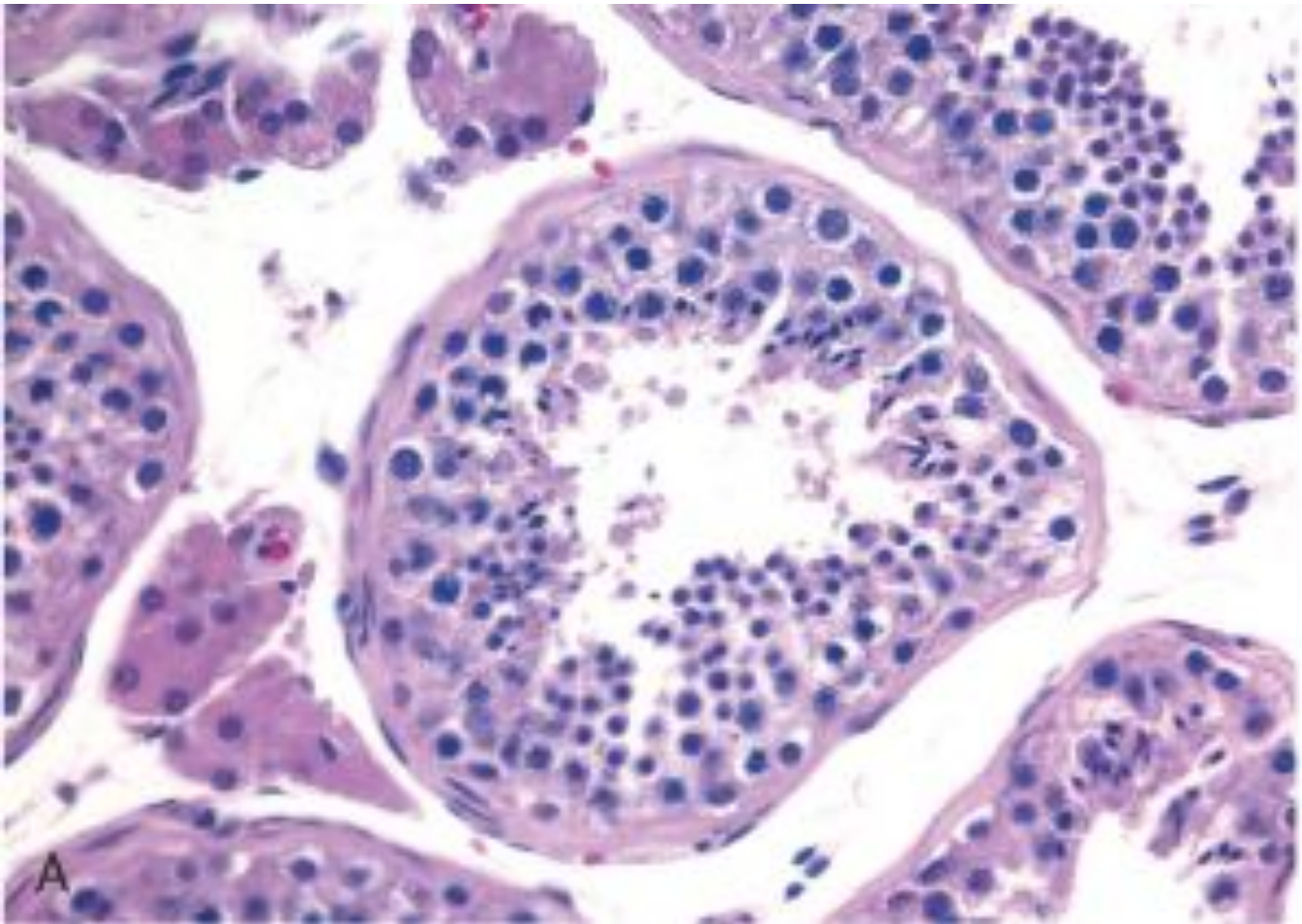

Taken from Robin and Cotran pathological basis of disease 2010 by Saunders,

Testicular diseases



Epididymitis and orchitis:

- Epididymitis: inflammation of epididymis
- Orchitis: inflammation of testis
- Inflammatory conditions are generally more common in the epididymis than in the testis.
- However, some infections, notably syphilis, may begin in the testis with secondary involvement of the epididymis

Inflammation: epididymitis and orchitis

1. Non specific epididymitis and orchitis:

- are commonly related to infections in the urinary tract (cystitis, urethritis and genitoprostatitis).
- infections reach the epididymis/testis through the vas deference or the lymphatics of the spermatic cord.
- Causative organisms vary with age;
 - Children: it is uncommon. Usually associated with a congenital genitourinary abnormality and infection with Gram –ve rods.
 - In men younger than 35 years: Chlamydia trachomatis and Neisseria are common causative organisms.
 - In men older than 35 Y: E.Coli and Pseudomonas.
- Microscopic findings:
 - congestion, edema and infiltration by neutrophils, macrophages and lymphocytes.
 - initially involves the interstitium but later involves seminiferous tubules
 - may progress to frank abscess.
 - Heals by fibrous scarring.
 - Leydig cells are not usually destroyed.

Inflammation: epididymitis and orchitis

2. Granulomatous (autoimmune) epididymitis & orchitis:

- middle-aged men present with unilateral testicular mass.
- mimic testicular tumor.
- microscopy: granulomatous inflammation with plasma cells and lymphocytes.
- autoimmune basis is suspected.
- May be in response to disintegrated sperm, post-infectious, due to trauma or sarcoidosis.

3. Gonorrhea:

- Gonococcal infection can spread from urethra to prostate, seminal vesicles and then to epididymis and testis leading to suppurative orchitis and even abscess.

4. Tuberculosis:

- Begins in the epididymis and spreads to the testis.
- There is associated tuberculous prostatitis and seminal vesiculitis
- Microscopy: Caseating Granulomas

Testicular Tumors

Testicular Tumors

- Testicular tumors are the most important cause of firm, painless enlargement of testis.
- Peak incidence between the ages of 20 and 34 years.



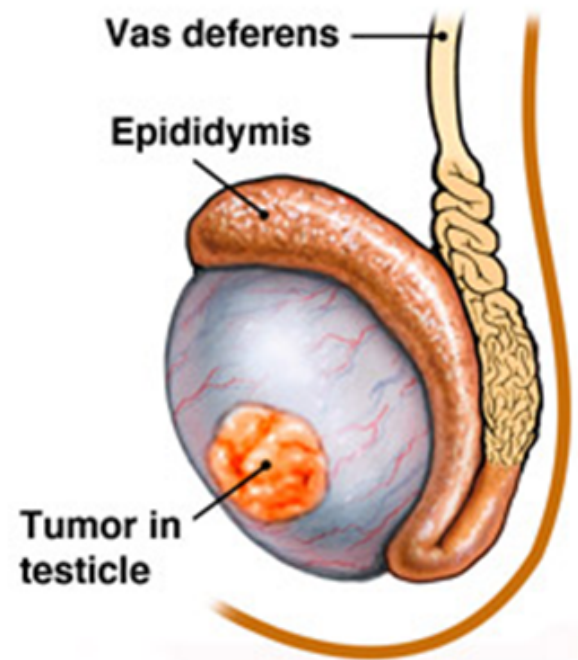

Classification of testicular tumors

Testicular tumors are divided into germ cell tumors and sex cord stromal tumors:

1) GERM CELL TUMORS (95% of testicular tumors)

A. Tumors with One Histologic Pattern (pure form)

■ Seminomatous germ cell tumors:

- Seminoma
- Spermatocytic seminoma

■ Non-Seminomatous germ cell tumors (NSGCT):

- Embryonal carcinoma
- Yolk sac (endodermal Sinus) tumor
- Choriocarcinoma
- Teratoma: they can be mature, immature or with malignant transformation

B. Tumors with more than one Histologic Pattern: mixed germ cell tumor (mixed form)

2) SEX CORD STROMAL TUMORS.

- Leydig cell tumor
- Sertoli cell tumor

- In adults, 95% of testicular tumors are germ cell tumors, and all are malignant.
- Sertoli or Leydig cells (sex cord/stromal tumors) are uncommon and are usually benign.

GERM CELL TUMORS (GCT)

- Between 15-30 years of age, these are the most common tumor in men.
- Most of germ cell tumors are highly aggressive cancers, capable of extensive dissemination
- Good news is that with current therapy most of them can be cured.
- Germ cell tumors may have
 - a single tumor type component
 - or as is 60% of cases a mixture of tumor types e.g. mixtures of seminomatous and non-seminomatous components.
- Most GCTs originate from precursor lesions called intratubular germ cell neoplasia (it is like carcinoma-in-situ)

GERM CELL TUMORS (GCT)

Predisposing factors:

- ❑ Cryptorchidism: there is a 3 to 5 fold increase in the risk of cancer in the undescended testis and in the contralateral descended testis. About 10% cases of testicular cancer have cryptorchidism.
- ❑ Testicular dysgenesis
- ❑ Genetic factors
- ❑ Strong family predisposition. Brothers, fathers and sons of testicular cancer patients are at risk.
- ❑ There is a high risk of developing cancer in one testis if the contralateral testis has cancer.
- ❑ Testicular tumors are more common in whites than in blacks.

Seminoma

- Is the most common type of testicular tumors.
- It is also the most common type of testicular GCT (50%)
- Almost never occur in infants
- Peak incidence in the 30ies
- An identical tumor occurs in the ovary (called dysgerminoma).
- Classic seminoma is highly sensitive to radiation therapy, and the overall 5-year survival is 90 to 95%.
- Gross morphology
 - ▣ Bulky masses, sometimes very large
 - ▣ Homogenous ,gray-white, lobulated cut surface
 - ▣ No necrosis or hemorrhage

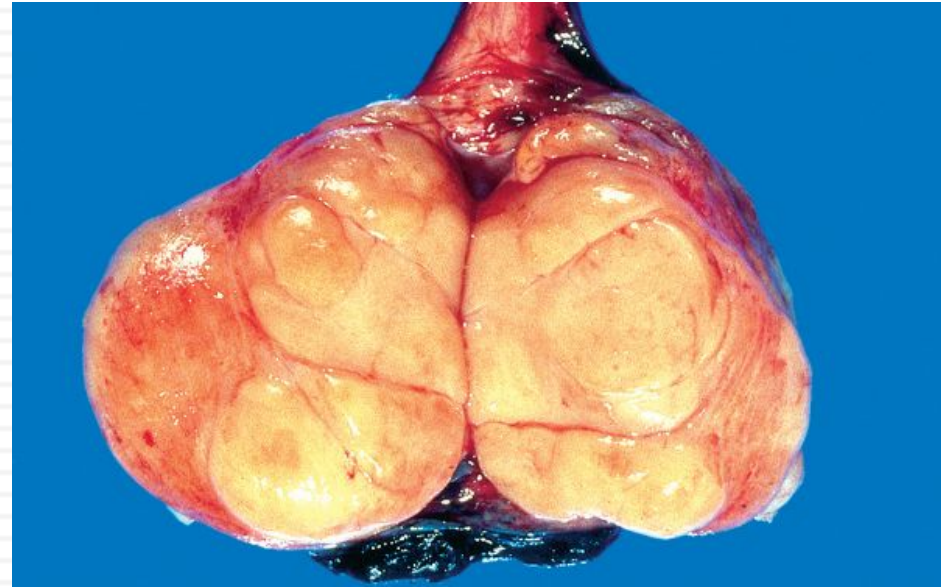

Taken from Robin and Cotran pathological basis of disease, 2010 Saunders

Seminoma

Microscopic morphology

- sheets of uniform cells divided into lobules by delicate fibrous septa containing lymphocytes.
- Cells are large and round with large nucleus and prominent nucleoli
- Cytoplasm of tumor cell has glycogen
- Positive for PLAP, OCT4 stain and c-kit (CD117).



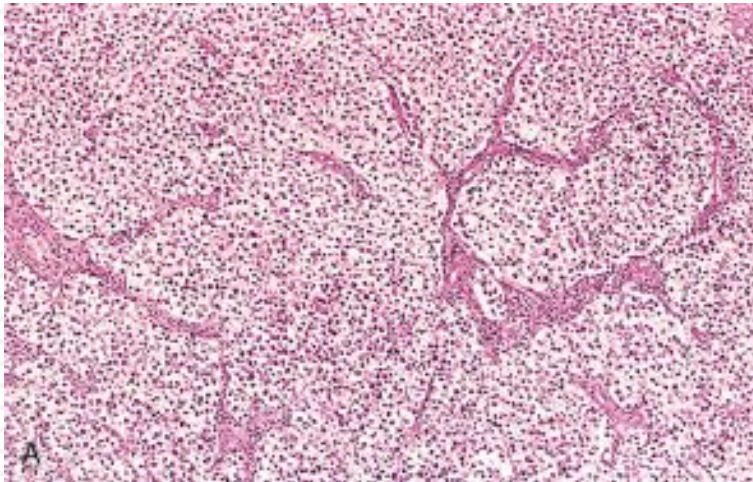

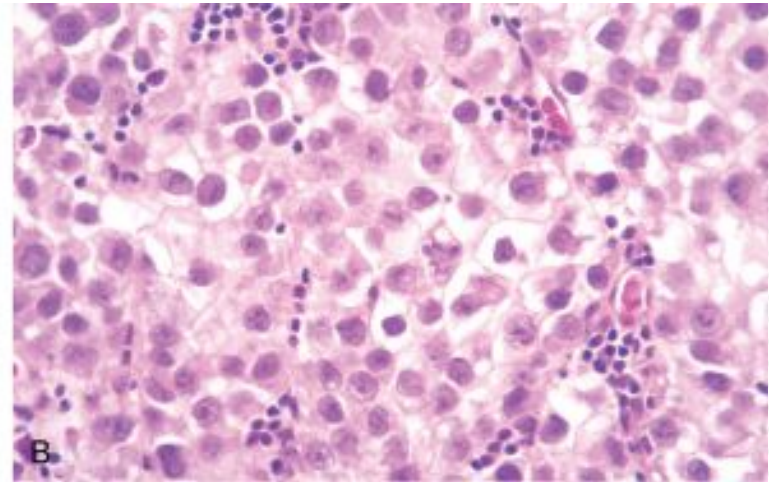

Taken from Robin and Cotran pathological basis of disease, 2010 Saunders

Spermatocytic Seminoma



- Uncommon: 1-2 % of testicular GCTs
- Over age 65
- Slow growing tumor, does not metastasize
- Prognosis is excellent

Embryonal Carcinoma

- It accounts for about 15 to 35% of testicular GCTs
- 20 to 30 year age group
- More aggressive than seminomas
- metastasizes early via both lymphatic and hematogenous routes.
- Not radiosensitive, they are chemosensitive. New chemotherapeutic agents are very effective and greatly improve prognosis.
- Grossly: smaller than seminoma, poorly demarcated
- Variegated with foci of necrosis and hemorrhage
- Can be seen combined with other GCTs (in mixed GCTs)
- Tumor cells are positive for cytokeratin (CK) and CD30 stain



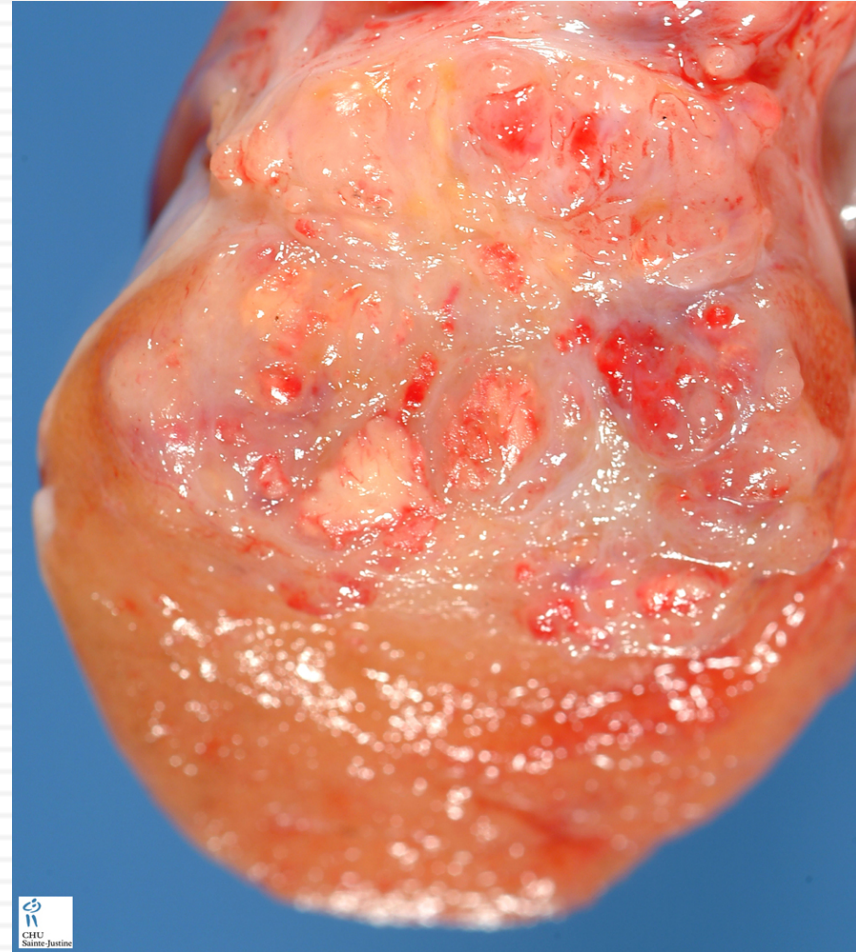

Yolk Sac Tumor

- Also called Endodermal sinus tumor
- Testicular yolk sac tumors occur in two forms:
 1. as a pure form seen in young children (pure YST of the adult testis is rare)
 2. as in combination with other NSGCTs seen in adults.
- It is the most common tumor in infant and children up to 3 years of age and it has a very good prognosis in infants and children.
- In adults it occurs as a part or component of mixed GCT (commonly mixed with embryonal carcinoma)
- Patients have elevated serum alpha fetoprotein (AFP). AFP may be used as a marker of disease progression in the patient's serum and also aid in diagnosis.
- The biologic behavior of YST is similar to that of embryonal carcinoma
- **Gross morphology:**
 - ▣ Non encapsulated, homogenous, yellow white, mucinous
- **Microscopic morphology**
 - ▣ Tumor shows structure resembling endodermal sinuses called as **Schiller-Duval bodies are characteristic.**
 - ▣ Hyaline–pink globules
 - ▣ Tumor cell are positive for alphasfetoprotein and alpha-1-antitrypsin stain.

Choriocarcinoma

- Highly malignant tumor
- Patients have elevated serum human chorionic gonadotropin (HCG)
- Small sized lesions
- Prominent hemorrhage and necrosis
- Made up of malignant trophoblastic (placental) tissue (cytotrophoblastic and syncytio-trophoblastic cells)
- Tumor cells positive for human chorionic gonadotropin (HCG) stain
- Pure choriocarcinoma of the testis is extremely rare, and the tumor is much more common as a component of mixed GCT.

Teratoma

- It is a tumor composed of various different types of cells or organ components
- Any age, infancy to adult life
- In its pure form it is common in infants and children second to yolk sac tumor (in this age group)
- In adult the pure form is rare. It occurs as part of mixed GTC



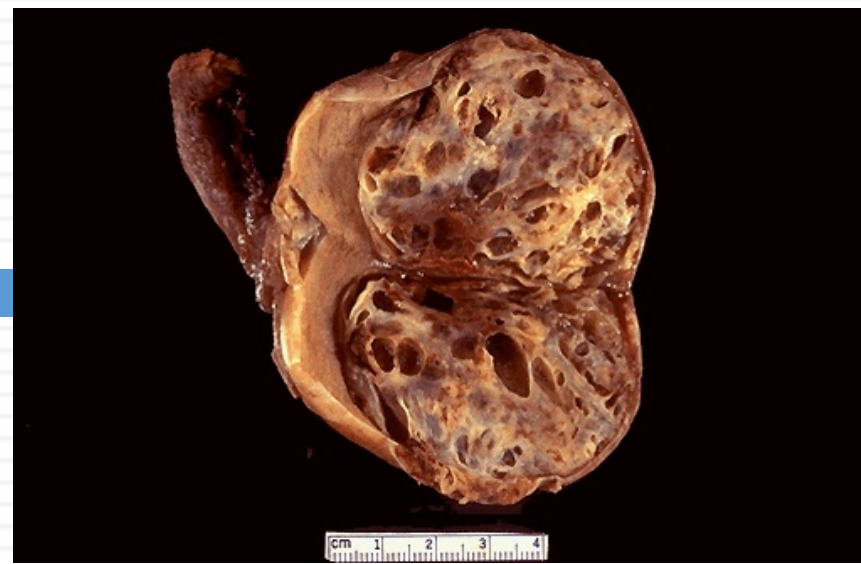

webpath.med.yale.edu



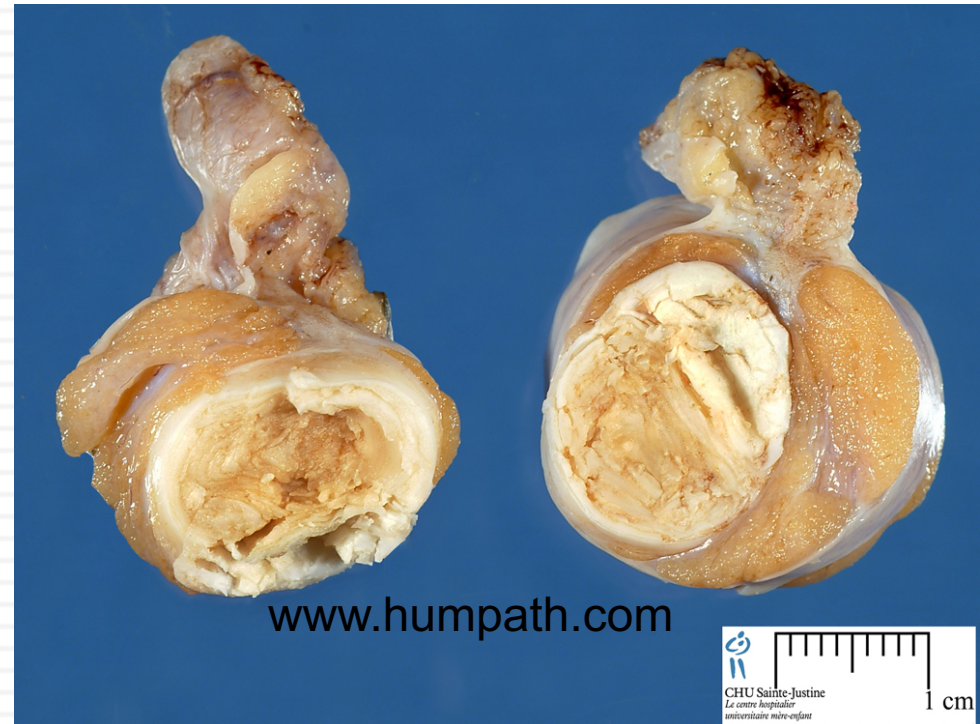

www.humpath.com

Teratoma

- Usually large 5 -10 cm
- Heterogenous appearance with solid and cystic areas. Can show bone, cartilage and teeth grossly.
- Composed of bizzarely distributed collection of different type of cells or organ structures (heterogenous)
- Any of the following cell types of various organs can be present: neural/brain, cartilage, bone, squamous epithelium, hair, glandular cells, smooth muscle, thyroid tissue, bronchial epithelium of lung, pancreatic tissue etc.
- If the cells/tissue is mature looking it is called as **mature teratoma**.
- If some of the cells/tissue component is immature it is called as **immature teratoma**.
- If any of the cells/tissue undergoes non germ cell type of malignant tranformation it is called as **teratoma with malignant transformation** (rare) e.g squamous cells develop squamous cell carcinoma or the glandular cells develop adenocarcinoma.
- Behavior of teratomas:
 - ▣ In infants and children, mature teratomas are benign and immature teratoma is considered malignant.
 - ▣ In post pubertal male, all teratomas are regarded as malignant, and capable of metastasis, regardless of whether the elements are mature or not.

Mature cartilage

Ducts/Glands

Hair follicles

Mature teratoma



Mixed GCTs

- Mixed Germ Cell Tumors are quite common.
- About half of testicular tumors are composed of a mixture of GCTs.
- The common combinations/mixtures are:
 - ▣ Teratoma + embryonal carcinoma +/- yolk sac tumor
 - ▣ Seminoma + embryonal carcinoma

Clinical features of GCTs

- Present as a painless enlarging mass in the testis. Generally any solid testicular mass should be considered neoplastic.
- Germ cell tumors secrete hormones and enzymes that can be detected in blood (HCG, AFP, and lactate dehydrogenase)
- Biopsy of a testicular tumor is associated with a risk of tumor spillage therefore it is not recommended.
- The standard management of solid testicular tumors is radical orchiectomy
- GCTs can spread by direct extension to the epididymis, spermatic cord, or scrotal sac
- Lymphatic spread is common. Retroperitoneal and para-aortic nodes are first to be involved
- Hematogenous spread to Lung, liver, Brain, and bones.
- Seminomatous tumors are radiosensitive.
- Non-seminomatous tumors are chemosensitive and respond very well to chemotherapy.

Prognosis



- More than 95% of patients with seminoma can be cured
- 90% of patients with non-seminomatous tumors can achieve complete remission with aggressive chemotherapy, and most can be cured
- The rare pure choriocarcinoma is the most aggressive non-seminomatous tumor. Pure choriocarcinoma has a poor prognosis

Difference between seminoma and non-seminomatous germ cell tumors

Seminomas	Nonseminomatous Germ Cell Tumors
Seminoma	Embryonal, yolk sac, choriocarcinoma, teratoma
Radiosensitive	Not radiosensitive
Chemosensitive	Chemosensitive
Late metastasis	Early metastases to retroperitoneal lymph nodes
Excellent prognosis	More aggressive