

The image features a light beige background with a central text element. On the left side, there is a thick black L-shaped bracket that starts at the top and extends downwards. On the right side, there is another thick black L-shaped bracket that starts at the top and extends downwards. The text 'BENIGN BREAST DISEASES' is centered between these two brackets.

BENIGN BREAST DISEASES

Objectives

- A. Know the ways that benign breast conditions can present clinically .
- B. Know the common inflammatory conditions of breast (mastitis and abscesses).
- C. Understand the pathology of fibrocystic changes.
- D. Know the common benign breast tumors with special emphasis on fibroadenoma and phyllodes tumor.
- E. Know the risk of subsequent breast cancer in women with diagnosed benign breast tissue.

Introduction

- The functional unit of the breast is the lobule, which is supported by a specialized intralobular stroma.
- The inner luminal epithelial cells produce milk during lactation.
- The basally located myoepithelial cells have contractile function to aid in milk ejection and also help support the basement membrane.
- The ducts are conduits for milk to reach the nipple.

- The size of the breast is determined primarily by interlobular stroma, which increases during puberty and involutes with age.

- Each normal constituent is a source of both benign and malignant lesions

Luminal cells (blue)
Myoepithelial cells (black)
Intralobular stroma (green)
Interlobular stroma (red)

Nipple



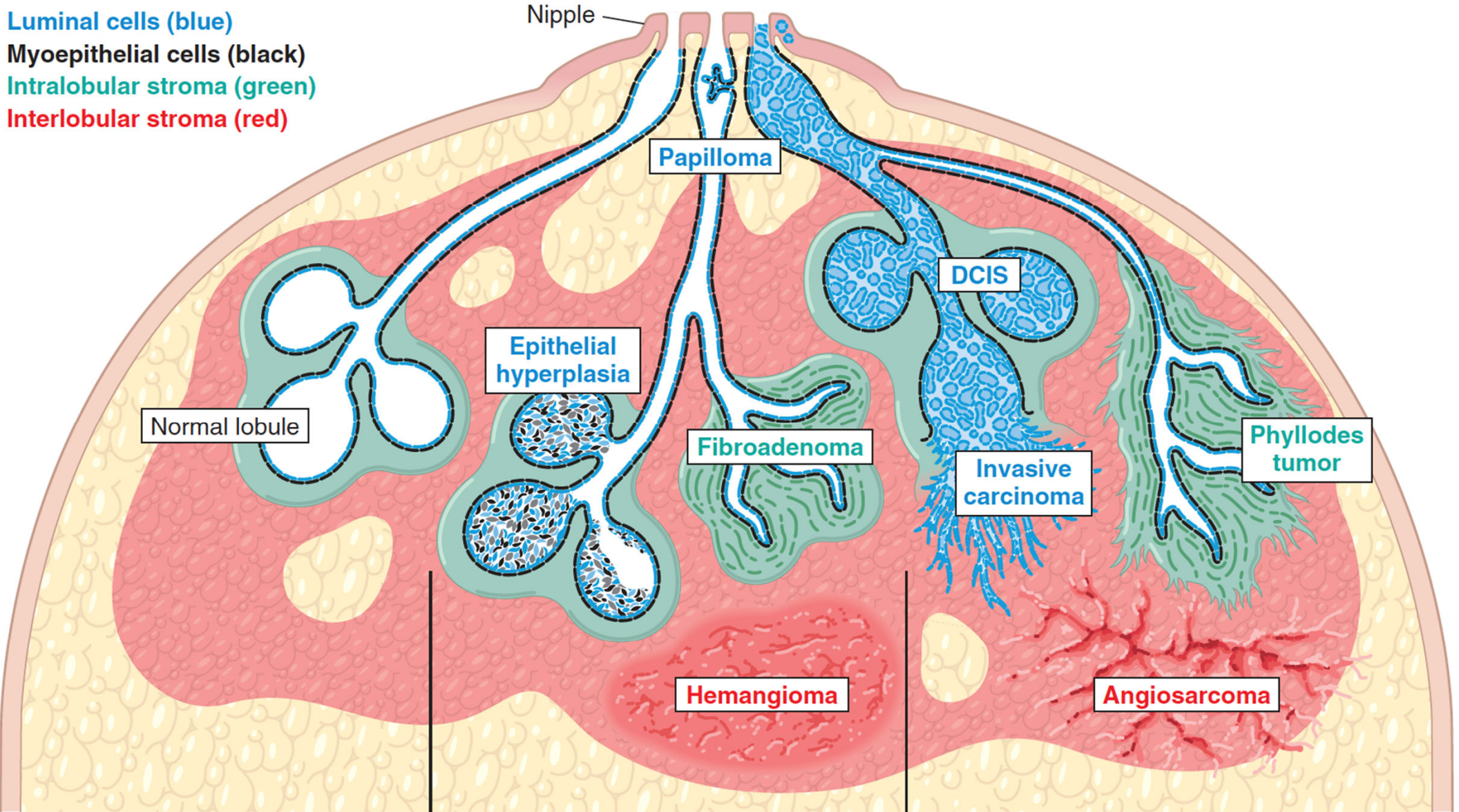

Papilloma

DCIS

Epithelial hyperplasia

Normal lobule

Fibroadenoma

Invasive carcinoma

Phyllodes tumor

Hemangioma

Angiosarcoma

NORMAL

BENIGN

MALIGNANT

Clinical Presentation of Breast Diseases

- Pain (mastalgia):
 - *It is the most common breast symptom. May be cyclical (with menses) or noncyclical. Diffuse cyclical pain has no pathologic significance. Non-cyclical pain can be caused by ruptured cysts or areas of prior injury or infection, or no specific cause. Although the great majority of painful masses are benign, about 10% of breast cancers present with pain.*
- Palpable mass
- Nipple discharge:
 - *Milky discharge: not associated with malignancy.*
 - *Bloody or serous discharges: commonly associated with benign lesions but can rarely be due to a malignancy.*

Clinical Presentation of Breast Diseases



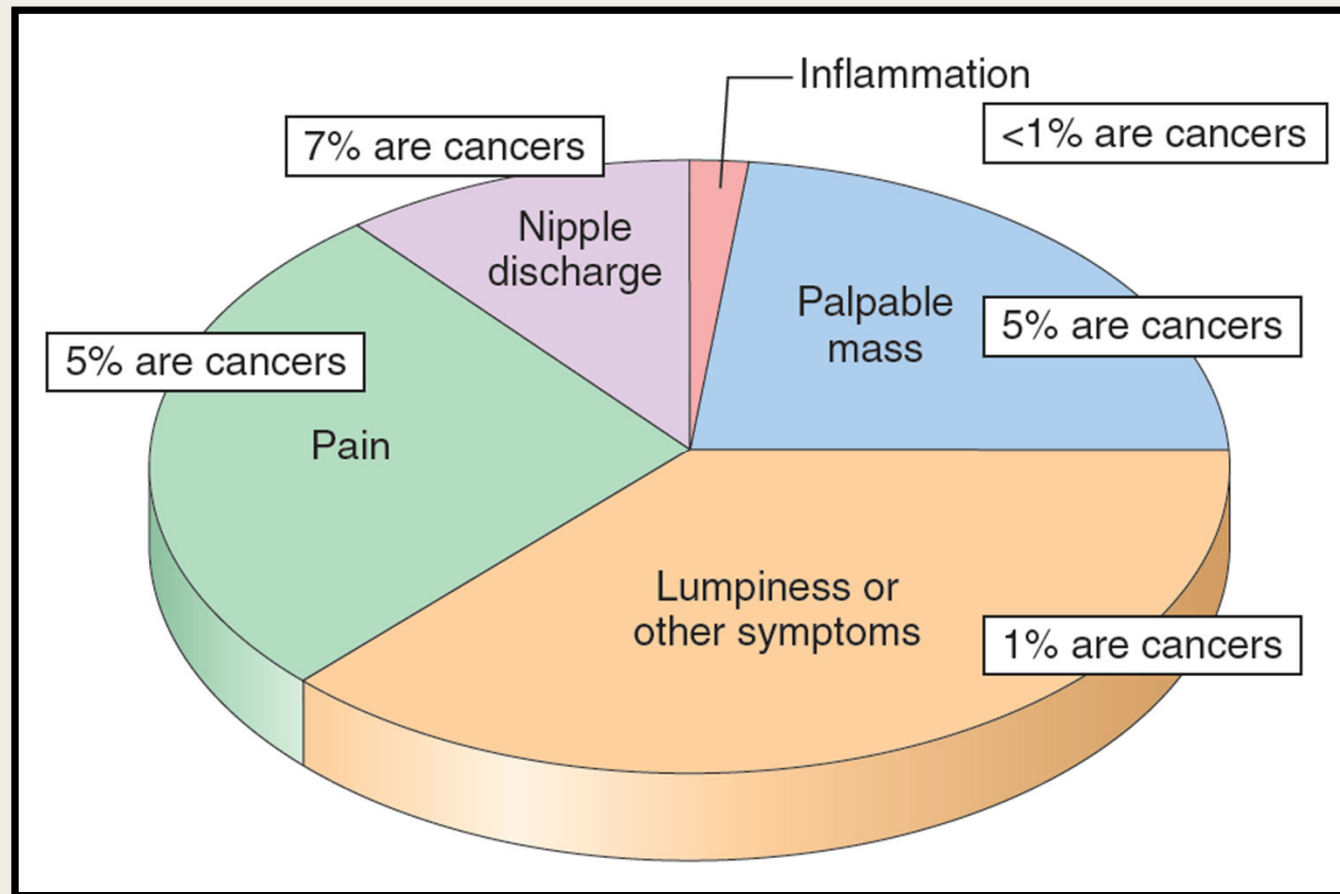

Mammographic Screening

- Mammographic screening was introduced in the 1980s as a means to detect small, non-palpable, asymptomatic breast carcinomas.
- The principal mammographic findings of breast carcinoma are densities/masses and calcifications:
 - **Densities (mass):** Most tumors appear radiologically denser than the normal breast. Fibroadenomas and cysts can also present as densities.
 - **Calcifications:** Calcium gets deposited in secretions, necrotic debris, or hyalinized stroma. It can be seen in benign and malignant conditions
 - Calcifications in malignancy are usually small, irregular, numerous, and clustered.
 - Mammographic screening has increased the diagnosis of DCIS which usually present as mammographic calcifications
- It is recommended to start mammographic screening at the age of 40 years.

Benign Breast Lesions

■ Inflammatory lesions

- *Acute mastitis: Staphylococcus aureus infection is the most common organism.*
- *Periductal mastitis*
- *Mammary duct ectasia → dilated ducts disease*
- *Fat necrosis: It is usually due to a mechanical or surgical trauma.*
- *Lymphocytic mastopathy (sclerosing lymphocytic lobulitis): It is seen in diabetic women.*
- *Granulomatous mastitis: It can be idiopathic, due to sarcoidosis or TB.*

■ Benign epithelial lesions

- *Non proliferative breast changes (fibrocystic changes)*
- *Proliferative breast disease without atypia*
- *Proliferative breast disease with atypia /Atypical hyperplasia*

■ Benign stromal lesions

- *Fibroadenoma*
- *Benign phyllodes tumors*

Inflammatory Lesions

Mastitis

- **Acute mastitis:** Almost all cases of acute mastitis occur during the first month of breastfeeding. *Staphylococcus aureus* is the most common causative organism. The breast is erythematous and painful. Fever is often present.
- **Periductal mastitis:** This condition is not associated with lactation. However, there is a strong association with cigarette smoking.

Benign Epithelial Lesions

Non Proliferative Breast Changes (Fibrocystic Changes)

- It is the most common disorder of the breast.
- Age: 20 - 55 years, decreases progressively after menopause.
- The cause is not known but it is thought to be hormonal imbalances.
- It can produce palpable breast masses, mammographic densities or calcifications, or nipple discharge. It may also present with cyclical pain.
- It carries no increased risk for cancer.

Non Proliferative Breast Changes (Fibrocystic Changes)

- Three histological patterns are seen:
 - *Cysts with apocrine metaplasia: cysts are lined by benign flattened to columnar epithelium with focal apocrine metaplasia. In apocrine metaplasia the cells become large and have abundant eosinophilic cytoplasm. The cysts can rupture and cause inflammation.*
 - *Fibrosis: contribute to the palpable firmness of the breast.*
 - *Adenosis: It is defined as an increase in the number of acini per lobule (adenosis can also be seen in pregnancy).*

Cystic apocrine metaplasia



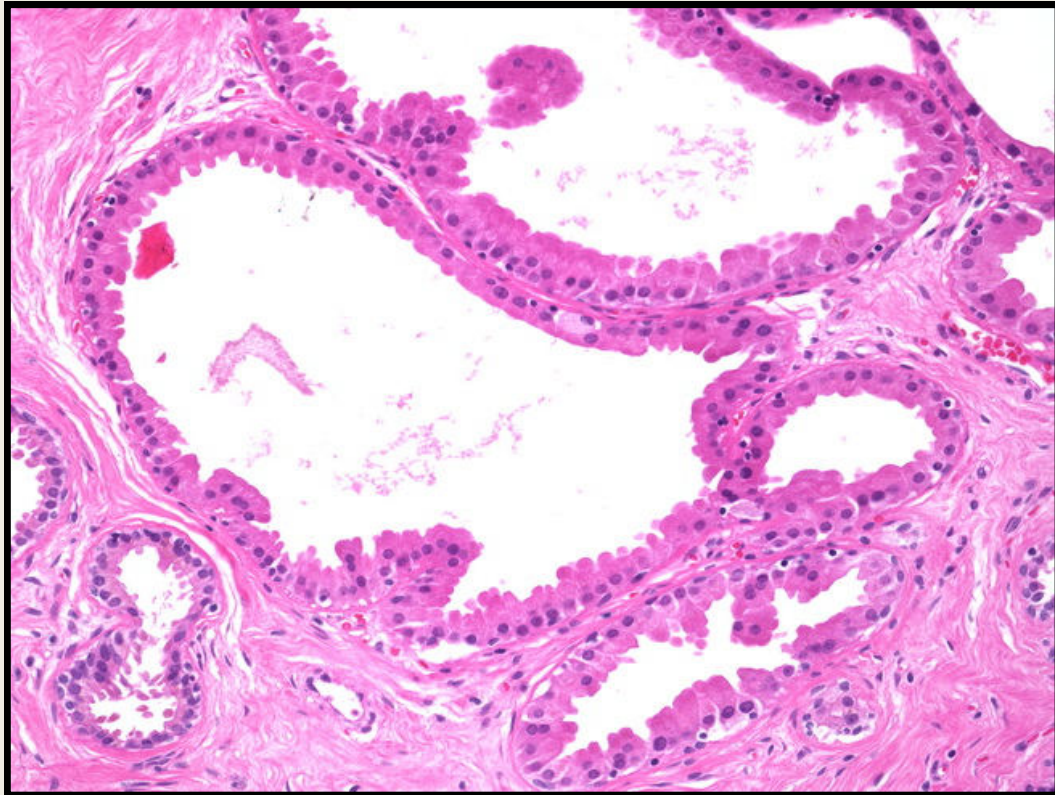

Cysts



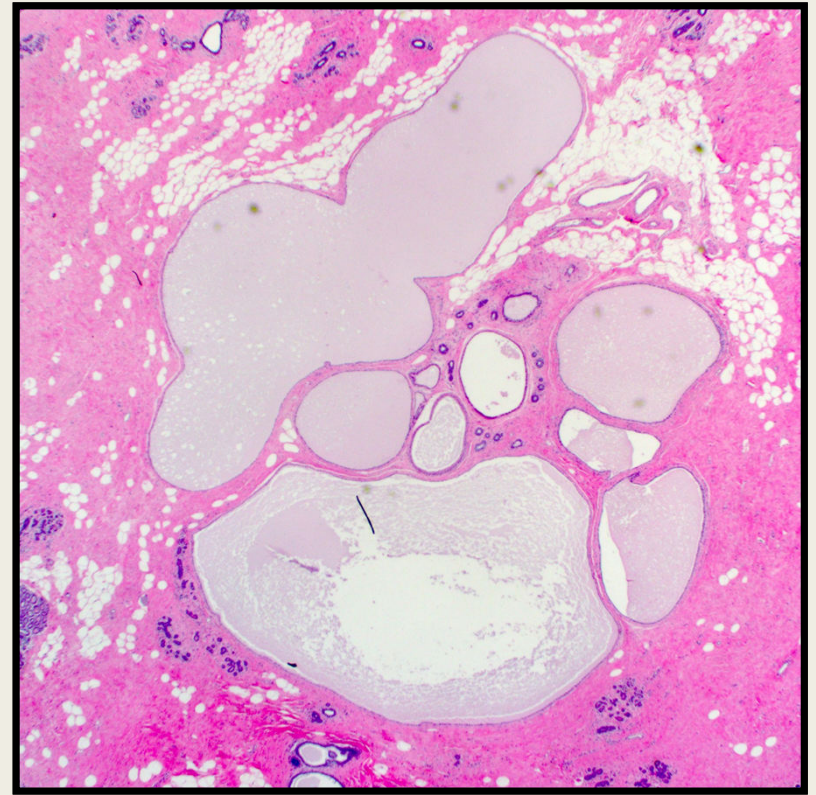

Proliferative Disease Without Atypia

- They are incidental findings and rarely form palpable masses.
- They are detected as small mammographic densities.
- Risk for cancer is *1.5 – 2 times* normal.
- The following entities are included in this category:
 - *Epithelial hyperplasia*
 - *Sclerosing adenosis*
 - *Complex sclerosing lesions/radial scar*
 - *Papillomas*
 - *Proliferative variant of fibrocystic disease.*

Epithelial Hyperplasia (usual ductal hyperplasia)

- The normal breast has a 2 layers of cells (epithelial and myoepithelial cells). Thus, epithelial hyperplasia is defined as the presence of more than 2 layers.
- Hyperplasia can range from mild, moderate and severe/florid.
- Both epithelial and myoepithelial cells proliferate.
- It can be seen in the ducts and the lobules.
- When it is seen in fibrocystic disease: it is called as proliferative type/variant of fibrocystic disease.

Normal acinus



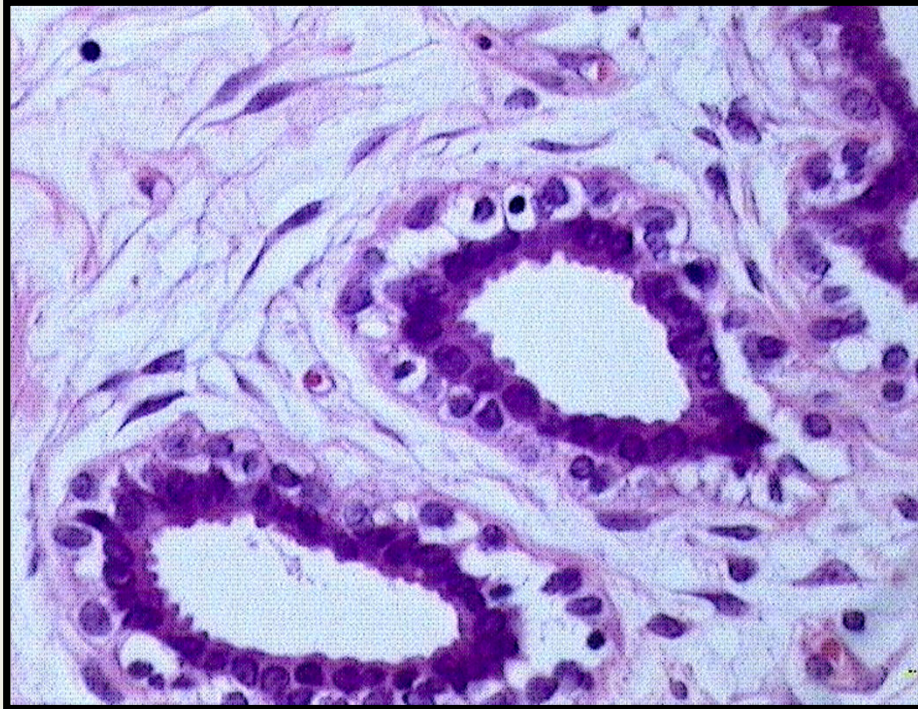

Usual ductal hyperplasia



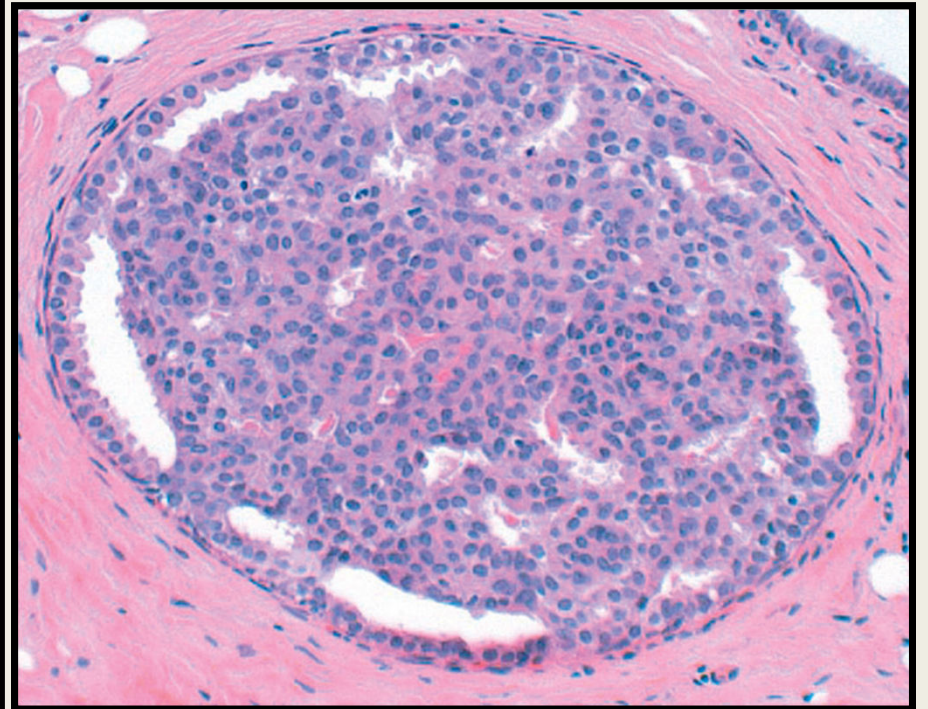

Sclectrosing Adenosis

- It is commonly seen as an incidental microscopic finding but may occasionally present as a palpable mass that is mistaken clinically for cancer.
- Calcifications are commonly seen in the lesion, so even on mammography it can mimic cancer.
- It is almost always associated with other forms of fibrocystic change.
- Microscopically: adenosis and stromal fibrosis in the lobule which leads to compression and distortion of the lobule.

Sclerosing adenosis



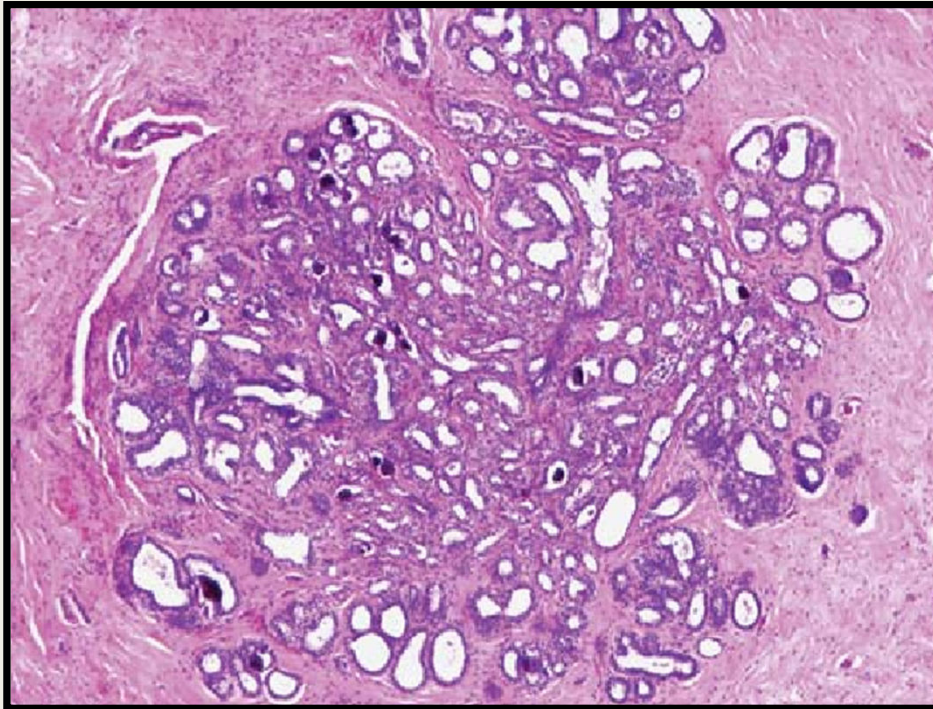

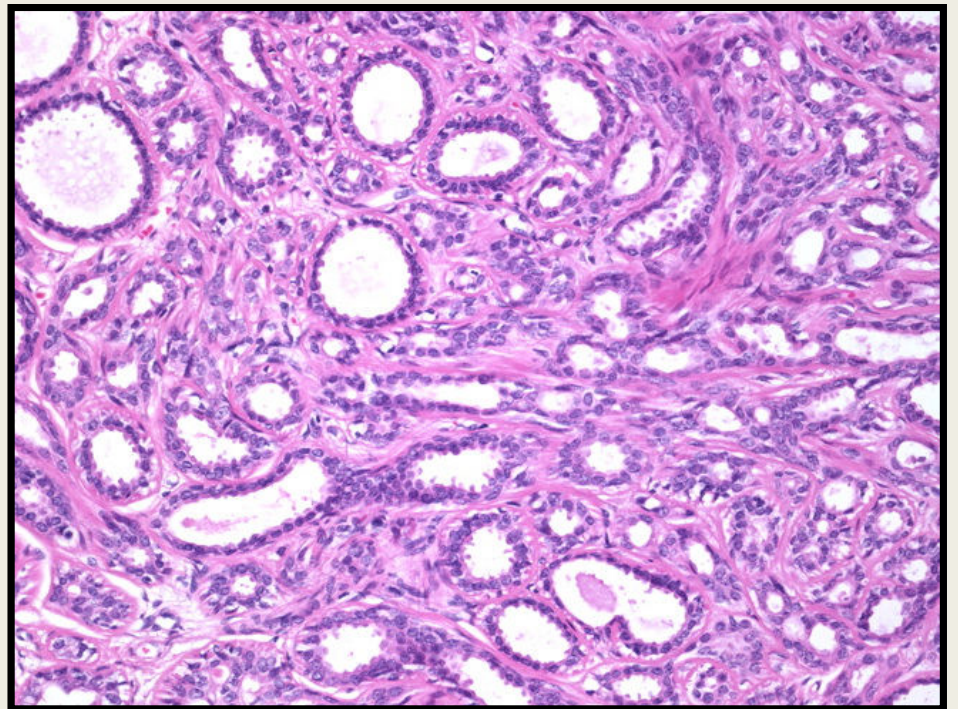

Complex Sclerosing Lesion (Radial Scar).

- Radial scars are stellate lesions characterized by a central nidus of entrapped glands in a dense fibrotic or hyalinized stroma. The nidus is surrounded by radiating arms of epithelium with varying degrees of cyst formation and hyperplasia.
- They typically present as an irregular mammographic density and closely mimic an invasive carcinoma both mammographically and clinically.
- The word "scar" refers to the morphologic appearance, and not a prior inflammation, trauma or surgery.

Radial scar (complex sclerosing lesion)



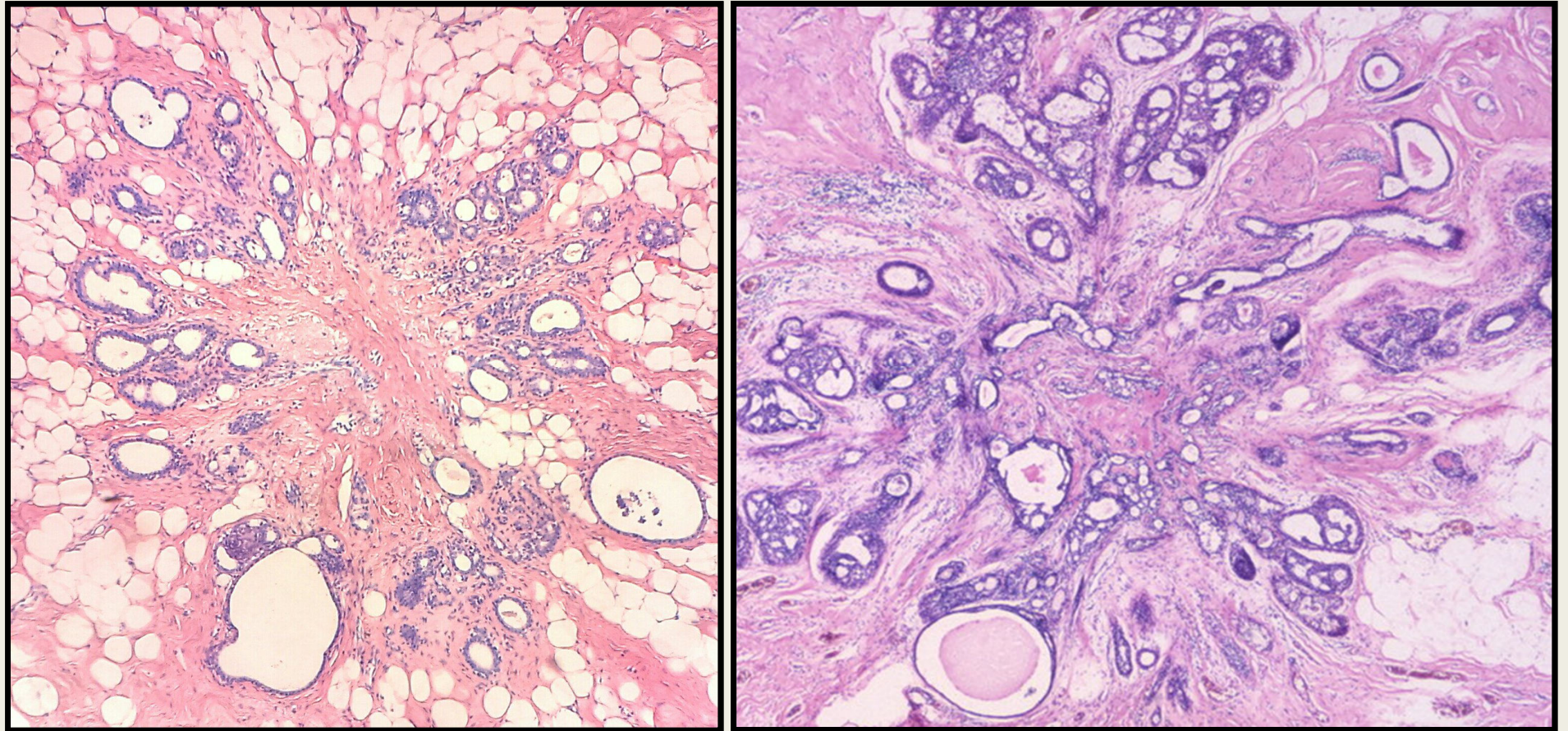

Intraductal Papillomas

- It is a papillary tumor that arises from the ductal epithelium. It is more common in the large lactiferous ducts (present in the central part of the breast at the nipple) but can also occur in the small ducts in any quadrant of the breast.
 - *Large duct papillomas (central papillomas): usually solitary and situated in the lactiferous duct at the nipple. Patients present with bloody nipple discharge and sometimes a subareolar palpable mass.*
 - *Small duct papillomas: commonly multiple and located deeper within the ductal system. Small duct papillomas have been shown to increase the risk of subsequent carcinoma.*

Intraductal papillomas



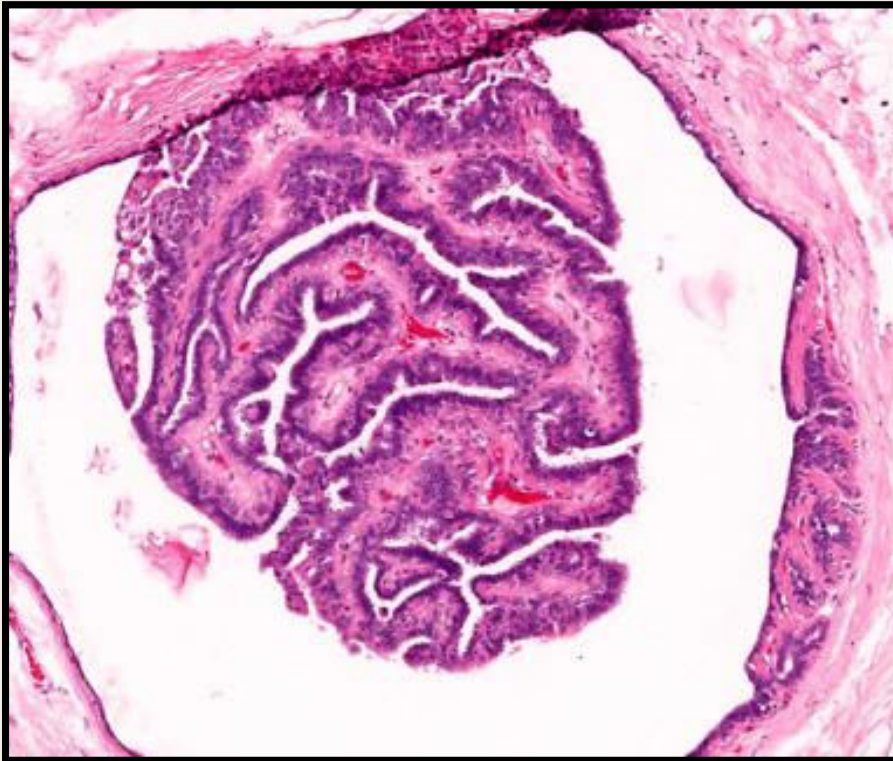

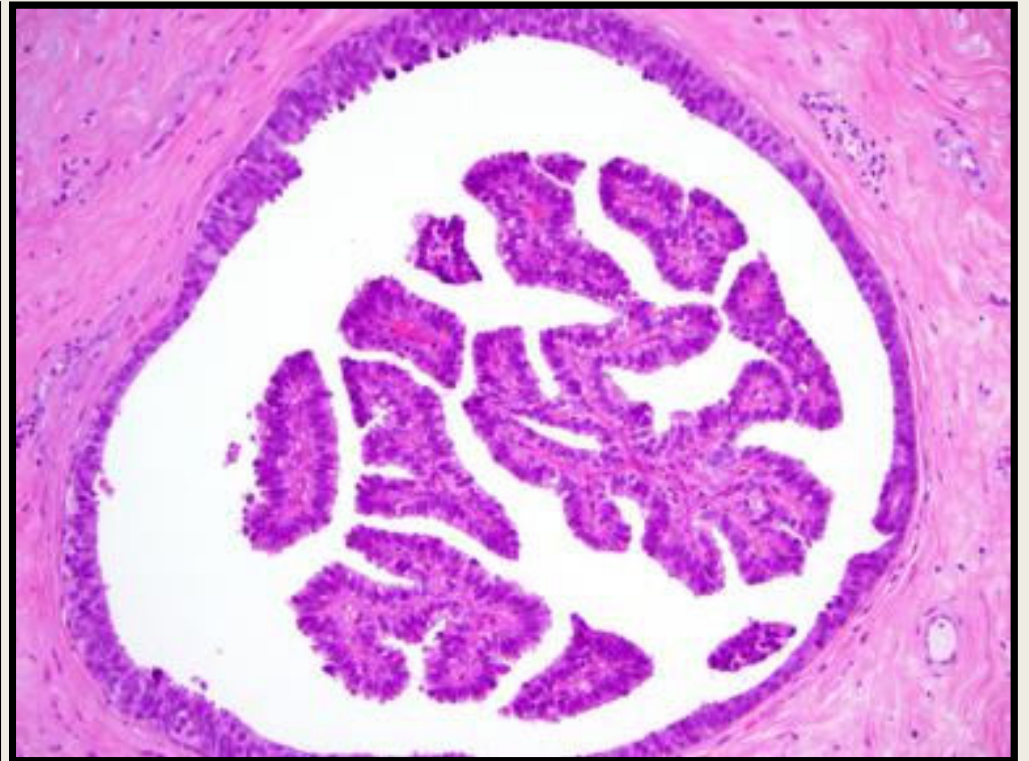

Proliferative breast disease with atypia (Atypical hyperplasia)

- Risk for cancer is 4 - 5 times normal
- Atypical hyperplasia is a cellular proliferation resembling ductal carcinoma in situ (DCIS) or lobular carcinoma in situ (LCIS) but lacking sufficient qualitative or quantitative features for a diagnosis of carcinoma in situ.
- Include two entities
 - Atypical ductal hyperplasia
 - Atypical lobular hyperplasia
- Atypical hyperplasia has some of the architectural and cytologic features of carcinoma in situ but lack the complete criteria for that diagnosis and is categorized as ductal or lobular in type

ADH



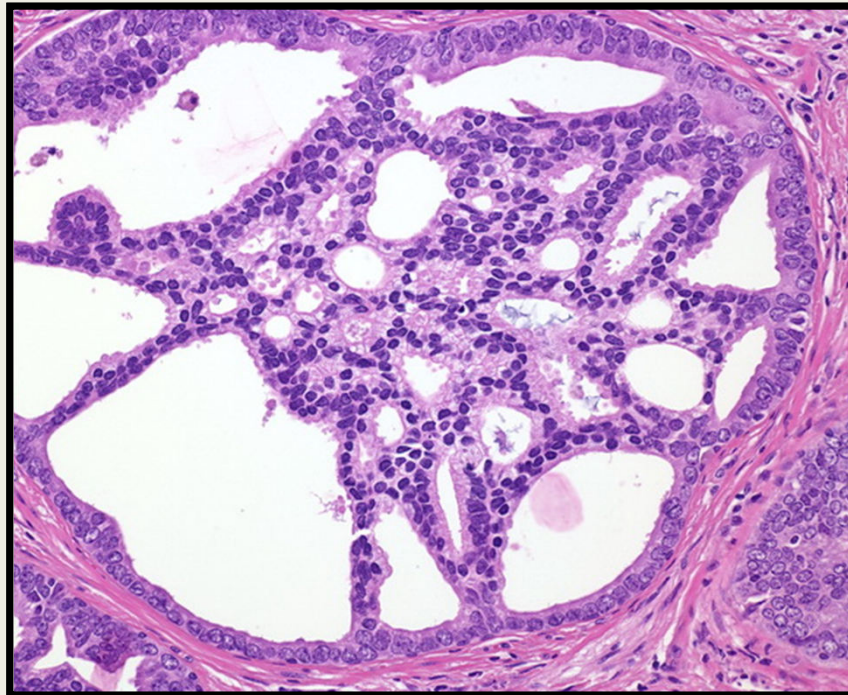

ALH



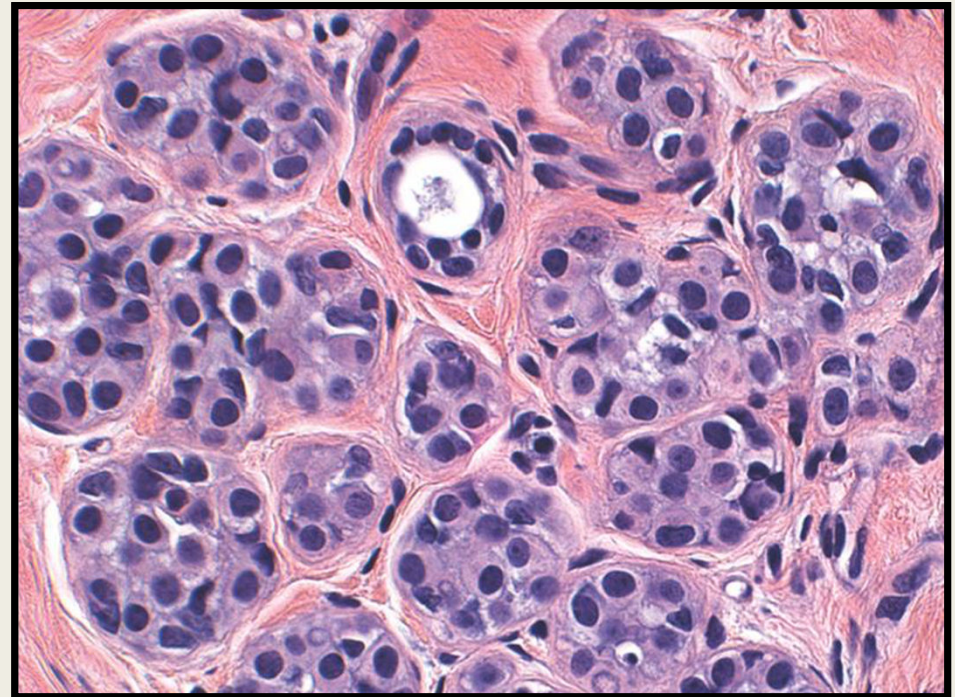

Pathologic lesion	Relative risk of development of invasive carcinoma	comments
Non-proliferative breast diseases (fibrocystic changes)	do not have an increased risk.	Fibrocystic disease
Proliferative disease without atypia	1.5 to 2 times normal	Epithelial hyperplasia Sclerosing adenosis Complex sclerosing lesions/radial scar Papillomas Proliferative fibrocystic disease.
Proliferative disease with atypia	4.0 to 5.0 times normal	ADH ALH
Carcinoma in situ	8.0 to 10.0 times normal	DCIS LCIS

Stromal Lesions

Fibroadenoma

- The most common benign tumor of the female breast.
- It is composed of benign proliferation of both epithelial and stromal elements.
- It can occur at any age, most common before the age of 30 years.
- Clinical presentation: firm, mobile lump (“breast mouse”).
- It may increase in size during pregnancy. It may stop growing and regress after menopause.
- The tumor is usually solitary but may be multiple and involve both breasts.
- The tumor is completely benign and they are almost never malignant.
- Treatment: lumpectomy (only the lump is removed)

Fibroadenoma

- Grossly: spherical nodules, sharply demarcated and circumscribed from the surrounding breast tissue and freely movable so it can be shelled out. The size varies between 1 cm to 10 cm in diameter. The cut surface is pearl-white and whorled.



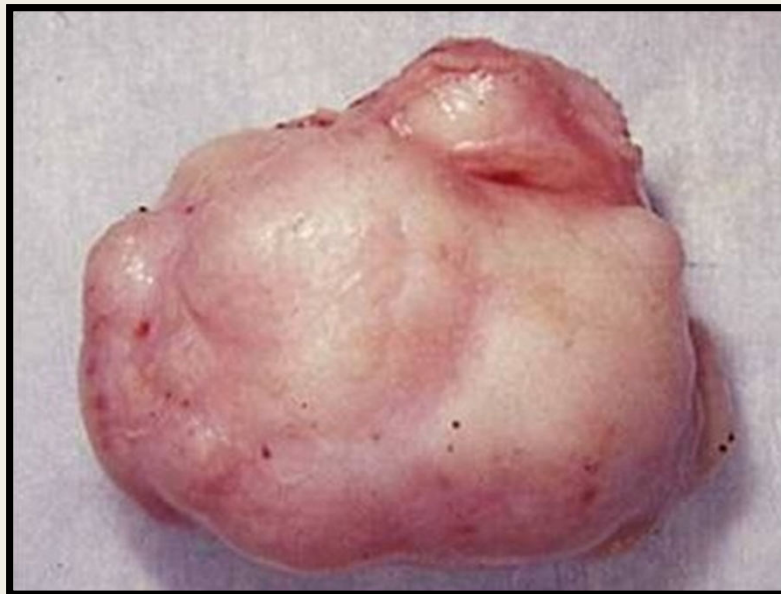

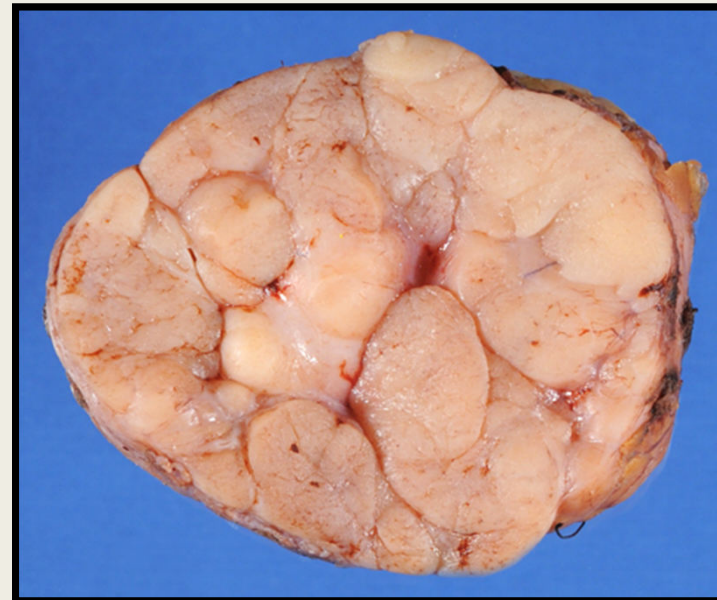

Fibroadenoma

- Histology: tumor is composed of a mixture of ducts and fibrous connective tissue.
- The lesion consists of a proliferation of intralobular stroma surrounding and often pushing and distorting the associated epithelium. The border is sharply delimited.

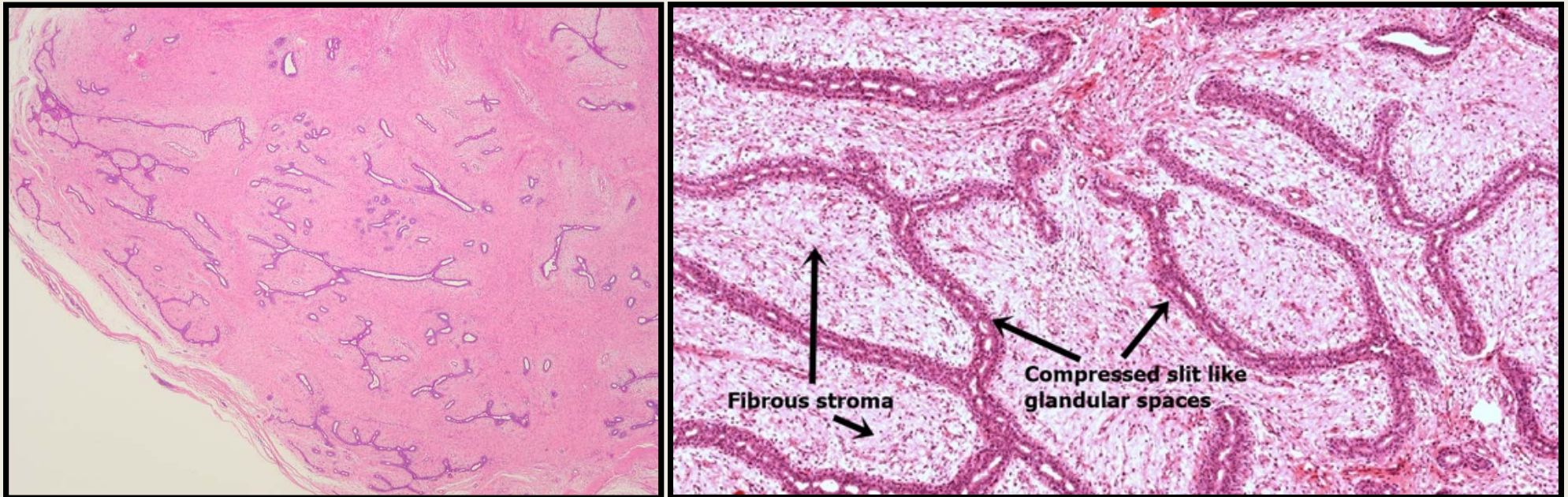

Phyllodes Tumors

- Phyllodes tumors can occur at any age, but most present in the 40s and 50s, that is 10 to 20 years later than the average presentation of a fibroadenoma.
- These tumors are much less common than fibroadenomas.
- Most present as large palpable masses (usually 3 to 4 cm in diameter).
- Phyllodes tumors are classified as:
 - *Benign phyllodes tumors: most (75%) phyllodes tumors are benign.*
 - *Low-grade phyllodes tumors: they tend to recur locally and rarely metastasize.*
 - *High-grade phyllodes tumors: they are uncommon and they behave aggressively with frequent local recurrences and can have distant metastases to lung, bone and brain. They have better a prognosis than invasive ductal carcinoma.*

Benign Phyllodes Tumor

- Benign phyllodes tumors are fibro-epithelial tumors that have a leaf-like pattern and a cellular stroma.



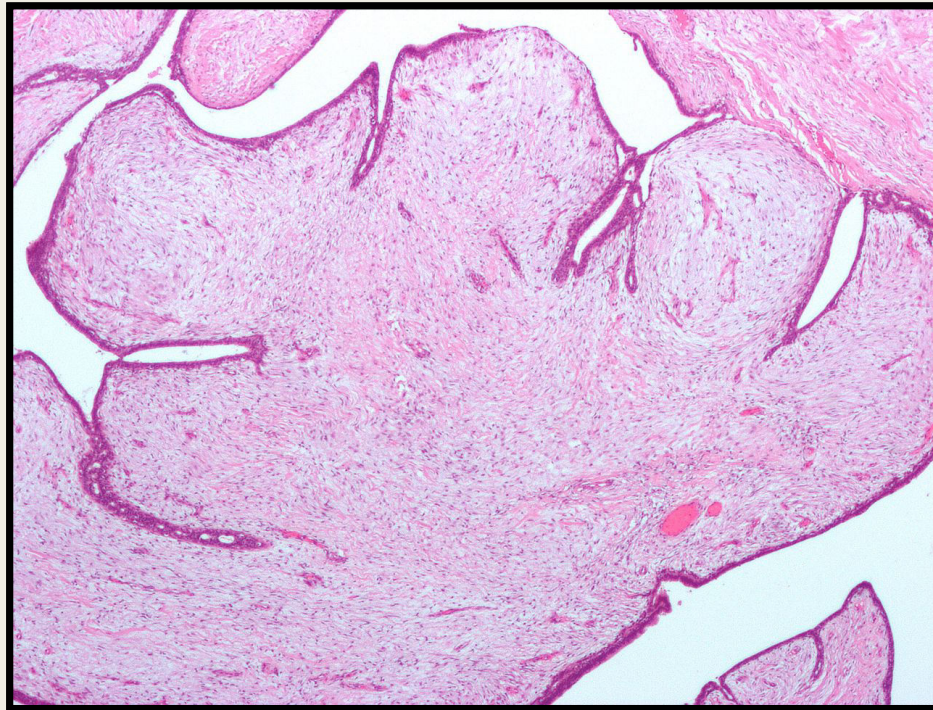

References

Kumar V, Abbas AK, Aster JC. Robbins Basic Pathology. 10th ed. Elsevier; 2018. Philadelphia, PA.



END OF LECTURE

Thank You