Female Reproductive System

Practical Pictures

Cortex and medulla of the Ovary



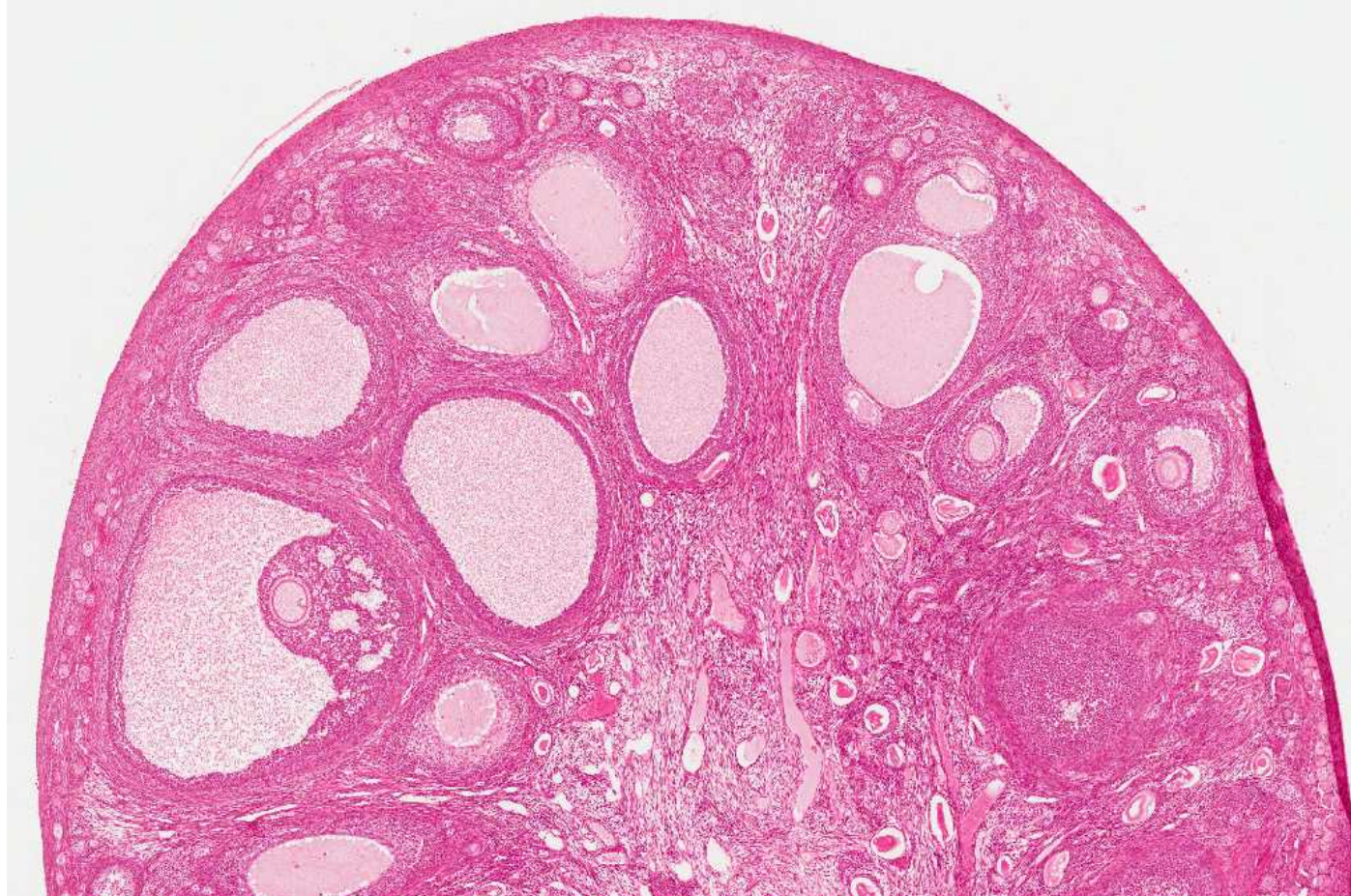

Cortex of the Ovary



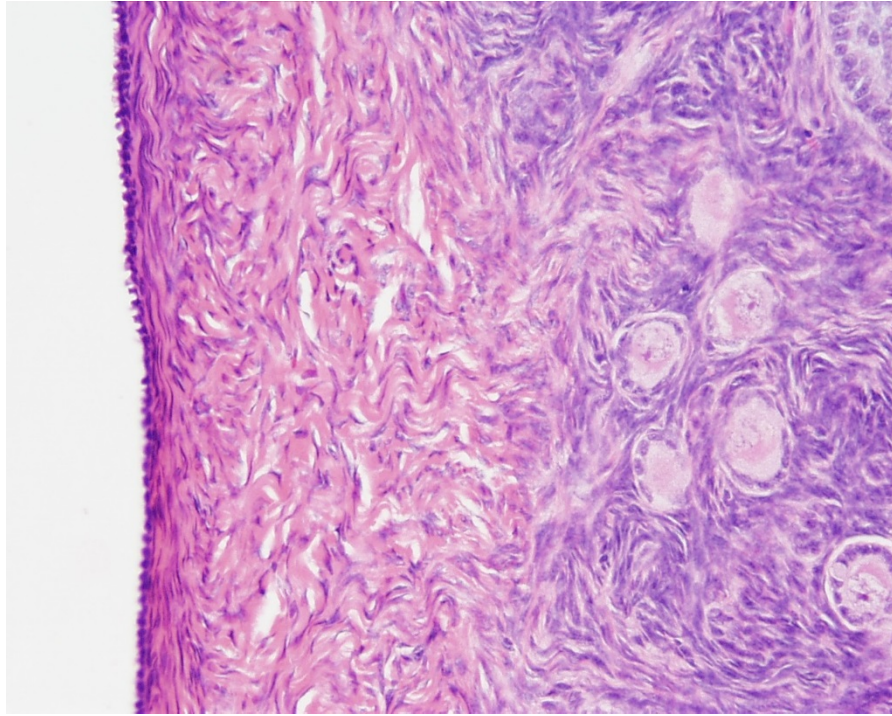

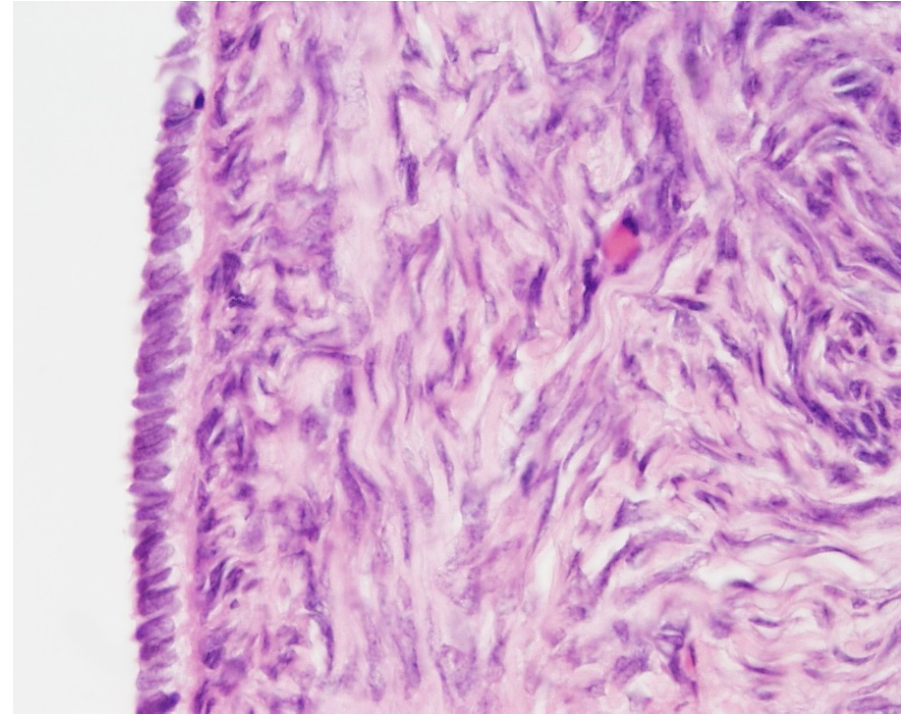

Cortex of the Ovary-primary follicles.



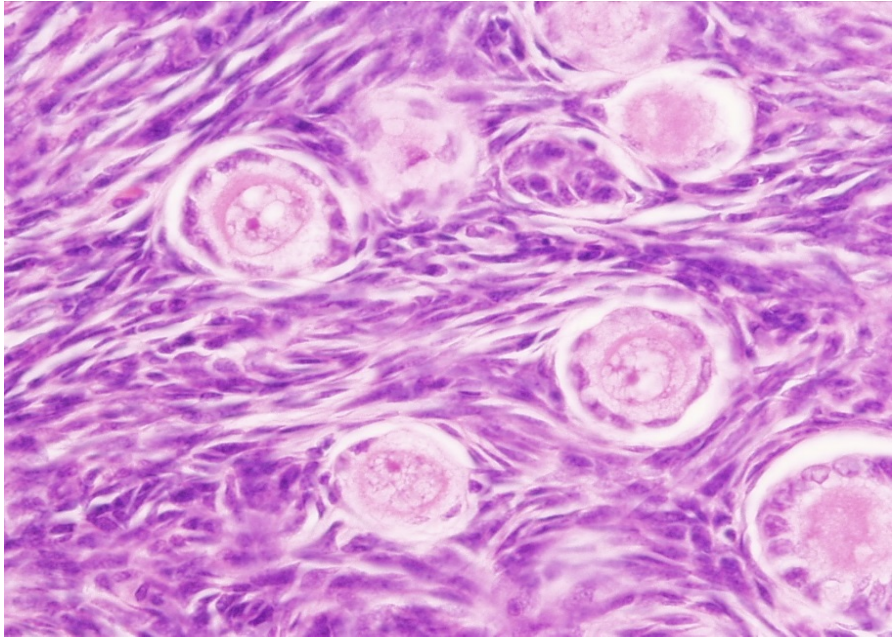

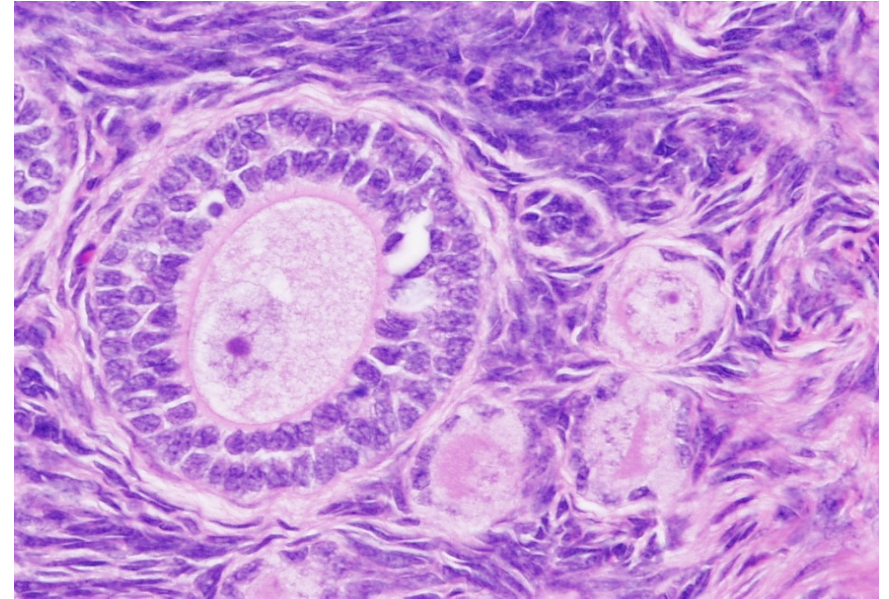

Mature follicle



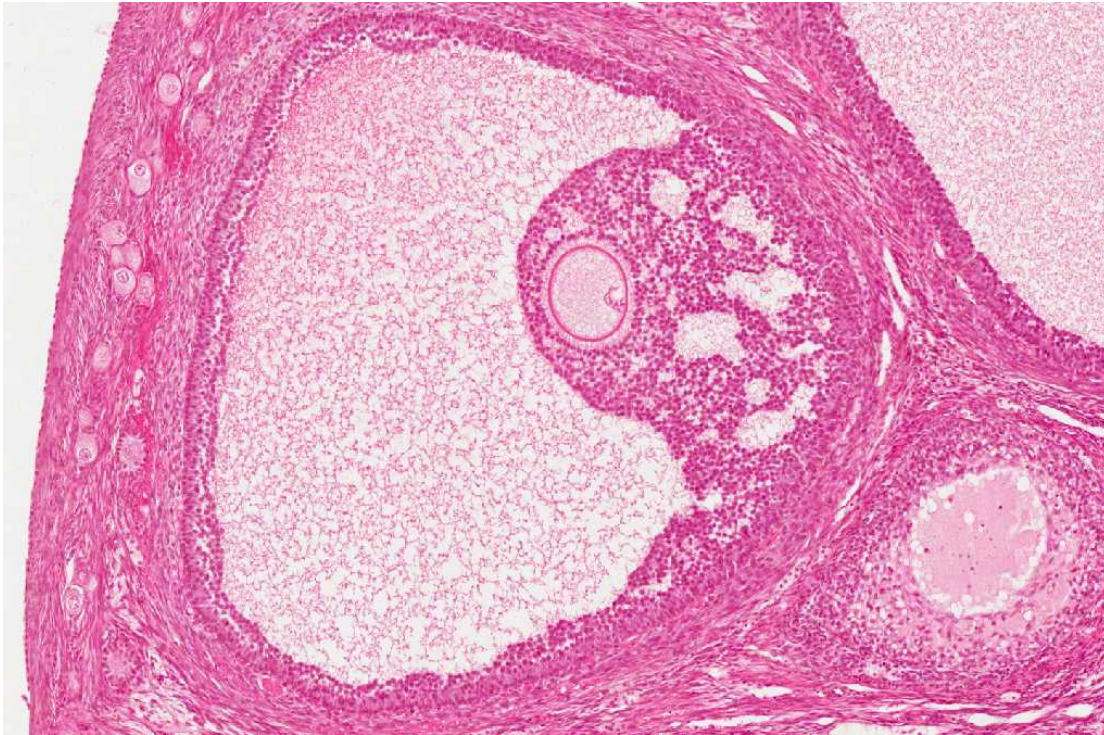

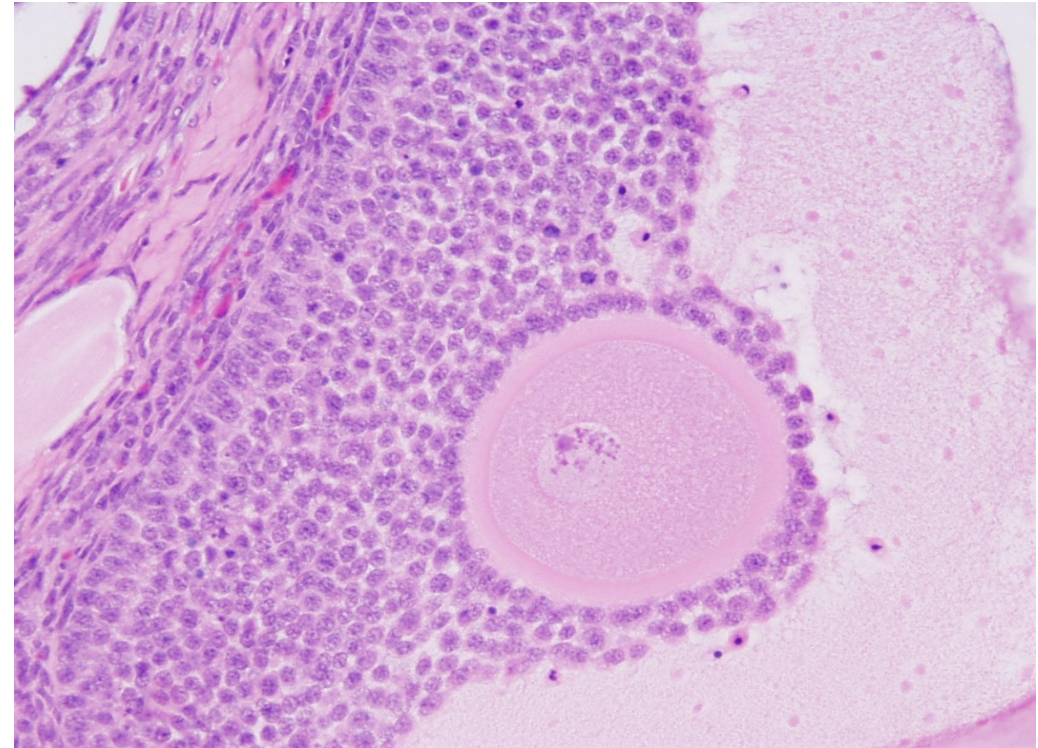

Corpus albicans



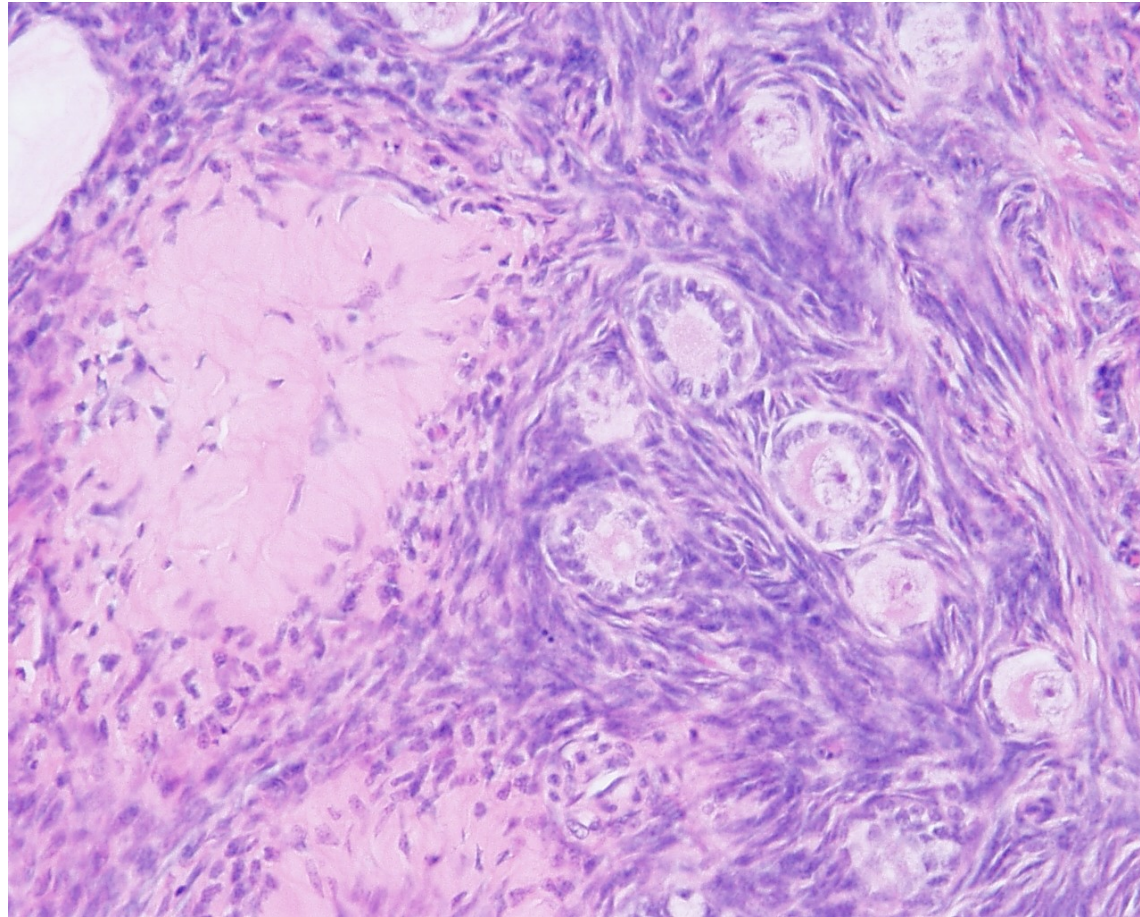

Fallopian Tube



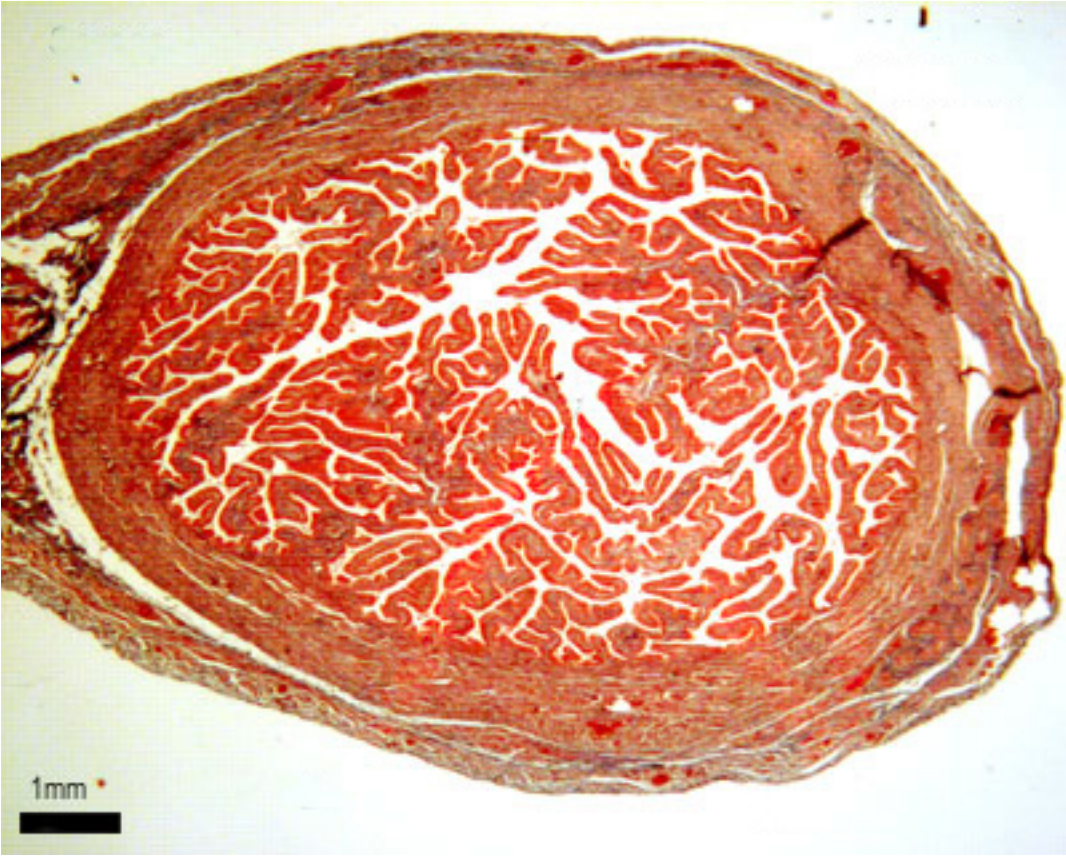

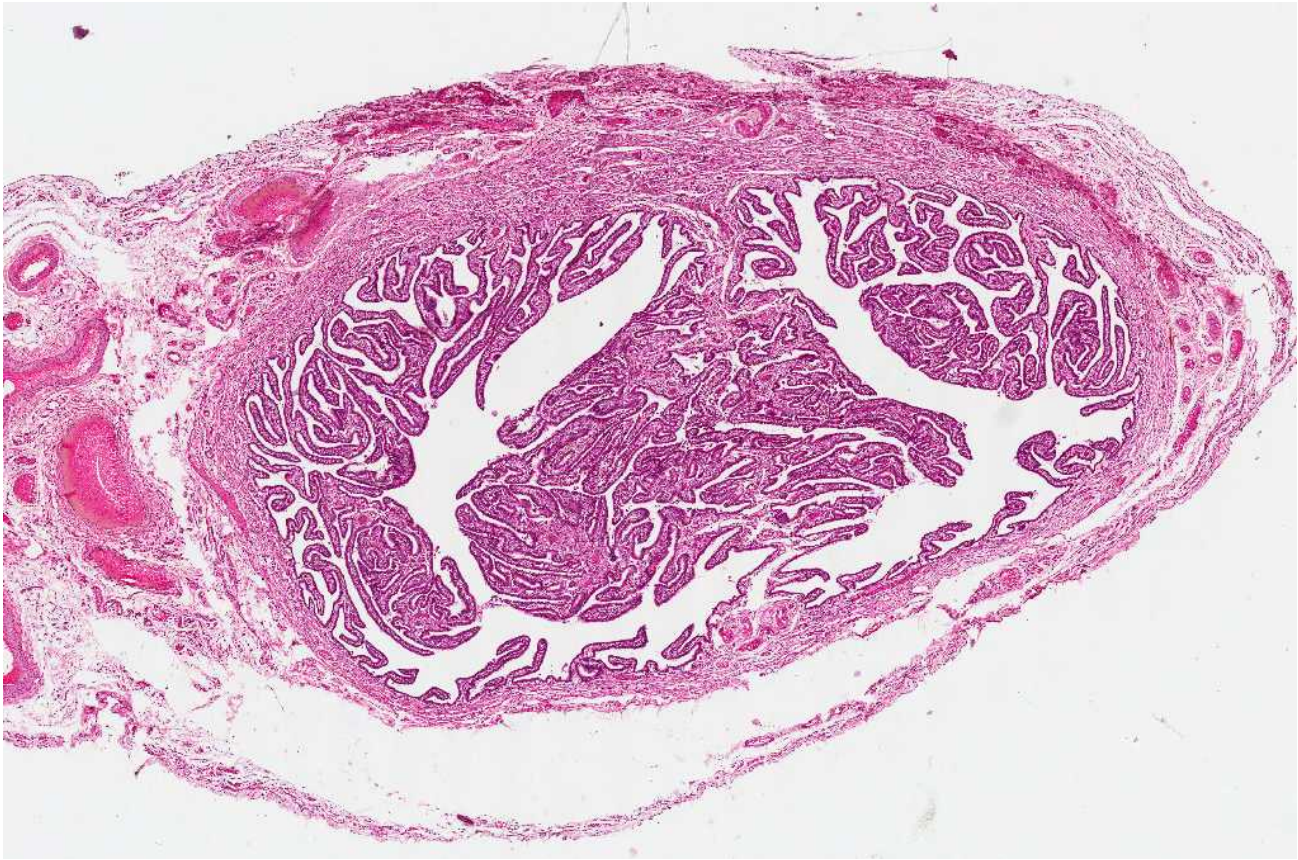

Fallopian Tube



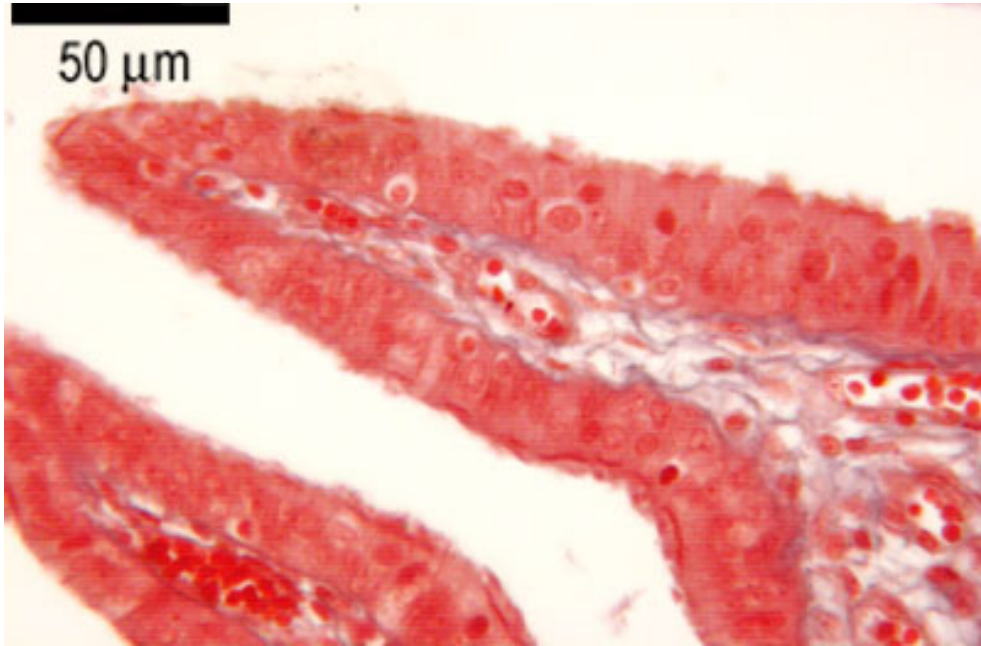

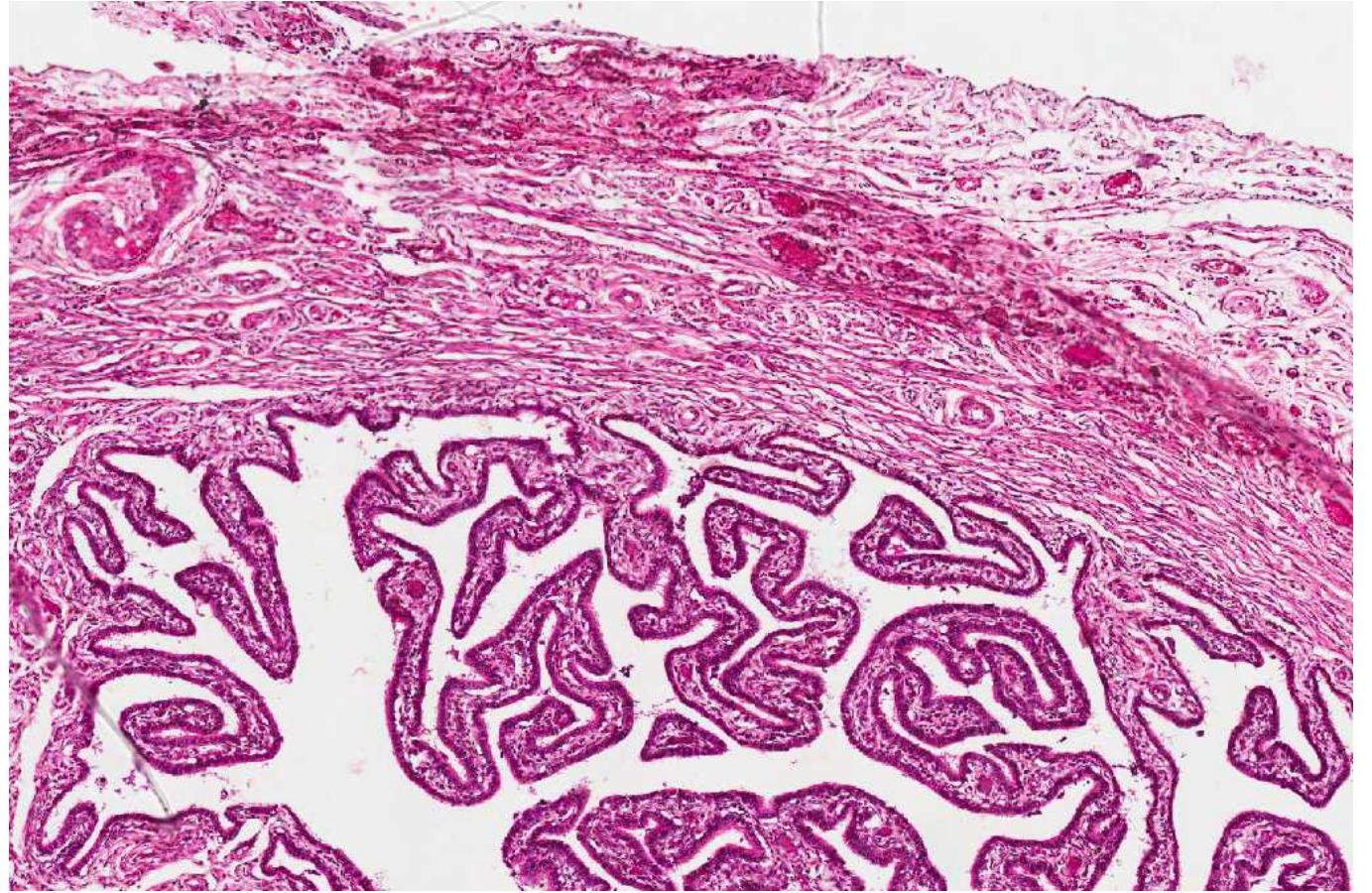

Uterus



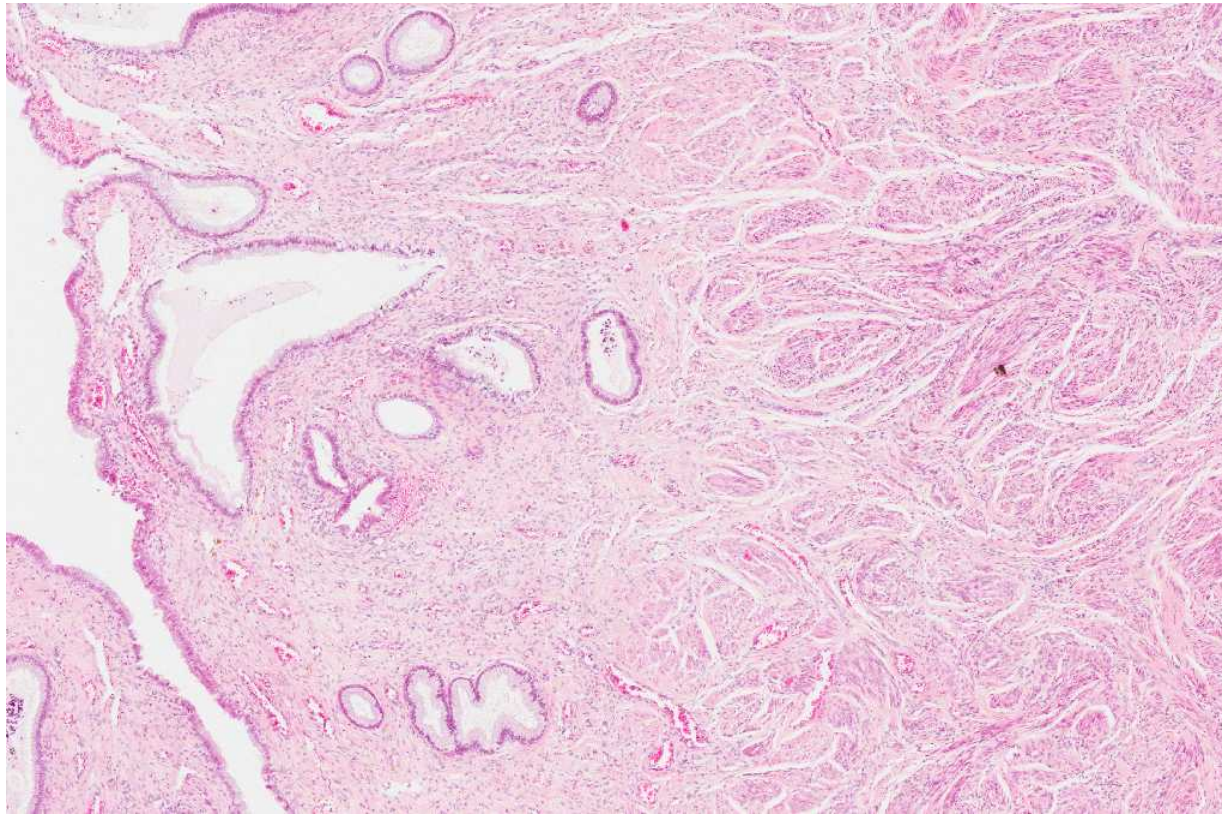

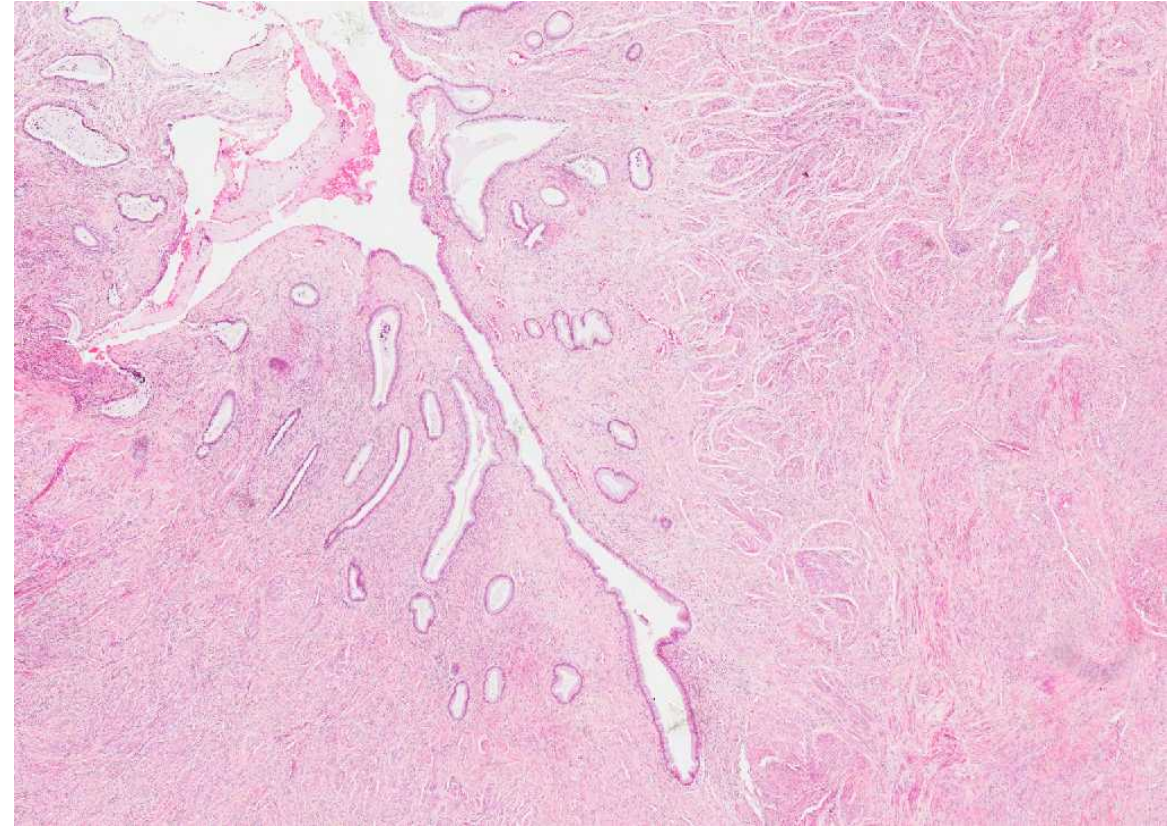

Uterus proliferative



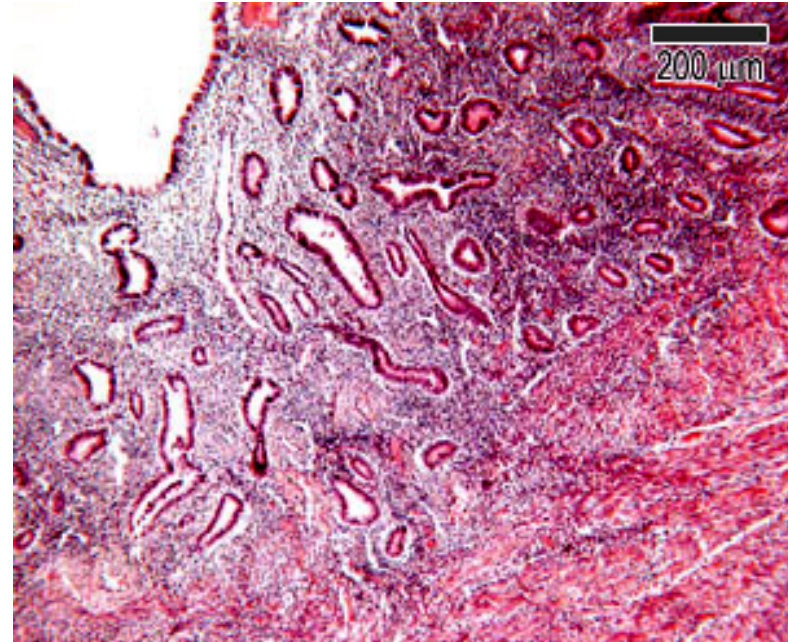

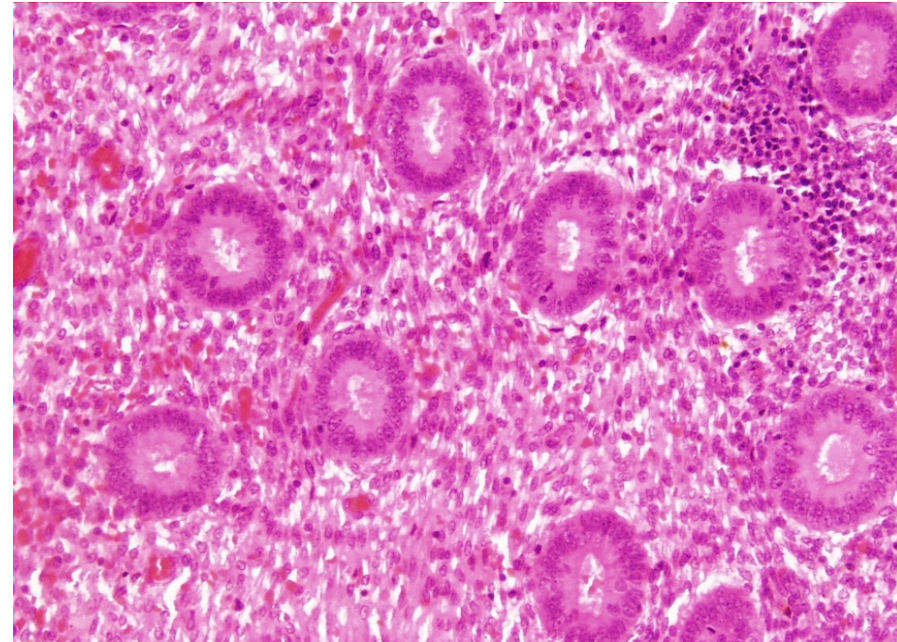

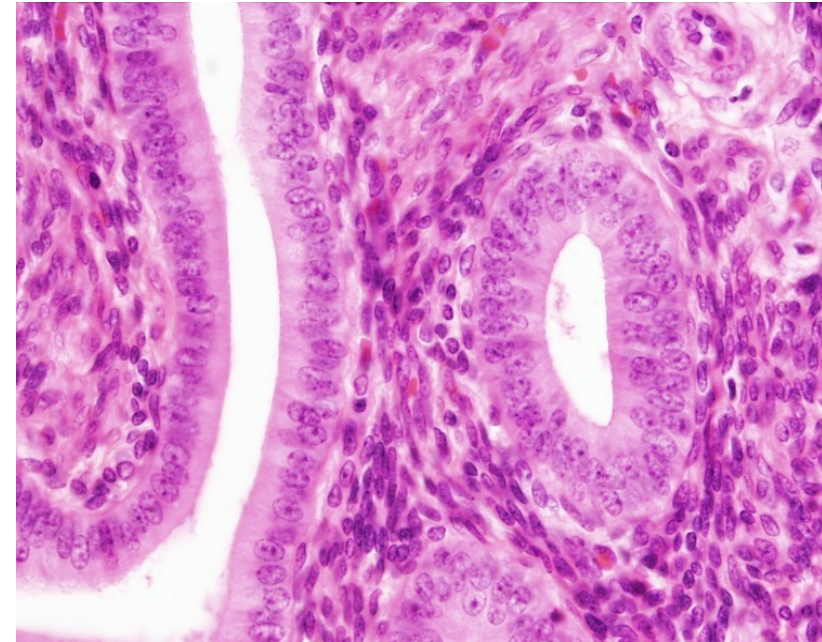

Uterus-secretory



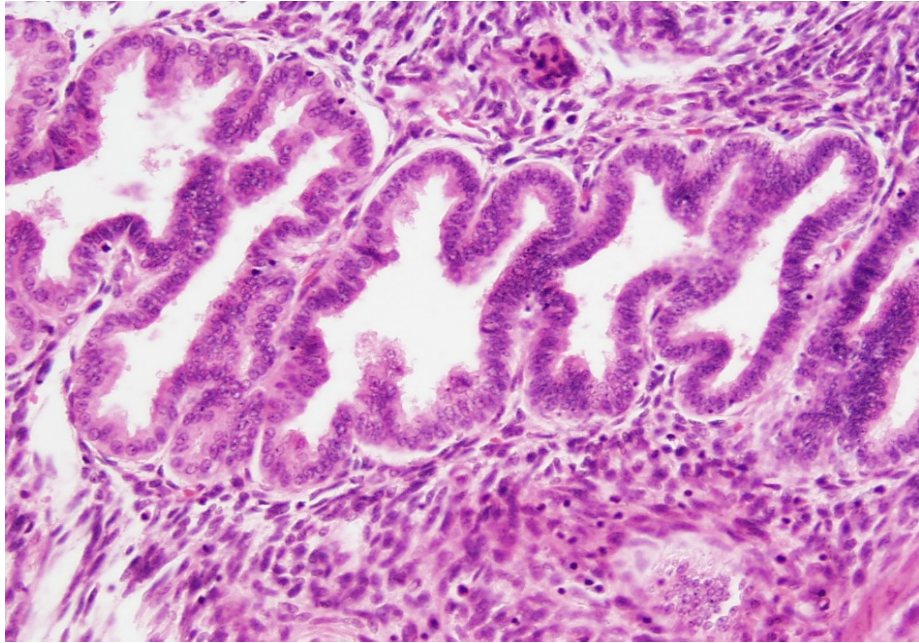

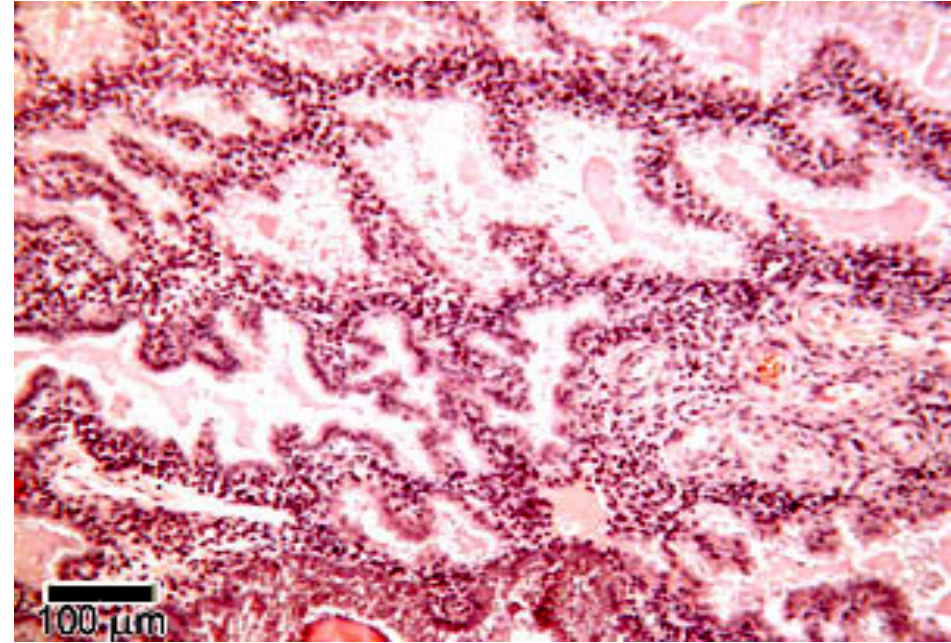

Placenta



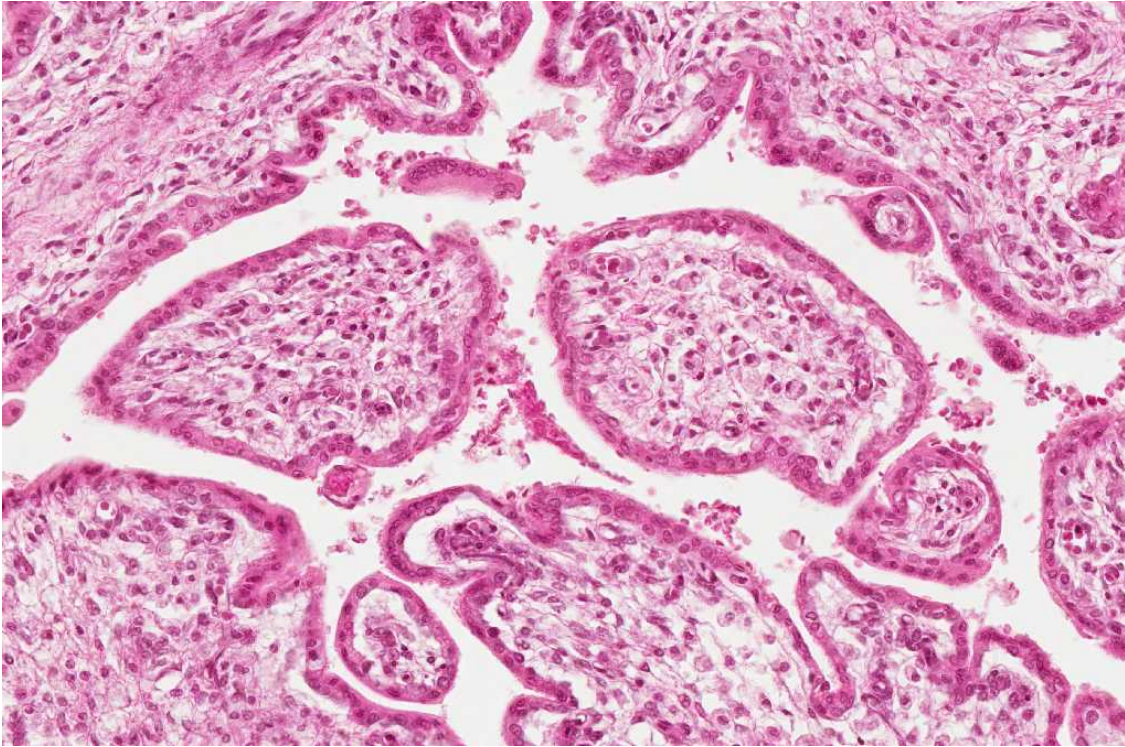

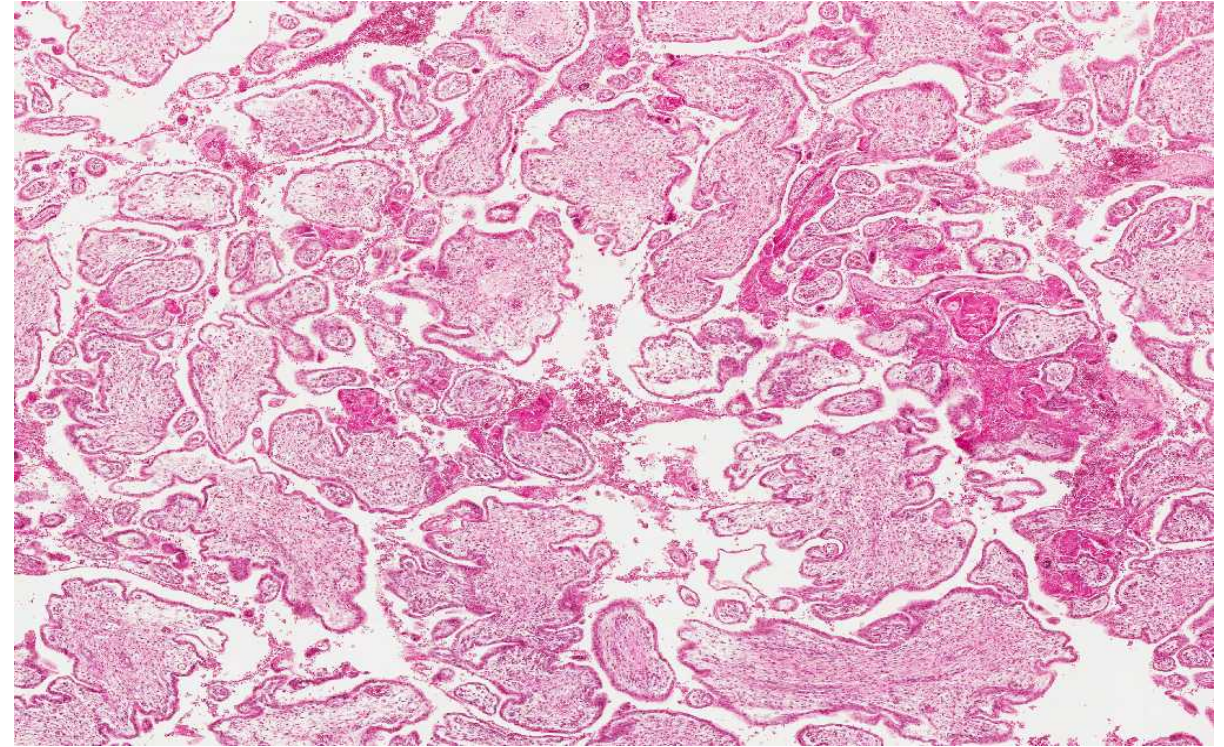

Resting (Non-Lactating) Mammary Gland



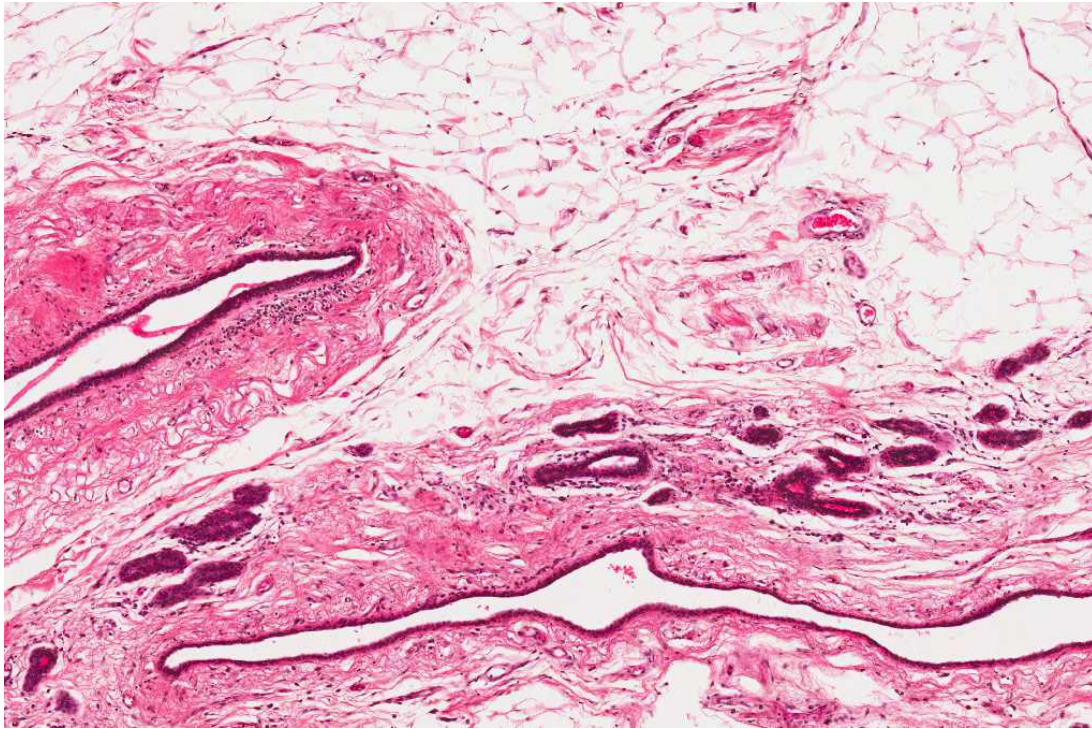

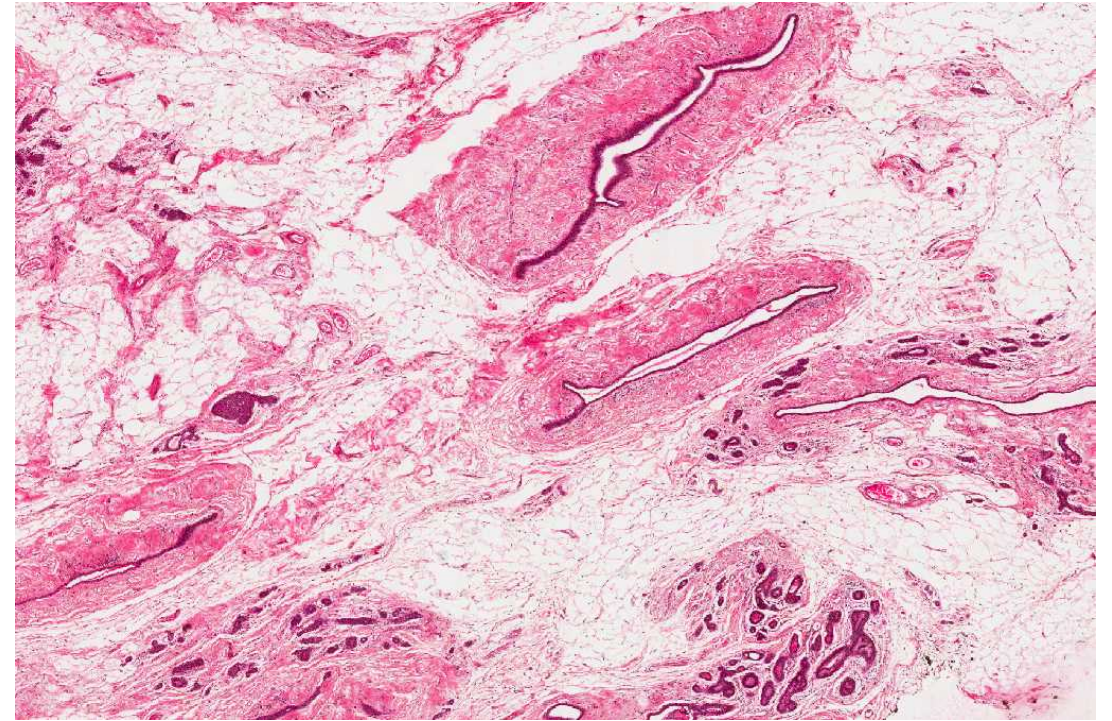

Lactating Mammary Gland



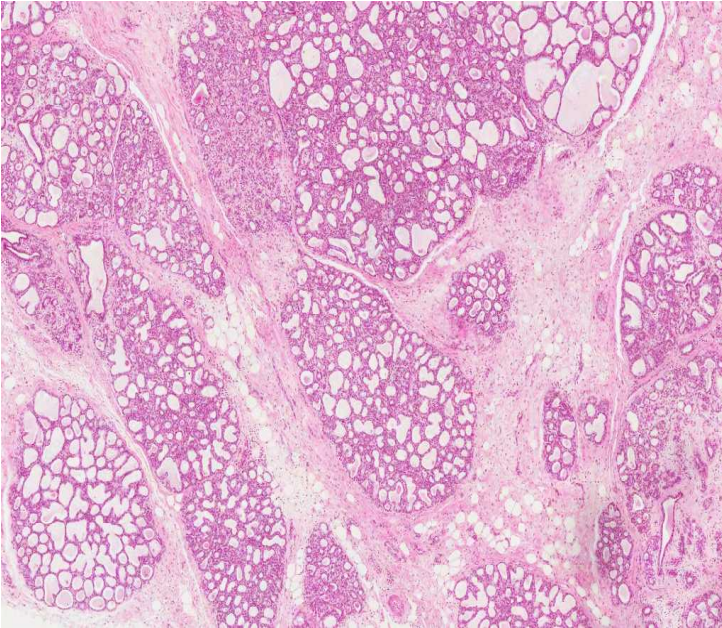

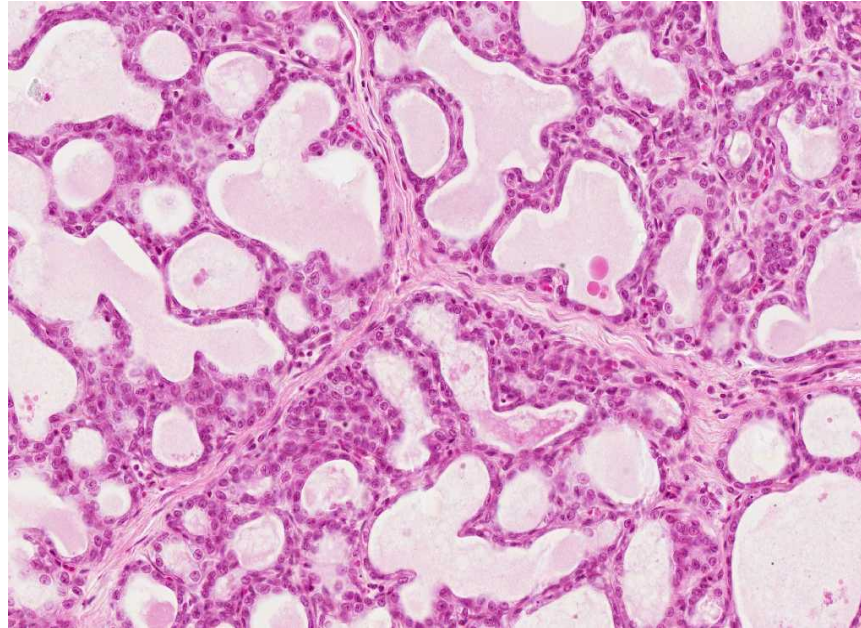

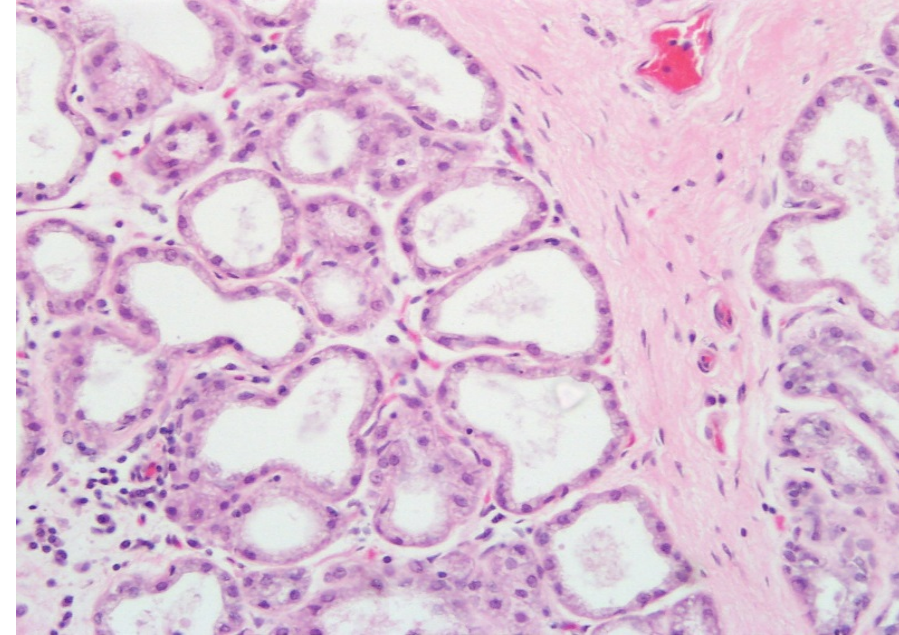

Vagina

