

Male Reproductive System

Practical Pictures

Testis



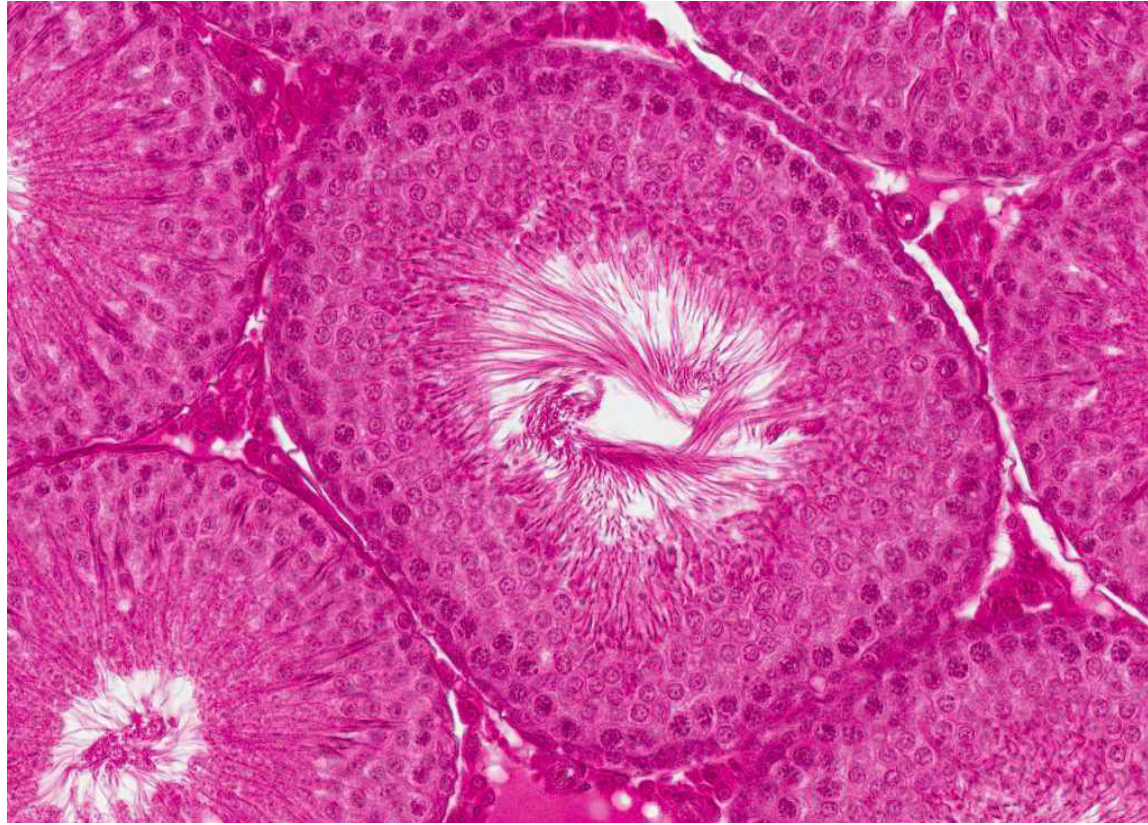

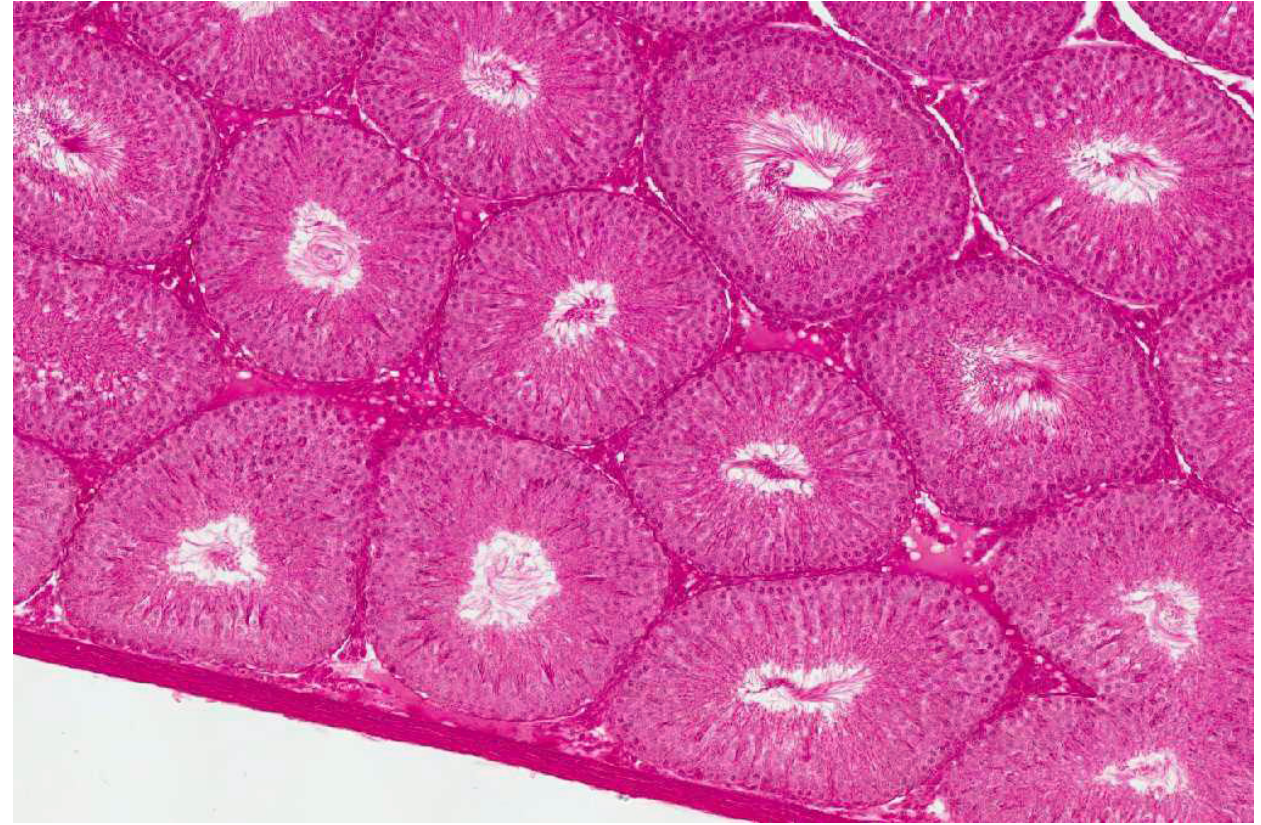

Testis



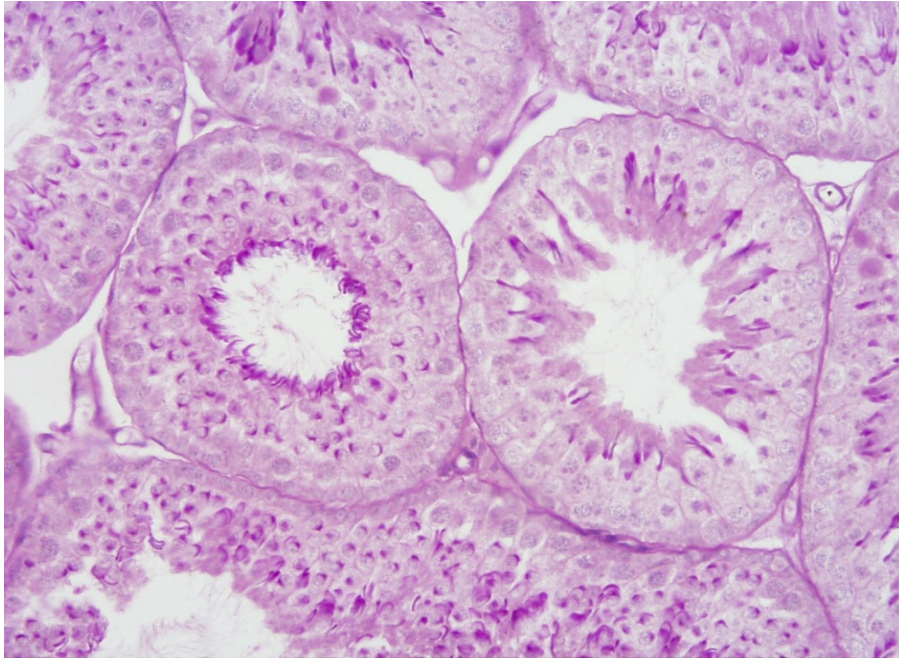

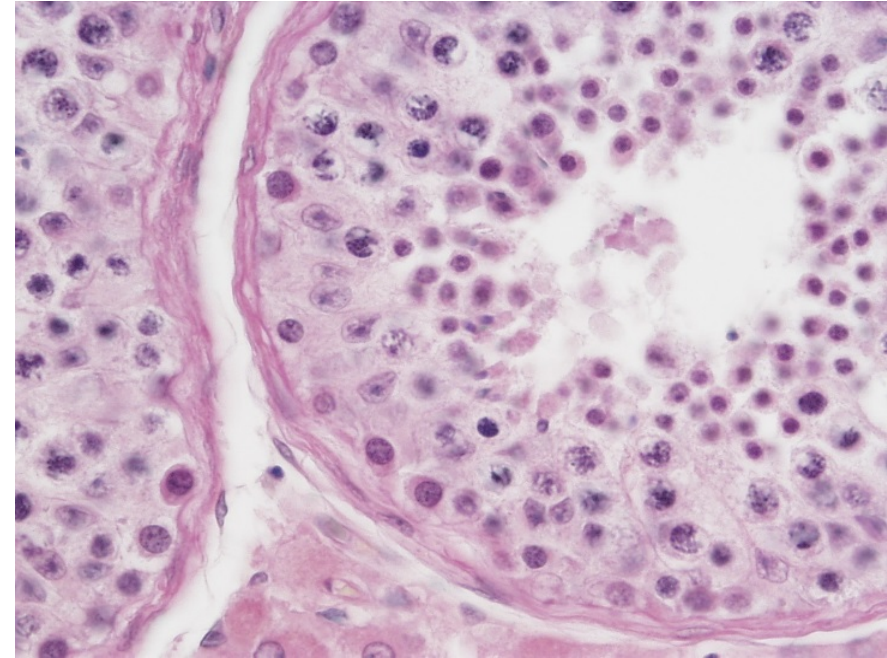

Testis—Leydig cells



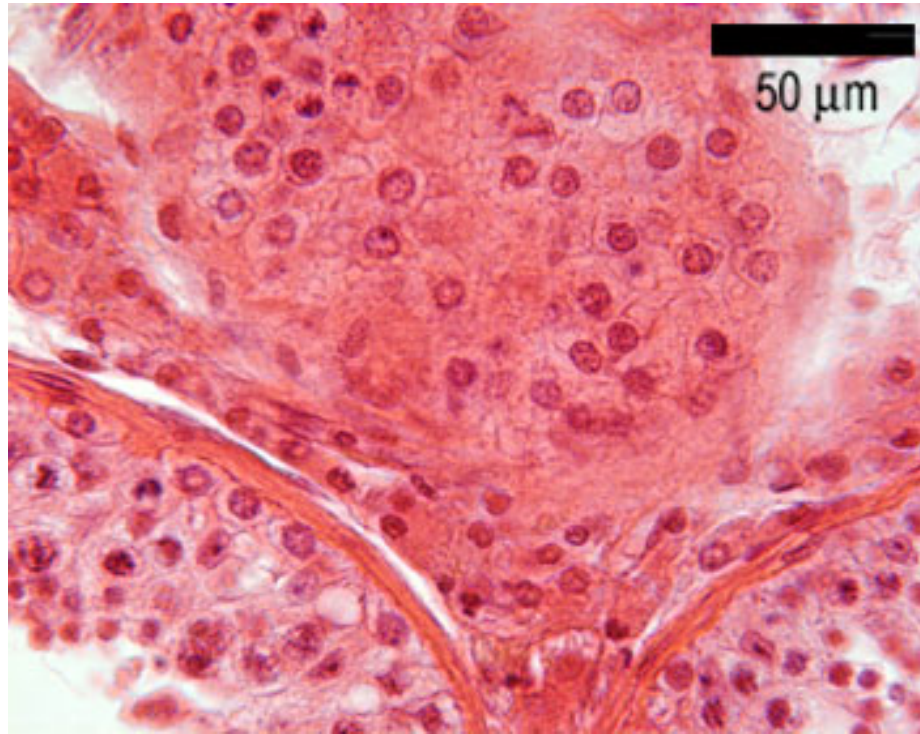

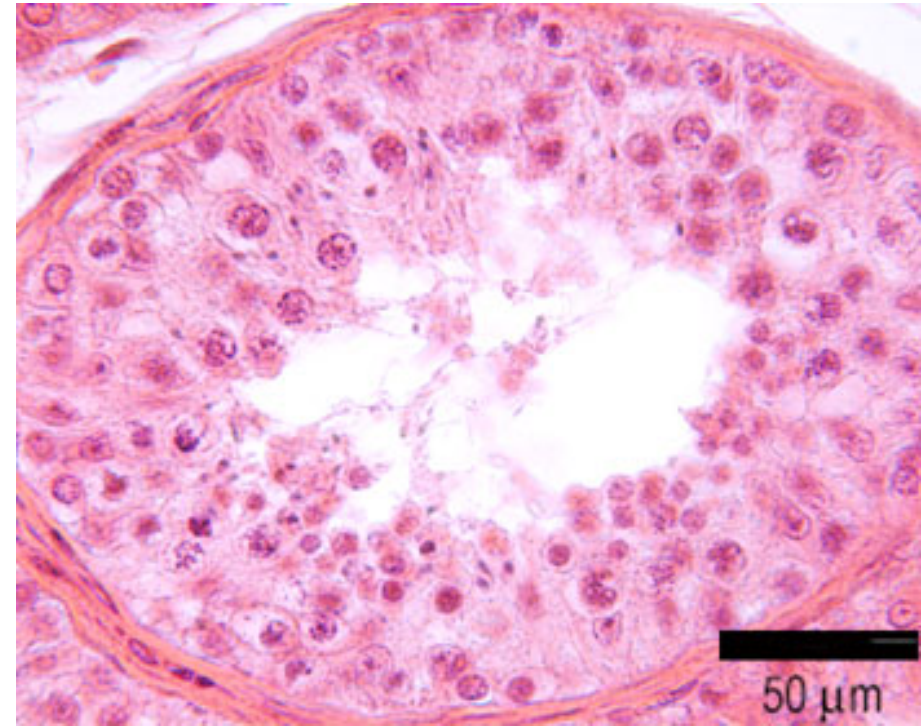

Epididymis

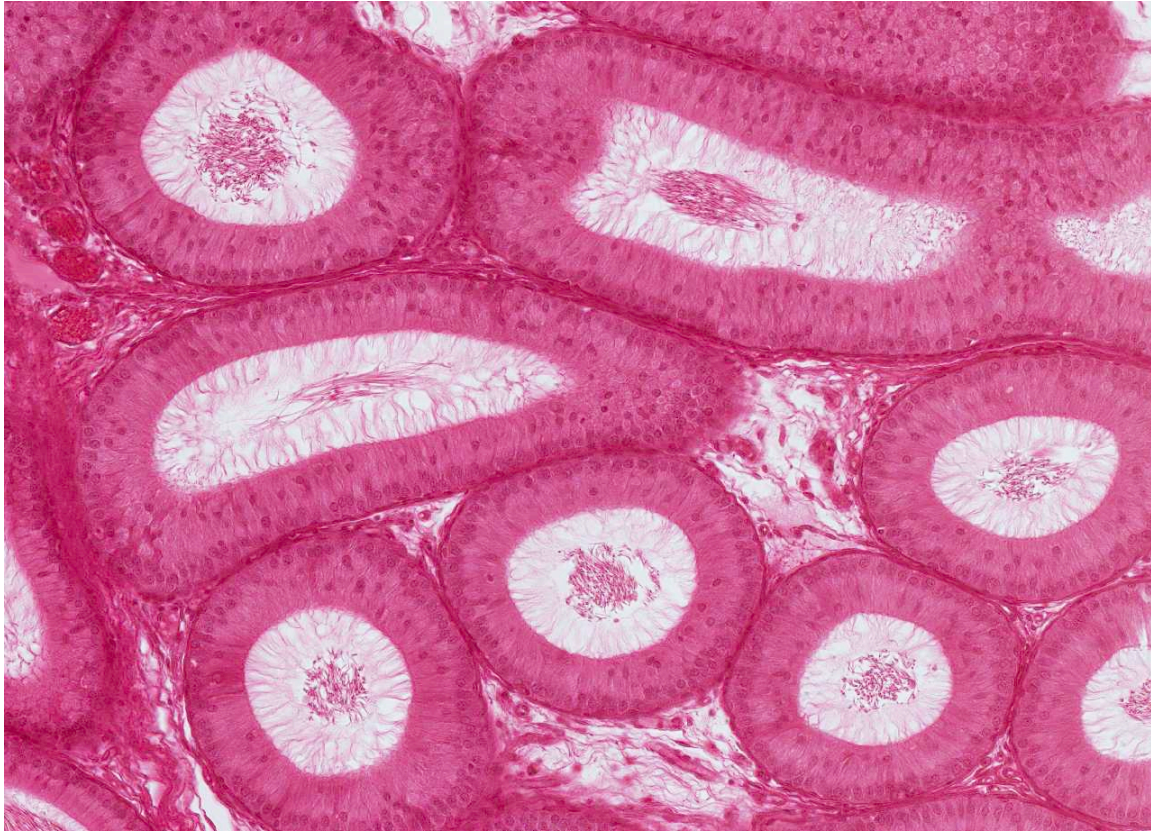

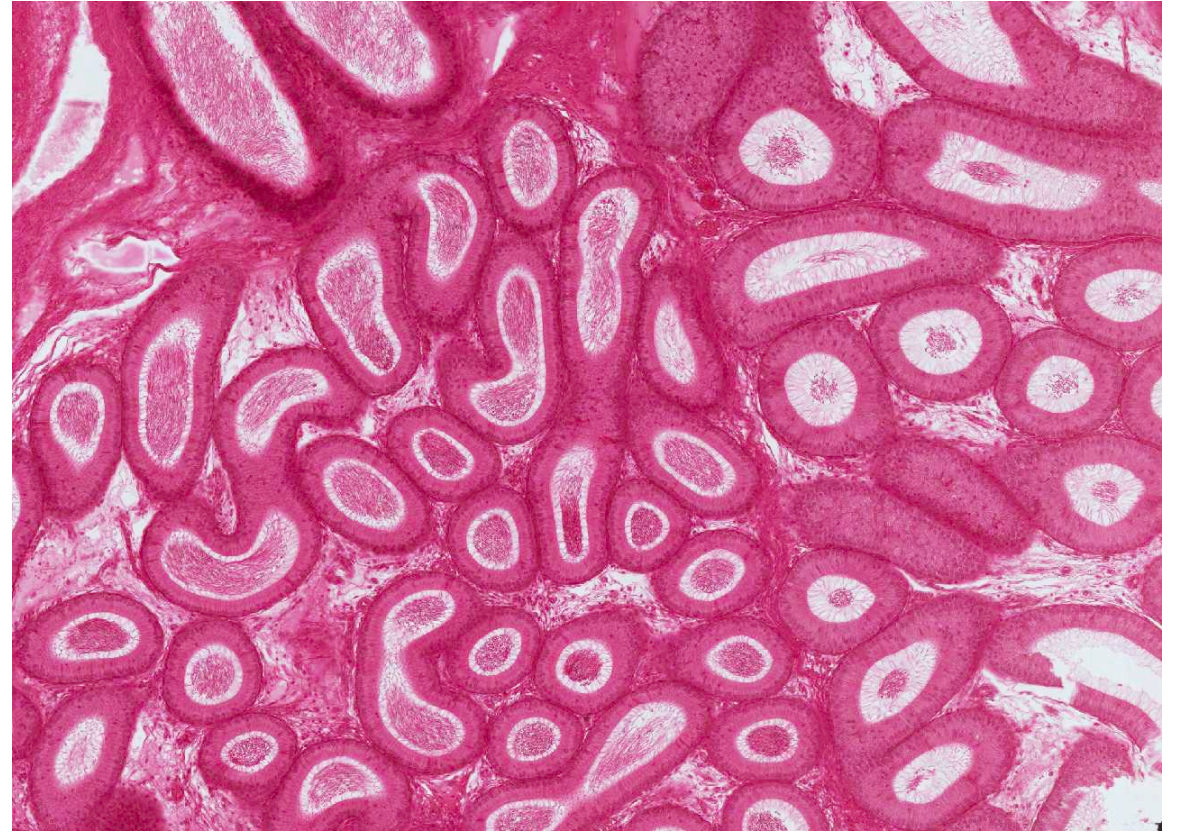

Epididymis

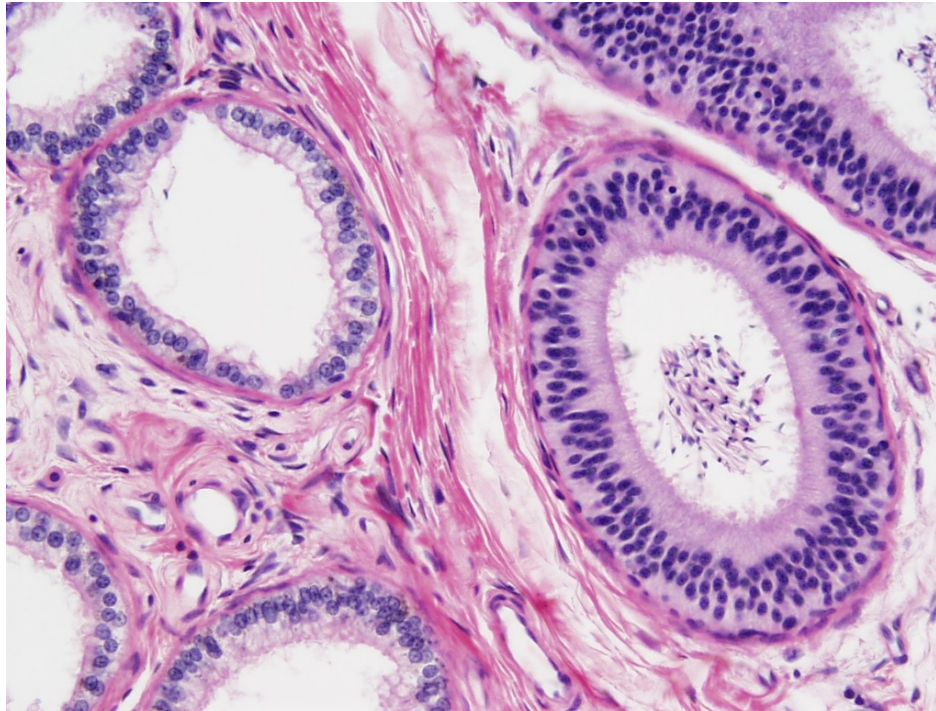

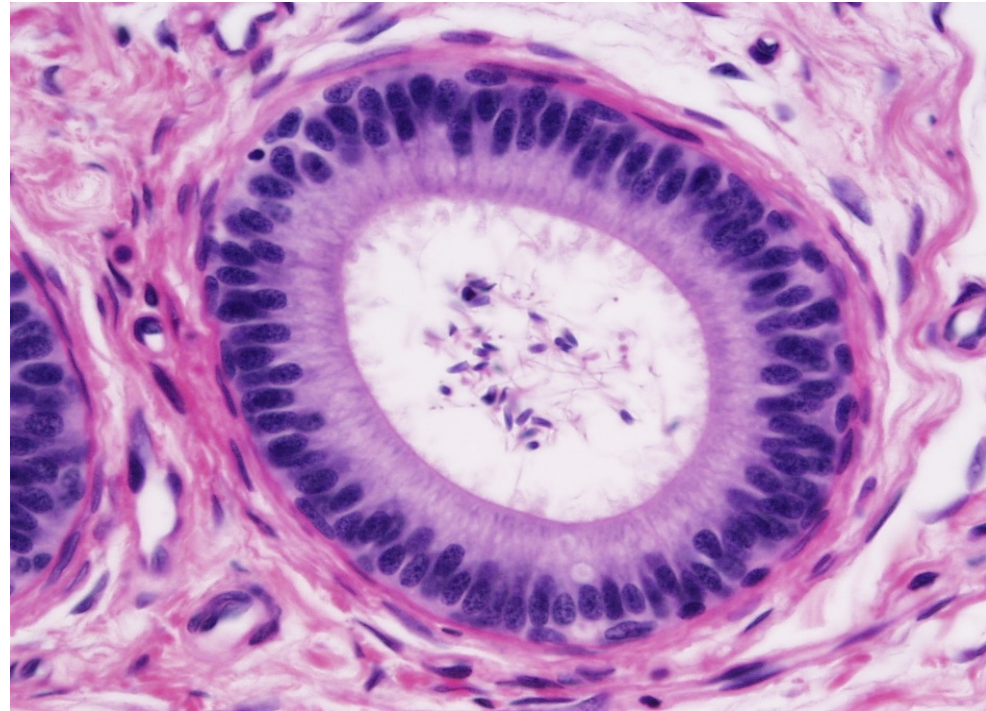

Vas

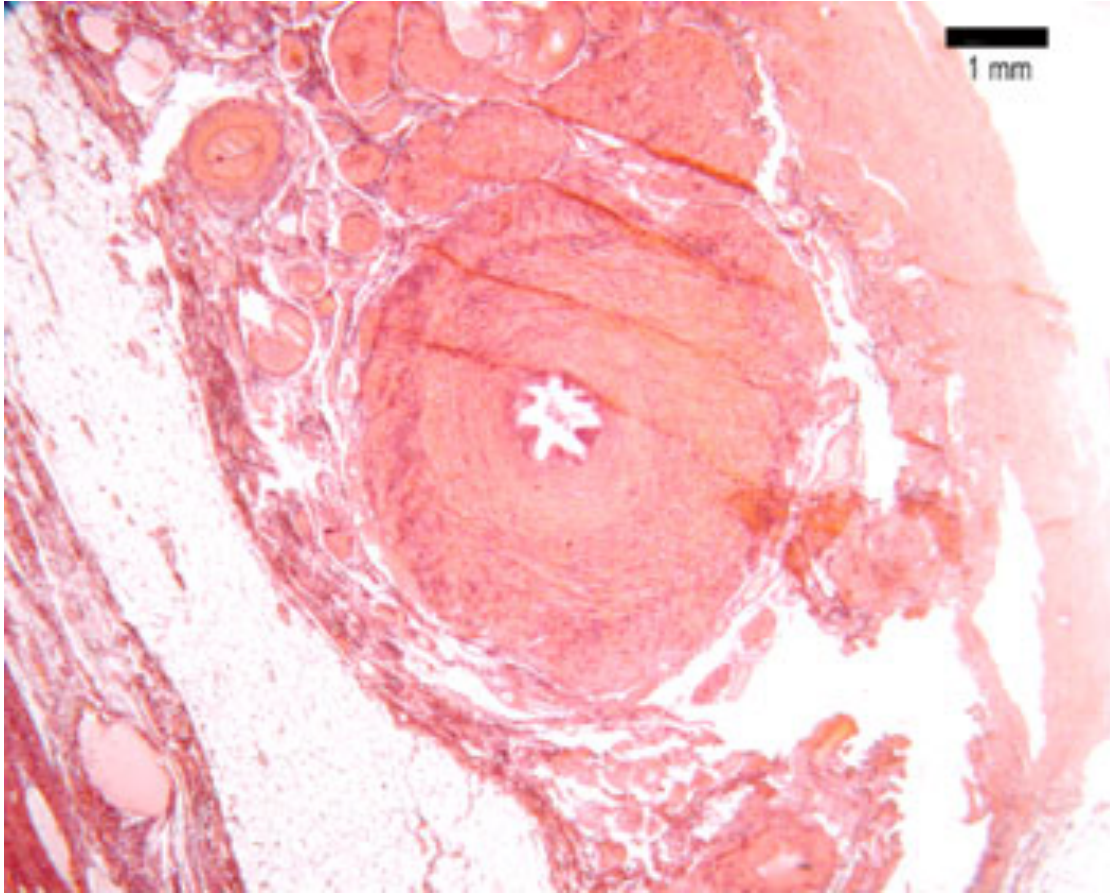

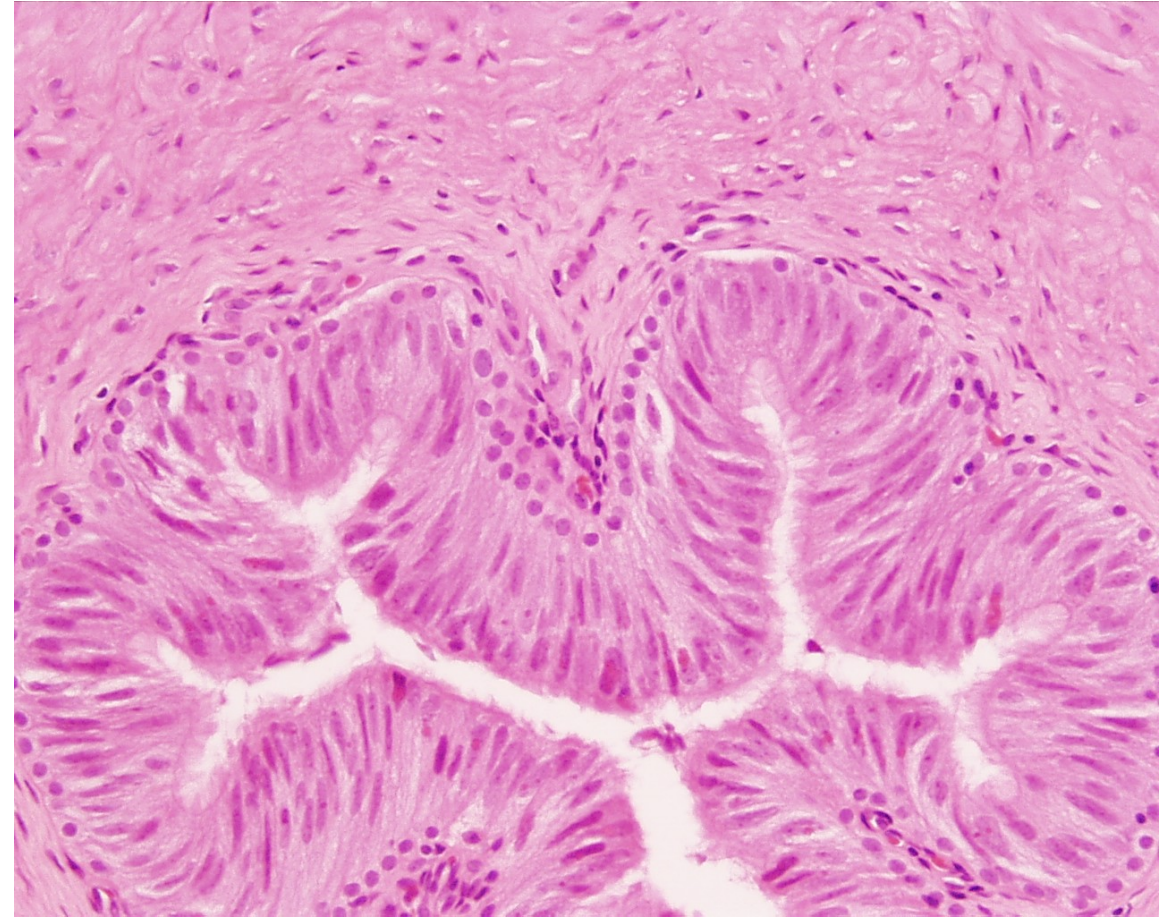

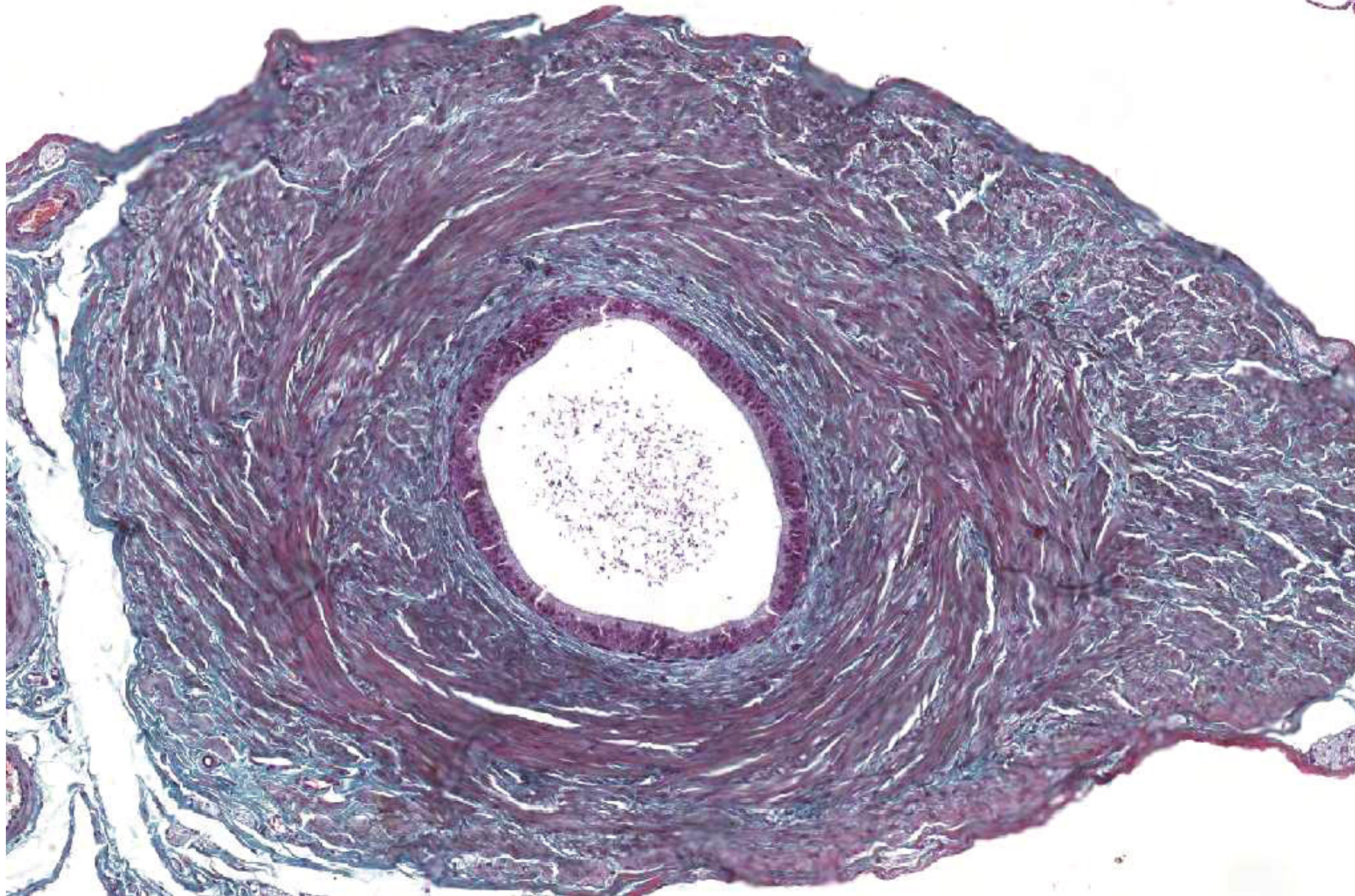

Vas deferens



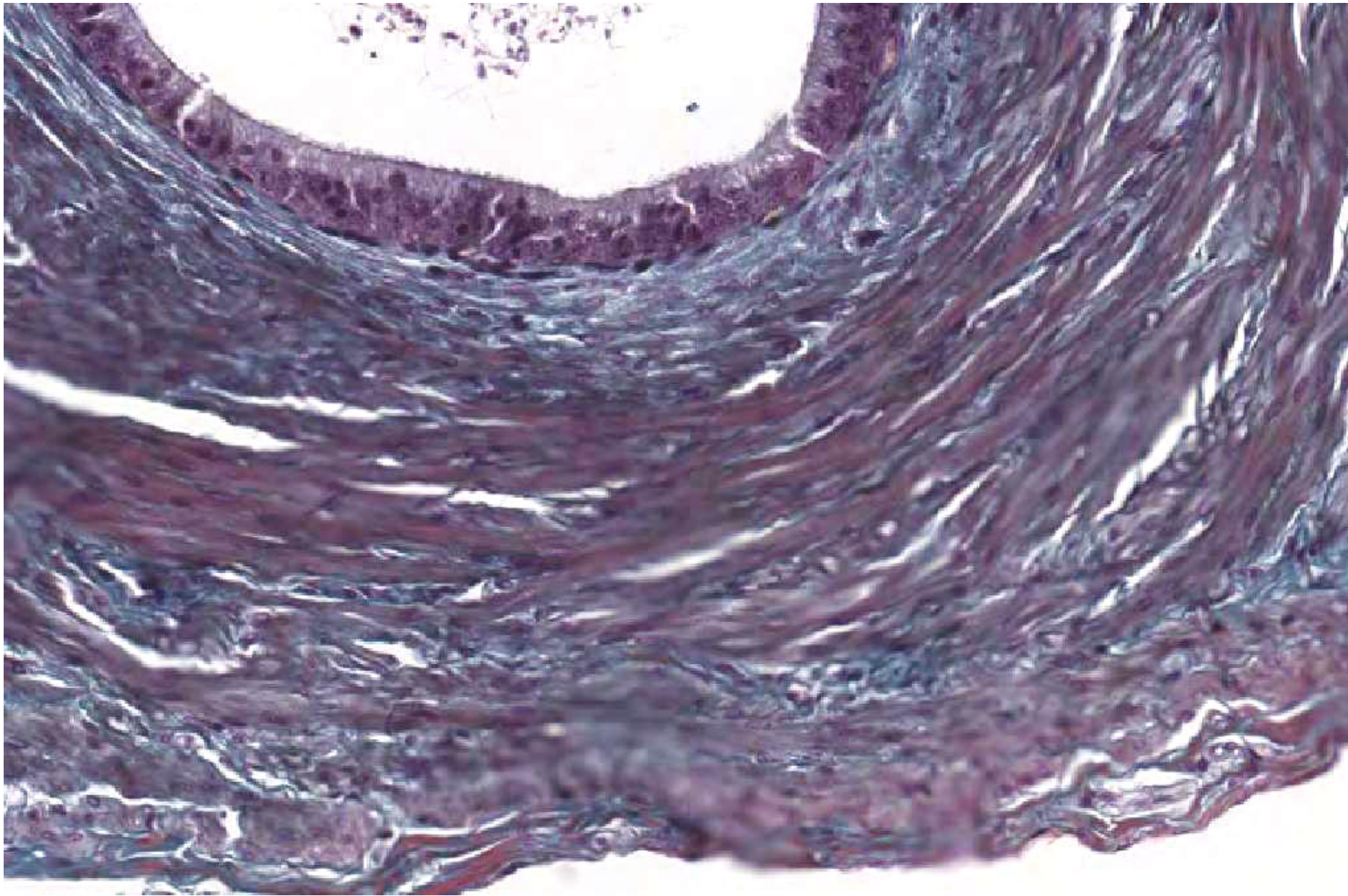

Vas deferens



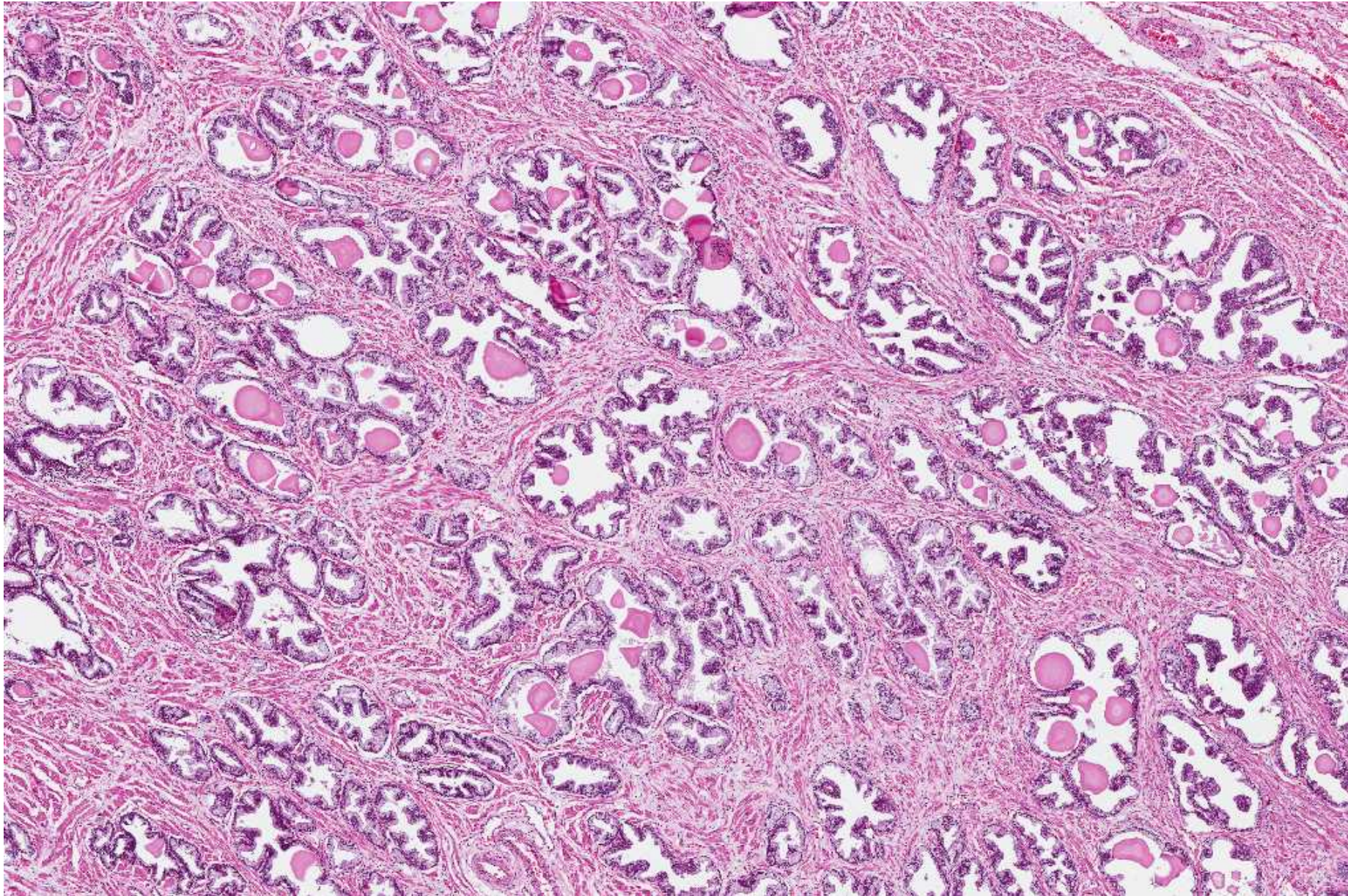

Prostate



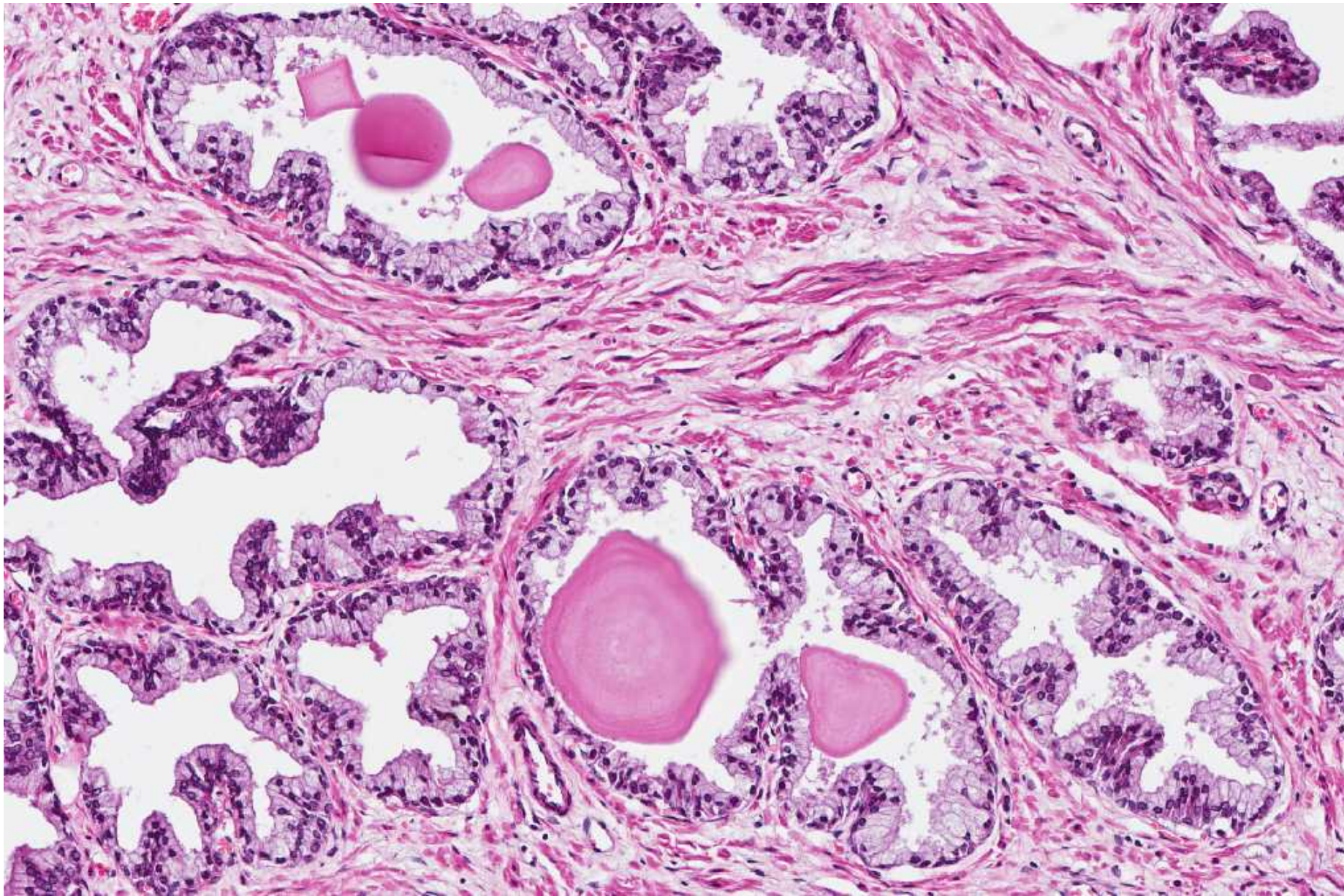

Prostate