

Lumbar Plexus

Anatomy Practical

By Dr. Mohsen Ali

Anatomy Department

College of Medicine

King Saud University

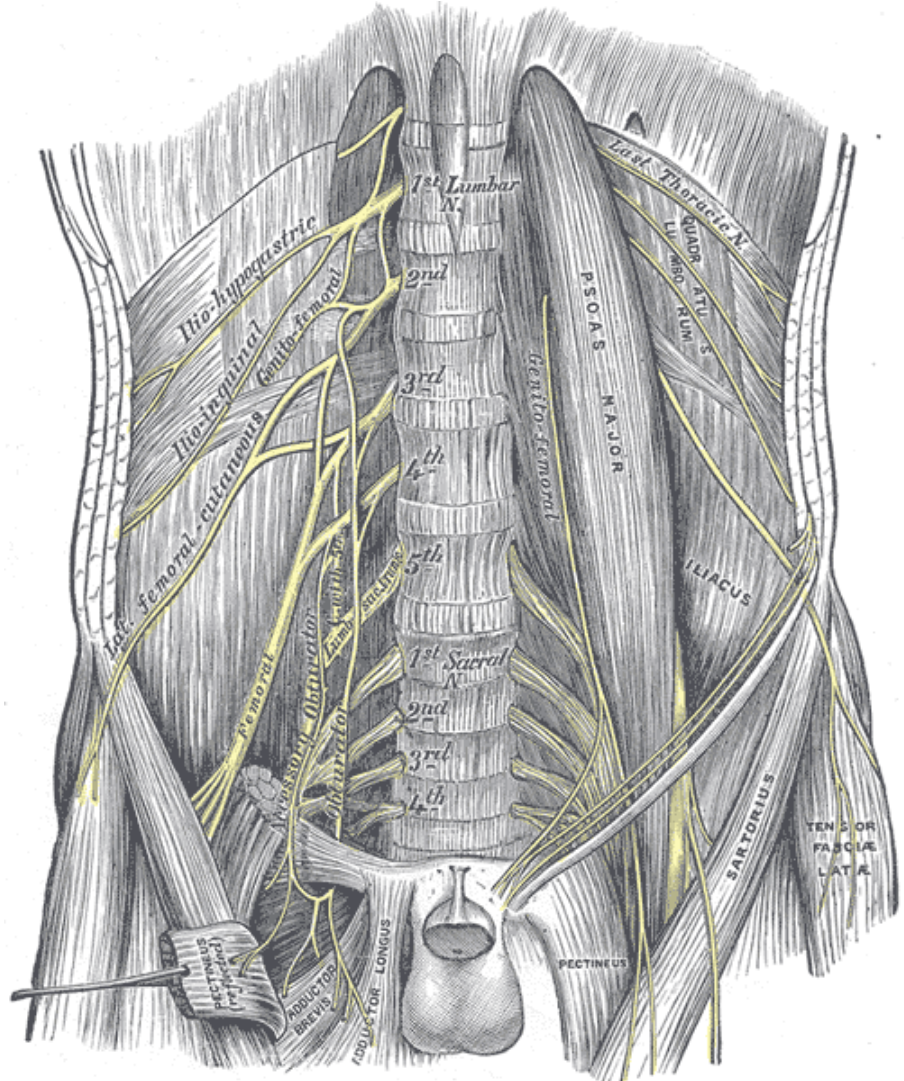

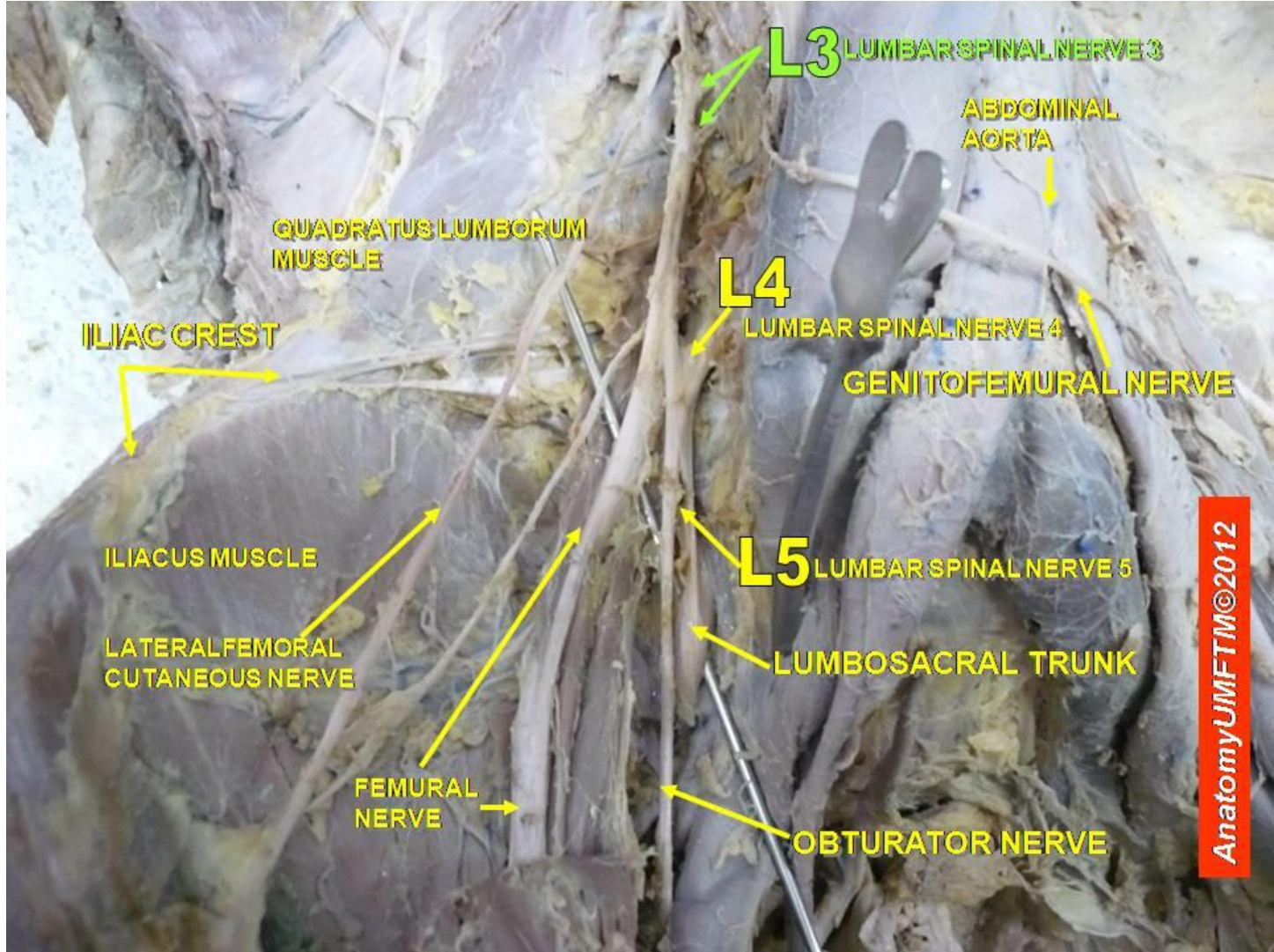

AnatomyUMFTM©2012









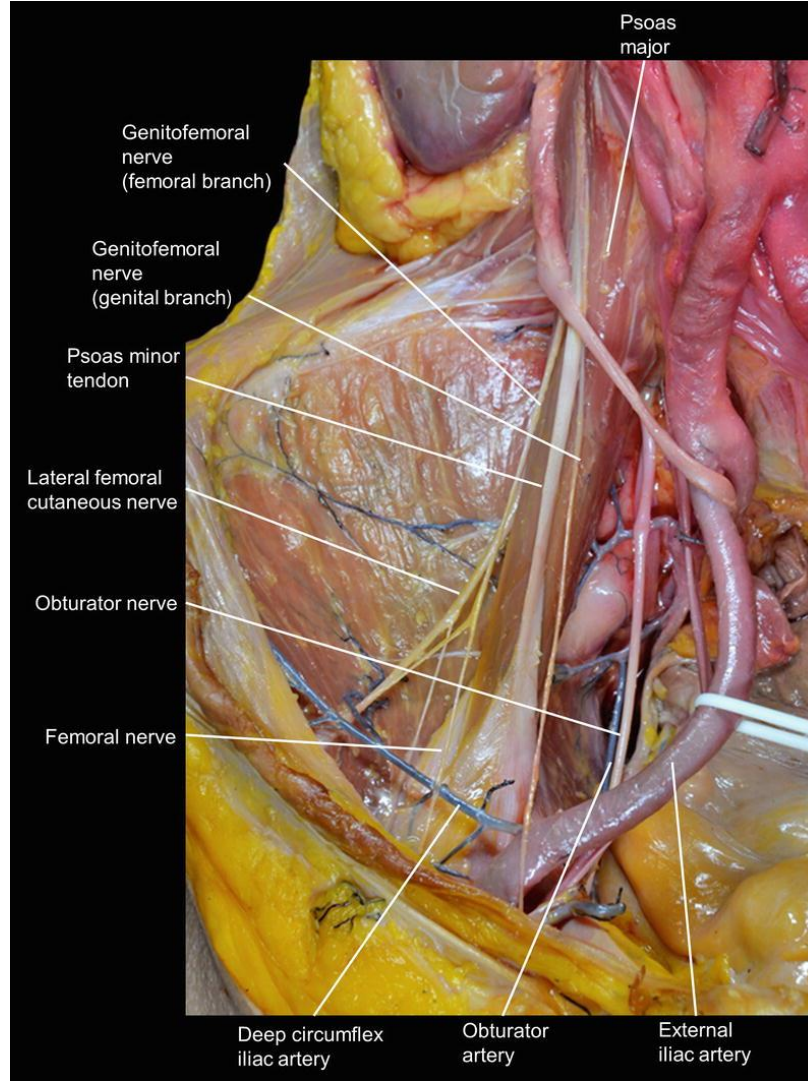

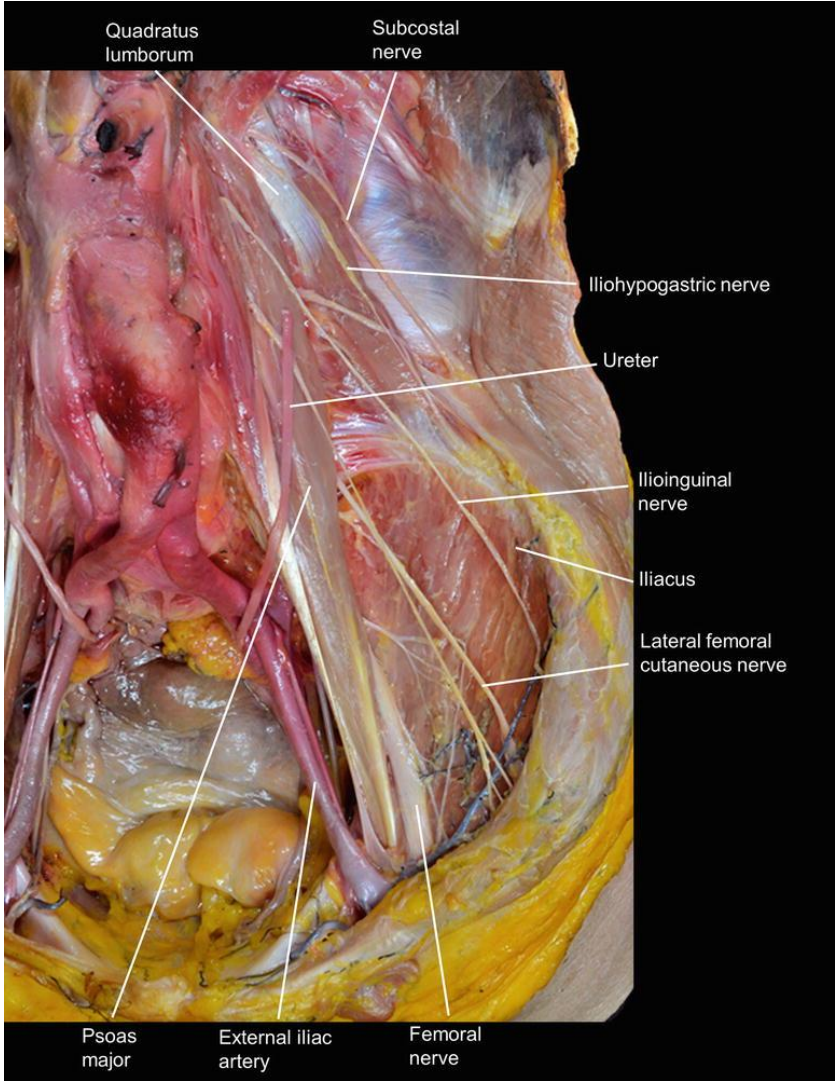

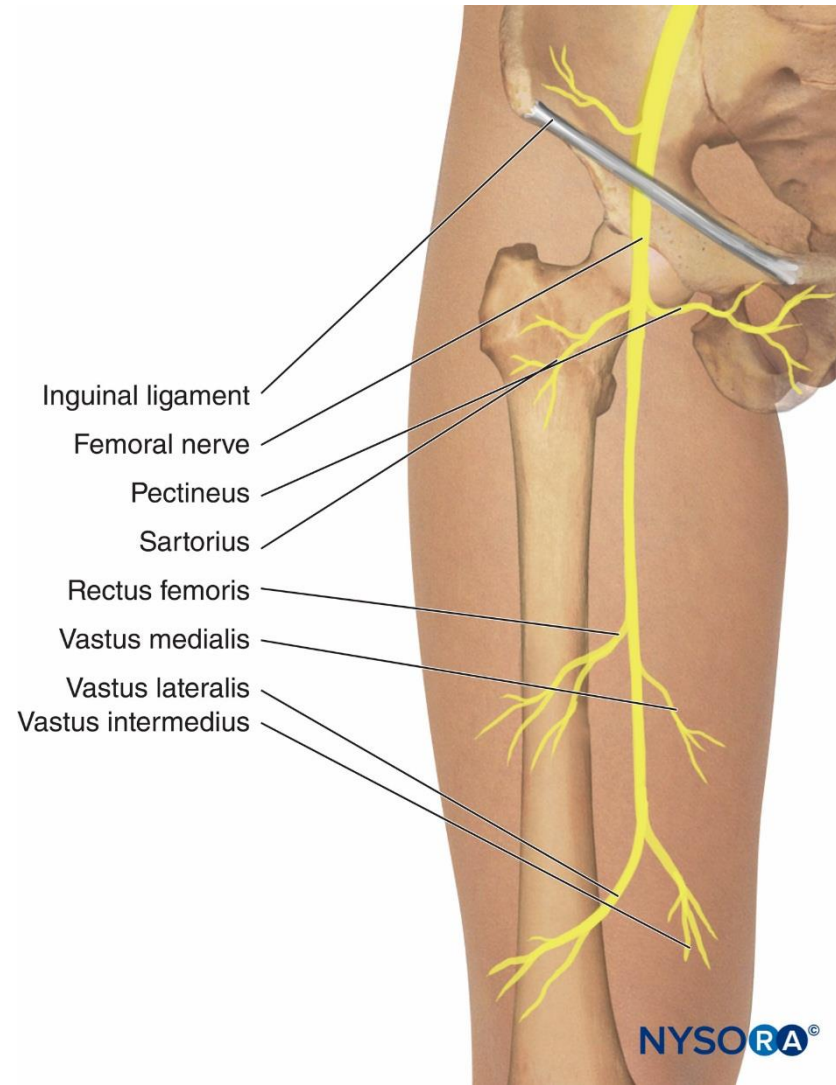

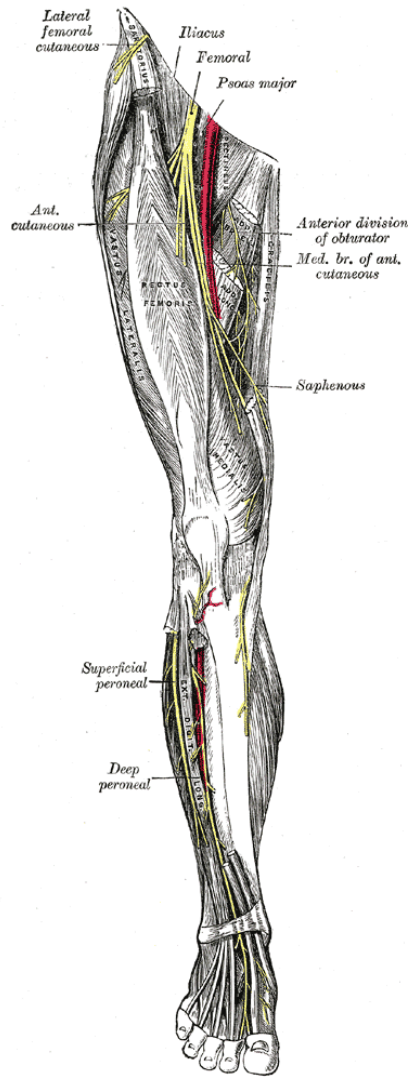

Disclosure

Please be advised that this work is intended for non-profit purely educational purposes. We used some images from the internet and other sources. We did our best to link all images to their original sources to preserve copyrights. If you are the owner of one of those images, and you are not satisfied with our copyright level, please contact us and let us know how to make things right. We deeply appreciate your cooperation and consideration.

Contact: **anatomy@ksu.edu.sa**