

***DEVELOPMENT
OF
PANCREAS
AND
SMALL INTESTINE***

ANATOMY DEPARTMENT

DR. SANAA AL-SHAARAWY

DR. ESSAM Eldin Salama

OBJECTIVES

❖ ***At the end of the lecture, the students should be able to :***

- Describe the development of the duodenum.
- Describe the development of the pancreas.
- Describe the development of the small intestine.
- Identify the congenital anomalies of the duodenum, pancreas, and the small intestine :

DEVELOPMENT OF THE DUODENUM



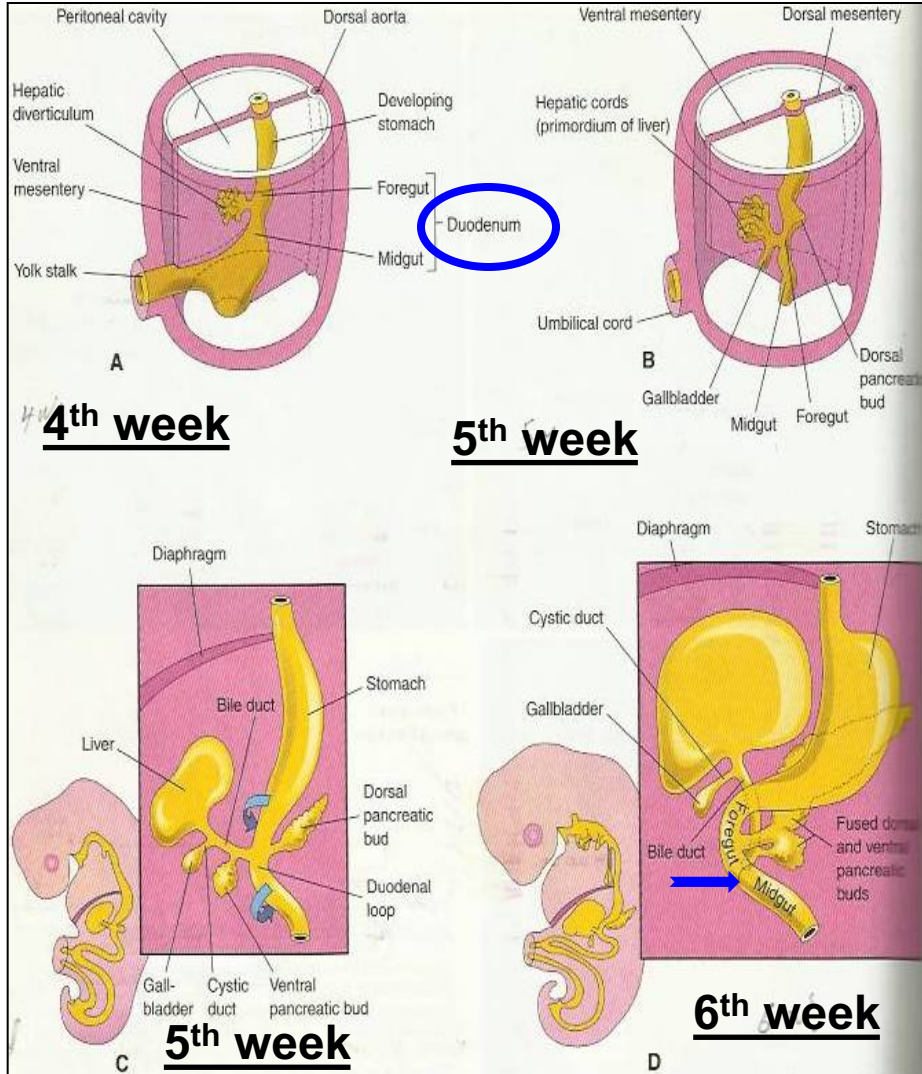

- Early in the 4th week, the duodenum develops from the endoderm of primordial gut of :
- Caudal part of foregut.
- Cranial part of midgut & from :
- Splanchnic mesoderm.
- The junction of the 2 parts of the gut lies just below or distal to the origin of bile duct (C & D).

DEVELOPMENT OF THE DUODENUM



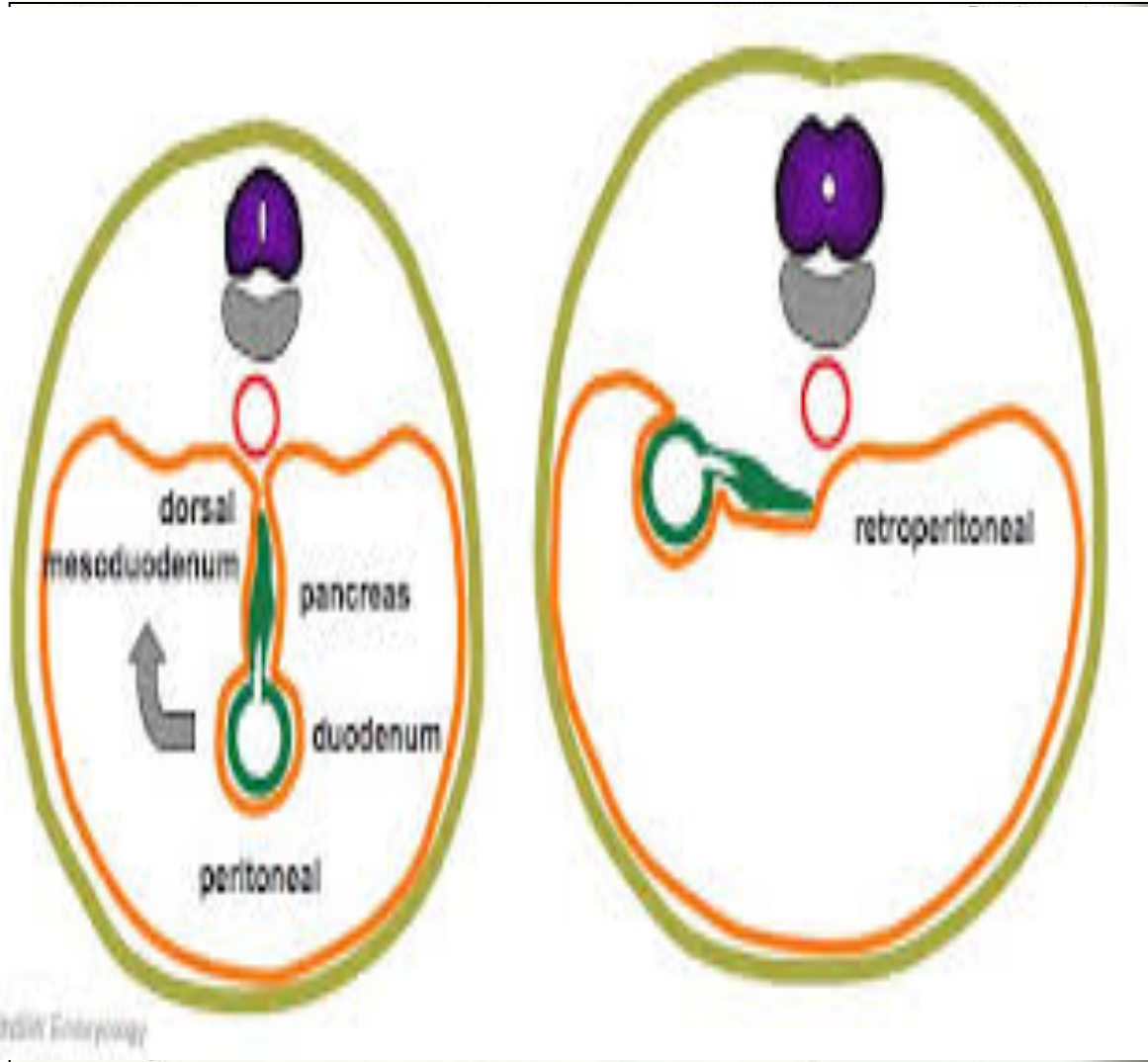

- The duodenal loop is formed and projected ventrally, forming a C-shaped loop (C).
- The duodenal loop is rotated with the stomach to the right and comes to lie on the **posterior abdominal wall retroperitoneally** with the developing pancreas.

DEVELOPMENT OF THE DUODENUM



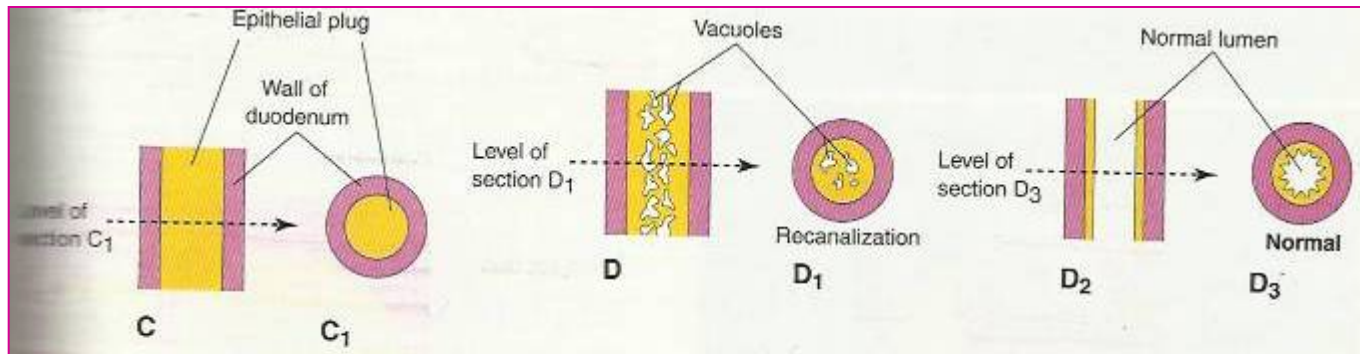

- **During 5th & 6th weeks**, the lumen of the duodenum is **temporarily obliterated** because of proliferation of its epithelial cells.
- Normally **degeneration of epithelial cells** occurs, so the duodenum normally becomes **recanalized** by the end of the embryonic period (end of 8th week).

Congenital anomalies of The Duodenum

- **Duodenal stenosis**; results from **incomplete recanalization** of duodenum.
- **Duodenal atresia**; results from **failure of recanalization** leading to **complete occlusion of the duodenal lumen**, (autosomal recessive inheritance).

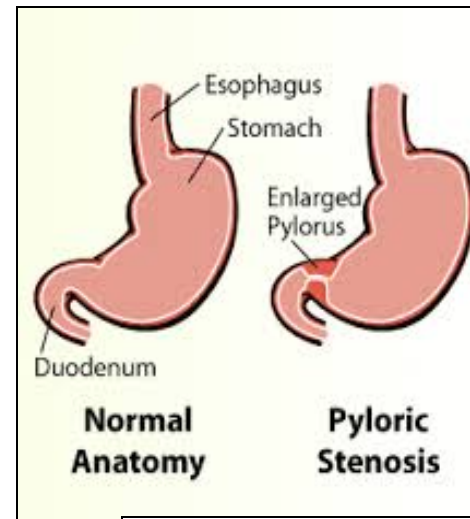

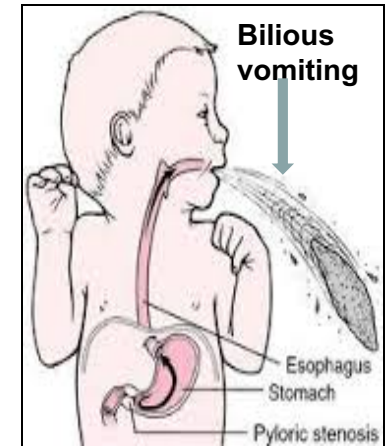

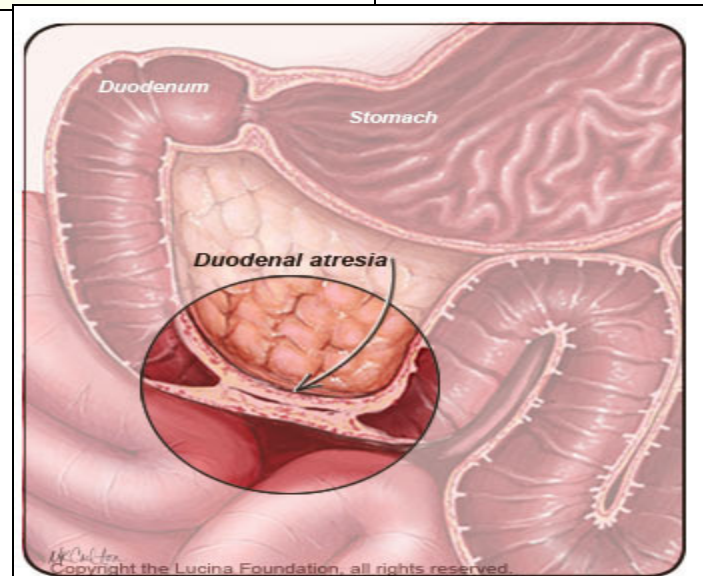

DEVELOPMENT OF PANCREAS



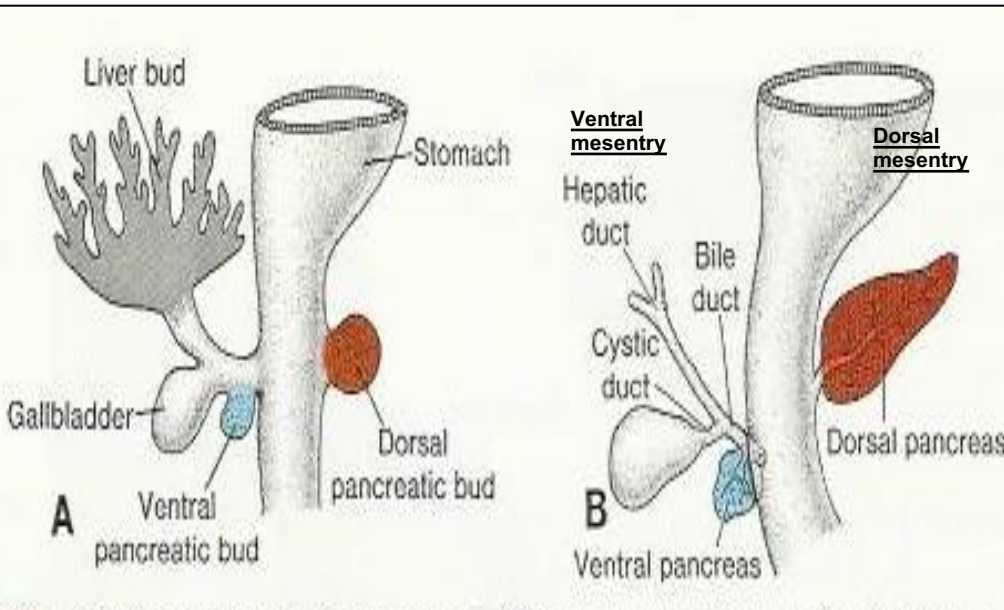

- The pancreas develops from 2 buds arising from the **endoderm** of the **caudal part of foregut** :
- **A ventral pancreatic bud** : which develops from the proximal end of hepatic diverticulum (forms the liver & gall bladder).
- **A dorsal pancreatic bud** : which develops from dorsal wall of duodenum slightly cranial to the ventral bud.
- **Most of pancreas** is derived from the dorsal pancreatic bud.

DEVELOPMENT OF PANCREAS



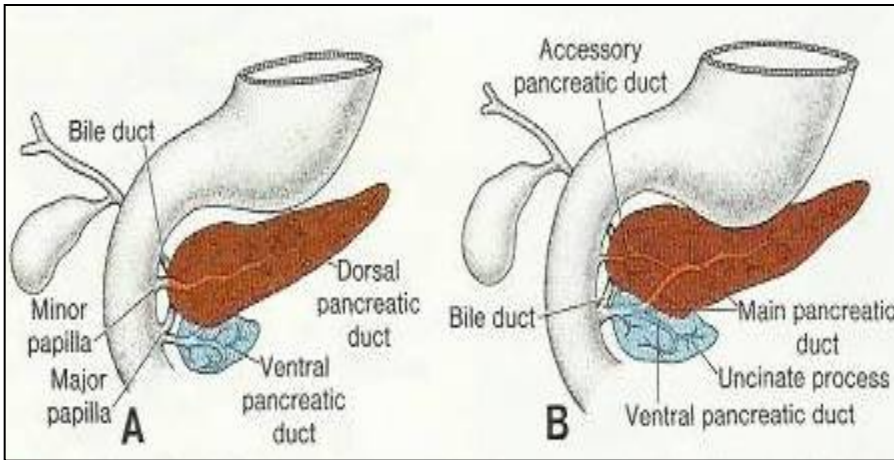

- When the **duodenum rotates to the right** and becomes C-shaped, the ventral pancreatic bud moves dorsally to lie below and behind the dorsal bud.
- Later the **2 buds fused together** and lying in the dorsal mesentery.

DEVELOPMENT OF PANCREAS

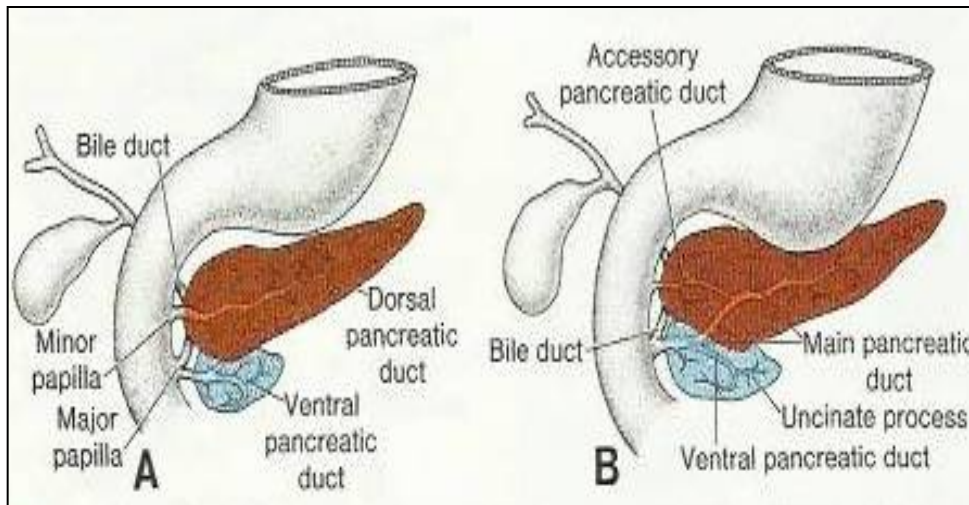

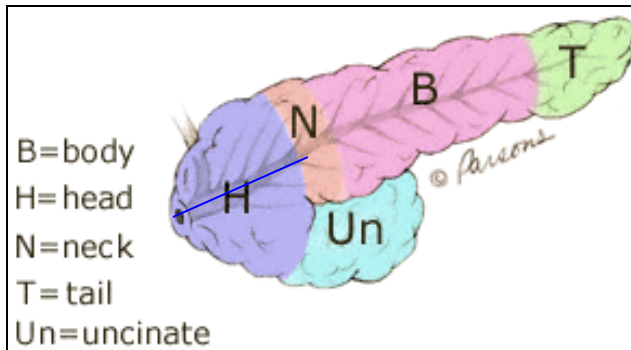

- **The ventral bud forms :**
- Uncinate process.
- Inferior part of head of pancreas.
- **The dorsal pancreatic bud forms :**
- Upper part of of head.
- Neck.
- Body &
- Tail of pancreas.

DEVELOPMENT OF PANCREAS

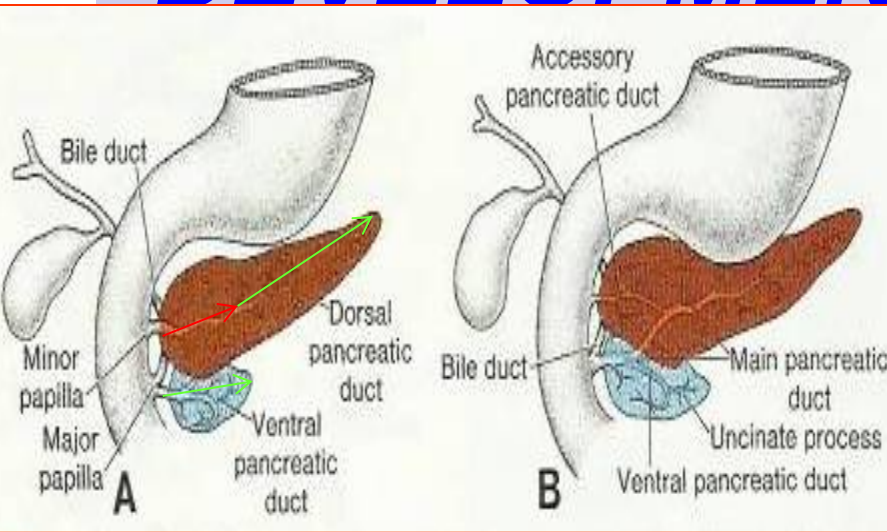

- **The main pancreatic duct is formed from :**
- The duct of the ventral bud.
- The distal part of duct of dorsal bud.
- **The accessory pancreatic duct is derived from :**
- Proximal part of duct of dorsal bud.
- **The parenchyma of pancreas (acinar cells)** is derived from the endoderm of pancreatic buds.
- **Pancreatic islets** develops from parenchymatous pancreatic tissue to secrete insulin.
- **Insuline secretion begins** at 5th month of pregnancy.

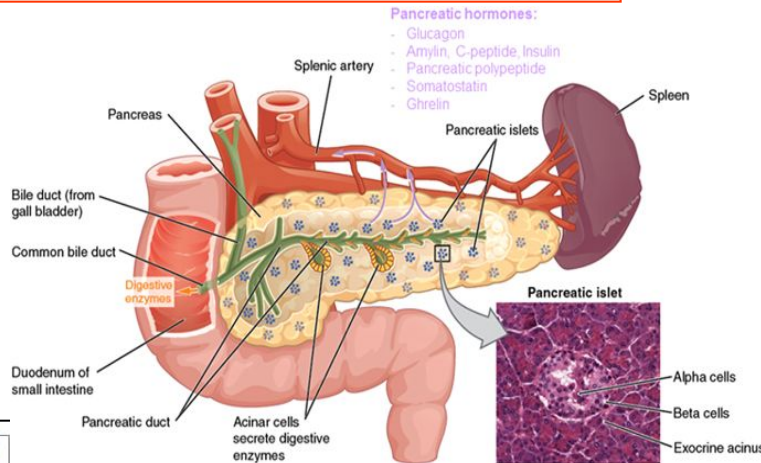

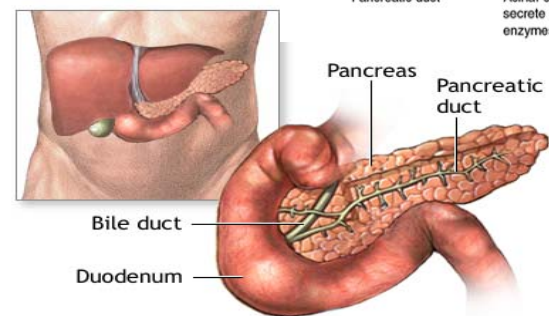

Congenital anomalies of Pancreas

- **Accessory pancreatic tissue:** rare; located in the wall of the stomach or duodenum.
- **Anular pancreas;** a thin flat band of pancreatic tissue surrounding the second part of the duodenum, causing **duodenal obstruction**.

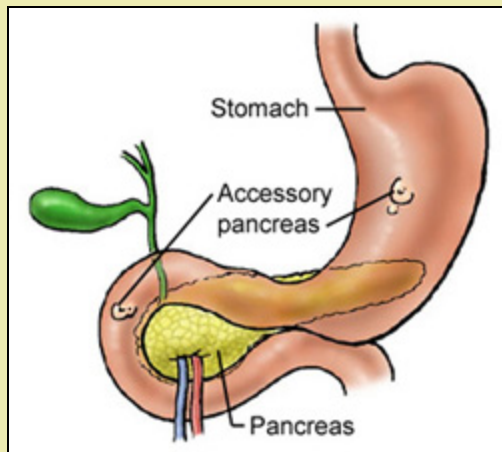

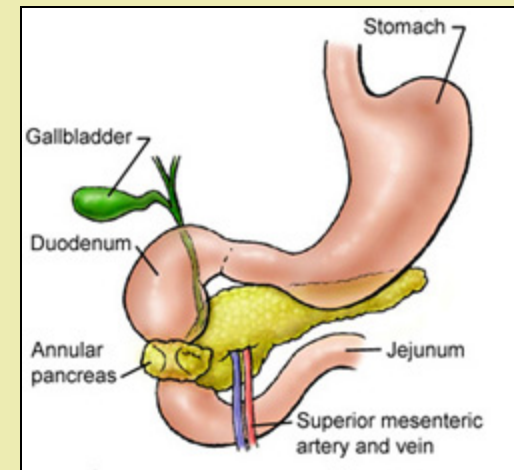

DEVELOPMENT OF SMALL INTESTINE



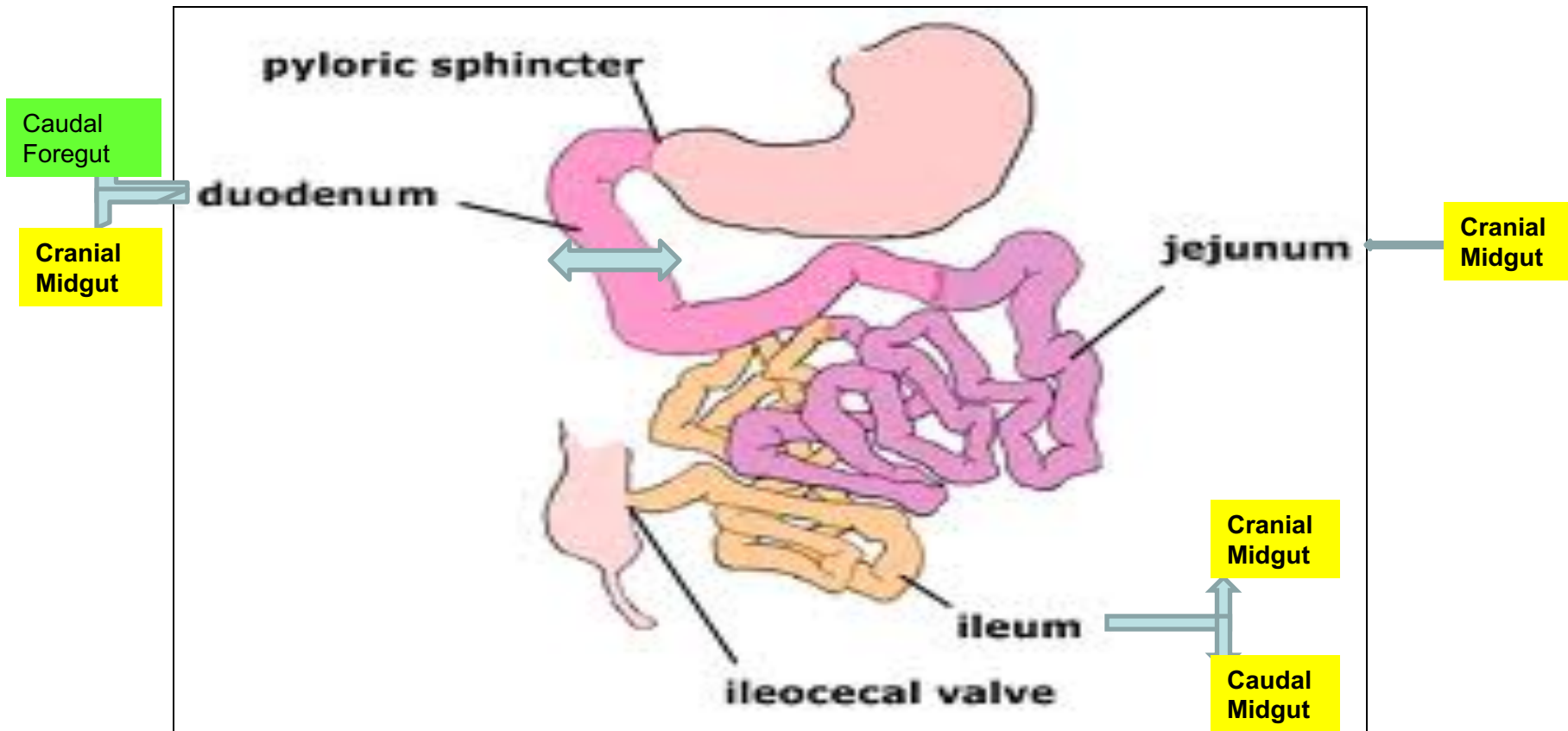

DEVELOPMENT OF SMALL INTESTINE

- Derivatives of cranial part of the midgut loop :
- Distal part of the duodenum.
(proximal part of duodenum is developed from caudal part of foregut)
- Jejunum
- Upper part of the ileum.
- Derivatives of the caudal part of midgut loop :
- Lower portion of ileum.
- Cecum & appendix.
- Ascending colon + proximal 2/3 of transverse colon.
- So, the small intestine is developed from :
- Caudal part of foregut.
- All midgut.
- Midgut is supplied by **superior mesenteric artery (artery of midgut)**.



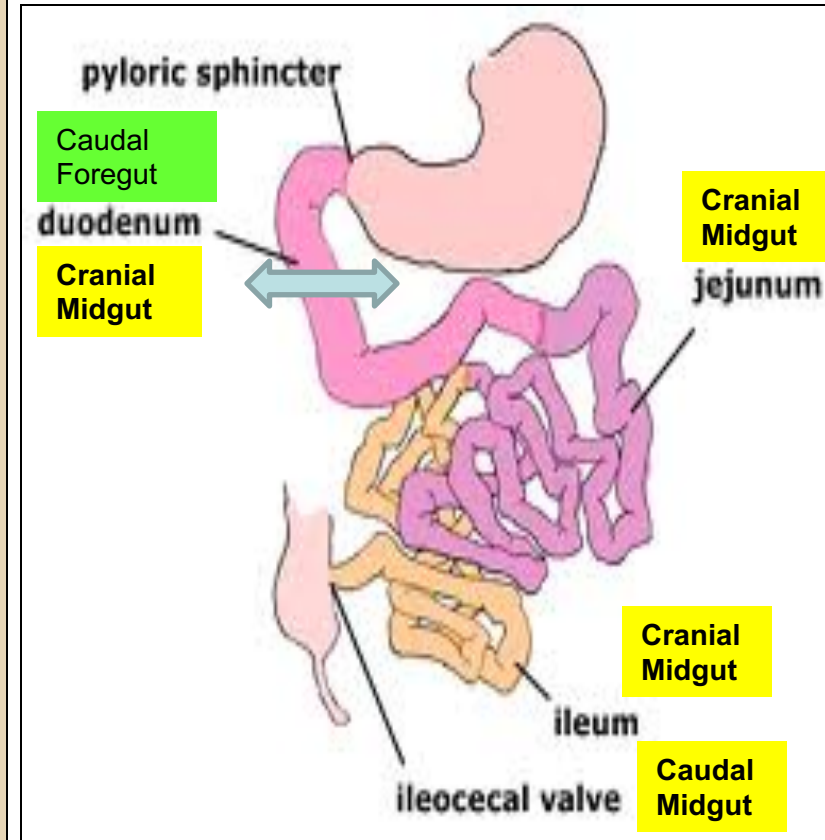

STAGES OF DEVELOPMENT OF SMALL INTESTINE

- **Preherniation stage.**
- **Stage of physiological umbilical hernia.**
- **stage of rotation of midgut loop.**
- **Stage of reduction of umbilical hernia.**
- **Stage of fixation of various parts of
intestine.**

Stages of Preherniation & Physiological umbilical hernia



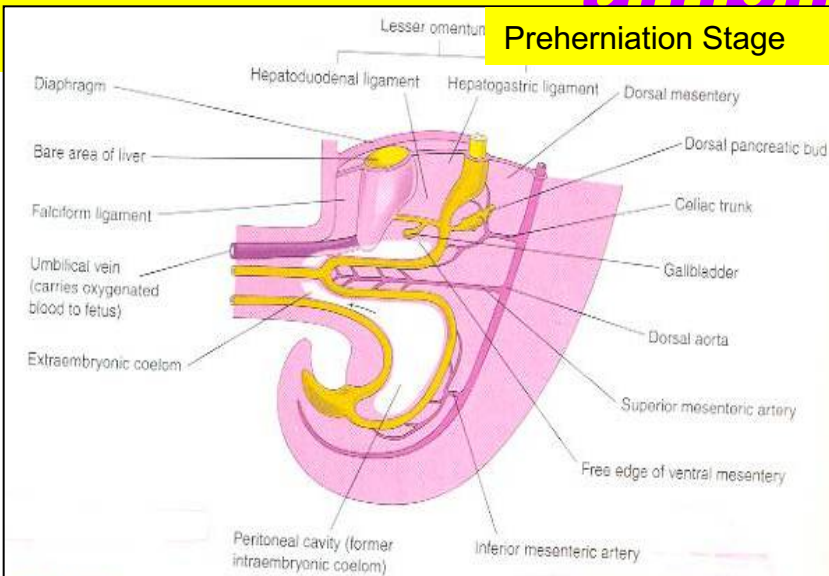

- At the beginning of 6th week, the midgut elongates to form a ventral U-shaped midgut loop.
- Midgut loop communicates with the yolk sac by vitelline duct or yolk stalk.
- As a result of rapidly growing liver, kidneys & gut, the abdominal cavity is temporarily too small to contain the developing rapidly growing intestinal loop.
- So, Midgut loop projects into the umbilical cord ...this is called physiological umbilical herniation (begins at 6th w.).

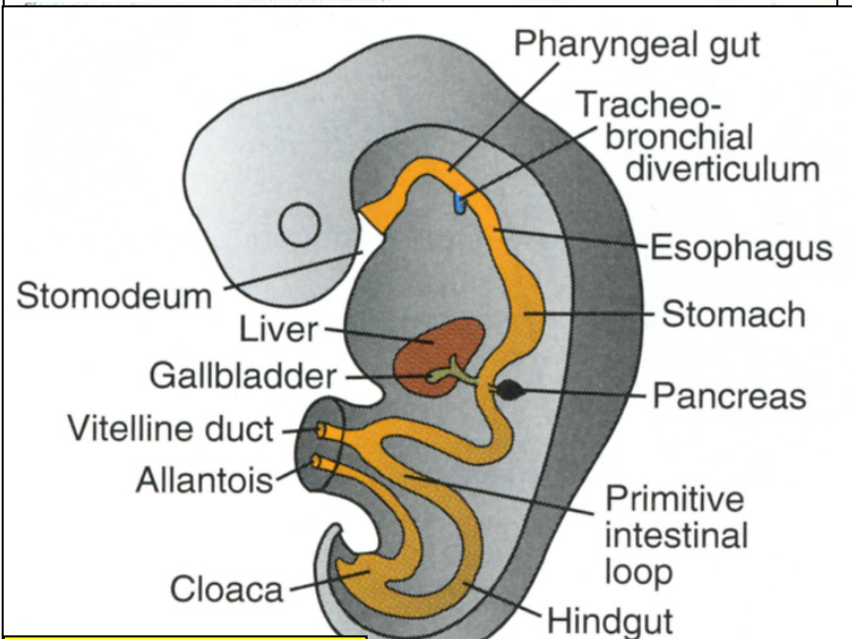

ROTATION OF THE MIDGUT LOOP



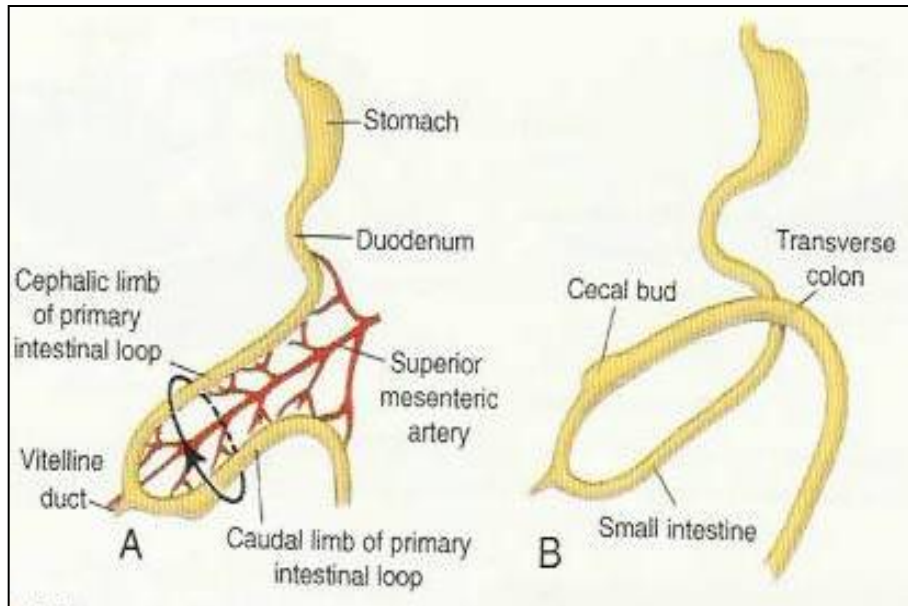

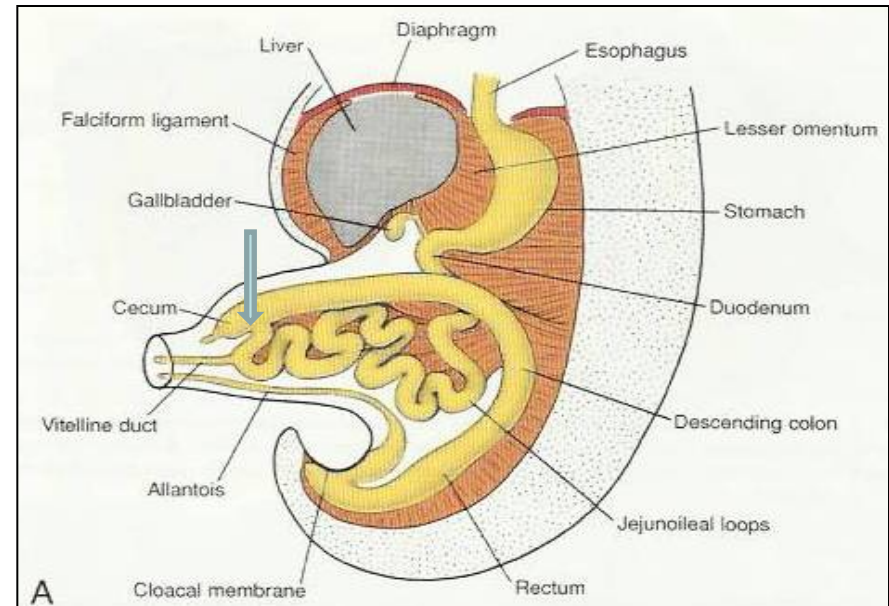

- Midgut loop has a cranial limb & a caudal limb.
- Midgut loop rotates around the axis of the **superior mesenteric artery**.
- Midgut loop rotates first 90 degrees to bring the cranial limb to the right and caudal limb to left during the physiological hernia.
- The cranial limb of midgut loop elongates to form the intestinal coiled loops (jejunum & ileum).
- This rotation is **counterclockwise** and it is completed to 270 degrees, so after reduction of physiological hernia it rotates to about 180 degrees.

RETURN OF MIDGUT TO ABDOMEN



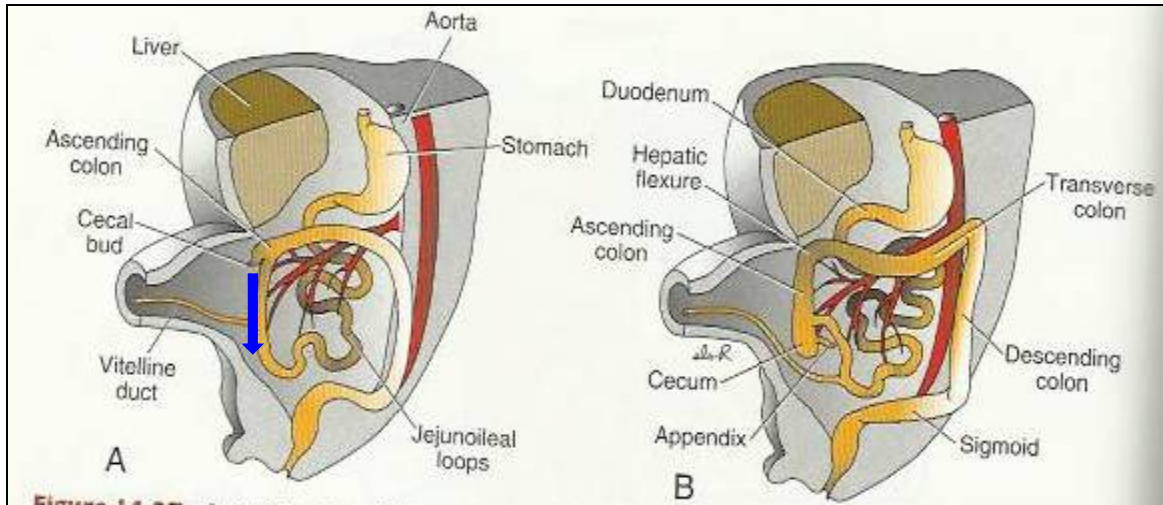

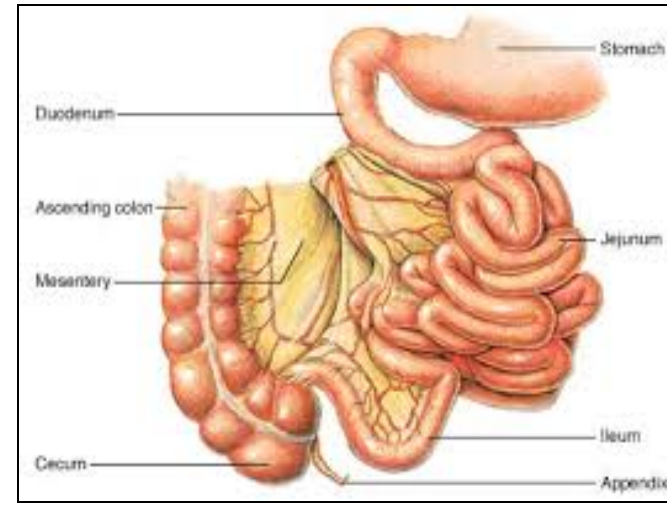

- **During 10th week**, the intestines return to the abdomen due to regression of liver & kidneys + expansion of abdominal cavity. It is called **reduction of physiological midgut hernia**.
- Rotation is completed and the coiled intestinal loops lie in their final position in the left side.
- **The caecum** at first lies below the liver, **but later** it descends to lie in the **right iliac fossa**.

FIXATION OF VARIOUS PARTS OF INTESTINE



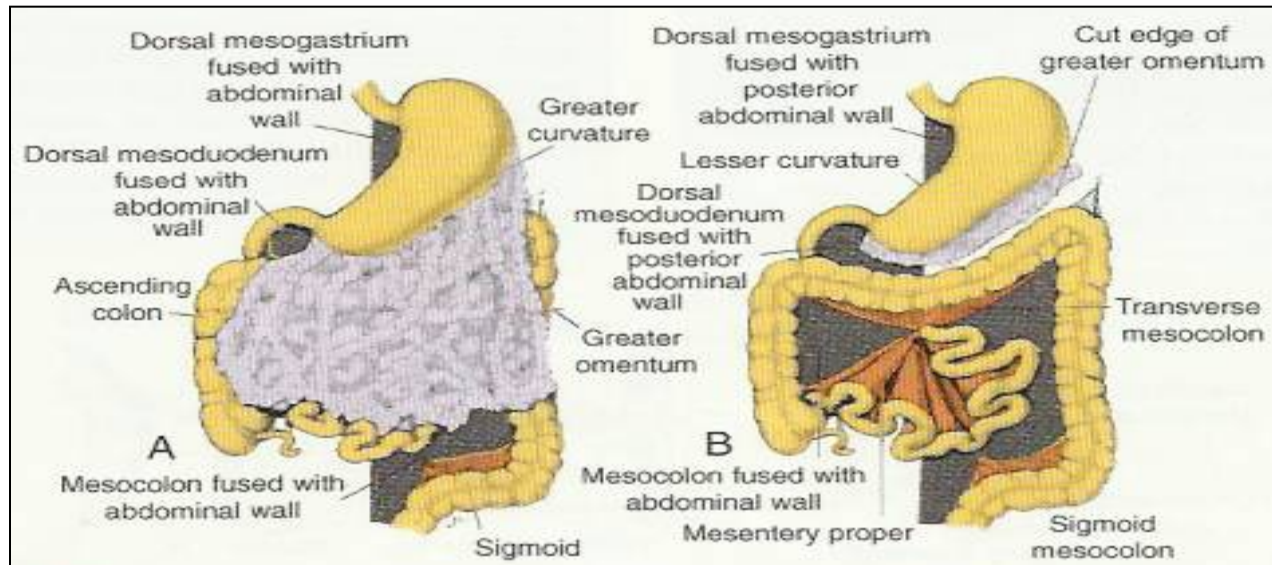

- The mesentery of jejunoileal loops is at first continuous with that of the ascending colon.
- When the mesentery of ascending colon is absorbed and fuses with the posterior abdominal wall, the mesentery of small intestine becomes fan-shaped and acquires a new line of attachment to posterior abdominal wall that passes from duodenojejunal junction to the ileocecal junction.
- This mesentery allows free movement for small intestine.

FIXATION OF VARIOUS PARTS OF INTESTINE

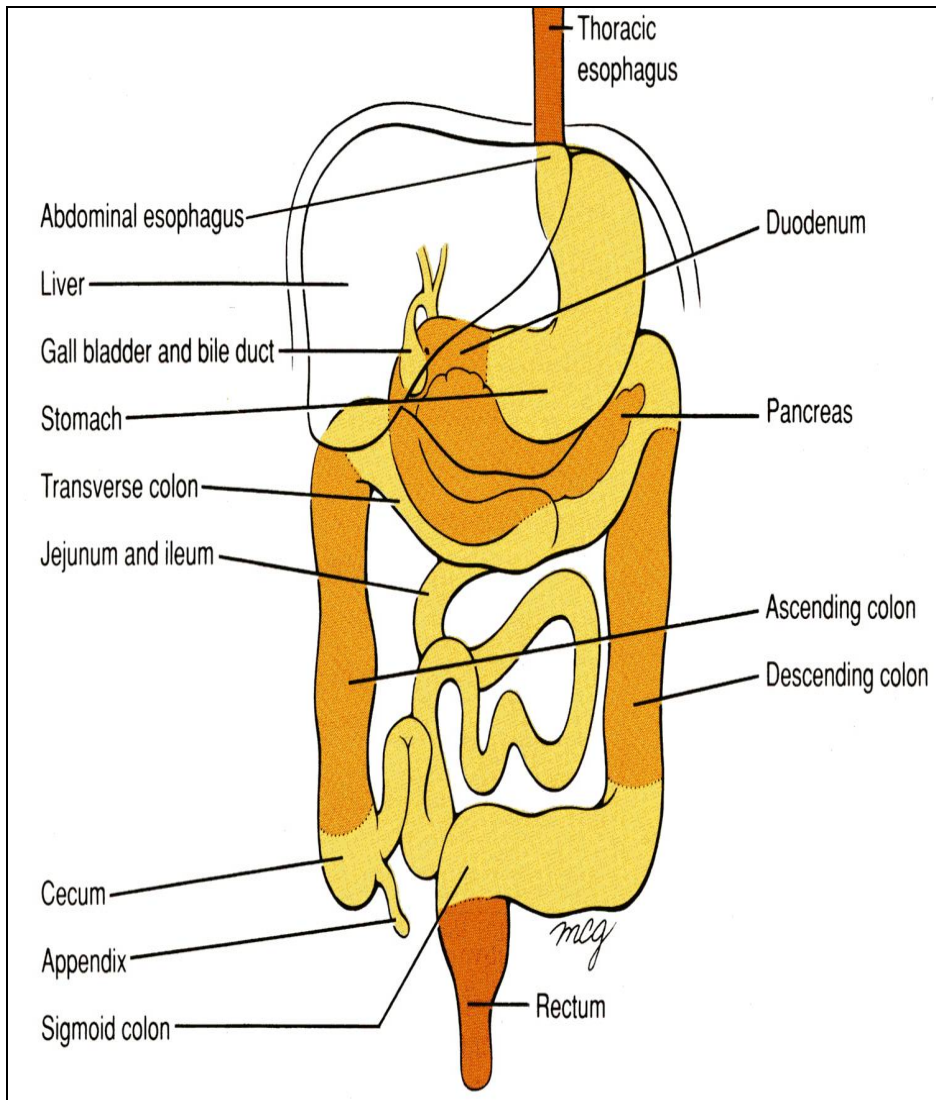

➤ The enlarged colon presses the duodenum & pancreas against the posterior abdominal wall.

➤ **Most of duodenal mesentery** is absorbed, so most of duodenum (except for about the first 2.5 cm derived from foregut) & pancreas become retroperitoneal.

• The **duodenum** is the **most fixed part** of small intestine and has **no mesentery**, only partially covered by peritoneum.

Congenital Omphalocele



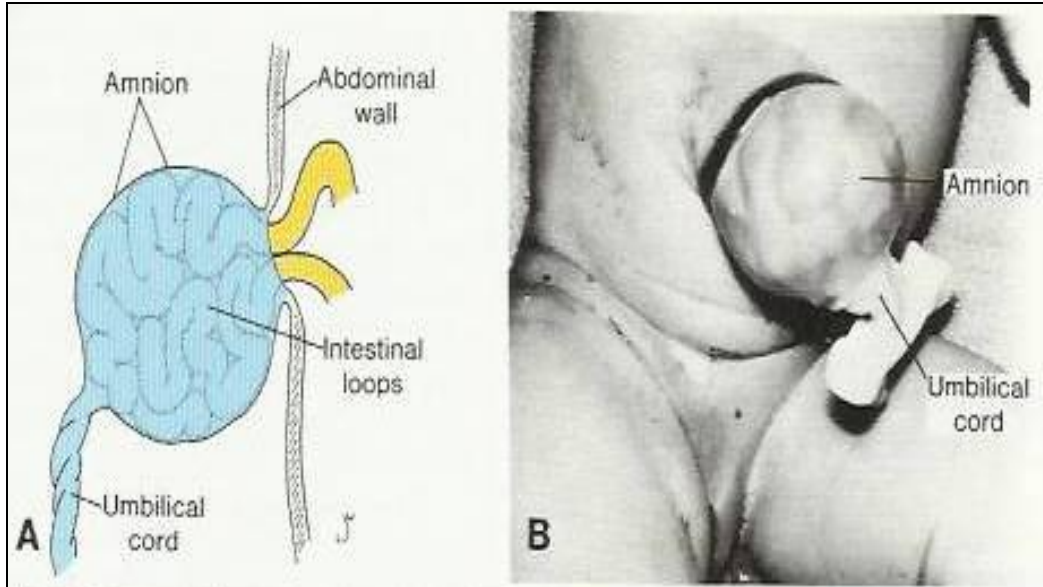

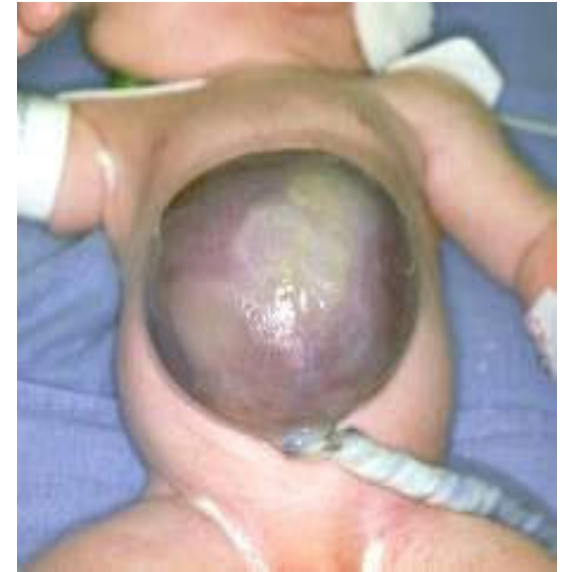

- It is a persistence of herniation of abdominal contents into proximal part of umbilical cord due to failure of reduction of physiological hernia to abdominal cavity at 10th week.
- Herniation of intestines occurs in 1 of 5000 births – herniation of liver & intestines occurs in 1 of 10,000 births.
- It is accompanied by **small abdominal cavity.**
- The hernial sac is covered by the **epithelium of the umbilical cord/or the amnion.**
- Immediate surgical repair is required.

Congenital Umbilical Hernia

- The intestines return to abdominal cavity at 10th week, but herniate through an imperfectly closed umbilicus
- It is a common type of hernia.
- The herniated contents are usually the greater omentum & small intestine.
- The hernial sac is covered by skin & subcutaneous tissue.
- It protrudes during crying, straining or coughing and can be easily reduced through fibrous ring at umbilicus.
- Surgery is performed at age of 3-5 years.



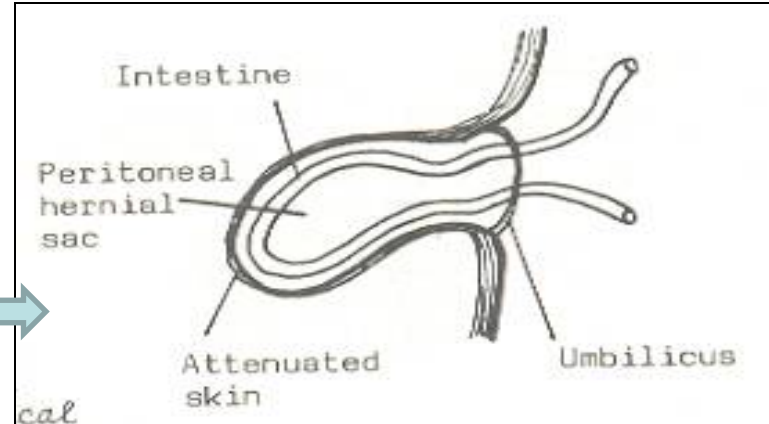

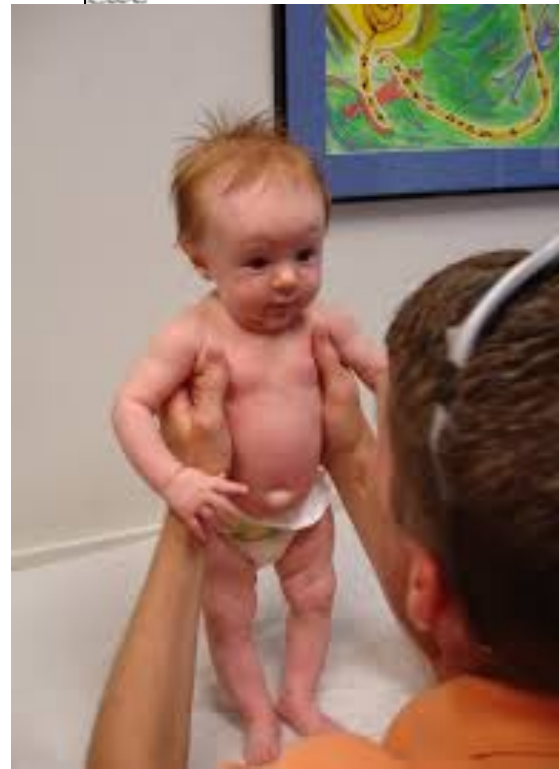

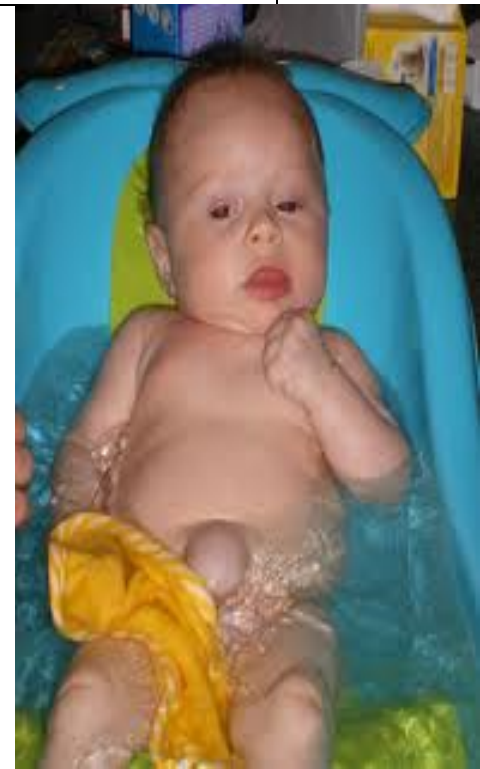

Ileal (Meckel's) Diverticulum



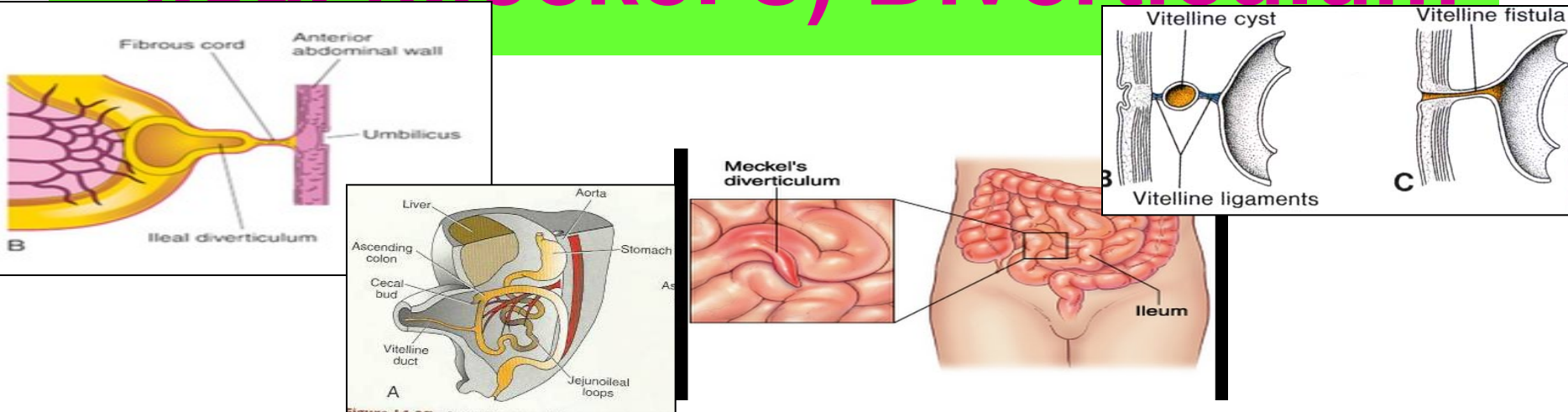

- It is one of the most common anomalies of the digestive tract, present in about 2% -4% of people, more common in males.
- **It is a small pouch from the ileum**, and may contain small patches of gastric & pancreatic tissues causing ulceration, bleeding or even perforation.
- It is the remnant of proximal part **nonobliterated part of yolk stalk** (or vitelline duct).
- **It arises from antimesenteric border of ileum**, 1/2 meter from ileocecal junction.
- It is sometimes becomes **inflamed** and causes **symptoms that mimic appendicitis**.
- It may be connected to the umbilicus by a fibrous cord, **or** the middle portion forms a cyst **or** may remain patent forming the fistula so, faecal matter is carried through the duct into umbilicus.

THANK YOU

SUMMARY

- **The foregut gives rise to :**
- **Duodenum** (proximal to the opening of the bile duct).
- **Pancreas.**
- **Biliary apparatus.**
- **The pancreas develops from :**
- Dorsal & ventral pancreatic buds that develop from **the endodermal lining of the caudal part of foregut.**

SUMMARY

- The midgut gives rise to small intestine :

- **Duodenum** (distal to bile duct).

- **Jejunum & ileum.**

- **physiological umbilical hernia :**

The midgut forms a U-shaped intestinal loop that herniates into the umbilical cord during 6th week.

- **Omphalocele** results from failure of return of the intestine into the abdomen.

- **Yolk stalk:** A narrow tube present in the early embryo that connects the midgut of the embryo to the yolk sac outside the embryo through the umbilical opening.

- It is usually obliterated, but a remnant of it may persist: most commonly as a finger-like protrusion from the small intestine known as **Meckel's diverticulum.**

- **Ileal diverticula** are common; however, only a few of them become inflamed and produce pain.