بسم الله الرحمن الرحيم





ENDOCRINOLOGY

Calcium Homeostasis Hypo and hyper-parathyroidism

Dr. Abeer Al-Ghumlas
M.B.B.S., MSc. Physiology
Ph-D. Physiology

Objectives

At the end of this lecture you should be able to:

- List the functions of calcium
- Describe calcium metabolism
- Describe physiology of bone
- Understand and explain hormonal regulation of calcium metabolism
 - Parathyroid hormone
 - Calcitonin
 - Vitamine D₃
- Understand hypo and hyper-parathyroidism

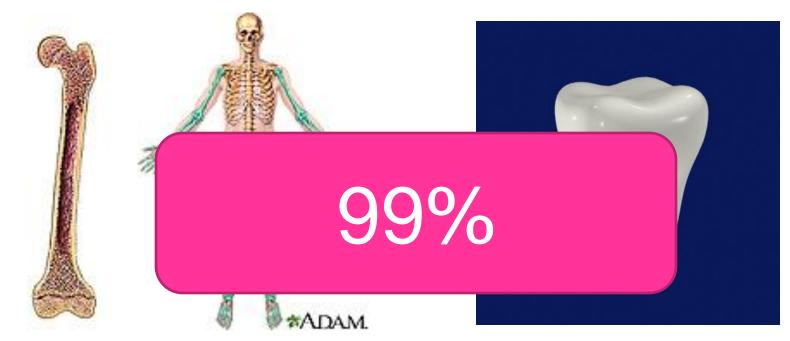

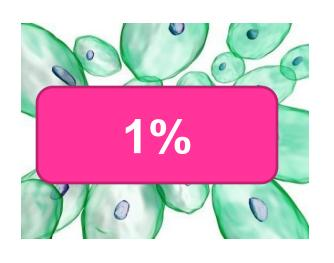

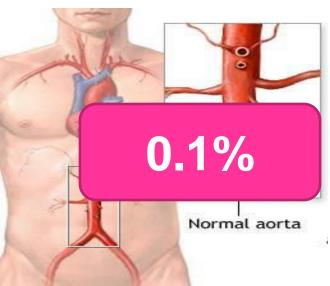



Distribution of Ca++ in Body

- Skeleton & Teeth
- ICF (Endoplasmic Reticulum)
- ECF

Body Content and Tissue Distribution of Calcium and Phosphorus in a Healthy Adult		
	Calcium	Phosphorus
Total Body Content Relative Tissue Distribution (% of total body content)	1,300 g	600 g
Bones and teeth	99%	86%
Extracellular fluid	0.1%	0.08%
Intracellular fluid	1.0%	14%

Distribution of Ca⁺⁺ in ECF

■ Total plasma calcium= 9-10.5 mg/dl

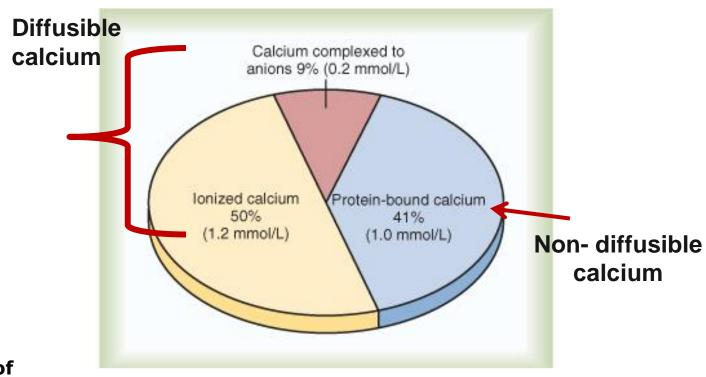

■ Total conc of calcium in ECF= 10 mg/dl 5m mEq/L 2.5 mmol/L

Protein-bound calcium:

- Most of this calcium is bound to <u>albumin</u> & much smaller fraction is bound to <u>globulin</u>
- •Binding of calcium to albumin is pH-dependent
- Acute respiratory alkalosis increases calcium binding to protein thereby decreases ionized calcium level
- Alkalosis | Ionized Ca²⁺
- Acidosis | Ionized Ca²⁺

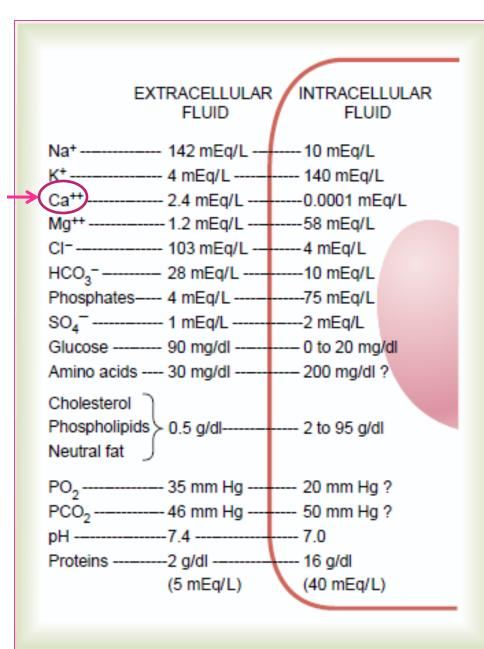

Plasma Calcium

9-10.5 mg/dl

Non Diffusible = 41%

Diffusible = 59%

- Complexed 9 %
 - Ionized 50%

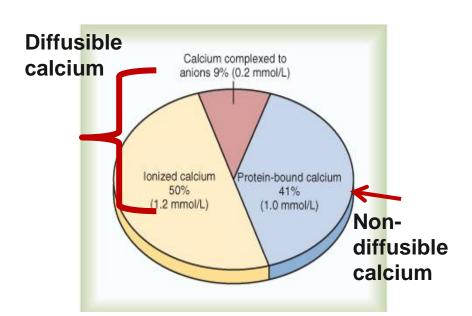

Physiological importance of Calcium

- Calcium salts in bone provide structural integrity of the skeleton
- Calcium ions in extracellular and cellular fluids is essential to normal function for the biochemical processes
 - Neuoromuscular excitability
 - Hormonal secretion
 - Enzymatic regulation
 - Blood coagulation
 - Second messenger.

Phosphate

- Phosphorous is an essential mineral necessary: for ATP and cAMP second messenger systems
- Phosphate plasma concentration is around 4 mg/dL.
- Forms:
 - Ionized (diffusible) → around 50% of total
 - un-ionized (non-diffusible) and protein- bound (50%)
- Calcium is tightly regulated with Phosphorous in the body.

Calcuim metabolism cont...

Source

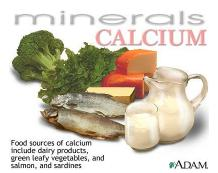



- •Milk
- dairy products
- •Fish

Daily requirements

•Infants & adults: 12.5 -25 mmol/day

- Pregnancy,
- lactation
- •after menopause:

25-35 mmol/day

Absorption

- Duodenum: active transport
- •small intestine: concentration gradient

Calcium Metabolism in an adult human

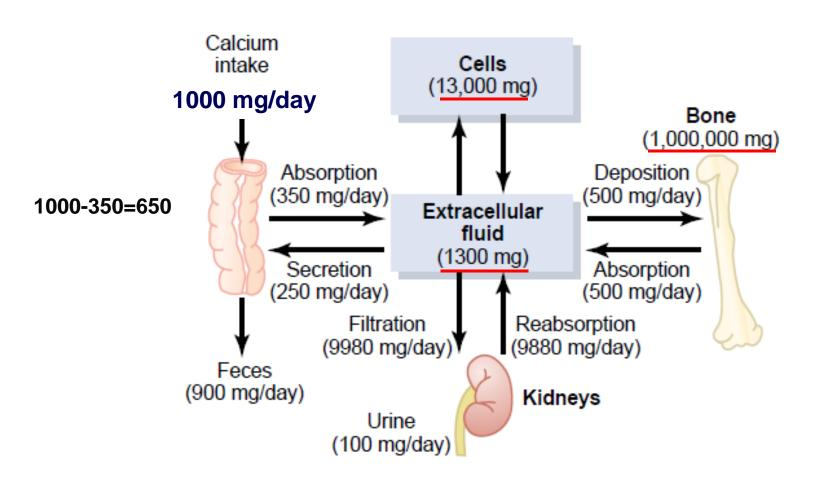

Bone composition

Organic Matrix

- Collagen Fibers (95%)
- Ground Substance (5%)
 - ECF
 - Proteoglycans

Bone Salts

- Salts of Ca++ & PO4⁻
- In the form of
 Hydroxyapatite crystals (99%)
 Ca₁₀(PO₄)₆(OH)₂
 Mg, Na, K, Carbonate ions

Tensile force

Compressional force

Composition of bones

Inorganic Constituents of Bone		
Constituent	% of Total Body Content Present in Bone	
Calcium Phosphate Carbonate Magnesium Sodium Water	99 86 80 50 35 9	

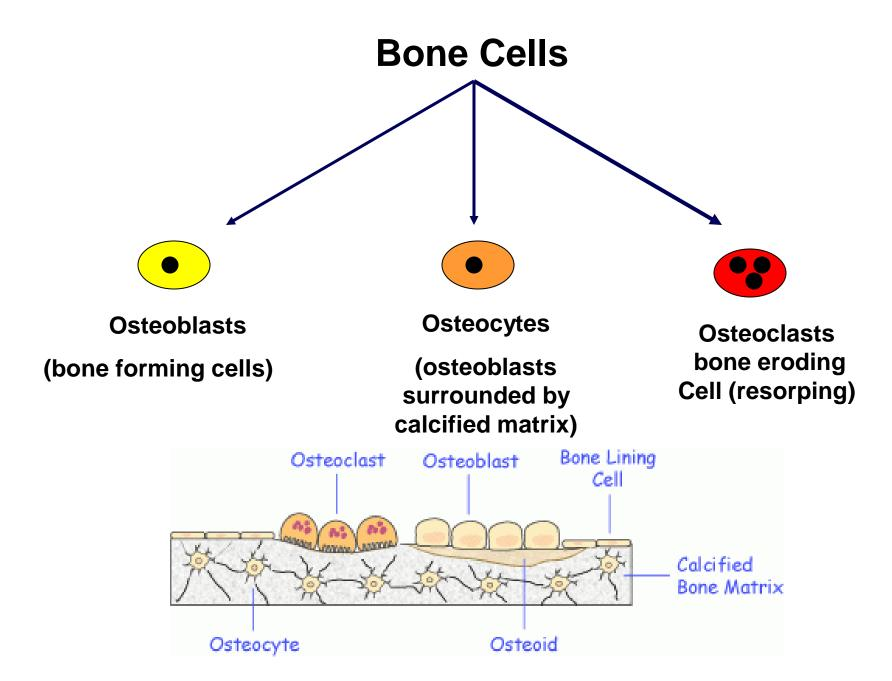

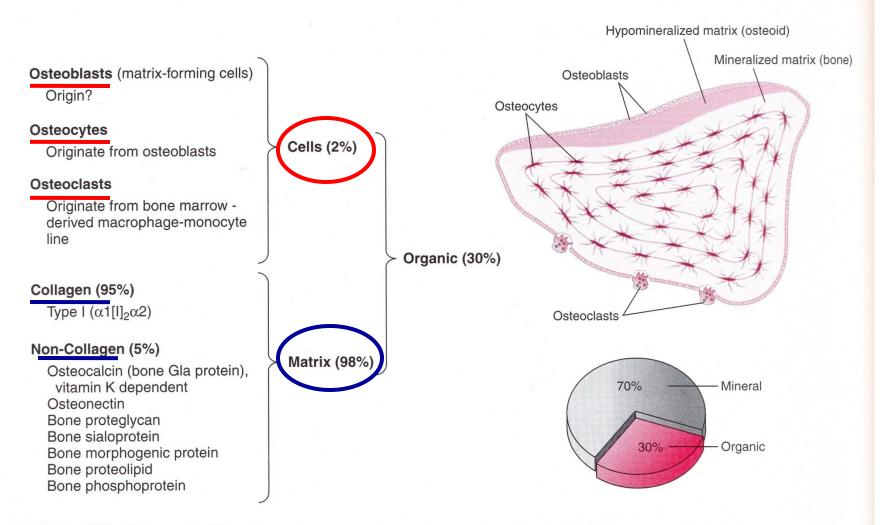

Figure 8.1 The composition of bone.



Regulation of Calcium level

REGULATION OF PLASMA CALCIUM AND PHOSPHATE CONCENTRATIONS

- □ Nonhormonal Mechanisms Can Rapidly Buffer Small Changes in Plasma Concentrations of Free Calcium
- □ Hormonal Mechanisms Provide High-Capacity, Long-Term Regulation of Plasma Calcium and Phosphate Concentrations

Tetany 9-10.5 mg/dl Renal stone

Calcium Metabolism in an adult human

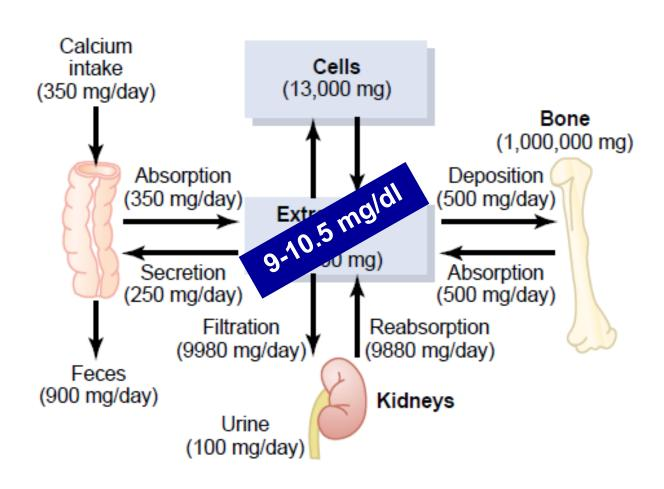

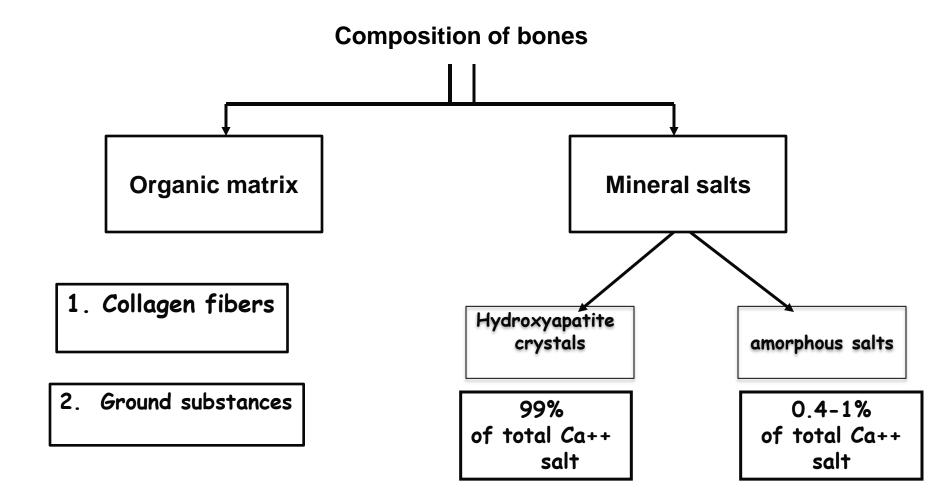

Bone composition

(2) Bone Salts

- □ Hydroxyapatite crystals [In the form of Hydroxyapatite crystals Ca₁₀(PO₄)₆(OH)₂]
- ☐ Mg, Na, K, Carbonate ions
- ☐ Amorphous salts:
 - A type of exchangeable calcium
 - Play role in rapid regulation of ionized
 Ca++ level in ECF
 - 0.4-1% of total bone Ca++
 - always in equilibrium with Ca2+ in ECF

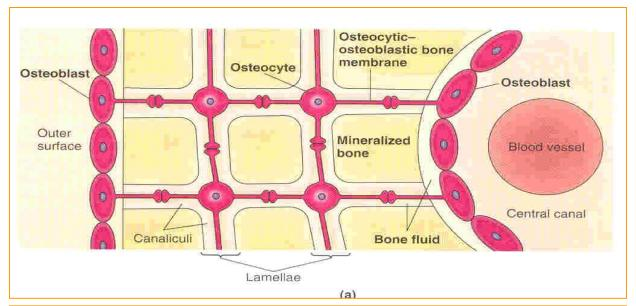

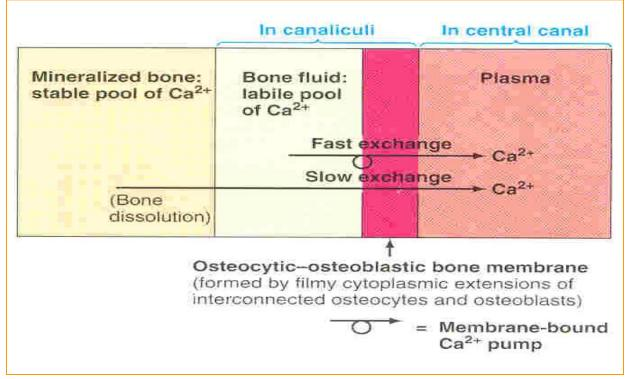

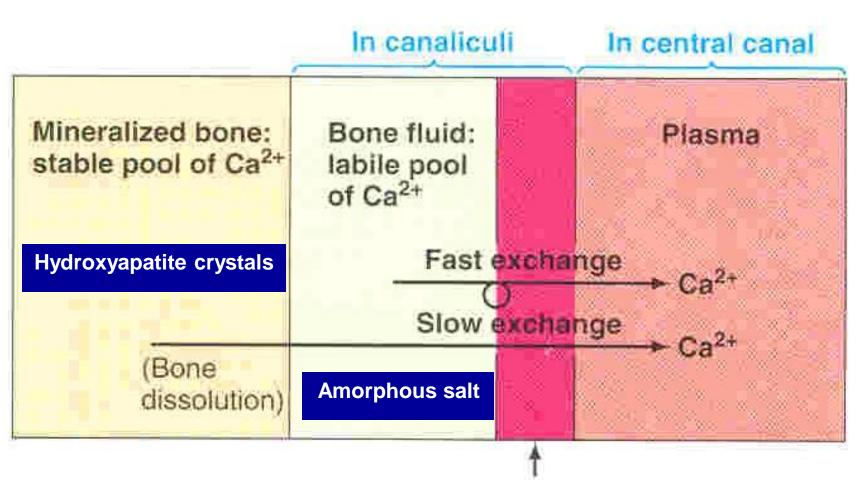

Osteocytic-osteoblastic bone membrane (formed by filmy cytoplasmic extensions of interconnected osteocytes and osteoblasts)

Three Hormones

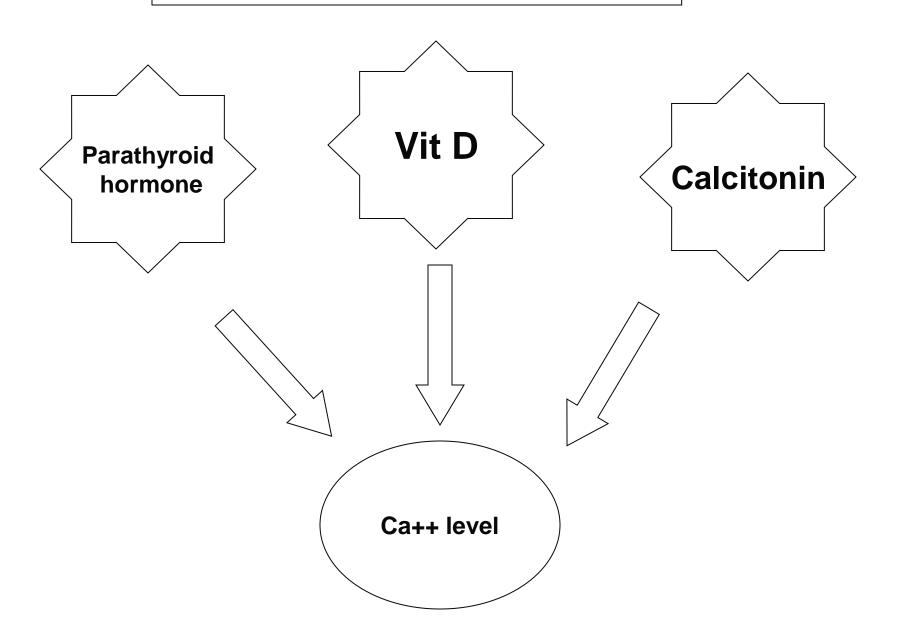

Vitamin D 1,25 Dihydroxycholecalciferol (Vit D) Sunlight Skin 7-Dehydrocholesterol Cholecalciferol (vitamin D₃) dietary intake Vitamin D₃ (fish, meat) Vitamin D₂ (supplements) Liver 25-hydroxyvitamin D₃ 1,25-dihydroxyvitamin D₃ 1α-hydroxylasde Maintains calcium balance Kidney in the body

Vitamin D

1.Intestinal tract.



Has a potent effect to increase calcium & phosphate absorption

2.Renal

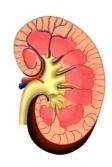

Increases Renal calcium and Phosphate absorption

3.Bone



Bone absorption

Increase calcium blood level

Effects of Vitamin D on Bone & Its Relation to Parathyroid Hormone Activity.

- -Vitamin D in *smaller quantities*:
- promotes *bone calcification* (by 个 calcium and phosphate absorption from the intestine and enhances the mineralization of bone.
- The administration of <u>extreme</u> quantities of vitamin D causes <u>absorption of bone</u>:
- * by facilitating PTH action on bones.
- * number & activity of esteoclasts.

Vitamin D

4- stimulates differentiation of immune cells.

□Control of Vit D:

- 1- low Ca++ ions
- 2- prolactin
- 3-PTH

All stimulate renal \uparrow 1,alpha hydroxylase.

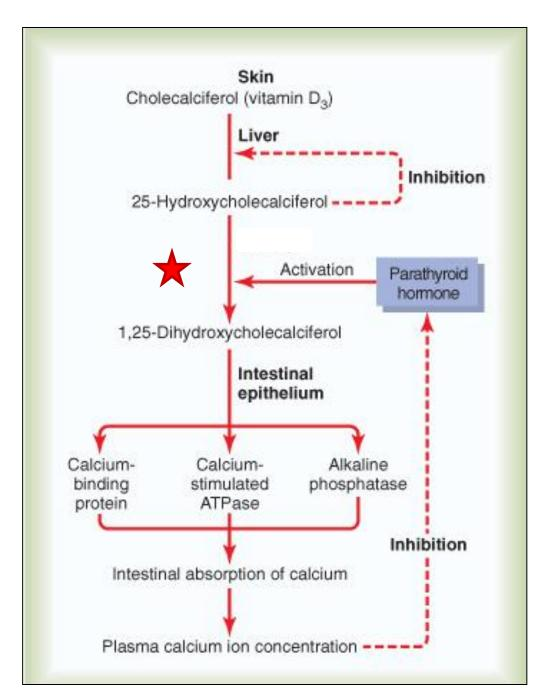

Regulation of Calcium level ♦ Plasma calcium ↑ Plasma PTH ↑ Renal 1α-hydroxylase activity ↑1,25-(OH)₂ D₃ formation ↑ Plasma 1,25-(OH)₂ D₃ Kidneys Bone ↑ Phosphate **↑** Calcium promotes PTH reabsorption reabsorption action Intestine ↓ Urinary excretion ↑ Phosphate **↑** Calcium of phosphate absorption absorption ↓ Urinary excretion of calcium

↑ Plasma phosphate

♠ Plasma calcium

Parathyriod gland

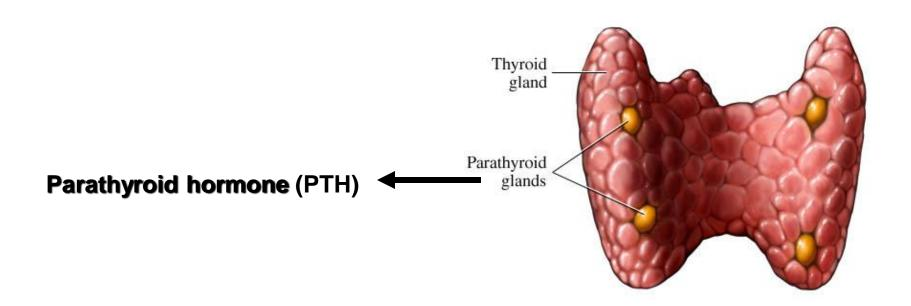

Parathyroid hormone (PTH)

- Source: Parathyroid gland
- Polypeptide hormone: (84 aa)
- Molecular Weight: 9500
- Half Life: 10 min
- Mechanism of action: acts via 2nd messenger mechanism utilizing cAMP
- Actions: Bone Kidney Intestine

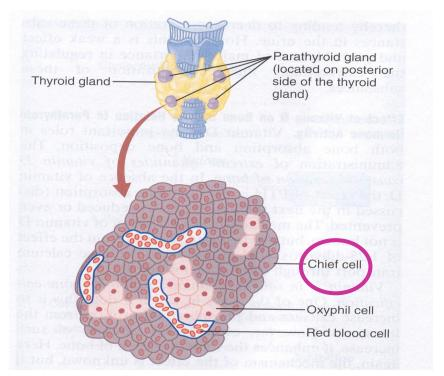

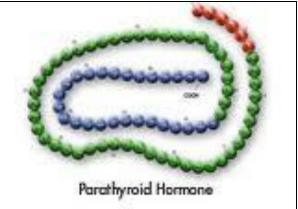

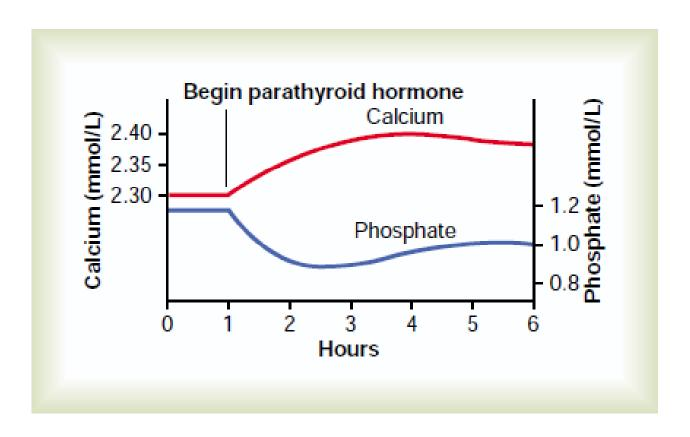

Figure 79-10

Approximate changes in calcium and phosphate concentrations during the first 5 hours of parathyroid hormone infusion at a moderate rate.

Parathyroid hormone (PTH)

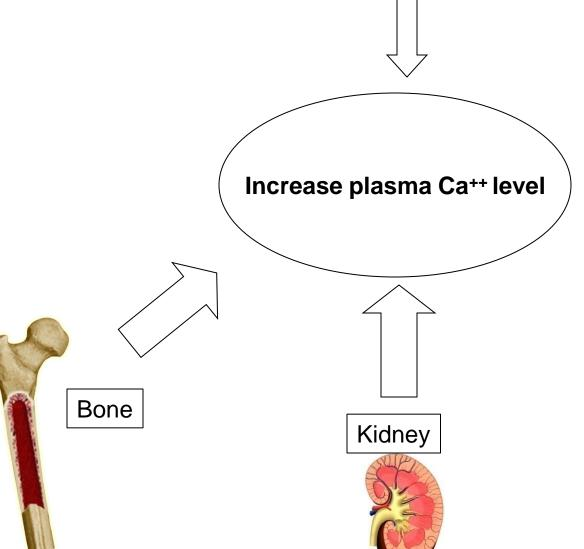

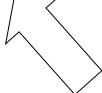

Intestine

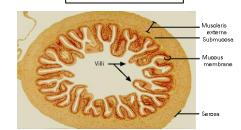

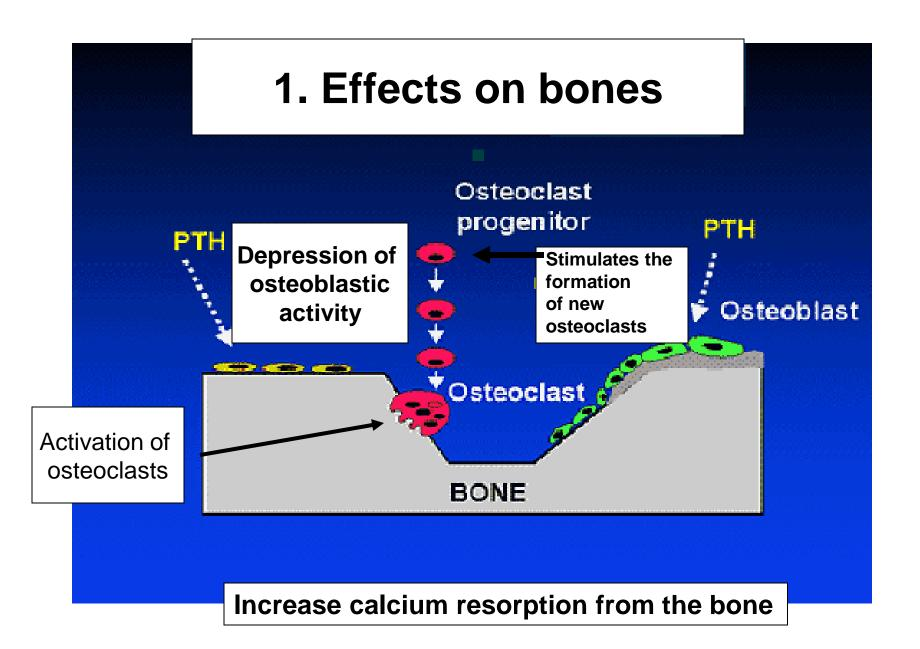

2. Effects on Kidneys

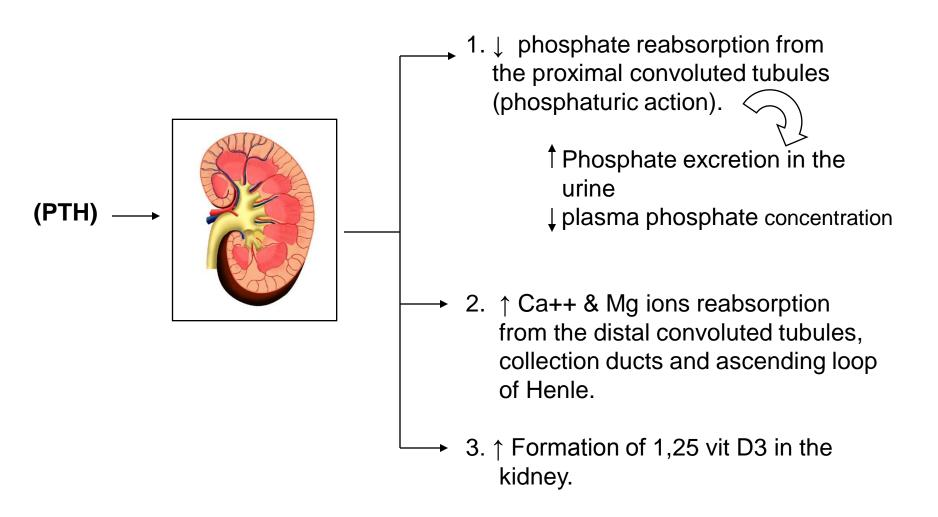

3. Effects on intestine

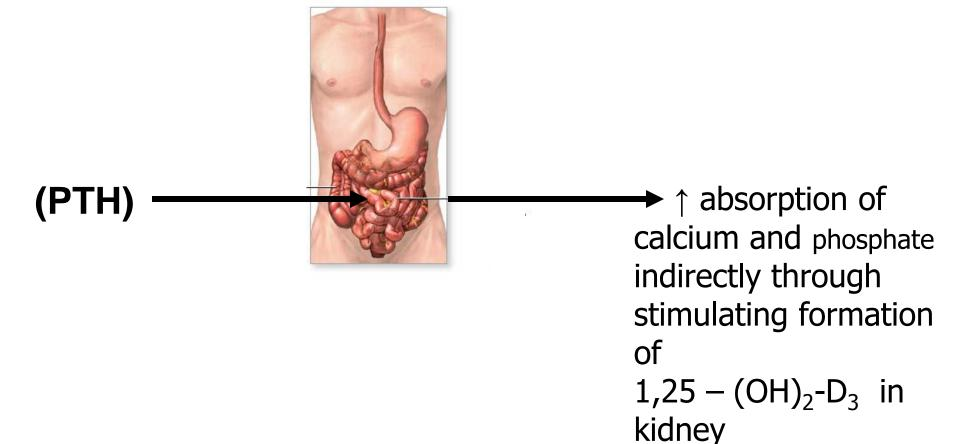

Parathyroid hormone (PTH)

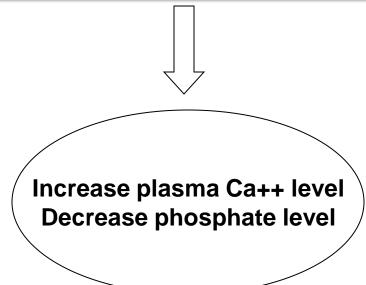

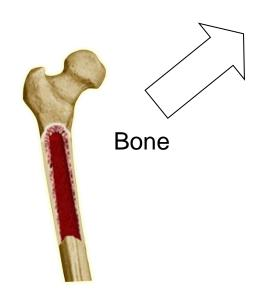

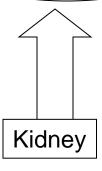

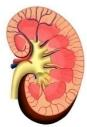

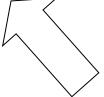

Intestine

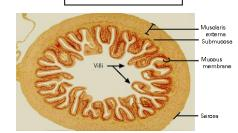

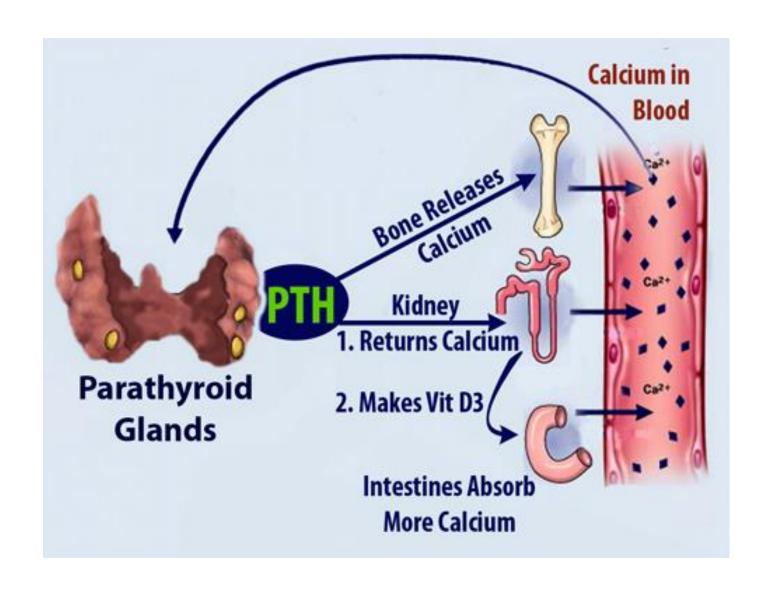

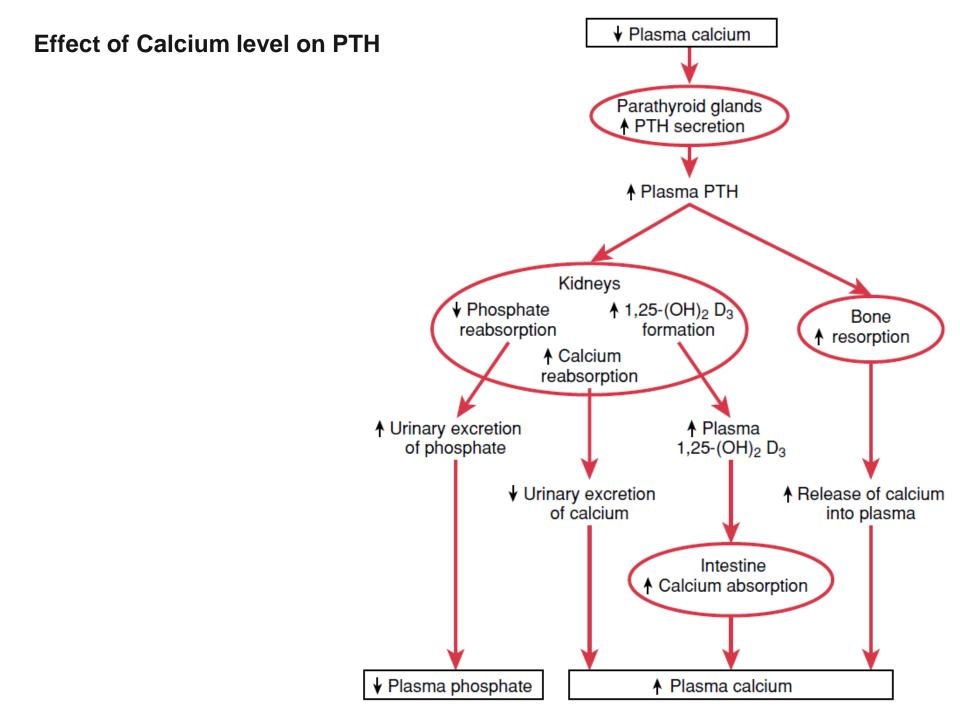

Parathyriod gland

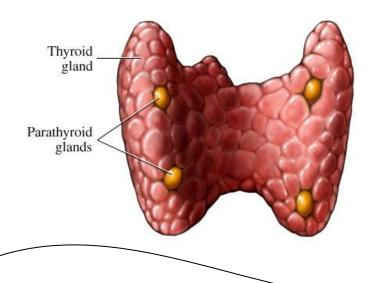

It is essential for life

Calcitonin

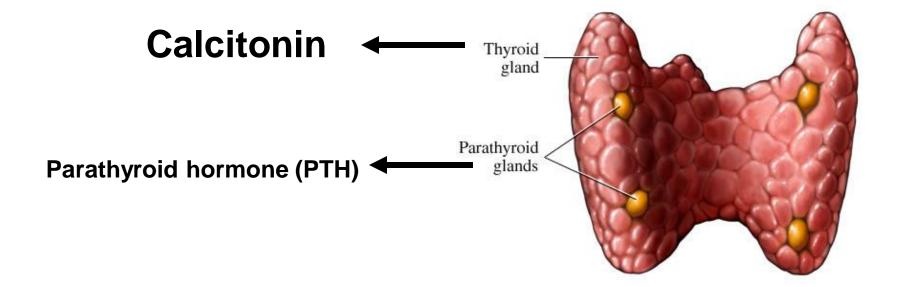

Calcitonin

- □ Source: Secreted by the parafollicular cells (C cells) of the thyroid gland.
- ☐ Nature: 32 amino acid peptide.
- □Function:
 - Decrease blood Ca++ level very rapidly within minutes.
 - Opposite effect to PTH
 - ☐ Stimulus for secretion: Increased plasma calcium concentration

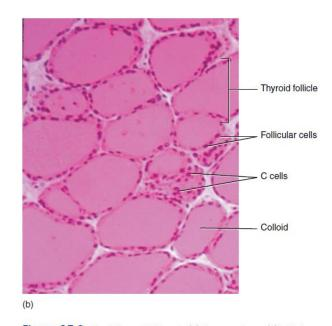

Figure 17.8 The Thyroid Gland. (a) Gross anatomy; (b) histology.

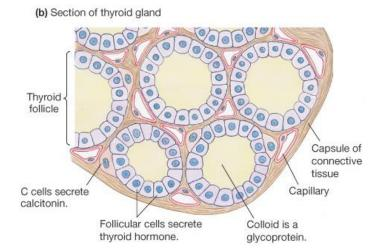

Actions:

Calcitonin

On bone

7 1

[1] Ca++ deposition of bone

Plasma calcium concentration

[2] Inhibits Bone resorption:

inhibition of osteoclasts

↓ formation of osteoclasts

On kidney

 $\downarrow\downarrow$ Ca++ reabsorption

↑↑ Ca++ excretion (in addition to phosphate)

Effect of Calcium level on calcitonin

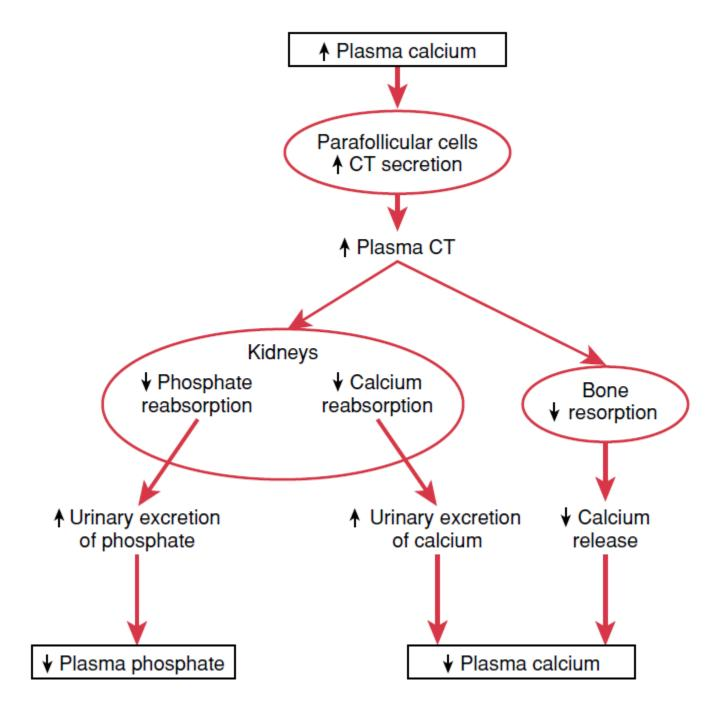

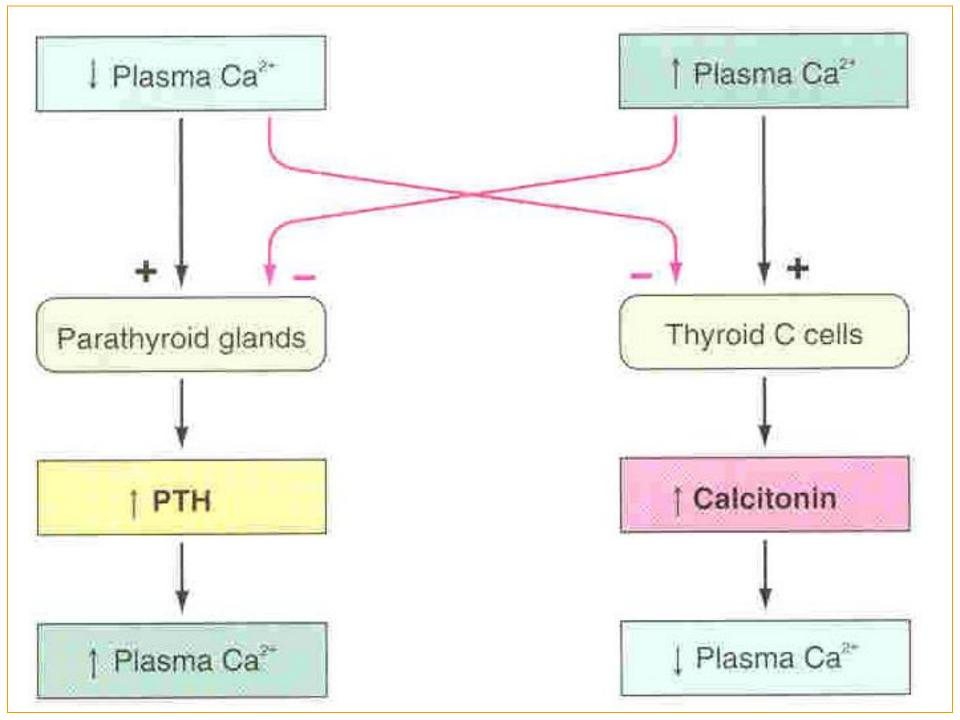

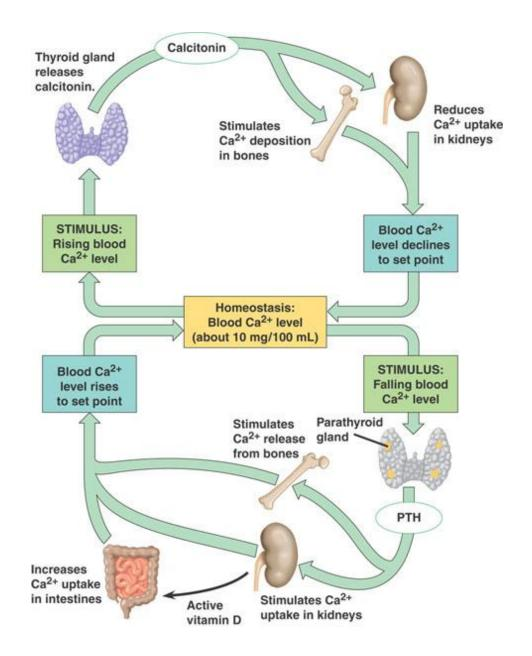

Abnormalities:

Rickets

Osteomalacia

Osteoporosis

Hypo/hyperparathyroidism

□ Rickets (In children)

Cause:

lack of vitamin D leading to calcium/phosphate deficiency in ECF

•Occur in the spring???

·Features:

- -Low plasma calcium and phosphate
- -Weak bones
- -Tetany
- Treatment of Rickets: supplying adequate <u>calcium</u> and <u>phosphate</u> in the diet and, administering large amounts of <u>vitamin D</u>.

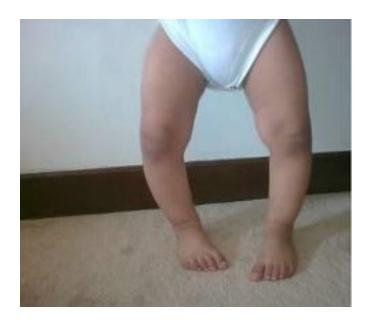





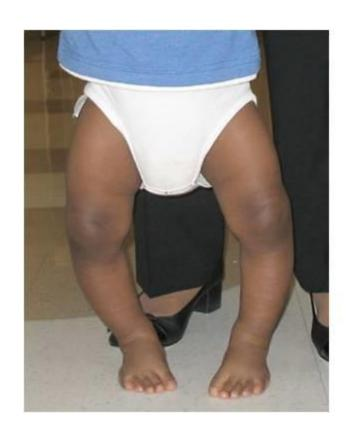

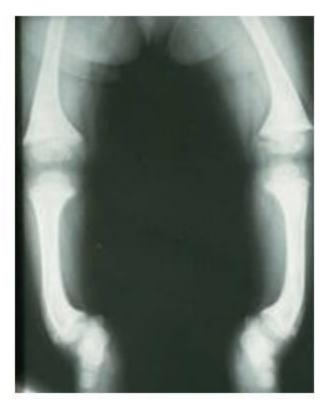

Tetany in Rickets

early stages:

- no tetany
- (PTH stimulate osteoclastic absorption of bone)
- ECF Calcium level is normal

When the bones finally become exhausted of calcium

Calcium level falls rapidly.

blood level of calcium falls below 7 mg/dl

- → signs of tetany: (positive Chvostek's sign)
- →Death: tetanic respiratory spasm

positive <u>Chvostek's sign</u> is facial nerve irritability/spasms elicited by tapping the nerve

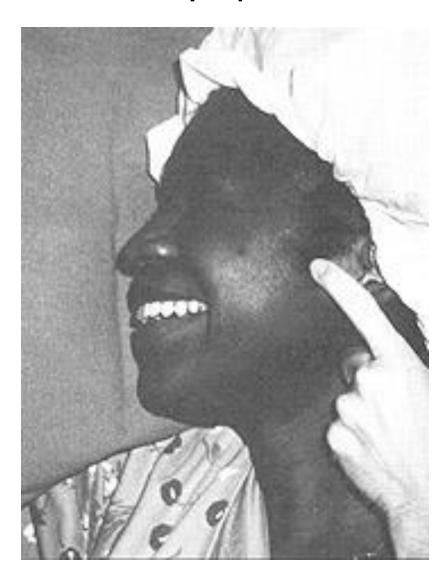

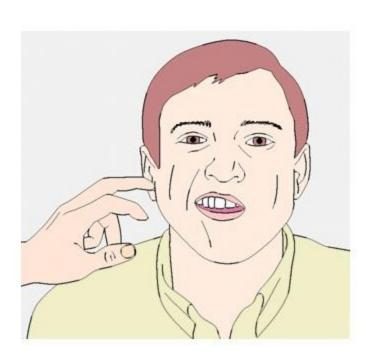

- ☐ Osteomalacia-"Adult Rickets". (rare).
- serious deficiencies of both vitamin D and calcium occasionally occur as a result of <u>steatorrhea</u> (failure to absorb fat).
- Poor absorption of vitamin D and calcium
- almost never proceeds to the stage of tetany but often is a cause of severe bone disability.

□ Osteomalacia-"Renal Rickets".

- It is a type of Osteomalacia due to prolonged kidney disease
- Failure of the damaged kidney to form.....

Bone composition

- **Organic Matrix**
 - Collagen Fibers (95%)
 - Ground Substance (5%)
 - ECF
 - Proteoglycans

- **Bone Salts**

- Salts of Camineralization
- In the bone of
In adequate boxyapatite crystals

 $Ca_{10}(PO_4)_6(OH)_2$

Mg, Na, K, Carbonate ions



- Rickets
- Osteomalacia





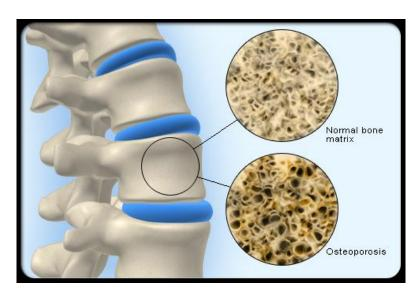



□ Osteoporosis

- Osteoporosis is the most common of all bone diseases in adults, especially in old age.
- results from equal loss of both <u>organic bone</u> <u>matrix</u> and <u>minerals</u> resulting in loss of <u>total bone</u> <u>mass</u> and strength
- the cause of the diminished bone:
 - the osteoblastic activity in the bone is usually less than normal so the rate of bone osteoid deposition is depressed.
 - excess osteoclastic activity.

Osteoporosis

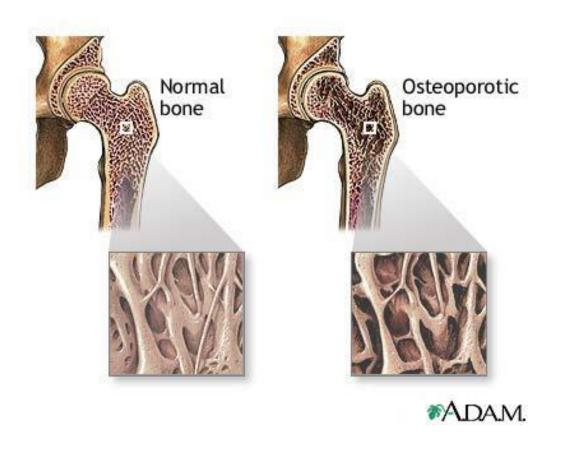

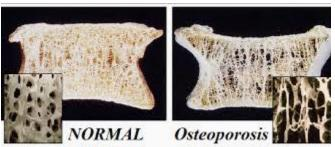

Osteoporosis

- □ causes of osteoporosis:
- (1) lack of physical stress
- (2) malnutrition
- (3) lack of vitamin C
- (4) postmenopausal lack of estrogen
- (5) old age
 - (6) Cushing's syndrome

□ symptoms of osteoporosis

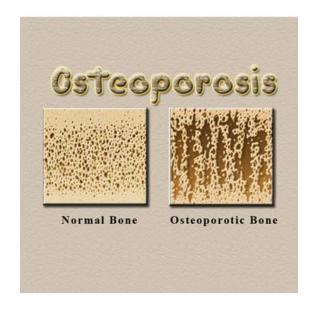

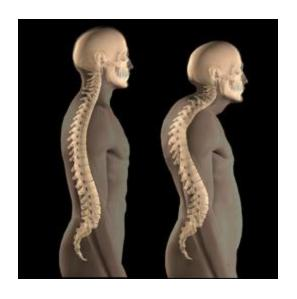

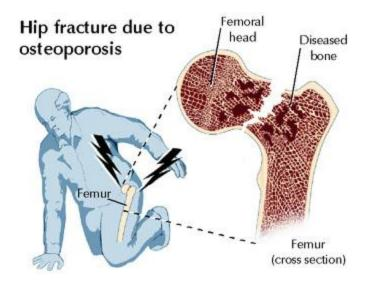

Osteoporosis

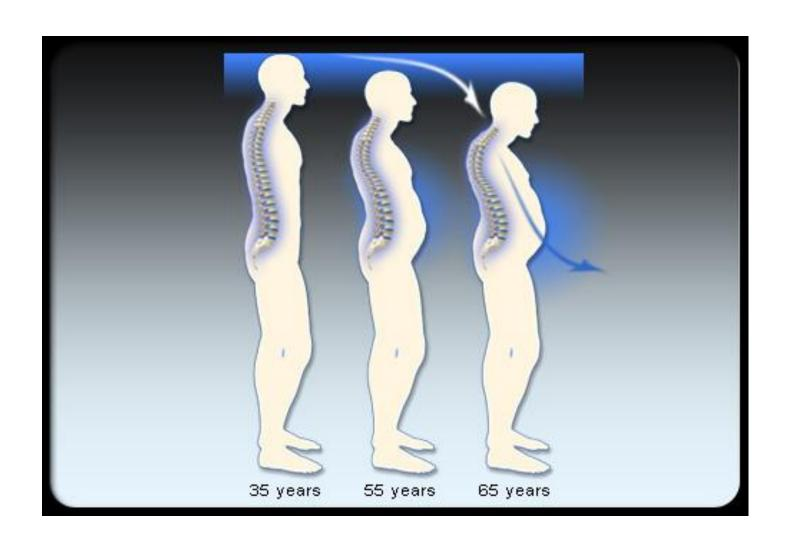

Bone composition

Organic Matrix

- Collagen Fibers / hine,

- Ground Subst of (5%)

• ECF

• Protection

• Protection

• Bryate salts

In alequals of Ca++ & PO4
In the form of

Hydroxyapatite cryst

• (BO) (OH)₂ $Ca_{10}(PO_4)_6(OH)_2$ Mg, Na, K, Carbonate ions



Osteoporosis



Disorders of parathyroid hormone secretion

Hyperparathyroidism (PTH Excess)

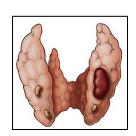

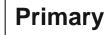

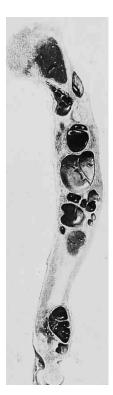

Manifestations:

- •Hypercalcemia ↑ Ca²⁺
- •Hypophosphemia ↓PO⁻₄
- Hypercalciuria
- Demineralisation of bone multiple bone cysts (osteitis fibrosa cystic)
- Broken bones
- † Alkaline phosphatase

Manifestations:

- •CNS depressed
- Peripheral nervous system depressed
- muscle weakness
- Constipation
- Abdominal pain
- Peptic ulcer
- Decrease appetite
- •Depressed relaxation of the heart during systole.
- •Calcium containing stones in kidney
- •Parathyroid poisoning:
 Precipitation of calcium in soft tissues
 occur when Ca²⁺ > 17mg/dl →death

Hyperparathyroidism (PTH Excess)

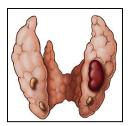

Primary

Secondary (compensatory) Hyperparathyroidism

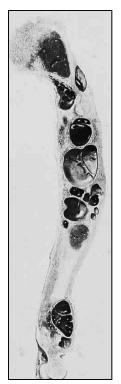

Manifestations:

- •Hypercalcemia ↑ Ca²⁺
- •Hypophosphemia ↓PO⁻₄
- Hypercalciuria
- Demineralisation of bone multiple bone cysts (osteitis fibrosa cystic)
- •Calcium containing stones in kidney
- •Precipitation of calcium in soft tissues occur when $Ca^{2+} > 17mg/dl$.

- •(due to ↓ Ca²⁺ in ECF)
- Causes:
- 1) Low calcium diet
- 2) Pregnancy
- 3) Lactation
- 4) Rickets
- 5) Osteomalcia
- 6) Chronic renal failure ↓ 1,25(OH) – D3 synthesis

Hypoparathyroidism (rare)

causes

- Injury to the parathyroid glands (surgery).
- -Autoimmune.

symptoms (due to hypocalcaemia)

Tingling in the lips, fingers, and toes
Dry hair, brittle nails, and dry, coarse skin
Muscle cramps and pain in the face, hands, legs, and feet
Cataracts on the eyes
Malformations of the teeth, including weakened tooth enamel.
Loss of memory
Headaches

Signs of Hypoparathyroidism

- Tetany can be overt or latent
- Chvostek's sign: Tapping the facial nerve as it emerge from the parotid gland in front of the ear → causes contraction of facial muscles.
- · Trousseau's sign :
- Arresting (stopping) blood flow to the forearm for few minutes (e.g., by sphygmomanometer) -> causes flexion at the wrist, thumb and metacarpophalangeal joints.

Signs of Hypoparathyroidism

- Positive Chvostek's sign(facial muscle twitch)
- Positive Trousseau's sign(carpal spasm)
- Delayed cardiac repolarization with prolongation of the QT interval
- Paresthesia
- Tetany: can be overt or latent

·Treatment:

Calcium carbonate and vitamin D supplements

Trousseau Sign

When an occlusion of brachial artery with a blood pressure cuff:

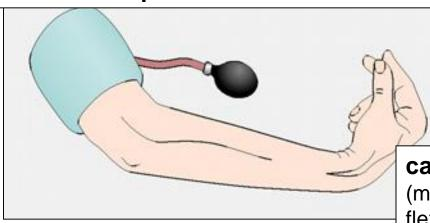

carpal spasms occur.

(metacarpophalangeal and wrist joints are flexed, fingers are adducted)

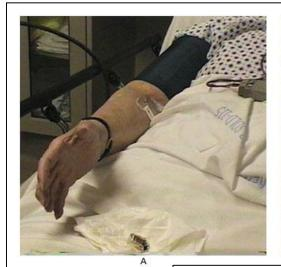

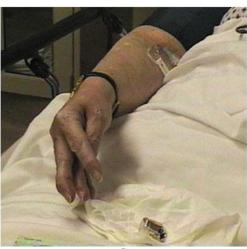

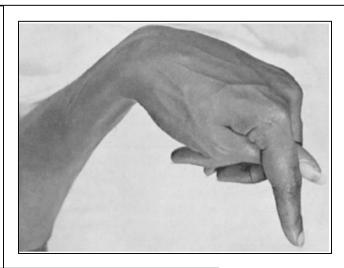

(This is due to enhanced neuromuscular excitability)

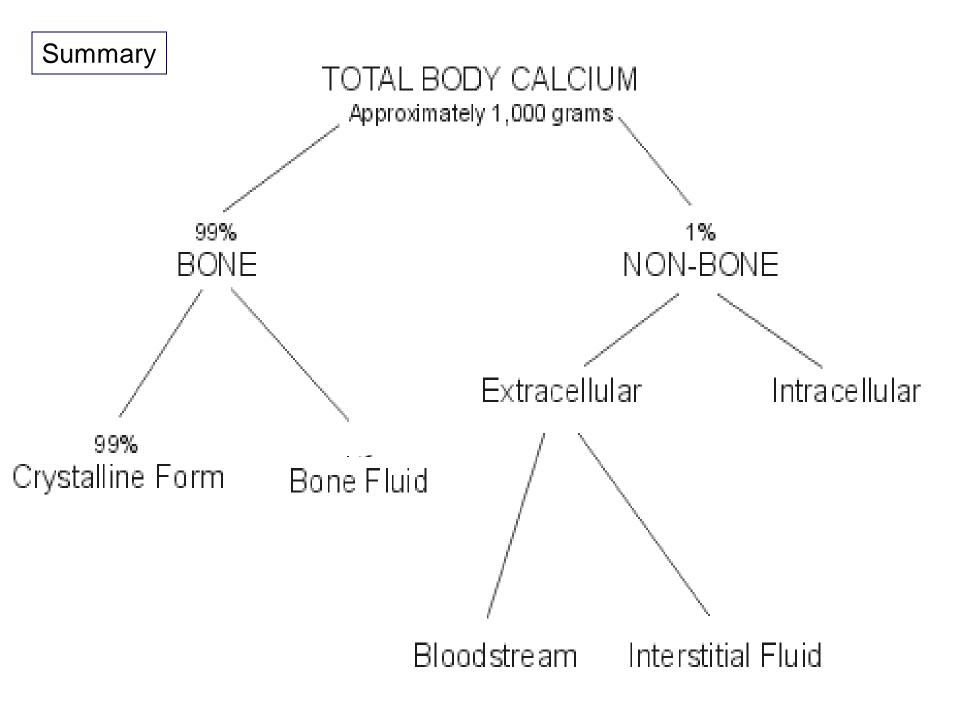

Summary

Three Hormones

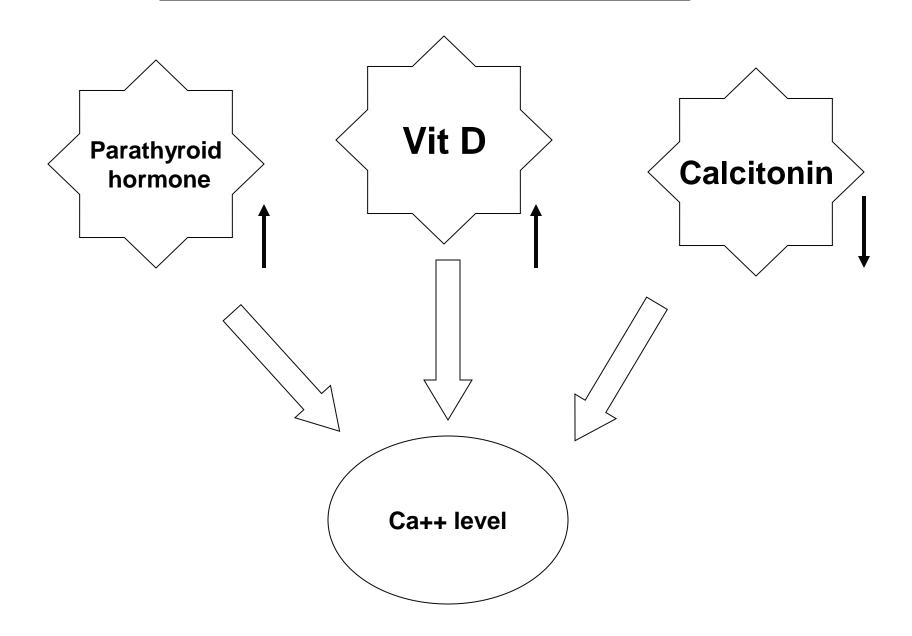

VITAMIN D

Actions:

- Calcium
 - †Absorption from Bone
 - Renal Excretion
 - †Absorption from GIT
- Phosphate
 - †Absorption from Bone
 - Renal Excretion

PARATHORMONE

Targets are Bones & Kidneys

Actions:

- Calcium
 - † Absorption from Bone
 - Renal Excretion
- Phosphate
 - 1 Absorption from Bone
 - 1 Renal Excretion

CALCITONIN

Actions

- > Immediate effect
 - Osteoclastic Activity \
- > Prolonged Effect
 - Formation of new Osteoclasts \
- > Calcium \
- > Phosphate \

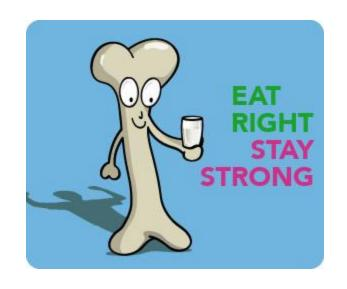

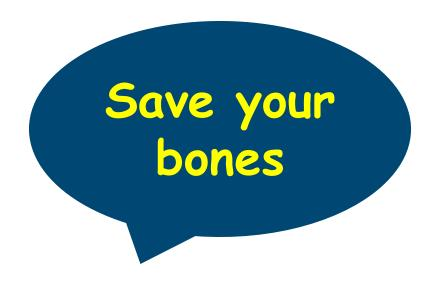









THANK YOU

Dr. Abeer Al-Ghumlas