# ENDOCRINE BLOCK OSPE REVISION

ANATOMY DEPARTMENT

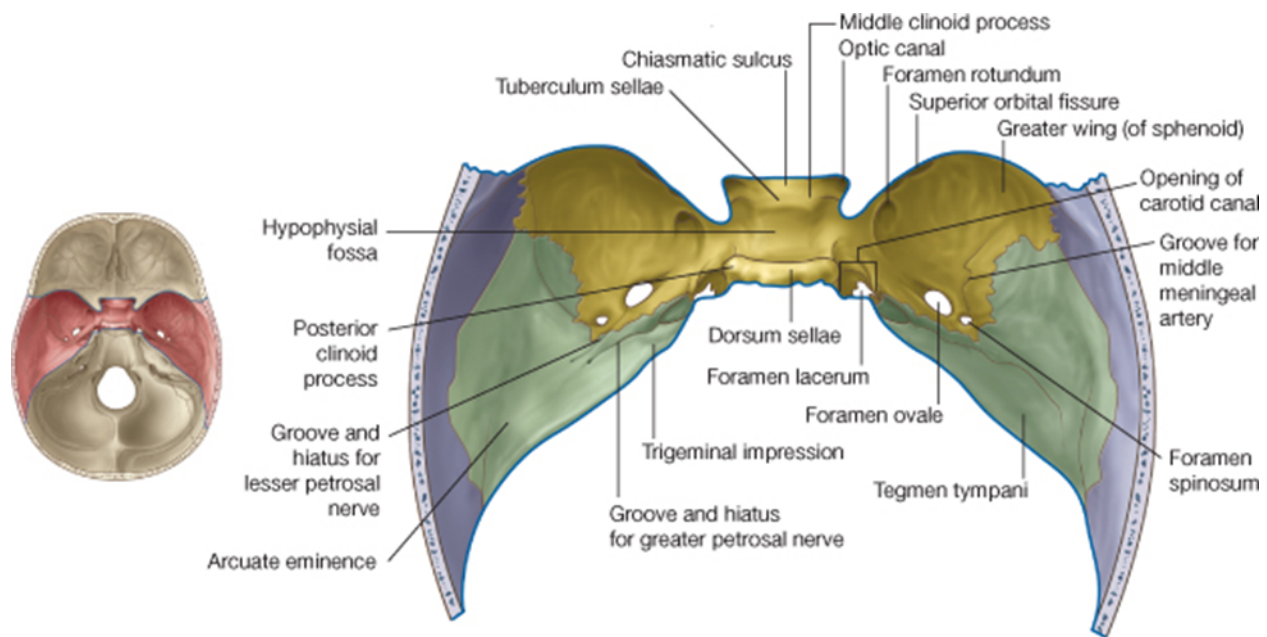

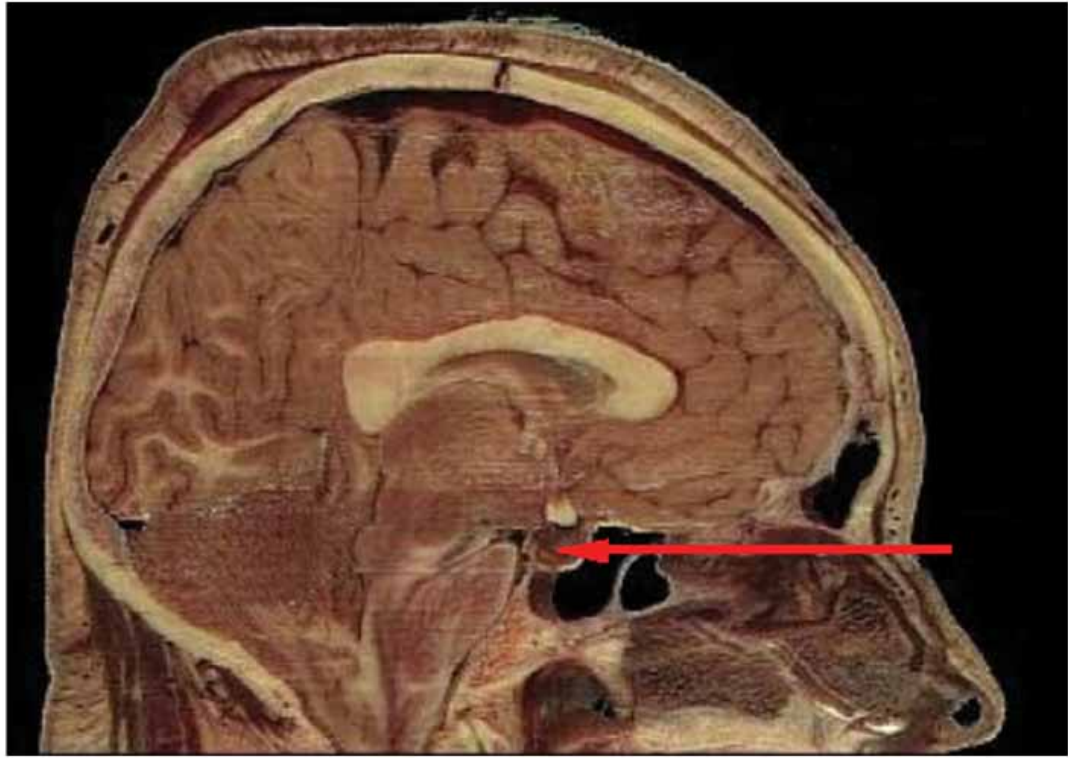

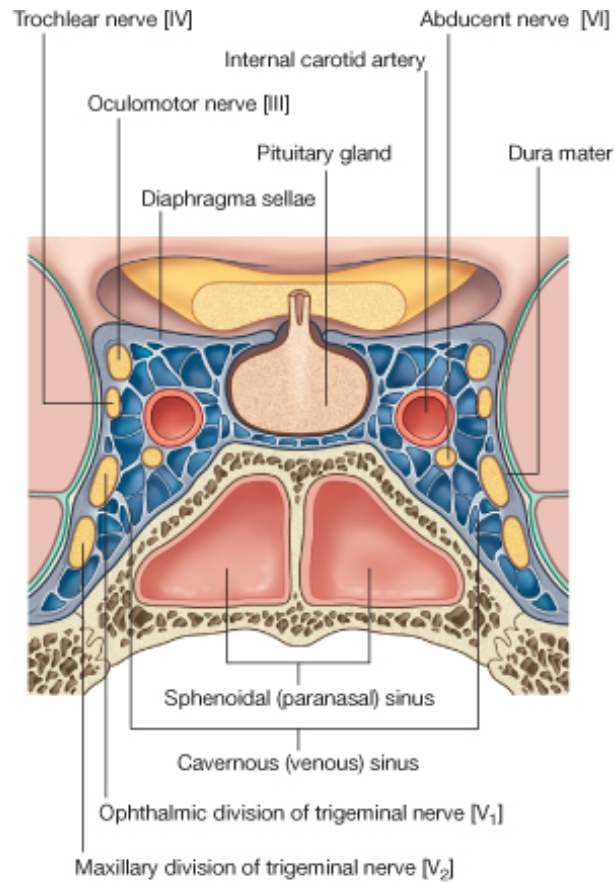

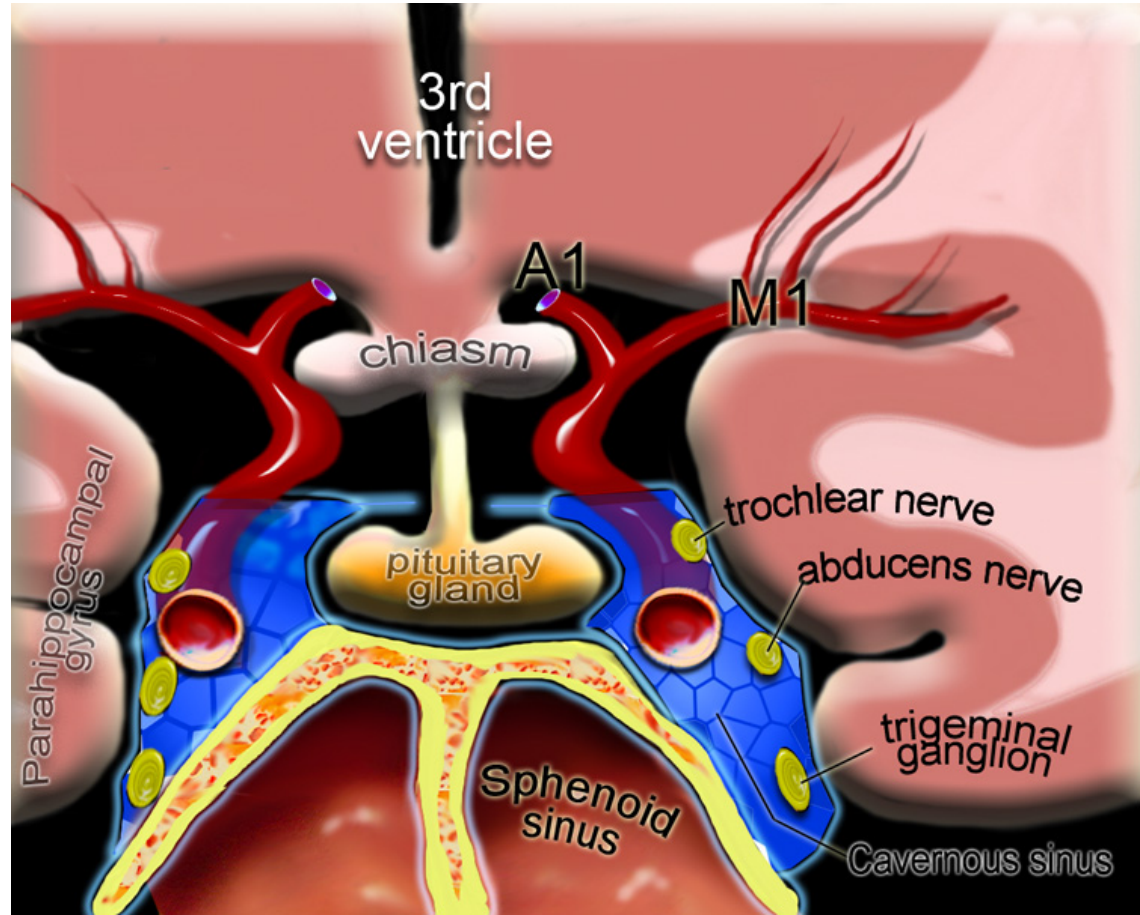

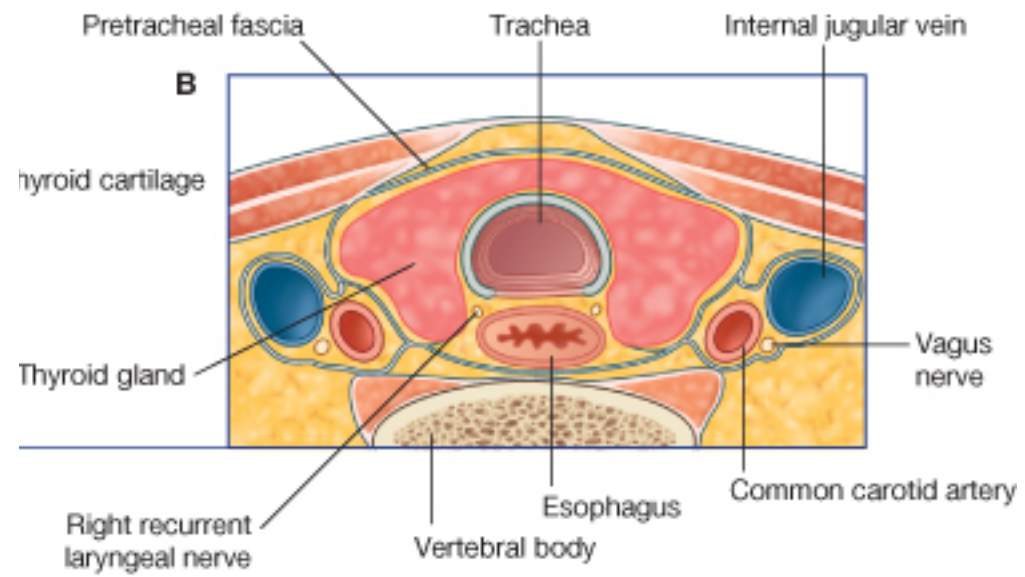

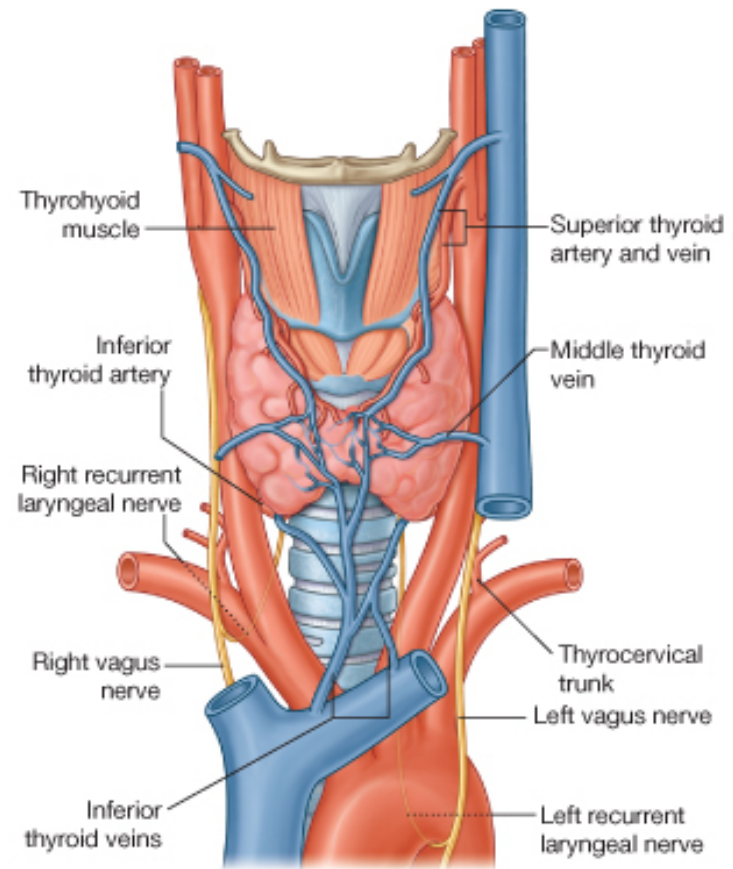

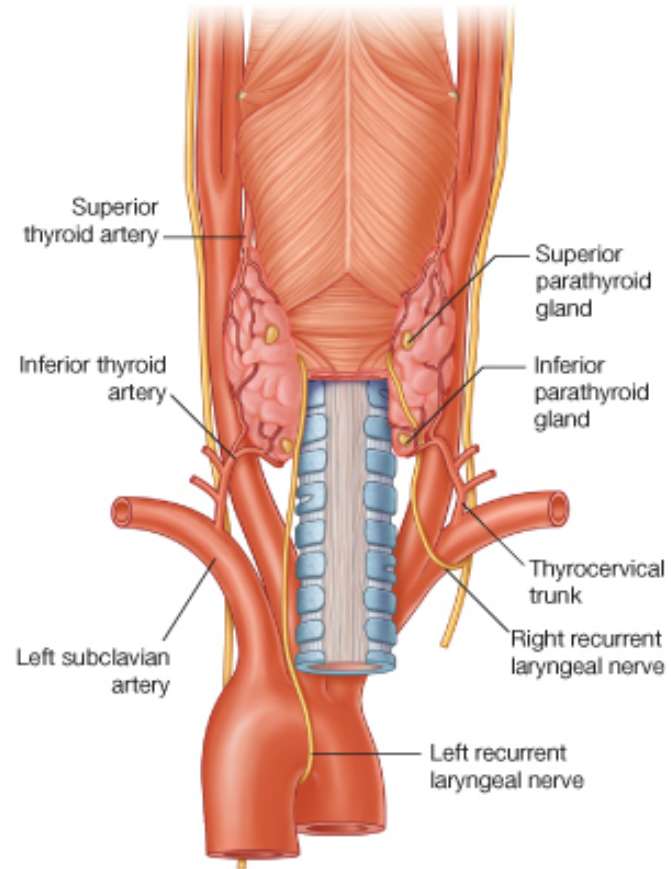

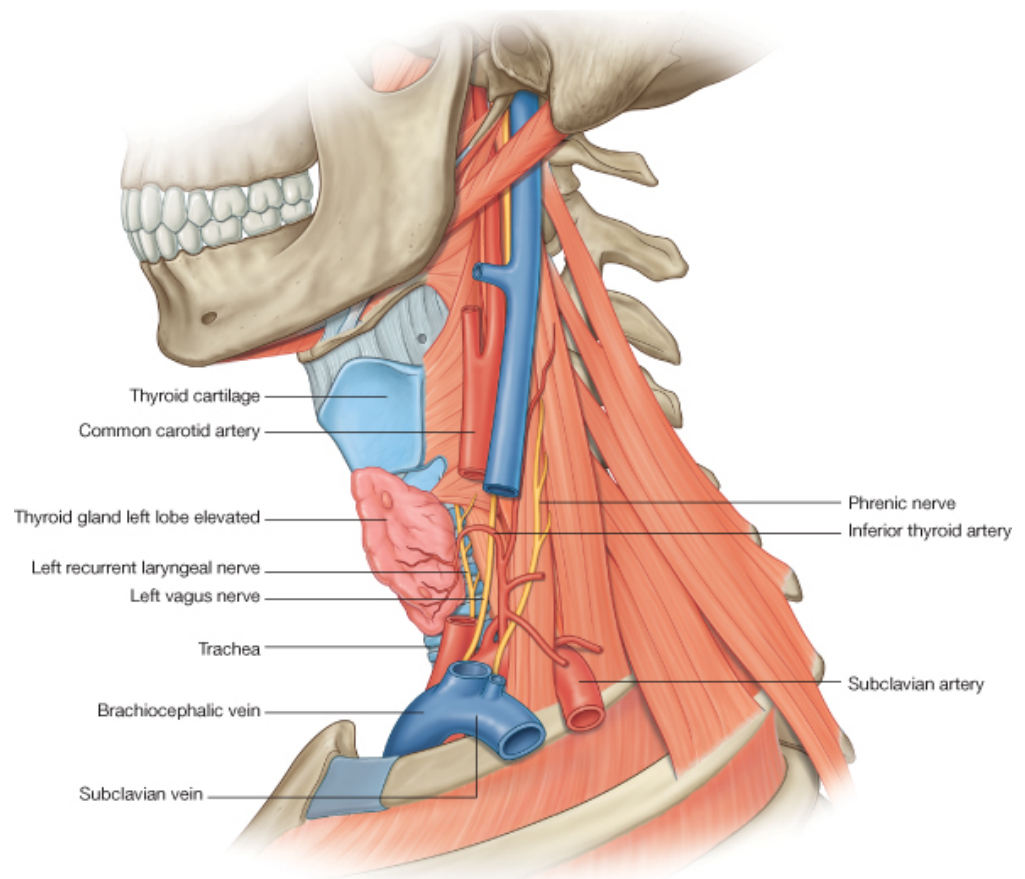

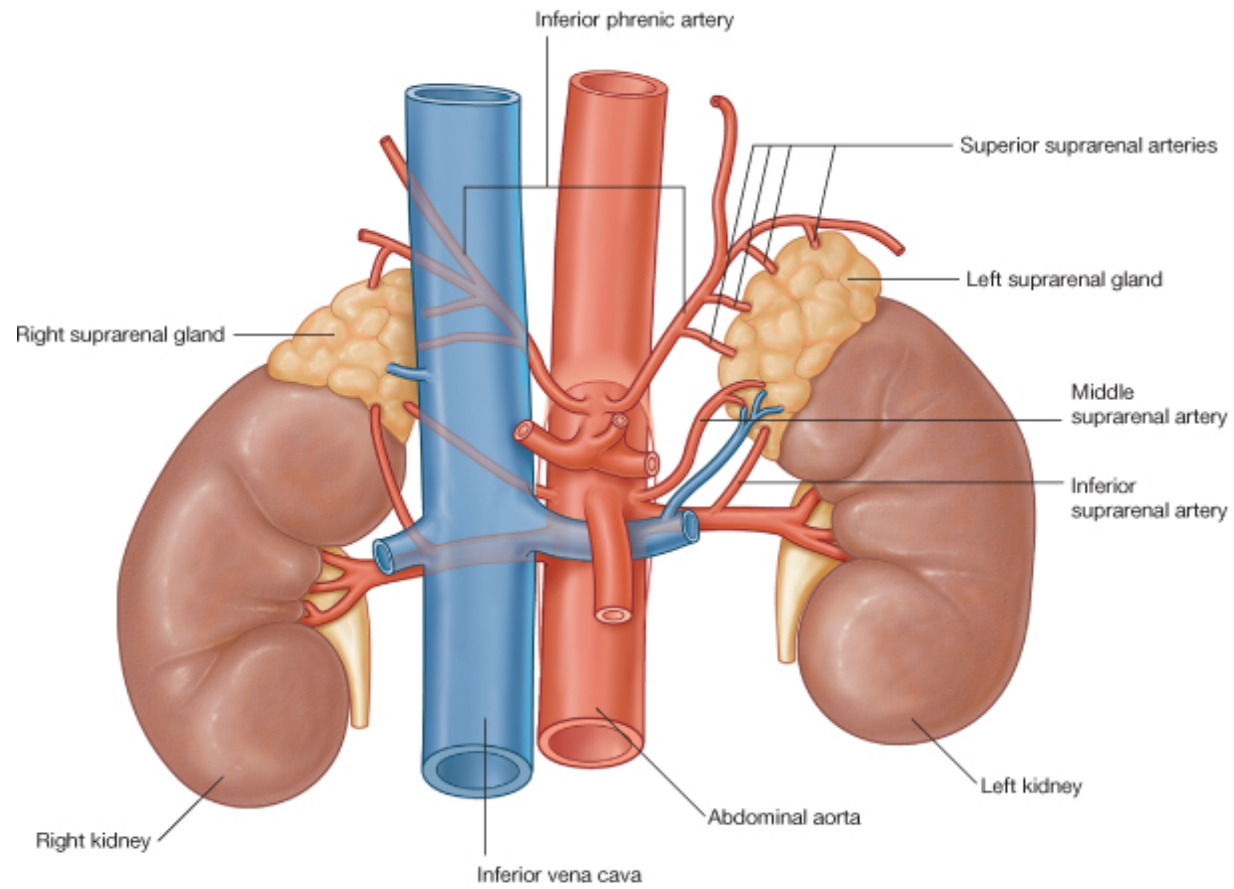

Figure 1: Kidneys and Adrenal Glands

