Acetaminophen overdose

Hashim Bin Salleeh
Associate Professor of Emergency Medicine
Consultant Paediatric Emergency Medicine
King Khalid University Hospital
hbinsalleeh@ksu.edu.sa

Objectives

- By the end of this lecture, participants should be able to:
- Know the potential toxic dose of APAP according to age
- Know the symptoms and signs of APAP OD
- Know the indications of NAC therapy

Lets start with Questions!!

- 15 month old child accidentally took full bottle of Tylenol 60cc(120mg/5cc) 30 minutes ago. Clinically looked well. What will be your treatment plan:
- Give Ipecac STAT
- Give 1g/kg activated charcoal
- Insert OGT and perform gastric lavage
- Should be observed for 4h then to do drug level
- None of the above

- 19 y old girl brought to ED with GCS 8 following drug ingestion (empty bottle of Tylenol was found in her room). What will be your first response
- 1g/kg activated charcoal STAT
- Orotracheal intubation
- Observation for 4 h
- Do CBC, CBG, PT, PTT, INR, Drug level
- NAC loading dose followed by infusion over 24 h

- 3 y old boy with accidental Tylenol ingestion on NAC for high drug level, after 48 h course LFT ,INR are high. What will be your recommendation:
- D/C NAC if drug level undetectable
- D/C NAC and repeat LFT, INR, drug level after 4h
- Continue on NAC until all his labs become normal
- D/C NAC, most likely it is secondary to concurrent viral illness

APAP

- Acetaminophen has been approved for OTC use since 1960
- 1st cases of hepatic damage after APAP OD 1966
- Therapeutic dose of acetaminophen is 10-15 mg/kg/dose in children and 325-1000 mg/dose every 4-6 hours in adults, with a maximum of 4g/day

Toxic dose of APAP

- Children:
  - < 12 months 150 mg/kg
  - 1 – 6 y 200 mg/kg
  - 1 – 6 y with risk factors 150 mg/kg
  - 7 – 12 y 150 mg/kg
- Youth & Adult
  - >6 g

Metabolic Pathways

- Hepatic glucuronide conjugation(40-65%)
- Hepatic sulfate conjugation(20-45%)

90%

→ inactive metabolites excreted in the urine.

- Excretion of unchanged APAP in the urine (5%).

- Oxidation by P450 cytochromes (CYP 2E1, 1A2, and 3A4) to **NAPQI** (5-15%)

  → GSH combines with NAPQI

  → nontoxic cysteine/mercaptate conjugates

  → excreted in urine.

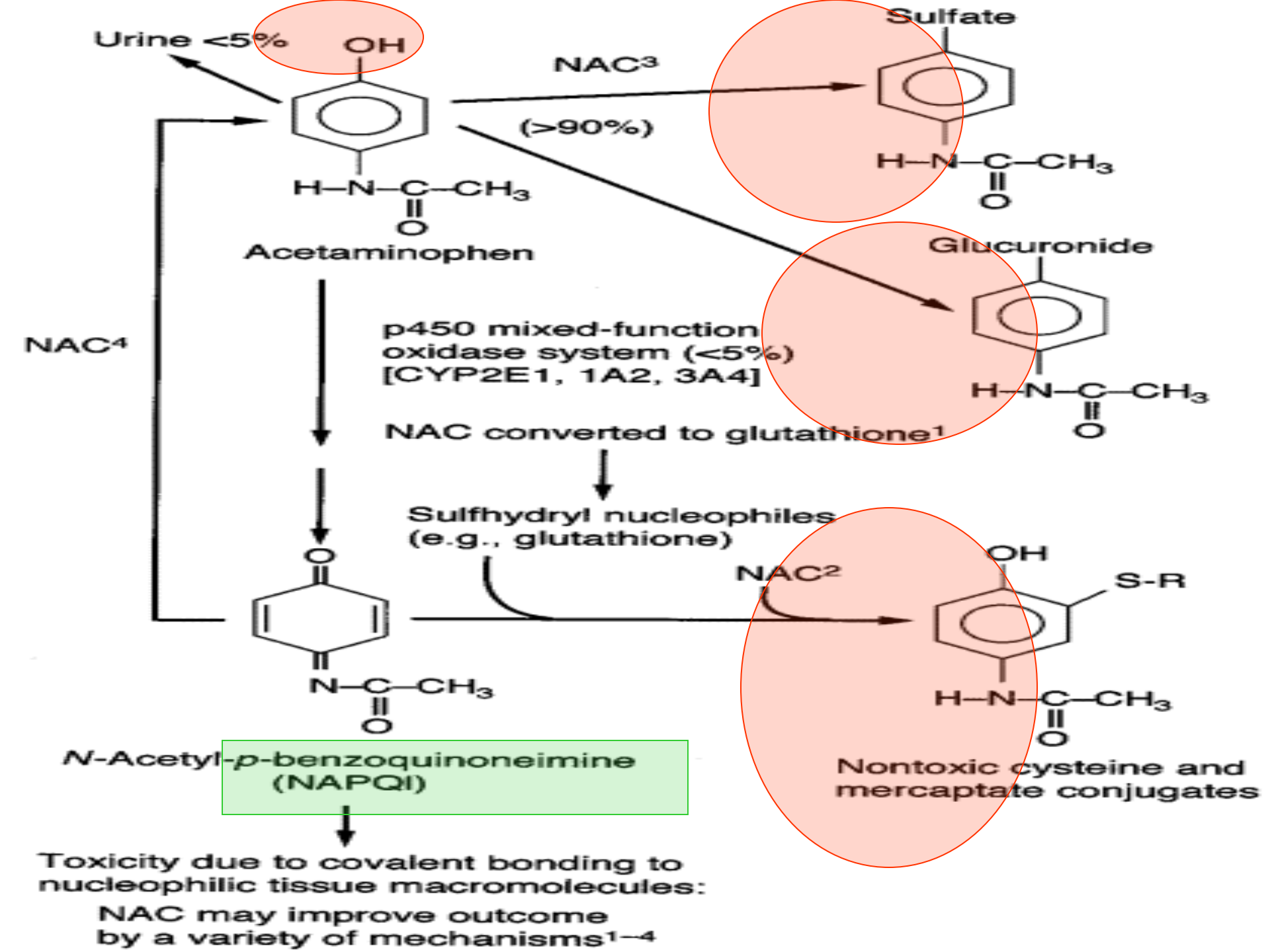
Urine <5%
OH
NAC3
(>90%)
Sulfate
H–N–C–CH3
O
Acetaminophen
Glucuronide
NAC4
p450 mixed-function oxidase system (<5%) [CYP2E1, 1A2, 3A4]
NAC converted to glutathione1
Sulfhydryl nucleophiles (e.g., glutathione)
NAC2
S-R
N–C–CH3
N-Acetyl-p-benzoquinoneimine (NAPQI)
Nontoxic cysteine and mercaptate conjugates
Toxicity due to covalent bonding to nucleophilic tissue macromolecules:
NAC may improve outcome by a variety of mechanisms1–4

What happens in OD ?

- Saturation of glucuronidation and sulfation pathways
- Amount of APAP metabolized by p450 cytochromes to **NAPQI** increases
- Normally NAPQI is detoxified by reduced **GSH** (glutathione) and **thiol-containing substances**
- In OD: rate and quantity of NAPQI formation overwhelms GSH supply and regeneration:
  - → elimination of NAPQI prolonged
  - → free NAPQI binds critical cell proteins with sulfhydryl groups
  - → cellular dysfunction and cell death.
- Animal models: hepatotoxicity when GSH stores fall <30% of baseline

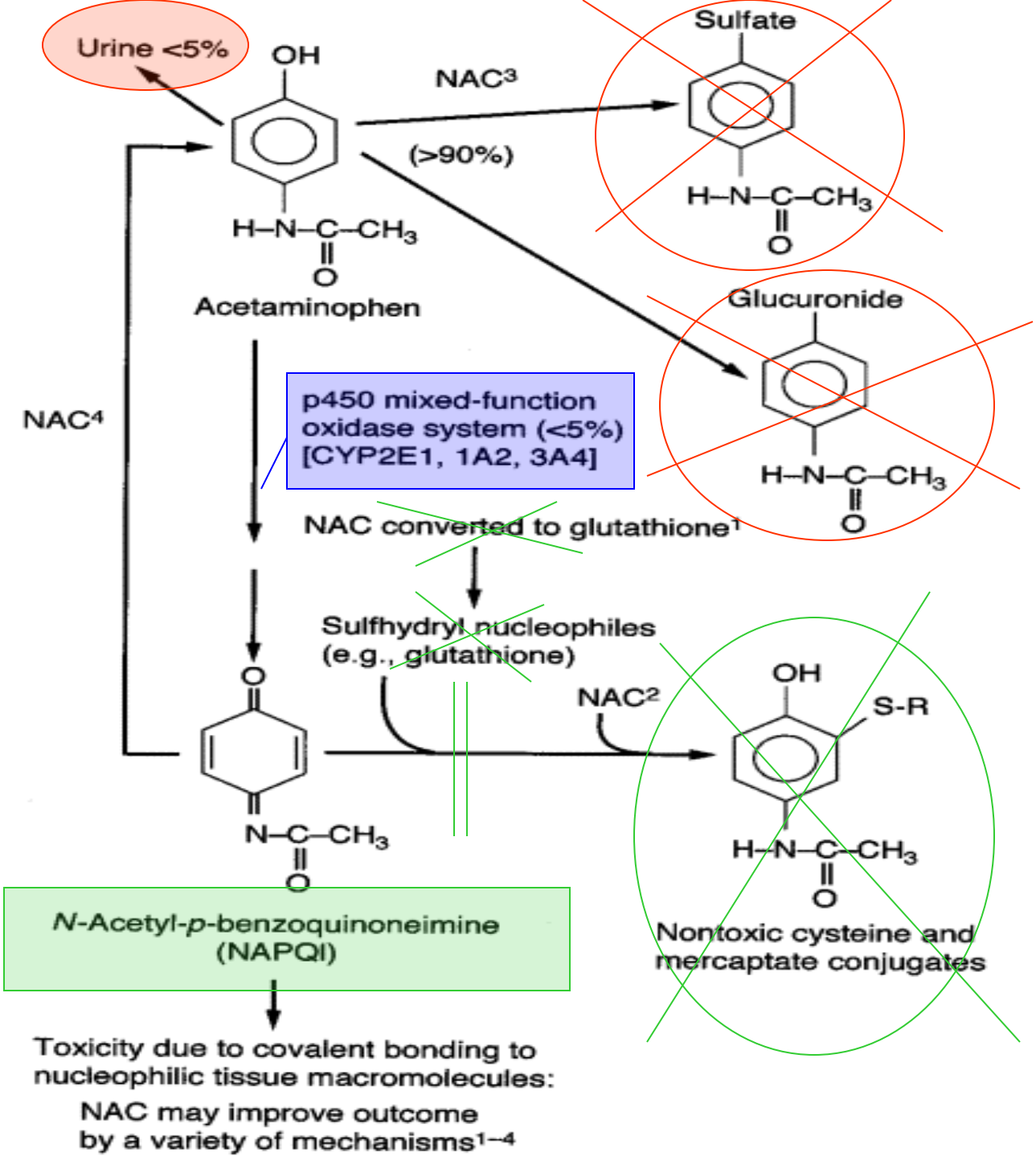
Urine <5%
OH
NAC3
(>90%)
Sulfate
H–N–C–CH3
O
Acetaminophen
Glucuronide
NAC4
p450 mixed-function oxidase system (<5%) [CYP2E1, 1A2, 3A4]
NAC converted to glutathione1
Sulfhydryl nucleophiles (e.g., glutathione)
NAC2
S-R
N–C–CH3
N-Acetyl-p-benzoquinoneimine (NAPQI)
Nontoxic cysteine and mercaptate conjugates
Toxicity due to covalent bonding to nucleophilic tissue macromolecules:
NAC may improve outcome by a variety of mechanisms1–4

Factors which adversely affect APAP metabolism

- Up regulation (i.e. induction) of CYP 2E1 enzyme activity
- Decreased glutathione stores
  - Eating
  - NAC
- Frequent dosing interval of APAP
- Prolonged duration of excessive dosing

(Kuffner et al. 2001)

Clinical manifestation

- I 0.5-24h — n/v, anorexia, asymptomatic
- II 24-48 h — resolution of stage I sxs
  RUQ pain, elevation of PTT, INR, bili + enzymes (at the latest by **36h**)
- III 48-96h — coagulopathy, peaking of enzymes, acidosis, hypoglycemia, bleeding diathesis, jaundice, anuria, cerebral edema, coma. ARF in 25% of pts with hepatotoxicity
- IV 4-14d — resolution

Diagnosis

- In the patient with a history of APAP overdose, a serum APAP level should be measured between 4 and 24 hours after ingestion
- The value obtained should be evaluated according to the Rumack-Matthew nomogram for determining the risk of hepatotoxicity and the need for NAC therapy

Toxicological History

- Often incomplete, unreliable or unobtainable
- Sources – Patient, friends, family, EMS,or pill containers
- PMHx, liver/renal disease, concurrent medications, previous overdoses, PΨHx, substance abuse

The 5W's of toxicology

- Who – pt's age, weight, relation to others
- What – name and dose of medication, coingestants and amount ingested
- When – time of ingestion, single vs. multiple ingestions
- Where – route of ingestion, geographical location
- Why – intentional vs. unintentional

Which lab test is the most sensitive for early detection of hepatotoxicity.?

AST

Management Guidelines

- Airway
- Breathing
- Circulation
- Decontamination
  - AC
- Find antidote
  - NAC

NAC

- Early → Prevents binding of NAPQI to hepatocytes
- GSH precursor → increases GSH stores
- Increases sulfation metabolism of APAP → less NAPQI formed
- Reduces NAPQI back to APAP (at least in animal models)
- Sulfur group of NAC binds and detoxifies NAPQI to cysteine and mercaptate conjugate (= GSH substitute)

NAC

- Late (12-24h) → Modulates the inflammatory response
- Antioxidant, free radical scavenger
- Reservoir for thiol groups (i.e. GSH)
- Impairs WBC migration and function → antiinflammatory
- Positive inotropic and vasodilating effects (NO) → improves microcirculatory blood flow and O2 delivery to tissues
- Decreases cerebral edema formation, prevents progression of hepatic encephalopathy and improves survival

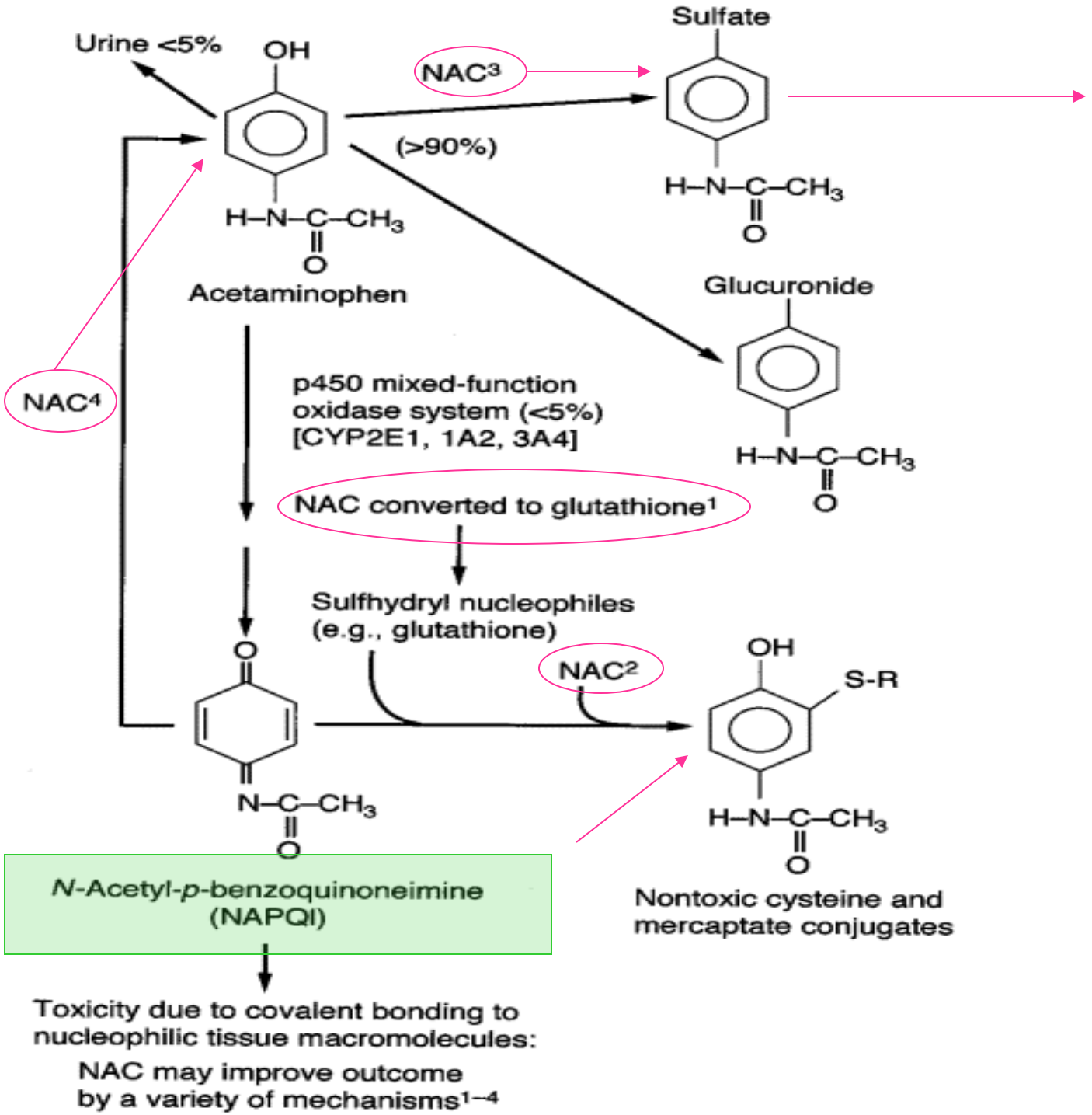
Urine <5%
OH
NAC3
Sulfate
(>90%)
H–N–C–CH3
O
Acetaminophen
Glucuronide
NAC4
p450 mixed-function
oxidase system (<5%)
[CYP2E1, 1A2, 3A4]
NAC converted to glutathione1
Sulfhydryl nucleophiles
(e.g., glutathione)
NAC2
S-R
N–C–CH3
N-Acetyl-p-benzoquinoneimine
(NAPQI)
Nontoxic cysteine and
mercaptate conjugates
Toxicity due to covalent bonding to
nucleophilic tissue macromolecules:
NAC may improve outcome
by a variety of mechanisms1–4

NAC

- NAC should optimally be given within 8 to 10 hours after ingestion
- More delayed therapy is associated with a progressive increase in hepatic toxicity
- some benefit may still be seen 24 hours or later after ingestion

What is the Rumack-Matthew nomogram?

SINGLE ACUTE ACETAMINOPHEN OVERDOSE NOMOGRAM

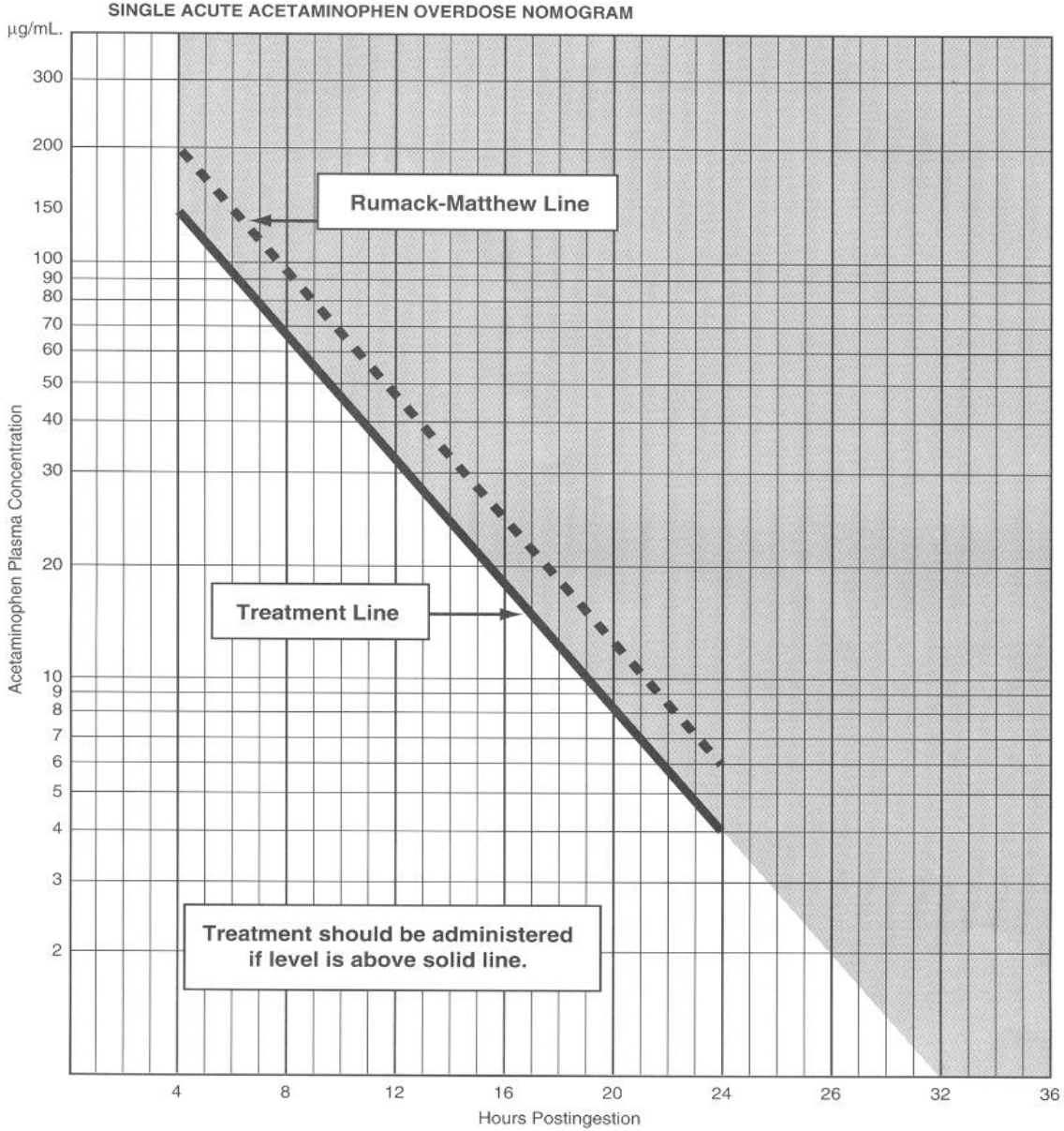

The nomogram has been developed to estimate the probability of whether a plasma acetaminophen concentration in relation to the interval postingestion will result in hepatotoxicity and, therefore, whether acetylcysteine therapy should be administered.

CAUTIONS FOR USE OF THIS CHART:

1. Time coordinates refer to time postingestion.
2. Graph relates only to plasma concentrations following a single, acute overdose ingestion.
3. The Treatment Line is plotted 25% below the Rumack-Matthew Line to allow for potential errors in plasma acetaminophen assays and estimated time from ingestion of an overdose.

Rumack-Matthew nomogram

- APAP level to predict which patients will develop an AST elevation >1000 IU/L with out antidotal treatment
- Derived from acute ingestion of immediate release acetaminophen
- Begins at 4 h post ingestion
- Recommended line of treatment has been lowered by 25% to increase its sensitivity

What percent of pts whose APAP level falls above the upper line of the Rumack-Matthew normogram will develop hepatotoxicity?

(defined as elevation of the plasma transaminases above 1,000 U/L)

60%

When to give NAC?

Indication for NAC

- APAP level above the treatment line
- Hx of significant APAP ingestion presenting close to 8h (give while waiting for level)
- All APAP ingestions who present late>24h with either detectable APAP or elevated transaminases
- Chronic ingestions (>4g/day in adult, >120mg/d in child) with elevated transaminases
- Hx of exposure and FHF

Poor prognostic indicators

- pH <7.3 (2 days after OD, after fluids)
- Hepatic encephalopathy
- PT >1.8 times normal.
- Serum creatinine >300mmol/L
- Coagulation factor VIII/V ratio of >30

XR tablets

- Several studies show that elimination of extended and immediate-release acetaminophen are nearly identical after 4 hours.
- some case reports APAP levels falling above the treatment normogram line as late as 11-14 hours post ingestion of the extended-release preparation

Back to the Questions!!

- 15 month old child accidentally took full bottle of Tylenol 60cc(120mg/5cc) 30 mint ago. Clinically looked well. What will be your treatment plan:

a) Give Ipecac STAT
b) Give 1g/kg activated charcoal
c) Insert OGT and perform gastric lavage
d) Should be observed for 4h then to do drug level
e) None of the above

- 15 month old child accidentally took full bottle of Tylenol 60cc(120mg/5cc) 30 mint ago. Clinically looked well. What will be your treatment plan:

a) Give Ipecac STAT
b) Give 1g/kg activated charcoal
c) Insert OGT and perform gastric lavage
d) Should be observed for 4h then to do drug level
e) **None of the above**

- 19 y old girl brought to ED with GCS 8 following drug ingestion (empty bottle of Tylenol was found in her room). What will be your first response

a) 1g/kg activated charcoal STAT
b) Orotracheal intubation
c) Observation for 4 h
d) Do CBC, CBG, PT, PTT, INR, Drug level
e) NAC loading dose followed by infusion over 24 h

- 19 y old girl brought to ED with GCS 8 following drug ingestion (empty bottle of Tylenol was found in her room). What will be your first response

a) 1g/kg activated charcoal STAT

b) Orotracheal intubation

c) Observation for 4 h

d) Do CBC, CBG, PT, PTT, INR, Drug level

e) NAC loading dose followed by infusion over 24 h

- 3 y old boy with accidental Tylenol ingestion on NAC for high drug level, after 48 h course LFT ,INR are high. What will be your recommendation:

a) D/C NAC if drug level undetectable
b) D/C NAC and repeat LFT, INR, drug level after 4h
c) Continue on NAC until all his labs become normal
d) D/C NAC, most likely it is secondary to concurrent viral illness

- 3 y old boy with accidental Tylenol ingestion on NAC for high drug level, after 48 h course LFT ,INR are high. What will be your recommendation:

a) D/C NAC if drug level undetectable

b) D/C NAC and repeat LFT, INR, drug level after 4h

c) Continue on NAC until all his labs become normal

d) D/C NAC, most likely it is secondary to concurrent viral illness

- 20 yr old pregnant girl ingested 20g of Tylenol in a suicidal gesture 36h ago because she found out it is too late for her to have an abortion. Her APAP is <10 and her AST is 90
- How will you manage her medically?
- She asks you whether her baby will have any defects?

Thank you