

GLOMERULAR DISEASES

MED 341

November 2021

Objectives

- 1- Understand the physiology / pathophysiology of Glomerular structure.
- 2- Recognize Normal & abnormal urine analysis in making diagnosis of Glomerular Disease vs Non-Glomerular disease
- 3- Recognize the differences between Nephritic & Nephrotic Glomerular diseases.
- 5- To recognize the early features of Glomerular diseases before it is too late! Early Dx & Rx makes a huge difference
- 6- To learn the common causes of Nephrotic & Nephritic renal diseases.

Renal cortex is the most important functional part of the kidney, because it has the Glomeruli



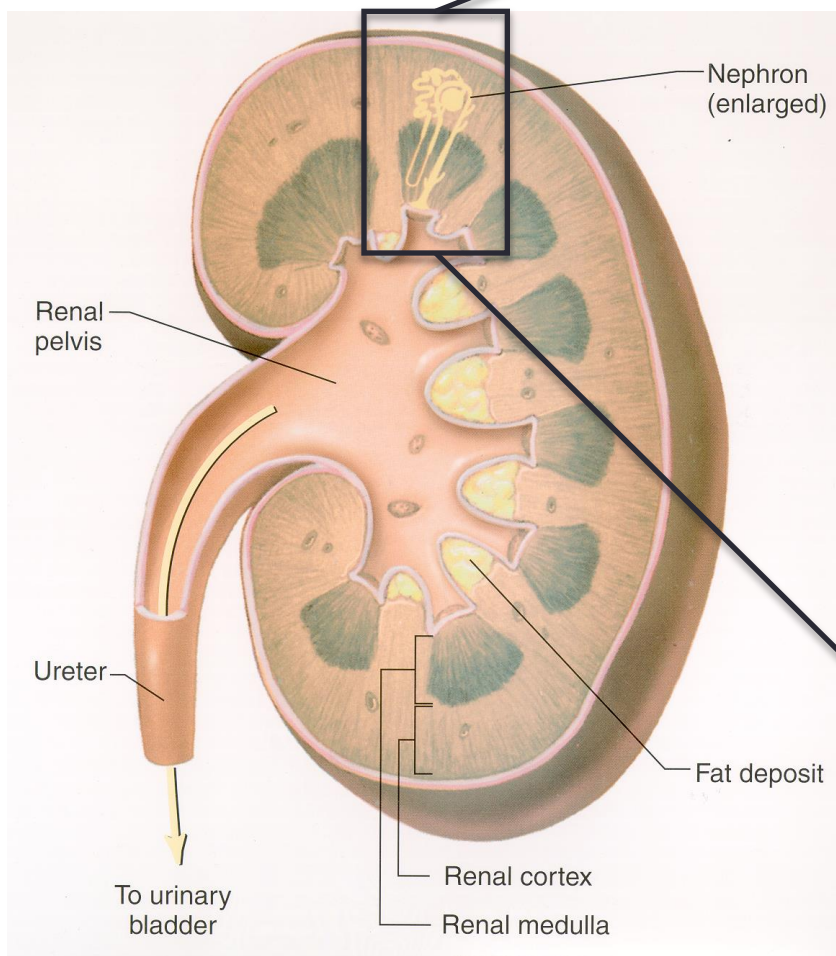

Nephron (zoom)



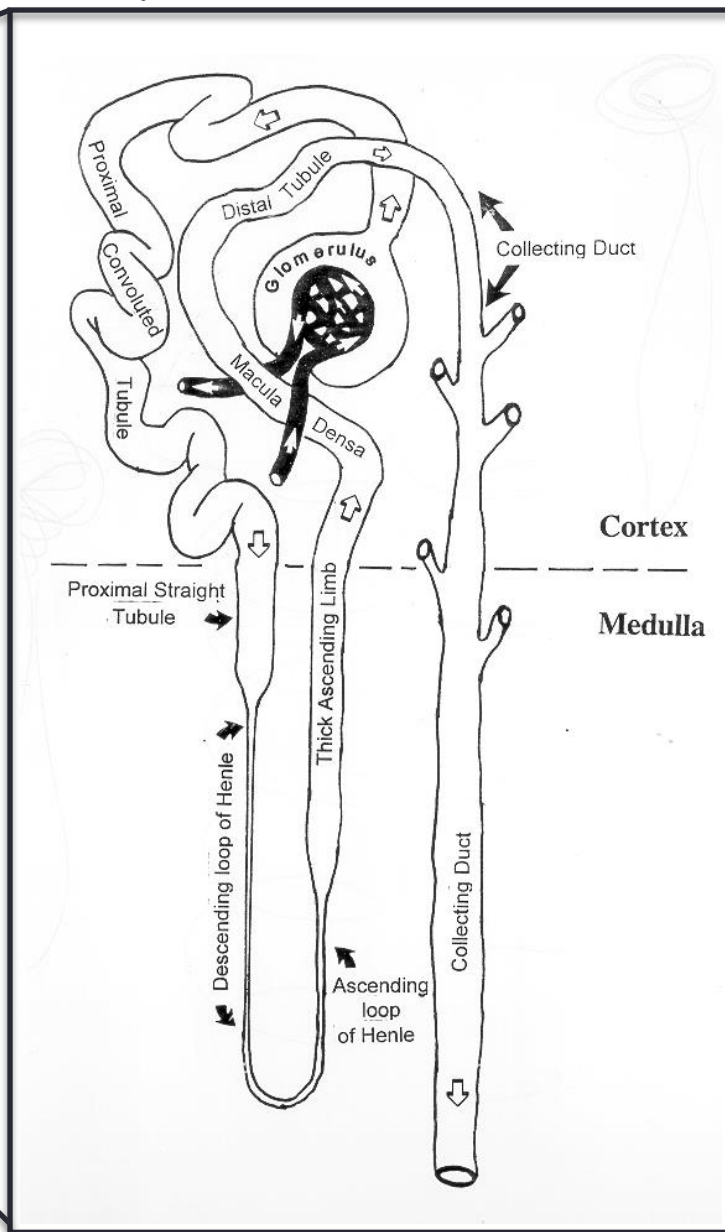

The Nephron



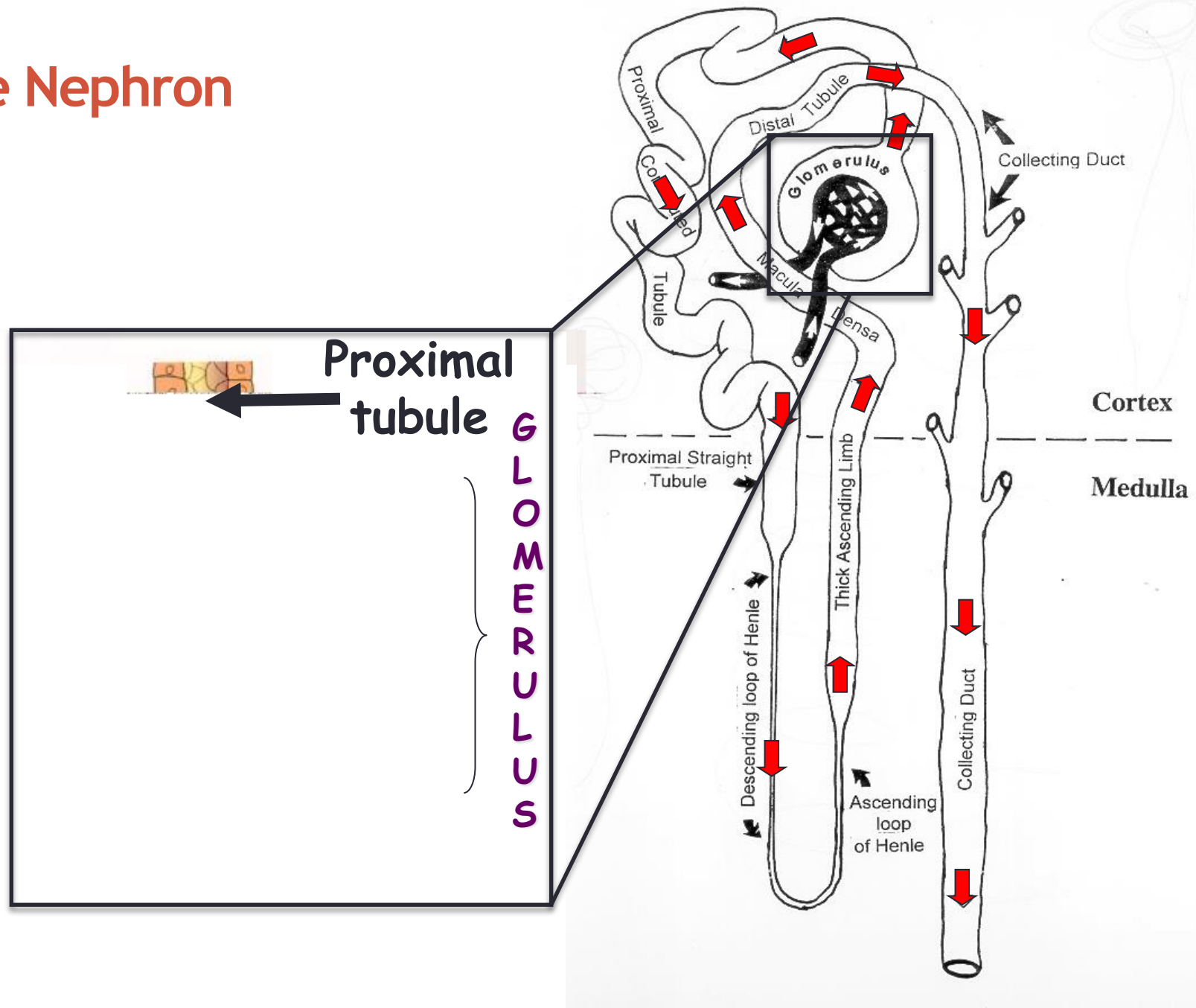

Normal Capillary wall
Podocytes covering
All capillary loops



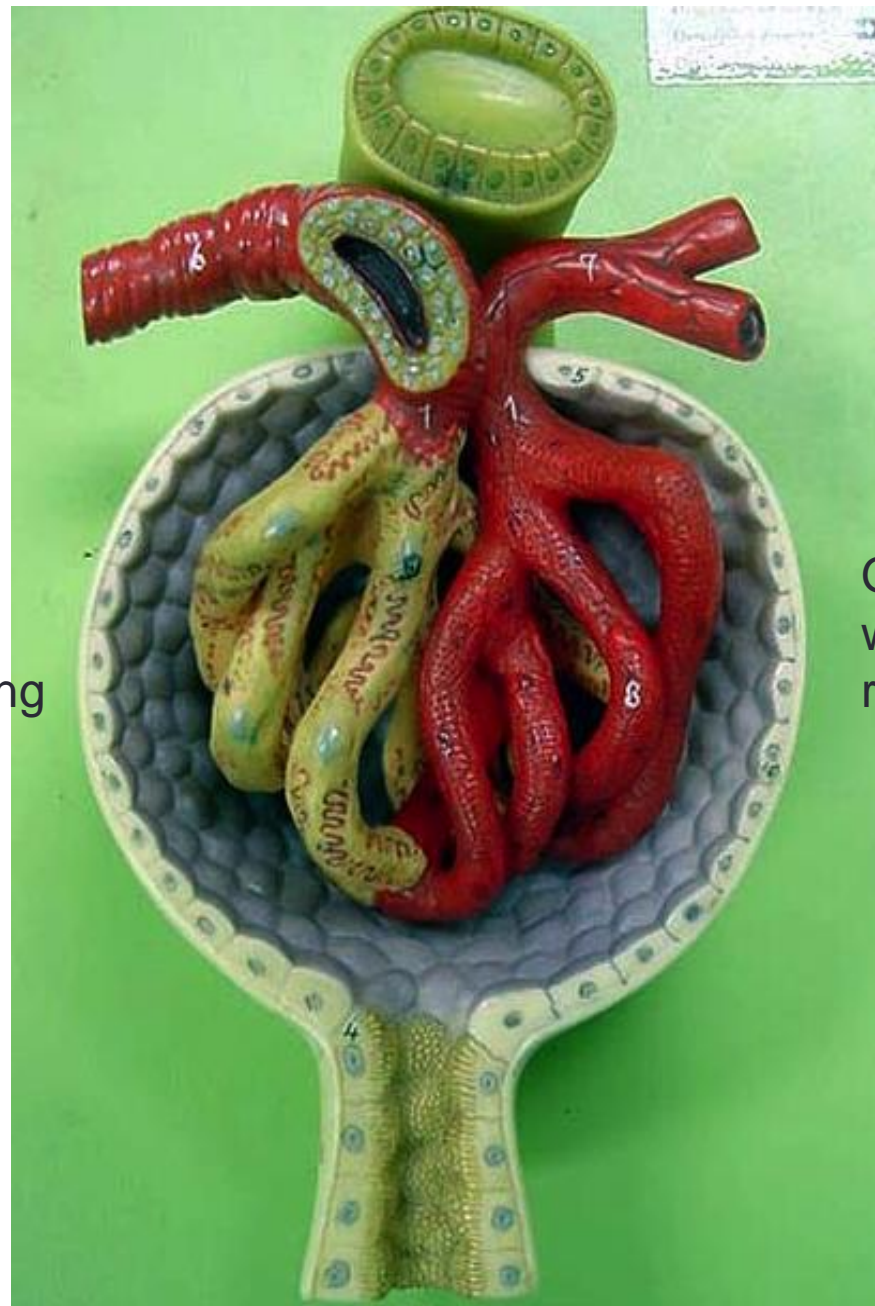

Glom Capillary wall
with Podocytes
removed



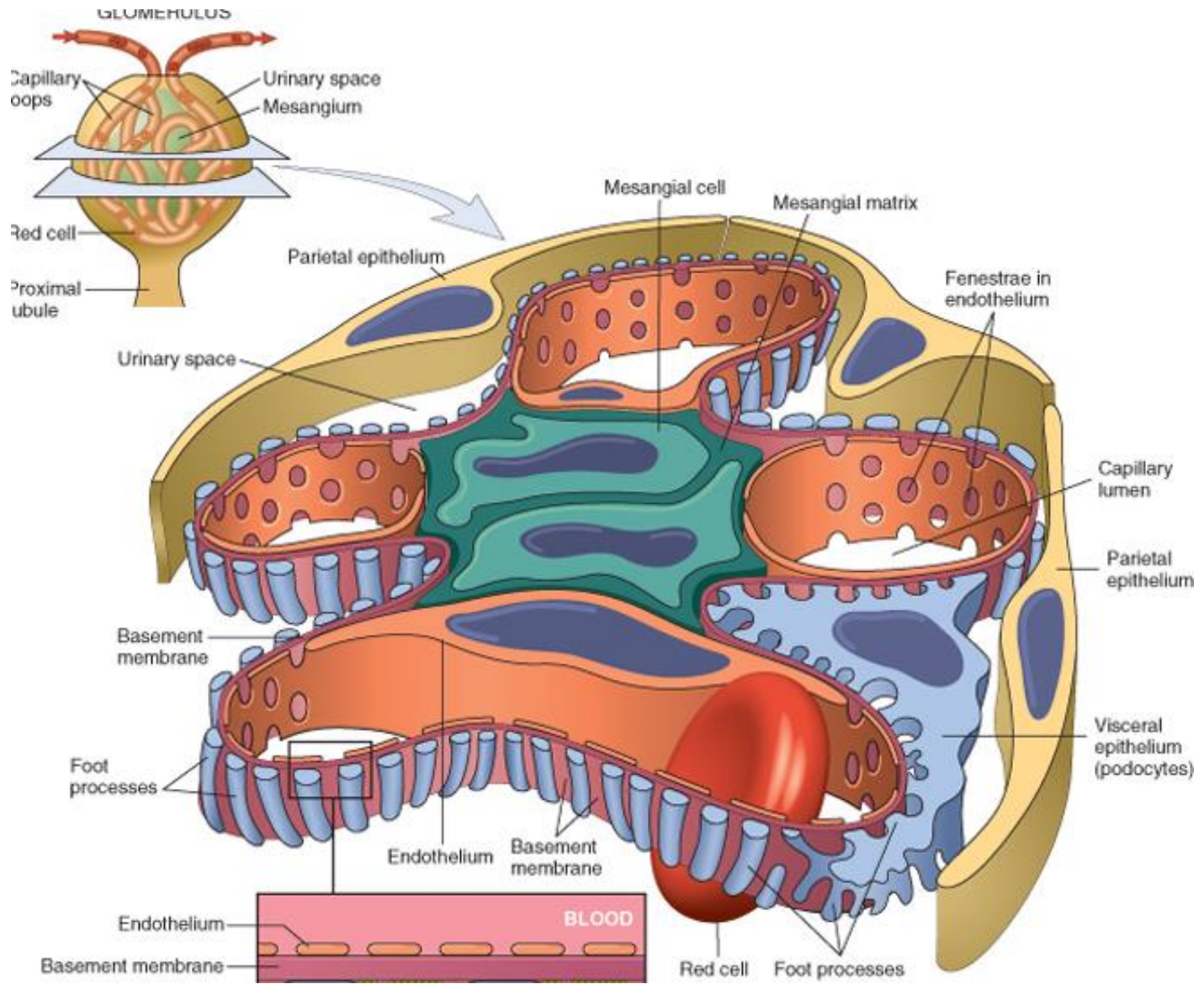

Microscopy

Light Microscope 2000x



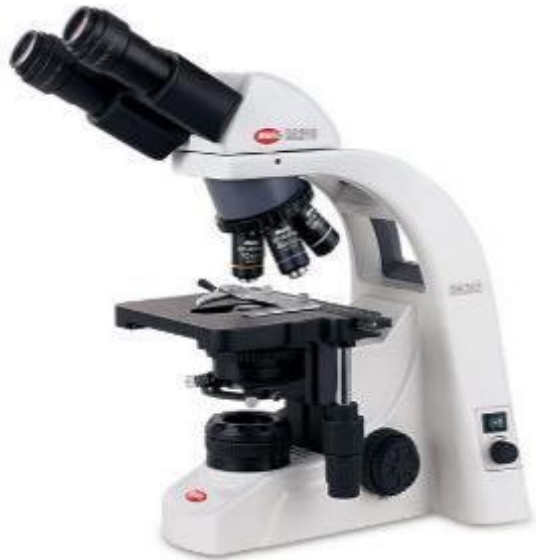

EM 10,000,000



Normal Glomerular structure:

- 1- Keeps the glomerular filtration normal, thus maintains normal kidney function.
- 2- keeps the urine volume maintained; so preventing fluid retention in the body which causes edema and high blood pressure.
- 3- Prevents the blood components (cells & proteins) from leaving the blood stream and appearing in the urine.

Normal Capillary Loop / wall (Electron Microscopy)



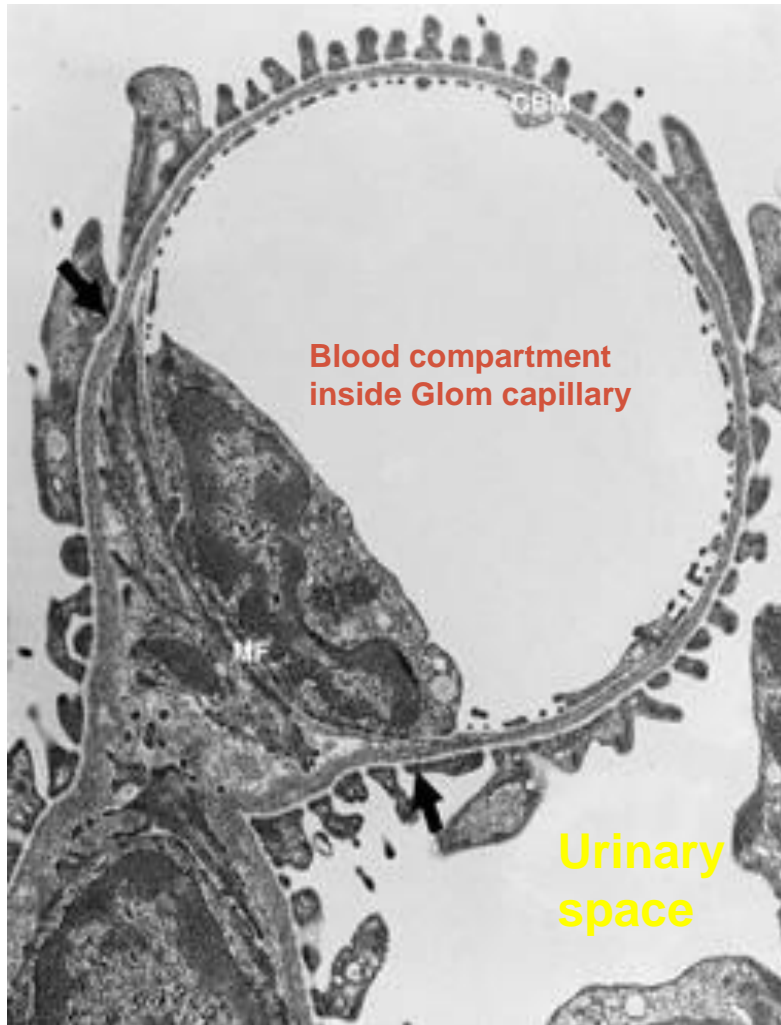

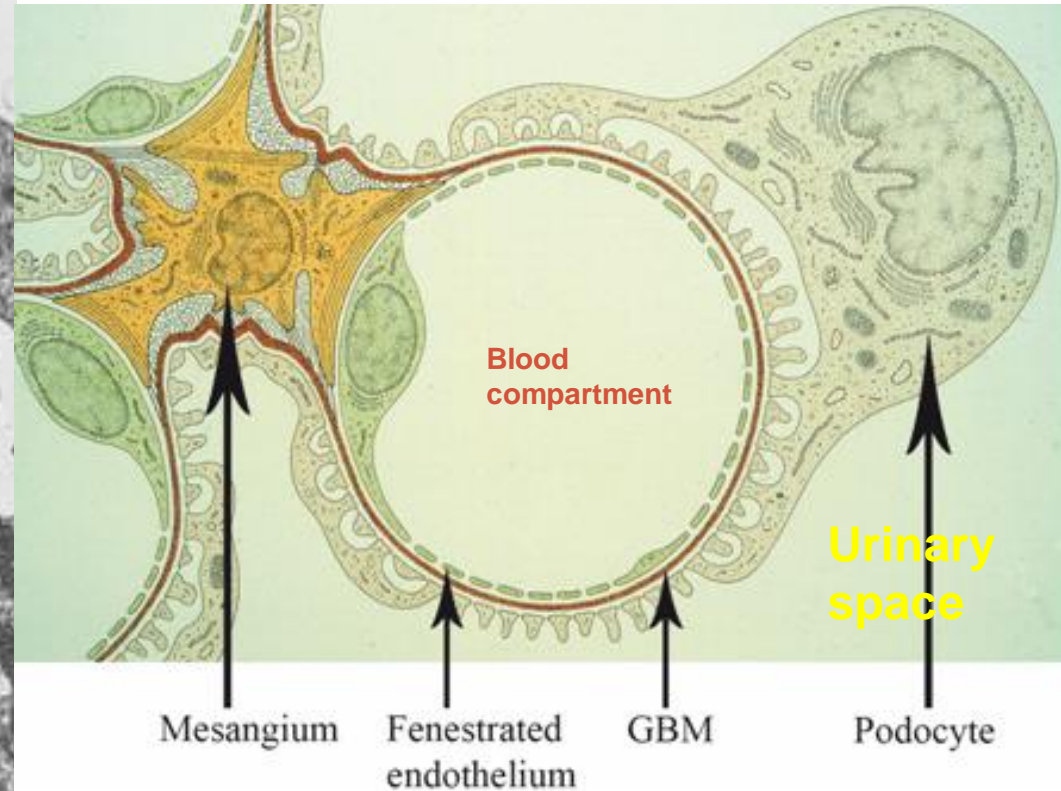

So, if Glomerular structure is **intact (Normal)** the urine analysis test should have:

- NO PROTEIN.
- NO RED BLOOD CELLS (we accept: <2 RBCs/High power field)
- NO HEME.
- NO CELLULAR CASTS.
- No fat

(None of the blood cells or proteins will be detected in the urine)

How glomerular diseases start?

- Here we are talking about primary glomerular diseases that are mostly caused by immune system problem.

These Auto-antibodies are either :

- targeting glomerular structure (autoantibodies) or
- immune-complexes (antigen-antibody) in the circulation depositing in Glom and cause inflammation or direct damage to Glom.



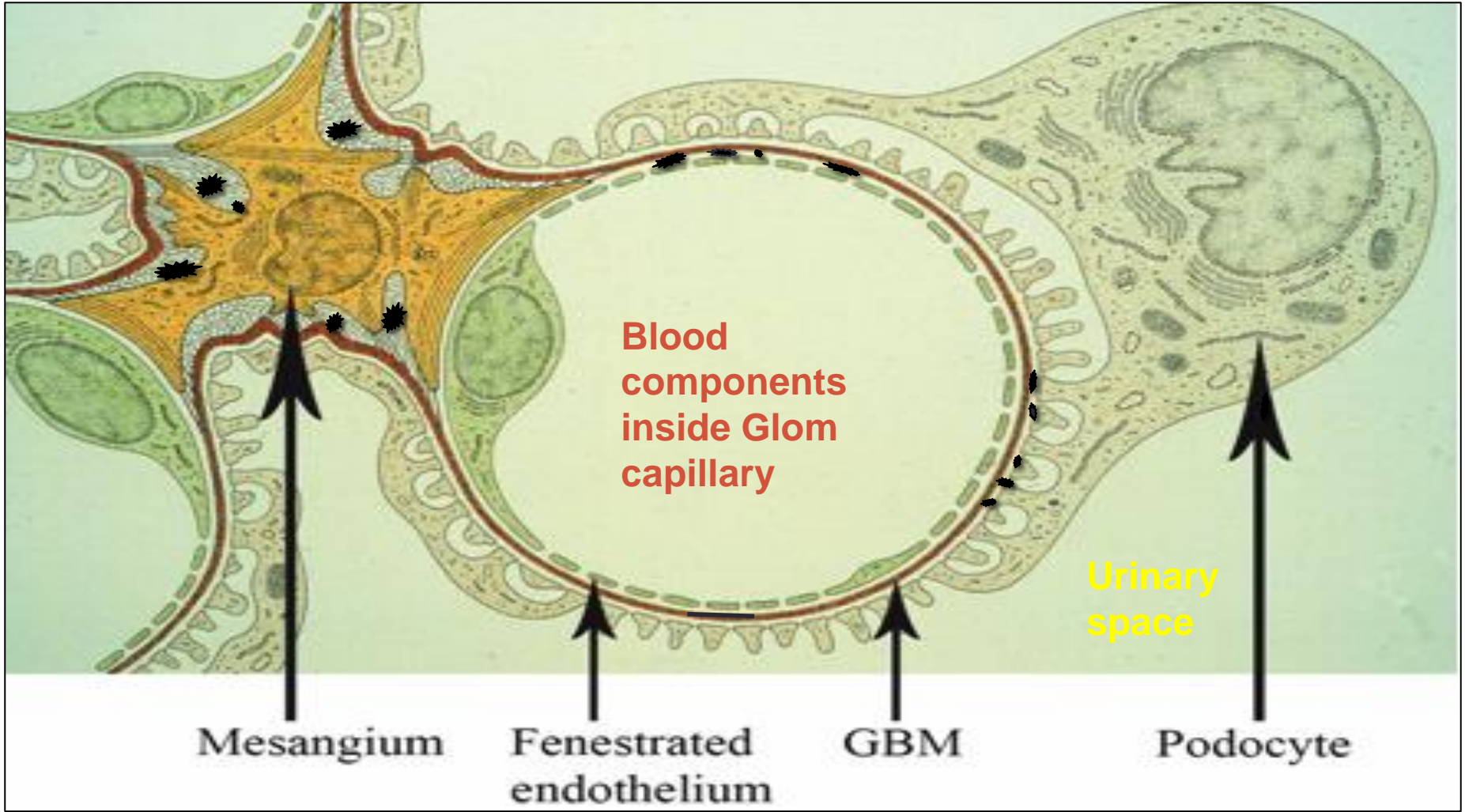

How glomerular diseases start?

Most important to recognize:

- *The manifestations of a glomerular disease are usually indicative of which components of glomerulus structure was affected mainly by the disease process:*

if **Podocytes** were the main target of the disease process this leads mainly to **proteinuria** (at large amount) **due to foot processes effacement**; thus **Nephrotic Syndrome** will be the main finding.

if **Endothelial cells or Mesangial cells or GBM or all of them together** were targeted; then Glom Capillary wall will be damaged by inflammation so blood components will leak into the urine space causing: **hematuria + proteinuria + abnormal renal function**; thus **Nephritic** pattern of renal disease will be present (**Clinically called: Glomerulonephritis or GN**)

Another important things to remember;

>> Glomerular diseases are named based on their histopathological characteristics seen under the microscope

>> So, almost always a kidney biopsy is needed to diagnose any suspected primary glomerular disease, when the clinician identifies an abnormal urine analysis that is either suspicious or indicative of an underlying primary Glomerular disease

- But to make things easier, we can put Glomerular diseases in **two main clinical categories** (clinical i.e. the symptoms, signs and laboratory abnormalities)

>>> **Nephrotic** (due to Podocytes dysfunction causing foot process effacement)

>>> **Nephritic = Glomerulonephritis or GN** (due to glomerular mesangial cells; endothelial cells proliferation & glomerular capillary wall inflammation and then disruption

Nephrotic Syndrome (NS):

- The main pathology in NS: is **Podocytes problem**.
- When Podocytes sustain a structural dysfunction; it makes them lose their Foot-processes (called: **Foot process effacement**) while their cells' bodies remain intact; this pathology makes Glom capillary wall becomes permeable to Albumin.
- This will lead to significant amount of protein appearing in the urine (Nephrotic range Proteinuria).

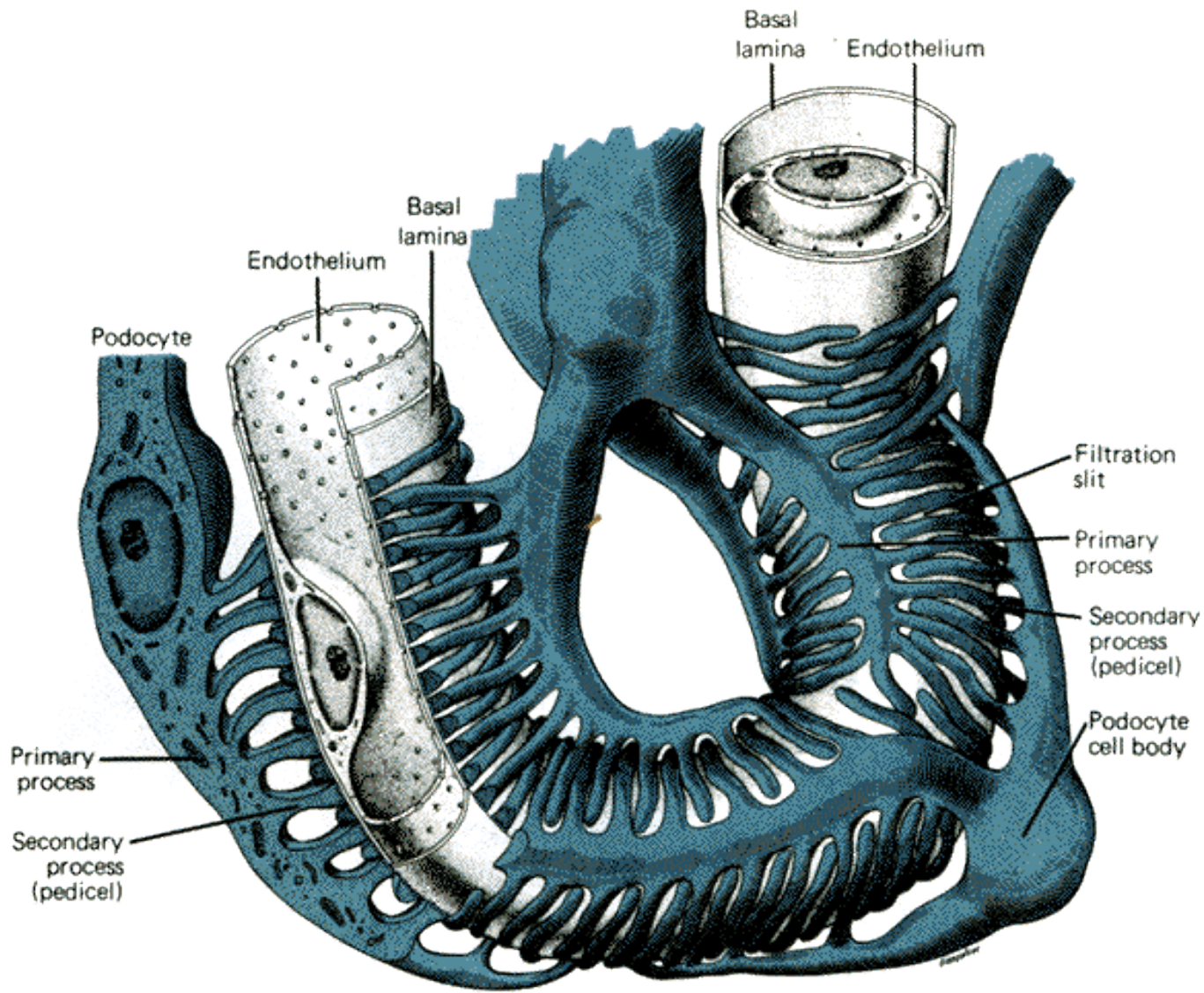

Podocytes pathology in NS

Normal Foot Processes



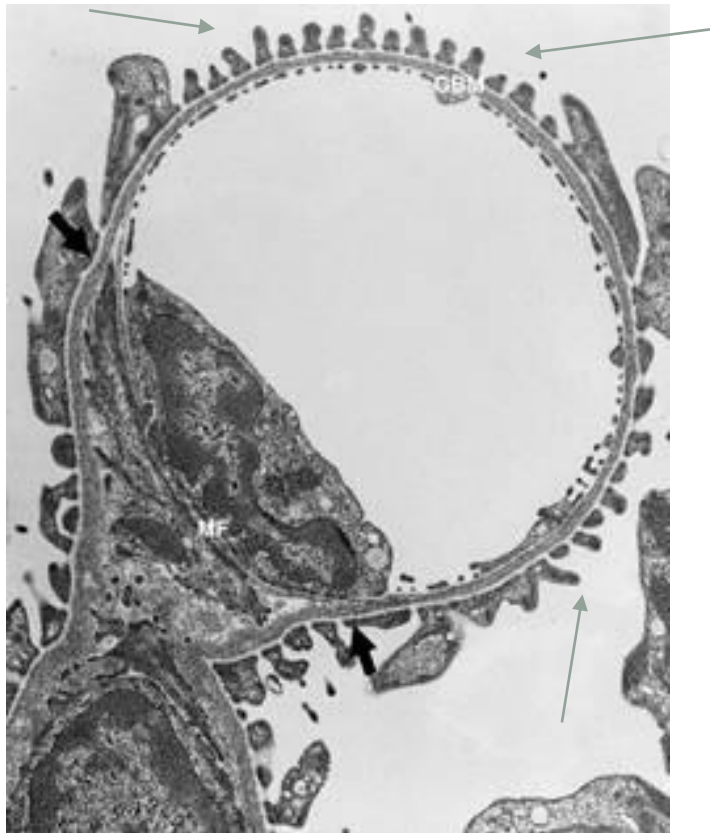

Diffuse Foot Processes Effacement



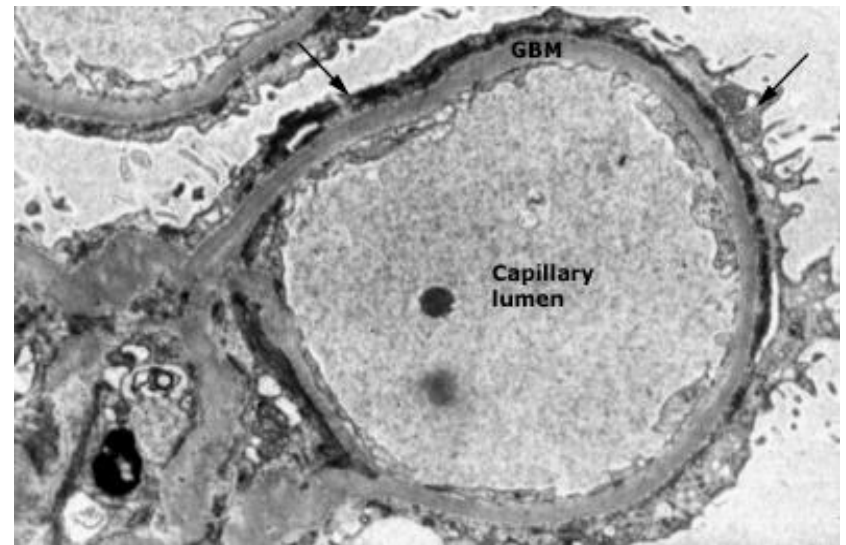

What keeps Albumin inside the capillary lumen in the Glom?



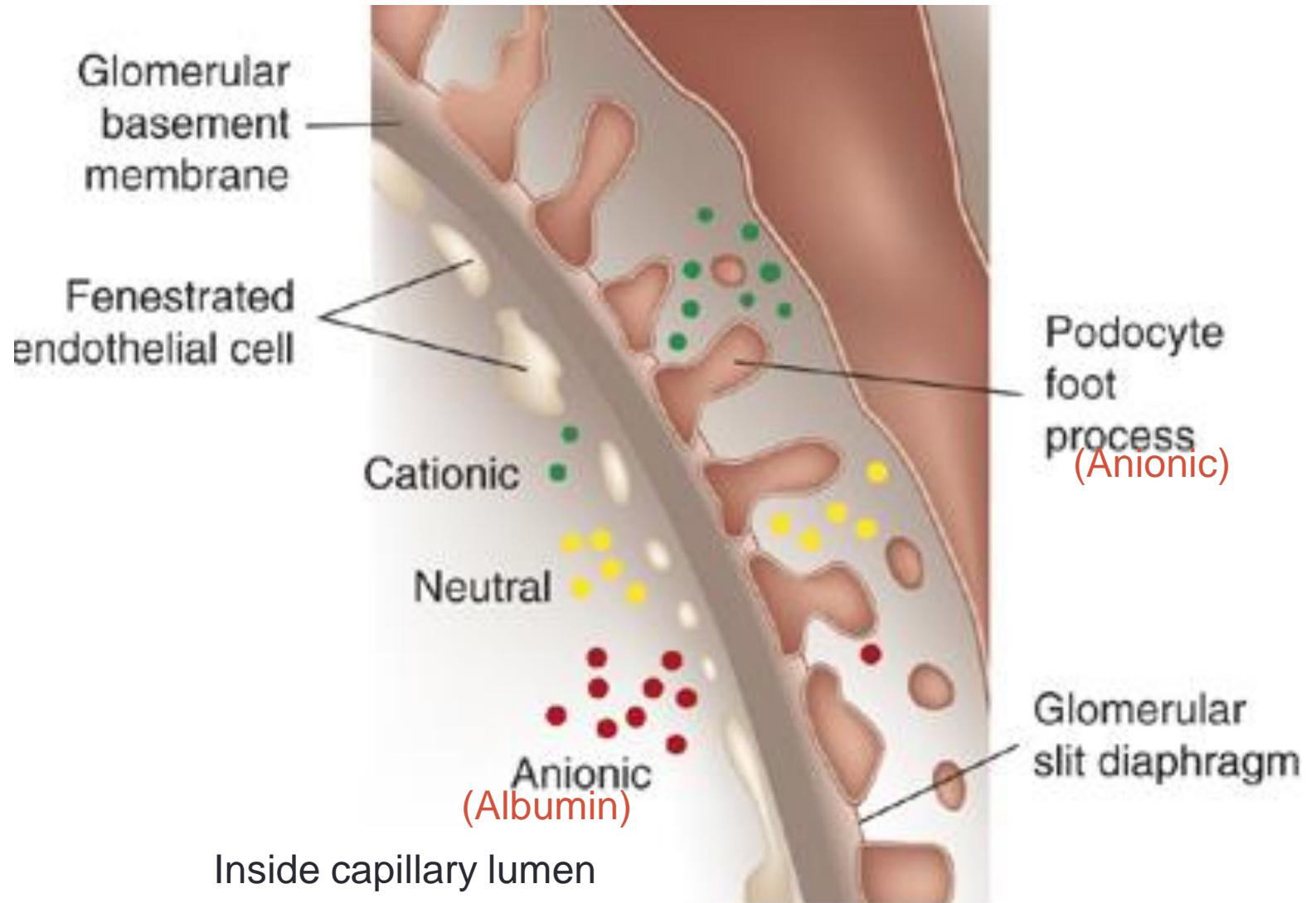

Nephrotic Syndrome

It refers to a constellation of clinical and laboratory features of a renal disease that has the following:

- **Hypoalbuminemia** (serum Albumin drops to <30 g/L ; because it is wasted in the urine), the Normal serum Albumin level : 35-55g/L
- **Nephrotic range Proteinuria** (secretion of > 3.5 g (> 3500 mg) of Albumin in the urine per day), by doing 24h urine collection.
- **Peripheral or generalized edema**
- **Hyperlipidemia**

Complications of Nephrotic Syndrome

- Infections & sepsis (loss of Immunoglobulins)
- Thrombosis (loss of antithrombotic in the urine)
- Acute kidney injury.
- ESRD if heavy proteinuria does not resolve for period of time.
- Hyperlipdemia

Important definitions about Proteinuria:

How many milligrams of proteins are normally secreted in the urine per-day? In healthy adult.

- **< 150 mg/day of all kinds of proteins.** (albumin & non-albumin proteins). 4-7 mg/day out the 150mg/Day is Albumin, the remaining is Non Albumin proteins.
- **> 150 mg/day is a pathological indicator and is usually made of Albumin in Glomerular diseases**

If Albumin urinary secretion :

- 30-300 mg/day is called Microalbuminuria (indicates early renal disease)
- > 300 to < 3500 mg/ Day : overt proteinuria
- > 3500 mg/ Day : Nephrotic range Proteinuria Or Heavy Proteinuria

Urine Analysis in Nephrotic Syndrome will show:

- Lots of protein (Albumin) is secreted in the urine per day
- Must be (>3.5 g/24h urine) ; called *Nephrotic range proteinuria*
- No RBCs (some times few RBCs are occasionally seen)
- No RBCs casts
- Fat in the urine (Lipiduria) : Fatty casts, oval fat bodies & fat droplets)
- No WBCs (very few may be seen)

Clinical Presentation:

Edema due to:

1- Low serum Albumin (Low oncotic pressure)

2- Increase Renal sodium retention

Because of uncontrolled activation of the epithelial sodium channels (ENaC channels in the renal tubules)



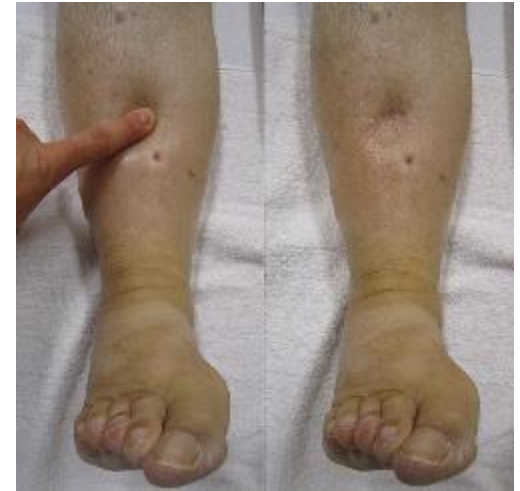

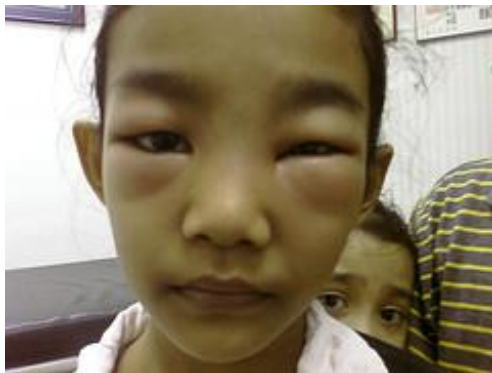

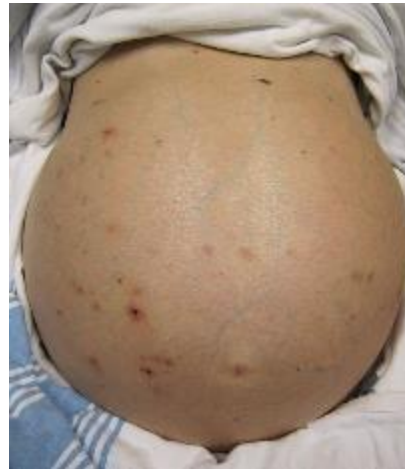

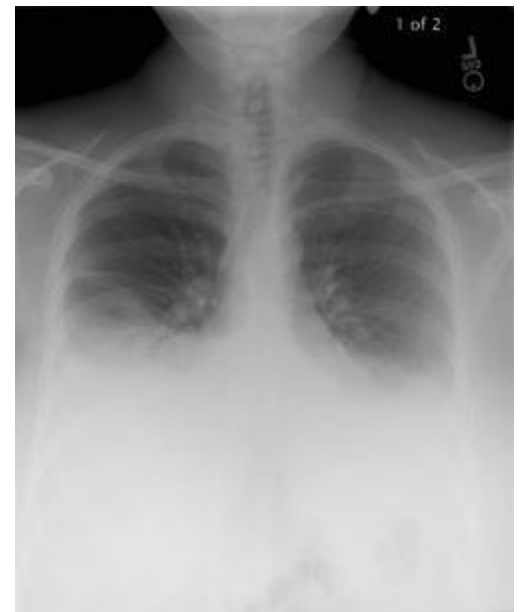

Clinical Presentation

Patients also get:

- Fatigue
- Frothy urine (froth persists for long time after voiding)
- Anorexia
- Nausea & vomiting
- Abdominal pain due to bowel edema
- Weight gain due to fluid retention
- Shortness of breath if having pleural effusion
- May be signs & symptoms of DVT, PE as complications

Glomerular Diseases that may present as Nephrotic Syndrome

- 1- primary **Focal Segmental Glomerulosclerosis (FSGS)**
- 2- **Minimal Change Disease (MCD)**
- 3- **Membranous Nephropathy (MN)**

Focal Segmental Glomerulosclerosis (FSGS)

Could be Primary Or Secondary Or Genetic

- **Focal mean**: some glomeruli are affected by sclerosis (the rest of them look normal)
- **Segmental means**: sclerosis only involves a segment of each glomerulus that is affected by the disease.
- But most importantly; in The **primary type** : all glomeruli (the ones that are affected by sclerosis and the ones that are not affected) **ALL** of them will have a **diffuse foot processes effacement** (thus Nephrotic syndrome appears as the clinical presentation).

Focal Segmental Glomerulosclerosis (FSGS)

Normal

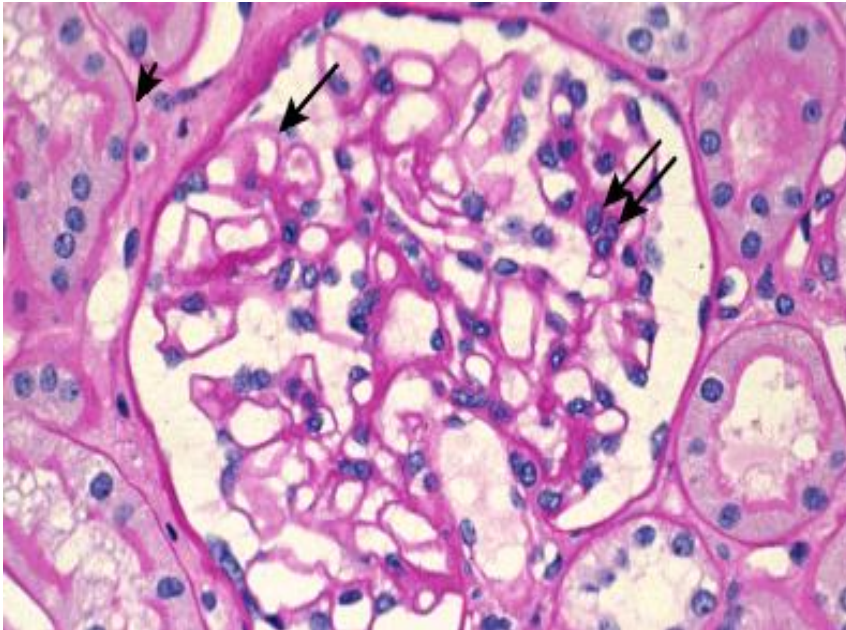

FSGS

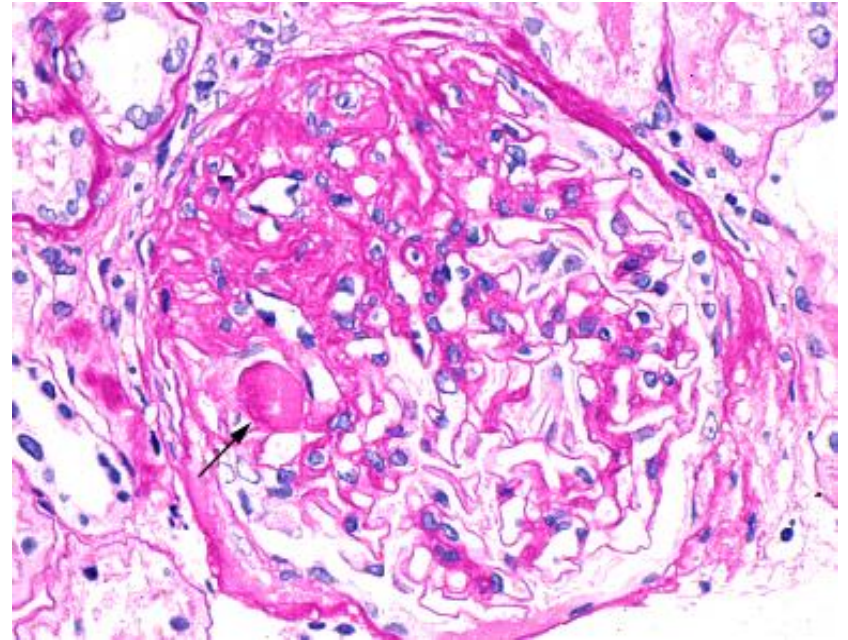

Focal Segmental Glomerulosclerosis (FSGS)

Normal



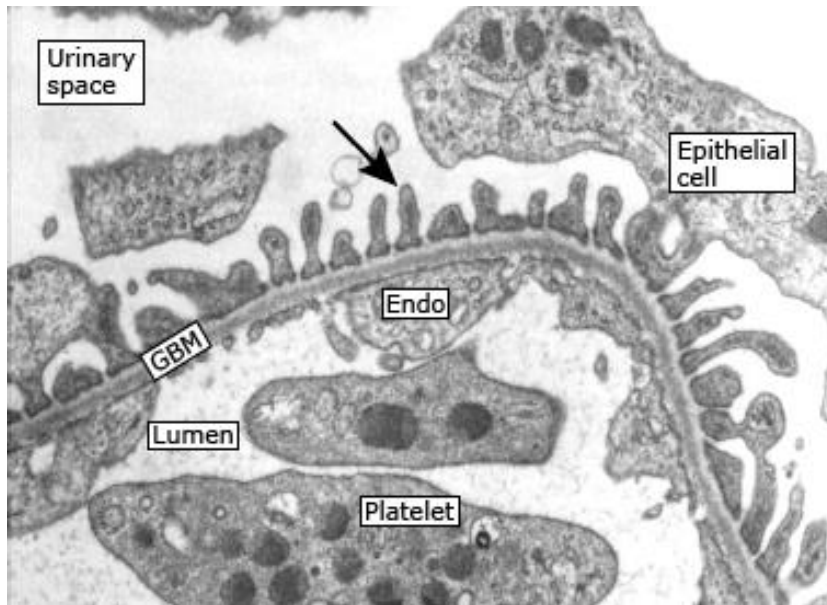

FSGS, like minimal change disease, diffuse foot process effacement but with segmental sclerosis



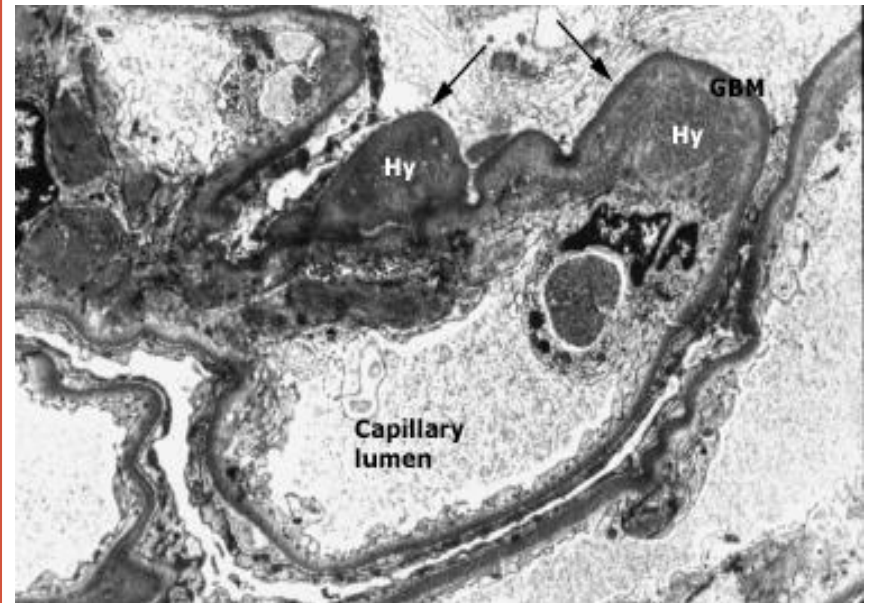

Focal Segmental Glomerulosclerosis (FSGS)

- A common cause of Nephrotic syndrome in adults.
- Causes 12 – 35 % of the cases in adults.

Focal Segmental Glomerulosclerosis (FSGS)

Can be:

Primary FSGS:

- Has sudden onset of heavy proteinuria and other manifestations of nephrotic syndrome.
- ? Circulating Factor (like autoantibodies) targets podocytes and causes effacement of foot processes

Immunosuppressive therapy is indicated in most patients with **primary FSGS**

- First line: corticosteroids
- Second line: cyclosporine or tacrolimus (CNIs)
- Diuretics and ACEi

Focal Segmental Glomerulosclerosis (FSGS)

Or can be

Secondary FSGS:

- Proteinuria is less heavy than other causes of nephrotic syndrome, even < 3.5 gm/Day
- Serum Albumin is not very low like the primary type.
- Renal impairment is commonly seen with the secondary FSGS and this is not a good prognostic sign**

Focal Segmental Glomerulosclerosis (FSGS)

Possible causes of Secondary FSGS:

- Morbid Obesity
- Nephron loss (> 75% of renal mass) e.g renal agenesis like born with one functioning kidney
- Reflux nephropathy
- DM
- Sickle Cell Anemia
- Healing of prior GN (example IgA)
- Anabolic steroid
- Severe preeclampsia
- Drugs: Interferon, Bisphosphonates (Pamidronate), Heroin
- Infections: HIV

Focal Segmental Glomerulosclerosis (FSGS)

Secondary FSGS: not typically treated with Immunosuppression, treat the primary cause and add supportive measures to protect the kidneys, e.g. keeping blood pressure well controlled with ACEi or ARB (they also have Antiproteinuric effect) which is protective for the kidneys from long term effect of proteinuria.

Long term proteinuria that is > 0.5 gram /day can cause permanent renal tubular damage

Minimal Change Disease (MCD)

Called minimal because:

- light microscopy: *is typically showing normal glomeruli*

So also called: nil disease. (nil = nothing)

BUT:

- electron microscopy: *shows diffuse effacement of the epithelial cells' foot processes only. No other abnormality is seen.*

- So the most important difference between MCD and Primary FSGS is the presence of glomerular sclerosis in FSGS

- *there is no sclerosis in MCD.*

Cont. Minimal Change Disease (MCD)

Normal Glomerulus

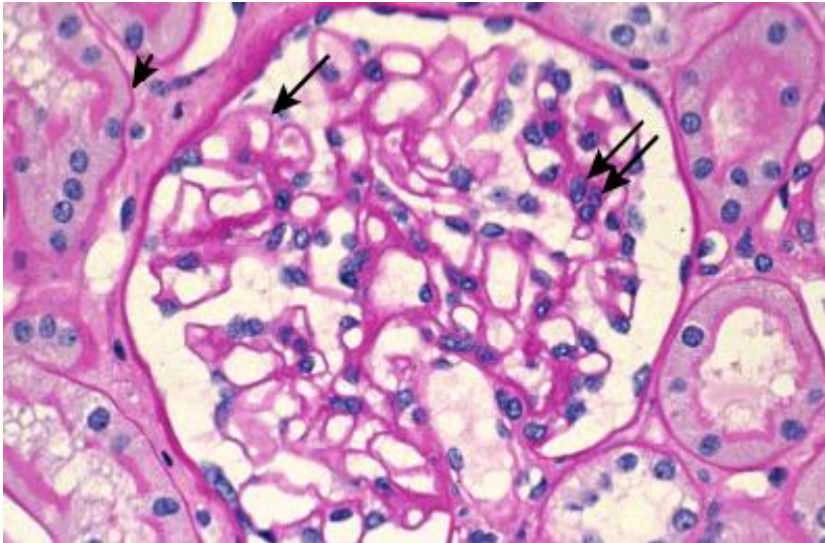

MCD, basically no abnormality is seen on light microscopy

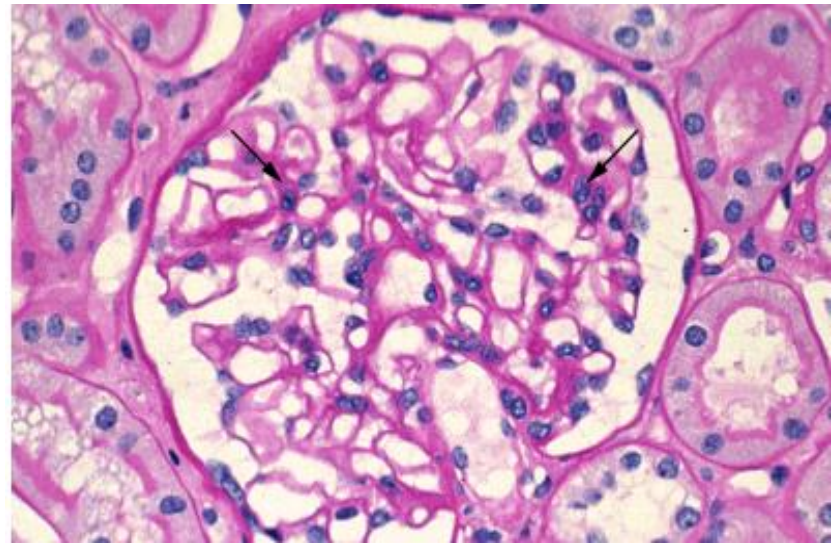

Cont. Minimal Change Disease (MCD)

Normal Glomerulus (arrows : normal foot processes)



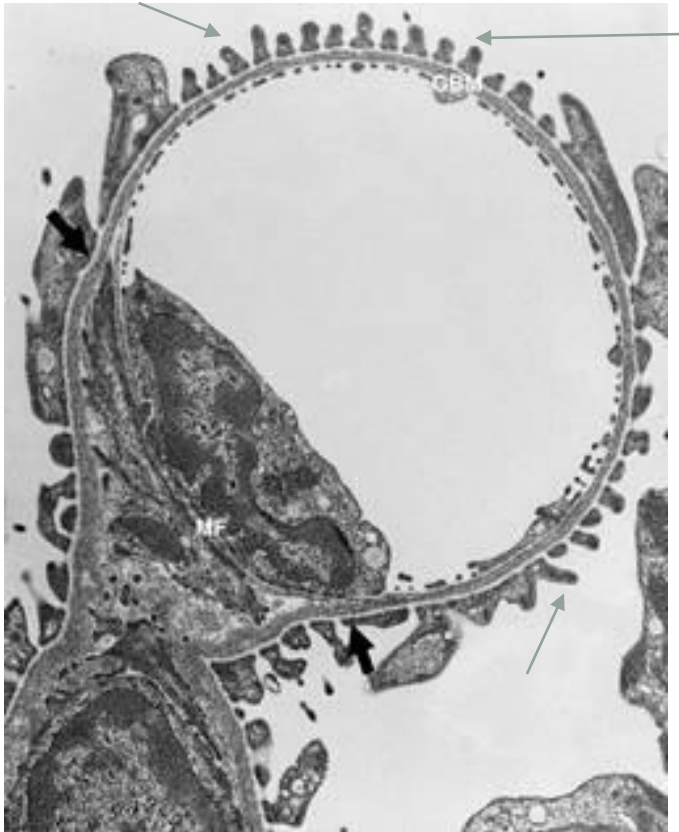

MCD, EM shows the diffuse foot process effacement (arrows)



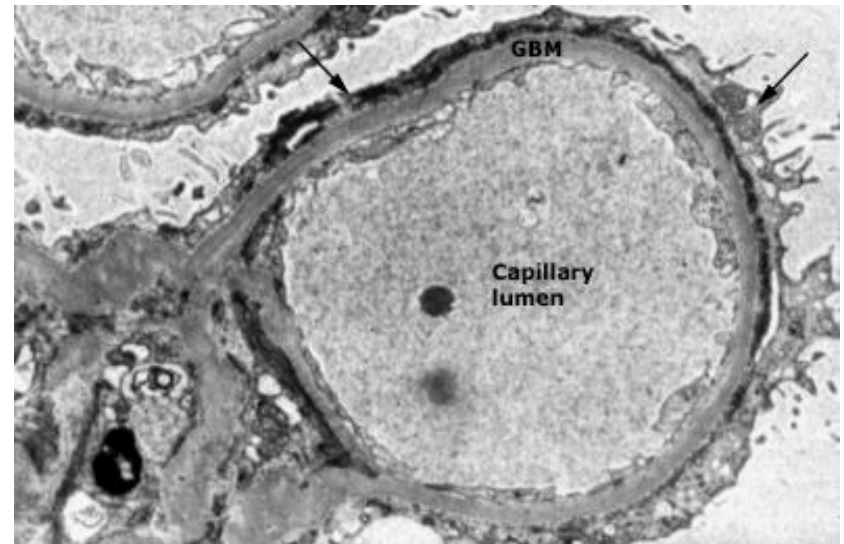

Cont. Minimal Change Disease (MCD)

It is the main cause of Nephrotic syndrome in children:

- Causes 90 % of NS cases in children < 10 years old.
- > 50 % of cases in older children

typically is corticosteroid responsive in > 90% in children, thus kidney biopsy is commonly not done on first presentation in this age group, and treatment is given empirically for such cases. *So, usually nephrotic syndrome in a child < 10 years old is due to MCD until proven otherwise.*

- It causes 10-25 % of Nephrotic syndrome cases in adults

Cont. **Minimal Change Disease (MCD)**

Can be :

Primary (Idiopathic)

or

Secondary (much less common):

- *Drugs* (**NSAIDs**, Lithium, Sulfasalazine, Pamidronate, D-penicillamine, some antibiotics)
- *Neoplasm* (**Hodgkin Lymphoma**, non-Hodgkin lymphoma, and leukemia)
- *Infections* (TB, syphilis)
- Allergy

Cont. Minimal Change Disease (MCD)

Clinical presentation:

- Typically has a sudden onset Edema (rapid onset)
- BP may be normal or slightly elevated
- Heavy proteinuria (Nephrotic range)
- Lipiduria
- Hypoalbuminemia (usually very low serum Albumin)
- Hyperlipidemia
- Creatinine is always within the normal range or slightly elevated and normalizes with remission

Cont. Minimal Change Disease (MCD)

Diagnosis:

Must do kidney biopsy in adult patients with this presentation,
It will show Diffuse effacement of foot process ONLY.

Treatment: immunosuppression with

First line: Corticosteroids

Second line: oral Cyclophosphamide, Cyclosporin

Membranous Nephropathy (MN)

- **Most common cause of Primary nephrotic syndrome in adults** (15% and 33%)
- Mostly secondary in children (hepatitis B antigenemia)
- Presentation: slowly developing nephrotic syndrome (few weeks)

Membranous Nephropathy (MN)

Normal



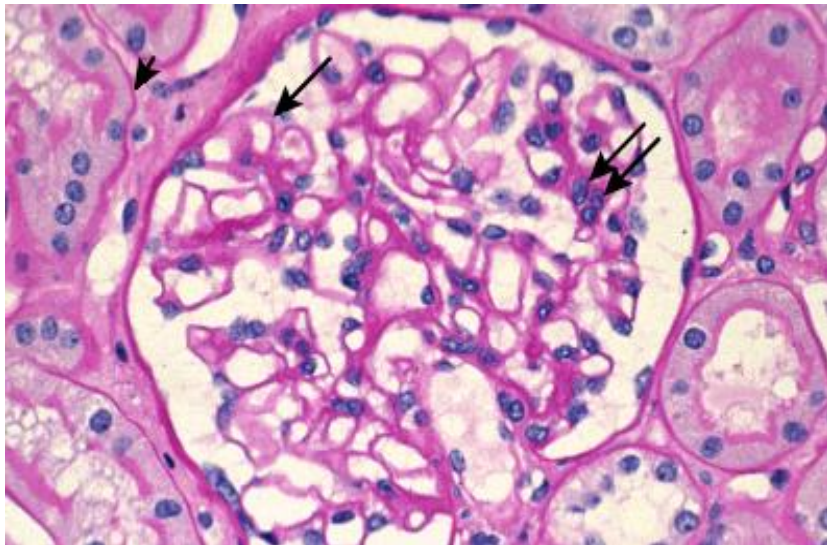

MN



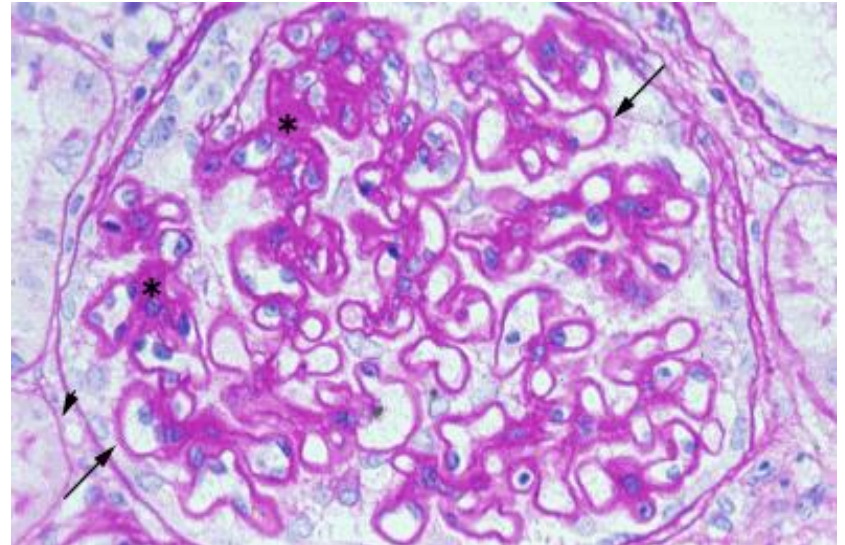

Diffuse thickening of the glomerular capillary wall throughout all glomeruli (IgG and C3 deposition)

Membranous Nephropathy (MN)

Normal (no deposits and foot process intact)



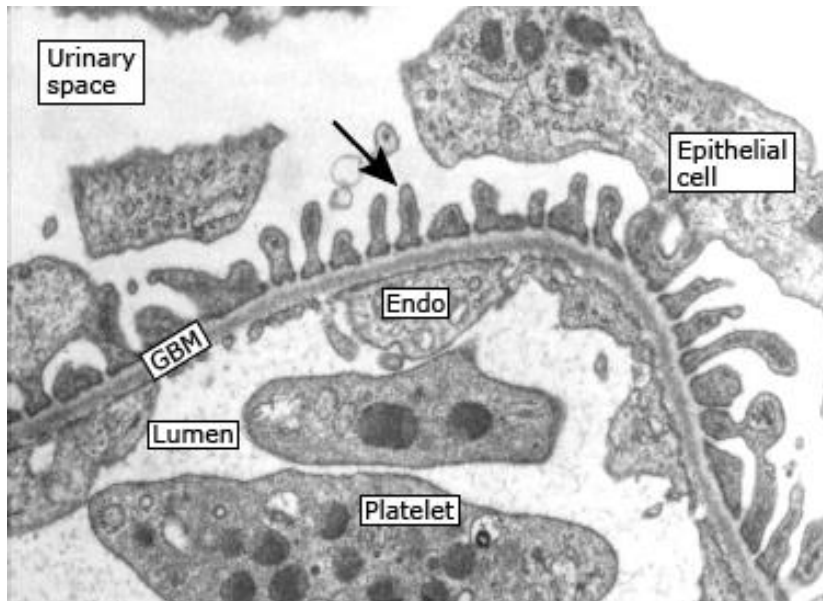

MN (arrows show subepithelial immunoglobulin deposits, foot process effacement)



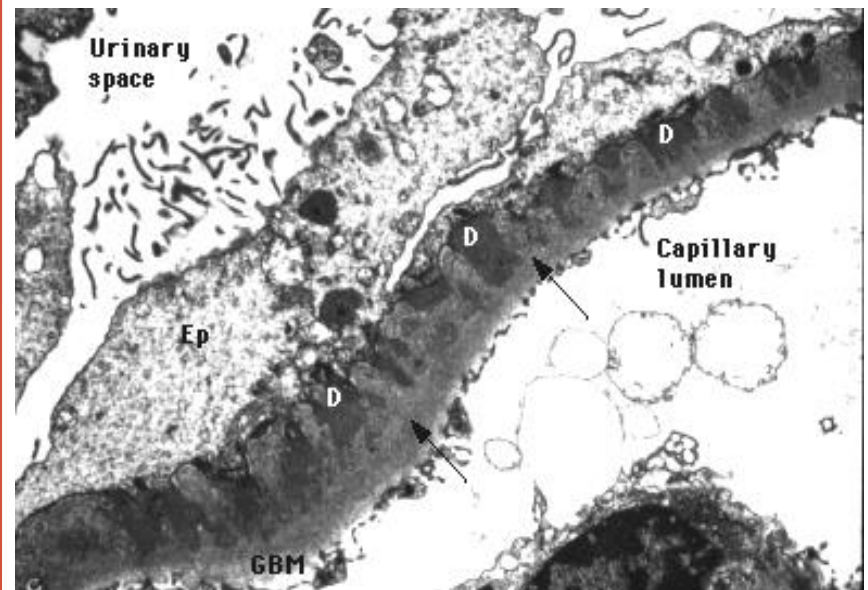

Membranous Nephropathy (MN)

Etiology:

➤ Primary (Idiopathic)

In approximately 75% of cases in adults

Anti PLA2 R antibodies can be detected in 80% of primary MN cases , useful test .

Membranous Nephropathy (MN)

Secondary: causes of MN:

➤ **Systemic lupus erythematosus (SLE)**

Class V Lupus Nephritis (10-20%)

- Drugs: penicillamine, IV gold salts, high dose Captopril, and NSAIDs, Anti-TNF.
- Infections: Hepatitis B, Hepatitis C, syphilis
- **Malignancy: solid tumors** like prostate, lung, or GI (this why age appropriate screening for cancer should be done for adults with MN)

Membranous Nephropathy (MN)

Treatment of Primary MN

- Corticosteroids plus
- Cyclophosphamide or cyclosporine
- May be Rituximab

Secondary MN

- Mainly target the primary disease that caused MN, and treat the Nephrotic syndrome manifestations.

Other **important secondary causes** of Nephrotic syndrome in adults:

- **Diabetes Mellitus**
- **Amyloidosis**
- IgA Nephropathy
- MPGN

Nephritic Glomerular diseases - GN

When we say **Nephritic**; it means a clinical pattern of presentation for a group of GNs, and not a syndrome like what we saw in Nephrotic causes.

The **Nephritic** pattern is always indicative of underlying **inflammatory process in the glomeruli**; causing inflammatory modulators attraction, cellular proliferation and eventually glomerular permanent dysfunction if left untreated.

The Glomerular mesangial cells, endothelium and GBM components of the Glomerulus are likely going to be targeted because of their proximity to blood circulation.



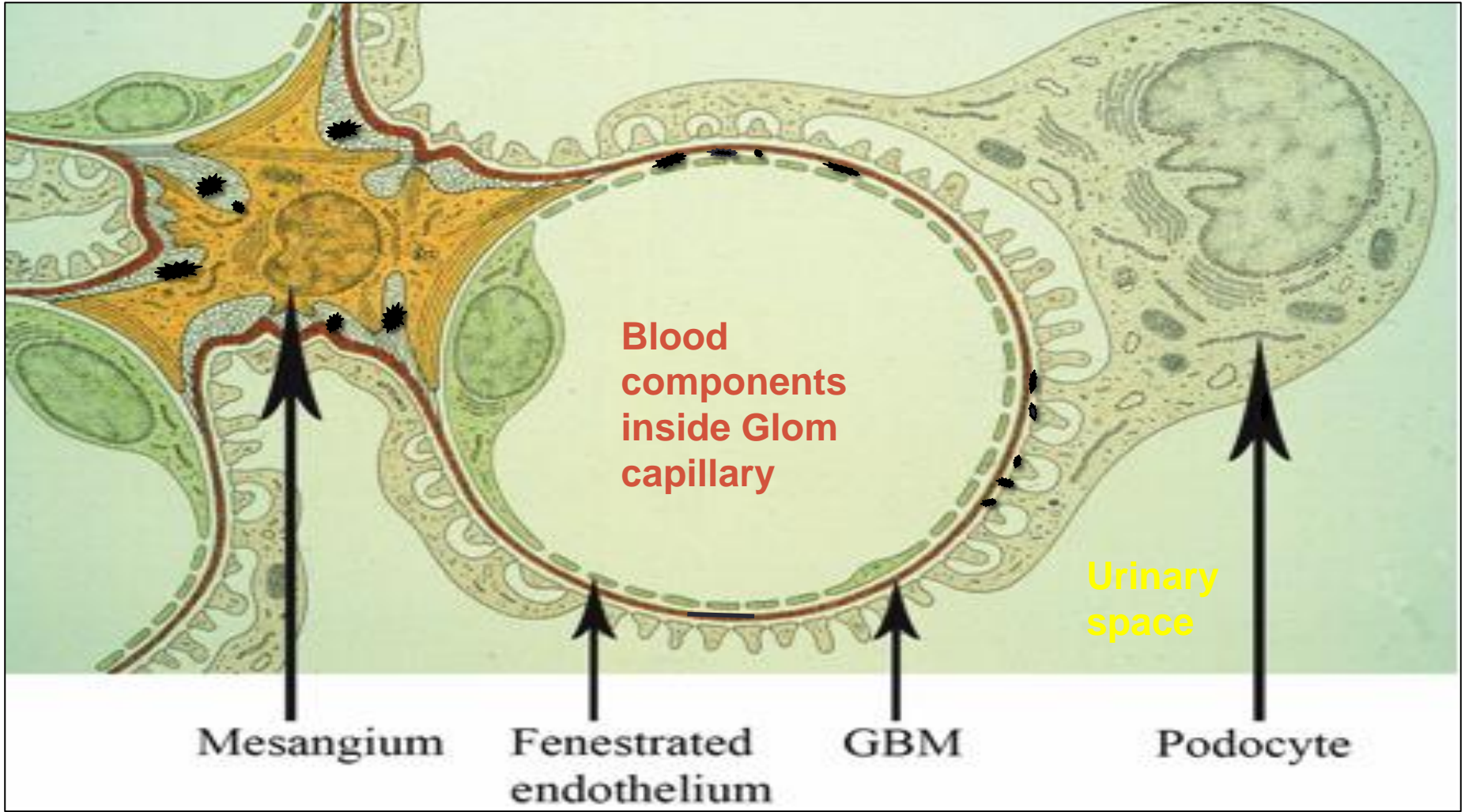

Proteinuria and Hematuria

A normal capillary in a glomerulus keeps red blood cells, white blood cells and most proteins in the blood and only lets watery fluid into the urine.

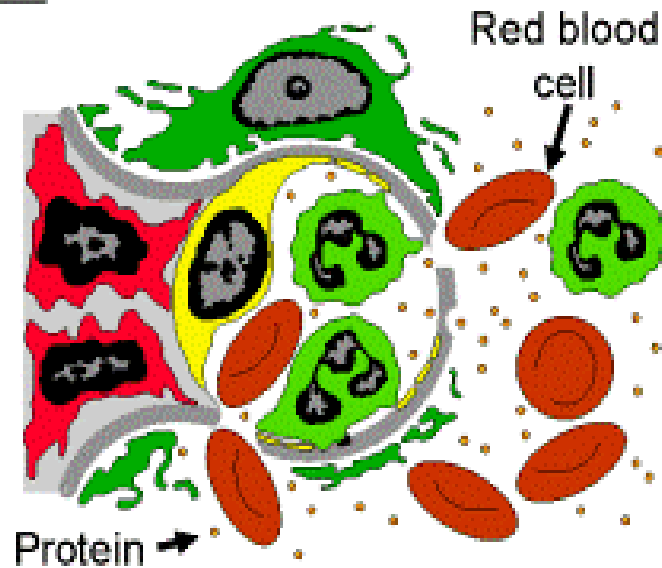

A capillary in a diseased glomerulus lets protein into the urine (proteinuria) and red blood cells into the urine (hematuria).

Dysmorphic RBCs in urine microscopy



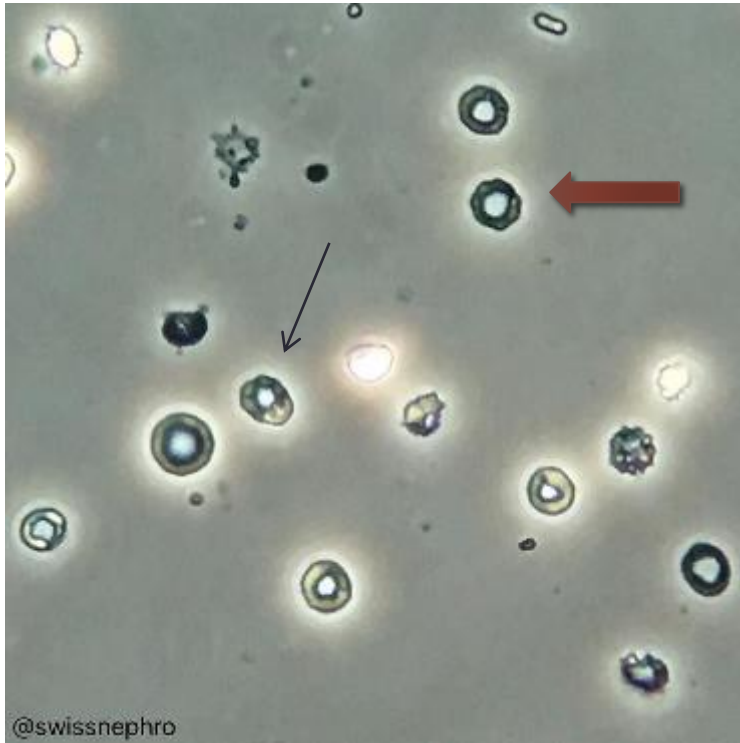

Normal looking RBCs in urine microscopy



The Nephron



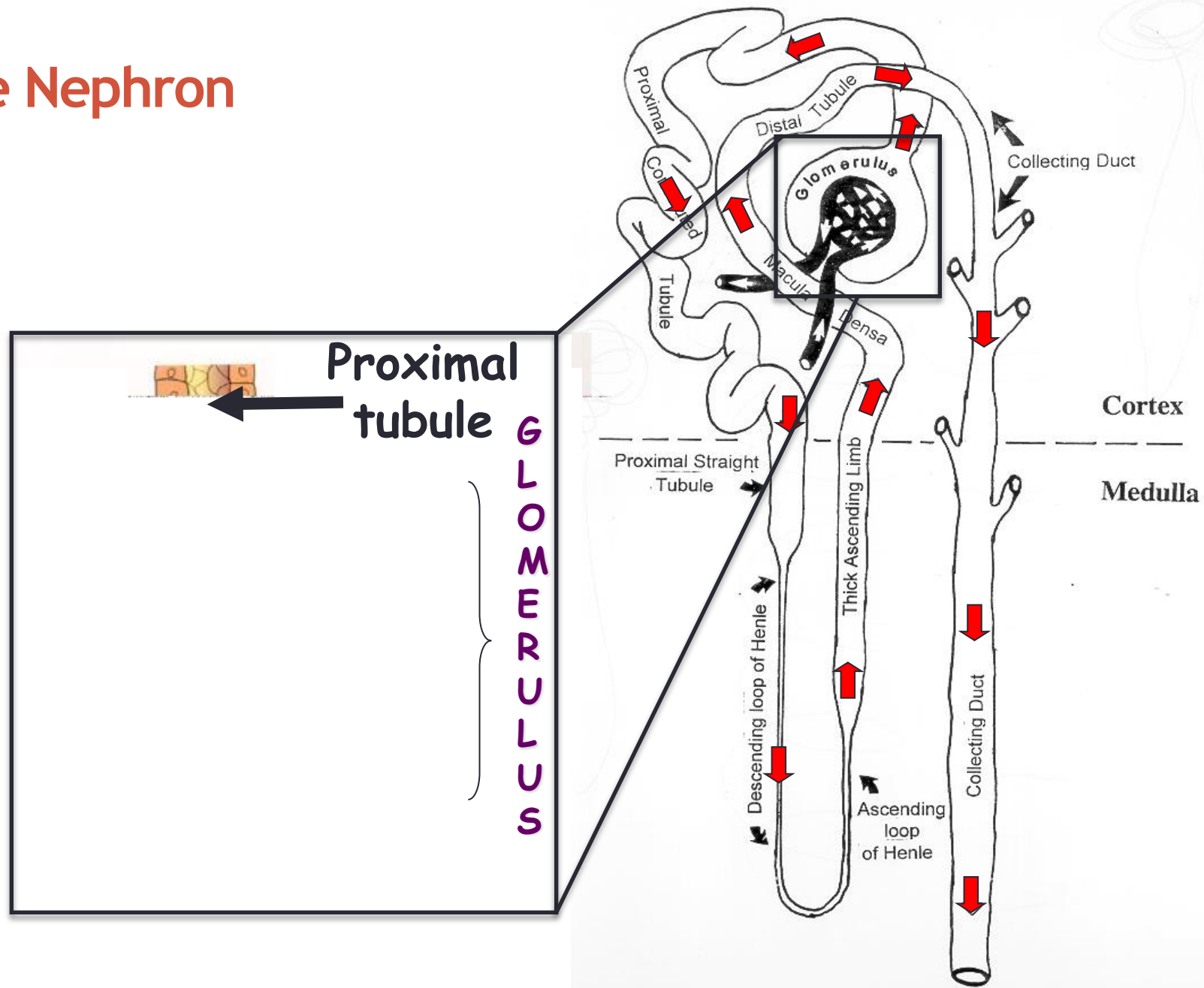

RBCs cast

formed by naturally occurring *Tamm-Horsfall* mucoprotein in the distal tubules & collecting ducts when they become loaded with RBCs coming from the inflamed Glomerulus (due to GN)



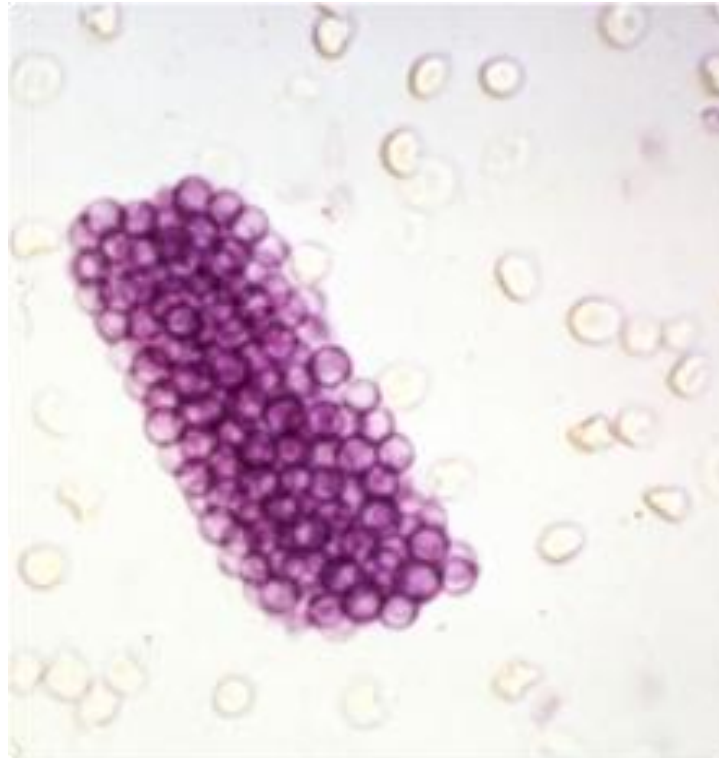

Nephritic urine will show:

- Red Blood Cells (RBCs)
- RBCs casts, or cellular casts
- Dysmorphic RBCs (RBCs lose their smooth surface while passing through the cracks in the inflamed glomerular capillary wall)
- Proteinuria (at variable amount from subnephrotic to nephrotic range)

Dysmorphic RBCs & RBC casts are called **Active Urinary Sediments** when seen under microscope in urine sample (Active = indicative of underlying glomerular inflammatory process; requiring **urgent medical attention**)

Nephritic clinical manifestations:

- **AKI** (Acute Kidney Injury) =Acute Renal impairment or Failure= elevated Creatinine) & electrolytes imbalance.
- **Decreased Urine output**
- **Edema**
- **High Blood Pressure**
- May have other manifestations of systemic vasculitis since some GN types are actually vasculitis (e.g. skin rash, pulmonary hemorrhage, etc) or symptoms and signs of an underlying connective tissue disease
- Positive immune markers: ANA, Anti-DNA, low complements, +ve ANCA (depends on the cause of GN or the underlying primary autoimmune disease)

Normal Glom.

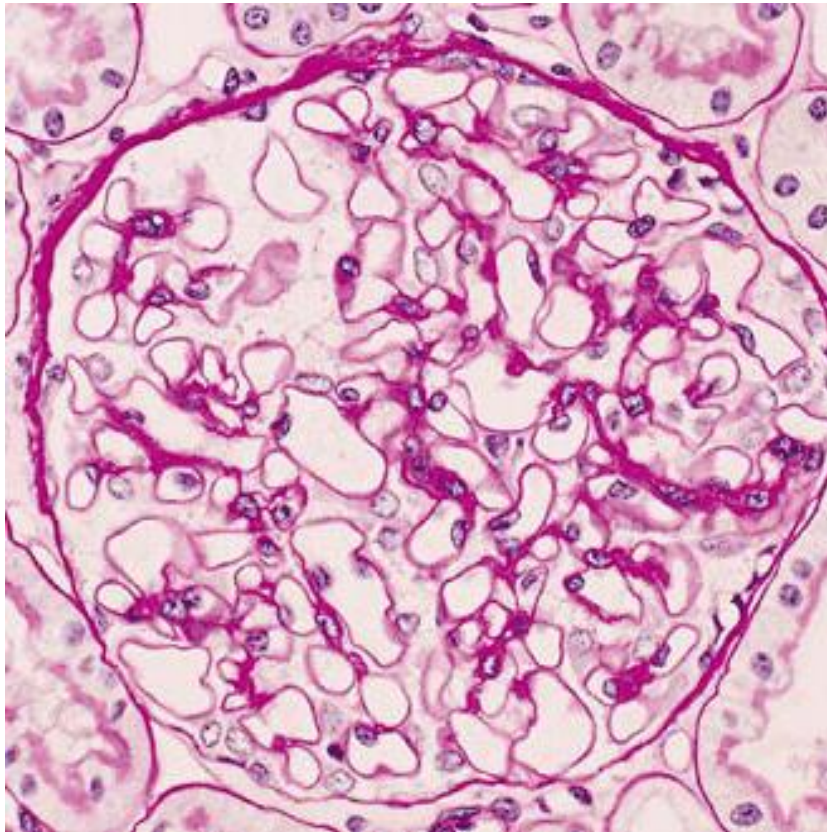

Glom. with proliferative
(inflammatory) GN

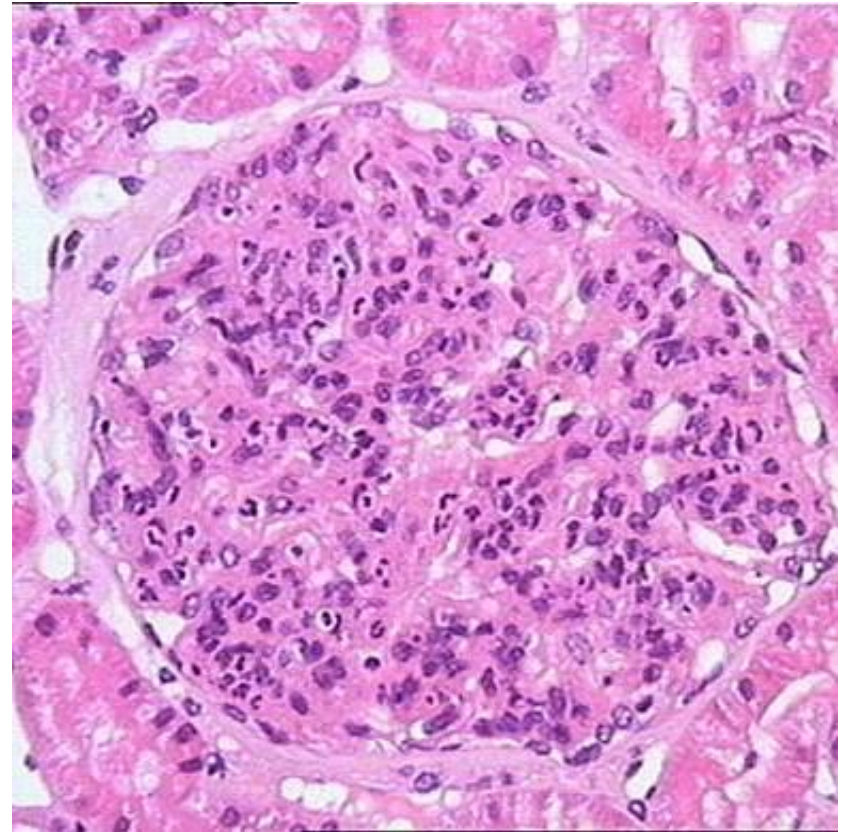

Crescentic GN; is a very bad GN!!!! It means very sever form of GN

- Normal Glom.



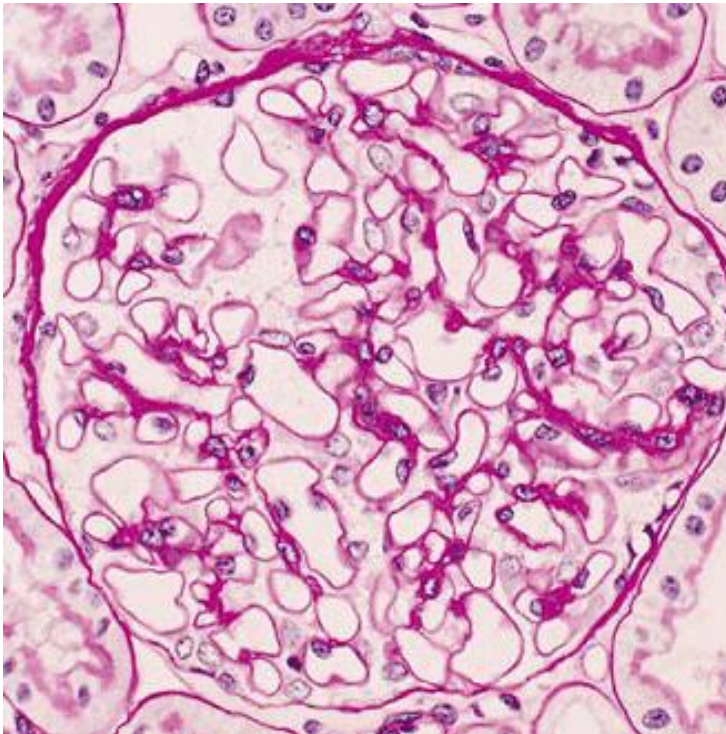

- Glom. with Crescent formation



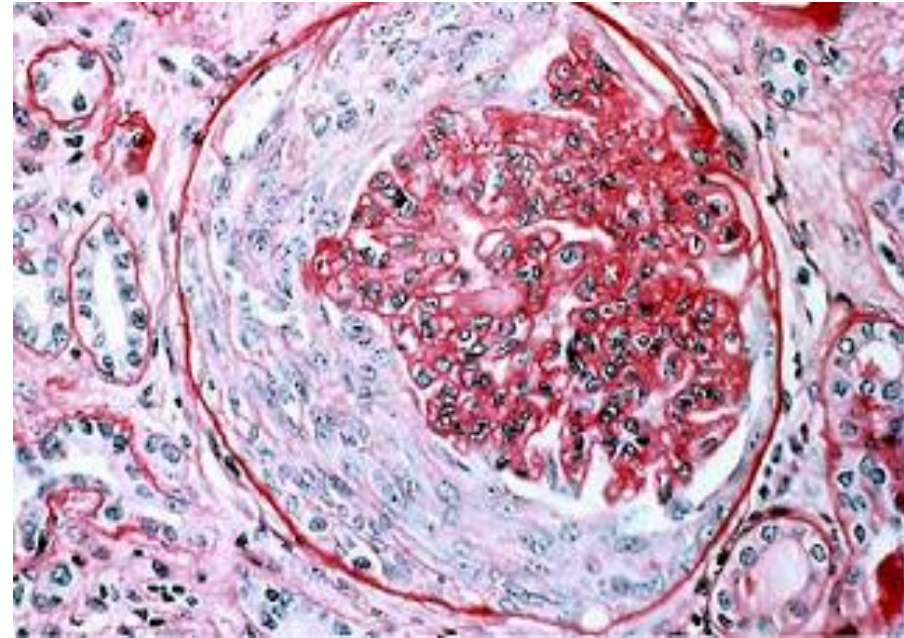

Indicates severe inflammation & worse outcome if not treated in a short time from presentation

Nephritic Glomerular diseases or Glomerulonephritis or GN

Renal Diseases that can present with **Nephritic** picture:

- IgA Nephropathy / HSP (Henoch-Schönlein purpura)
- Post streptococcal glomerulonephritis (PSGN)
- SLE with Lupus Nephritis
- Anti-GBM antiGlomerular basement membrane (called Goodpasture's disease if there is lungs involvement)
- ANCA vasculitis (e.g. Wegner's Granulomatosis)
- Membranoproliferative GN (MPGN)

IgA Nephropathy

- Most common type of Primary GN in developed countries
- Can present as dark urine (**hematuria**) **1-3 days** after upper respiratory tract infection. (**< one week of URT infection**)
- But commonly picked up **incidentally** by finding abnormal urine analysis (Hematuria+/- Proteinuria) done for other reasons with no symptoms; e.g. pre-employment investigations.
- It has a chronic course that may or may not worsen.
- Needs kidney biopsy to reach the diagnosis.

- The diagnosis is made by finding abnormal deposition of Ig A immunoglobulin in the Glomeruli, it elicit a local inflammatory response in the Glom mesangium (causing mesangial expansion)

Urine color 3 days after upper respiratory tract infection in IgA (the typical)



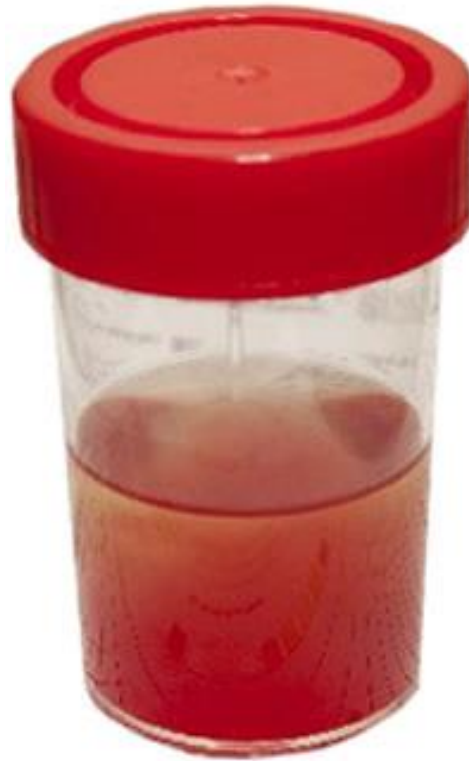

- It is thought to be secondary to altered mucosal immunity that leads to excessive structurally altered IgA synthesis followed by deposition in the gloms.
- There is really no effective immunosuppressing therapy except in severe cases where it can be tried.
- Most important treatment is to control the blood pressure which also decreases the proteinuria , with ACEi or ARB.
- HSP (Henoch-Schönlein purpura) is a systemic vasculitis caused by immune deposition of IgA in different organs; typically skin capillaries (causes purpuric rash), bowel (abd pain) and kidneys (hematuria and proteinuria)

IgA

Normal Glomerulus



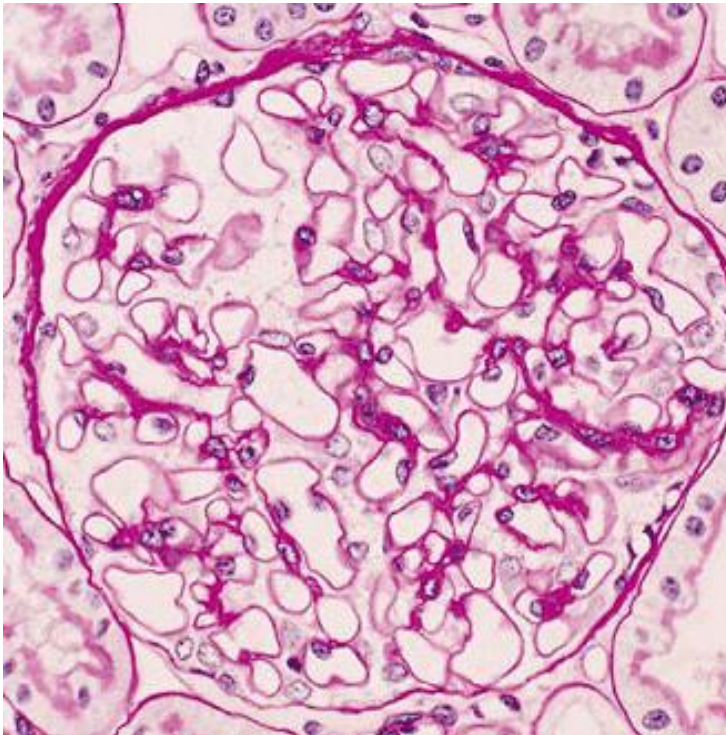

IgA Nephropathy (IgA deposits in mesangium)



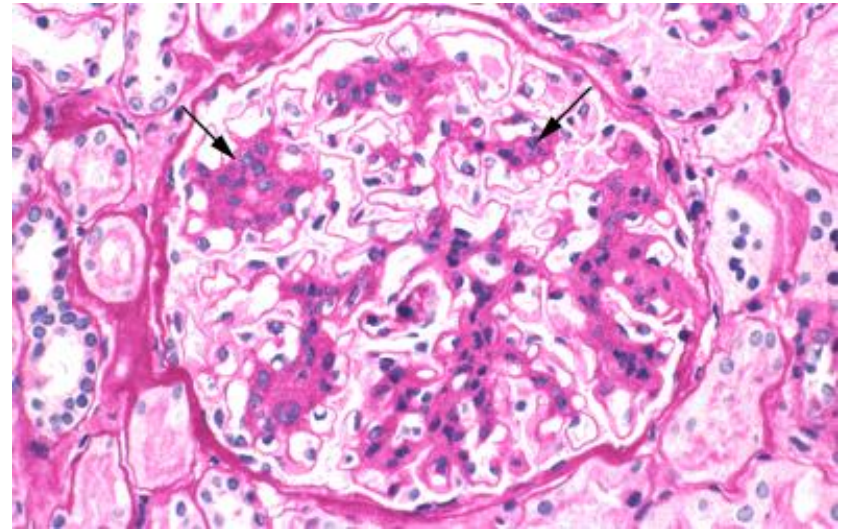

IgA IF
Immunoflorecent



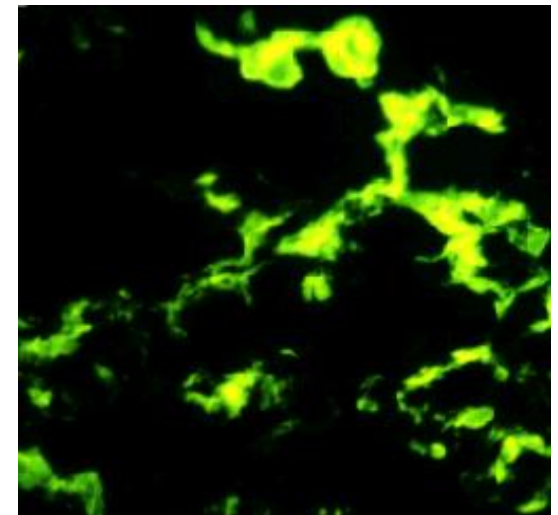

Post streptococcal glomerulonephritis (PSGN)

- Typically caused by throat infection with Gram positive cocci (**Group A beta-hemolytic Streptococcus** (GAS)).
- But also can be caused by Staphylococcus soft tissue or bone infection in adults.
- Bacterial Antigen cross react with Glom antigens, or may be an immune-complex (Antigen-antibody) response that is responsible for glomerular capillary injury.
- Patients present with frank **hematuria** usually **after one week** and up to 3 weeks from the start of infection.
- **Blood Serum will show positive Antistreptolysin (ASO) titer.**
- **Low C3**, Normal or slightly low C4 in the serum.
- May have positive throat culture or may not at time of presentation.
- Children have better and faster recovery than adults (self recover)
- Treatment is usually supportive= wait and see, some times they need dialysis until kidneys recover from inflammation.

Cola colored urine in Post Strep Glomerulonephritis (usually one week or more after the infection)



Lupus Nephritis

- **Lupus (SLE : Systemic Lupus Erythromatosis):** *The Disease with a Thousand Faces*
- Kidneys can be affected by SLE like other organs.
- The degree of involvement can be from mild (or even not visible to the physician) to a very severe one causing ESRD in few months or few weeks.
- Most important in dealing with these cases is having a high level of suspicion of its presence (i.e renal involvement) and to start immediate workup & referral for diagnosis and treatment.

Lupus Nephritis

- Kidney biopsy is mandatory to make the diagnosis.
- Low complements (C3, C4) level + positive SLE markers (ANA, Anti DNA) + abnormal urine analysis +/- abnormal renal function should make you think of its presence.
- Lupus Nephritis treatment depends on the findings in renal biopsy (6 classes of histological involvement)
- It usually involves high degree of immunosuppressing medications from steroids, Mycophenolic Acid Mofetil, and Cyclophosphamide

ANCA vasculitis

- Autoimmune disease that involves the presence of Neutrophils adhesion enhancing molecule called:

ANCA=Anti-neutrophil cytoplasmic antibody

This molecule establishes SMALL vessels vasculitis cascade

There are two types of ANCA molecules:

1- C-ANCA= **C**ytoplasmic type, more commonly causing Granulomatous Polyangiitis = old name *Wegner's Granulomatosis* (so a **granuloma forming disease**)

Newer lab test: PR3-ANCA for C-ANCA

2- P-ANCA= **P**erinuclear type, more commonly associated with Microscopic Polyangiitis & Churg-Strauss syndrome

Newer lab test : MPO- ANCA for P-ANCA

ANCA vasculitis

- Upper airways and lung involvement is common and patients can present with renal and pulmonary manifestations (GN + Pulmonary hemorrhage: hemoptysis)
- Diagnosis is made by kidney biopsy and positive ANCA titer in the serum (PR3 or MPO)
- Kidney pathology will show severe Glomerulonephritis; maybe RPGN; but all staining with immunofluorescence for immunoglobulins is **NEGATIVE**; hence the name **Pauci-Immune vasculitis or GN (Pauci = little or non means no deposition of immunoglobulins that caused GN so most likely diagnosis is ANCA)**
- It is usually an aggressive disease that should be treated with potent immunosuppressing medications. (high dose corticosteroids & cyclophosphamide).

Anti-GBM antibody disease

(Anti Glom Basement Membrane)

- Due to autoantibody against (alpha-3 chain) of type IV Collagen that is found in Glomerular basement membrane & lungs alveolar basement membrane.
- So the manifestations will be: vasculitis in kidneys and lungs:
 - 1- **Glomerulonephritis** (can be the only presenting finding) &
 - 2- **Pulmonary hemorrhage** (disease is called *Goodpasture's disease if Lung vasculitis + GN*)
 - 3- positive test for Anti-GBM antibodies in the serum
 - 4- Kidney biopsy shows the diagnostic Immunofluorescence pattern : Linear stain of IgG (the anti GBM) and C3

Linear Anti-GBM staining in the Glomerulus by Immunofluorescence is a *Diagnostic test (staining the auto antibodies at their site of deposition in the targeted antigen)*



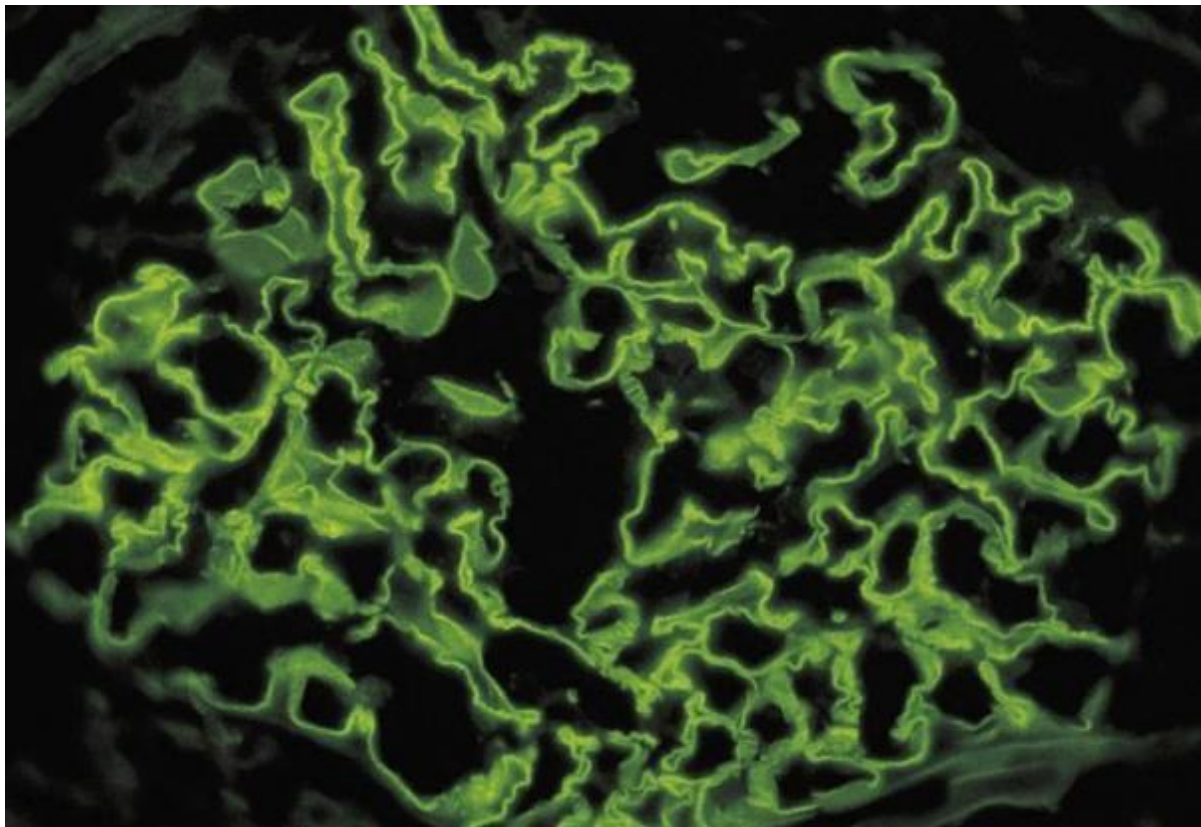

Anti-GBM

- Treatment is always started immediately to remove the antibodies by **Plasmapheresis** and preventing further antibodies production by giving heavy immunosuppression that includes corticosteroids and cyclophosphamide.

Membranoproliferative GN (MPGN)

It is a pathological description & has multiple causes.

It may present with Nephritic picture or Nephrotic syndrome

The primary (idiopathic) MPGN is mainly seen in children.

The secondary type is seen in adults due to:

- Hepatitis B and C
- Endocarditis
- Lupus and Sjogren's syndrome
- Cancer
- Complement deficiency

Urine analysis comparison for Glom diseases

Urine analysis test	Normal urine	Nephrotic	Nephritic
Albumin	Nil	+++ / +++++	From + to +++
RBCs	Nil (<2)	Nil	+ to +++
Fat	Nil	++	Nil
Cellular casts	Nil	Nil	+++
Dysmorphic RBCs	Nil	Nil	+++
Color	Clear yellow	Frothy	If subclinical normal color Or blood color or cola colored

	NS	Nephritic (GN)
Pathology	Mainly a Podocytes disease present with foot process effacement +++++ Usually No Glom inflammation	Is an inflammatory disease involves any or all of Glom elements: Base Membrane, Endothelium or mesangium. Foot Proce effacement ++
Proteinuria	> 3.5 g/Day	Variable amount from few 100s mg to grams / day
Urine microscopy	No hematuria + Lipids (Lipiduria)	+ RBCs, + dysmorphic RBCs, + RBC casts (active sediments)
Labs	Low serum Alb < 30 gm/L High serum Cholesterol	Low GFR=Renal impairment Electrolytes imbalance
Clinical	Edema +++++ BP maybe high	Edema ++ depends on severity High BP ++ Symptoms & signs of renal impairment or vasculitis
Complications Acute	Thrombosis Infection , AKI	RPGN (crescentic disease) AKI (Acute kidney injury)
Complications chronic	Vascular Atherosclerosis, Renal Tubular atrophy & Fibrosis then CKD then ESRD	Glom sclerosis then CKD (chronic Kidney disease) to ESRD