Valvular Heart Diseases



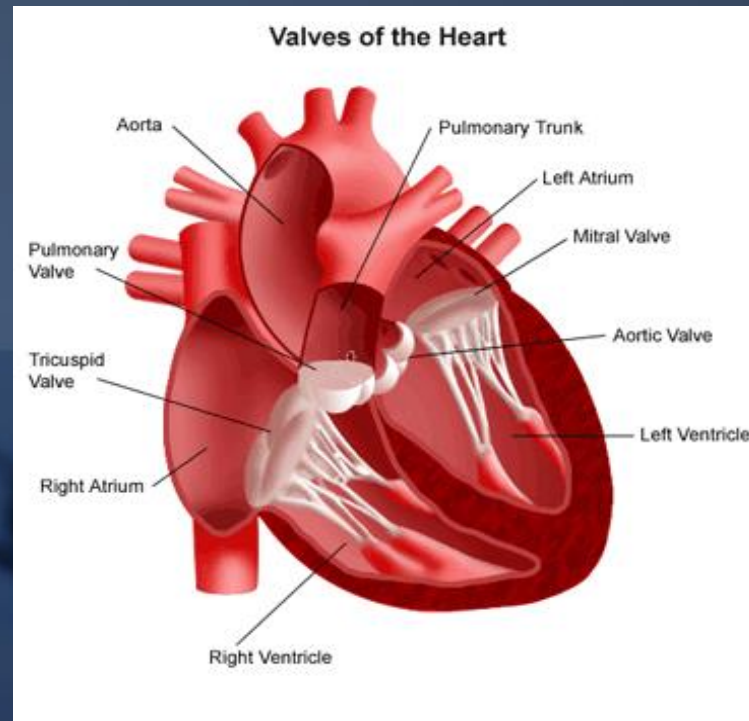

ALL cardiac valves can be involved in pathological processes



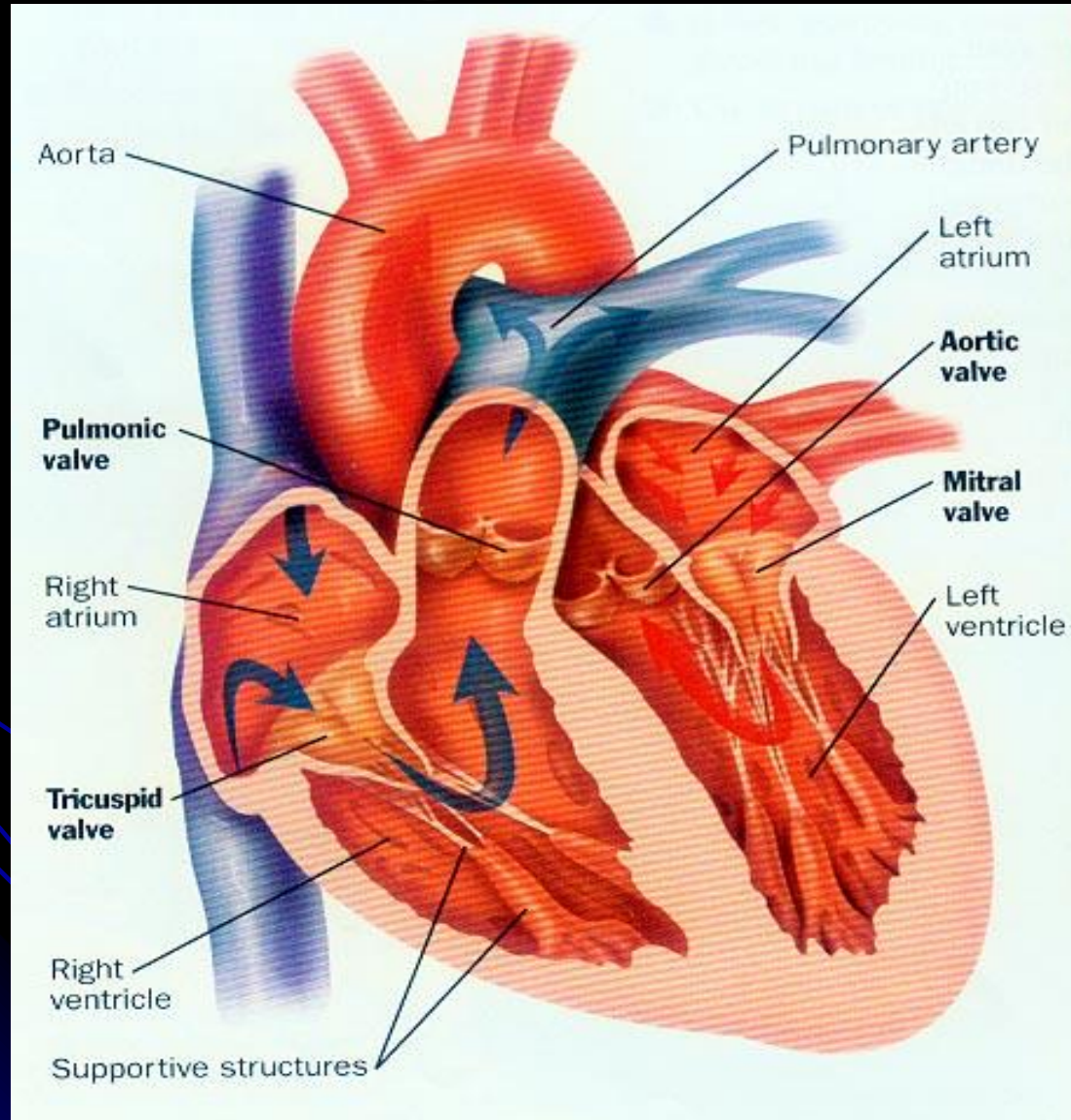

Etiology

- **Congenital :**

- Bicuspid or unicuspid .
- Subvalvular or supra-valvular .



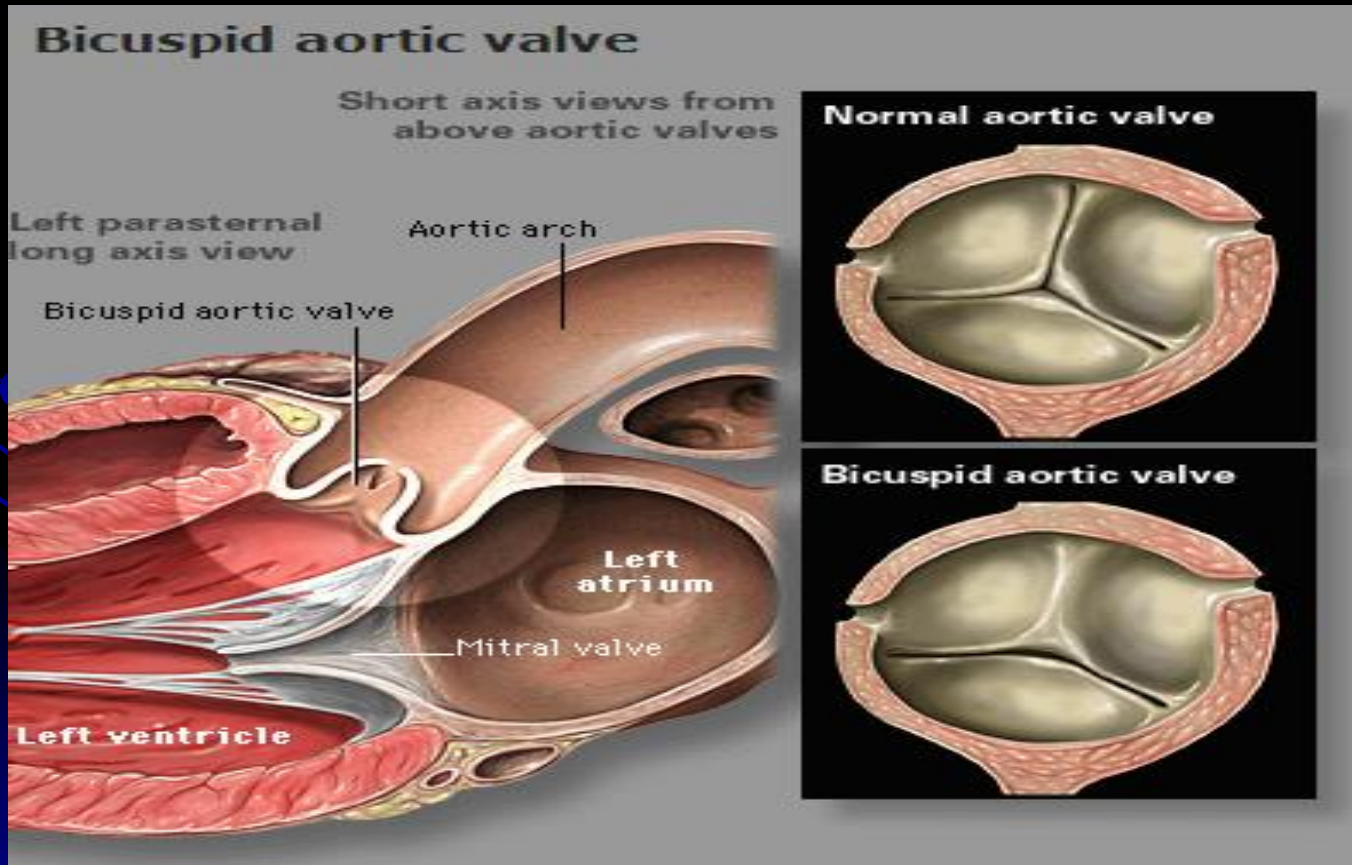

Etiology - continue

- **Acquired :**

- Rheumatic .
- Degeneration .
 - myxomatous
 - calcification
- Ischaemic .
- Infective Endocarditis .
- Valve ring dilatation .

TYPES of Presentations

- Acute Presentation :

- Acute mitral regurgitation due to
eg acute myocardial infarction

- acute chordae tendineae rupture



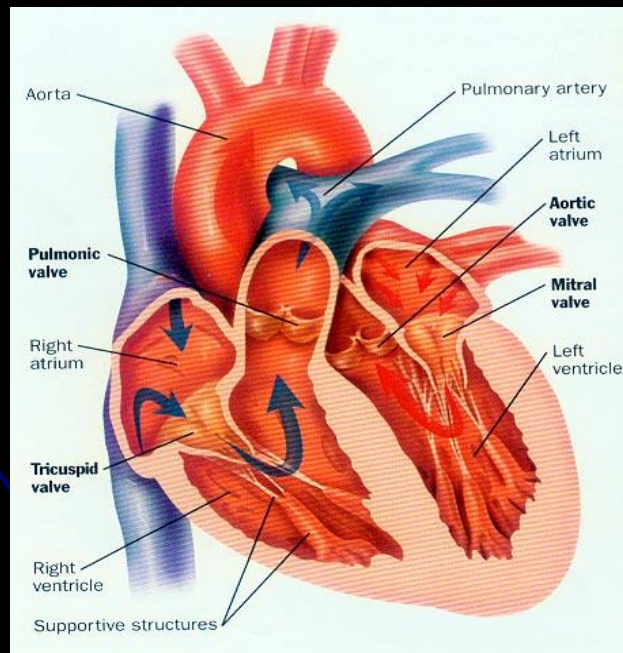

TYPES of Presentations

- Chronic Presentation :

- Chronic mitral regurgitation due to
eg RHRUMATIC fever .

- Mitral valve Prolapse .

- Chronic aortic regurgitation due to
eg Bicuspid Aortic valve .

HEAMODYNAMICS Consequences

- Pressure Overload :

- Aortic stenosis

- Left Ventricular hypertrophy

- Mitral stenosis

- Left Atrial hypertrophy & dilatation



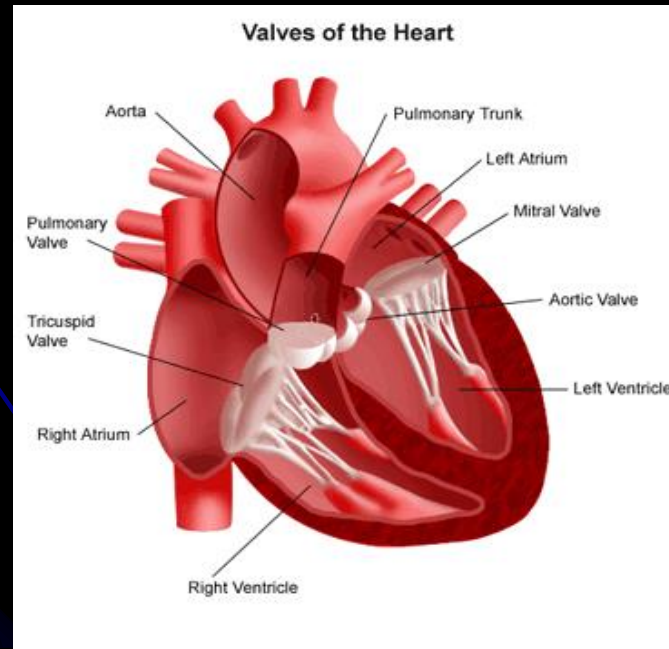

HEAMODYNAMICS Consequences

- Volume Overload :

- chronic mitral regurgitation

 - dilated left ventricle & left atria

- chronic tricuspid regurgitation

 - dilated right ventricle & right atria

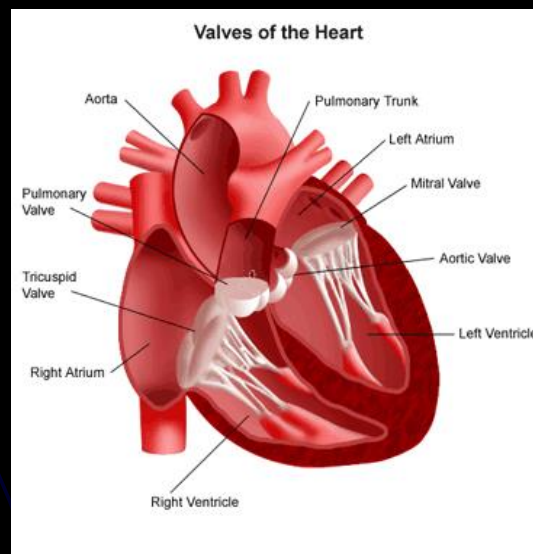

SYMPTOMS

- Dyspnea , paroxysmal nocturnal dyspnea orthopnea .
- Palpitation .
- Chest pain .
- Dizziness , prefainting ,syncope .
- Oedema , Ascites
- Cough .
- Fatigue
- Hemoptysis
- Symptoms of thromboembolic complication .

Signs of Valvular Diseases

- Abnormal look (mitral facies) .
- Abnormal pulse (Atrial fibrillation) .
- Abnormal JVP
- Apex beat abnormality .
- Sternal or parasternal heave .
- Thrill .
- Abnormal heart sound .
- MURMURS .
Systolic or Diastolic .



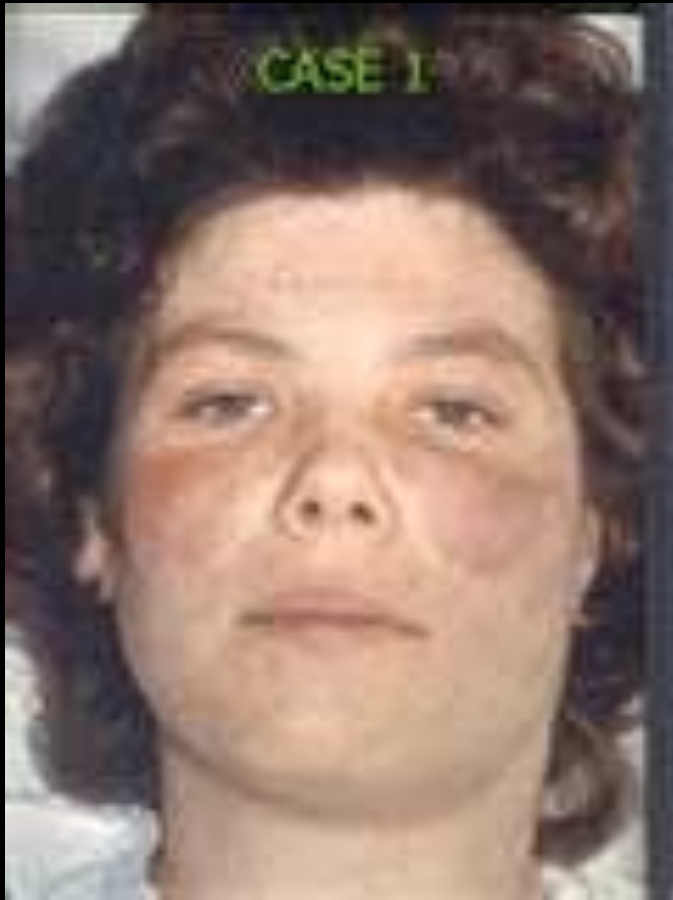

Jugular Venous Pulsation Evaluation



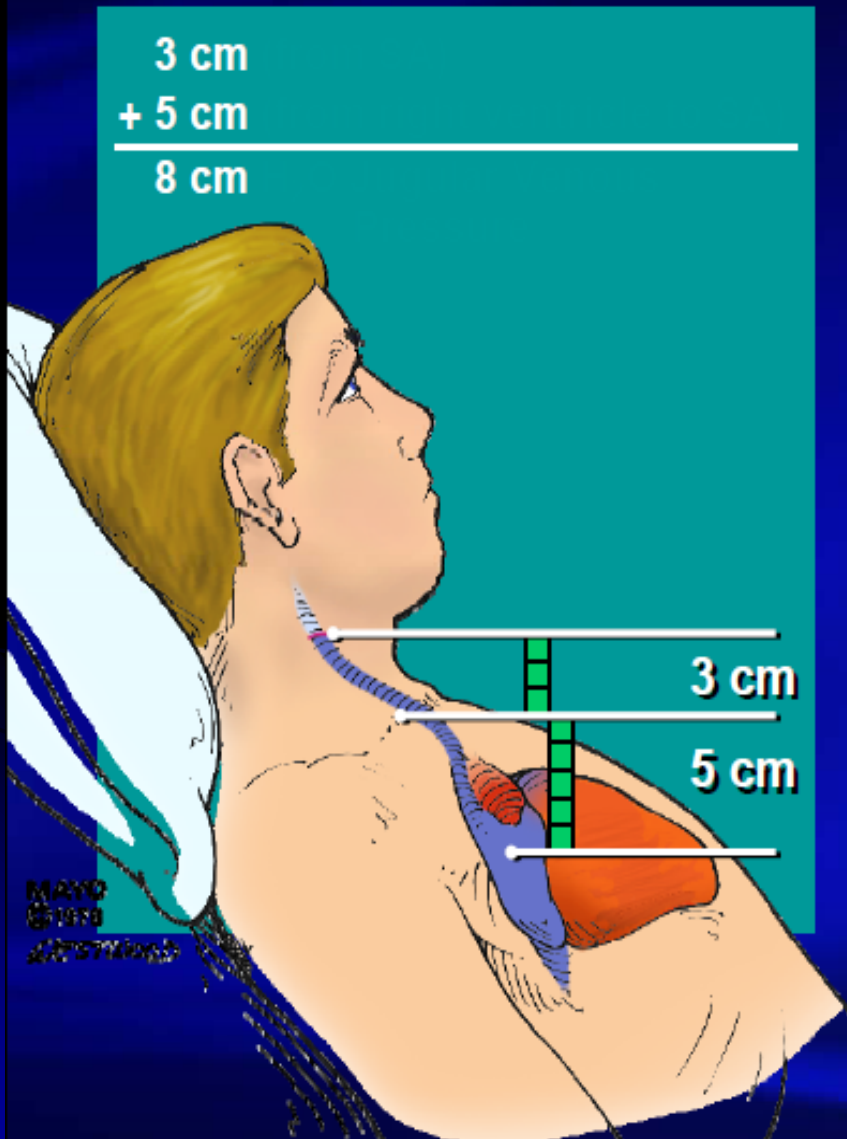

Adapted from
Constant: Bedside Cardiology 4th ed. 1994



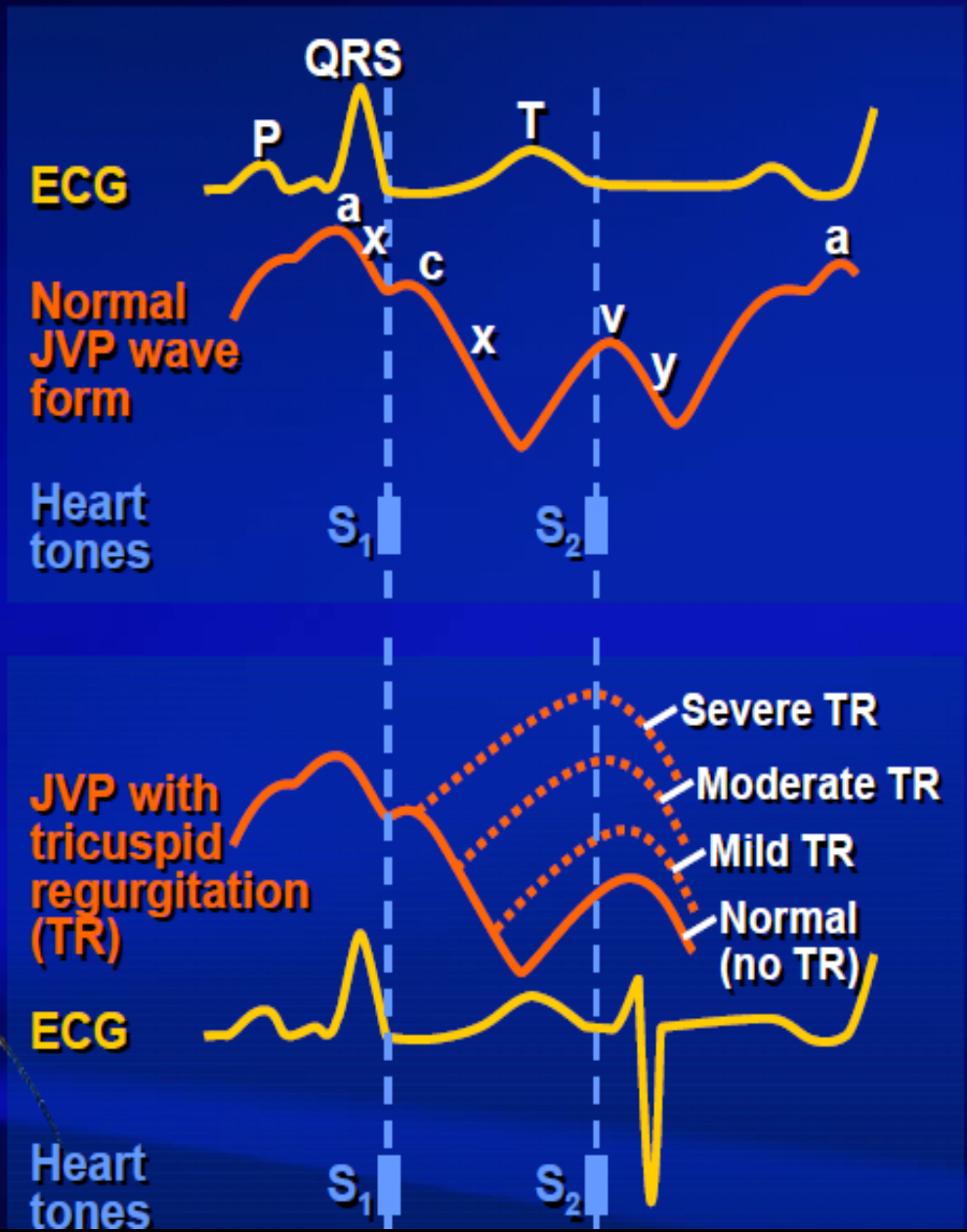

INVESTIGATION

- ECG .
- CXR .
- Echo cardiology .
M mode , 2D ,3D . 4 D . TEE .
Doppler .
- 24 hours monitor for heart rhythm .
- MRI .
- Cardiac catheterization .

Left parasternal long axis view





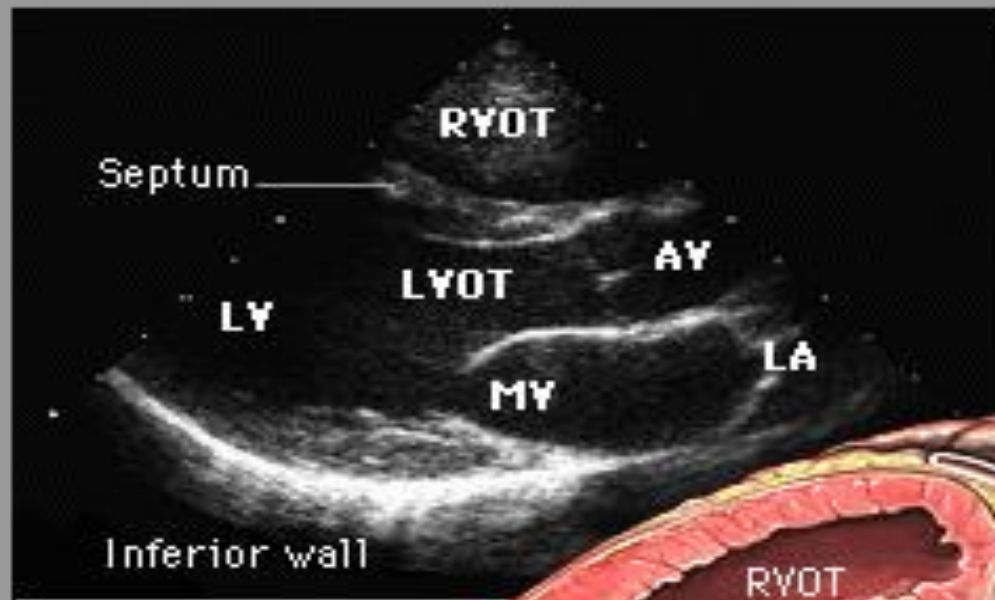

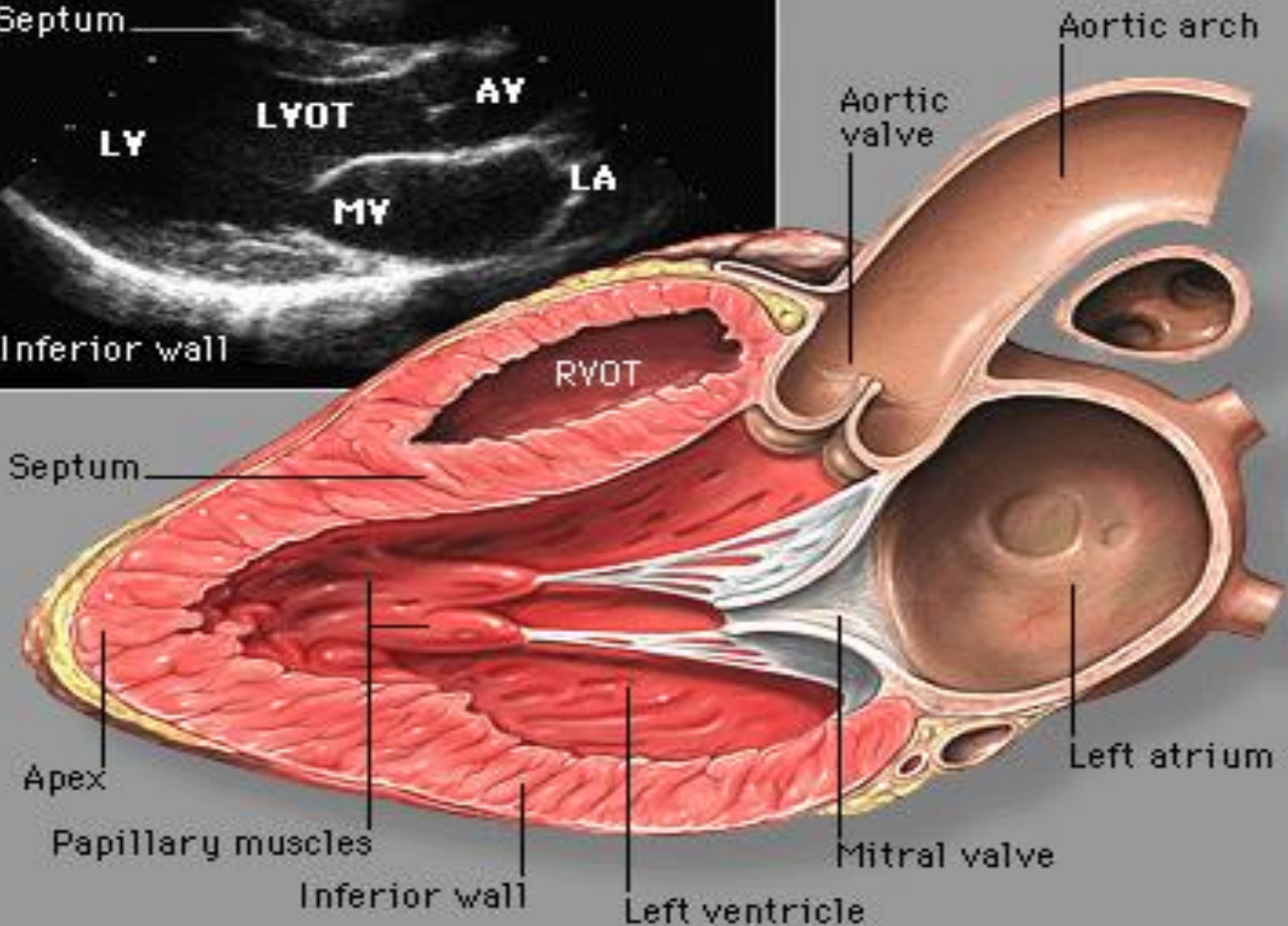

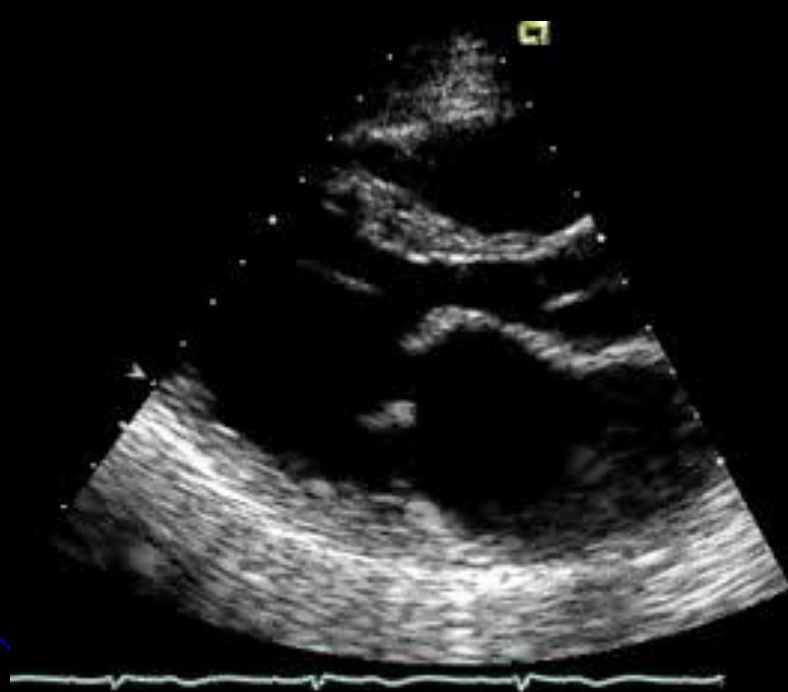

3V2c
H3.5MHz
ECHO
General
55dB 51/
Gain= 8dB
Store in prog
HR= 70bpm

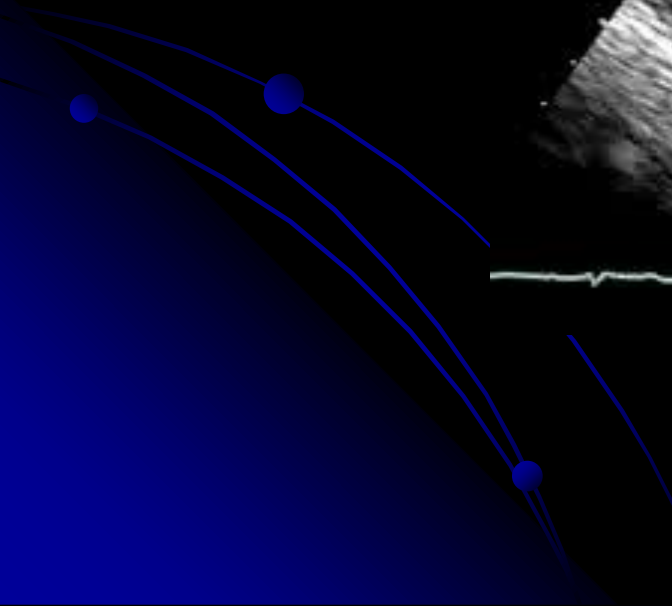

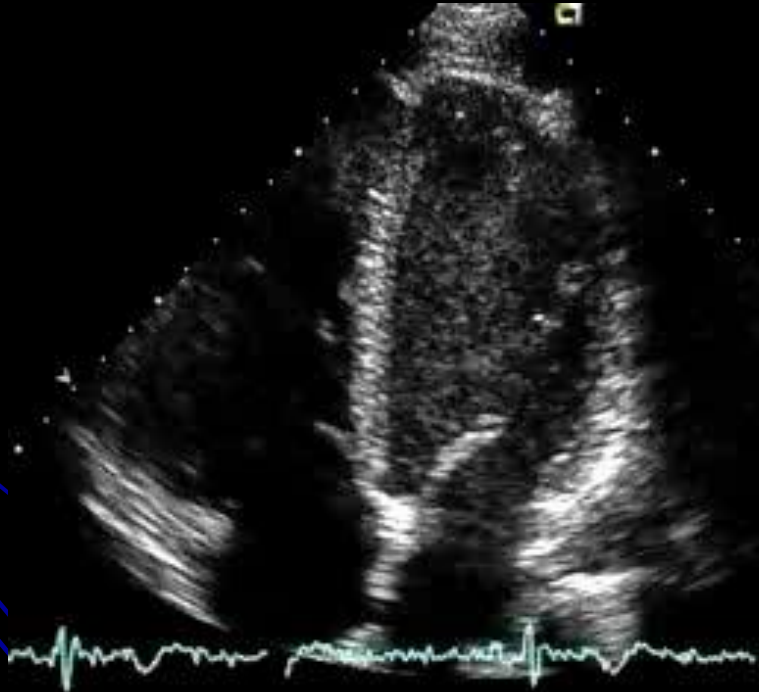

43.5MHz
ECHO

50dB S1/+
Gain= 18dB

Store in prog
5/8
HR= 40bpm



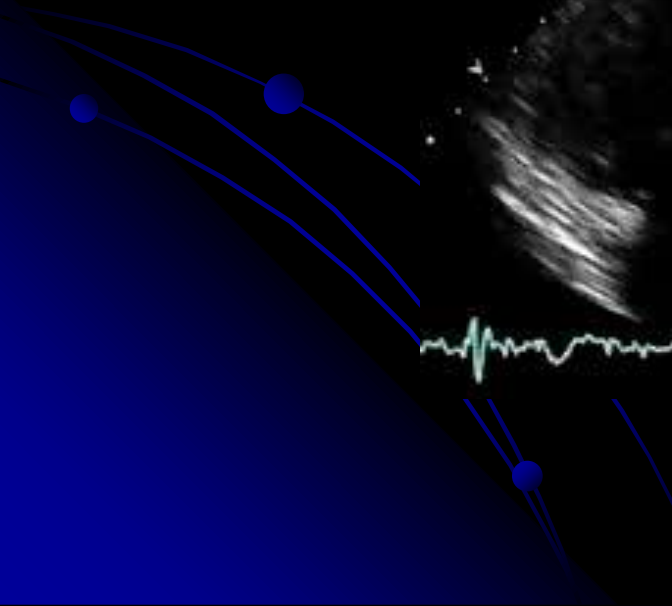

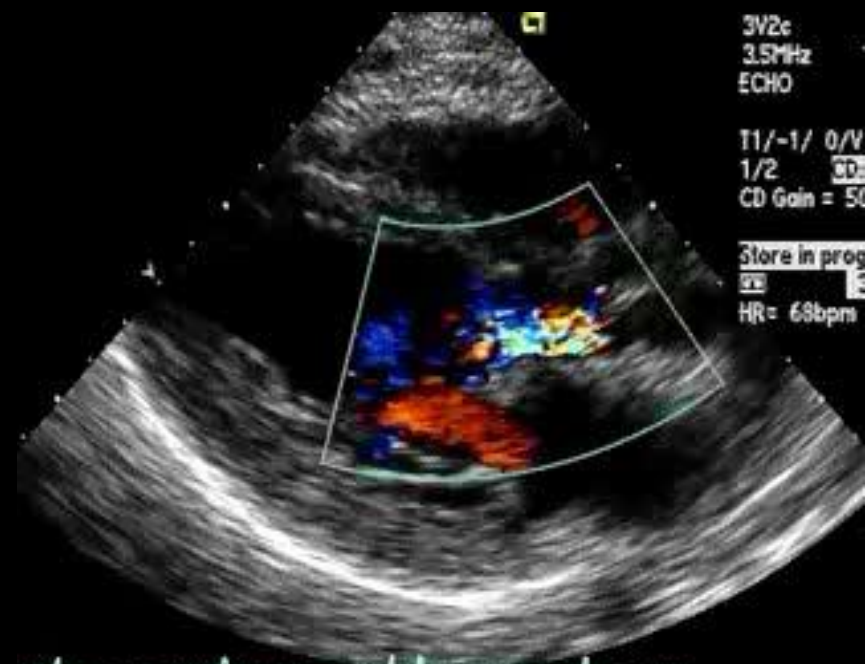

3V2c
3.5MHz
ECHO

T1/-1/ 0/V
1/2 80
CD Gain = 50

Store in prog
98
HR: 68bpm

MITRAL STENOSIS



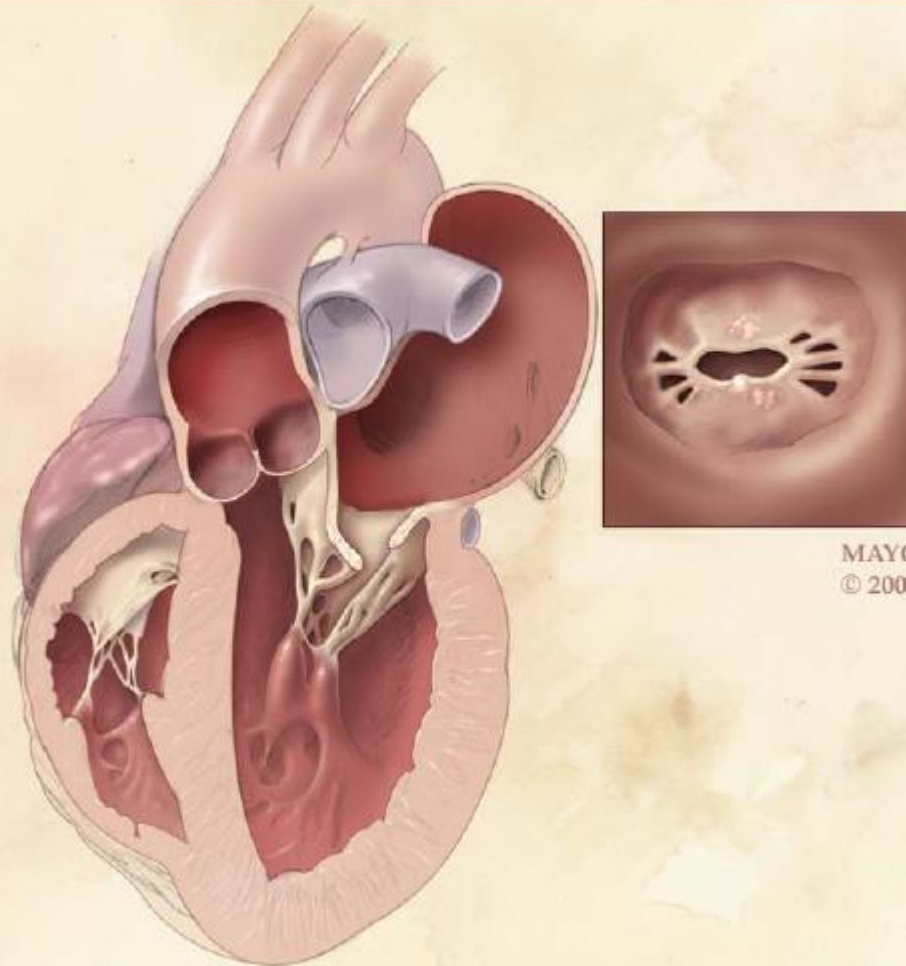

ETIOLOGY

Rheumatic Fever which is related to streptococcus infections, causing damage to the mitral valve and leading to mitral stenosis later in life.

OTHER LESS COMMON CAUSES OF MITRAL STENOSIS

Congenital Mitral Stenosis

Systemic Lupus Erythematosus

Rheumatoid Arthritis

Atrial Myxoma

Malignant Carcinoid

Bacterial Endocarditis



MITRAL STENOSIS results in several changes to the integrity of the valves:

CUSPS THICKEN

COMMISSURES FUSED TOGETHER

**CHORDAE TENDINAE BECOMES
THICKENED & SHORTENED**

CALCIUM DEPOSITS FORM

Mitral Stenosis



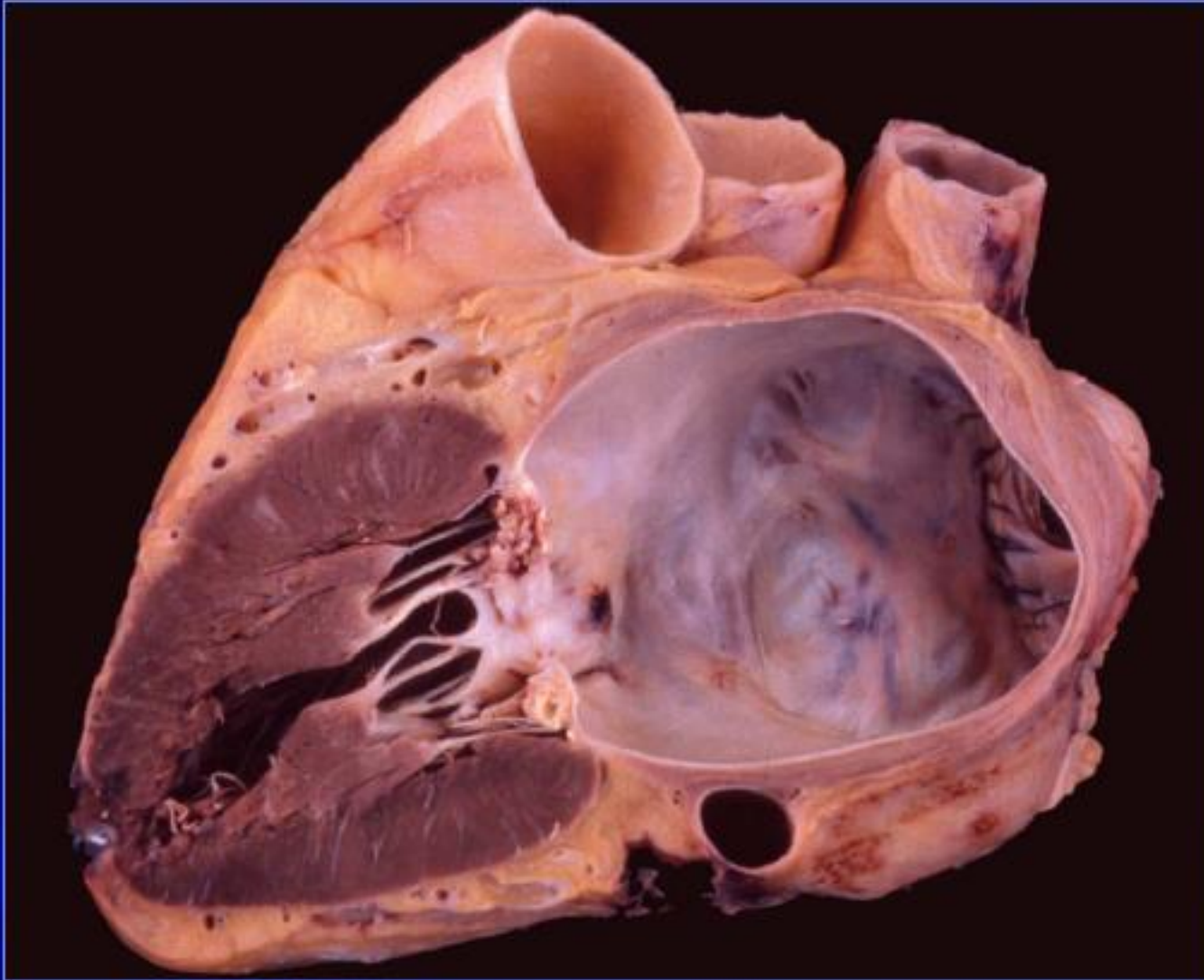

**Pressure overload: LA, RV, RA & pulmonary tree
LV protected**

Mitral Stenosis

Symptoms

- **Increased LA pressure**

Hallmark of MS

Atrial Fibrillation

Pulmonary Hypertension

- **Dyspnea on exertion**
- **Fatigue**

SIGNS & SYMPTOMS

- ✱ Symptoms of mitral stenosis usually begin with the hallmark signs of **DYSPNEA ON EXERTION!**
- ✱ The first bouts of dyspnea in patients with mitral stenosis are usually precipitated by exercise, emotional stress, infection, or atrial fibrillation, all of which increase the rate of blood flow across the mitral orifice & result in further elevation of Left atrial pressure.

OTHER PRINCIPAL SIGNS AND SYMPTOMS INCLUDES:

- **Fatigue**
- **Orthopnea**
- **Paroxysmal nocturnal dyspnea**
- **Pulmonary edema – develops when there's a sudden \uparrow in flow rate across a markedly narrowed mitral orifice.**
- **Palpitations – owing to presence of arrhythmias**
- **Hemoptysis – due to rupture of thin dilated bronchial veins.**
- **Peripheral edema .**

Mitral Stenosis Examination

- Palpation RV lift
 - Loud P2
 - Loud S1
 - Opening snap
 - Diastolic rumble
- } Pliable MV

What heart sound can't you get with significant MS?

S₃



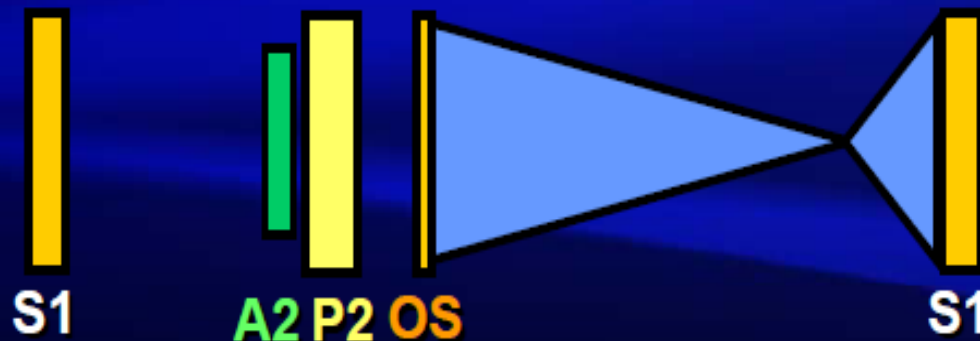

**The Diagnostic testing used to evaluate
the presence & severity of Mitral
Stenosis includes:**

ECG

Chest Radiograph

2D Echocardiogram

Doppler Study

TransEsophageal Echocardiography



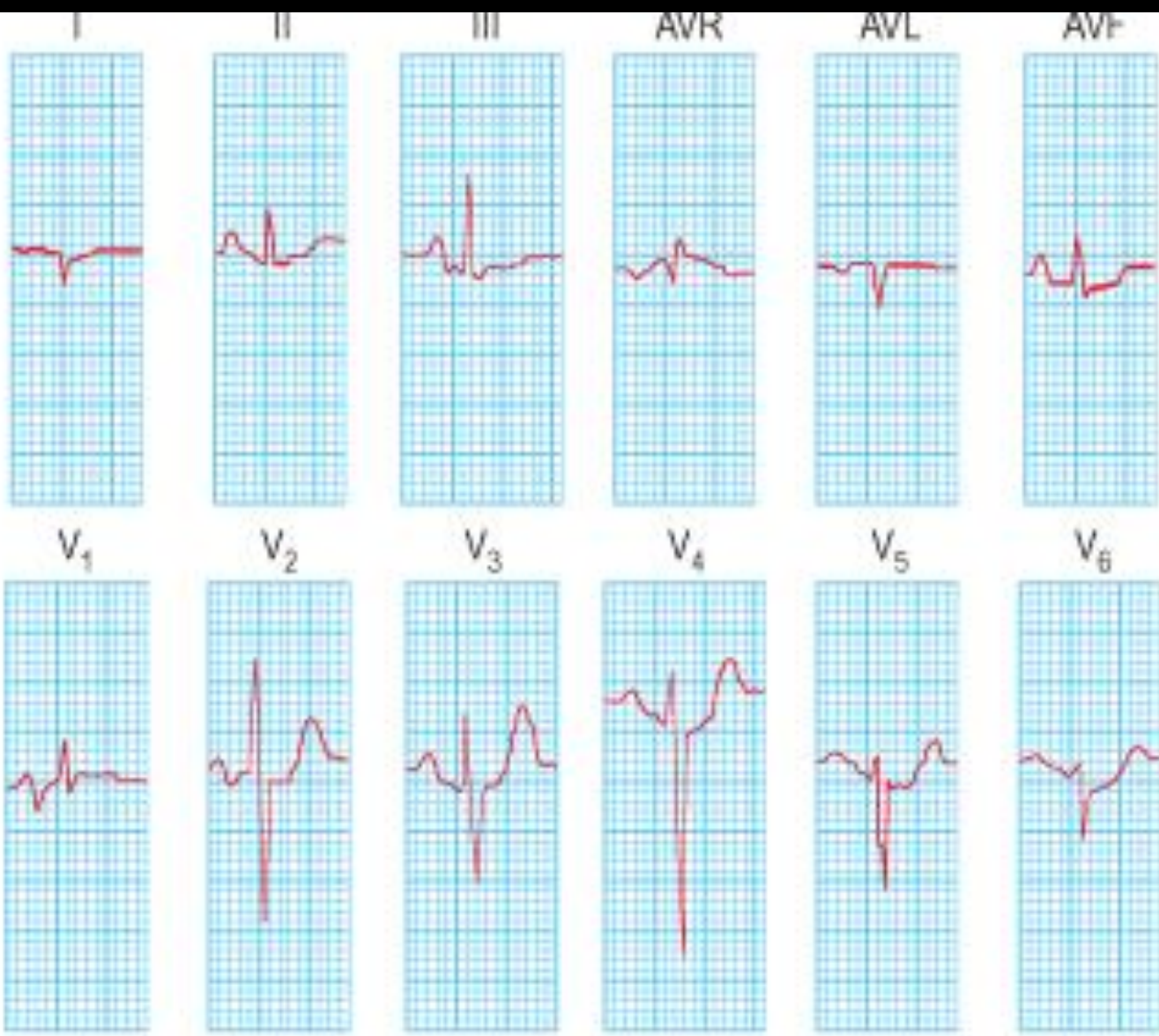

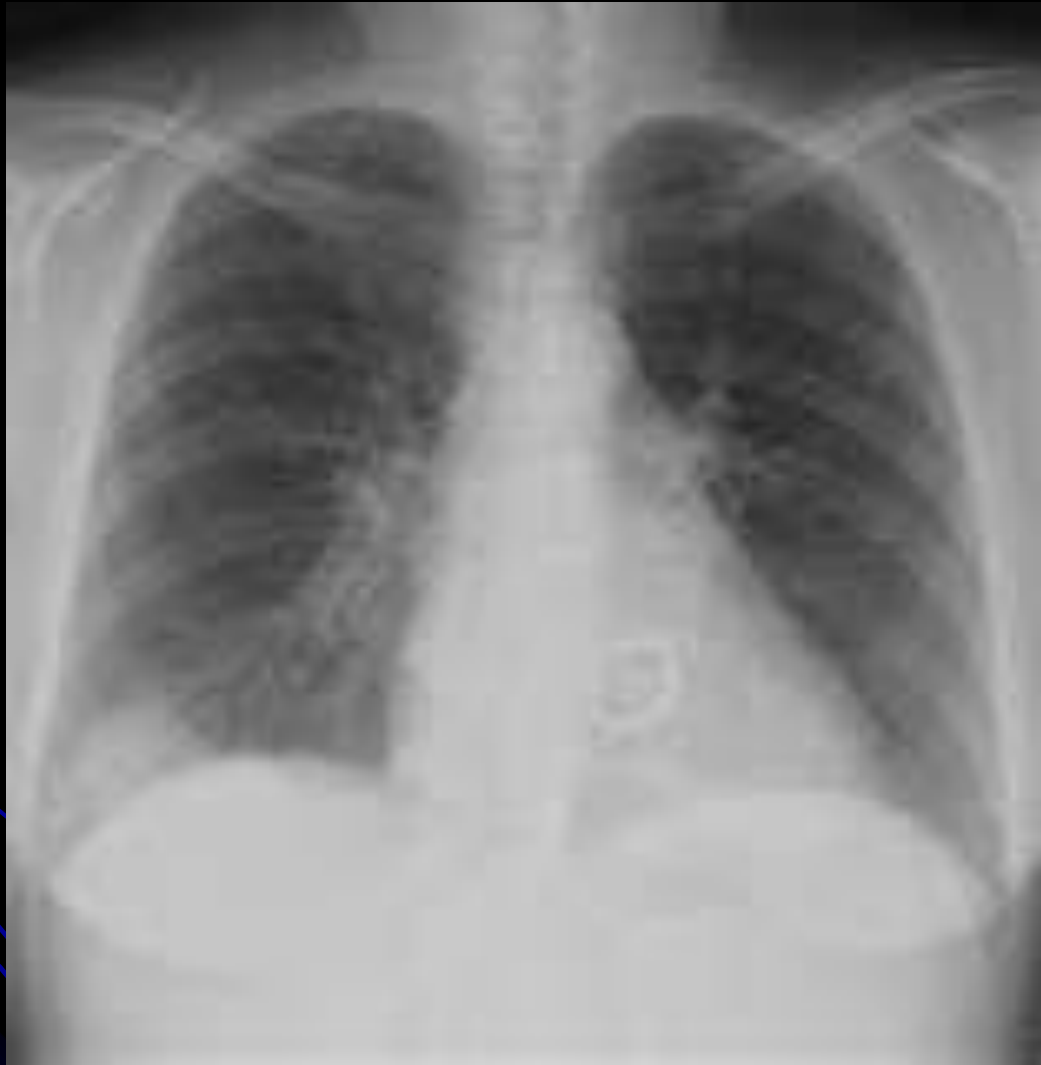

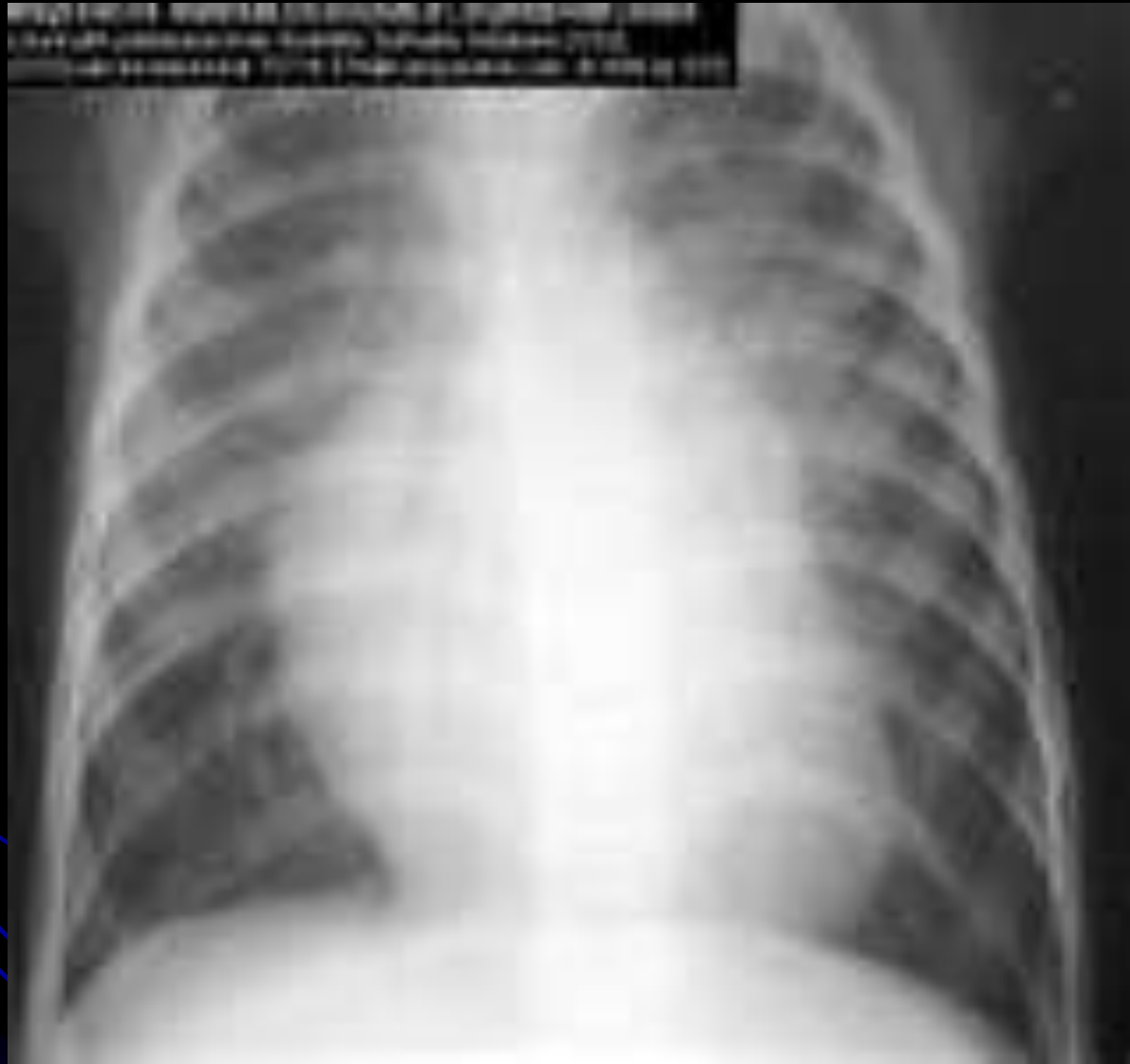

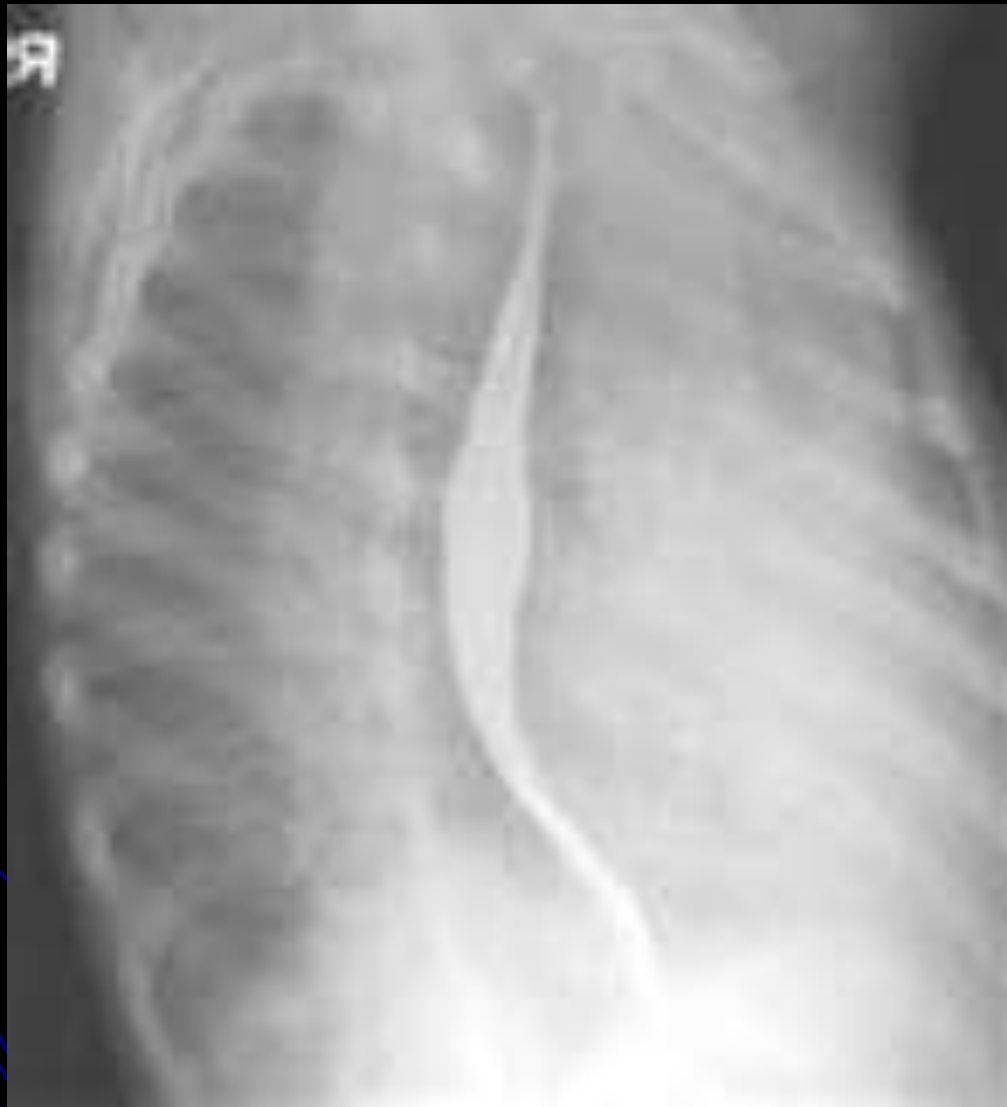

LEFT PARASTERNAL, LONG AXIS VIEW



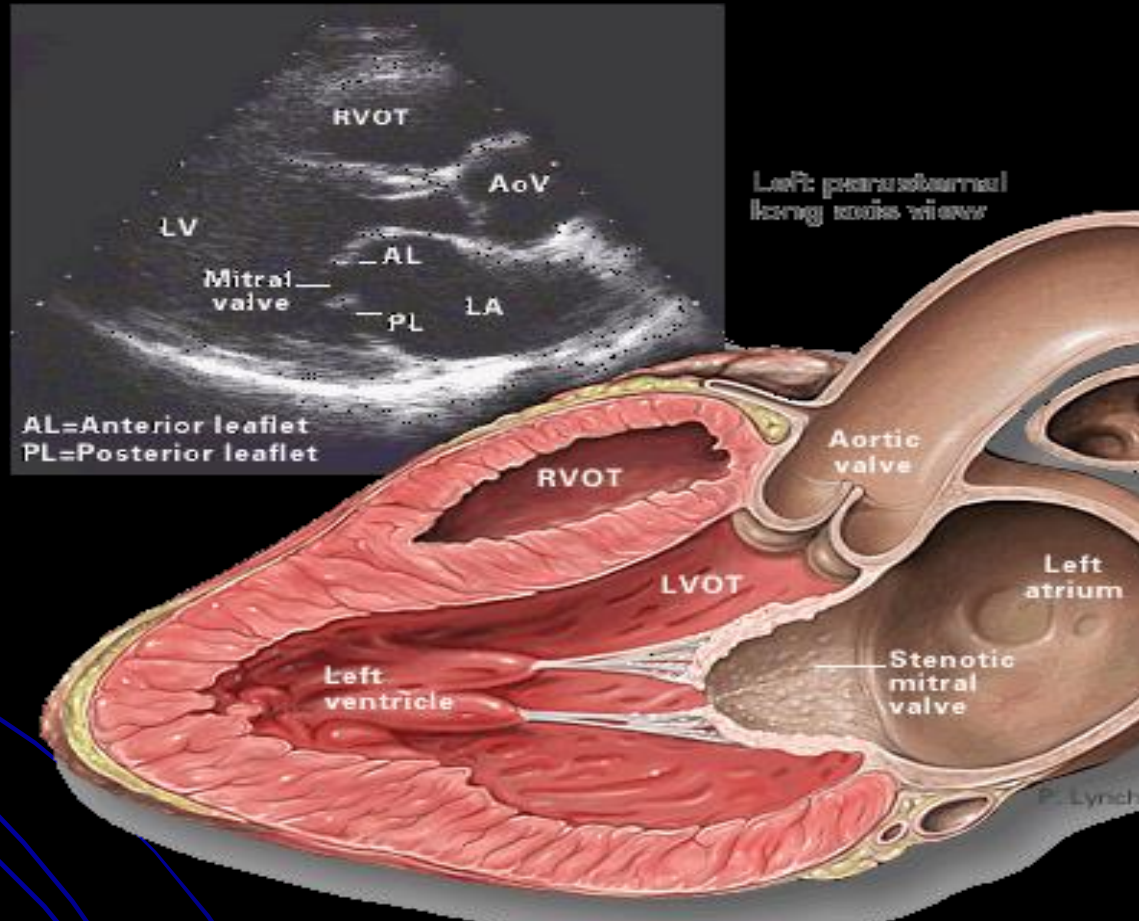

STENOTIC MITRAL VALVE



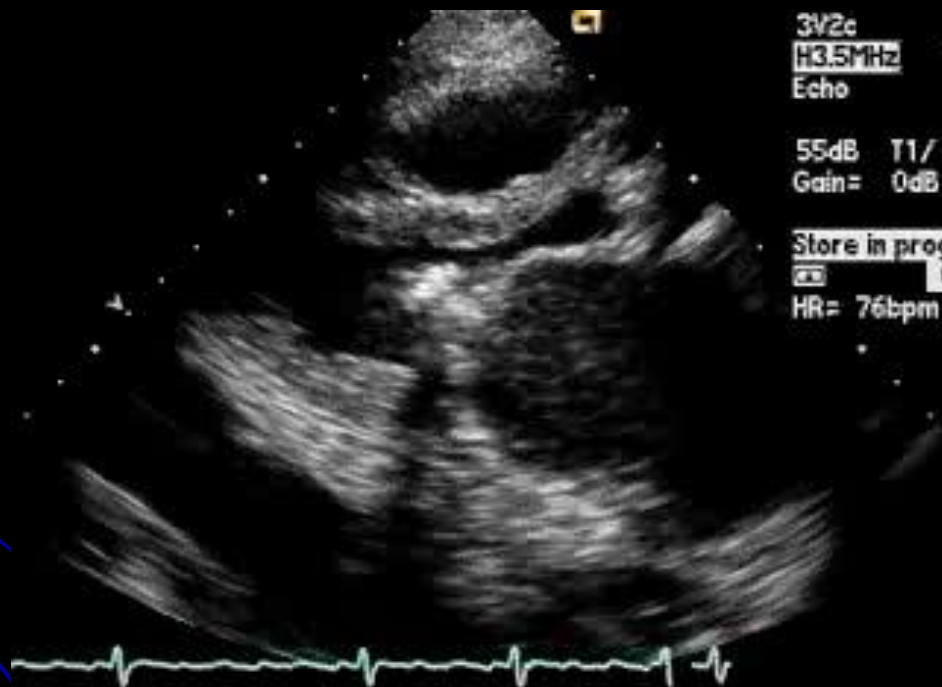

3V2c

43.5MHz

Echo

55dB T1/

Gain= 0dB

Store in prog



HR= 76bpm



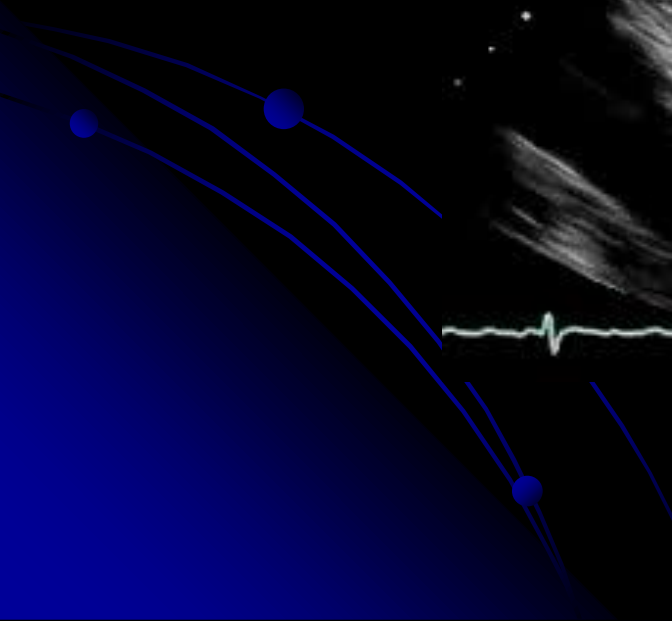

COMPLICATIONS OF MITRAL STENOSIS

ATRIAL FIBRILLATION

LUNG CONGESTION

BLOOD CLOTS with SYSTEMIC EMBOLIZATION

PULMOARY HYPERTENSION

CONGESTIVE HEART FAILURE



MEDICAL MANAGEMENT

DIURETICS

DIGITALIS

ANTI-ARRHYTHMICS

ANTICOAGULANTS

ANTIBIOTICS

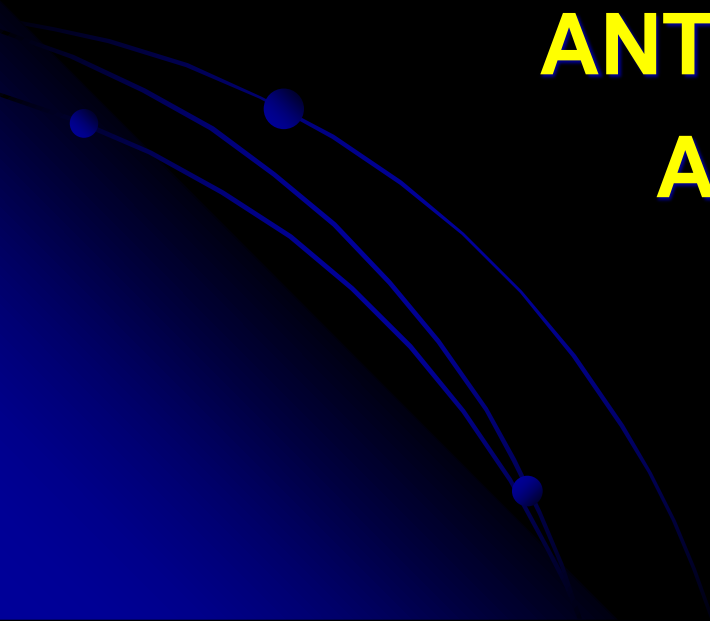

Intervention

- **PERCUTANEOUS TRANSVENOUS MITRAL COMMISSUROTOMY (PTMC)**
 - **SURGICAL COMMISSUROTOMY**
 - **MITRAL VALVE Replacement .**
- 

Valvuloplasty

A procedure to improve blood flow through a narrow valve. A catheter is threaded to the valve through a hole temporarily created in the septal wall and inflated.







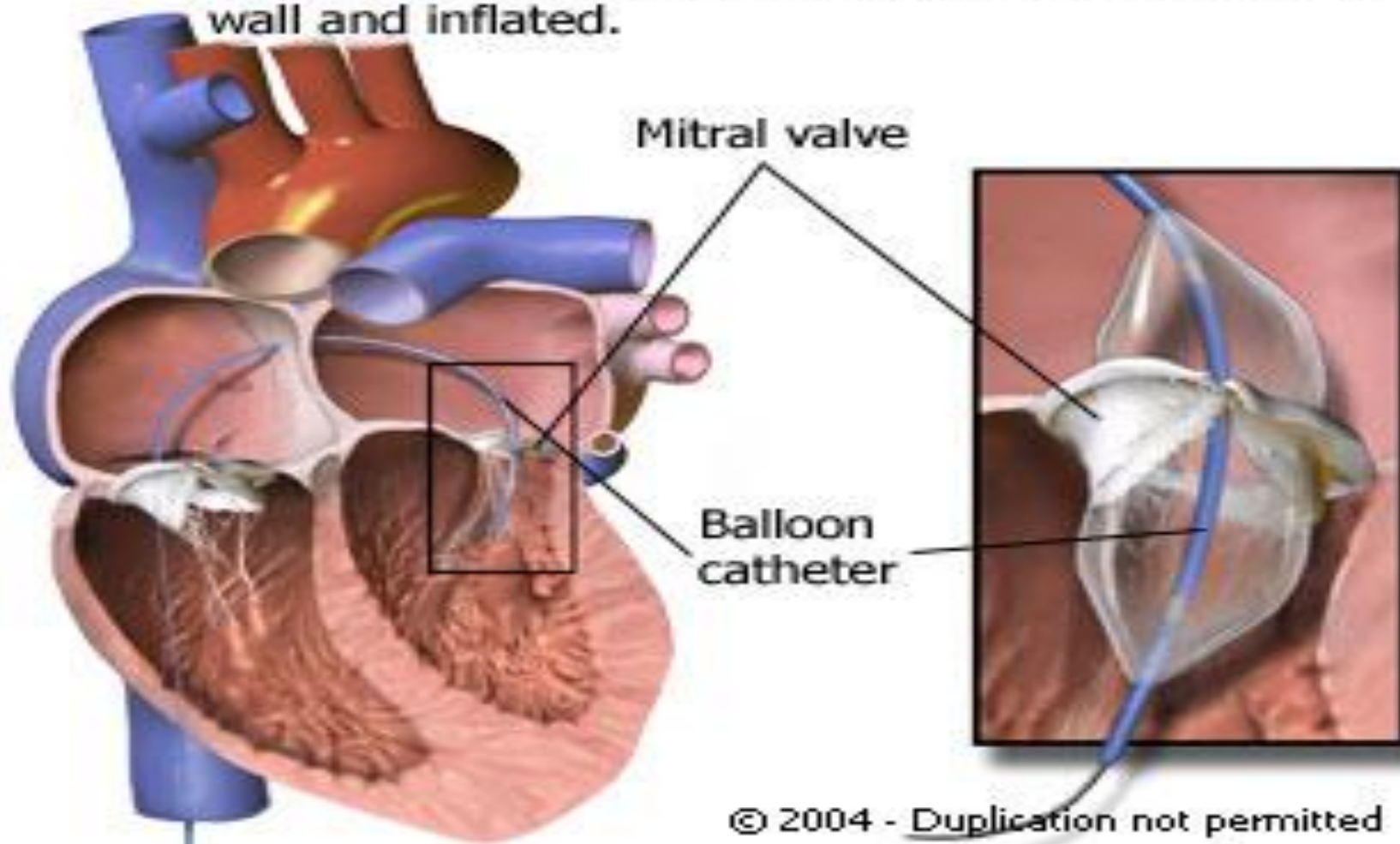

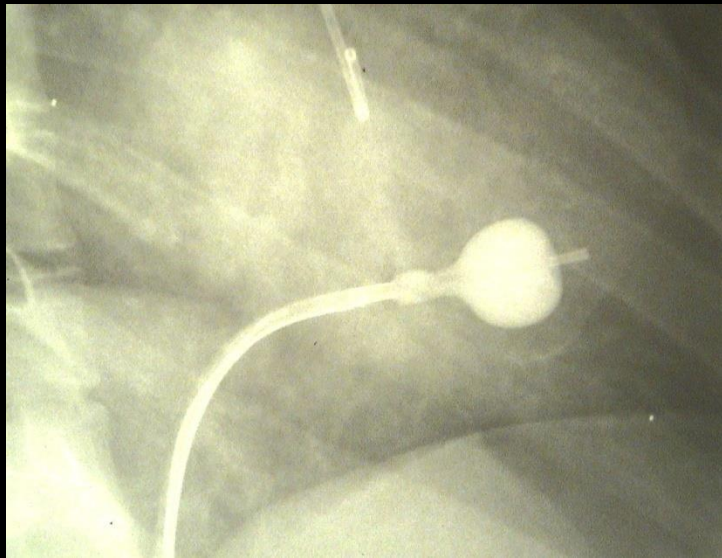

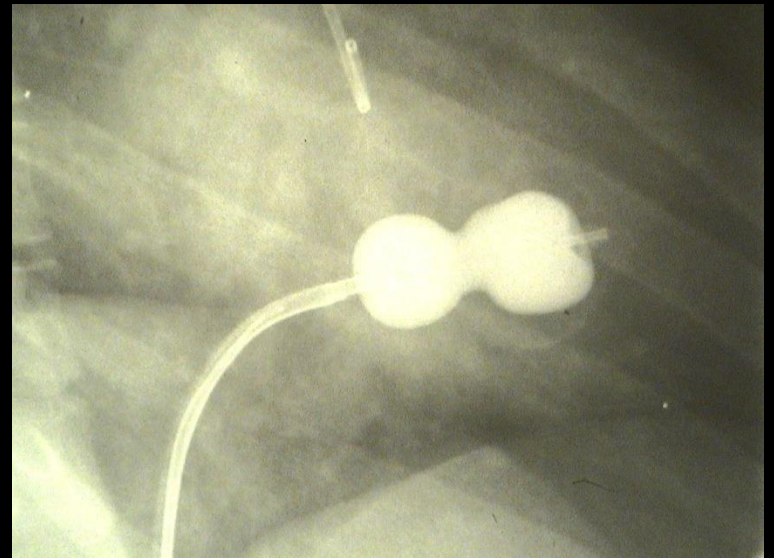

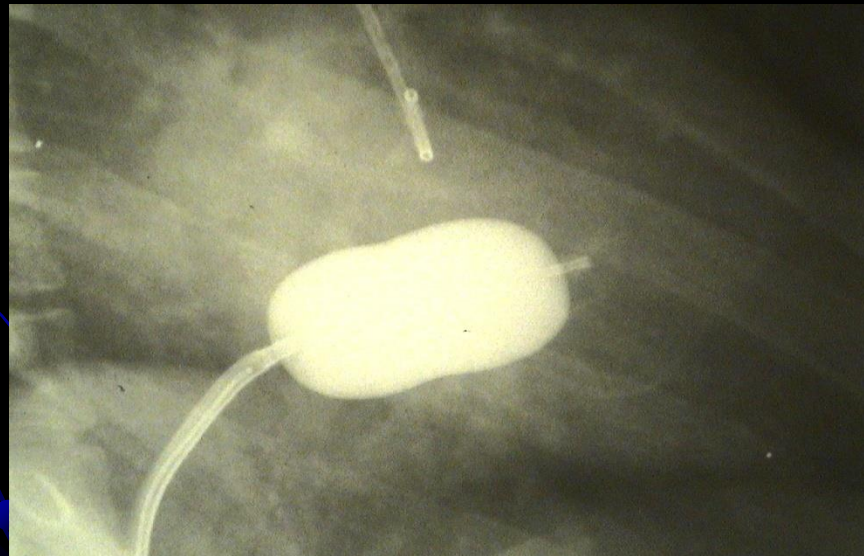

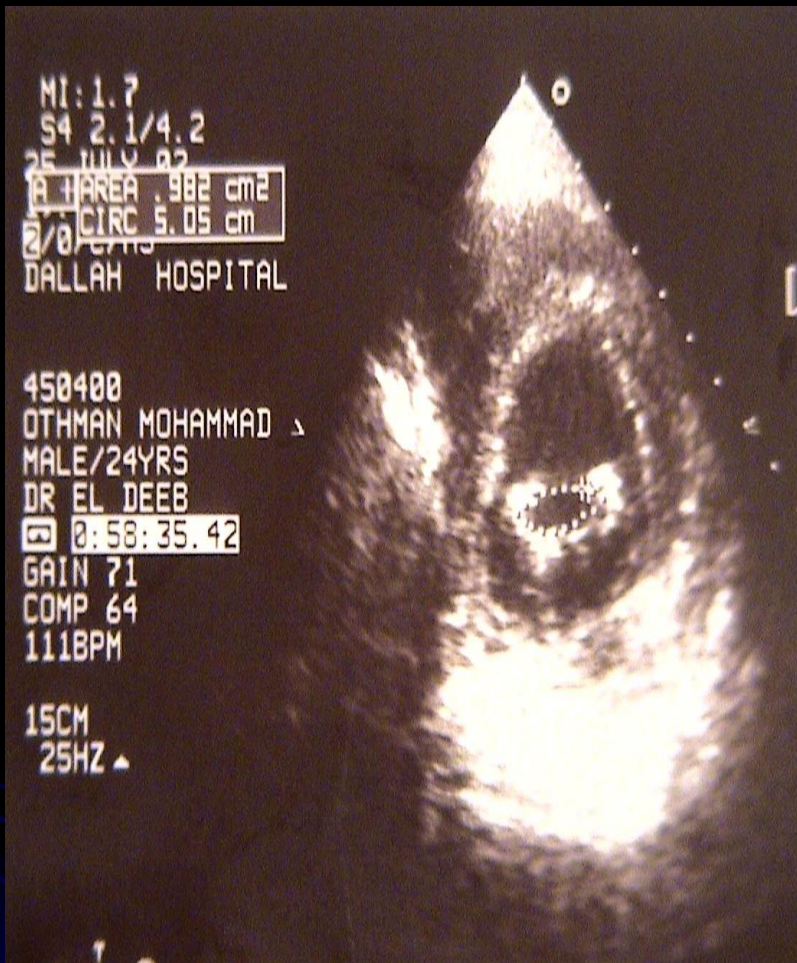

**MVA = .982 cm²
PRE-PROCEDURE**



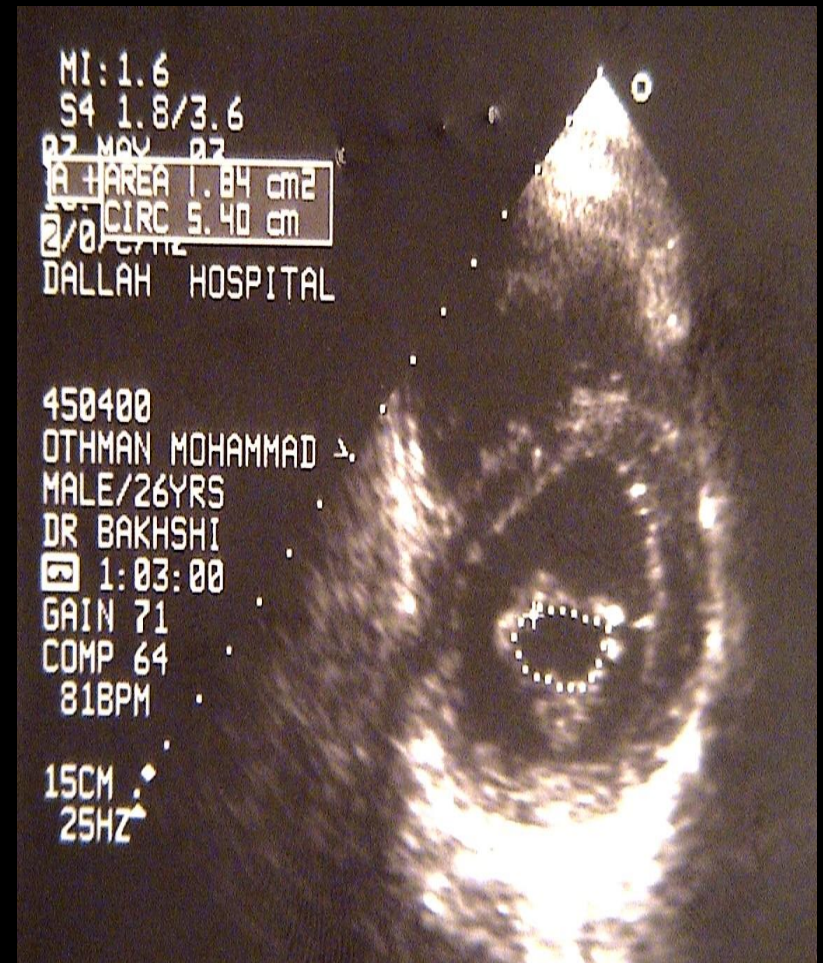

**MVA = 1.84 cm²
POST-PROCEDURE**



(b)

⏪ ⏩ ⏴ ⏵



(c)

MITRAL REGURGITATION



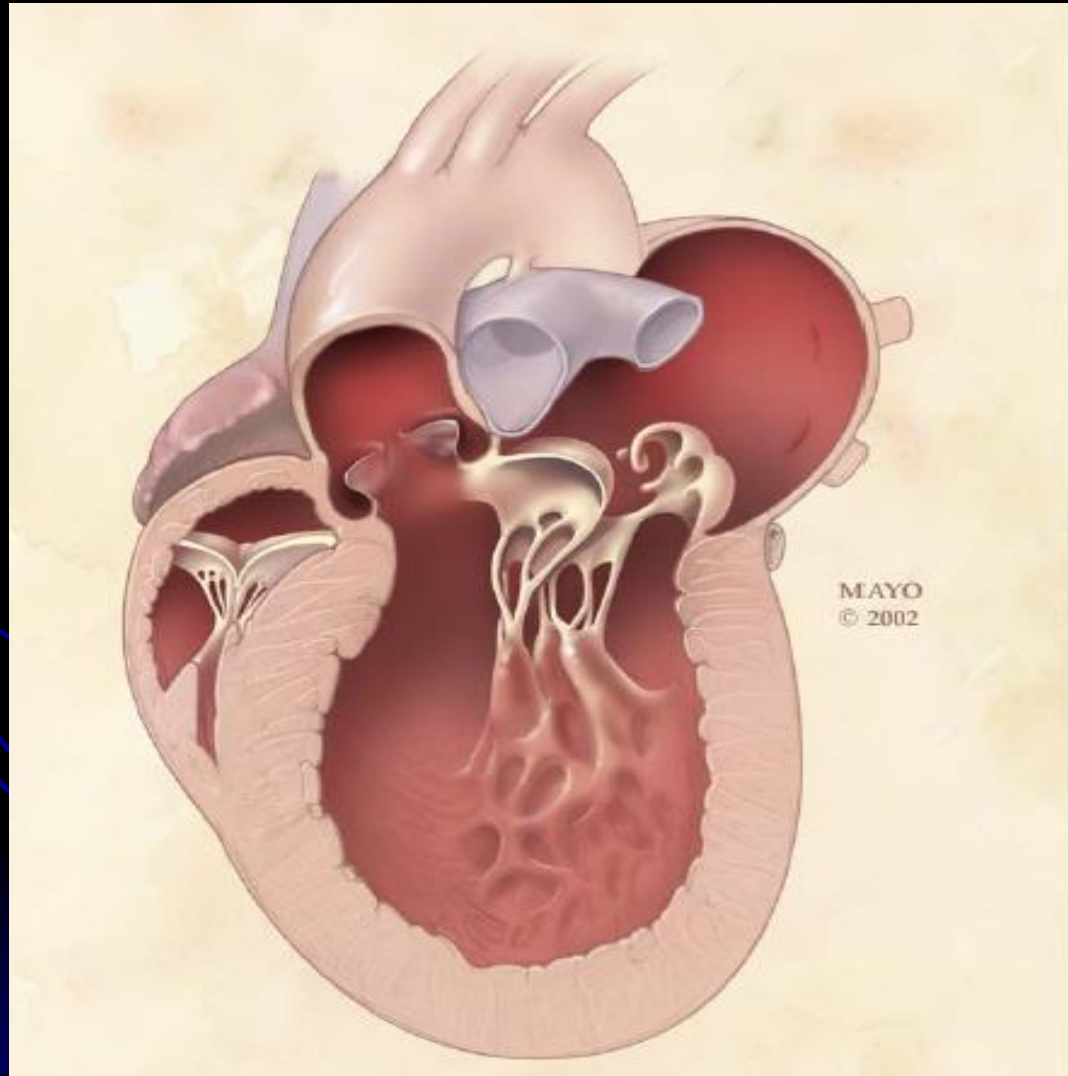

ETIOLOGY

- RHEUMATIC HEART disease .
- MITRAL Valve Prolapse .
- Others
 - IHD
 - Cardiomyopathy (dilated , hypertrophic)
 - Hypertensive heart disease
 - infective endocarditis
 - Myocarditis
 - connective tissue disorders - (SLE)
 - collagen abnormalities - Marfan's syndrome

SIGNS

- Laterally displaced (forceful) diffuse apex beat and a systolic thrill .
 - Soft first heart sound .
 - Pansystolic murmur .
 - Prominent third heart sound .
- 

Mitral Regurgitation

Examination

Acute

- **Sitting upright**
- **Rales**
- **Murmur**

May be subtle

Chronic

- **Apical impulse**
Diffuse, tapping
- **May have**
pulmonary findings
- **S3 ± Palpable**

Mitral Regurgitation Examination

Acute MR



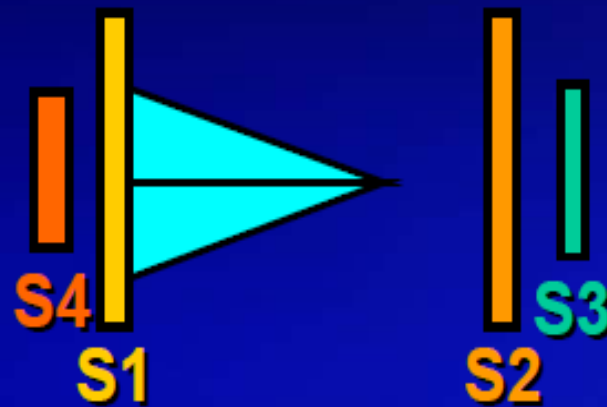

Chronic Severe MR





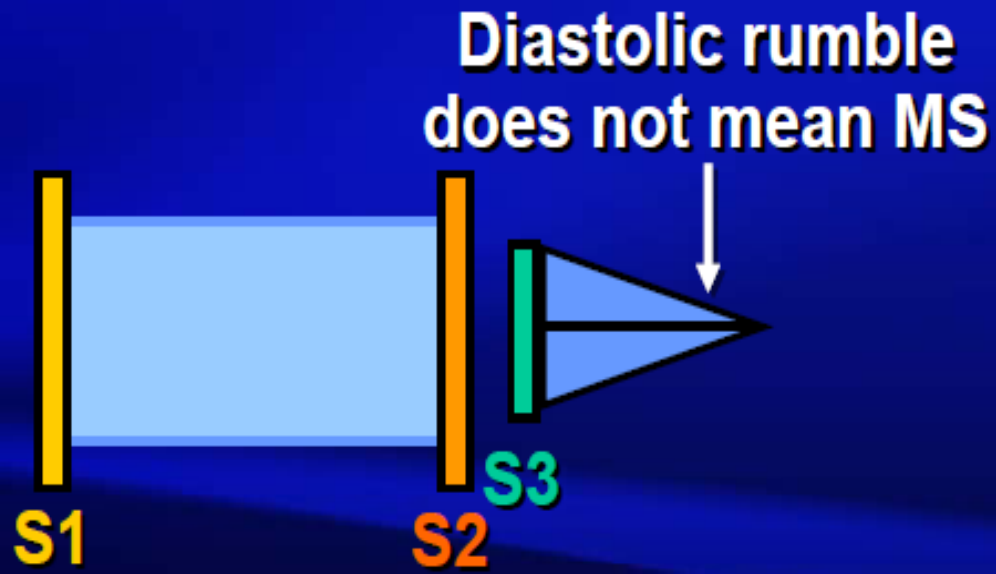

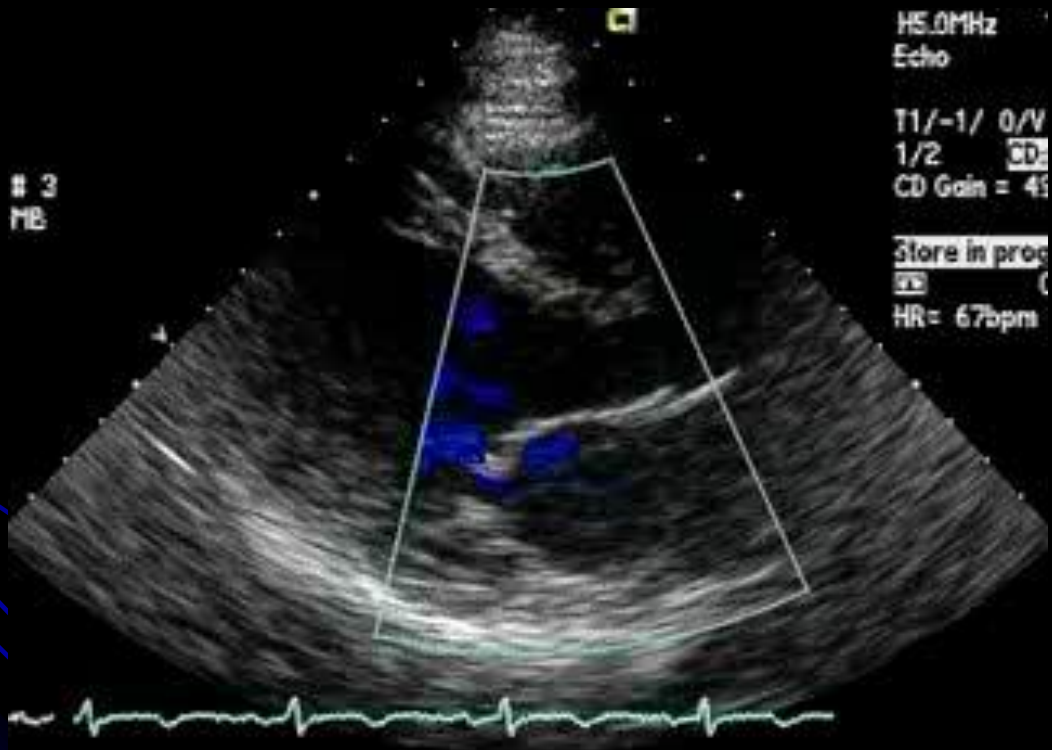

3
MB

HS.0MHz
Echo
T1/-1/ 0/V
1/2
CD Gain = 45
Store in proc

HR = 67bpm

Management of mitral regurgitation

- Evidence of progressive cardiac enlargement generally warrants early surgical intervention by either mitral valve repair or replacement .
- Treatment with ACE inhibitors, diuretics and possibly anticoagulants .

Mitral Valve Prolapse



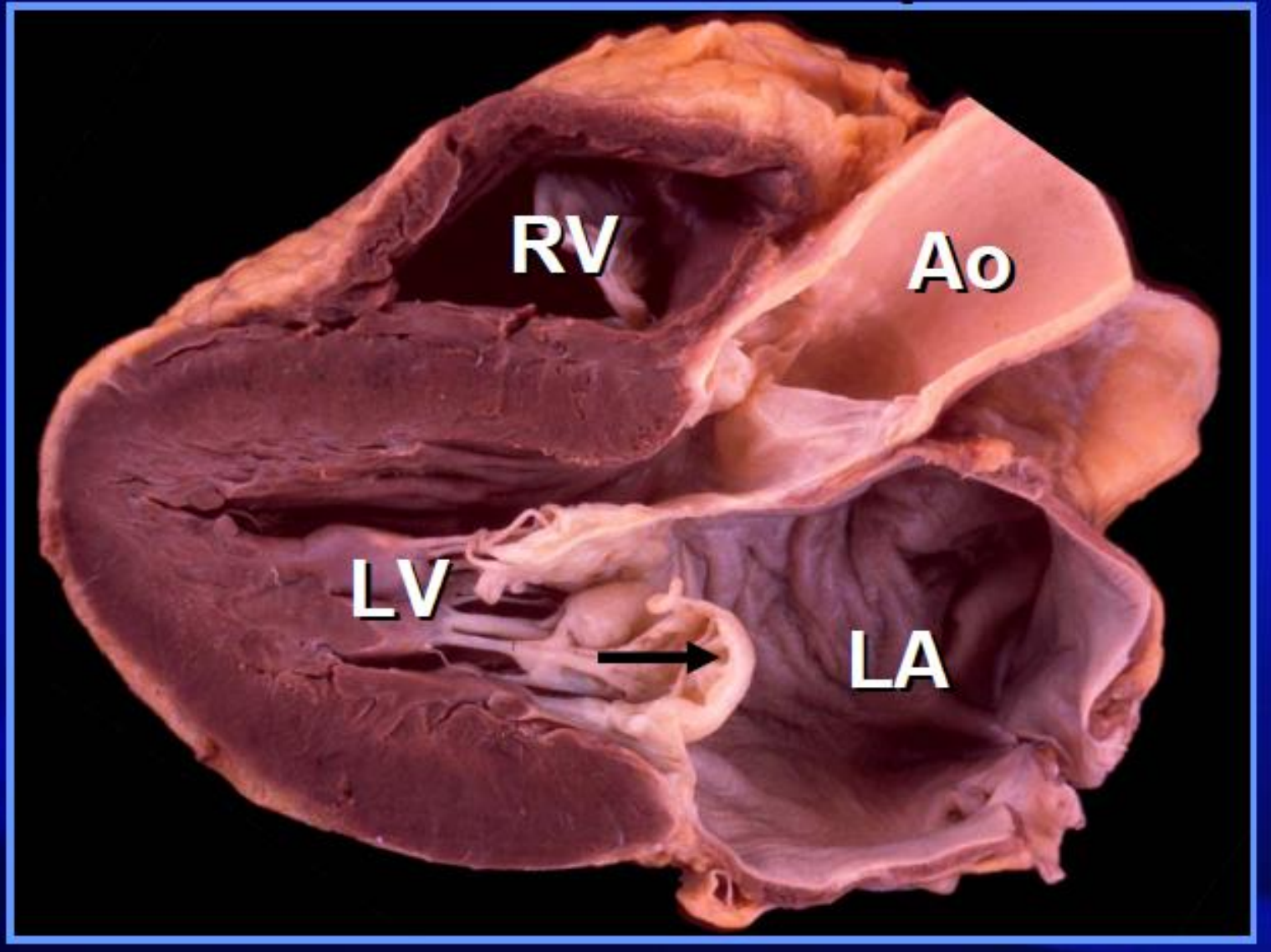

Pathology

- Large mitral valve leaflets, an enlarged mitral annulus, abnormally long chordae or disordered papillary muscle contraction .
- Demonstrate myxomatous degeneration of the mitral valve leaflets .
- Associated with Marfan's syndrome, thyrotoxicosis, rheumatic or ischaemic heart disease .



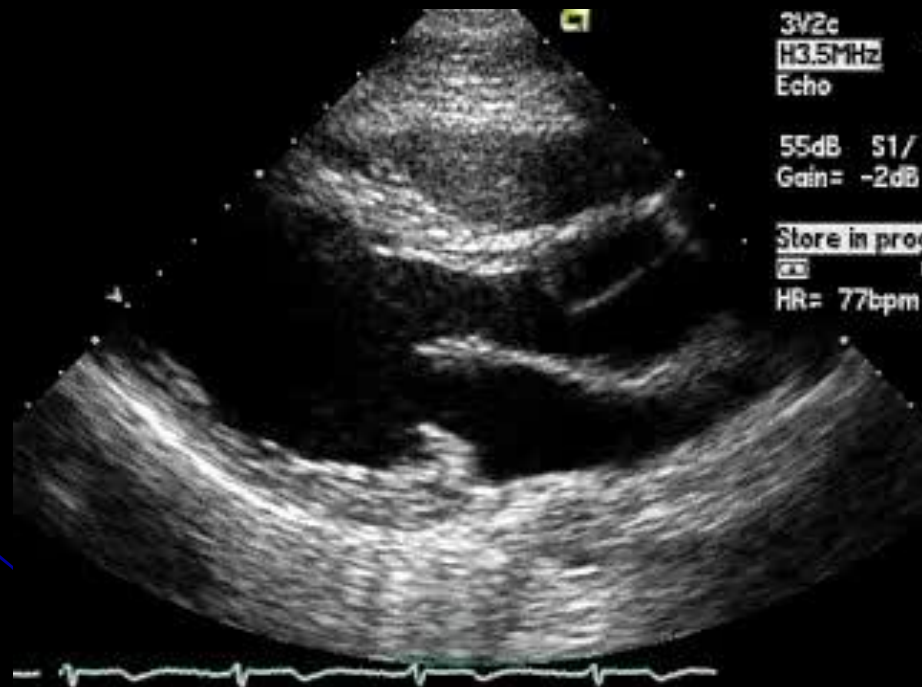

3V2c
H3.5MHz
Echo

55dB S1/
Gain = -2dB

Store in prog
[icon]
HR = 77bpm



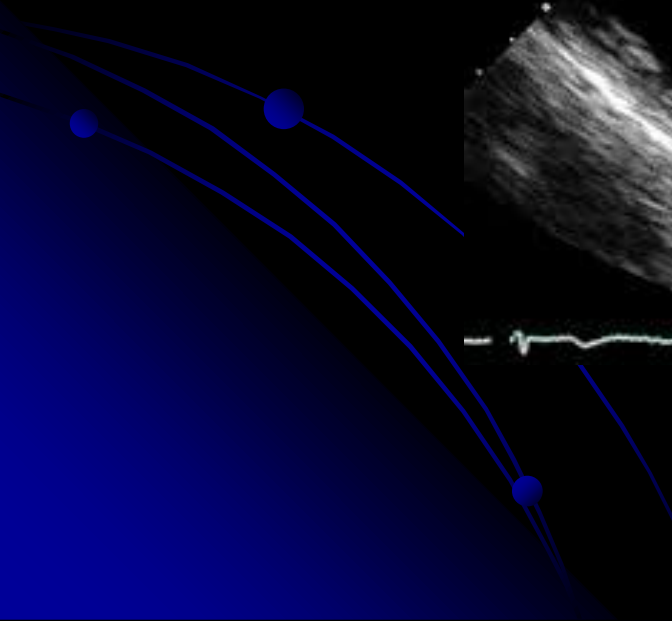

CS 7



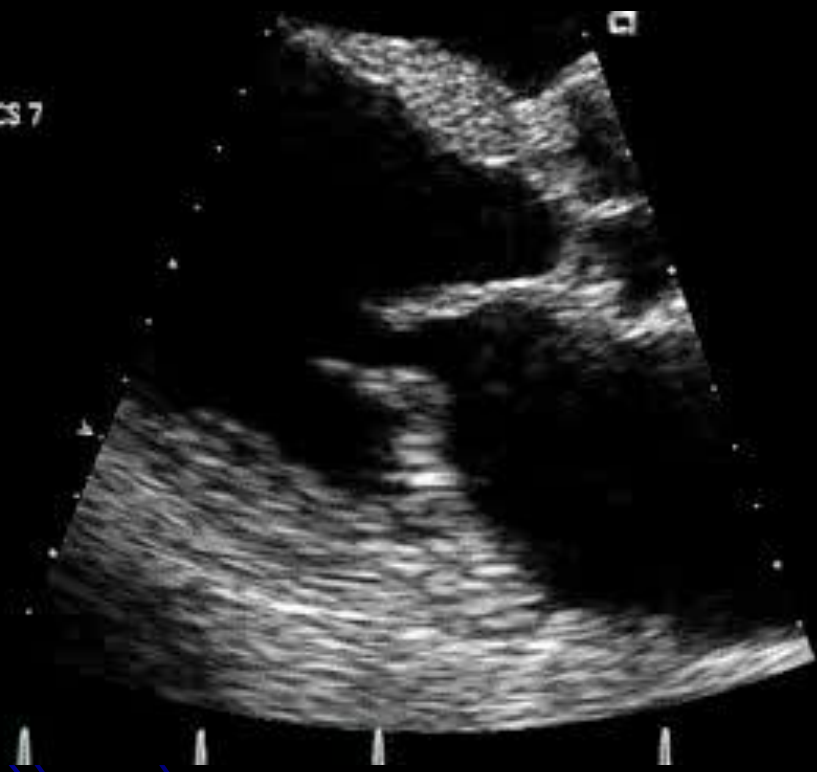

3V2c
F3.5MHz
ECHO

50dB S1/
Gain= 10dB

Store in prog
HR= 75bpm



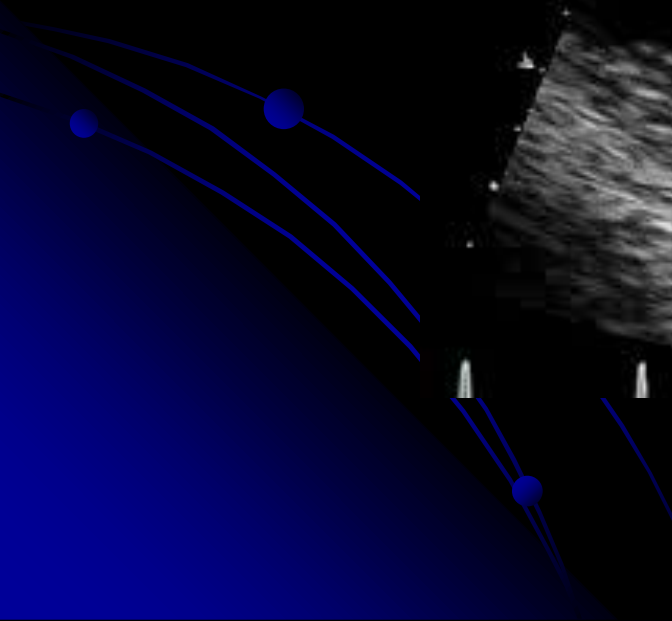

Symptoms

- *Atypical chest pain* is the most common symptom .
- *Palpitations* may be experienced because of the abnormal ventricular contraction or because of the atrial and ventricular arrhythmias .
- Sudden cardiac death due to fatal *ventricular arrhythmias* is a very rare but recognized complication.

SIGNS

- The most common sign is a mid-systolic click .
- Produced by the sudden prolapse of the valve and the tensing of the chordae tendineae that occurs during systole .
- A late systolic murmur owing to some regurgitation

Treatment

- Beta-blockade is effective for the treatment of the atypical chest pain and palpitations .
- Mitral valve prolapse associated with significant mitral regurgitation and atrial fibrillation, anticoagulation is advised to prevent thromboembolism .
- Mitral valve prolapse associated with severe mitral regurgitation has a risk of sudden cardiac death.

AORTIC STENOSIS



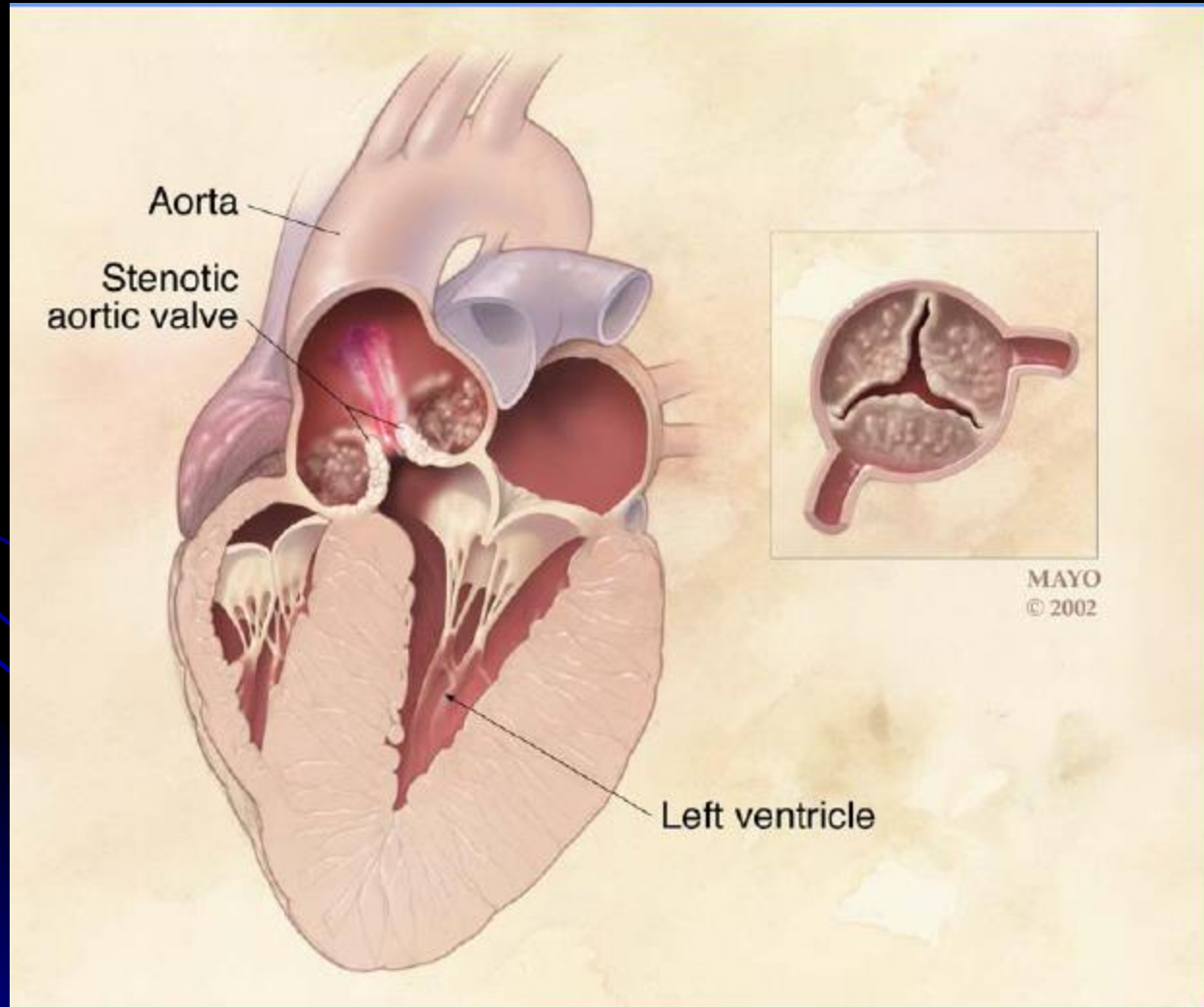

Aortic Stenosis

Etiology

Degenerative-calcific

- Most common
- >70 years

Bicuspid

- 1.8% population
- Sx present \leq 60 years

Rheumatic

Differential diagnosis

Supravalvular – murmur R carotid, \uparrow A₂

Subvalvular – often leads to AR

HCM

**Survival
Percent**

**Onset
severe
symptoms**

100

80

60

40

20

**Latent Period
(Increasing
Obstruction,
Myocardial
Overload)**



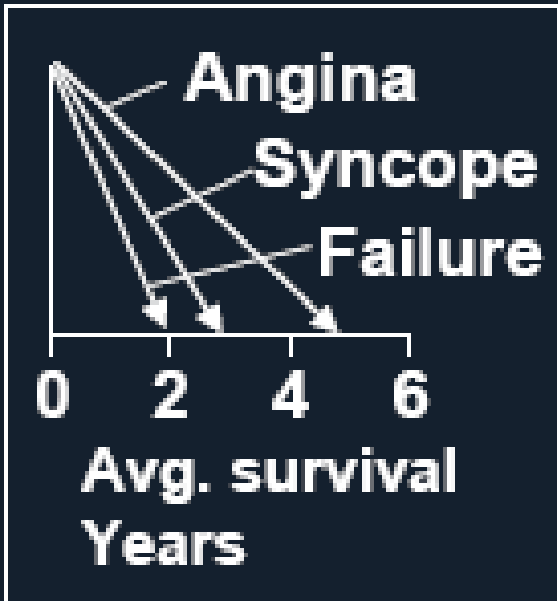

0 2 4 6

**Avg. survival
Years**

0

40

50

60

70

80

**Age
Years**

Moderate Aortic Valve Stenosis

Crescendo Decrescendo
Murmur





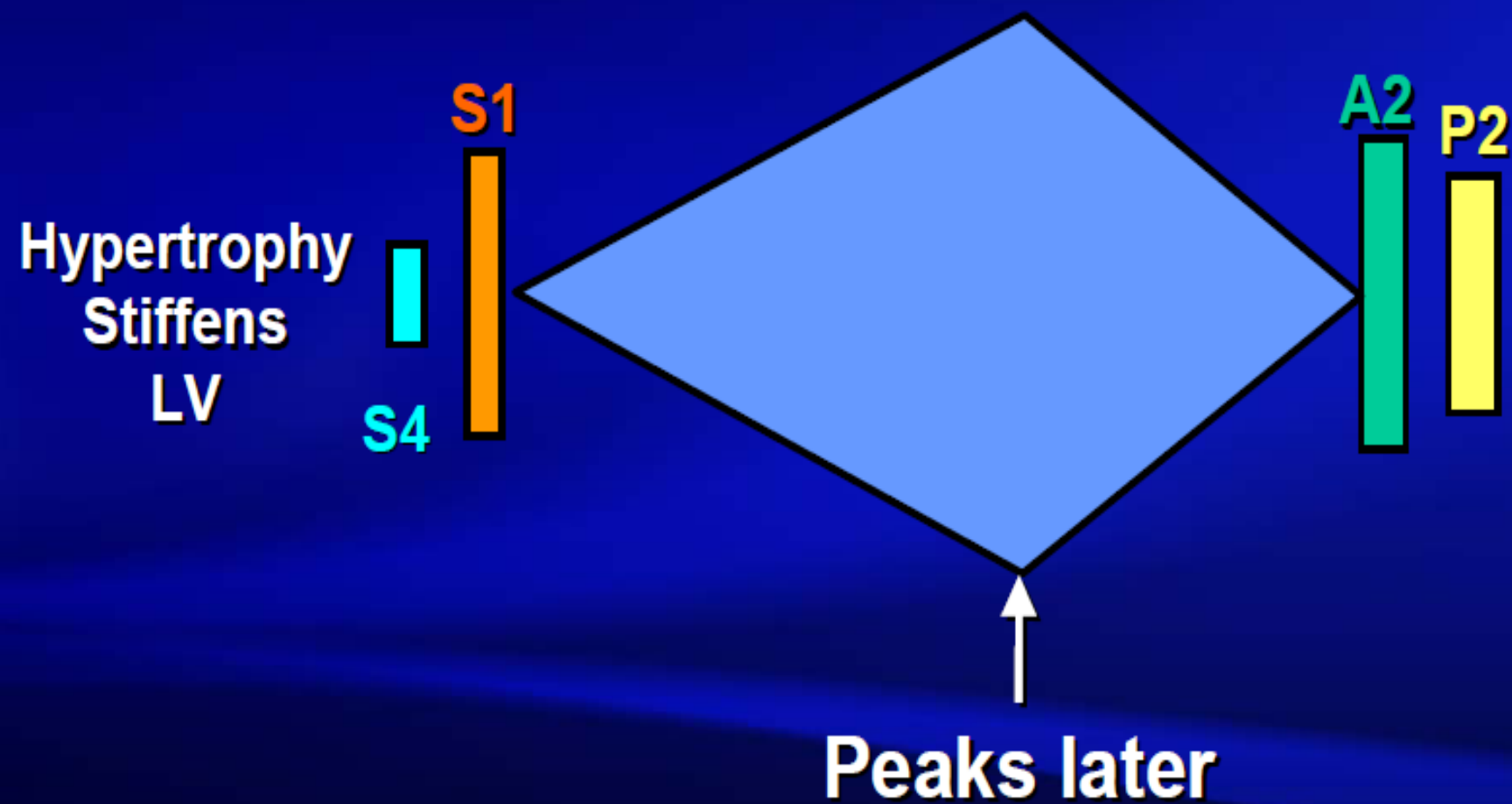

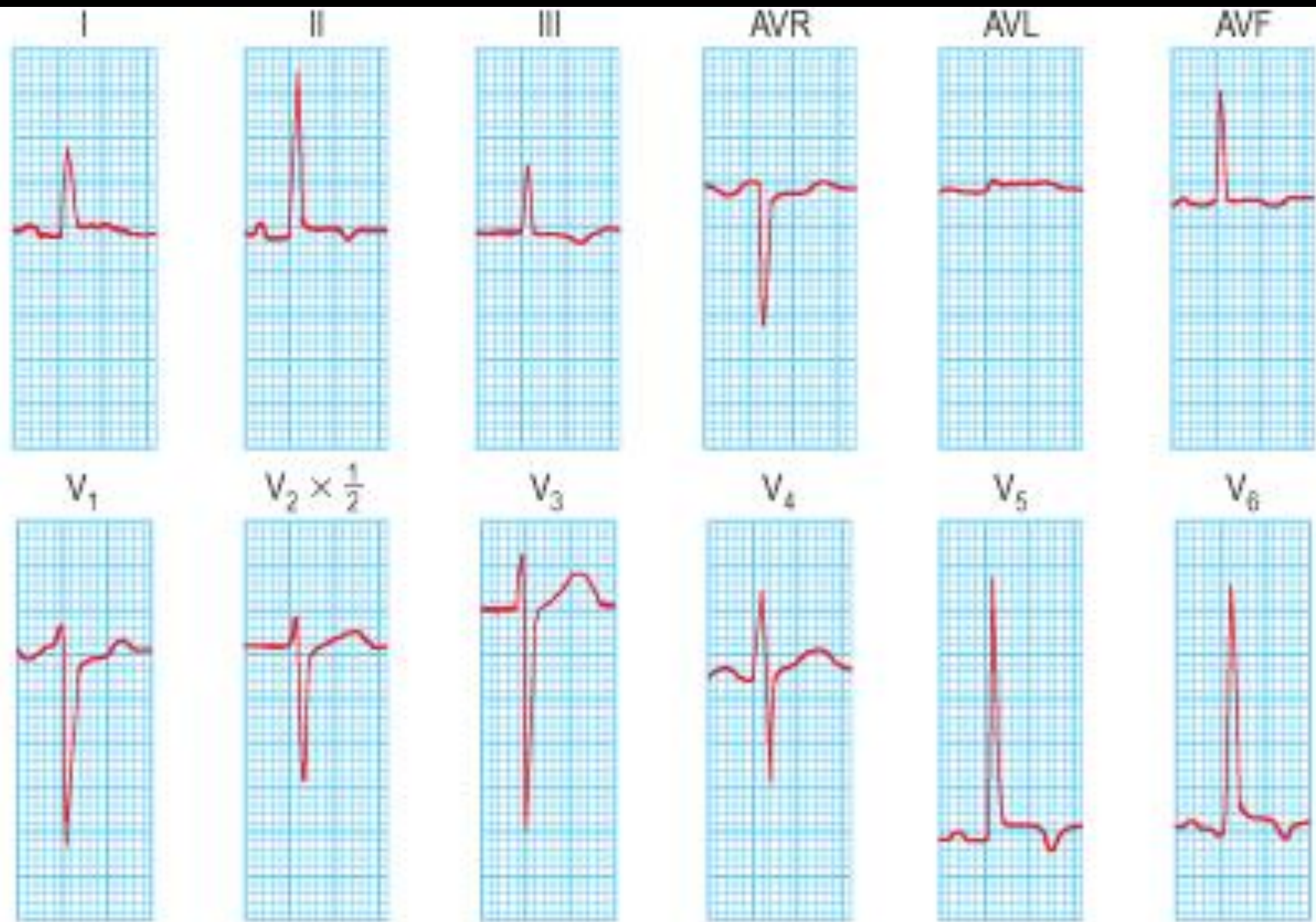

DKA/MB



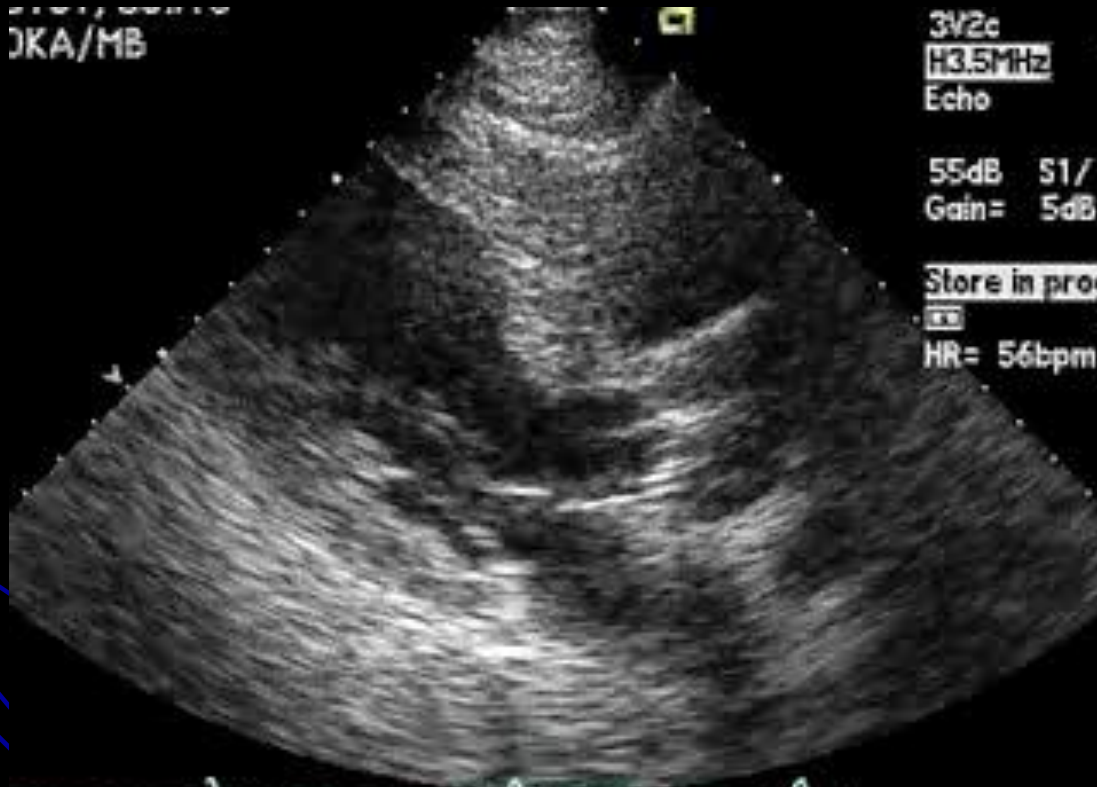

3V2c

13.5MHz

Echo

55dB 51/

Gain= 5dB

Store in prog

11

HR= 56bpm



ADP



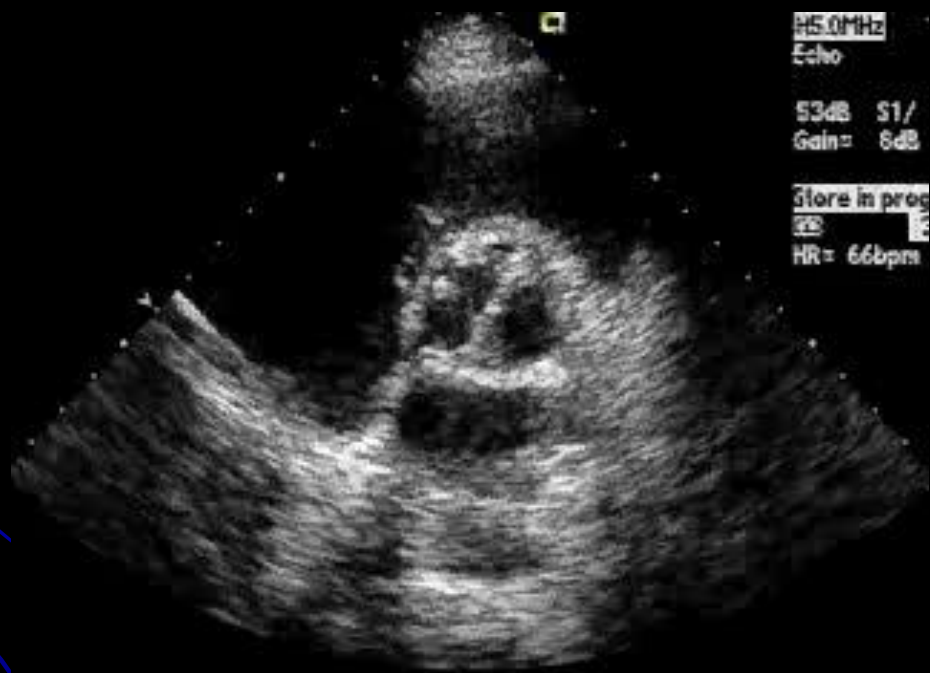

45.0MHz

Echo

53dB S1/

Gain= 8dB

Store in prog

20

HR= 66bpm

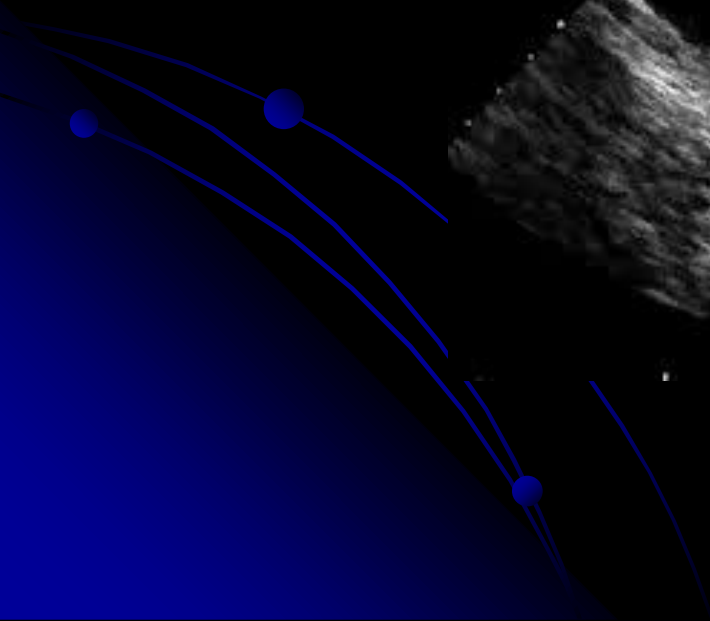

Treatment

- In patients with aortic stenosis, symptoms are a good index of severity and all symptomatic patients should have aortic valve replacement.
- Asymptomatic patients should be under regular review for assessment of symptoms and echocardiography .

TAVR

Transfemoral (TF) and Transapical (TA)

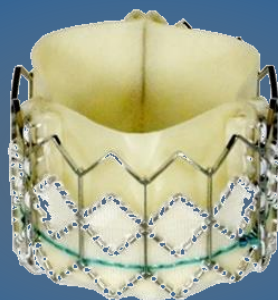

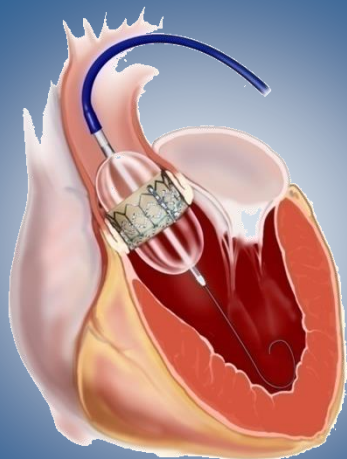

Transfemoral



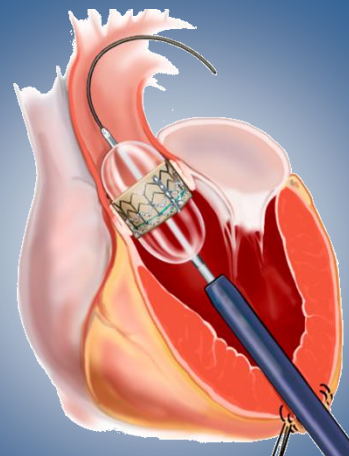

Transapical

AORTIC REGURGITATION



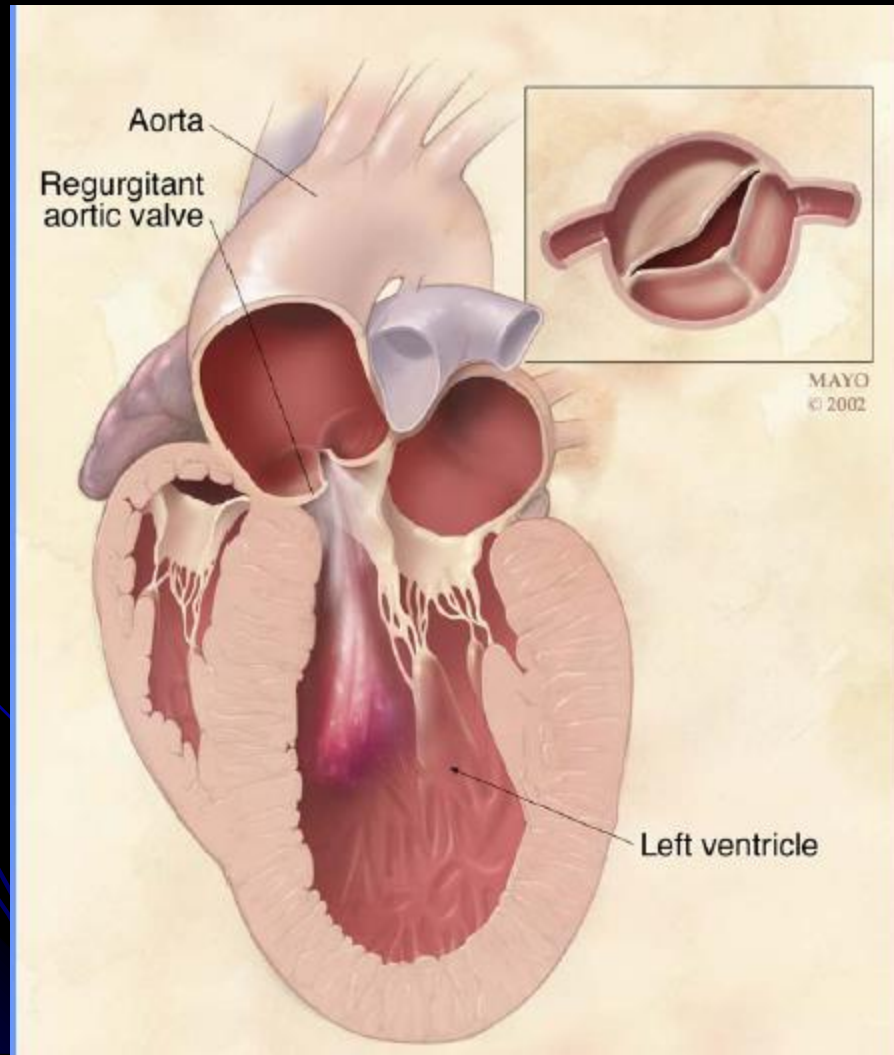

Aortic Regurgitation

Etiology

Valvular

- Chronic

Rheumatic

Bicuspid

- Acute

Endocarditis

Aortic root

- Chronic

HTN

Marfan

Aortitis

- Acute

Dissection

Aortic Regurgitation

Examination

Acute

- May have few signs
- Murmur underwhelming
- Very faint, short, non-compliant LV

Chronic

- Bisferiens pulse
- Wide pulse pressure
Quinke, Duroziez', Pistol shot, Head bob
- Diffuse, hyperdynamic LV
- Diastolic murmur

Aortic Regurgitation Murmur



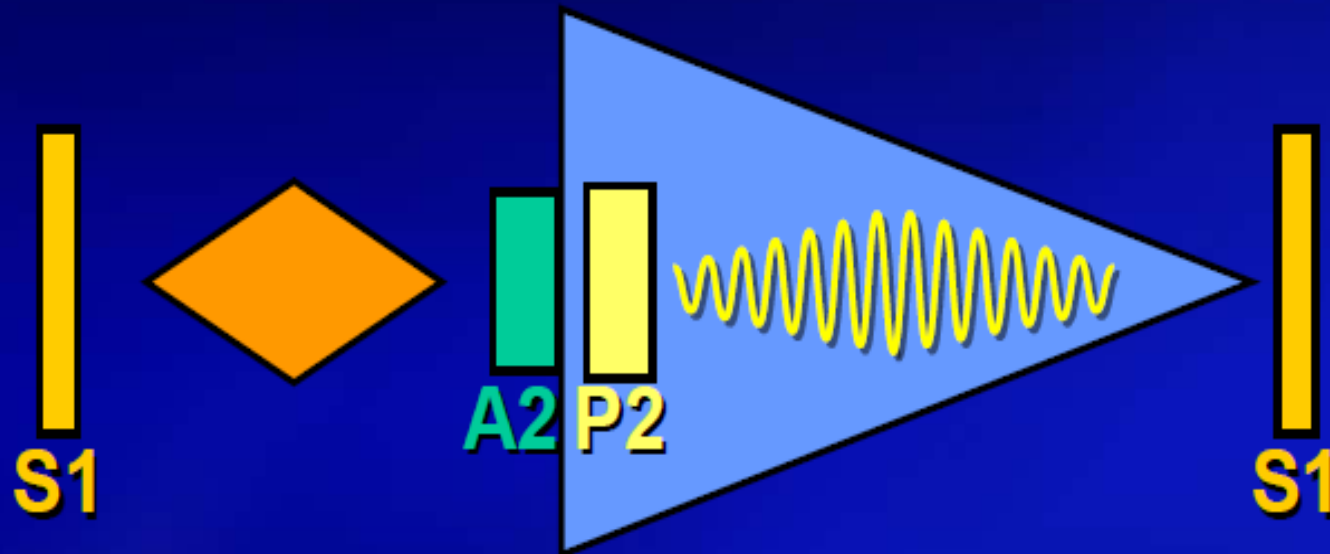

BP = ↑ PP

Austin flint murmur

Aortic regurgitation



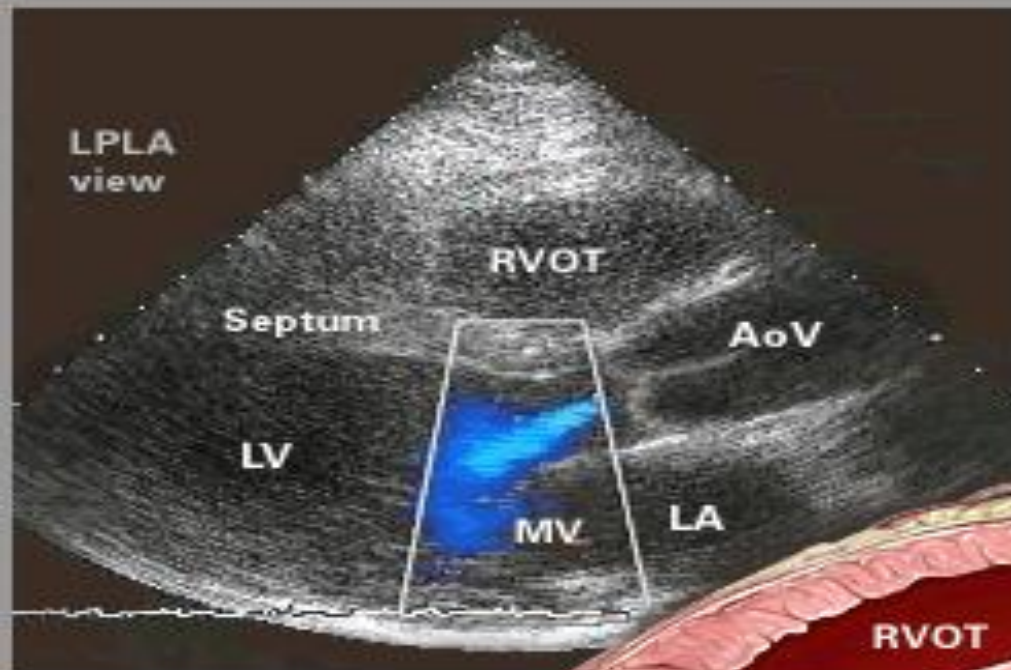

Left parasternal long axis view






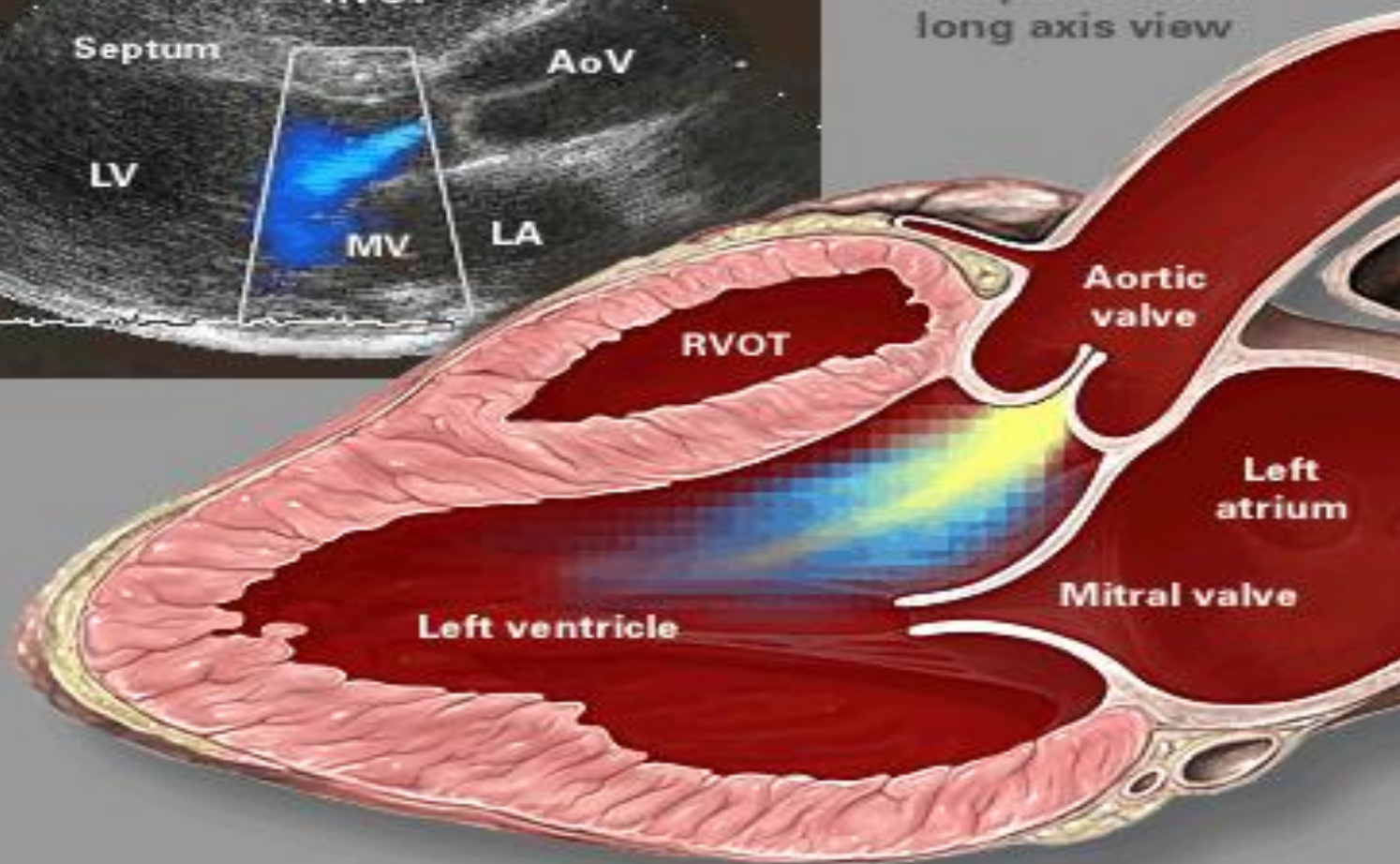

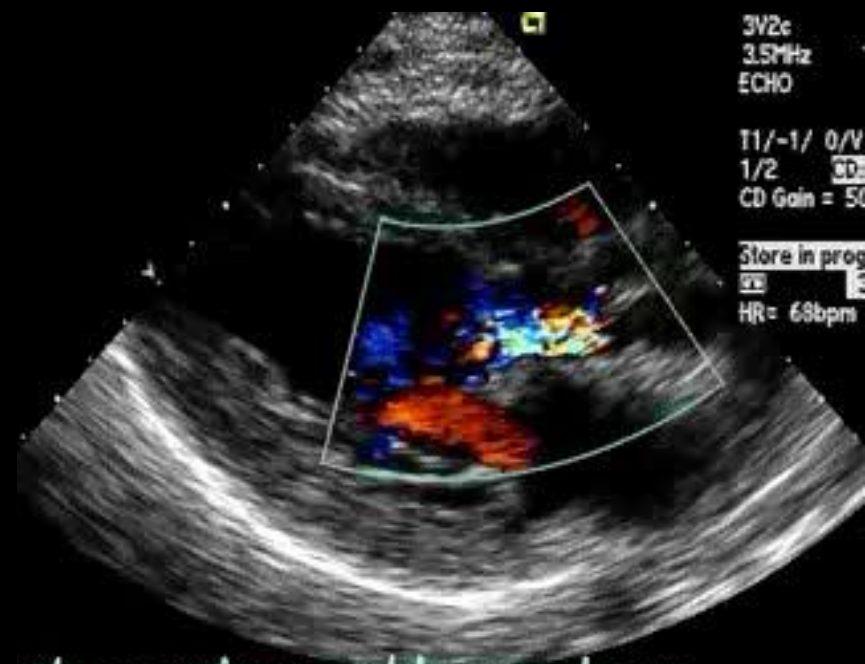

3V2c
3.5MHz
ECHO

T1/-1/ 0/V
1/2 80
CD Gain = 50

Store in prog
98
HR: 68bpm

Acute aortic regurgitation

- Acute rheumatic fever
 - Infective endocarditis
 - Dissection of the aorta
 - Ruptured sinus of Valsalva aneurysm
 - Failure of prosthetic heart valve
- 

Chronic aortic regurgitation

- Rheumatic heart disease
- Syphilis Arthritides:
 - Reiter's syndrome
 - Ankylosing spondylitis
 - Rheumatoid arthritis
- Hypertension (severe)
- Bicuspid aortic valve
- Aortic endocarditis
- Marfan's syndrome
- Osteogenesis imperfecta

Aortic stenosis

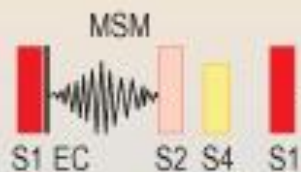

Clinical memo

Aortic stenosis

Pulse: Sinus rhythm, low volume, slow rising
Aortic area: Systolic thrill
Apex: Not displaced, sustained
Sounds: Ejection click, soft A2, S4
Murmurs: Systolic, low pitched, ejection, radiating to carotids

Aortic regurgitation



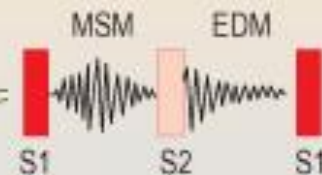

Clinical memo

Aortic regurgitation

Pulse: Sinus rhythm, large volume, collapsing
Blood pressure: Wide pulse pressure
Apex: Displaced, diffuse, forceful
Murmurs: (1) High pitched, early diastolic at LSE
(2) Ejection systolic at base and into neck (high flow)
(3) Mid-diastolic rumble at apex (Austin Flint) not shown

Murmurs heard best with patient leaning forwards and breath held in expiration

Treatment :

Aortic valve replacement

- Because symptoms do not develop until the myocardium fails and because the myocardium does not recover fully after surgery, operation is performed before significant symptoms occur.
- The timing of the operation is best determined according to haemodynamic, echocardiographic or angiographic criteria

PULMONIC Valve Diseases

- ***PULMONIC Valve stenosis***
 - ***PULMONIC Valve Rergurgitation***
- 

TRICUSPID Valve Diseases

- ***TRICUSPID Valve Regurgitation***
 - ***TRICUSPID Valve stenosis***
- 

Thank You 😊

